# BD Chaurasia's HUMAN Sixth Edition Anatomy volume 3

Regional and Applied Dissection and Clinical

# Head-Neck Brain











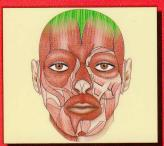

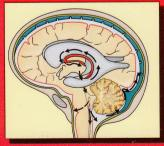

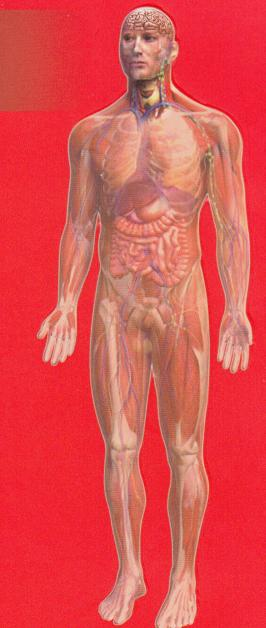

# Contents

Preface to the Sixth Edition
Preface to the First Edition (excerpts)

vii viii

# Section 1 HEAD-NECK

3

. Introduction and Osteology	
Skull 4 Bones of the Skull 4 Exterior of the Skull 5 Norma Verticalis 5 Clinical Anatomy 6 Norma Occipitalis 6 Norma Frontalis 8 Clinical Anatomy 9 Norma Lateralis 11 Clinical Anatomy 12 Norma Basalis 13 Interior of the Skull 20 Clinical Anatomy 23	
Clinical Anatomy 24 The Orbit 27 Foetal Skull/Neonatal Skull 29	
Clinical Anatomy 30 Craniometry 31 Mandible 31 Structure related to Mandible 34	
Clinical Anatomy 35  Maxilla 35  Parietal Bone 38  Occipital Bone 39  Frontal Bone 40  Temporal Bone 41  Sphenoid Bone 43  Ethmoid Bone 45  Vomer 46  Inferior Nasal Concha 46	
Zygomatic Bone 47	

Nasal Bones 48
Lacrimal Bone 48
Hyoid Bone 49
Clinical Anatomy 50
Typical Cervical Vertebra 50
First Cervical Vertebra 51
Second Cervical Vertebra 52
Seventh Cervical Vertebra 53
Clinical Anatomy 54
Ossification of Cranial Bones 55
Foramina of Skull Bones and their Contents 56
Facts to Remember 58
Clinicoanatomical Problem 58
Multiple Choice Questions 58

# Multiple Choice Questions 58 2. Scalp, Temple and Face Scalp and Superficial Temporal Region 60 Dissection 60 Clinical Anatomy 63 Face 64 The Facial Muscles 66 Clinical Anatomy 69 Arteries of the Face 71 Dissection 71 Facial Artery 71 Clinical Anatomy 73 Eyelids on Palpebrae 73 Dissection 73 Clinical Anatomy 74 Clinical Anatomy 75 Lacrimal Apparatus 75 Dissection 75



Clinical Anatomy 76	5. Parotid Region 106
Development of Face 77	Parotid Gland 106
Mnemonics 77	Dissection 106
Facts to Remember 77 Clinicoanatomical Problems 77	Clinical Anatomy 107
Multiple Choice Questions 78	Relations 107
Multiple Choice Questions 70	Clinical Anatomy 110
. Side of the Neck 79	Development 111
	Clinical Anatomy 111
The Neck 79	Facts to Remember 112
Dissection 79	Clinicoanatomical Problem 112
Clinical Anatomy 81	Multiple Choice Questions 112
Deep Cervical Fascia 81	
Investing Layer 81  Clinical Anatomy 83	6. Temporal and Infratemporal Regions 114
Pretracheal Fascia 83	Temporal Fossa 114
Clinical Anatomy 83	Infratemporal Fossa 114
Prevertebral Fascia 83	Muscles of Mastication 115
Clinical Anatomy 84	Dissection 115
Posterior Triangle 85	Maxillary Artery 119
Dissection 85	Dissection 119
Clinical Anatomy 86	Temporomandibular Joint 121
Contents of the Posterior Triangle 86	Clinical Anatomy 124  Mandibular Nerve 125
Clinical Anatomy 88	Dissection 125
Sternocleidomastoid 89	Otic Ganglion 127
Clinical Anatomy 90	Clinical Anatomy 128
Pharyngeal Spaces 90	Mnemonics 129
Mnemonic 90	Facts to Remember 129
Facts to Remember 91	Clinicoanatomical Problem 129
Clinicoanatomical Problem 91	Multiple Choice Questions 130
Multiple Choice Questions 97	
. Anterior Triangle of the Neck 92	7. Submandibular Region 131
	Suprahyoid Muscles 131
Structure in the Anterior Median Region of the	Dissection 131
Neck 93	Submandibular Salivary Gland 133
Dissection 93	Dissection 133
Clinical Anatomy 95	Clinical Anatomy 137
Submental and Digastric Triangle 95	Comparison of Three Salivary Glands 138
Dissection 95	Facts to Remember 138 Clinicoanatomical Problem 138
Anterior Triangle 95	Multiple Choice Questions 139
Carotid Triangle 98  Dissection 98	Malapia Choice Questions 107
Clinical Anatomy 100	8. Structures in the Neck 140
External Carotid Artery 100	
Muscular Triangle 104	Glands 140
Dissection 104	Dissection 140
Mnemonics 105	Thyroid Gland 140
Facts to Remember 105	Histology 144 Development 144
Clinicoanatomical Problem 105	Clinical Anatomy 145
Multiple Choice Questions 105	Parathyroid Glands 145
manaple choice equestions 100	raiditytoid Oldrido 140

# mebooksfree.com



	 ·
Clinical Anatomy 146	Dissection 179
Thymus <i>147</i>	Clinical Anatomy 181
Clinical Anatomy 147	Facts to Remember 182
Blood Vessels 148	Clinicoanatomical Problem 182
Dissection 148	Multiple Choice Questions 182
Subclavian Artery 148	######################################
Clinical Anatomy 150	11. Contents of Vertebral Canal 183
Common Carotid Artery 151	Removal of Spinal Cord 183
Dissection 151	Dissection 183
Clinical Anatomy 152	Clinical Anatomy 185
Internal Carotid Artery 152	Spinal Nerves 186
Internal Jugular Vein 153	•
Clinical Anatomy 154	Clinical Anatomy 186
Cervical Part of Sympathetic Trunk 154	Vertebral System of Veins 187  Facts to Remember 187
Dissection 154	
Clinical Anatomy 156	Clinicoanatomical Problem 187
Lymphatic Drainage of Head and Neck 156	Multiple Choice Questions 188
Dissection 156	
Clinical Anatomy 159	12. Cranial Cavity 189
Styloid Apparatus 159	Introduction 189
Development of Arteries 160	Dissection 189
Facts to Remember 160	Cerebral Dura Mater 190
Clinicoanatomical Problem 161	Clinical Anatomy 192
Multiple Choice Questions 161	Cavernous Sinus 193
	Dissection 193
9. Prevertebral and Paravertebral Regions	Clinical Anatomy 195
162	Superior Sagittal Sinus 195
Vertebral Artery 162	Clinical Anatomy 195
Dissection 162	Sigmoid Sinuses 196
Scalenovertebral Triangle 162	Clinical Anatomy 197
Scalene Muscles 165	Hypophysis Cerebri 197
Dissection 165	Dissection 197
Cervical Pleura 167	Clinical Anatomy 199
Cervical Plexus 167	Trigeminal Ganglion 199
Phrenic Nerve 169	Dissection 199
Clinical Anatomy 169	Clinical Anatomy 200
Trachea 169	Middle Meningeal Artery 201
Clinical Anatomy 170	Clinical Anatomy 201
Oesophagus 171	Cranial Fossae 201
Clinical Anatomy 171	Dissection 201
Joints of the Neck 171	Internal Carotid Artery 202
Clinical Anatomy 173	Petrosal Nerves 203
Facts to Remember 174	Mnemonics 203
Clinicoanatomical Problems 174	Facts to Remember 203
Multiple Choice Questions 175	Clinicoanatomical Problems 203
	Multiple Choice Questions 203
10. Back of the Neck	
The Muscles 176	13. Contents of the Orbit 205
Dissection 176	Orbits 205
Dissection 170	CIDIIS 200

Suboccipital Triangle 179

Dissection 205



Extraocular Muscles 206  Dissection 206  Clinical Anatomy 209  Vessels of the Orbit 209  Dissection 209  Clinical Anatomy 211  Optic Nerve 213  Clinical Anatomy 213  Clinical Anatomy 213  Minemonics 216  Facts to Remember 216  Clinicoanatomical Problem 216  Multiple Choice Questions 216	Nasal Septum 240 Dissection 240 Clinical Anatomy 242 Lateral Wall of Nose 242 Dissection 242 Conchae and Meatuses 243 Dissection 243 Clinical Anatomy 245 Paranasal Sinuses 245 Dissection 245 Clinical Anatomy 246 Pterygopalatine Fossa 246 Maxillary Nerve 248 Pterygopalatine Ganglion 249	
1. Mouth and Pharynx 217	Dissection 249	
Oral Cavity 217	Clinical Anatomy 250  Facts to Remember 251	
Clinical Anatomy 217	Clinicoanatomical Problem 251	
Oral Cavity Proper 218	Multiple Choice Questions 251	
Clinical Anatomy 219 Teeth 219	16. Larynx	252
Stages of Development of Deciduous	Anatomy of Larynx 252	
Teeth 220	Dissection 252	
Clinical Anatomy 221	Cartilages of Larynx 253	
Hard and Soft Palates 222	Cavity of Larynx 256	
Dissection 222 Muscles of the Soft Palate 222	Clinical Anatomy 257	DI
Development of Palate 226	Intrinsic Muscles of Larynx 258	
Clinical Anatomy 227	Clinical Anatomy 258	
Pharynx 227	Movements of Vocal Fold 259	
Dissection 227	Clinical Anatomy 261	
Parts of the Pharynx 228	Mechanism of Speech 262	
Waldeyer's Lymphatic Ring 228	Facts to Remember 262 Clinicoanatomical Problem 262	
Clinical Anatomy 229		
Palatine Tonsils 229	Multiple Choice Questions 262	
Clinical Anatomy 231	17. Tongue	264
Structure of Pharynx 232 Structures in between Pharyngeal		
Muscles 234	External Features 264	
Dissection 234	Dissection 264 Clinical Anatomy 265	
Killians' Dehiscence 234	Muscles of the Tongue 266	
Clinical Anatomy 235	Clinical Anatomy 268	
Deglutition 235	Histology 268	
Auditory Tube 236	Development of Tongue 270	
Clinical Anatomy 237	Clinical Anatomy 270	
Mnemonics 237	Facts to Remember 271	
Facts to Remember 237 Clinicoanatomical Problem 238	Clinicoanatomical Problem 271	
Multiple Choice Questions 238	Multiple Choice Questions 271	
5. Nose and Paranasal Sinuses 239	18. Ear	272
Nose 239	External Ear 272 External Acoustic Meatus 273	7
	LAIGHEN ALAMANIC IVICANINA ZIV	



Dissection 273 Tympanic Membrane 274 Clinical Anatomy 275 Middle Ear 277 Dissection 277 Tympanic or Mastoid Antrum 281 Dissection 281 Clinical Anatomy 282	Dissection 294 Clinical Anatomy 294 Vitreous Body 294 Development 295 Facts to Remember 296 Clinicoanatomical Problem 296 Multiple Choice Questions 296
Internal Ear 283 Development 285	20. Surface Marking and Radiological Anatomy 297
Clinical Anatomy 285 Regions of Ear Ache 286 Mnemonics 286 Facts to Remember 286 Clinicoanatomical Problem 286 Multiple Choice Questions 287 Noise Pollution 287	Surface Landmarks 297 Surface Marking of Various Structures 302 Arteries 302 Veins/Sinuses 303 Nerves 304 Glands 305 Paranasal Sinuses 306
19. Eyeball 288	Radiological Anatomy 307
Outer Coat 288  Dissection 288	Appendix 1
Cornea 289 Dissection 289 Clinical Anatomy 290 Middle Coat 290 Clinical Anatomy 292 Inner Coat/Retina 292 Clinical Anatomy 293 Aqueous Humour 293 Clinical Anatomy 294 Lens 294	Cervical Plexus 309 Sympathetic Trunk 309 Parasympathetic Ganglia 309 Arteries of Head and Neck 312 Structures Derived From Pharyngeal Arches 314 Endodermal Pouches 314 Ectodermal Clefts 314 Clinical Terms 314 Further Reading 316
Section 2	2 BRAIN
21. Introduction 319	Clinical Anatomy 330
Divisions of Nervous System 319 Cellular Architecture 319 Synapse 321 Neuroglial Cells 321 Reflex Arc 322 Parts of the Nervous System 323 Clinical Anatomy 324	Cerebrospinal Fluids 331 Clinical Anatomy 332 Mnemonics 332 Facts to Remember 333 Clinicoanatomical Problem 333 Multiple Choice Questions 333
Facts to Remember 326 Clinicoanatomical Problem 326	23. Spinal Cord
Multiple Choice Questions 326	Introduction 334  Dissection 334
22. Meninges of the Brain and Cerebrospinal Fluid  The Meninges 327 Dissection 326	Meningeal Coverings 334  External Features of Spinal Cord 335 Internal Structure 335  Clinical Anatomy 336
Cisterns 329	Spinal Nerves 336

126



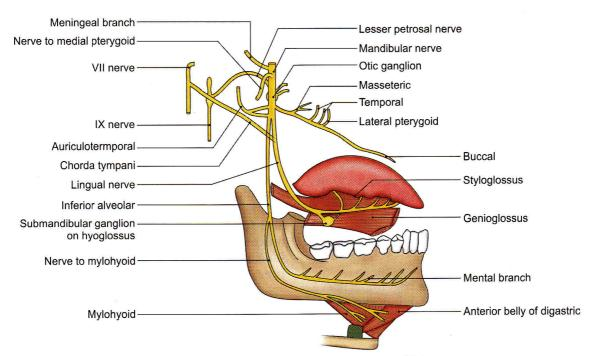

Fig. 6.14: Distribution of mandibular nerve (V3)

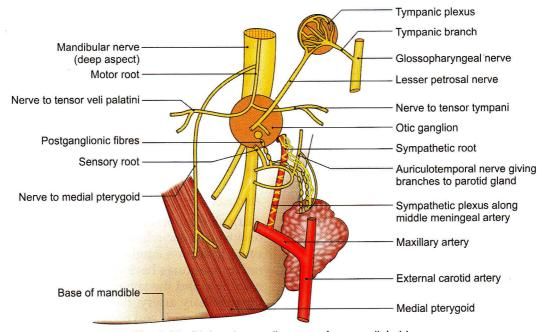

Fig. 6.15: Right otic ganglion seen from medial side

# **Lingual Nerve**

Lingual nerve (Table 6.3) is one of the two terminal branches of the posterior division of the mandibular nerve (Fig. 6.14). It is sensory to the anterior two-thirds of the tongue and to the floor of the mouth. However, the fibres of the chorda tympani (branch of facial nerve) which is secretomotor to the submandibular and sublingual salivary glands and gustatory to the anterior

two-thirds of the tongue, are also distributed through the lingual nerve (Fig. 6.16).

# Course

Lingual nerve begins one cm below the skull. About 2 cm below skull, it is joined by chorda tympani nerve at an acute angle. Then it lies in contact with mandible medial to 3rd *molar tooth*. Finally, it lies on surface of hyoglossus and genioglossus to reach the tongue.

Fifth Cranial Nerve (Trigeminal) 366

Nuclear Columns 366



	 e e
Nuclei of Spinal Cord 338  Nuclei in Anterior Grey Column 338  Nuclei in Lateral Horn 339  Nuclei in Posterior Grey Column 339  Sensory Receptors 340  Tracts of the Spinal Cord 340  Descending Tracts 340  Pyramidal Tracts 340  Extrapyramidal Tracts 342  Intersegmental Tracts 342  Intersegmental Tracts 345  Clinical Anatomy 347  Facts to Remember 348  Clinicoanatomical Problems 348  Multiple Choice Questions 349	Sensory Components of V Nerve 366 Motor Components for Muscles 367 Trigeminal Nerve 367 Ophthalmic Nerve Division 368 Maxillary Nerve Division 368 Mandibular Nerve Division 369 Clinical Anatomy 369 Seventh Cranial Nerve (Facial) 370 Functional Components 370 Nuclei 370 Course and Relations 370 Branches and Distribution 371 Ganglia 373 Clinical Anatomy 373 Eighth Cranial Nerve (Vestibulocochlear) 374 Pathway of Hearing 374
I. Cranial Nerves	Vestibular Pathway 375
	Clinical Anatomy 375
Introduction 350 Embryology 350 Nuclei 351 General Somatic Efferent Nuclei 351 Special Visceral Efferents Nuclei 351 General Visceral Efferent Nuclei 352 General Visceral Afferent and Special Visceral Afferent Nuclei 352 General Somatic Afferent Nuclei 355 Special Somatic Afferent Nuclei 355 Special Somatic Afferent Nuclei 355 First Cranial Nerve (Olfactory) 355 Olfactory Pathways 356 Second Cranial Nerve (Optic) 356 Optic Pathways 356 Reflexes 358 Clinical Anatomy 360 Third Cranial Nerve (Oculomotor) 360 Functional Components 360 Nucleus 360 Course and Distribution 361 Clinical Anatomy 362 Fourth Cranial Nerve (Trochlear) 362 Functional Components 364 Nucleus 364 Course and Distribution 364 Clinical Anatomy 364 Sixth Cranial Nerve (Abducent) 364 Functional Components 364 Nucleus 365	Ninth Cranial Nerve (Glossopharyngeal) 376 Functional Components 376 Nuclei 378 Course and Relation 378 Branches and Distribution 378 Clinical Anatomy 379 Tenth Cranial Nerve (Vagus) 379 Functional Components 379 Nuclei 379 Course and Relation in Head and Neck 381 Branches in Head and Neck 381 Clinical Anatomy 382 Eleventh Cranial Nerve (Accessory) 383 Functional Components 383 Nuclei 383 Course and Distribution of the Cranial Root 383 Course and Distribution of Spinal Root 384 Clinical Anatomy 384 Twelfth Cranial Nerve (Hypoglossal) 385 Functional Components 385 Nuclei 385 Course and Relations 385 Extracranial Course 385 Branches and Distribution 385 Clinical Anatomy 386 Mnemonics 387 Facts to Remember 387 Clinicoanatomical Problem 387 Multiple Choice Questions 387
Course and Distribution 365	<b>25. Brain Stem</b> 389
Clinical Anatomy 366	

mebooksfree.com

Introduction 389

External Features 389



Internal Structure 390	Facts to Remember 412
Transverse Section through Pyramidal	Clinicoanatomical Problem 412
Decussation 390	Multiple Choice Questions 412
Transverse Section through Sensory Decussation 391	<b>28. Cerebrum</b> 413
Transverse Section through Floor of Fourth	Introduction 413
Ventricle 391	Dissection 413
Clinical Anatomy 393	Cerebral Hemisphere 414
Pons 393	Lobes of Cerebral Hemisphere 415
External Features 393	Insula 416
Internal Structure of Pons 393	Cerebral Sulci and Gyri 416
Tegmentum in Lower Part of Pons 394	Functional Areas of Cerebral Cortex 418
Tegmentum in Upper Part of Pons 395	Motor Areas 419
Clinical Anatomy 395	Clinical Anatomy 421
Midbrain 396	Sensory Areas 422
Subdivision 396	Clinical Anatomy 422
Internal Structure of Midbrain 396	Areas of Special Senses 423
Transverse Section of Midbrain at	Clinical Anatomy 423
Level of Inferior Colliculus 396	Functions of Cerebral Cortex 423
Transverse Section of Midbrain at	Clinical Anatomy 424
Level of Superior Colliculus 398	Diencephalon 424
Clinical Anatomy 398	Thalamus 424
Development 398	Metathalamus 426
Mnemonics 399	Clinical Anatomy 427
Facts to Remember 399	Epithalamus 427
Clinicoanatomical Problem 400	Pineal Body 427
Multiple Choice Questions 400	Hypothalamus 429
	Functions 430
<b>26. Cerebellum</b> 401	Clinical Anatomy 431
Location 401	Subthalamus 431
External Features 401	Clinical Anatomy 431
Parts of Cerebellum 401	Basal Nuclei 431
Divisions of Cerebellum 403	Dissection 431
Connections of Cerebellum 404	Corpus Striatum 432
Grey Matter of Cerebellum 404	Connections of Corpus Striatum 433
Histological Structure 404	Clinical Anatomy 434
Functions of Cerebellum 406	White Matter of Cerebrum 434
Development 406	Dissection 434
Clinical Anatomy 407	Association Fibres 435
Summary 407	Commissural Fibres 435
Facts to Remember 408	Corpus Callosum 436
Clinicoanatomical Problem 408	Projection Fibres 436
Multiple Choice Questions 408	Internal Capsule 436
	Gross Anatomy 436
27. Fourth Ventricle 409	Fibres of Internal Capsule 437
Lateral Poundaries 400	Blood Supply 438
Lateral Boundaries 409	Clinical Anatomy 438
Floor <i>409</i> Roof <i>410</i>	Development 439
	Facts to Remember 439
Recesses of Fourth Ventricle 411	Clinicoanatomical Problems 440
Clinical Anatomy 412	Multiple Choice Questions 440



29. Thir	d Ventri	cle, Lateral	Ventricle	and
Lim	bic Syste	em		441

Third Ventricle 441

Dissection 441

Clinical Anatomy 442

Lateral Ventricle 442

Dissection 442

Central Part 443

Anterior Horn 444

Posterior Horn 445

Inferior Horn 445

Limbic System 445

Clinical Anatomy 448

Facts to Remember 449

Clinicoanatomical Problem 44

Multiple Choice Questions 449

# 30. Some Neural Pathways and Reticular Formation

Pyramidal Tract 450

Clinical Anatomy 451

Pathway of Pain and Temperature 451

Taste Pathway 452

Reticular Formation 453

Facts to Remember 454

Multiple Choice Questions 454

# 31. Blood Supply of Spinal Cord and Brain

Blood Supply of Spinal Cord 455

Clinical Anatomy 455

Arteries of Brain 455

Vertebral Arteries 455

Basilar Arteries 456

Clinical Anatomy 458

Internal Carotid Artery 458

Circulus Arteriosus or Circle of Willis 459

# Clinical Anatomy 460

Arterial Supply of Different Areas 461

Blood-Brain Barrier 461

Perivascular Spaces 463

Veins of the Cerebrum 463

Blood Supply of the Brain Stem 464

Clinical Anatomy 465

Mnemonics 465

Facts to Remember 465

Clinicoanatomical Problems 465

Multiple Choice Questions 466

# 32. Investigations of a Neurological Case, Surface and Radiological Anatomy and Evolution of Head 467

Investigations Required in a Neurological

Case 467

450

455

Surface Anatomy 468

Radiological Anatomy of the Brain 469

Evolution of Head 469

# Appendix 2

472

Summary of the Ventricles of the Brain 472 Nuclear Components of Cranial Nerves 473

Arteries of Brain 474

Clinical Terms 475

Gross Anatomy of Brain 477

Multiple Choice Questions 479

Further Reading 479

# Spots

Spots on Head and Neck 481

Answers 482

Spots on Brain 483

Answers 484

# Index

485

481

# Section 1

Head and Neck

1. Introduction and Osteology	3
2. Scalp, Temple and Face	59
3. Side of the Neck	79
4. Anterior Triangle of the Neck	92
5. Parotid Region	106
6. Temporal and Infratemporal Region	s 114
7. Submandibular Region	131
8. Structures in the Neck	140
9. Prevertebral and Paravertebral Regi	ons 162
10. Back of the Neck	176
11. Contents of Vertebral Canal	183
12. Cranial Cavity	189
3. Contents of the Orbit	205
4. Mouth and Pharynx	217
5. Nose and Paranasal Sinuses	239
6. Larynx	252
7. Tongue	264
8. Ear	272
9. Eyeball	288
20. Surface Marking and Radiological Anatomy	297
Appendix 1	300





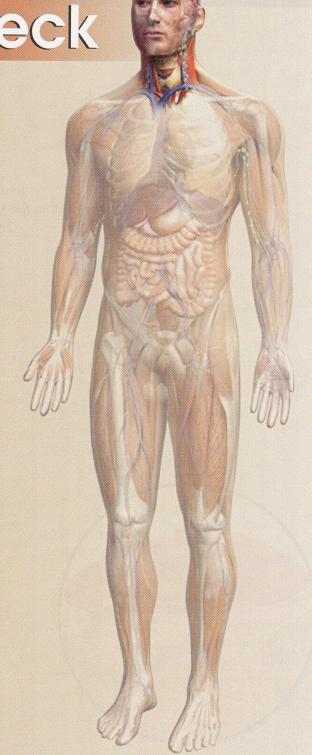

# **Introduction and Osteology**

Uneasy lies the head that wears the crown

—Shakespeare

## INTRODUCTION

Head and neck is the uppermost part of the body. Head comprises skull and lodges the meninges, brain, hypophysis cerebri, special senses, teeth and blood vessels. Brain is the highest seat of intelligence. Human is the most evolved animal so far, as there is maximum nervous tissue. To accommodate the increased volume of nervous tissue, the cranial cavity had to enlarge. Correspondingly the lower jaw or mandible had to retract. The eyes also had come more anteriorly, on each side of the nose. The external nose also got prominent. External ear becomes vestigeal and chin is pushed forwards to accommodate the broad tongue. Tongue, the organ for speech is securely placed in the oral cavity for articulation of words, i.e. speech. In human, the vocalisation centre is quite big to articulate various words and speak distinctly. Speech is a special and chief characteristic of the human.

*Skull* comprises number of bones and their respective regions are:

*Frontal:* Lies in front of skull

*Parietal:* Lies on top of skull, formed chiefly by the parietal bones. It is seen from the top

Occipital: Forms back of skull

*Temporal:* It is the area above the ears. The sense of hearing and balance is appreciated and understood in the temporal lobe of brain situated on its inner aspect.

*Ocular region:* It is the region around the large orbital openings, containing the precious eyeball, muscles to move the eyeball, nerves and blood vessels to supply those muscles. There are accessory structures like the lacrimal apparatus and protective eyelids.

Auricular region: The region of the external ear with external auditory meatus comprises the auricular region. Air waves enter the ear through the meatus which

change into fluid waves and finally into nerve impulses to be received in the temporal lobe of the cerebrum.

*Nasal region:* The region of the external nose, its muscles and the associated cavity comprise the nasal region. Sense of smell is perceived from this region.

*Oral region:* Comprises upper and lower lips and the angle of the mouth, where the lips join on each side. Numerous muscles are present here, to express the feelings and emotions. These muscles are part of the muscles of facial expression. They show the feelings, without words.

*Oral cavity:* It houses the mobile talking tongue. Tongue is not swallowed though everything put on the tongue passes downwards. It is held in position by extrinsic muscles arising from surrounding bones. It says so much and manages to hide inside the oral cavity to be protected by 32 teeth in adult.

*Parotid region:* Lies on the side of the face. It contains the biggest serous parotid salivary gland, which lies around the external auditory meatus.

Head is followed by the tubular neck which continues downwards with chest or thorax.

Each half of the neck comprises two triangles between anterior median line and posterior median lines.

Posterior triangle: Lies between sternocleidomastoid, the chin turning muscle; trapezius, the shrugging muscle and middle one-third of the clavicle. It contains proximal parts of the important brachial plexus, subclavian vessels with its branches and tributaries. Its apex is above and base below.

Anterior triangle: Lies between the anterior median line and the anterior border of sternocleidomastoid muscle. Its apex is in lower part of neck, close to sternum and base above. It contains the common carotid artery and its numerous branches. Isthmus of thyroid gland lies in the lower part of the triangle.



Bones of head and neck include the skull, i.e. cranium with mandible, seven cervical vertebrae, the hyoid, and six ossicles of the ear.

The skull cap formed by frontal, parietal, squamous temporal and a part of occipital bones, develop by intramembranous ossification, being a quicker one stage process.

The base of the skull in contrast ossifies by intracartilaginous ossification which is a two-stage process (membrane-cartilage-bone).

Skull lodges the brain, teeth and also special senses like cochlear and vestibular apparatus, retina, olfactory mucous membrane, and taste buds.

The weight of the brain is not felt as it is floating in the cerebrospinal fluid. Our personality, power of speech, attention, concentration, judgement, and intellect are because of the brain that we possess and its proper use.

# SKULL

# **TERMS**

The skeleton of the head is called the *skull*. It consists of several bones that are joined together to form the *cranium*. The term skull also includes the mandible or lower jaw which is a separate bone. However, the two terms skull and cranium, are often used synonymously.

The skull can be divided into two main parts:

- a. The *calvaria* or *brain box* is the upper part of the cranium which encloses the brain.
- b. The facial skeleton constitutes the rest of the skull and includes the mandible.

# **BONES OF THE SKULL**

The skull consists of the 28 bones which are named as follows.

 a. The calvaria or brain case is composed of 14 bones including 3 paired ear ossicles.

Paired	Unpaired
<ol> <li>Parietal (2)</li> <li>Temporal (2)</li> <li>Malleus (2)</li> <li>Incus (2)</li> <li>Stapes (2)</li> </ol>	<ol> <li>Frontal (1)</li> <li>Occipital (1)</li> <li>Sphenoid (1)</li> <li>Ethmoid (1)</li> </ol>
3, 4, 5 are described	in Chapter 18

b. The facial skeleton is composed of 14 bones.

Paired	Unpaired	
1. Maxilla (2)	1. Mandible (1)	@/d2/2019
2. Zygomatic (2)	2. Vomer (1)	
3. Nasal (2)		
4. Lacrimal (2)		
5. Palatine (2)		
6. Inferior nasal concl	na (2)	

# **Skull Joints**

The joints in the skull are mostly sutures, a few primary cartilaginous joints and three pairs of synovial joints. Two pairs of synovial joints are present between the ossicles of middle ear. One pair is the largest temporomandibular joint. This mobile joint permits us to speak, eat, drink and laugh.

Sutures are:

Plane – internasal suture
Serrate – coronal suture
Denticulate – lambdoid suture
Squamous – parietotemporal suture

# **Anatomical Position of Skull**

The skull can be placed in proper orientation by considering any one of the two planes.

- 1 Reid's base line is a horizontal line obtained by joining the infraorbital margin to the centre of external acoustic meatus, i.e. auricular point.
- 2 The Frankfurt's horizontal plane of orientation is obtained by joining the infraorbital margin to the upper margin of the external acoustic meatus (Fig. 1.1).

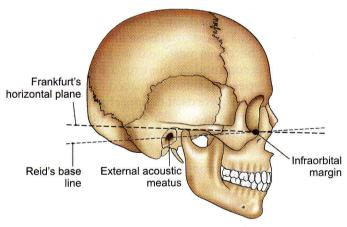

Fig. 1.1: Anatomical position of skull

# Methods of Study of the Skull

The skull can be studied as a whole.

The whole skull can be studied from the outside or externally in different views:

- a. Superior view or norma verticalis.
- b. Posterior view or norma occipitalis.
- c. Anterior view or norma frontalis.
- d. Lateral view or norma lateralis.
- e. Inferior view or norma basalis.

The whole skull can be studied from the inside or internally after removing the roof of the calvaria or skull cap:



- Internal surface of the cranial vault.
- b. Internal surface of the cranial base which shows a natural subdivision into anterior, middle and posterior cranial fossae.

The skull can also be studied as individual bones. Mandible, maxilla, ethmoid and zygomatic, etc. have been described.

# **Peculiarities of Skull Bones**

- 1 Base of skull ossifies in cartilage while the skull cap ossifies in membrane.
- 2 At birth, skull comprises of one table only. By 4 years or so, two tables are formed. Between the two tables, there are diploe (Greek *double*), i.e. spaces containing red bone marrow forming RBCs, granular series of WBCs and platelets. Four diploic veins drain the formed blood cells into neighbouring veins.
- 3 At birth, the 4 angles of parietal bone have membranous gaps or fontanelles. These allow overlapping of bones during vaginal delivery, if required. These also allow skull bones to increase in size after birth, for housing the delicate brain.
- 4 Some skull bones have air cells in them and are called pneumatic bones, e.g. frontal, maxilla.
  - a. They reduce the weight of skull
  - b. They maintain humidity of inspired air
  - c. They give resonance to voice
  - d. These may get infected resulting in sinusitis.
- 5 Skull bones are united mostly by sutures.
- 6 Skull has foramina for "emissary veins" which connect intracranial venous sinuses with extracranial veins. These try to relieve raised intracranial pressure. Infection may reach through the emissary veins into cranial venous sinuses as these veins are valveless.
- 7 Petrous temporal is the densest bone of the body. It lodges internal ear, middle ear including three ossicles, i.e. malleus, incus and stapes. Ossicles are "bones within the bone" and are fully formed at birth.
- 8 Skull lodges brain, meninges, CSF, glands like hypophysis cerebri and pineal, venous sinuses, teeth, special senses like retina of eyeball, taste buds of tongue, olfactory epithelium, cochlear and vestibular nerve endings.

# **EXTERIOR OF THE SKULL**

# **NORMA VERTICALIS**

# Shape

When viewed from above the skull is usually oval in shape. It is wider posteriorly than anteriorly. The shape may be more nearly circular.

# **Bones Seen in Norma Verticalis**

- 1 Upper part of frontal bone anteriorly.
- 2 Uppermost part of occipital bone posteriorly.
- 3 A parietal bone on each side.

# **Sutures**

- 1 *Coronal suture:* This is placed between the frontal bone and the two parietal bones. The suture crosses the cranial vault from side to side and runs downwards and forwards (Fig. 1.2).
- 2 Sagittal suture: It is placed in the median plane between the two parietal bones.
- 3 *Lambdoid suture:* It lies posteriorly between the occipital and the two parietal bones, and it runs downwards and forwards across the cranial vault.
- 4 *Metopic* (Latin *forehead*) *suture*: This is occasionally present in about 3 to 8% individuals. It lies in the median plane and separates the two halves of the frontal bone. Normally it fuses at 6 years of age.

## Some other Named Features

- 1 *Vertex* is the highest point on sagittal suture.
- 2 *Vault* of skull is the arched roof for the dome of skull.
- 3 *Bregma* is the meeting point between the coronal and sagittal sutures. In the foetal skull, this is the site of a membranous gap, called the anterior fontanelle, which closes at 18 months of age. It allows growth of brain (Fig. 1.3).
- 4 The *lambda* is the meeting point between the sagittal and lambdoid sutures. In the foetal skull, this is the site of the posterior fontanelle which closes at 2 to 3 months of age.

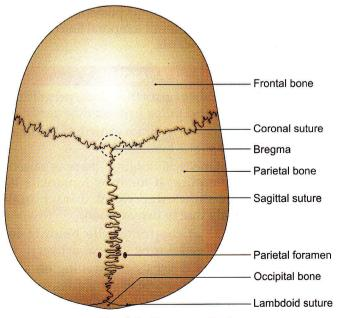

Fig. 1.2: Norma verticalis



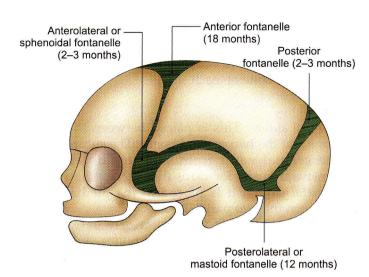

Fig. 1.3: Fontanelles of skull

- 5 The *parietal tuber (eminence)* is the area of maximum convexity of the parietal bone. This is a common site of fracture of the skull.
- 6 The *parietal foramen*, one on each side, pierces the parietal bone near its upper border, 2.5 to 4 cm in front of the lambda. The *parietal* foramen transmits an emissary vein from the veins of scalp into superior sagittal sinus (Fig. 1.2).
- 7 The *obelion* is the point on the sagittal suture between the two parietal foramina.
- 8 The *temporal lines* begin at the zygomatic process of the frontal bone, arch backwards and upwards, and cross the frontal bone, the coronal suture and the parietal bone. Over the parietal bone there are two lines, superior and inferior. Traced anteriorly, they fuse to form a single line. Traced posteriorly, the superior line fades out over the posterior part of the parietal bone, but the inferior temporal line continues downwards and forwards.

# **CLINICAL ANATOMY**

- Fontanelles are sites of growth of skull, permitting growth of brain and pulps to determine age.
- If fontanelles fuse early, brain growth is stunted; such children are less intelligent.
- If anterior fontanelle is bulging, there is raised intracranial pressure. If anterior fontanelle is depressed, it shows decreased intracranial pressure, mostly due to dehydration.
- Bones override at the fontanelle helping to decrease size of head during vaginal delivery.
- Caput succedaneum is soft tissue swelling on any part of skull due to rupture of capillaries during delivery. Skull becomes normal within a few days (Fig. 1.4).



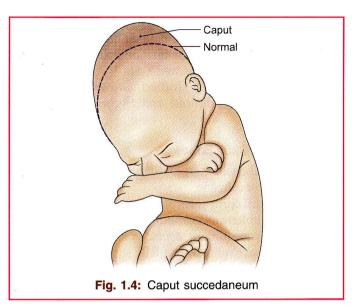

# NORMA OCCIPITALIS

Norma occipitalis is convex upwards and on each side, and is flattened below.

# **Bones Seen**

- 1 Posterior parts of the parietal bones, above.
- 2 Upper part of the squamous part of the occipital bone below (Fig. 1.5).
- 3 Mastoid part of the temporal bone, on each side.

# **Sutures**

- 1 The *lambdoid suture* lies between the occipital bone and the two parietal bones. Sutural or wormian bones are common along this suture.
- 2 The *occipitomastoid suture* lies between the occipital bone and mastoid part of the temporal bone.
- 3 The *parietomastoid suture* lies between the parietal bone and mastoid part of the temporal bone.
- 4 The posterior part of the *sagittal suture* is also seen.

# **Other Features**

- 1 *Lambda, parietal foramina* and *obelion* have been examined in the norma verticalis.
- 2 The *external occipital protuberance* is a median prominence in the lower part of this norma. It marks the junction of the head and the neck. The most prominent point on this protuberance is called the *inion*.
- 3 The *superior nuchal lines* are curved bony ridges passing laterally from the protuberance. These also mark the junction of the head and the neck. The area below the superior nuchal lines will be studied with the norma basalis.



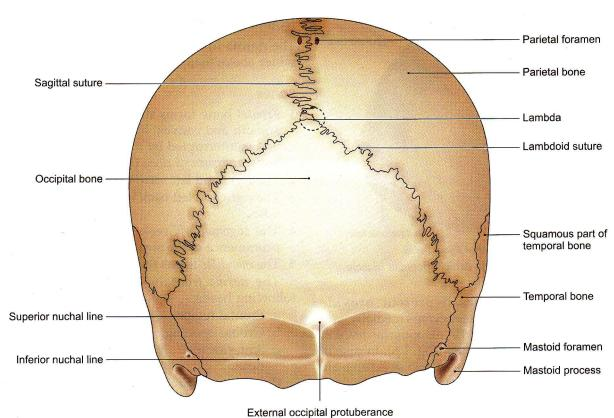

Fig. 1.5: Norma occipitalis

- 4 The *highest nuchal lines* are not always present. They are curved bony ridges situated about 1 cm above the superior nuchal lines. They begin from the upper part of the external occipital protuberance and are more arched than the superior nuchal lines.
- 5 The *occipital point* is a median point a little above the inion. It is the point farthest from the glabella.
- 6 The mastoid (Greek breast) foramen is located on the mastoid part of the temporal bone at or near the occipitomastoid suture. Internally, it opens at the sigmoid sulcus. The mastoid foramen transmits an emissary vein (Table 1.1) and the meningeal branch of the occipital artery.
- 7 The interparietal bone (inca bone) is occasionally present. It is a large triangular bone located at the

apex of the squamous occipital. This is not a sutural or accessory bone but represents the membranous part of the occipital bone which has failed to fuse with the rest of the bone.

## **Attachments**

- 1 The upper part of the external occipital protuberance gives origin to the trapezius, and the lower part gives attachment to the upper end of the ligamentum nuchae (Fig. 1.14).
- 2 The medial one-third of the superior nuchal line gives origin to the trapezius, and the lateral part provides insertion to the sternocleidomastoid above and to the splenius capitis below.

Table 1.1: The emissary veins of the skull				
Name	Foramen of skull	Veins outside skull	Venous sinus	
1. Parietal emissary vein	Parietal foramen	Veins of scalp	Superior sagittal	
2. Mastoid emissary vein	Mastoid foramen	Veins of scalp	Sigmoid sinus	
3. Emissary vein	Hypoglossal canal	Internal jugular vein	Sigmoid sinus	
4. Condylar emissary vein	Posterior condylar foramen	Suboccipital venous plexus	Sigmoid sinus	
5. 2-3 emissary veins	Foramen lacerum	Pharyngeal venous plexus	Cavernous sinus	
6. Emissary vein	Foramen ovale	Pterygoid venous plexus	Cavernous sinus	
7. Emissary vein	Foramen caecum	Veins of roof of nose	Superior sagittal	



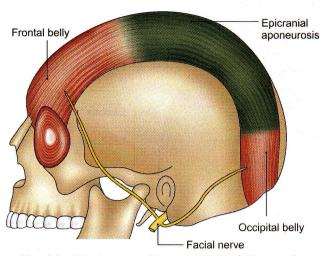

Fig. 1.6: Attachments of the occipitofrontalis muscle

3 The highest nuchal lines if present provide attachment to the *epicranial aponeurosis* medially, and give origin to the *occipitalis* or *occipital belly of occipitofrontalis* muscle laterally (Fig. 1.6). In case of absence of highest nuchal lines, these structures are attached to superior nuchal lines.

# **NORMA FRONTALIS**

The norma frontalis is roughly oval in outline, being wider above than below.

#### **Bones**

- 1 *Frontal* bone forms the forehead. Its upper part is smooth and convex, but the lower part is irregular and is interrupted by the orbits and by the anterior bony aperture of nose (Fig. 1.7).
- 2 The right and left *maxillae* form the upper jaw.
- **3** The right and left *nasal* bones form the bridge of the nose.
- 4 The *zygomatic* (Greek *yoke*) bones form the bony prominence of the superolateral part of the cheeks.
- 5 The *mandible* forms the lower jaw.

  The *norma frontalis* will be studied under the following heads:
  - a. Frontal region.
  - b. Orbital opening.
  - c. Anterior piriform-shaped bony aperture of the nose.
  - d. Lower part of the face.

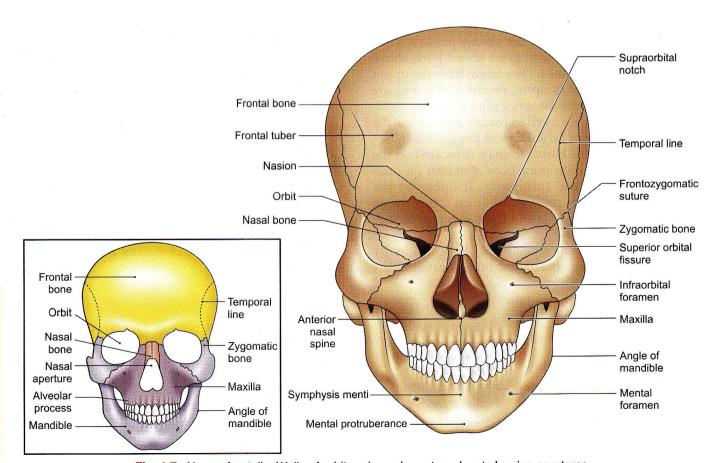

Fig. 1.7: Norma frontalis: Walls of orbit and nasal aperture. Inset showing apertures





# **Frontal Region**

The frontal region presents the following features:

- 1 The *superciliary arch* is a rounded, curved elevation situated just above the medial part of each orbit. It overlies the frontal sinus and is better marked in males than in females.
- **2** *The glabella* is a median elevation connecting the two superciliary arches. Below the glabella, the skull recedes to frontonasal suture at root of the nose.
- 3 The *nasion* is a median point at the root of the nose where the internasal suture meets with the frontonasal suture.
- 4 The *frontal tuber* or *eminence* is a low rounded elevation above the superciliary arch, one on each side. It is more prominent in females and in children.

# **Orbital Openings**

Each orbital (Latin *circle*) opening is quadrangular in shape and is bounded by the following four margins.

- 1 The *supraorbital margin* is formed by the frontal bone. At the junction of its lateral two-thirds and its medial one-third, it presents the supraorbital notch or foramen (Fig. 1.7).
- 2 The *infraorbital margin* is formed by the zygomatic bone laterally, and maxilla medially.
- 3 The *medial orbital margin* is ill-defined. It is formed by the frontal bone above, and by the lacrimal crest of the frontal process of the maxilla below.
- 4 The *lateral orbital margin* is formed mostly by the frontal process of zygomatic bone but is completed above by the zygomatic process of frontal bone. *Frontozygomatic suture* lies at their union.

# Anterior Bony Aperture of the Nose

The anterior bony aperture is pear-shaped, being wide below and narrow above.

#### **Boundaries**

*Above:* By the lower border of the nasal bones.

*Below*: By the nasal notch of the body of maxilla on each side.

## **Features**

Note the following:

- 1 Articulations of the nasal bone:
  - a. *Anteriorly*, with the opposite bone at the internasal
  - b. *Posteriorly*, with the frontal process of the maxilla.
  - c. *Superiorly*, with the frontal bone at the frontonasal suture.
  - d. *Inferiorly*, the upper nasal cartilage is attached to it.

- 2 The *anterior nasal spine* is a sharp projection in the median plane in the lower boundary of the piriform aperture (Fig. 1.7).
- 3 Rhinion is the lowermost point of the internasal suture.

# **CLINICAL ANATOMY**

The nasal bone is one of the most commonly fractured bones of the face. Mandible and parietal eminence are the next bones to be fractured (Fig. 1.8).

#### Lower Part of the Face

#### Maxilla

Maxilla contributes a large share in the formation of the facial skeleton. The anterior surface of the body of the maxilla presents:

- a. The nasal notch medially;
- b. The anterior nasal spine;
- c. The *infraorbital foramen*, 1 cm below the infraorbital margin;
- d. The incisive fossa above the incisor teeth, and
- e. The canine fossa lateral to the canine eminence.

In addition, three out of four processes of the maxilla are also seen in this norma.

- a. The *frontal process of the maxilla* is directed upwards. It articulates anteriorly with the nasal bone, posteriorly with the lacrimal bone, and superiorly with the frontal bone (Fig. 1.7).
- b. The *zygomatic process of the maxilla* is short but stout and articulates with the zygomatic bone.
- c. The *alveolar process of the maxilla* bears sockets for the upper teeth.

# Zygomatic Bone (malar bone)

Zygomatic bone forms the prominence of the cheek. The *zygomaticofacial foramen* is seen on its surface.

# Mandible (lower jaw bone)

Mandible (Latin to chew) forms the lower jaw.

The *upper border* or *alveolar arch* lodges the lower teeth.

The *lower border* or *base* is rounded.

The middle point of the base is called the *mental point* or *gnathion*.

The point on the angle of mandible is called gonion.

The *anterior surface* of the body of the mandible presents:

- a. The *symphysis menti*, the *mental protuberance* and the *mental tubercles* anteriorly (Fig. 1.7).
- b. The *mental foramen* below the interval between the two premolar teeth, transmitting the *mental nerve* and vessels.





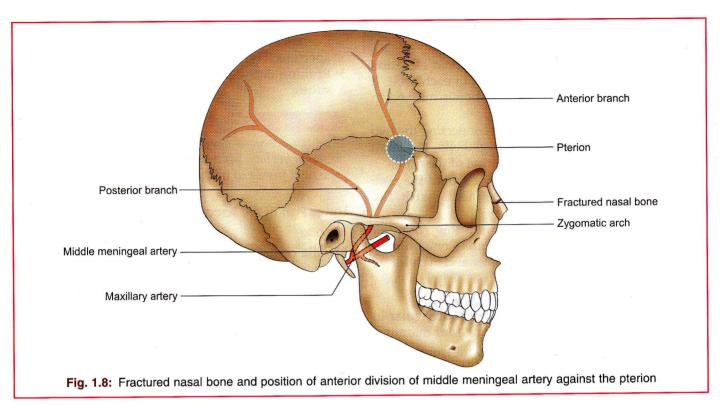

c. The *oblique line* which runs upwards and backwards from the mental tubercle to the anterior border of the ramus (Latin *branch*) of the mandible.

# Sutures of the Norma Frontalis

- Internasal (Fig. 1.7)
- Frontonasal
- Nasomaxillary
- Lacrimomaxillary
- Frontomaxillary
- Intermaxillary
- Zygomaticomaxillary
- Zygomaticofrontal.

## **Attachments**

- 1 The medial part of the superciliary arch gives origin to the *corrugator supercilii* muscle.
- **2** The *procerus* muscle arises from the nasal bone near the median plane (*see* Fig. 2.9).
- 3 The orbital part of the *orbicularis oculi* arises from the frontal process of the maxilla and from the nasal part of the frontal bone (*see* Fig. 2.9).
- 4 The *medial palpebral ligament* is attached to the frontal process of the maxilla between the frontal and maxillary origins of the orbicularis oculi.
- 5 The *levator labii superioris alaeque nasi* arises from the frontal process of the maxilla in front of the orbicularis oculi (*see* Fig. 2.9).

- 6 The *levator labii superioris* arises from the maxilla between the infraorbital margin and the infraorbital foramen (*see* Fig. 2.9).
- 7 The levator anguli oris arises from the canine fossa.
- 8 The *nasalis* and the *depressor septi* arise from the surface of the maxilla bordering the nasal notch.
- 9 The *incisivus* muscle arises from an area just below the depressor septi. It forms part of orbicularis oris.
- 10 The zygomaticus major and minor arise from the surface of the zygomatic bone (see Fig. 2.9). The zygomaticus minor muscle arises below the zygomaticofacial foramen. The zygomaticus major arises lateral to the minor muscle (see Fig. 2.9).
- 11 Buccinator arises from maxilla and mandible opposite molar teeth and from *pterygomandibular* raphe (see Fig. 2.10). It also forms part of orbicularis oris.

# Structures Passing through Foramina

- 1 The supraorbital notch or foramen transmits the supraorbital nerves and vessels (see Fig. 2.5).
- **2** The *external nasal nerve* emerges between the nasal bone and upper nasal cartilage (*see* Fig. 2.22).
- 3 The *infraorbital foramen* transmits the *infraorbital nerve* and vessels (see Fig. 2.22).
- **4** The *zygomaticofacial foramen* transmits the nerve of the same name, a branch of *maxillary nerve*.
- 5 The *mental foramen* on the mandible transmits the mental nerve and vessels (*see* Fig. 2.22).





# **NORMA LATERALIS**

## **Bones**

- 1 Frontal
- 2 Parietal (Fig. 1.9a)
- 3 Occipital
- 4 Temporal
- 5 Sphenoid
- 6 Zygomatic
- 7 Mandible
- 8 Maxilla
- 9 Nasal

# **Features**

# **Temporal Lines**

The *temporal lines* have been studied in the norma verticalis. The inferior temporal line, in its posterior

part, turns downwards and forwards and becomes continuous with the *supramastoid crest* on the squamous temporal bone near its junction with the mastoid temporal. This crest is continuous anteriorly with the posterior root of the zygomatic arch (Fig. 1.9b).

# **Zygomatic Arch or Zygoma**

The *zygomatic arch* is a horizontal bar on the side of the head, in front of the ear, a little above the tragus. It is formed by the temporal process of the zygomatic bone in anterior one-third and the zygomatic process of the temporal bone in posterior two-thirds. The *zygomatico-temporal suture* crosses the arch obliquely downwards and backwards.

Above the zygomatic arch is temporal fossa, which is filled by temporalis muscle. Attached to lower margin



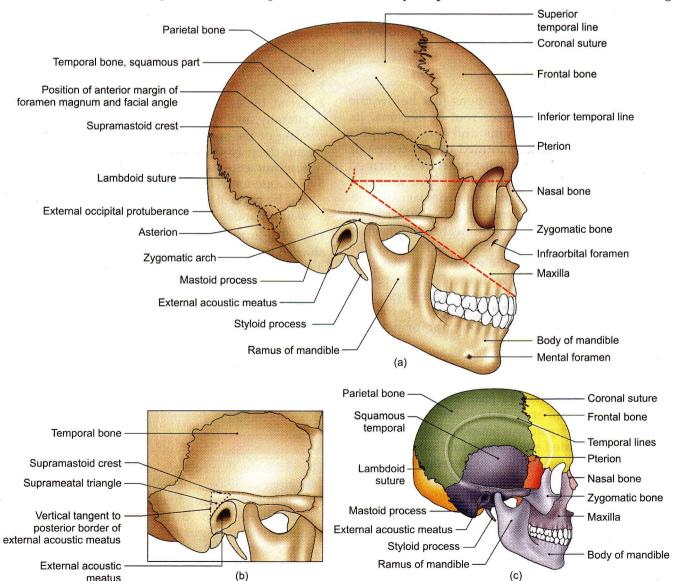

Figs 1.9a to c: (a) Norma lateralis with facial angle, (b) bones forming norma lateralis, and (c) tympanic plate forming margins of external acoustic meatus



of zygomatic arch is masseter muscle; contraction of both temporalis and masseter may be felt by clenching the teeth.

The arch is separated from the side of the skull by a gap which is deeper in front than behind. Its lateral surface is subcutaneous. The anterior end of the upper border is called the *jugal point*. The posterior end of the zygomatic arch is attached to the squamous temporal bone by anterior and posterior roots. The articular tubercle of the root of the zygoma lies on its lower border, at the junction of the anterior and posterior roots. The anterior root passes medially in front of the articular fossa. The posterior root passes backwards along the lateral margin of the mandibular or articular fossa, then above the external acoustic meatus to become continuous with the supramastoid crest. Two projections are visible in relation to these roots. One is articular tubercle at its lower border. Another tubercle is visible just behind the mandibular or articular fossa and is known as postglenoid tubercle.

# **External Acoustic Meatus**

The external acoustic meatus opens just below the posterior part of the posterior root of zygoma. Its anterior and inferior margins and the lower part of the posterior margin are formed by the tympanic plate, and the posterosuperior margin is formed by the squamous temporal bone. The margins are roughened for the attachment of auricular cartilage.

The suprameatal triangle (trianlge of Macewen) is a small depression posterosuperior to the meatus. It is bounded above by the supramastoid crest, in front by the posterosuperior margin of the external meatus, and behind by a vertical tangent to the posterior margin of the meatus. The suprameatal spine may be present on the anteroinferior margin of the triangle. The triangle forms the lateral wall of the tympanic or mastoid antrum (Fig. 1.9c).

# Mastoid Part of the Temporal Bone

The mastoid part of the temporal bone lies just behind the external acoustic meatus. It is continuous anterosuperiorly with the squamous temporal bone (Fig. 1.9c). A partially obliterated squamomastoid suture may be visible in front of and parallel to the roughened area for muscular insertion.

The mastoid temporal bone articulates posterosuperiorly with the posteroinferior part of the parietal bone at the horizontal *parietomastoid suture*, and posteriorly with the squamous occipital bone at the *occipitomastoid suture*. These two sutures meet at the lateral end of the lambdoid suture. The *asterion* is the point where the parietomastoid, occipitomastoid and lambdoid sutures meet. In infants, the asterion is the site of the *posterolateral* or *mastoid fontanelle*, which closes (Fig. 1.3) by 12 months.

The *mastoid process* is a breast like projection from the lower part of the mastoid temporal bone, postero-inferior to the external acoustic meatus. It appears during the second year of life. The *tympanomastoid fissure* is placed on the anterior aspect of the base of the mastoid process. The *mastoid foramen* lies at or near the occipitomastoid suture (Fig. 1.5).

# Styloid Process

The *styloid* (Latin *pen*) *process* is a needle-like thin, long projection from the norma basalis situated anteromedial to the mastoid process. It is directed downwards, forwards and slightly medially. Its base is partly ensheathed by the tympanic plate. The apex or tip is usually hidden from view by the posterior border of the ramus of the mandible.

# **Temporal Fossa**

# **Boundaries**

- 1 Above, by the superior temporal line.
- 2 *Below,* by the upper border of the zygomatic arch laterally, and by the infratemporal crest of the greater wing of the sphenoid bone medially. Through the gap deep to the zygomatic arch, temporal fossa communicates with the infratemporal fossa.
- 3 The *anterior wall* is formed by the zygomatic bone and by parts of the frontal and sphenoid bones. This wall separates the fossa from the orbit.

Floor: The anterior part of the floor is crossed by an H-shaped suture where four bones, frontal, parietal, greater wing of sphenoid and temporal adjoin each other. This area is termed the *pterion*. It lies 4 cm above the midpoint of the zygomatic arch and 2.5 cm behind the frontozygomatic suture. Deep to the pterion lie the middle meningeal vein, the anterior division of the middle meningeal artery, and the stem of the lateral sulcus of brain (Sylvian point) (Fig. 1.8).

On the temporal surface of the zygomatic bone forming the anterior wall of the fossa there is the zygomaticotemporal foramen.

# **CLINICAL ANATOMY**

Pterion is the thin part of skull. In roadside accidents, the anterior division of middle meningeal artery may be ruptured, leading to clot formation between the skull bone and dura mater or extradural haemorrhage (Fig. 1.8). The clot compresses the motor area of brain, leading to paralysis of the opposite side. The clot must be sucked out at the earliest by trephining (Fig. 1.10). The head must be protected by a helmet.





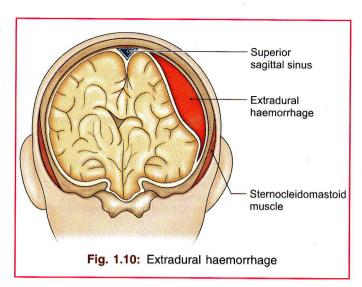

# Infratemporal Fossa

Boundaries and the contents are described in Chapter 6.

# Pterygopalatine Fossa

Pterygopalatine fossa is described in Chapter 15.

# Attachments

- 1 The *temporal fascia* is attached to the superior temporal line and to the area between the two temporal lines. Inferiorly, it is attached to the outer and inner lips of the upper border of the zygomatic arch.
- 2 The *temporalis muscle* arises from the whole of the temporal fossa, except the part formed by the zygomatic bone (Fig. 1.14). Beneath the muscle there lie the *deep temporal vessels* and *nerves*. The *middle temporal vessels* produce vascular markings on the temporal bone just above the external acoustic meatus.
- 3 The medial surface and lower border of the zygomatic arch give origin to the *masseter*.
- 4 The *lateral ligament* of the *temporomandibular joint* is attached to the tubercle of the root of the zygoma (*see* Chapter 6).
- 5 The sternocleidomastoid, splenius capitis and longissimus capitis are inserted in that order from before backwards on the posterior part of the lateral surface of the mastoid process (Fig. 1.14). Posterior belly of digastric arises from mastoid notch. The groove obliquely placed is due to occipital artery (see Fig. 7.1).
- **6** The *gap* between the zygomatic arch and the side of the skull transmits:
  - a. Tendon of the temporalis muscle.
  - b. Deep temporal vessels.
  - c. Deep temporal nerves.

# Structures Passing through Foramina

- 1 The *tympanomastoid fissure* on the anterior aspect of the base of the mastoid process transmits the *auricular branch* of *vagus nerve*.
- **2** The mastoid foramen transmits:
  - a. An *emissary vein* connecting the *sigmoid sinus* with the *posterior auricular vein*.
  - b. A meningeal branch of the occipital artery (Table 1.1).
- 3 The *zygomaticotemporal foramen* transmits the nerve of the same name and a minute artery (*see* Fig. 2.22).

# **NORMA BASALIS**

For convenience of study, the norma basalis is divided arbitrarily into anterior, middle and posterior parts. The *anterior part* is formed by the hard palate and the alveolar arches. The *middle and posterior parts* are separated by an imaginary transverse line passing through the anterior margin of the foramen magnum (Figs 1.11a and b).

# **Anterior Part of Norma Basalis**

# Alveolar Arch

Alveolar arch bears sockets for the roots of the upper teeth.

# Hard Palate

- 1 Formation:
  - a. Anterior two-thirds, by the palatine processes of the maxilla bones.
  - b. Posterior one-third by the horizontal plates of the palatine bones.
- **2** *Sutures:* The palate is crossed by a cruciform suture made up of intermaxillary, interpalatine and palatomaxillary sutures.
- 3 Dome:
  - a. It is arched in all directions.
  - b. Shows pits for the palatine glands.
- 4 The *incisive fossa* is a deep fossa situated anteriorly in the median plane (Fig. 1.12).
  - Two *incisive* canals, right and left, pierce the walls of the incisive fossa, usually one on each side, but occasionally in the median plane, the left being anterior and the right, posterior.
- The *greater palatine foramen*, one on each side, is situated just behind the lateral part of the palatomaxillary suture. A groove leads from the foramen towards the incisive fossa.
- 6 The *lesser palatine foramina*, two or three in number on each side, lie behind the greater palatine foramen, and perforate the pyramidal process of the palatine bone (*see* Fig. 15.14).





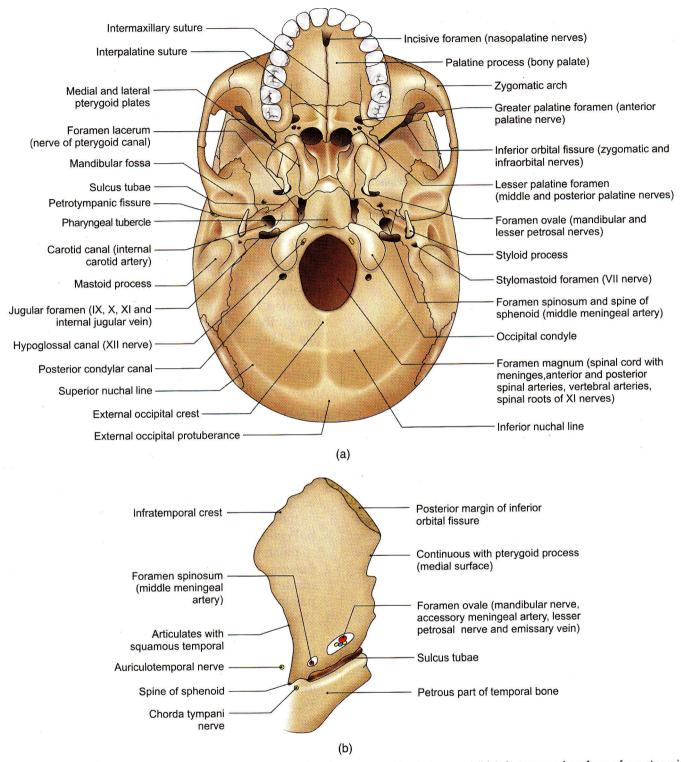

Figs 1.11a and b: (a) Norma basalis showing passage of main nerves and arteries, and (b) infratemporal surface of greater wing of sphenoid seen from below

- 7 The *posterior border* of the hard palate is free and presents the *posterior nasal spine* in the median plane.
- 8 The *palatine crest* is a curved ridge near the posterior border. It begins behind the greater palatine foramen and runs medially (Fig. 1.12).

## Middle Part of Norma Basalis

The middle part extends from the posterior border of the hard palate to the arbitrary transverse line passing through the anterior margin of the foramen magnum.



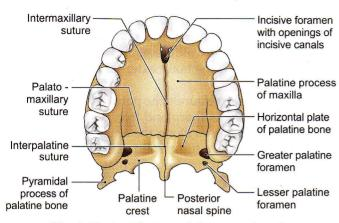

Fig. 1.12: Anterior part of the norma basalis

## **Median Area**

- 1 The median area shows:
  - a. The posterior border of the vomer.
  - b. A *broad bar of bone* formed by fusion of the posterior part of the body of sphenoid and the basilar part of occipital bone (Fig. 1.13).
- 2 The vomer separates the two posterior nasal apertures. Its inferior border articulates with the bony palate. The superior border splits into two *alae* and articulates with the *rostrum* of the *sphenoid bone* (Fig. 1.13).
- 3 The palatinovaginal canal. The inferior surface of the vaginal process of the medial pterygoid plate is marked by an anteroposterior groove which is converted into the palatinovaginal canal by the upper surface of the sphenoidal process of the palatine bone. The canal opens anteriorly into the posterior wall of the pterygopalatine fossa (see Fig. 15.14).
- 4 The *vomerovaginal canal*. The lateral border of each ala of the vomer comes into relationship with the vaginal process of the medial pterygoid plate, and may overlap it from above to enclose the vomerovaginal canal (Fig. 1.13).

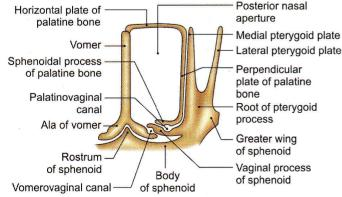

Fig. 1.13: Posterior view of a coronal section through the posterior nasal aperture showing the formation of the palatinovaginal and vomerovaginal canals

5 The broad bar of the bone is marked in the median plane by the *pharyngeal tubercle*, a little in front of the foramen magnum (Fig. 1.11a).

# Lateral Area

- 1 The lateral area shows two parts of the sphenoid bone—pterygoid process and greater wing. Also seen are three parts of the temporal bone, i.e. petrous temporal, tympanic plate and squamous temporal.
- 2 The *pterygoid process* projects downwards from the junction of greater wing and the body of sphenoid behind the third molar tooth.

Inferiorly, it divides into the *medial and lateral pterygoid plates* which are fused together anteriorly, but are separated posteriorly by the V-shaped *pterygoid fossa.* 

The fused anterior borders of the two plates articulate medially with the perpendicular plate of the palatine bone, and are separated laterally from the posterior surface of the body of the maxilla by the pterygomaxillary fissure.

The *medial pterygoid plate* is directed backwards. It has medial and lateral surfaces and a free posterior border.

The upper end of this border divides to enclose a triangular depression called the *scaphoid fossa*. The lower end of the posterior border is prolonged downwards and laterally to form the *pterygoid hamulus*.

The *lateral pterygoid plate* is directed backwards and laterally. It has medial and lateral surfaces and a free posterior border. The lateral surface forms the medial wall of the infratemporal fossa. The lateral and medial surfaces give origin to muscles.

The posterior border sometimes has a projection at its middle called the pterygospinous process which projects towards the spine of the sphenoid.

- 3 The infratemporal surface of the greater wing of the sphenoid is pentagonal:
  - a. Its *anterior margin* forms the posterior border of the inferior orbital fissure (Fig. 1.11b).
  - b. Its anterolateral margin forms the infratemporal
  - c. Its *posterolateral margin* articulates with the squamous temporal.
  - d. Its *posteromedial margin* articulates with petrous temporal.
  - e. *Anteromedially*, it is continuous with the pterygoid process and with the body of the sphenoid bone. The posteriormost point between the posterolateral and posteromedial margins projects downwards to form the *spine* of the sphenoid.

Along the posteromedial margin, the surface is pierced by the following foramina:



- a. The *foramen ovale* is large and oval in shape. It is situated posterolateral to the upper end of the posterior border of lateral pterygoid plate (Fig. 1.11b).
- b. The *foramen spinosum* is small and circular in shape. It is situated posterolateral to the foramen ovale, and is limited posterolaterally by the spine of sphenoid (Fig. 1.11).
- c. Sometimes there is the *emissary sphenoidal foramen or foramen of Vesalius*. It is situated between the foramen ovale and the scaphoid fossa. Internally, it opens between the foramen ovale and the foramen rotundum.
- d. At times there is a *canaliculus innominatus* situated between the foramen ovale and the foramen spinosum.

The *spine* of the sphenoid may be sharply pointed or blunt (Fig. 1.11b).

The *sulcus tubae* is the groove between the posteromedial margin of the greater wing of the sphenoid and the petrous temporal bone. It lodges the *cartilaginous part of the auditory tube*. Posteriorly, the groove leads to the bony part of the auditory tube which lies within the petrous temporal bone (Fig. 1.11a).

4 The inferior surface of the petrous (Greek *rock*) part of the temporal bone is triangular in shape with its apex directed forwards and medially.

It lies between the greater wing of the sphenoid and the basiocciput. Its *apex* is perforated by the upper end of the carotid canal, and is separated from the sphenoid by the foramen lacerum. The *inferior surface* is perforated by the lower end of the *carotid canal* posteriorly.

The *carotid canal* runs forwards and medially within the petrous temporal bone.

The foramen lacerum is a short, wide canal, 1 cm long. Its lower end is bounded posterolaterally by the apex of the petrous temporal, medially by the basiocciput and the body of the sphenoid, and anteriorly by the root of the pterygoid process and the greater wing of the sphenoid bone.

A part of the petrous temporal bone, called the *tegmen tympani*, is present in the middle cranial fossa. It has a down turned edge which is seen in the *squamotympanic fissure* and divides it into the posterior *petrotympanic* and anterior *petrosquamous* fissures (Fig. 1.11a).

5 The tympanic part of the temporal bone also called as the tympanic plate is a triangular curved plate which lies in the angle between the petrous and squamous parts.

Its apex is directed medially and lies close to the spine of the sphenoid.

The base or lateral border is curved, free and roughened.

Its *anterior surface* forms the posterior wall of the mandibular fossa. The *posterior surface* is concave and forms the anterior wall, floor, and lower part of the posterior wall of the bony external acoustic meatus (Fig. 1.9c).

Its *upper border* bounds the petrotympanic fissure. The *lower border* is sharp and free.

*Medially:* It passes along the anterolateral margin of the lower end of the carotid canal.

Laterally: It forms the anterolateral part of the sheath of the styloid process.

*Internally*: The tympanic plate is fused to the petrous temporal bone.

- **6** *The squamous part of the temporal bone* forms:
  - a. The anterior part of the mandibular articular fossa which articulates with the head of the mandible to form the temporomandibular joint.
  - b. The articular tubercle which is continuous with the anterior root of the zygoma.
  - c. A small posterolateral part of the roof of the infratemporal fossa.

# Posterior Part of Norma Basalis

## Median Area

The median area shows from before backwards:

- a. The foramen magnum.
- b. The external occipital crest.
- c. The external occipital protuberance.
- d. Nuchal lines
- a. The *foramen magnum* (Latin *great*) is the largest foramen of the skull. It opens upwards into the posterior cranial fossa, and downwards into the vertebral canal. It is oval in shape, being wider behind than in front where it is overlapped on each side by the occipital condyles (Fig. 1.14).
- b. The *external occipital crest* begins at the posterior margin of the foramen magnum and ends posteriorly and above at the external occipital protuberance.
- c. The *external occipital protuberance* is a projection located at the posterior end of the crest. It is easily felt in the living, in the midline, at the point where the back of the neck becomes continuous with the scalp (Fig. 1.5).
- d. Nuchal lines: The superior nuchal lines begin at the external occipital protuberance and the inferior nuchal lines at the middle of the crest. Both of them curve laterally and backwards and then laterally and forwards.

Highest nuchal line is faded and seen above superior nuchal line (occasionally).

# Lateral Area

The lateral area shows:

- The condylar part of the occipital bone.
- The squamous part of the occipital bone.



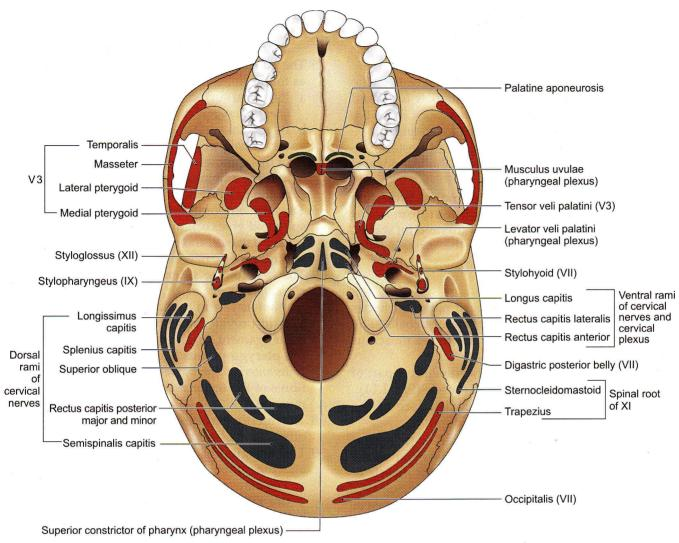

Fig. 1.14: Muscles attached to the base of skull with their nerve supply

- The jugular foramen between the occipital and petrous temporal bones.
- The styloid process of the temporal bone.
- The mastoid part of the temporal bone.
  - a. The *condylar or lateral part of the occipital bone* presents the following.
    - i. The *occipital condyles* are oval in shape and are situated on each side of the anterior part of the foramen magnum. Their long axis is directed forwards and medially. They articulate with the superior articular facets of the atlas vertebra to form the atlanto-occipital joints (Fig. 1.11).
    - ii. The *hypoglossal* or *anterior condylar canal* pierces the bone anterosuperior to the occipital condyle, and is directed laterally and slightly forwards.
    - iii. The *condylar* or *posterior condylar canal* is occasionally present in the floor of a condylar

- fossa present behind the occipital condyle. Superiorly, it opens into the sigmoid sulcus.
- iv. The *jugular process of the occipital bone* lies lateral to the occipital condyle and forms the posterior boundary of jugular foramen (Fig. 1.11).
- b. Squamous part of occipital bone is marked by the superior and inferior nuchal lines mentioned above (Fig. 1.5).
- c. The *jugular foramen* is large and elongated, with its long axis directed forwards and medially. It is placed at the posterior end of the petro-occipital suture (Fig. 1.11a).

At the posterior end of the foramen, its anterior wall (petrous temporal) is hollowed out to form the *jugular fossa* which lodges the superior bulb of the internal jugular vein. The fossa is larger on the right side than on the left.

The lateral wall of the jugular fossa is pierced by a minute canal, the *mastoid canaliculus*.



Near the medial end of the jugular foramen, there is the *jugular notch*. At the apex of the notch, there is an opening that leads into the *cochlear canaliculus*.

The *tympanic canaliculus* opens on or near the thin edge of bone between the jugular fossa and the lower end of the carotid canal.

- d. *Styloid process* will be described in Chapter 8. The *stylomastoid foramen* is situated posterior to the root of the styloid process, at the anterior end of the mastoid notch.
- e. The *mastoid process* is a large conical projection located posterolateral to the stylomastoid foramen. It is directed downwards and for wards. It forms the lateral wall of the *mastoid notch* (Fig. 1.5).

# Attachments on exterior of skull

- 1 The posterior border of the hard palate provides attachment to the palatine aponeurosis. The posterior nasal spine gives origin to the musculus uvulae (Fig. 1.14).
- 2 The palatine crest provides attachment to a part of the tendon of *tensor veli palatini* muscle (Fig. 1.14).
- 3 The attachments on the inferior surface of the basiocciput are as follows:
  - a. The *pharyngeal tubercle* gives attachment to the raphe which provides insertion to the upper fibres of the *superior constrictor* muscle of the pharynx (Fig. 1. 14).
  - b. The area in front of the tubercle forms the roof of the *nasopharynx* and supports the *pharyngeal tonsil*.
  - c. The *longus capitis* is inserted lateral to the pharyngeal tubercle (Fig. 1.14).
  - d. The *rectus capitis anterior* is inserted a little posterior and medial to the hypoglossal canal (Fig. 1.14).
- 4 The attachments on the medial pterygoid plate are as follows:
  - a. The *pharyngobasilar fascia* is attached below to the processus tuberis.

Processus tuberis is a triangular projection which is present at the middle of the posterior border of medial pterygoid plate. It supports the medial end of cartilaginous part of auditory tube.

- b. The lower part of the posterior border, and the pterygoid hamulus, give origin to the *superior constrictor* of the pharynx.
- c. The upper part of the posterior border is notched by the *auditory* tube.
- d. The *pterygomandibular raphe* is attached to the tip of the *pterygoid hamulus* at one end and to the mandible behind 3rd molar tooth at the other end.

- e. The pterygospinous process which is present at the middle of medial pterygoid plate gives attachment to the ligament of same name.
- 5 The attachments on the lateral pterygoid plate are as follows:
  - a. Its lateral surface gives origin to the *lower head* of *lateral pterygoid muscle* (Fig. 1.14).
  - b. Its medial surface gives origin to the *deep head of the medial pterygoid*. The small, superficial head of this muscle arises from the *maxillary tuberosity* and the adjoining part of the pyramidal process of the palatine bone (Fig. 1.14).
- 6 The infratemporal surface of the greater wing of the sphenoid gives origin to the *upper head* of the *lateral pterygoid muscle*, and is crossed by the deep temporal and masseteric nerves.
- 7 The spine of the sphenoid is related laterally to the auriculotemporal nerve, and medially to the chorda tympani nerve and auditory tube.

Its *tip* provides attachment to the (i) sphenomandibular ligament, (ii) anterior ligament of malleus, and (iii) pterygospinous ligament.

Its anterior aspect gives origin to the most posterior fibres of the *tensor veli palatini* and tensor tympani muscles.

- 8 The inferior surface of petrous temporal bone gives origin to the *levator veli palatini* (Fig. 1.14).
- 9 The margins of the foramen magnum provide attachment to:
  - a. The anterior atlanto-occipital membrane anteriorly (see Fig. 9.11).
  - b. The *posterior atlanto-occipital membrane* posteriorly.
  - c. The *alar ligaments* on the roughened medial surface of each occipital condyle (*see* Fig. 9.12).
- **10** The *ligamentum nuchae* is attached to the external occipital protuberance and crest.
- 11 The rectus capitis lateralis is inserted into the inferior surface of the jugular process of the occipital bone (Fig. 1.14).
- **12** The following are attached to the squamous part of the occipital bone (Fig. 1.14).

The area between the superior and inferior nuchal lines provides insertion medially to the *semispinalis* capitis, and laterally to the *superior oblique* muscle.

The area below the inferior nuchal line provides insertion medially to the *rectus capitis posterior minor*, and laterally to the *rectus capitis posterior major* (Fig. 1.14).

13 The mastoid notch gives origin to the posterior belly of digastric muscle (Fig. 1.14).

# Structures Passing through Foramina

- 1 Each *incisive foramen* transmits:
  - a. The terminal parts of the *greater palatine vessels* from the palate to the nose.

- - b. The terminal part of the nasopalatine nerve from the nose to the palate (Fig. 1.11a).
- 2 The greater palatine foramen transmits:
  - a. The greater palatine vessels.
  - b. The anterior palatine nerve, both of which run forwards in the groove that passes forwards from the foramen (see Fig. 15.14).
- 3 The lesser palatine foramina transmit the middle and posterior palatine nerves.
- 4 The palatinovaginal canal transmits:
  - a. A pharyngeal branch from the pterygopalatine ganglion (see Fig. 15.14).
  - b. A small *pharyngeal branch* of the *maxillary artery*.
- 5 The vomerovaginal canal (if patent) transmits branches of the pharyngeal branch from pterygopalatine ganglion and vessels.
- 6 The foramen ovale transmits (mnemonic—MALE)
  - a. The mandibular nerve (Fig. 1.11)
  - b. The accessory meningeal artery.
  - c. The lesser petrosal nerve
  - d. An emissary vein connecting the cavernous sinus with the pterygoid plexus of veins.
  - e. Anterior trunk of middle meningeal vein (occasionally).
- 7 The foramen spinosum transmits the middle meningeal artery (Fig. 1.11a) the meningeal branch of the mandibular nerve or nervus spinosus, and the posterior trunk of the middle meningeal vein.
- 8 The emissary sphenoidal foramen (foramen of Vesalius) transmits an emissary vein connecting the cavernous sinus with the pterygoid plexus of veins.
- 9 When present the canaliculus innominatus transmits the lesser petrosal nerve, (in place of foramen ovale).
- **10** The carotid canal transmits the internal carotid artery, and the venous and sympathetic plexuses around the artery (Fig. 1.11a).

- 11 The structures passing through the *foramen lacerum*: During life the lower part of the foramen is filled with cartilage, and no significant structure passes through the whole length of the canal, except for the meningeal branch of the ascending pharyngeal artery and an emissary vein from the cavernous sinus.
  - However, the upper part of the foramen is traversed by the internal carotid artery with venous and sympathetic plexuses around it. In the anterior part of the foramen, the greater petrosal nerve unites with the deep petrosal nerve to form the nerve of the pterygoid canal (Vidian's nerve) which leaves the foramen by entering the pterygoid canal in the anterior wall of the foramen lacerum (Fig. 1.15).
- 12 The medial end of the *petrotympanic fissure* transmits the chorda tympani nerve, anterior ligament of malleus and the anterior tympanic artery (Fig. 1.11a).
- 13 The foramen magnum (Fig. 1.16) transmits the following

Through the narrow anterior part

- a. Apical ligament of dens.
- b. Vertical band of cruciate ligament.
- c. Membrana tectoria.

Through wider posterior part

- a. Lowest part of medulla oblongata.
- b Three meninges.

Through the subarachnoid space pass:

- a. Spinal accessory nerves.
- b. Vertebral arteries.
- c. Sympathetic plexus around the vertebral arteries.
- d. Posterior spinal arteries.
- e. Anterior spinal artery.

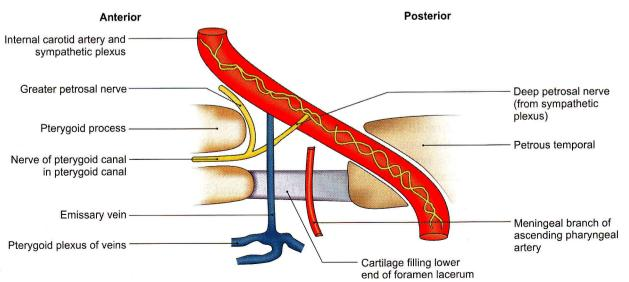

Fig. 1.15: Structures related to the foramen lacerum



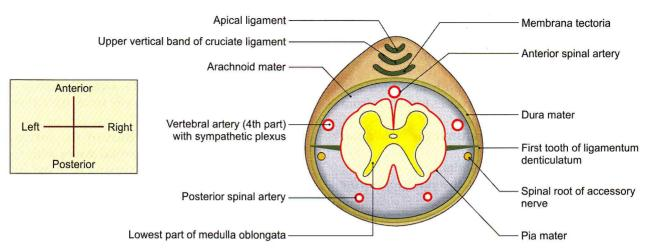

Fig. 1.16: Structures passing through foramen magnum

- 14 The *hypoglossal* or *anterior condylar* canal transmits the *hypoglossal nerve*, the *meningeal branch* of the hypoglossal nerve (these are the sensory fibres of cervical first spinal nerve supplying the duramater of posterior cranial fossa) the *meningeal branch* of the ascending pharyngeal artery, and an *emissary vein* connecting the sigmoid sinus with the internal jugular vein (Table 1.1).
- 15 The *posterior condylar canal* transmits an emissary vein connecting the sigmoid sinus with suboccipital venous plexus (Table 1.1).
- **16** The *jugular foramen* transmits the following structures:
  - i. Through the anterior part:
    - (a) Inferior petrosal sinus.
    - (b) Meningeal branch of the ascending pharyngeal artery.
  - ii. *Through the middle part*: IX, X and XI cranial nerves.
  - iii. Through the posterior part:
    - a. Internal jugular vein (Fig. 1.11a).
    - b. Meningeal branch of the occipital artery.

The glossopharyngeal notch near the medial end of the jugular foramen lodges the inferior ganglion of the glossopharyngeal nerve.

- 17 The mastoid canaliculus (Arnold's canal) in the lateral wall of the jugular fossa transmits the auricular branch of the vagus (Arnold's nerve). The nerve passes laterally through the bone, crosses the facial canal, and emerges at the tympanomastoid fissure. The nerve is extracranial at birth, but becomes surrounded by bone as the tympanic plate and mastoid process develop (also called Alderman's nerve).
- 18 The *tympanic canaliculus* on the thin edge of partition between the jugular fossa and carotid canal transmits the tympanic branch of glossopharyngeal nerve (Jacobson's nerve) to the middle ear cavity.

**19** The *stylomastoid foramen* transmits the facial nerve and the stylomastoid branch of the posterior auricular artery.

# INTERIOR OF THE SKULL

Before beginning a systematic study of the interior, the following general points may be noted.

- 1 The cranium is lined internally by *endocranium* which is continuous with the pericranium through the foramina and sutures.
- 2 The *thickness* of the cranial vault is variable. The bones covered with muscles, i.e. temporal and posterior cranial fossae are thinner than those covered with scalp. Further, the bones are thinner in females than in males, and in children than in adults.
- 3 Most of the cranial bones consist of:
  - a. An *outer table* of compact bone which is thick, resilient and tough.
  - b. An *inner table* of compact bone which is thin and brittle.
  - c. The *diploe* which consists of spongy bone filled with red marrow, in between the two tables.

The skull bones derive their blood supply mostly from the meningeal arteries from inside and very little from the arteries of the scalp. Blood supply from the outside is rich in those areas where muscles are attached, e.g. the temporal fossa and the suboccipital region. The blood from the diploe is drained by four diploic veins on each side draining into venous sinuses (Table 1.2 and Fig. 1.17).

Many bones like vomer (Latin *plowshare*), pterygoid plates do not have any diploe.

# INTERNAL SURFACE OF CRANIAL VAULT

The shape, the bones present, and the sutures uniting them have been described with the norma verticalis.



Table 1.2: Diploic veins						
Vein	Foramen	Drainage				
Frontal diploic vein	Supraorbital foramen	Drain into supraorbital vein				
2. Anterior temporal or parietal diploic vein	In the greater wing of sphenoid	Sphenoparietal sinus or in anterior deep temporal vein				
3. Posterior temporal or parietal diploic vein	Mastoid foramen	Transverse sinus				
4. Occipital diploic vein (largest)	Foramen in occipital bone	Occipital vein or confluence of sinuses				
5. Small unnamed diploic veins	Pierce inner table of skull close to the margins of superior sagittal sinus	Venous lacunae				

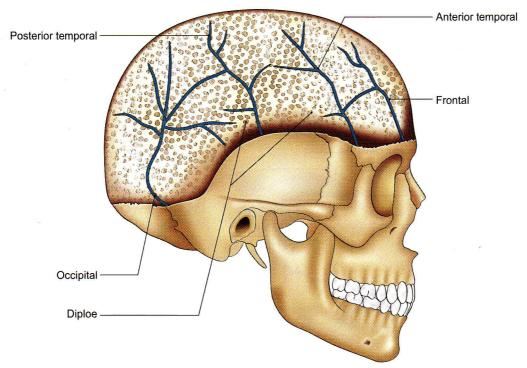

Fig. 1.17: Diploic veins in an adult

The following features may be noted:

- a. The *inner table* is thin and brittle. It presents *markings* produced by meningeal vessels, venous sinuses, arachnoid granulations, and to some extent by cerebral gyri. It also presents raised ridges formed by the attachments of the dural folds.
- b. The *frontal crest* lies anteriorly in the median plane. It projects backwards.
- c. The *sagittal sulcus* runs from before backwards in the median plane. It becomes progressively wider posteriorly. It lodges the superior sagittal sinus.
- d. The *granular foveolae* are deep, irregular, large, pits situated on each side of the sagittal sulcus. They are formed by arachnoid granulations. They are larger and more numerous in aged persons.
- e. The *vascular markings*. The groove for the anterior branch of the middle meningeal artery, and the

- accompanying vein runs upwards 1 cm behind the coronal suture. Smaller grooves for the branches from the anterior and posterior branches of the middle meningeal vessels run upwards and backwards over the parietal bone (Fig. 1.8).
- f. The *parietal foramina* open near the sagittal sulcus 2.5 to 3.75 cm in front of the lambdoid suture (Fig. 1.2).
- g. The *impressions for cerebral gyri* are less distinct. These become very prominent in cases of raised intracranial tension.

## INTERNAL SURFACE OF THE BASE OF SKULL

The interior of the base of skull presents natural subdivisions into the anterior, middle and posterior cranial fossae. The dura mater is firmly adherent to the floor of fossae and is continuous with pericranium through the foramina and fissures.



## **Anterior Cranial Fossa**

# **Boundaries**

Anteriorly and on the sides, by the frontal bone (Fig. 1.18).

Posteriorly, it is separated from the middle cranial fossa by the free posterior border of the lesser wing of the sphenoid, the anterior clinoid process, and the anterior margin of the sulcus chiasmaticus.

# Floor

In the median plane, it is formed anteriorly by the cribriform plate of the ethmoid bone, and posteriorly by the superior surface of the anterior part of the body of the sphenoid or jugum sphenoidale.

On each side, the floor is formed mostly by the *orbital* plate of the frontal bone, and is completed posteriorly by the lesser wing of the sphenoid.

# Other Features

- 1 The *cribriform plate of the ethmoid bone* separates the anterior cranial fossa from the nasal cavity. It is quadrilateral in shape (Fig. 1.18).
  - a. Anterior margin articulates with the frontal bone at the *frontoethmoidal suture* which is marked in the median plane by the *foramen caecum*. This foramen is usually blind, but is occasionally patent.
  - b. *Posterior margin* articulates with the jugum sphenoidale. At the posterolateral corners, we see the *posterior ethmoidal canals*.
  - c. Its *lateral margins* articulate with the orbital plate of the frontal bone: the suture between them presents the *anterior ethmoidal canal* placed behind the crista galli (Fig. 1.18).

Anteriorly, the cribriform plate has a midline projection called the *crista galli* (Latin *cock's comb*).

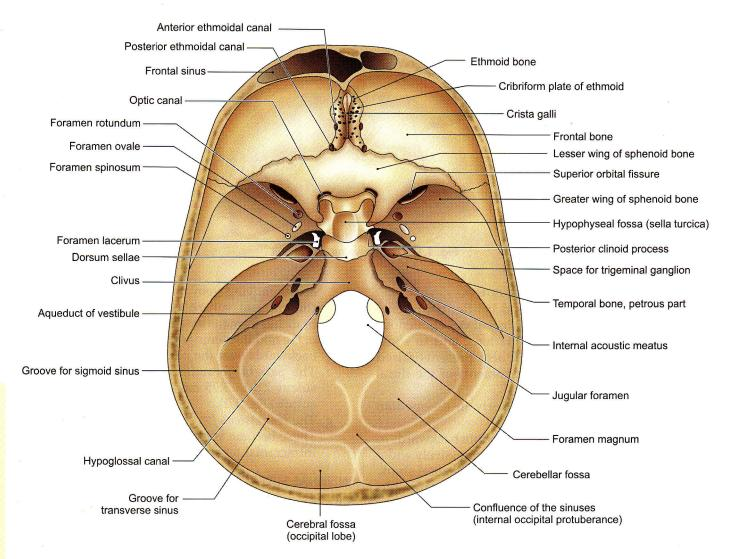

Fig. 1.18: The cranial fossae. The boundaries of the bones present in the floor of the fossae are shown in interrupted lines



On each side of the crista galli there are foramina through which the *anterior ethmoidal nerve and vessels* pass to the nasal cavity. The plate is also perforated by *numerous foramina* for the passage of olfactory nerve rootlets.

- **2** The *jugum sphenoidale* separates the anterior cranial fossa from the sphenoidal sinuses.
- 3 The *orbital plate of the frontal bone* separates the anterior cranial fossa from the orbit. It supports the orbital surface of the frontal lobe of the brain, and presents reciprocal impressions. The *frontal air sinus* may extend into its anteromedial part. The *medial margin* of the plate covers the labyrinth of the ethmoid; and the *posterior margin* articulates with the lesser wing of the sphenoid.
- 4 The lesser wing of the sphenoid is broad medially where it is continuous with the jugum sphenoidale and tapers laterally. The free posterior border fits into the stem of the lateral sulcus of the brain. It ends medially as a prominent projection, the anterior clinoid process. Inferiorly, the posterior border forms the upper boundary of the superior orbital fissure. Medially, the lesser wing is connected to the body of the sphenoid by anterior and posterior roots, which enclose the optic canal.

# **CLINICAL ANATOMY**

Fracture of the anterior cranial fossa may cause bleeding and discharge of cerebrospinal fluid through the nose. It may also cause a condition called *black eye* which is produced by seepage of blood into the eyelid, as frontalis muscle has no bony origin (*see* Fig. 2.8).

### Middle Cranial Fossa

It is deeper than the anterior cranial fossa, and is shaped like a butterfly, being narrow and shallow in the middle; and wide and deep on each side.

#### **Boundaries**

#### Anterior

- 1 Posterior border of the lesser wing of the sphenoid.
- 2 Anterior clinoid process.
- 3 Anterior margin of the sulcus chiasmaticus.

#### Posterior

- 1 Superior border of the petrous temporal bone.
- **2** The dorsum sellae of the sphenoid.

#### Lateral

- 1 Greater wing of the sphenoid.
- 2 Anteroinferior angle of the parietal bone.
- 3 The squamous temporal bone.

## Floor

Floor is formed by body of sphenoid in the median region and by greater wing of sphenoid, squamous temporal and anterior surface of petrous temporal on each side.

## Other Features

# Median area

The body of the sphenoid presents the following features.

- 1 The *sulcus chiasmaticus* or *optic groove* leads, on each side, to the optic canal. The optic chiasma does not occupy the sulcus, it lies at a higher level well behind the sulcus.
- 2 The *optic canal* leads to the orbit. It is bounded laterally by the lesser wing of the sphenoid, in front and behind by the two roots of the lesser wing, and medially by the body of sphenoid.
- 3 The *sella turcica* (pituitary fossa or hypophyseal fossa) The upper surface of the body of the sphenoid is hollowed out in the form of a Turkish saddle, and is known as the *sella turcica*. It consists of the *tuberculum sellae* in front, the *hypophyseal fossa* in the middle and the *dorsum sellae* behind (Fig. 1.18).

The *tuberculum sellae* separates the optic groove from the *hypophyseal fossa*. Its lateral ends form the *middle clinoid process* which may join the anterior clinoid process.

The *hypophyseal fossa* lodges the hypophysis cerebri. Beneath the floor of fossa lie the sphenoidal air sinuses.

The *dorsum sellae* is a transverse plate of bone projecting upwards; it forms the back of the saddle. The superolateral angles of the dorsum sellae are expanded to form the *posterior clinoid processes*.

#### Lateral area

- 1 The lateral area is deep and lodges the temporal lobe of the brain.
- 2 It is related anteriorly to the orbit, laterally to the temporal fossa, and inferiorly to the infratemporal fossa.
- 3 The *superior orbital fissure* opens anteriorly into the orbit. It is *bounded* above by the lesser wing, below by the greater wing, and medially by the body of the sphenoid (*see* Fig. 13.4).

The medial end is wider than the lateral.

- The long axis of the fissure is directed laterally, upwards and forwards. The lower border is marked by a small projection, which provides attachment to the *common tendinous ring of Zinn*. The ring divides the fissure into three parts.
- 4 The *greater wing of the sphenoid* presents the following features:
  - a. The *foramen rotundum*. It leads anteriorly to the pterygopalatine fossa containing pterygopalatine ganglia (Table 1.3).



- b. The *foramen ovale* lies posterolateral to the foramen rotundum and lateral to the lingula. It leads inferiorly to the infratemporal fossa (Fig. 1.18).
- c. The *foramen spinosum* lies posterolateral to the foramen ovale. It also leads, inferiorly, to the infratemporal fossa (Fig. 1.18).
- d. The *emissary sphenoidal foramen* or foramen of Vesalius. It carries an emissary vein.
- 5 The *foramen lacerum* lies at the posterior end of the carotid groove, posteromedial to the foramen ovale.
- **6** The *anterior surface of the petrous temporal bone* presents the following features:
  - a. The *trigeminal impression* lies near the apex, behind the foramen lacerum. It lodges the trigeminal ganglion within its dural cave (*see* Fig. 12.13).
  - b. The *hiatus and groove for the greater petrosal nerve* are present lateral to the trigeminal impression. They lead to the foramen lacerum (Table 1.3).
  - c. The *hiatus and groove for the lesser petrosal nerve*, lie lateral to the hiatus for the greater petrosal nerve. They lead to the foramen ovale or to canaliculus innominatus to relay in otic ganglion.
  - d. Still more laterally there is the *arcuate eminence* produced by the superior semicircular canal.

e. The *tegmen tympani* is a thin plate of bone anterolateral to the arcuate eminence. It forms a continuous sloping roof for the tympanic antrum, for the tympanic cavity and for the canal for the tensor tympani.

The lateral margin of the tegmen tympani is turned downwards, it forms the lateral wall of the bony auditory tube.

Its lower edge is seen in the squamotympanic fissure and divides it into the petrosquamous and petrotympanic fissures.

7 The *cerebral surface of the squamous temporal bone* is concave. It shows impressions for the temporal lobe and grooves for branches of the middle meningeal vessels.

## CLINICAL ANATOMY

Fracture of the middle cranial fossa produces:

- a. Bleeding and discharge of CSF through the ear.
- b. Bleeding through the nose or mouth may occur due to involvement of the sphenoid bone.
- c. The seventh and eighth cranial nerves may be damaged if the fracture also passes through the internal acoustic meatus. If a semicircular canal is damaged, vertigo may occur.

		Table 1.3. Connecti	ons of parasympathetic	gangna	
Ganglia	Sensory root	Sympathetic root	Secretomotor root/ parasympathetic root	Motor root	Distribution
Ciliary ( <i>see</i> Fig. 13.11)	From nasociliary nerve	Plexus along ophthalmic artery	Edinger-Westphal nucleus → oculomotor nerve →nerve to inferior oblique		a. Ciliaris muscles     b. Sphincter pupillae
Otic ( <i>see</i> Fig. 6.15)	Branch from auriculotemporal nerve	Plexus along middle meningeal artery	Inferior salivatory nucleus →glossopharyngeal nerve → tympanic branch → tympanic plexus → lesser petrosal nerve.	Branch from nerve to medial pterygoid	<ul> <li>a. Secretomotor to parotid gland via auriculotemporal nerve</li> <li>b. Tensor veli palatini and tensor tympani via nerve to med. pterygoid (unrelayed)</li> </ul>
Pterygopalatine ( <i>see</i> Fig. 15.15)	2 branches from maxillary nerve	Deep petrosal from plexus around internal carotid artery	Superior salivatory nucleus, and lacrimatory nucleus →nervus intermedius →facial nerve →geniculate ganglion →greater petrosal nerve + deep petrosal nerve = nerve of pterygoid canal		<ul> <li>a. Mucous glands of nose, paranasal sinuses, palate, nasopharynx</li> <li>b. Some fibres pass through zygomatic nerve - zytemp. nerve - communicating branch to lacrim nerve - lacrimal glan</li> </ul>
Submandibular ( <i>see</i> Fig. 7.10)	2 branches from lingual nerve	Branch from plexus around facial artery	Superior salivatory nucleus →facial nerve →chorda tympani (joins the lingual nerve)	_	<ul><li>a. Submandibular,</li><li>b. Sublingual and</li><li>c. Anterior lingual gland</li></ul>





# **Posterior Cranial Fossa**

This is the largest and deepest of the three cranial fossae. The posterior cranial fossa contains the *hindbrain* which consists of the *cerebellum behind and the pons and medulla in front*.

#### **Boundaries**

# Anterior

- 1 The superior border of the petrous temporal bone.
- 2 The dorsum sellae of the sphenoid bone (Fig. 1.18).

# Posterior

Squamous part of the occipital bone.

# On each side

- 1 Mastoid part of the temporal bone.
- 2 The mastoid angle of the parietal bone.

## Floor

# Median area

- 1 Sloping area behind the dorsum sellae or clivus in front
- 2 The foramen magnum in the middle
- 3 The squamous occipital behind.

# Lateral area

- 1 Condylar or lateral part of occipital bone.
- 2 Posterior surface of the petrous temporal bone.
- 3 Mastoid temporal bone.
- 4 Mastoid angle of the parietal bone.

#### Other Features

#### Median area

- 1 The *clivus* is the sloping surface in front of the foramen magnum. It is formed by fusion of the posterior part of the body of the sphenoid including the dorsum sellae with the basilar part of the occipital bone or basiocciput. It is related to the *basilar plexus of veins*, and supports the pons and medulla (Fig. 1.18).
  - On each side, the clivus is separated from the petrous temporal bone by the *petro-occipital fissure* which is grooved by the inferior petrosal sinus, and is continuous behind with the jugular foramen.
- 2 The *foramen magnum* lies in the floor of the fossa. The anterior part of the foramen is narrow because it is *overlapped* by the medial surfaces of the occipital condyles.
- **3** The *squamous part of the occipital bone* shows the following features:
  - a. The *internal occipital protuberance* lies opposite the external occipital protuberance. It is related to the confluence of sinuses, and is grooved on each side by the beginning of transverse sinuses (*see* Fig. 12.2).

- b. The *internal occipital crest* runs in the median plane from the internal occipital protuberance to the foramen magnum where it forms a shallow depression, the *vermian fossa* (Fig. 1.18).
- c. The *transverse sulcus* is quite wide and runs laterally from the internal occipital protuberance to the mastoid angle of the parietal bone where it becomes continuous with the sigmoid sulcus. The transverse sulcus lodges the *transverse sinus*. The right transverse sulcus is usually wider than the left and is continuous medially with the superior sagittal sulcus (Fig. 1.18).
- d. On each side of the internal occipital crest there are *deep fossae* which lodge the cerebellar hemispheres (Fig. 1.18).

# Lateral area

- 1 The *condylar part of the occipital bone* is marked by the following:
  - a. The jugular tubercle lies over the occipital condyle.
  - b. The *hypoglossal canal* (anterior condylar canal) pierces the bone posteroanterior to the jugular tubercle and runs obliquely forwards and laterally along the line of fusion between the basilar and the condylar parts of the occipital bone.
  - c. The *condylar canal* (posterior condylar canal) opens in the lower part of the sigmoid sulcus which indents the jugular process of occipital bone.
- 2 The posterior surface of the petrous part of the temporal bone forms the anterolateral wall of the posterior cranial fossa. The following features may be noted:
  - a. The *internal acoustic meatus* opens above the anterior part of the jugular foramen. It is about 1 cm long and runs transversely in a lateral direction. It is closed laterally by a perforated plate of bone known as *lamina cribrosa* which separates it from the internal ear (Fig. 1.18).
  - b. The orifice of the *aqueduct of the vestibule* is a narrow slit lying behind the internal acoustic meatus.
  - c. The *subarcuate fossa* lies below the arcuate eminence, lateral to the internal acoustic meatus.
- 3 The *jugular foramen* lies at the posterior end of the petro-occipital fissure. The upper margin is sharp and irregular, and presents the *glossopharyngeal notch*. The lower margin is smooth and regular.
- 4 The *mastoid part of the temporal bone* forms the lateral wall of the posterior cranial fossa just behind the petrous part of the bone. Anteriorly, it is marked by the *sigmoid sulcus* which begins as a downward continuation of the transverse sulcus at the mastoid angle of the parietal bone, and ends at the jugular foramen. The sigmoid sulcus lodges the *sigmoid sinus* which become the internal jugular vein at the jugular foramen (Fig. 1.18). The sulcus is related anteriorly



to the *tympanic antrum*. The *mastoid foramen* opens into the upper part of the sulcus.

# **CLINICAL ANATOMY**

Fracture of the posterior cranial fossa causes bruising over the mastoid region extending down over the sternocleidomastoid muscle.

# Attachments and Relations: Interior of the Skull

# Attachment on vault

- 1 The frontal crest gives attachment to the falx cerebri (*see* Fig. 12.1).
- 2 The lips of the sagittal sulcus give attachment to the falx cerebri (see Fig. 12.1).

# Anterior cranial fossa

- 1 The crista galli gives attachment to the falx cerebri.
- **2** The orbital surface of the frontal bone supports the frontal lobe of the brain.
- 3 The anterior clinoid processes give attachment to the free margin of the tentorium cerebelli (*see* Fig. 12.2).

# Middle cranial fossa

- 1 The middle cranial fossa lodges the *temporal lobe of the cerebral hemisphere*.
- **2** The tuberculum sellae provides attachment to the *diaphragma sellae* (*see* Fig. 12.4).
- 3 The hypophyseal fossa lodges the *hypophysis cerebri*.
- 4 Upper margin of the dorsum sellae provides attachment to the diaphragma sellae, and the posterior clinoid process to anterior end of the attached margin of tentorium cerebelli and to the petrosphenoidal ligament (see Fig. 12.2).
- 5 One *cavernous sinus* lies on each side of the body of the sphenoid. The internal carotid artery passes through the cavernous sinus (*see* Fig. 12.5).
- 6 The superior border of the petrous temporal bone is grooved by the *superior petrosal sinus* and provides attachment to the *attached margin of the tentorium cerebelli*. It is grooved in its medial part by the *trigeminal nerve* (trigeminal impression).

# Posterior cranial fossa

- 1 The posterior cranial fossa contains the hindbrain which consists of the cerebellum behind, and the pons and medulla in front.
- 2 The lower part of the clivus provides attachment to the *apical ligament of the dens* near the foramen magnum, upper vertical band of cruciate ligament and to the *membrana tectoria* just above the apical ligament (Fig. 1.16).
- 3 The internal occipital crest gives attachment to the *falx cerebelli*.

- 4 The jugular tubercle is grooved by the *ninth*, *tenth* and eleventh cranial nerves as they pass to the jugular foramen.
- 5 The subarcuate fossa on the posterior surface of petrous temporal bone lodges the *flocculus of the cerebellum*.

# Structures Passing through Foramina

The following foramina seen in the cranial fossae have been dealt with under the normal basalis: foramen ovale, foramen spinosum, emissary sphenoidal foramen, foramen lacerum, foramen magnum, jugular foramen, hypoglossal canal, and posterior condylar canal. Additional foramina seen in the cranial fossae are as follows.

- 1 The *foramen caecum* in the anterior cranial fossa is usually blind, but occasionally it transmits a vein from the upper part of nose to the superior sagittal sinus.
- 2 The *posterior ethmoidal canal* transmit the vessels of the same name. Note that the posterior ethmoidal nerve *does not pass* through the canal as it terminate earlier.
- 3 The *anterior ethmoidal canal* transmit the corresponding nerve and vessels.
- 4 The *optic canal* transmits the optic nerve and the ophthalmic artery.
- 5 The three parts of the *superior orbital fissure* (*see* Fig. 13.4) transmit the following structures:

# Lateral part

- a. Lacrimal nerve
- b. Frontal nerve
- c. Trochlear nerve
- d. Superior ophthalmic vein

# Middle part

- a. Upper and lower divisions of the oculomotor nerve (Table 1.5).
- b. Nasociliary nerve in between the two divisions of the oculomotor.
- c. The abducent nerve, inferolateral to the foregoing nerves (see Fig. 13.4).

# Medial part

- a. Inferior ophthalmic vein.
- b. Sympathetic nerves from the plexus around the internal carotid artery.
- **6** The *foramen rotundum* transmits the maxillary nerve (*see* Fig. 15.16).
- 7 The *internal acoustic meatus* transmits the *seventh and eighth cranial nerves* and the *labyrinthine vessels*.

# **Principles Governing Fractures of the Skull**

- 1 Fractures of the skull are prevented by:
  - a. Its elasticity.
  - b. Rounded shape.





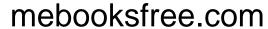

- c. Construction from a number of secondary elastic arches, each made up of a single bone.
- d. The muscles covering the thin areas.
- 2 Since the skull is an elastic sphere filled with the semifluid brain, a violent blow on the skull produces a *splitting effect* commencing at the site of the blow and tending to pass along the lines of least resistance.
- 3 The base of the skull is more fragile than the vault, and is more commonly involved in such fractures, particularly along the foramina.
- 4 The *inner table is more brittle* than the outer table. Therefore, fractures are more extensive on the inner table. Occasionally only the inner table is fractured and the outer table remains intact.
- 5 The *common sites* of fracture in the skull are:
  - a. The parietal area of the vault.
  - b. The *middle cranial fossa* of the base. This fossa is weakened by numerous foramina and canals.

The facial bones commonly fractured are:

- a. The nasal bone
- b. The mandible.

# THE ORBIT

The orbits are pyramidal bony cavities, situated one on each side of the root of the nose. They provide sockets for rotatory movements of the eyeballs. They also protect the eyeballs.

#### SHAPE AND DISPOSITION

Each orbit resembles a four-sided pyramid. Thus, it has:

- *An apex* situated at the posterior end of orbit at the medial end of superior orbital fissure.
- *A base* seen as the orbital opening on the face.
- Four walls:

Roof, floor, lateral and medial walls.

The long axis of the orbit passes backwards and medially. The medial walls of the two orbits are parallel and the lateral walls are set at right angles to each other (Fig. 1.19).

# Roof

It is concave from side to side. It is formed:

- 1 Mainly by the orbital plate of the frontal bone,
- 2 It is completed posteriorly by the lesser wing of the sphenoid (Fig. 1.20).

# Relations

- 1 It separates the orbit from the anterior cranial fossa.
- 2 The frontal air sinus may extend into its anteromedial part.

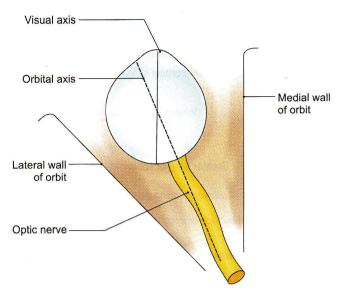

Fig. 1.19: Diagram comparing the orientation of the orbital axis and the visual axis

## Named Features

- 1 The *lacrimal fossa*, placed anterolaterally, lodges the lacrimal gland (Fig. 1.20).
- 2 The *optic canal lies* posteriorly, at the junction of the roof and medial wall (Figs 1.20 and 1.21).
- 3 The *trochlear fossa*, lies anteromedially. It provides attachment to the fibrous pulley or trochlea for the tendon of the *superior oblique muscle* (Fig. 1.20).

# **Lateral Wall**

This is the thickest and strongest of all the walls of the orbit. It is formed:

- 1 By the anterior surface of the greater wing of the sphenoid bone posteriorly (Fig. 1.21).
- **2** The orbital surface of the frontal process of the zygomatic bone anteriorly.

# Relations

- 1 The greater wing of the sphenoid separates the orbit from the middle cranial fossa.
- **2** The zygomatic bone separates it from the temporal fossa.

#### Named Features

- 1 The *superior orbital fissure* occupies the posterior part of the junction between the roof and lateral wall.
- 2 The *foramen for the zygomatic nerve* is seen in the zygomatic bone.
- 3 Whitnall's or zygomatic tubercle is a palpable elevation on the zygomatic bone just within the orbital margin. It provides attachment to the lateral check ligament of eyeball (Fig. 1.20).



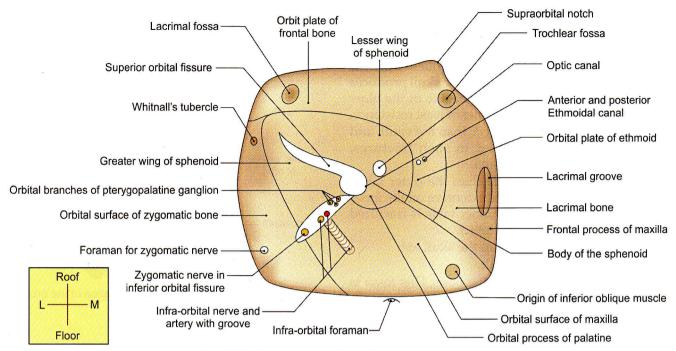

Fig. 1.20: The orbit seen from the front (schematic)

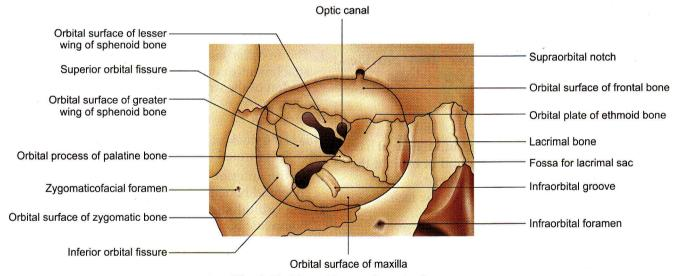

Fig. 1.21: The orbit seen from the front

### Floor

It slopes upwards and medially to join the medial wall. It is formed:

- 1 Mainly by the orbital surface of the maxilla (Fig. 1.21).
- 2 By the lower part of the orbital surface of the zygomatic bone, anterolaterally.
- 3 The orbital process of the palatine bone, at the posterior angle.

### Relation

It separates the orbit from the maxillary sinus.

### Named Features

- 1 The *inferior orbital fissure* occupies the posterior part of the junction between the lateral wall and floor. Through this fissure, the orbit communicates with the infratemporal fossa anteriorly and with the pterygopalatine fossa posteriorly (Figs 1.20 and 1.21).
- 2 The *infraorbital groove* runs forwards in relation to the floor.
- 3 A small depression on anteromedial part of the floor gives origin to *inferior oblique muscle*.



### **Medial Wall**

It is very thin. From before backwards it is formed by:

- 1 The frontal process of the maxilla.
- **2** The lacrimal bone (Fig. 1.21).
- 3 The orbital plate of the ethmoid.
- **4** The body of the sphenoid bone.

### Relations

- 1 The *lacrimal groove*, formed by the maxilla and the lacrimal bone, separates the orbit from the nasal cavity.
- **2** The orbital plate of the ethmoid separates the orbit from the ethmoidal air sinuses.
- 3 The sphenoidal sinuses, are separated from the orbit only by a thin layer of bone.

### Named Features

- 1 The lacrimal groove lies anteriorly on the medial wall. It is bounded anteriorly by the lacrimal crest of the frontal process of the maxilla, and posteriorly by the crest of the lacrimal bone. The floor of the groove is formed by the maxilla in front and by the lacrimal bone behind. The groove lodges the lacrimal sac which lies deep to the lacrimal fascia bridging the lacrimal groove. The groove leads inferiorly, through the nasolacrimal duct, to the inferior meatus of the nose (Fig. 1.21).
- 2 The *anterior and posterior ethmoidal foramina* lie on the frontoethmoidal suture, at the junction of the roof and medial wall.

### Foramina in Relation to the Orbit

- 1 The structures passing through the optic canal and through the superior orbital fissure have been described in cranial fossae (*see* Fig. 13.4).
- **2** The *inferior orbital fissure* transmits:
  - a. The zygomatic nerve,
  - b. The orbital branches of the pterygopalatine ganglion,
  - c. The *infraorbital nerve and vessels*, and the communication between the inferior ophthalmic vein and the pterygoid plexus of veins (Fig. 1.20).
- 3 The *infraorbital groove* and canal transmit the corresponding nerve and vessels.
- 4 The *zygomatic foramen* transmits the zygomatic nerve.
- 5 The *anterior ethmoidal foramen* transmit the corresponding nerve and vessels.
- 6 Posterior ethmoidal foramen only transmit vessels of same name (Fig. 1.20).

### FOETAL SKULL/NEONATAL SKULL

### **DIMENSIONS**

1 *Skull* is large in proportion to the other parts of skeleton.

- **2** Foetal skeleton is small as compared to calvaria. In foetal skull, the facial skeleton is 1/7th of calvaria; in adults, it is half of calvaria. The foetal skeleton is small due to rudimentary mandible and maxillae, non-eruption of teeth, and small size of maxillary sinus and nasal cavity. The large size of calvaria is due to precocious growth of brain.
- 3 Base of the skull is short and narrow, though internal ear is almost of adult size the petrous temporal has not reached the adult length.

### STRUCTURE OF BONES

The bones of cranial vault are smooth and unilamellar; there is no diploe. The tables and diploe appear by fourth year of age (Fig. 1.17 and Table 1.2).

### **Bony Prominences**

- 1 Frontal and parietal tubera are prominent.
- **2** Glabella, superciliary arches and mastoid processes are not developed.

### **Paranasal Air Sinuses**

These are rudimentary or absent.

### **Temporal Bone**

- 1 The internal ear, tympanic cavity, tympanic antrum, and ear ossicles are of adult size.
- **2** The tympanic part is represented by an incomplete tympanic ring.
- 3 Mastoid process is absent, it appears during the later part of second year.
- 4 External acoustic meatus is short and straight. Its bony part is unossified and represented by a fibrocartilaginous plate.
- **5** Tympanic membrane faces more downwards than laterally due to the absence of mastoid process.
- 6 Stylomastoid foramen is exposed on the lateral surface of the skull because mastoid portion is flat.
- 7 Styloid process lies immediately behind the tympanic ring and has not fused with the remainder of the temporal bone.
- 8 Mandibular fossa is flat and placed more laterally, and the articular tubercle has not developed.
- **9** The subarcuate fossa is very deep and prominent.
- 10 Facial canal is short.

### **Orbits**

These are large. The germs of developing teeth lies close to the orbital floor. Orbit comprises base or an outer opening with upper, lower medial and lateral walls. Its apex lies at the optic foramen/canal. It also has superior and inferior orbital fissures.



### **OSSIFICATION OF BONES**

- Two halves of frontal bone are separated by metopic suture.
- The mandible is also present in two halves. It is a derivative of first branchial arch.
- Occipital bone is in four parts (squamous one, condylar two, and basilar one).
- The four bony elements of temporal bone are separate, except for the commencing union of the tympanic part with the squamous and petrous parts. The second centre for styloid process has not appeared.
- Unossified membranous gaps, a total of 6 fontanelles at the angles of the parietal bones are present (Fig. 1.3).
- Squamous suture between parietal and squamous temporal bone is present.

### POSTNATAL GROWTH OF SKULL

The growth of calvaria and facial skeleton proceeds at different rates and over different periods. Growth of calvaria is related to growth of brain, whereas that of the facial skeleton is related to the development of dentition, muscles of mastication, and of the tongue. The rates of growth of the base and vault are also different.

### Growth of the Vault

- 1 *Rate:* Rapid during first year, and then it slows up to the seventh year when it is almost of adult size.
- 2 Growth in breadth: This growth occurs at the sagittal suture, sutures bordering greater wings, occipitomastoid suture, and the petro-occipital suture at the base.
- 3 *Growth in height*: This growth occurs at the frontozygomatic suture, pterion, squamosal suture, and asterion.
- 4 *Growth in anteroposterior diameter:* This growth occurs at the coronal and lambdoid sutures.

### Growth of the Base

The base grows in anteroposterior diameter at three cartilaginous plates situated between the occipital and sphenoid bones, between the pre- and post-sphenoids, and between the sphenoid and ethmoid.

### Growth of the Face

- 1 Growth of orbits and ethmoid is complete by seventh year.
- 2 In the face, the growth occurs mostly during first year, although it continues till puberty and even later.

### Closure of Fontanelles

Anterior fontanelle (bregma) by 18 months, mastoid fontanelle by 12 months, posterior fontanelle (lambda) by 2–3 months and sphenoidal fontanelle also by 2–3 months (Fig. 1.3).

### **CLINICAL ANATOMY**

- Fontanelles helps to determine the age in 1–2 years of child.
- Helps to know the intracranial pressure. In case of increased pressure bulging is seen and in case of dehydration depression is seen at the site of fontanelles.

### **Thickening of Bones**

- 1 Two tables and diploe appear by fourth year. Differentiation reaches maximum by about 35 years, when the diploic veins produce characteristic marking in the radiographs.
- 2 Mastoid process appears during second year, and the mastoid air cells during 6th year.

### Obliteration of Sutures of the Vault

- 1 Obliteration begins on the inner surface between 30 and 40 years, and on the outer surface between 40 and 50 years.
- 2 The timings are variable, but it usually takes place first in the lower part of the coronal suture, next in the posterior part of the sagittal suture, and then in the lambdoid suture.

### In Old Age

The skull generally becomes thinner and lighter but in small proportion of cases it increases in thickness and weight. The most striking feature is reduction in the size of mandible and maxillae due to loss of teeth and absorption of alveolar processes. This causes decrease in the vertical height of the face and a change in the angles of the mandible which become more obtuse.

### SEX DIFFERENCES IN THE SKULL

There are no sex differences until puberty. The postpubertal differences are listed in Table 1.4.

### **Wormian or Sutural Bones**

These are small irregular bones found in the region of the fontanelles, and are formed by additional ossification centres.

They are most common at the lambda and at the asterion; common at the pterion (epipteric bone); and rare at the bregma (os Kerkring). Wormian bones are common in hydrocephalic skulls.



		 Table 1.4: Sex differences in the skull	
Fea	tures	Males	Females
1.	Weight	Heavier	Lighter
2.	Size	Larger	Smaller
3.	Capacity	Greater in males	10% less than males
4.	Walls	Thicker	Thinner
5.	Muscular ridges, glabella, superciliary arches, temporal lines, mastoid processes, superior nuchal lines, and external occipital protuberance	More marked	Less marked
6.	Tympanic plate	Larger and margins are more roughened	Smaller and margins are less roughened
7.	Supraorbital margin	More rounded	Sharp
8.	Forehead	Sloping (receding)	Vertical
9.	Frontal and parietal tubera	Less prominent	More prominent
10.	Vault	Rounded	Somewhat flattened
11.	Contour of face	Longer due to greater depth of the jaws. Chin is bigger and projects more forwards. In general, the skull is more rugged due to muscular markings and processes; and zygomatic bones are more massive	Rounded, facial bones are smoother, and mandible and maxillae are smaller.

### **CRANIOMETRY**

### Cephalic Index

It expresses the shape of the head, and is the proportion of breadth to length of the skull. Thus:

Cephalic index = 
$$\frac{Breadth}{Length} \times 100$$

The length or longest diameter is measured from the glabella to the occipital point, the breadth or widest diameter is measured usually a little below the parietal tubera.

Human races may be:

- a. *Dolichocephalic* or long-headed when the index is 75 or less.
- b. Mesaticephalic when the index is between 75 and 80.
- c. *Brachycephalic* or short-headed or round-headed when the index is above 80. Dolichocephaly is a feature of primitive races like Eskimos, Negroes, etc. Brachycephaly through mesaticephaly has been a continuous change in the advanced races, like the Europeans.

### Facial Angle

This is the angle between two lines drawn from the nasion to the basion or anterior margin of foramen magnum and a line drawn from basion to the prosthion or central point on upper incisor alveolus (Fig. 1.9).

Facial angle is a rough index of the degree of development of the brain because it is the angle between facial skeleton, i.e. splanchnocranium, and the calvaria, i.e. neurocranium, which are inversely proportional to each other. The angle is smallest in the most evolved races of man, it is larger in lower races, and still larger in anthropoids.

### **Abnormal Crania**

Oxycephaly or acrocephaly, tower-skull, or steeple-skull is an abnormally tall skull. It is due to premature closure of the suture between presphenoid and postsphenoid in the base, and the coronal suture in skull cap, so that the skull is very short anteroposteriorly. Compensation is done by the upward growth of skull for the enlarging brain.

Scaphocephaly or boat-shaped skull is due to premature synostosis in the sagittal suture, as a result the skull is very narrow from side to side but greatly elongated.

### **MANDIBLE**

The *mandible*, or the lower jaw, is the largest and the strongest bone of the face. It develops from the *first pharyngeal arch*. It has a horseshoe-shaped body which lodges the teeth, and a *pair of rami* which project upwards from the posterior ends of the *body*. The rami provide attachment to the muscles of mastication.

### BODY

Each half of the body has outer and inner surfaces, and upper and lower borders.



The *outer surface* presents the following features.

- a. The *symphysis menti* is the line at which the right and left halves of the bone meet each other. It is marked by a faint ridge (Fig. 1.22).
- b. The *mental protuberance* (*mentum* = chin) is a median triangular projecting area in the lower part of the midline. The inferolateral angles of the protuberance form the *mental tubercles*.
- c. The *mental foramen* lies below the interval between the premolar teeth (Table 1.5).
- d. The *oblique line* is the continuation of the sharp anterior border of the ramus of the mandible. It runs downwards and forwards towards the mental tubercle.
- e. The *incisive fossa* is a depression that lies just below the incisor teeth.

The inner surface presents the following features.

- a. The *mylohyoid line* is a prominent ridge that runs obliquely downwards and forwards from below the third molar tooth to the median area below the genial tubercles (*see* below) (Fig. 1.23).
- b. Below the mylohyoid line, the surface is slightly hollowed out to form the *submandibular fossa*, which lodges the submandibular gland.
- c. Above the mylohyoid line, there is the *sublingual fossa* in which the sublingual gland lies.
- d. The posterior surface of the symphysis menti is marked by four small elevations called the *superior* and inferior genial tubercles.
- e. The mylohyoid groove (present on the ramus) extends on to the body below the posterior end of the mylohyoid line.

The *upper or alveolar border* bears sockets for the teeth. The *lower border* of the mandible is also called the *base*. Near the midline the base shows an oval depression called the *digastric fossa*.

### **RAMUS**

The ramus is quadrilateral in shape and has: Two surfaces—lateral and medial

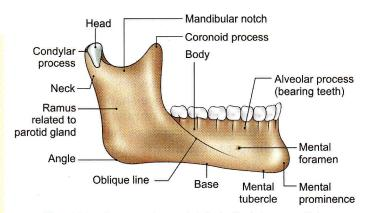

Fig. 1.22: Outer surface of right half of the mandible

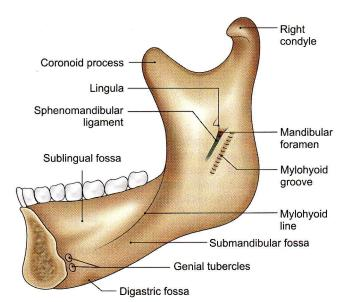

Fig. 1.23: Inner surface of right half of the mandible

Four borders—upper, lower, anterior and posterior Two processes—coronoid and condyloid.

The *lateral surface* is flat and bears a number of oblique ridges.

The *medial surface* presents the following:

- 1 The *mandibular foramen* lies a little above the centre of ramus at the level of occlusal surfaces of the teeth. It leads into the *mandibular canal* which descends into the body of the mandible and opens at the *mental foramen* (Fig. 1.23).
- 2 The anterior margin of the mandibular foramen is marked by a sharp tongue-shaped projection called the *lingula*. The lingula is directed towards the head or condyloid process of the mandible.
- 3 The *mylohyoid groove* begins just below the mandibular foramen, and runs downwards and forwards to be gradually lost over the submandibular fossa.

The *upper border* of the ramus is thin and is curved downwards forming the *mandibular notch*.

The *lower border* is the backward continuation of the base of the mandible. Posteriorly, it ends by becoming continuous with the posterior border at the *angle* of the mandible.

The *anterior border* is thin, while the *posterior border* is thick.

The *coronoid* (Greek *crow's beak*) *process* is a flattened triangular upward projection from the anterosuperior part of the ramus. Its anterior border is continuous with the anterior border of the ramus. The posterior border bounds the mandibular notch.

The *condyloid* (Latin *knuckle like*) *process* is a strong upward projection from the posterosuperior part of the ramus. Its upper end is expanded from side to side to form the *head*. The head is covered with fibrocartilage





and articulates with the temporal bone to form the temporomandibular joint. The constriction below the head is the *neck*. Its anterior surface presents a depression called the *pterygoid fovea*.

### Attachments and Relations of the Mandible

- 1 The oblique line on the lateral side of the body gives origin to the *buccinator* as far forwards as the anterior border of the first molar tooth. In front of this origin, the *depressor labii inferioris* and the *depressor anguli oris* arise from the oblique line below the mental foramen (Fig. 1.24).
- **2** The incisive fossa gives origin to the *mentalis* and *mental slips of the orbicularis oris*.
- 3 The parts of both the inner and outer surfaces just below the alveolar margin are covered by the mucous membrane of the mouth.

- 4 Mylohyoid line gives origin to the *mylohyoid muscle* (Fig. 1.23).
- 5 *Superior constrictor muscle* of the pharynx arises from an area above the posterior end of the mylohyoid line.
- 6 Pterygomandibular raphe is attached immediately behind the third molar tooth in continuation with the origin of superior constrictor.
- 7 *Upper genial tubercle* gives origin to the *genioglossus*, and the *lower tubercle* to *geniohyoid* (Fig. 1.25).
- 8 Anterior belly of the digastric muscle arises from the digastric fossa (Fig. 1.25).
- 9 *Deep cervical fascia* (investing layer) is attached to the whole length of lower border.
- **10** The *platysma* is inserted into the lower border (Fig. 1.24).

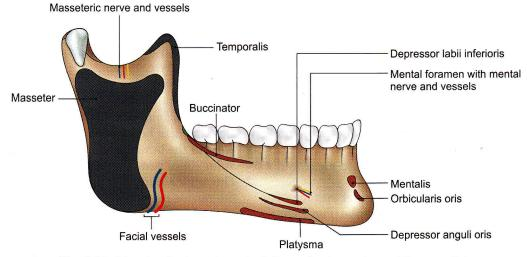

Fig. 1.24: Muscle attachments and relations of outer surface of the mandible

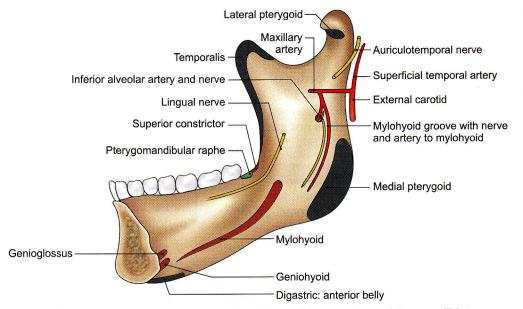

Fig. 1.25: Muscle attachments and relations of inner surface of the mandible



- 11 Whole of the lateral surface of ramus except the posterosuperior part provides insertion to the *masseter muscle* (Fig. 1.24).
- **12** Posterosuperior part of the lateral surface is covered by the *parotid gland*.
- 13 *Sphenomandibular ligament* is attached to the lingula (Fig. 1.23).
- 14 The *medial pterygoid muscle* is inserted on the medial surface of the ramus, on the roughened area below and behind the mylohyoid groove (Fig. 1.25).
- 15 The *temporalis* is inserted into the apex and medial surface of the coronoid process. The insertion extends downwards on the anterior border of the ramus (Fig. 1.24).
- 16 The *lateral pterygoid muscle* is inserted into the pterygoid fovea on the anterior aspect of the neck (Fig. 1.24).
- 17 The lateral surface of neck provides attachment to the *lateral ligament of the temporomandibular joint* (see Fig. 6.9).

### FORAMINA AND RELATIONS TO NERVES AND VESSELS

- 1 The mental foramen transmits the *mental nerve and* vessels (Fig. 1.24).
- 2 The *inferior alveolar nerve and vessels* enter the *mandibular canal through the mandibular foramen*, and run forwards within the canal.
- 3 The *mylohyoid nerve and vessels* lie in the *mylohyoid groove* (Fig. 1.25).
- 4 The *lingual nerve* is related to the medial surface of the ramus in front of the mylohyoid groove (Fig. 1.25).
- 5 The area above and behind the mandibular foramen is related to the *inferior alveolar nerve and vessels* and to the *maxillary artery* (Fig. 1.25).
- 6 The *masseteric nerve and vessels* pass through the mandibular notch (Fig. 1.24).
- 7 The auriculotemporal nerve and superficial temporal artery are related to the medial side of the neck of mandible (Fig. 1.25).
- 8 Facial artery is palpable on the lower border of mandible at anteroinferior angle of masseter (Fig. 1.24).
- 9 Facial and maxillary arteries are not accompanied by respective nerves. The lingual nerve does not get company of its artery.

### **OSSIFICATION**

The mandible is the second bone, next to the clavicle, to ossify in the body. Its greater part ossifies in membrane. The parts ossifying in cartilage include the incisive part below the incisor teeth, the coronoid and condyloid processes, and the upper half of the ramus above the level of the mandibular foramen.

Each half of the mandible ossifies from only one centre which appears at about the 6th week of

intrauterine life in the mesenchymal *sheath of Meckel's* cartilage near the future mental foramen. Meckel's cartilage is the skeletal element of *first pharyngeal arch*.

At birth the mandible consists of two halves connected at the *symphysis menti* by fibrous tissue. Bony union takes place during the first year of life.

### AGE CHANGES IN THE MANDIBLE

### In Infants and Children

- 1 The two halves of the mandible fuse during the first year of life (Fig. 1.26a).
- 2 At birth, the *mental foramen*, *opens* below the sockets for the two deciduous molar teeth *near the lower border*. This is so because the bone is made up only of the alveolar part with teeth sockets. The *mandibular canal runs near the lower border*. The foramen and canal gradually shift upwards.
- 3 The angle is *obtuse*. It is 140 degrees or more because the head is in line with the body. The coronoid process is large and projects upwards above the level of the condyle.

### In Adults

- 1 The mental foramen opens midway between the upper and lower borders because the alveolar and subalveolar parts of the bone are equally developed. The mandibular canal runs parallel with the mylohyoid line.
- 2 The *angle reduces to about 110 or 120 degrees* because the ramus becomes almost vertical (Fig. 1.26b).

### In Old Age

- 1 Teeth fall out and the alveolar border is absorbed, so that the height of body is markedly reduced (Fig. 1.26c).
- **2** The mental foramen and the mandibular canal are close to the alveolar border.
- 3 The *angle again becomes obtuse about 140* degrees because the ramus is oblique.

### Structures Related to Mandible

Salivary glands: Parotid, submandibular and sublingual (Figs 1.22 and 1.23).

Lymph nodes: Parotid, submandibular and submental.

Arteries: Maxillary, superficial temporal, masseteric, inferior alveolar, mylohyoid, mental and facial (Fig. 1.24).

*Nerves*: Lingual, auriculotemporal, masseteric, inferior alveolar, mylohyoid and mental (Fig. 1.25).

Muscles of mastication: Insertions of temporalis, masseter, medial pterygoid and lateral pterygoid.

*Ligaments:* Lateral ligament of temporomandibular joint, stylomandibular ligament, sphenomandibular and pterygomandibular raphe (Fig. 1.25).





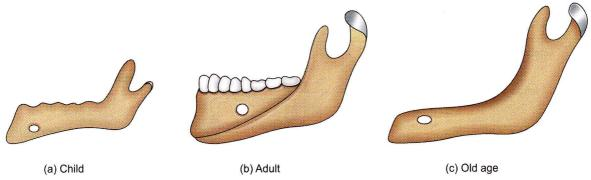

Figs 1.26a to c: Age changes in the mandible: (a) Child, (b) adult, and (c) old age

### **CLINICAL ANATOMY**

- The mandible is commonly fractured at the canine socket where it is weak. Involvement of the inferior alveolar nerve in the callus may cause neuralgic pain, which may be referred to the areas of distribution of the buccal and auriculotemporal nerves. If the nerve is paralysed, the areas supplied by these nerves become insensitive (Fig. 1.27).
- The next common fracture of the mandible occurs at the angle and neck of mandible (Fig. 1.27).

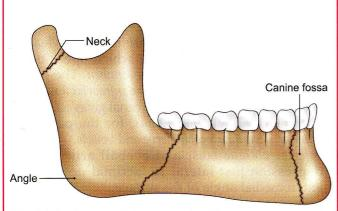

Fig. 1.27: Fracture of the mandible at the neck, at the angle and at canine fossa

### **MAXILLA**

Maxilla is the second largest bone of the face, the first each being the mandible. The two maxillae form the whole of the upper jaw, and each maxilla forms a part each in the formation of face, nose, mouth, orbit, the infratemporal and pterygopalatine fossae.

### SIDE DETERMINATION

1 Anterior surface ends medially into a deeply concave border, called the nasal notch. Posterior surface is convex (Fig. 1.28).

- 2 Alveolar border with sockets for upper teeth faces downwards with its convexity directed outwards. Frontal process is the longest process which is directed upwards.
- 3 Medial surface is marked by a large irregular opening, the maxillary hiatus/antrum of Highmore for maxillary air sinus.

### **FEATURES**

Each maxilla has a body and four processes, the frontal, zygomatic, alveolar and palatine.

### **BODY OF MAXILLA**

The body of maxilla is pyramidal in shape, with its base directed medially at the nasal surface, and the apex directed laterally at the zygomatic process. It has four surfaces and encloses a large cavity, the maxillary sinus described in Chapter 15.

The surfaces are:

- Anterior or facial,
- Posterior or infratemporal,
- Superior or orbital, and
- Medial or nasal.

### **Anterior or Facial Surface**

- 1 Anterior surface is directed forwards and laterally.
- 2 Above the incisor teeth, there is a slight depression, the *incisive fossa*, which gives origin to *depressor septi*. Incisious arises from the alveolar margin below the fossa, and the nasalis superolateral to the fossa along the nasal notch.
- 3 Lateral to canine eminence, there is a larger and deeper depression, the canine fossa, which gives origin to levator anguli oris.
- 4 Above the canine fossa, there is infraorbital foramen, which transmits infraorbital nerve and vessels (Fig. 1.28).
- 5 Levator labii superioris arises between the infraorbital margin and infraorbital foramen.
- 6 Medially, the anterior surface ends in a deeply concave border, the nasal notch, which terminates below into process which with the corresponding



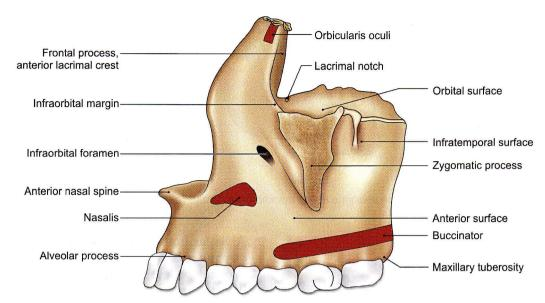

Fig. 1.28: Lateral aspect of maxilla with muscular attachments

process of opposite maxilla forms the anterior nasal spine. Anterior surface bordering the nasal notch gives origin to *nasalis* and *depressor septi*.

### Posterior or Infratemporal Surface

- 1 Posterior surface is convex and directed backwards and laterally.
- 2 It forms the anterior wall of *infratemporal fossa*, and is separated from anterior surface by the zygomatic process and a rounded ridge which descends from the process to the first molar tooth.
- 3 Near the centre of the surface open two or three alveolar canals for posterior superior alveolar nerve and vessels.
- 4 Posteroinferiorly, there is a rounded eminence, the *maxillary tuberosity*, which articulates superomedially with pyramidal process of palatine bone, and gives origin laterally to the *superficial head of medial pterygoid muscle*.
- 5 Above the maxillary tuberosity, the smooth surface forms anterior wall of *pterygopalatine fossa*, and is grooved by *maxillary nerve*.

### Superior or Orbital Surface

- 1 Superior surface is smooth, triangular and slightly concave, and forms the greater part of the *floor of orbit*.
- **2** Anterior border forms a part of infraorbital margin. Medially, it is continuous with the lacrimal crest of the frontal process.
- 3 *Posterior border* is smooth and rounded, it forms most of the anterior margin of inferior orbital fissure. In the middle, it is notched by the infraorbital groove.

- 4 Medial border presents anteriorly the lacrimal notch which is converted into nasolacrimal canal by the descending process of lacrimal bone. Behind the notch, the border articulates from before backwards with the lacrimal, labyrinth of ethmoid, and the orbital process of palatine bone (Fig. 1.29).
- 5 The surface presents infraorbital groove leading forwards to infraorbital canal which opens on the anterior surface as infraorbital foramen. The groove, canal and foramen transmit the infraorbital nerve and vessels. Near the midpoint, the canal gives off laterally a branch, the canalis sinuous, for the passage of anterior superior alveolar nerve and vessels.
- 6 *Inferior oblique muscle* of eyeball arises from a depression just lateral to lacrimal notch at the anteromedial angle of the surface.

### **Medial or Nasal Surface**

- 1 Medial surface forms a part of the *lateral wall of nose*.
- 2 Posterosuperiorly, it displays a large irregular opening of the maxillary sinus, the maxillary hiatus (Figs 1.30).
- 3 Above the hiatus, there are *parts of air sinuses* which are completed by the ethmoid and lacrimal bones.
- 4 Below the hiatus, the smooth concave surface forms a part of *inferior meatus of nose*.
- 5 Behind the hiatus, the surface articulates with perpendicular plate of palatine bone, enclosing the greater palatine canal which runs downwards and forwards, and transmits greater palatine vessels and the anterior, middle and posterior palatine nerves (Fig. 1.12).
- 6 In front of the hiatus, there is nasolacrimal groove, which is converted into the nasolacrimal canal by articulation with the descending process of lacrimal bone and the lacrimal process of inferior nasal concha. The



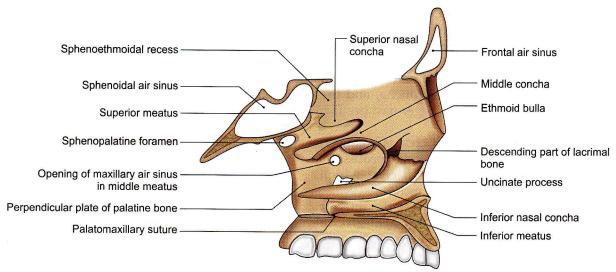

Fig. 1.29: Medial aspect of intact maxilla

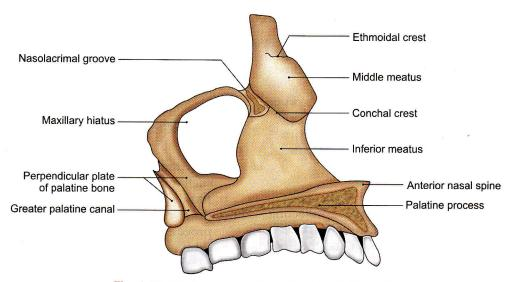

Fig. 1.30: Medial aspect of disarticulated left maxilla

canal transmits nasolacrimal duct to the inferior meatus of nose.

- 7 More anteriorly, an oblique ridge forms the *conchal crest* for articulation with the inferior nasal concha.
- 8 Above the conchal crest, the shallow depression forms a part of the *atrium of middle meatus* of nose (*see* Fig. 15.8).

### FOUR PROCESSES OF MAXILLA

### **Zygomatic Process**

The zygomatic process is a pyramidal lateral projection on which the anterior, posterior, and superior surfaces of maxilla converge. In front and behind, it is continuous with the corresponding surfaces of the body, but superiorly it is rough for articulation with the zygomatic bone.

### Frontal Process

- 1 The frontal process projects upwards and backwards to *articulate* above with the nasal margin of frontal bone, in front with nasal bone, and behind with lacrimal bone.
- 2 Lateral surface is divided by a vertical ridge, the anterior lacrimal crest, into a smooth anterior part and a grooved posterior part.

The lacrimal crest gives attachment to *lacrimal fascia* and the *medial palpebral ligament*, and is continuous below with the infraorbital margin.

The anterior smooth area gives origin to the *orbital* part of orbicularis oculi and levator labii superioris alaeque nasi. The posterior grooved area forms the anterior half of the floor of lacrimal groove (Fig. 1.45).

3 Medial surface forms a part of the lateral wall of nose.



The surface presents following features:

- a. Uppermost area is rough for articulation with ethmoid to close the anterior ethmoidal sinuses.
- b. *Ethmoidal crest* is a horizontal ridge about the middle of the process. Posterior part of the crest articulates with middle nasal concha, and the anterior part lies beneath the agger nasi (*see* Fig. 15.8).
- c. The area below the ethmoidal crest is hollowed out to form the atrium of the middle meatus.
- d. Below the atrium is the *conchal crest* which articulates with inferior nasal concha.
- e. Below the conchal crest, there lies the inferior meatus of the nose with nasolacrimal groove ending just behind the crest (*see* Fig. 15.8).

### **Alveolar Process**

- 1 The alveolar process forms half of the alveolar arch, and bears sockets for the roots of upper teeth. In adults, there are eight sockets: canine socket is deepest; molar sockets are widest and divided into three minor sockets by septa; the incisor and second premolar sockets are single; and the first premolar socket is sometimes divided into two.
- 2 *Buccinator* arises from the posterior part of its outer surface up to the first molar tooth (Fig. 1.28).
- 3 A rough ridge, the *maxillary torus*, is sometimes present on the inner surface opposite the molar sockets.

### **Palatine Process**

- 1 Palatine process is a thick horizontal plate projecting medially from the lowest part of the nasal surface. It forms a large part of the roof of mouth and the floor of nasal cavity (Fig. 1.30).
- **2** *Inferior surface* is concave, and the two palatine processes form anterior three-fourths of the bony palate. It presents numerous vascular foramina and pits for palatine glands.
  - Posterolaterally, it is marked by two anteroposterior grooves for the greater palatine vessels and anterior palatine nerves.
- 3 Superior surface is concave from side to side, and forms greater part of the floor of nasal cavity.
- 4 *Medial border* is thicker in front than behind. It is raised superiorly into the nasal crest.
  - Groove between the nasal crests of two maxillae receives lower border of vomer; anterior part of the ridge is high and is known as *incisor crest* which terminates anteriorly into the anterior nasal spine. Incisive canal traverses near the anterior part of the medial border.
- 5 *Posterior border* articulates with horizontal plate of palatine bone.
- 6 Lateral border is continuous with the alveolar process.

### **ARTICULATIONS OF MAXILLA**

- 1 Superiorly, it articulates with three bones, the nasal, frontal and lacrimal.
- 2 Medially, it articulates with five bones, the ethmoid, inferior nasal concha, vomer, palatine and opposite maxilla.
- 3 Laterally, it articulates with one bone, the zygomatic.

### **OSSIFICATION**

Maxilla ossifies in membrane from three centers, one for the maxilla proper, and two for os incisivum or *premaxilla*. The center for maxilla proper appears above the canine fossa during sixth week of intrauterine life.

Of the two premaxillary centers, the main centre appears above the incisive fossa during seventh week of intrauterine life. The second center (paraseptal or prevomerine) appears at the ventral margin of nasal septum during tenth week and soon fuses with the palatal process of maxilla. Though premaxilla begins to fuse with alveolar process almost immediately after the ossification begins, the evidence of premaxilla as a separate bone may persist until the middle decades.

### **AGE CHANGES**

- 1 At birth:
  - a. The transverse and anteroposterior diameters are each more than the vertical diameter.
  - b. Frontal process is well marked.
  - c. Body consists of a little more than the alveolar process, the tooth sockets reaching to the floor of orbit.
  - d. Maxillary sinus is a mere furrow on the lateral wall of the nose.
- 2 *In the adult:* Vertical diameter is greatest due to development of the alveolar process and increase in the size of the sinus.
- 3 *In the old*: The bone reverts to infantile condition. Its height is reduced as a result of absorption of the alveolar process.

### PARIETAL BONE

Two parietal bones form a large part of the roof and sides of vault of skull. Each bone is roughly quadrilateral in shape with its convexity directed outwards (Fig. 1.31).

### SIDE DETERMINATION

Outer surface is convex and smooth, inner surface is concave and depicts vascular markings.

Anteroinferior angle is pointed and shows a groove for anterior division of middle meningeal artery



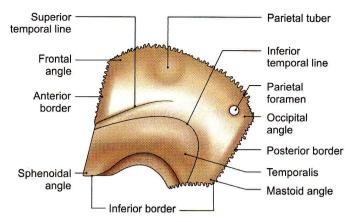

Fig. 1.31: Outer surface of left parietal bone

### **FEATURES**

Parietal bone has two surfaces, four borders, four angles

### Surfaces

- 1 Outer convex and
- 2 Inner concave surface (Fig. 1.32)

### **Borders**

- 1 Superior or sagittal
- 2 Inferior or squamosal
- 3 Anterior or frontal
- 4 Posterior or occipital

### **Four Angles**

- 1 Anterosuperior or frontal
- 2 Anteroinferior or sphenoidal

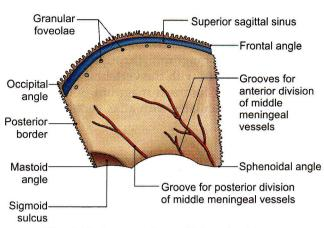

Fig. 1.32: Inner surface of left parietal bone

- 3 Posterosuperior or occipital
- 4 Posteroinferior or mastoid

At each of the 4 angles are 4 fontanelles. These are:

- 1 One anterior fontanelle, closes at 18 months.
- 2 One posterior fontanelles, closes at 3 months
- 3 Two anterolateral or sphenoidal fontanelles, close at 3 months.
- 4 Two posterolateral or mastoid fontanelles, closes at about 12 months of life.

Details can be studied from norma verticalis and norma lateralis and inner *aspect of skull cap*.

### OCCIPITAL BONE

Single occipital bone occupies posterior and inferior parts of the skull (Fig. 1.33)

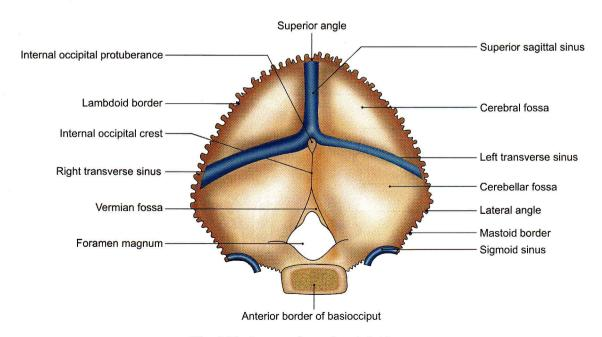

Fig. 1.33: Inner surface of occipital bone



### ANATOMICAL POSITION

It is concave forwards and encloses the largest foramen of skull, foramen, magnum, through which cranial cavity communicates with the vertebral canal.

On each side of foramen magnum is the occipital condyle which articulates with atlas vertebra.

### **Features**

Occipital bone is divided into three parts:

- 1 Squamous part above, below and behind foramen magnum
- 2 Basilar part lies in front of foramen magnum
- 3 Condylar or lateral part on each side of foramen magnum.

### **Squamous Part**

Comprises two surfaces, three angles and four borders

### Surfaces

External convex surface and internal concave surface.

### **Angles**

One superior angle and two lateral angles.

### **Borders**

Two lamboid borders in upper part and two mastoid borders in lower part.

### **Basilar Part**

The basilar part of occipital bone is called as basiocciput. It articulates with basisphenoid to form the base of skull. It is quadrilateral in shape and comprises two surfaces and four borders.

Surfaces are superior and inferior

Borders are anterior, posterior, lateral border on each side.

### **Condylar Part**

It comprises:

- Superior surface
- Inferior surface which shows occipital condyles and hypoglossal canal

The details can be read from descriptions of *norma* occipitalis and posterior cranial fossa.

### FRONTAL BONE

Frontal bone forms the forehead, most of the roof of orbit, most of the floor of anterior cranial fossa. Its parts are squamous, orbital and nasal (Fig. 1.34).

### ANATOMICAL POSITION

Squamous part of vertical and is convex forwards

Two orbital plates are horizontal thin plates projecting backwards

Nasal part is directed forwards and downwards.

### **SQUAMOUS PART**

The squamous part presents 2 surfaces, 2 borders and encloses a pair of frontal air sinuses.

### **Outer Surface**

- 1 It is smooth and shows
- 2 Frontal tuberosity
- 3 Superciliary arches
- 4 Glabella
- 5 Frontal air sinus
- 6 Metopic suture
- 7 Upper or parietal border

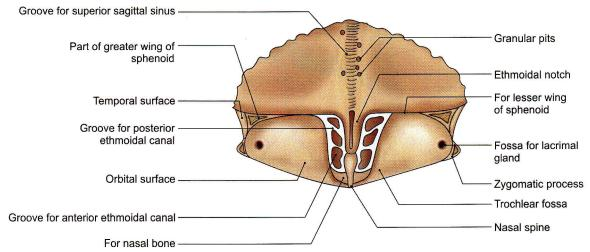

Fig. 1.34: Frontal bone from below





- 8 Lower or orbital border
- 9 Zygomatic process
- 10 Temporal line and temporal surfaces

### **Inner Surface**

It is concave and presents following features:

- 1 Sagittal sulcus
- 2 Frontal crest

### **ORBITAL PARTS (PLATES)**

Orbital plates are separated from each other by a wide gap, the ethmoidal notch.

Orbital or inferior surface of the plate is smooth and presents lacrimal fossa anterolaterally and trochlear spine anteromedially.

Ethmoidal notch is occupied by cribriform plate of ethmoid bone. On each side of notch are small air spaces which articulates with the labyrinth of ethmoid to complete ethmoidal air sinuses. At the margins are anterior and posterior ethmoidal canals.

### **NASAL PART**

Lies between two supraorbital margins

The margins of the nasal notch on each side articulate with nasal, frontal process of maxilla and lacrimal bones.

Details can be seen from descriptions of norma frontalis, norma lateralis, inner aspect of skull cap and anterior cranial fossa.

### TEMPORAL BONE

Temporal bones are situated at the sides and base of skull. It comprises following parts:

- a. Squamous part (Fig. 1.35)
- b. Petromastoid part
- c. Tympanic part
- d. Styloid process

### SIDE DETERMINATION

- Plate like squamous part is directed upwards and laterally
- Strong zygomatic process is directed forwards
- Petrous part, triangular in shape is directed medially
- External acoustic meatus, enclosed between squamous and tympanic parts is directed laterally.

### **SQUAMOUS PART**

Two surfaces: Outer and inner

Two borders: Superior and anteroinferior

### **Outer or Temporal Surface**

It is smooth and forms a part of temporal fossa

Above external acoustic meatus, there is a groove for middle temporal artery

Its posterior part presents supramastoid crest

Below the anterior end of supramastoid crest and posterosuperior to external acoustic meatus there is suprameatal triangle.

Zygomatic process springs forwards from the outer surface of squamous part. Its posterior part comprises superior and inferior surfaces. The inferior surfaces is bounded by two roots which converge at the tubercle of root of the zygoma. Anterior root projects as the articular tubercle in front of mandibular fossa.

Posterior root begins above the external acoustic meatus.

Mandibular fossa lies behind articular tubercle and consists of anterior articular part formed by squamous part of temporal bone and a posterior nonarticular portion formed by tympanic plate.

### Inner or Cerebral Surface

It is concave and shows grooves for the middle meningeal vessels. Its superior border articulates with the lower border of parietal bone. Its anteroinferior border articulates with the greater wing of sphenoid.

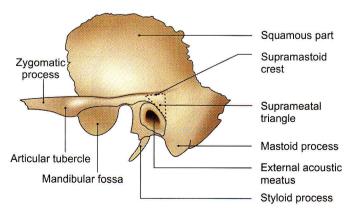

Fig. 1.35: Outer aspect of left temporal bone



### **MASTOID PART**

Mastoid part (Greek *breast*) forms posterior part of temporal bone. It has:

Two surfaces—outer and inner

Two borders—superior and posterior, and enclose the mastoid air cells. [The outer surface forms a downwards projecting conical process, the mastoid process.]

### **Two Surfaces**

The outer surface give attachment to occipitalis muscle. Mastoid foramen opens near its posterior border and transmits an emissary vein and a branch of occipital artery.

Mastoid process appears at the end of 2nd year. Lateral surface gives attachment to sternocleidomastoid, splenius capitis, and longissimus capitis (Fig. 1.14).

Medial surface of the process shows a deep mastoid notch for the origin of posterior belly of digastric. Medial to this notch is a groove for the occipital artery.

### Inner Surface

The inner surface is marked by a deep sigmoid sulcus (Fig. 1.36).

### **PETROUS PART**

Petreous part (Latin *rock*) triangular in shape. It has base, apex

Three surfaces—anterior, posterior and inferior Three borders—superior, anterior and posterior Base is fused with squamous and mastoid parts

Apex is irregular and forms posterolateral boundary of foramen lacerum.

### **Anterior Surface**

Trigeminal impression

Part forming roof of anterior part of carotid canal Arcuate eminence

Tegmen tympani lying most laterally. In the anterior part of tegmen tympani are hiatus and groove for greater petrosal nerve and a smaller hiatus and groove for the lesser petrosal nerve.

### **Posterior Surface**

Internal acoustic meatus is present here

Aqueduct of vestibule lies behind internal acoustic meatus.

### Inferior Surface

Forms part of norma basalis. It shows lower opening of carotid canal (*refer* to normal basalis for details) Jugular fossa lies behind carotid canal (Fig. 1.37).

### TYMPANIC PART

It is a curved plate of bone below squamous part and in front of mastoid process. It comprises:

### **Two Surfaces**

Anterior and posterior concave part forming anterior wall, floor and lower part of the posterior wall of external acoustic meatus.

### **Three Borders**

Lateral which forms the margin of external acoustic meatus

Upper border and lower border which in its lateral part splits to enclose the root of styloid process

### **External Acoustic Meatus**

Bony part of meatus is about 16 mm long

Its anterior wall, floor and lower part of posterior wall are formed by tympanic part. Its roof and upper half of the posterior wall are formed by the squamous part (Fig. 1.35).

Its inner end is closed by tympanic membrane.

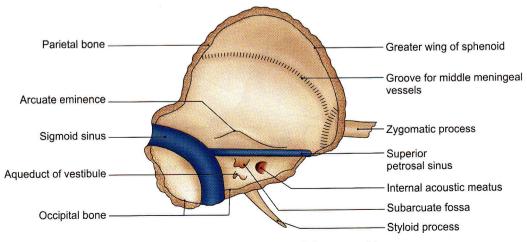

Fig. 1.36: Inner aspect of the left temporal bone

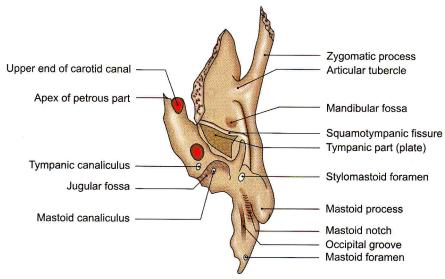

Fig. 1.37: Inferior view of the temporal bone

### STYLOID PROCESS

Styloid (Greek *pillar form*) process) long pointed process directed downwards, forwards and medially between parotid gland and internal jugular vein (Fig. 1.36).

- Its base is related to facial nerve
- Its apex is crossed by external carotid artery.
- It gives attachment to three muscles and 2 ligaments (see Chapter 8) (refer to norma lateralis for details).

### SPHENOID BONE

Sphenoid (Greek *wedge*) bone resembles a bat with outstretched wings. It comprises:

- A body in the centre (Fig. 1.38).
- Two lesser wings from the anterior part of body
- Two greater wings from the lateral part of body

 Two pterygoid (wing-like) processes, directed downwards from the junction of body and greater wings.

### **BODY OF SPHENOID**

It comprises six surfaces and enclose a pair of sphenoidal air sinuses.

### **Superior or Cerebral Surface**

It articulates with ethmoid bone anteriorly and basilar part of occipital bone posteriorly. It shows:

- 1 Jugum sphenoidale
- 2 Sulcus chiasmaticus
- 3 Tuberculum sellae
- 4 Sella turcica
- 5 Dorsum sellae
- 6 Clivus

Refer to middle cranial fossa for details.

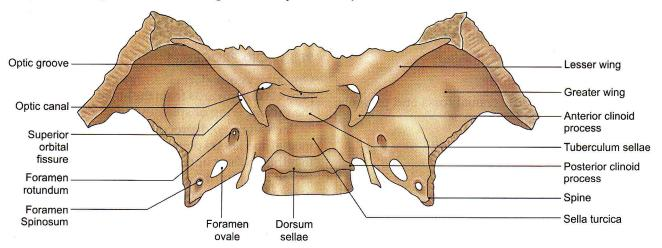

Fig. 1.38: Superior view of the sphenoid bone

# Section 1 Head and Neck



### Inferior Surface

- 1 Rostrum of sphenoid (Fig. 1.39a)
- 2 Sphenoid conchae (Fig. 1.39b)
- 3 Vaginal processes of medial pterygoid plate Refer to norma basalis for details.

### **Anterior Surface**

Sphenoidal crest articulates with perpendicular plate of ethmoid to form a small part of septum of nose

Opening of sphenoidal air sinus is seen (Fig. 1.39b)

Sphenoidal conchae close the sphenoid air sinuses leaving the openings. Each half of anterior surface has two parts: superolateral and inferomedial.

The superolateral depression articulates with labyrinth of ethmoid to complete the posterior ethmoidal air sinuses. The inferomedial smooth triangular area forms the posterior part of the root of the nose.

### **Posterior Surface**

It articulates with basilar part of occipital bone

### **Lateral Surface**

Carotid sulcus, a broad groove curved like letter 'f' for lodging cavernous sinus and internal carotid artery. Below the sulcus it articulates with greater wing of sphenoid laterally and with pterygoid process which is directed downwards.

### SPHENOIDAL AIR SINUSES

These are asymmetrical air sinuses in the body of sphenoid, and are closed by sphenoidal conchae. The sinus opens into the lateral wall of nose in the sphenoethmoidal recess above the superior concha

### **GREATER WINGS**

These are two strong processes which curve laterally and upwards from the sides of the body. Its three surfaces.

### Superior or Cerebral Surface

It forms the floor of middle cranial fossa and presents from before backwards:

- 1 Foramen rotundum (Fig. 1.39a)
- 2 Foramen ovale
- 3 Emissary sphenoidale foramen
- 4 Foramen spinosum

### **Lateral Surface**

A horizontal ridge, the infratemporal crest divides this surface into upper or temporal surface and a

lower or infratemporal surface. It is pierced by foramen ovale and foramen spinosum. Its posterior part presents spine of sphenoid. Refer to norma basalis in details.

### **Orbital Surface**

Forms the posterior wall of the lateral wall of orbit.

Its medial border bears a small tubercle for attachment of a common tendinous ring for the origin of recti muscles of the eyeball. Below the medial end of superior orbital fissure, the grooved area forms the posterior wall of the pterygopalatine fossa and is pierced by foramen rotundum (Fig. 1.39b).

Borders are surrounding the greater wing of sphenoid.

### LESSER WINGS

Lesser wings are two triangular plates projecting laterally from the anterosuperior part of the body. It comprises:

- A base forming medial end of the wing. It is connected to the body by two roots which enclose the optic canal
- Tip forms the lateral end of the wing
- Superior surface forming floor of anterior cranial
- Inferior surface forming upper boundary of superior orbital fissure.
- Anterior border articulates with the posterior border of orbital plate of frontal bone
- Posterior border is free and projects into the stem of lateral sulcus of brain. Medially it terminates in to the anterior clinoid process.

### SUPERIOR ORBITAL FISSURE

It is a triangular gap through which middle cranial fossa communicates with the orbit. The structures passing through it are put in list of foramina and structures passing through them (see Fig. 13.4).

### PTERYGOID PROCESSES

One pterygoid (Greek wing) process on each side projects downwards from the junction of the body with the greater wing of sphenoid (Fig. 1.38).

Each pterygoid process divides inferiorly into the medial and lateral pterygoid plates. The plates are fused together in their upper parts, but are separated in their lower parts by the pterygoid fissure. Posteriorly the pterygoid plates enclose a "V-shaped interval", the pterygoid fossa. The medial pterygoid plate in its upper part presents a scaphoid fossa.

Refer to norma basalis for medial and lateral pterygoid plates.





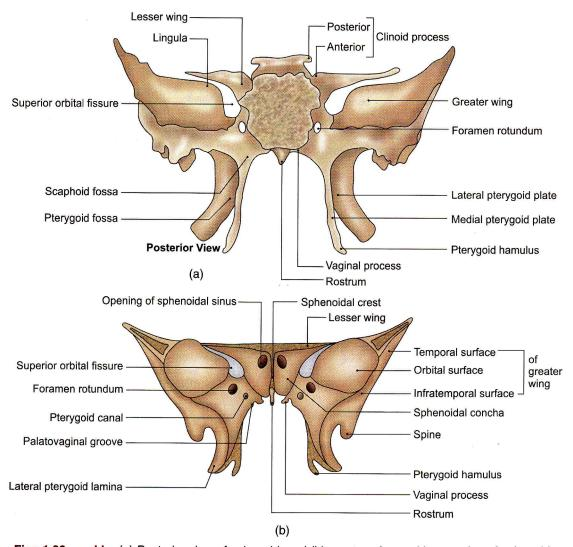

Figs 1.39a and b: (a) Posterior view of sphenoid, and (b) greater wing and lesser wing of sphenoid

### ETHMOID BONE

Ethmoid (Greek *sieve*) is a very light cuboidal bone situated in the anterior of base of cranial cavity between the two orbits. It forms:

- 1 Part of medial orbital walls
- 2 Part of nasal septum (Fig. 1.40a)
- 3 Part of roof of orbit
- 4 Lateral walls of the nasal cavity

### Ethmoid bone comprises:

- 1 Cribriform plate (Fig. 1.40b)
- 2 Perpendicular plate
- 3 A pair of labyrinth

### CRIBRIFORM PLATE

It is a horizontal perforated bony lamina, occupying ethmoidal notch of frontal bone. Contains foramina for olfactory nerve rootlets

### Crista Galli

Crista galli is a median, tooth like upward projection in the floor of anterior cranial fossa. Foramen transmitting anterior ethmoidal nerve to nasal cavity is situated by the side of crista galli.

### Perpendicular Plate

It is a thin lamina projecting downwards from the undersurface of the cribriform plate, forming upper part of nasal septum.

### Labyrinths

These are two light cubical masses situated on each side of the perpendicular plate, suspended from the undersurface of the cribriform plate (Fig. 1.40c).

Each labyrinth also encloses large number of "air cells" arranged in three groups; the anterior, middle and posterior ethmoidal air sinuses. Its surfaces are:

Anterior surface articulates with frontal process of maxilla to complete anterior ethmoidal air cells





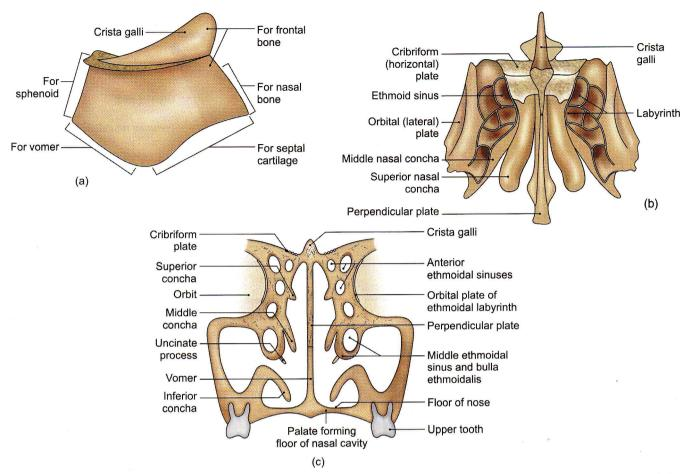

Figs 1.40a to c: (a) Articulations of perpendicular plate, (b) posterior view of the ethmoid bone, and (c) ethmoid bone articulating with neighbouring bones

- Posterior surface articulates with sphenoidal conchea to complete posterior ethmoidal air cells
- Superior surface articulates with orbital plate of frontal bone.
- Inferior surface articulates with nasal surface of maxilla.
- Lateral surface forms medial wall of orbit.
- Medial surface presents small superior nasal concha, middle nasal concha, superior meatus below superior conchea, middle meatus below middle concha.

### VOMER

Vomer (Latin *plough share*) is a single thin, flat bone forming posteroinferior part of the nasal septum. It comprises:

- Right and left surfaces marked by nasopalatine nerves which course downwards and forwards
- Superior border splits into two alae with a groove is occupied by rostrum of sphenoid (Fig. 1.41).
- Inferior border articulates with nasal crests of maxillae and palatine bones.

- Anterior, longest border articulates with perpendicular plate of ethmoid above and with septal cartilage below.
- Posterior border is free and separates the two posterior nasal openings.

### INFERIOR NASAL CONCHAE

The inferior nasal conchae are two curved bony laminae, these are horizontally placed in the lower part of lateral walls of the nose. Between this concha and floor of the nose lies the inferior meatus of the nose. It comprises 2 surfaces, 2 borders and 2 ends.

- Medial convex surface is marked by vascular grooves
- Lateral concave surface forms the medial wall of inferior meatus of the nerve.
- Superior border is irregular and articulates with maxilla, lacrimal, ethmoid and palatine bones (Fig. 1.42).
- Inferior border is free, thick and spongy.
- Posterior end is more pointed than the anterior end.



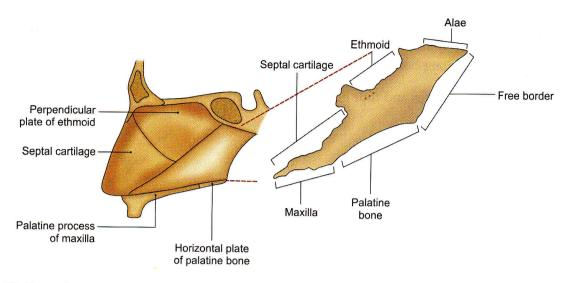

Fig. 1.41: Vomer forming posteroinferior part of the nasal septum and its various borders. Left lateral view of the vomer

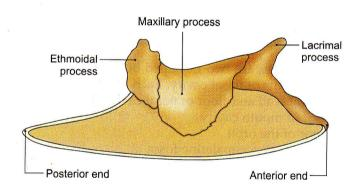

Fig. 1.42: Lateral view of the left inferior nasal concha

### ZYGOMATIC BONES

These are two small quadrilateral bones present in the upper and lateral part of face. The bone forms prominence of the cheeks. Each bone takes part in the formation of:

- Floor and lateral wall of the orbit
- Walls of temporal and infraorbital fossae Zygomatic bone comprises 3 surfaces, 5 borders and 2 processes.

### Surfaces

- 1 Lateral surface presenting zygomaticofacial foramen (Fig. 1.43a)
- 2 Temporal surface is smooth and concave and presents zygomaticotemporal foramen (Fig.1.43b).
- 3 Orbital surface is also smooth and concave one or two zygomaticoorbital foramen on this surface and this bads to zygomaticofacial and zygomatico temporal foramina (Fig. 1.20).



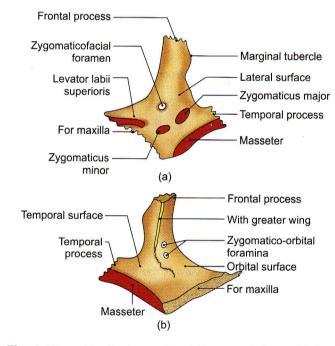

Figs 1.43a and b: Features of the left zygomatic bone. (a) Outer view, and (b) inner view

### **Borders**

- 1 Anterosuperior or orbital
- Anteroinferior or maxillary
- Posteroinferior or temporal border
- 4 Posteroinferior border
- 5 Posteromedial border.

### **Processes**

- 1 Frontal process, which is directed upwards.
- 2 Temporal process, directed backwards.



### **NASAL BONES**

Nasal bones are two small oblong bones, which form the bridge of the nerve.

Each nasal bone has two surfaces and four borders (Fig. 1.44).

### **Surfaces**

- 1 The outer surface is convex from side to side.
- **2** The inner surface is concave from side to side and is traversed by a vertical groove or anterior ethmoidal nerve.

### **Borders**

- 1 Superior border is thick and serrated and articulates with nasal part of frontal bone.
- 2 Inferior border is thin and notched and articulates with lateral nasal cartilage.
- 3 Medial border articulates with opposite nasal bone
- 4 Lateral border articulates with frontal process of maxilla.

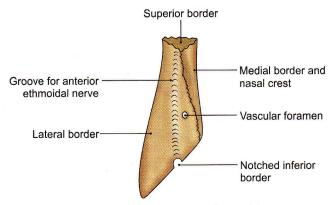

Fig. 1.44: Inner view of the left nasal bone

### LACRIMAL BONES

Lacrimal bones are extremely delicate and smallest of the skull bones. These form the anterior part of the medial part of the orbit. Each lacrimal bone comprises 2 surfaces and 4 borders.

### **Surfaces**

- 1 Lateral or orbital surface is divided by posterior lacrimal crest into anterior and posterior parts. The anterior grooved part forms posterior half of the floor of lacrimal groove for lacrimal sac. The posterior smooth part forms part of medial wall of orbit.
- 2 Medial or nasal surface forms a part of middle meatus of the nose (Fig. 1.45).

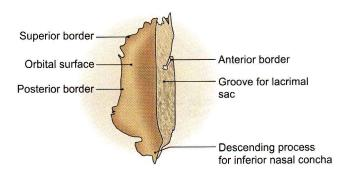

Fig. 1.45: Lateral surface of the left lacrimal bone

### **Borders**

- 1 Anterior border articulates with frontal process of maxilla.
- 2 Posterior border with orbital plate of ethmoid.
- 3 Superior border with frontal bone.
- 4 Inferior border with orbital surface of maxilla.

### **PALATINE BONES**

Palatine bones are two L-shaped bones present in the posterior part of nasal cavity. Each bone forms:

- Lateral wall and floor of nasal cavity (Fig. 1.46a).
- Roof of mouth cavity
- Floor of the orbit
- Parts of pterygopalatine fossa
   Each palatine bone has 2 plates and 3 processes.

### **Two Plates**

- 1 Horizontal plate forms posterior one-fourth part of bony palate. It has 2 surface and 4 borders (Fig. 1.46b).
- 2 Perpendicular plate of palatine bone is oblong in shape and comprises 2 surfaces and 4 borders (*refer* to norma basalis).

### **Three Processes**

### **Pyramidal Process**

Pyramidal process projects downwards from the junction of two plates. Its inferior surface is pierced by lesser palatine foramina.

### **Orbital Process**

Orbital process projects upwards and laterally from the perpendicular plate. Its orbital surface is triangular and forms the posterior part of the floor of the orbit (Fig. 1.46b).

### Sphenoidal Process

Sphenoidal process projects upwards and medially from the perpendicular plate. Its lateral surface articulates with medial pterygoid plate.







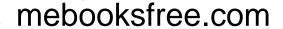

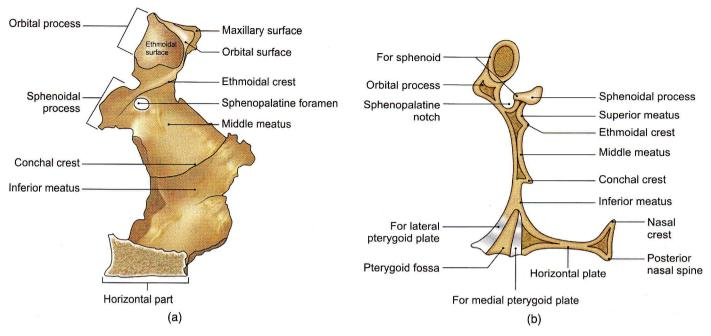

Figs 1.46a and b: (a) Medial view of the left palatine bone, and (b) various proceses of palatine bone

### HYOID BONE

The hyoid (Greek *U'shaped*) bone is U-shaped.

It develops from second and third branchial arches. It is situated in the anterior midline of the neck between the chin and the thyroid cartilage.

At rest, it lies at the level of the third cervical vertebra behind and the base of the mandible in front.

It is kept suspended in position by muscles and ligaments (Fig. 1.47).

The hyoid bone provides attachment to the muscles of the floor of the mouth and to the tongue above, to the larynx below, and to the epiglottis and pharynx behind (Fig. 1.47).

The bone consists of the central part, called the body, and of two pairs of cornua, greater and lesser.

### **Body**

It has anterior and posterior surfaces, and upper and lower borders.

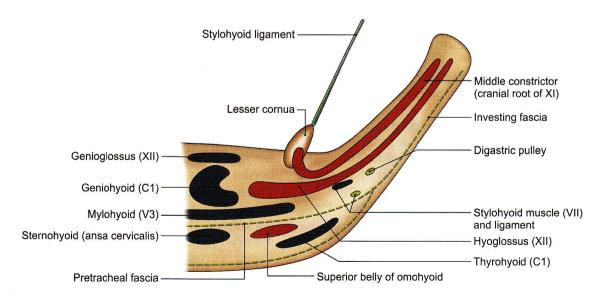

Fig. 1.47: Anterosuperior view of the left half of hyoid bone showing its attachments



The *anterior surface* is convex and is directed forwards and upwards. It is often divided by a median ridge into two lateral halves.

The *posterior surface* is concave and is directed backwards and downwards.

Each lateral end of the body is continuous posteriorly with the greater horn or cornua. However, till middle life the connection between the body and greater cornua is fibrous.

### **Greater Cornua**

These are flattened from above downwards. Each cornua tapers posteriorly, but ends in a tubercle. It has two surfaces—upper and lower, two borders—medial and lateral and a tubercle.

### **Lesser Cornua**

These are small conical pieces of bone which project upwards from the junction of the body and greater cornua. The lesser cornua are connected to the body by fibrous tissue. Occasionally, they are connected to the greater cornua by synovial joints which usually persist throughout life, but may get ankylosed.

### Attachments on the Hyoid Bone

- 1 The anterior surface of the body provides insertion to the *geniohyoid* and *mylohyoid* muscles and gives origin to a part of the *hyoglossus* which extends to the greater cornua (Fig. 1.47).
- 2 The *upper border* of the body provides insertion to the lower fibres of the genioglossi and attachment to the *thyrohyoid membrane*.

The *lower border* of the body provides attachment to the *pretracheal fascia*. In front of the fascia, the *sternohyoid* is inserted medially and the superior belly of *omohyoid* laterally.

Below the omohyoid, there is the linear attachment of the *thyrohyoid*, extending back to the lower border of the greater cornua.

The *medial border* of the greater cornua provides attachment to the *thyrohyoid membrane*, *stylohyoid muscle* and *digastric pulley*.

The *lateral border* of the greater cornua provides insertion to the thyrohyoid muscle anteriorly. The *investing fascia* is attached throughout its length.

The lesser cornua provides attachment to the *stylohyoid ligament* at its tip. The *middle constrictor* muscle arises from its posterolateral aspect extending on to the greater cornua (*see* Fig. 14.21).

### **DEVELOPMENT**

Upper part of body and lesser cornua develop from second branchial arch, while lower part of body and greater cornua develop from the third arch.

### **CLINICAL ANATOMY**

In a suspected case of murder, fracture of the hyoid bone strongly indicates throttling or strangulation.

### **CERVICAL VERTEBRAE**

### **IDENTIFICATION**

The cervical vertebrae are identified by the presence of foramina transversaria.

There are seven cervical vertebrae, out of which the third to sixth are typical, while the first, second and seventh are atypical (Fig. 1.48).

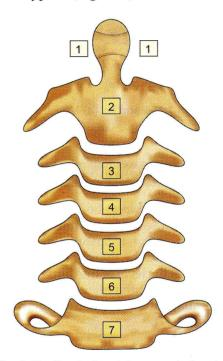

Fig. 1.48: Cervical vertebrae—anterior view

### TYPICAL CERVICAL VERTEBRA

### **Body**

- 1 The body is *small* and *broader* from side to side than from before backwards.
- **2** Its *superior surface* is concave transversely with upward projecting lips on each side. The anterior border of this surface may be bevelled.
- 3 The *inferior surface* is saddle-shaped, being convex from side to side and concave from before backwards. The lateral borders are bevelled and form synovial joints with the projecting lips of the next lower vertebra. The anterior border projects downwards and may hide the intervertebral disc.
- 4 The *anterior and posterior surfaces* resemble those of other vertebrae (Fig. 1.49).



### **Vertebral Foramen**

Vertebral foramen is larger than the body. It is triangular in shape because the pedicles are directed backwards and laterally.

### Vertebral Arch

- 1 The *pedicles* are directed backwards and laterally. The superior and inferior vertebral notches are of equal size.
- 2 The *laminae* are relatively long and narrow, being thinner above than below.
- 3 The superior and inferior articular processes form articular pillars which project laterally at the junction of pedicle and the lamina. The superior articular facets are flat. They are directed backwards and upwards. The inferior articular facets are also flat but are directed forwards and downwards.
- 4 The *transverse processes* are pierced by foramina transversaria. Each process has *anterior* and *posterior roots* which end in tubercles joined by the *costotransverse bar*. The *costal element is represented by the anterior root, anterior tubercle the costotransverse bar and the posterior tubercle*. The anterior tubercle of the sixth cervical vertebra is large and is called the *carotid tubercle* because the common carotid artery can be compressed against it.
- 5 The *spine* is short and bifid. The notch is filled up by the ligamentum nuchae (Fig. 1.49).

### Attachments and Relations

1 The anterior and posterior longitudinal ligaments are attached to the upper and lower borders of the body in front and behind, respectively. On each side of the anterior longitudinal ligament, the *vertical part of the longus colli* is attached to the anterior surface. The posterior surface has two or more foramina for passage of *basivertebral veins*.

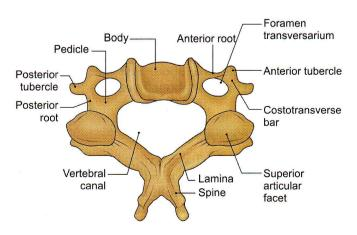

Fig. 1.49: Typical cervical vertebra seen from above

- **2** The upper borders and lower parts of the anterior surfaces of the laminae provide attachment to the *ligamenta flava*.
- 3 The foramen transversarium transmits the vertebral artery, the vertebral veins and a branch from the inferior cervical ganglion. The anterior tubercles give origin to the scalenus anterior, the longus capitis, and the oblique part of the longus colli.
- 4 The *costotransverse bars* are grooved by the *anterior primary rami* of the corresponding cervical nerves.
- 5 The posterior tubercles give origin to the scalenus medius, scalenus posterior, the levator scapulae, the splenius cervicis, the longissimus cervicis, and the iliocostalis cervicis (see Fig. 10.3).
- 6 The spine gives origin to the deep muscles of the back of the neck *interspinales*, *semispinalis thoracis and cervicis*, *spinalis cervicis*, *and multifidus* (see Figs 10.2 and 10.4).

### **OSSIFICATION**

A typical cervical vertebra ossifies from three primary and six secondary centres. There is one *primary centre* for each half of the neural arch during 9 to 10 weeks of foetal life and one for the *centrum* in 3 to 4 months of foetal life. The two halves of the neural arch fuse posteriorly with each other during the first year. Synostosis at the neurocentral synchondrosis occurs during the third year.

The *secondary centres*, *two* for the annular epiphyseal discs for the peripheral parts of the upper and lower surfaces of the body, *two* for the tips of the transverse processes, and *two* for the bifid spine appear during puberty, and fuse with the rest of the vertebra by 25 years.

### FIRST CERVICAL VERTEBRA

It is called the *atlas* (Tiltan, who supported the heavans). It can be identified by the following features:

- 1 It is ring-shaped. It has neither a body nor a spine (Fig. 1.50).
- **2** The atlas has a short anterior arch, a long posterior arch, right and left lateral masses, and transverse processes.
- 3 The *anterior arch* is marked by a median *anterior tubercle* on its anterior aspect. Its posterior surface bears an *oval facet* which articulates with the *dens* (Fig. 1.50).
- 4 The *posterior arch* forms about two-fifths of the ring and is much longer than the anterior arch. Its posterior surface is marked by a median posterior tubercle. The upper surface of the arch is marked behind the lateral mass by a *groove*.



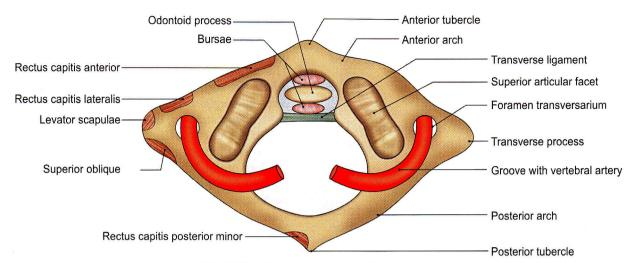

Fig. 1.50: Atlas vertebra seen from above

Each *lateral mass* shows the following important features:

- a. Its upper surface bears the *superior articular facet*. This facet is elongated (forwards and medially), concave, and is directed upwards and medially. It articulates with the corresponding condyle to form an atlanto-occipital joint.
- b. The lower surface is marked by the *inferior articular facet*. This facet is nearly circular, more or less flat, and is directed downwards, medially and backwards. It articulates with the corresponding facet on the axis vertebra to form an atlantoaxial joint.
- c. The medial surface of the lateral mass is marked by a small roughened tubercle.
- d. The *transverse process* projects laterally from the lateral mass. It is unusually long and can be felt on the surface of the neck between the angle of mandible and the mastoid process. Its long length allows it to act as an effective lever for rotatory movements of the head. The transverse process is pierced by the foramen transversarium.

### **Attachments and Relations**

- 1 The anterior tubercle provides attachment (in the median plane) to the *anterior longitudinal ligament*, and provides insertion on each side to the *upper oblique part of longus colli*.
- 2 The upper border of the anterior arch gives attachment to the anterior atlanto-occipital membrane.
- **3** The lower border of the anterior arch gives attachment to the lateral fibres of the *anterior longitudinal ligament*.
- 4 The posterior tubercle provides attachment to the *ligamentum nuchae* in the median plane and gives origin to the *rectus capitis posterior minor* on each side (Fig. 1.50).

- 5 The groove on the upper surface of the posterior arch is occupied by the *vertebral artery* and by the *first cervical nerve*. Behind the groove, the upper border of the posterior arch gives attachment to the *posterior atlanto-occipital membrane* (see Figs 10.5 and 10.6).
- **6** The lower border of the posterior arch gives attachment to the highest pair of *ligamenta flava*.
- 7 The tubercle on the medial side of the lateral mass gives attachment to the *transverse ligament of the atlas*.
- 8 The anterior surface of the lateral mass gives origin to the *rectus capitis anterior*.
- 9 The transverse process gives origin to the rectus capitis lateralis from its upper surface anteriorly, the superior oblique from its upper surface posteriorly, the inferior oblique from its lower surface of the tip, the levator scapulae from its lateral margin and lower border, the splenius cervicis, and the scalenus medius from the posterior tubercle of transverse process.

### **OSSIFICATION**

Atlas ossifies from three centres, one for each lateral mass with half of the posterior arch, one for the anterior arch. The centres for the lateral masses appear during seventh week of intrauterine life and unite posteriorly at about three years. The centre for anterior arch appears at about first year and unites with the lateral mass at about 7 years.

### SECOND CERVICAL VERTEBRA

This is called the *axis* (Latin *axile*). It is identified by the presence of the dens or odontoid (Greek *tooth*) process which is a strong, tooth-like process projecting upwards from the body. The dens is usually believed to represent the centrum or body of the atlas which has fused with the centrum of the axis (Fig. 1.51).



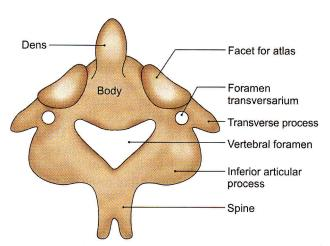

Fig. 1.51: Axis vertebra, posterosuperior view

### **Body and Dens**

- 1 The *superior surface* of the body is fused with the dens, and is encroached upon on each side by the superior articular facets. The dens articulates anteriorly with oval fact on posterior surface of the anterior arch of the atlas, and posteriorly with the transverse ligament of the atlas.
- 2 The *inferior surface* has a prominent anterior margin which projects downwards.
- 3 The *anterior surface* presents a median ridge on each side of which there are hollowed out impressions.

### Vertebral Arch

- 1 The *pedicles* are concealed superiorly by the superior articular processes. The inferior surface presents a deep and wide *inferior vertebral notch*, placed in front of the inferior articular process. The superior vertebral notch is very shallow and is placed on the upper border of the lamina, behind the superior articular process.
- **2** The *laminae* are thick and strong.
- 3 Articular facets: Each *superior articular facet* occupies the upper surfaces of the body and of the massive pedicle. Laterally, it overhangs the foramen transversarium. It is a large, flat, circular facet which is directed upwards and laterally. It articulates with the inferior facet of the atlas vertebra to form the atlantoaxial joint. Each *inferior articular facet* lies posterior to the transverse process and is directed downwards and forwards to articulate with the third cervical vertebra.
- 4 The *transverse processes* are very small and represent the true posterior tubercles only. The foramen transversarium is directed upwards and laterally (Fig. 1.51).
- 5 The *spine* is large, thick and very strong. It is deeply grooved inferiorly. Its tip is bifid, terminating in two rough tubercles.

### **Attachments**

- 1 The dens provides attachment at its apex to the *apical ligament*, and on each side, below the apex to the *alar ligaments* (see Fig. 9.12).
- **2** The anterior surface of the body receives the insertion of the *longus colli*. The *anterior longitudinal ligament* is also attached to the anterior surface.
- 3 The posterior surface of the body provides attachment, from below upwards, to the *posterior longitudinal ligament*, the *membrana tectoria* and the *vertical limb* of the *cruciate ligament*.
- **4** The laminae provide attachment to the *ligamenta flava*.
- 5 The transverse process gives origin by its tip to the *levator scapulae*, the *scalenus medius* anteriorly and the *splenius cervicis* posteriorly. The *intertransverse muscles* are attached to the upper and lower surfaces of the process.
- **6** The spine gives attachment to the *ligamentum nuchae*, the *semispinalis cervicis*, the *rectus capitis posterior major*, the *inferior oblique*, the *spinalis cervicis*, the *interspinalis and the multifidus* (see Chapter 10).

### SEVENTH CERVICAL VERTEBRA

It is also known as the *vertebra prominens* because of its long spinous process, the tip of which can be felt through the skin at the lower end of the nuchal furrow.

Its spine is thick, long and nearly horizontal. It is not bifid, but ends in a tubercle (Fig. 1.52).

The transverse processes are comparatively large in size, the posterior root is larger than the anterior. The anterior tubercle is absent. The foramen transversarium is relatively small, sometimes double, or may be entirely absent. It does not transmit the vertebral artery.

### **Attachments**

1 The tip of the *spine* provides attachment to the *ligamentum* nuchae, *trapezius*, *rhomboid minor*, *serratus* 

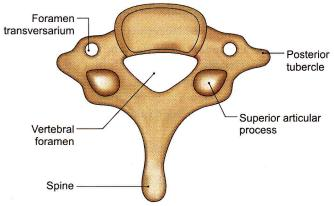

Fig. 1.52: Seventh cervical vertebra seen from above



- posterior superior, splenius capitis, semispinalis thoracis, spinalis cervicis, interspinales, and the multifidus (see Fig. 10.3).
- 2 Transverse process: The foramen transversarium usually transmits only an accessory vertebral vein. The posterior tubercle provides attachment to the suprapleural membrane. The lower border provides attachment to the levator costarum.

The anterior root of the transverse process may sometimes be separate. It then forms a *cervical rib* of variable size.

### **OSSIFICATION**

Its ossification is similar to that of a typical cervical vertebra. In addition, separate centre for each costal process appears during sixth month of intrauterine life and fuses with the body and transverse process during fifth to sixth years of life.

### **CLINICAL ANATOMY**

- The costal element of seventh cervical vertebra may get enlarged to form a cervical rib (Fig. 1.53).
- A cervical rib is an additional rib arising from the C7 vertebra and usually gets attached to the 1st rib near the insertion of scalenus anterior. If the rib is more than 5 cm long, it usually displaces the brachial plexus and the subclavian artery upwards (Fig. 1.54).
  - The symptoms are tingling pain along the inner border of the forearm and hand including weakness and even paralysis of the muscles of the palm.
- The intervertebral foramina of the cervical vertebrae, lie anterior to the joints between the articular processes. Arthritic changes in these joints, if occur, cause tiny projections or osteophytes. These osteophytes may press on the anteriorly placed cervical spinal nerves in the foramina causing pain along the course and distribution of these nerves (Fig. 1.55).
- The joints in the lateral parts of adjacent bodies of cervical vertebrae are called Luschka's joints. The osteophytes commonly occur in these joints. The cervical nerve roots lying posterolateral to these joints may get pressed causing pain along their distribution (Fig. 1.55).
- The vertebral artery coursing through the foramen transversarium lies lateral to these joints. The osteophytes of Luschka joints may cause distortion of the vertebral artery leading to

- vertebrobasilar insufficiency. This may cause vertigo, dizziness, etc.
- Prolapse of the intervertebral disc occurs at the junction of different curvatures. So the common site is lower cervical and upper lumbar vertebral region. In the cervical region, the disc involved is above or below 6th cervical vertebra. The nerve roots affected are C6 and C7. There is pain and numbness along the lateral side of forearm and hand. There may be wasting of muscles of thenar eminence.
- During judicial hanging, the odontoid process usually breaks to hit upon the vital centres in the medulla oblongata (Fig. 1.56).
- Atlas may fuse with the occipital bone. This is called occipitalization of atlas and this may at times compress the spinal cord which requires surgical decompression.
- The pharyngeal and retropharyngeal inflammations may cause decalcification of atlas vertebra. This may lead to loosening of the attachments of transverse ligament which may eventually yield, causing sudden death from dislocation of dens.
- Fractures of skull may be depressed, linear and basilar (Fig. 1.57).
- Hangman's fracture occurs due to fracture of the pedicles of axis vertebra. As the vertebral canal gets enlarged, the spinal cord does not get pressed.







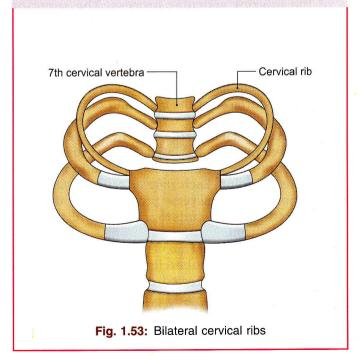

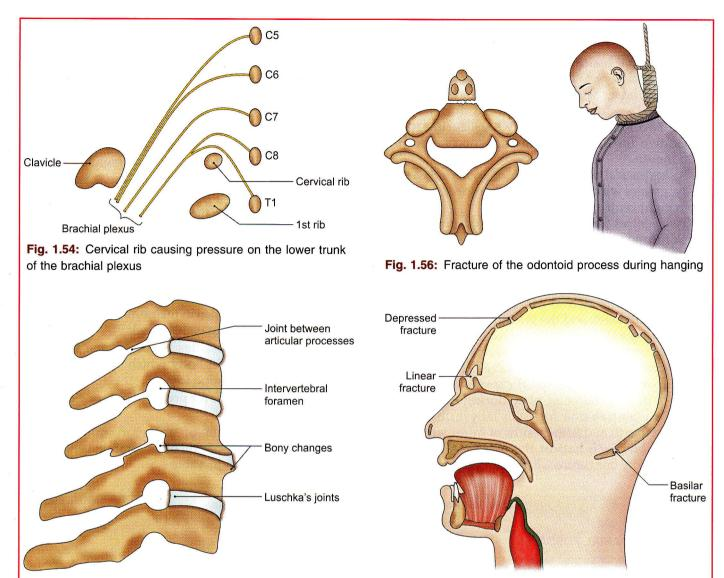

### **OSSIFICATION OF CRANIAL BONES**

Fig. 1.55: Pressure on the cervical nerve due to bony changes

Frontal: It ossifies in membrane. Two primary centres appear during eighth week near frontal eminences. At birth, the bone is in two halves, separated by a suture, which soon start to fuse. But remains of metopic suture may be seen in about 3–8% of adult skulls.

**Parietal:** It also ossifies in membrane. Two centres appear during seventh week near the parietal eminence and soon fuse with each other.

*Occipital:* It ossifies partly in membrane and partly in cartilage. The part of the bone above highest nuchal line ossifies in membrane by two centres which appear during second month of foetal life, it may remain separate as interparietal bone.

The following centres appear in cartilage:

Two centres for squamous part below highest nuchal line appear during seventh week. One Kerkring centre appears for posterior margin of foramen magnum during sixteenth week.

Fig. 1.57: Types of the fracture of the skull

Two centres one for each lateral parts appear during eighth week. One centre appears for the basilar part during sixth week.

**Temporal:** Squamous and tympanic parts ossify in membrane. Squamous part by one centre which appears during seventh week. Tympanic part from one centre which appears during third month.

Petromastoid and styloid parts ossify in cartilage. Petromastoid part is ossified by several centres which appear in cartilaginous ear capsule during fifth month. Styloid process develops from cranial end of second branchial arch cartilage. Two centres appear

Foramen spinosum

Emissary sphenoidal foramen



in it. Tympanohyal before birth and stylohyal after birth.

Sphenoid: It ossifies in two parts:

Presphenoidal part which lies in front of tuberculum sellae and lesser wings ossifies from six centres in cartilage: Two for body of sphenoid during ninth week; two for the two lesser wings during ninth week; two for the two sphenoidal conchae during fifth month.

*Postsphenoidal part* consisting of posterior part of body, greater wings and pterygoid processes ossifies from eight centres:

Two centres for two greater wings during eighth week forming the root only; two for postsphenoidal part of body during fourth month; two centres appear for the two pterygoid hamulus during third month of foetal life. These six centres appear in cartilage. Two centres for medial pterygoid plates appear during ninth week and the remaining portion of the greater wings and lateral plates ossify in membrane from the centres for the root of greater wing only.

Ethmoid: It ossifies in cartilage. Three centres appear in cartilaginous nasal capsule. One centre appears in perpendicular plate during first year of life. Two centres one for each labyrinth appear between fourth and fifth months of intrauterine life.

*Mandible:* Each half of the body is ossified in membrane by one centre which appears during sixth

week near the mental foramen. The upper half of ramus ossifies in cartilage. Ossification spreads in condylar and coronoid processes above the level of the mandibular foramen.

*Inferior nasal concha:* It ossifies in cartilage. One centre appears during fifth month in the lower border of the cartilaginous nasal capsule.

*Palatine:* One centre appears during eighth week in perpendicular plate. It ossifies in membrane.

*Lacrimal:* It ossifies in membrane. One centre appears during twelfth week.

*Nasal:* It also ossifies in membrane from one centre which appears during third month of intrauterine life.

**Vomer:** It ossifies in membrane. Two centres appear during eighth week on either side of midline. These fuse by twelfth week.

**Zygomatic:** It ossifies in membrane by one centre which appears during eighth week.

*Maxilla*: It also ossifies in membrane by three centres. One for main body which appears during sixth week above canine fossa.

Two centres appear for premaxilla during seventh week and fuse soon.

Various foramina of anterior, middle and posterior cranial fossae and other foramina with their contents are shown in Table 1.5.

Table	10. I Oranima of Skan Bories and their contents
Foramina/apertures	Contents
ANTERIOR CRANIAL FOSSA	
Groove for superior sagittal sinus	Superior sagittal sinus
Foramen caecum	Emissary vein to superior sagittal sinus from upper part of nose
Anterior ethmoidal foramen	Anterior ethmoidal nerve and vessels
Foramina of cribiform plate	Olfactory nerve rootlets
Posterior ethmoidal foramen	Posterior ethmoidal vessels
MIDDLE CRANIAL FOSSA	
Optic canal	Optic nerve and ophthalmic artery
Superior orbital fissure:	
Lateral part	Lacrimal and frontal nerves, (branches of ophthalmic nerve); trochlear nerve; superior ophthalmic vein; meningeal branch of lacrimal artery; anastomotic branch of middle meningeal artery, which anastomoses with recurrent branch of lacrimal artery.
Middle part	Upper and lower divisions of oculomotor nerve (CN III), nasociliary nerve, abducent nerve (CN VI)
Medial part	Inferior ophthalmic vein; sympathetic nerve from plexus around internal carotid artery.
Foramen rotundum	Maxillary nerve (CN V2)
Foramen ovale	Mandibular nerve (CN V3); accessory meningeal artery; lesser petrosal nerve; emissary vein connecting cavernous sinus with pterygoid plexus (male)

Table 1.5: Foramina of skull bones and their contents

(Contd...)

Middle meningeal artery and vein, meningeal branch of mandibular nerve (CN V3)

Emissary vein connecting cavernous sinus with pterygoid plexus of veins





Table 1.5: Foramina of skull bones and their contents (Contd)				
Foramina/apertures	Contents			
Foramen lacerum	During life, the foramen is filled with cartilage			
	No significant structure passes through it; internal carotid artery and nerve plexus pass across its superior end; nerve to pterygoid canal passes through its anterior was meningeal branch of ascending pharyngeal artery and emissary vein pass through it			
Carotid canal	Internal carotid artery and nerve plexus (sympathetic)			
Groove for lesser petrosal nerve	Lesser petrosal nerve			
Groove for greater petrosal nerve	Greater petrosal nerve			
POSTERIOR CRANIAL FOSSA				
Foramen magnum	Lowest part of medulla oblongata and three meninges; vertebral arteries; spinal root of CN XI; anterior and posterior spinal arteries; apical ligament; vertical band of cruciat ligament and membrana tectoria.			
Jugular foramen	CN IX; X; XI; inferior petrosal and sigmoid sinuses; meningeal branches of ascendin pharyngeal and occipital arteries.			
Hypoglossal canal/anterior condylar canal	CN XII			
Internal acoustic meatus	CN VII; VIII and labyrinthine vessels			
External opening of vestibular aqueduct	Endolymphatic duct			
Posterior condylar canal	Emissary vein connecting sigmoid sinus with the suboccipital venous plexus			
Mastoid foramen	Mastoid emissary vein and meningeal branch of occipital artery			
OTHER FORAMINA				
External acoustic meatus	Air waves			
External nasal foramen	External nasal nerve			
Greater palatine foramen	Greater palatine vessels; anterior palatine nerve			
ncisive canal	Greater palatine vessels; terminal part of nasopalatine nerve			
Inferior orbital fissure	Zygomatic nerve; orbital branches of pterygopalatine ganglion; infraorbital nerve an vessels			
nfraorbital foramen	Infraorbital nerve and vessels			
Lesser palatine foramen	Middle and posterior palatine nerves			
Mandibular foramen/canal	Inferior alveolar nerve and vessels			
Mandibular notch	Masseteric nerve and vessels			
Mastoid canaliculus	Auricular branch of vagus nerve			
Mental foramen	Mental nerve and vessels			
Palatinovaginal canal	Pharyngeal branch from pterygopalatine ganglion; pharyngeal branch of maxillar artery			
Parietal foramen	Emissary vein from scalp to superior sagittal sinus			
Petrotympanic fissure	Chorda tympanic nerve and anterior tympanic artery.			
Pterygoid canal	Nerve to pterygoid canal and vessels			
Pterygomaxillary fissure	Maxillary nerve			
Pterygopalatine fossa	Pterygopalatine ganglion			
Stylomastoid foramen	Facial nerve; stylomastoid branch of posterior auricular artery.			
Supraorbital foramen	Supraorbital nerve and vessels			
Tympanic canaliculus	Tympanic branch of glossopharyngeal nerve			

Tympanomastoid fissure Auricular branch of vagus nerve
Vomerovaginal canal Branch of pharyngeal nerve and vessels

Zygomatic foramen Zygomatic nerve
Zygomaticofacial foramen Zygomaticofacial nerve
Zygomaticotemporal foramen Zygomaticotemporal nerve



### **FACTS TO REMEMBER**

- 8 bones in the skull and 14 facial bones make up the skull.
- Most of the joints are 'suture' type of joints. The joint between teeth and gums is gomphosis. There is a pair of temporomandibular joint, which is of synovial variety.
- The bony ossicles are malleus, incus and stapes and are "bone within bone", as these are present in the petrous temporal bone. Between these three ossicles are two synovial joints.
- Diploe veins contain manufactured RBCs, granulocytes and platelets. These drain into the neighbouring veins.
- Paranasal sinuses give resonance to the voice, besides humidifying and warming up the inspired air.

### CLINICOANATOMICAL PROBLEM

A young woman complains of pain and numbness along the lateral side of forearm and hand, with wasting of the muscles of thenar eminence

- · Why is there pain in forearm and hand with no injury to the affected area?
- Why are thenar muscles getting weaker?

Ans: There is no obvious injury in the hand or forearm. These symptoms are nervous in nature. One has to look for the nerve root which supply this area, The nerve root is cervical 6. Feel the cervical spine for any pain. An X-ray/CT scan may reveal prolapse of the intervertebral disc between C6 and C7 vertebrae compressing the cervical 6 nerve root. These root form part of lateral cutaneous nerve of forearm, and median nerves. Since median nerve (C6) supplies thenar muscles, there is wasting/ weakness of these muscles. As lateral cutaneous nerve of forearm is pressed, there is numbness on lateral side of forearm and hand.

### MULTIPLE CHOICE QUESTIONS

- 1. Which of the following structure does not pass through foramen magnum?
  - a. Accessory pharyngeal artery
  - b. Vertebral artery
  - c. Spinal accessory nerve
  - d. Vertical band of cruciate ligament
- 2. Which of the following nerve does not pass through jugular foramen?
  - a. Vagus
- b. Hypoglossal
- c. Glossopharyngeal d. Accessory

- 3. Which is the thickest boundary of the orbit?
  - a. Lateral
- b. Medial
- c. Roof
- d. Floor
- 4. Which bone is not a "bone within the bone" in petrous temporal bone?
  - a. Malleus
- b. Hyoid

- c. Incus
- d. Stapes
- 5. Which of the parasympathetic ganglia does not have a secretomotor root?
  - a. Submandibular
- b. Pterygopalatine
- c. Otic
- d. Ciliary

### **ANSWERS**

1. a 2. b 3. a

4. b

5. d

# Scalp, Temple and Face

Kiss is the anatomical juxtaposition of two orbicularis oris in a state of contraction

### INTRODUCTION

Face is the most prominent part of the body. Facial muscles, being the muscles of facial expression, express a variety of emotions like happiness, joy, sadness, anger, frowning, grinning, etc. The face, therefore, is an *index of mind*. One's innerself is expressed by the face itself as it is controlled by the higher centres.

Use of cosmetics should be limited because of their ill-effects and the tendency to cause allergic reactions. Cosmetics try to enhance the external beauty only temporarily. The real beauty of good and helping nature comes from within which no cosmetic can match.

### FEATURES THAT CAN BE IDENTIFIED

- 1 The *forehead* is the part of the face between the hairline of adolescent's scalp and the eyebrows. The superolateral prominence of the forehead is known as the *frontal eminence*.
- 2 Identify the following in relation to the nose: The prominent ridge separating the right and left halves of the nose is called the *dorsum*. The upper narrow end of the nose just below the forehead, is the *root of* the nose. The lower end of the dorsum is in the form of a somewhat rounded *tip*. At the lower end of the nose, we see the right and left *nostrils* or *anterior nares*. The two nostrils are separated by a soft median partition called the *columella*. This is continuous with the *nasal septum* which separates the two nasal cavities. Each nostril is bounded laterally by the *ala*.
- 3 The *palpebral fissure* is an elliptical opening between the two eyelids. The lids are joined to each other at the medial and lateral angles or *canthi* of the eye. The free margin of each eyelid has eyelashes or cilia arranged along its outer edge (Fig. 2.1).

Through the palpebral fissure are seen:

- a. The opaque sclera or white of the eye.
- b. The transparent circular *cornea* through which the coloured iris and the dark circular *pupil* can be seen.

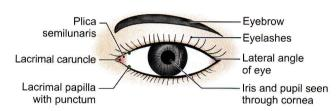

Fig. 2.1: Some features to be seen on the face around the left eye

The eyeballs are lodged in bony sockets, called the *orbits*.

The *conjunctiva* is a moist, transparent membrane. The part which covers the anterior surface of the eyeball is the *bulbar conjunctiva*, and the part lining the inner surfaces of the lids is the *palpebral conjunctiva*. The line along which the bulbar conjunctiva becomes the palpebral conjunctiva is known as the *conjunctival fornix*. The space between the two is the *conjunctival* sac.

- 4 The *oral fissure* or mouth is the opening between the upper and lower *lips*. It lies opposite the cutting edges of the upper incisor teeth. The angle of the mouth usually lies just in front of first upper premolar tooth. Each lip has a *red margin* at mucocutaneous junction and a *dark margin*, with a nonhairy thin skin intervening between the two margins. The lips normally close the mouth along their red margins. The *philtrum* is the median vertical groove on the upper lip.
- 5 The *external ear* is made up of two parts: a superficial projecting part, called the *auricle or pinna*; and a deep canal, called the *external acoustic meatus*. The mobile auricle helps in catching the sound waves, and is a characteristic feature of mammals. Details of the structure of the auricle will be considered later.
- 6 The *supraorbital margin* lies beneath the upper margin of the eyebrow. The supraorbital notch is palpable at the junction of the medial one-third with the lateral two-thirds of the supraorbital margin. A vertical line drawn from the supraorbital notch to the base of the



mandible, passing midway between the lower two premolar teeth, crosses the infraorbital foramen 5 mm below the infraorbital margin, and the mental foramen midway between the upper and lower borders of the mandible.

7 The *superciliary* arch is a curved bony ridge situated immediately above the medial part of each supraorbital margin. The *glabella* is the median elevation connecting the two superciliary arches, and corresponds to elevation between the two eyebrows.

### SCALP AND SUPERFICIAL TEMPORAL REGION

### DISSECTION

Place 2–3 wooden blocks under the head to raise it about 10–12 cm from the table. Give a median incision in the skin of scalp extending from root of the nose (i), to the prominent external occipital protuberance (ii) (Fig. 2.2). Give a coronal incision across the previous incision from root of one auricle to the other (iii). Extend the incision from the auricles to the mastoid process posteriorly (iv), and to root of zygoma anteriorly (v), Reflect the skin in four flaps. Usually the skin is so adherent to the subjacent connective tissue and aponeurotic layers that these all come off together. Dissect the layers, including the nerves, vessels, lymphatics and identify these structures in the cadaver.

### **DEFINITION**

The soft tissues covering the cranial vault form the scalp (Fig. 2.3).

### **EXTENT OF SCALP**

Anteriorly, supraorbital margins; posteriorly, external occipital protuberance and superior nuchal lines; and on each side, the superior temporal lines.

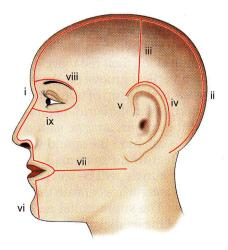

Fig. 2.2: Lines of dissection for scalp, face and eyelids

### **STRUCTURE**

Conventionally, the superficial temporal region is studied with the scalp, and the following description, therefore, will cover both the regions.

The scalp is made up of five layers (mnemonic **SCALP**)

- a. Skin
- b. Superficial fascia (Connective tissue)
- c. Deep fascia in the form of the epicranial aponeurosis or galea aponeurotica with the occipitofrontalis muscle
- d. Loose areolar tissue
- e. Pericranium (Figs 2.3a and b).

The *skin* is thick and hairy. It is adherent to the epicranial aponeurosis through the dense superficial fascia, as in the palms and soles.

The *subcutaneous* or *superficial fascia* is more fibrous and dense in the centre than at the periphery of the head.

It binds the skin to the subjacent aponeurosis, and provides the proper medium for passage of vessels and nerves to the skin.

The *occipitofrontalis muscle* has two bellies, occipital or occipitalis and frontal or frontalis, both of which are inserted into the epicranial aponeurosis. The *occipital bellies* are small and separate. Each arises from the lateral two-thirds of the superior nuchal line, and is supplied by the *posterior auricular* branch of the *facial nerve*.

The *frontal bellies* are longer, wider and partly united in the median plane. Each arises from the skin of the forehead, mingling with the orbicularis oculi and the corrugator supercilli. It is supplied by the *temporal branch* of the facial nerve (*see* Fig. 1.6).

The muscle raises the eyebrows and causes horizontal wrinkles in the skin of the forehead (Fig. 2.4).

The *epicranial aponeurosis*, or galea aponeurotica is freely movable on the pericranium along with the overlying and adherent skin and fascia (Figs 2.3a and 2.9). Anteriorly, it receives the insertion of the frontalis, posteriorly, it receives the insertion of the occipitalis and is attached to the external occipital protuberance, and to the highest nuchal lines in between the occipital bellies. On each side, the aponeurosis is attached to the superior temporal line, but sends down a thin expansion which passes over the temporal fascia and is attached to the zygomatic arch (Fig. 2.3b).

First three layers of scalp are called *surgical layers of* the scalp, These are called as scalp proper also.

The fourth layer of the scalp, is made up of *loose* areolar tissue. It extends anteriorly into the eyelids (Fig. 2.4) because the frontalis muscle has no bony attachment; posteriorly to the highest and superior





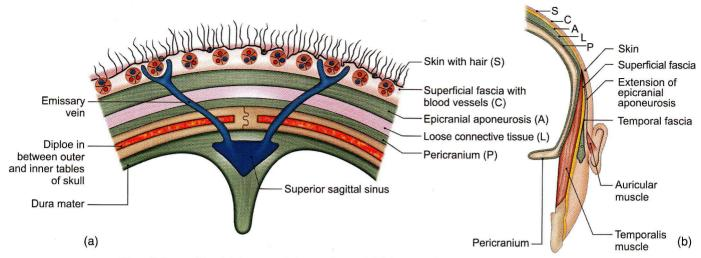

Figs 2.3a and b: (a) Layers of the scalp, and (b) layers of superficial temporal region



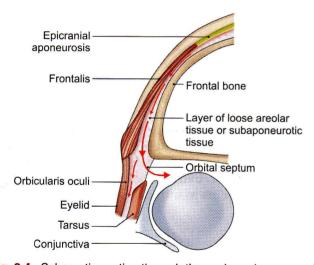

**Fig. 2.4:** Schematic section through the scalp and upper eyelid to show how fluids can pass from the subaponeurotic space or layer of loose areolar tissue of the scalp into the eyelid, and into the subconjunctival area. Note that this is possible because the frontalis muscle has no bony attachment

nuchal lines; and on each side to the superior temporal lines. It gives passage to the emissary veins which connect extracranial veins to intracranial venous sinuses (Fig. 2.3a).

The fifth layer of the scalp, called the *pericranium*, is loosely attached to the surface of the bones, but is firmly adherent to their sutures where the sutural ligaments bind the pericranium to the endocranium (Fig. 2.3a).

### SUPERFICIAL TEMPORAL REGION

It is the area between the superior temporal line and the zygomatic arch. This area contains the following 6 layers:

- 1 Skin
- 2 Superficial fascia
- 3 Thin extension of epicranial aponeurosis which gives origin to extrinsic muscles of the auricle,
- 4 Temporal fascia
- 5 Temporalis muscle (Fig. 2.3b)
- 6 Pericranium.

Tempus means time. Greying of hair first starts here.

### Arterial Supply of Scalp and Superficial Temporal Region

In front of the auricle, the scalp is supplied from before backwards by the:

- Supratrochlear;
- Supraorbital;
- Superficial temporal arteries (Fig. 2.5).

The first two are branches of the ophthalmic artery which in turn is a branch of the internal carotid artery. The superficial temporal is a branch of the external carotid artery.

Behind the auricle, the scalp is supplied from before backwards by the:

- Posterior auricular;
- Occipital arteries, both of which are branches of the external carotid artery.

Thus, the scalp has a *rich blood supply* derived from both the internal and the external carotid arteries, the two systems anastomosing over the temple.

### **Venous Drainage**

The veins of the scalp accompany the arteries and have similar names. The *supratrochlear* and *supraorbital* veins unite at the medial angle of the eye forming the *angular* vein which continues down as the *facial* vein.



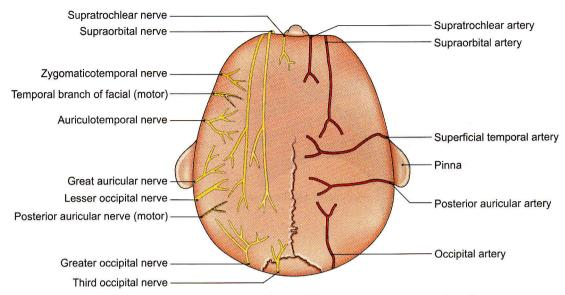

Fig. 2.5: Arterial and nerve supply of scalp and superficial temporal region

The *superficial temporal vein* descends in front of the tragus, enters the parotid gland, and joins the maxillary vein to form the *retromandibular* vein. This vein divides into two divisions.

The anterior division of the retromandibular vein unites with the facial vein to form the common facial vein which drains into the internal jugular vein.

The posterior division of the retromandibular vein unites with the *posterior auricular vein* to form the *external jugular vein* which ultimately drains into the

subclavian vein. The occipital veins terminate in the suboccipital venous plexus (Fig. 2.6).

Emissary veins connect the extracranial veins with the intracranial venous sinuses to equalise the pressure. The parietal emissary vein passes through the parietal foramen to enter the superior sagittal sinus. The mastoid emissary vein passes through the mastoid foramen to reach the sigmoid sinus. Remaining emissary veins are shown in Table 1.1. Extracranial infections may spread through these veins to intracranial venous sinuses.

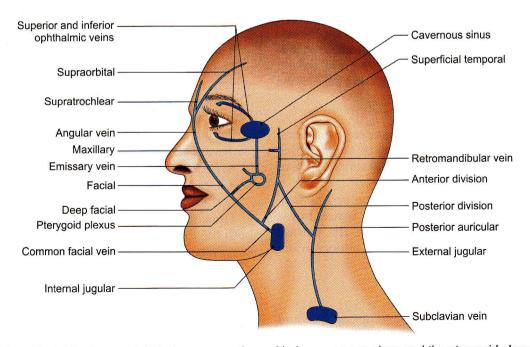

Fig. 2.6: The veins of the face and their deep connections with the cavernous sinus and the pterygoid plexus of veins



Diploic veins start from the cancellous bone within the two tables of skull. These carry the newly formed blood cells into the general circulation. These are four veins on each side (*see* Fig. 1.17).

The frontal diploic vein emerges at the supraorbital notch open into the supraorbital vein. Anterior temporal diploic vein ends in anterior deep temporal vein or sphenoparietal sinus. Posterior temporal diploic vein ends in the transverse sinus. The occipital diploic vein opens either into the occipital vein, or into the transverse sinus near the median plane (see Table 1.2).

### Lymphatic Drainage

The anterior part of the scalp drains into the preauricular or parotid lymph nodes, situated on the surface of the parotid gland. The posterior part of the scalp drains into the posterior auricular or mastoid and occipital lymph nodes.

### **Nerve Supply**

The scalp and temple are supplied by ten nerves on each side. Out of these five nerves (four sensory and one motor) enter the scalp in front of the auricle. The remaining five nerves (again four sensory and one motor) enter the scalp behind the auricle (Fig. 2.5 and Table 2.1).

# Table 2.1: Nerves of the scalp and superficial temporal region

In front of auricle Sensory nerves

- Supratrochlear, branch of the frontal (ophthalmic division of trigeminal nerve)
- Supraorbital, branch of frontal (ophthalmic division of trigeminal nerve)
- Zygomaticotemporal, branch of zygomatic nerve (maxillary division of trigeminal nerve)
- Auriculotemporal branch of mandibular division of trigeminal nerve

Motor nerve

 Temporal branch of facial nerve Behind the auricle Sensory nerves

- Posterior division of great auricular nerve (C2, C3) from cervical plexus
- Lesser occipital nerve (C2), from cervical plexus
- Greater occipital nerve (C2, dorsal ramus)
- Third occipital nerve (C3, dorsal ramus)

Motor nerve

 Posterior auricular branch of facial nerve

### **CLINICAL ANATOMY**

- Wounds of the scalp do not gape unless the epicranial aponeurosis is divided transversely.
- Because of the abundance of sebaceous glands, the scalp is a common site for sebaceous cysts (Fig. 2.7).

- Wounds of the scalp bleed profusely because the vessels are prevented from retracting by the fibrous fascia. Bleeding can be arrested by applying pressure above the ears by a tight cotton bandage against the bone.
- Because of the density of fascia, subcutaneous haemorrhages are never extensive, and the inflammations in this layer cause little swelling but much pain.
- Because the pericranium is adherent to sutures, collections of fluid deep to the pericranium known as *cephalhaematoma* take the shape of the bone concerned.
- The layer of loose areolar tissue is known as the *dangerous area of the scalp* because the emissary veins, which course here may transmit infection from the scalp to the cranial venous sinuses (Fig. 2.3a).
- Collection of blood in the layer of loose connective tissue causes generalised swelling of the scalp. The blood may extend anteriorly into the root of the nose and into the eyelids, as frontalis muscle has no bony origin causing black eye (Fig. 2.8). The posterior limit of such haemorrhage is not seen. If bleeding is due to local injury, the posterior limit of haemorrhage is seen.
- Because of the spread of blood, compression of brain is not seen and so this layer is also called safety layer.
- Since the blood supply of scalp and superficial temporal region is very rich; avulsed portions need not be cut away. They can be replaced in position and stitched: they usually take up and heal well.

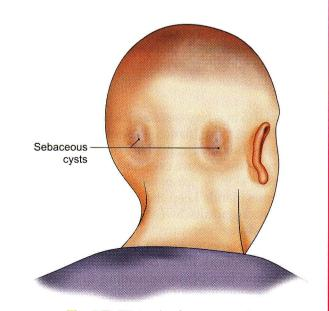

Fig. 2.7: Bilateral sebaceous cysts





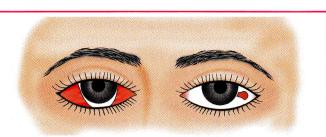

**Fig. 2.8:** Right eye—black eye due to injury to the scalp; left eye—black eye due to local injury

#### **FACE**

#### DISSECTION

Give a median incision from the root of nose, across the dorsum of nose, centre of philtrum of upper lip, to centre of lower lip to the chin (vi). Give a horizontal incision from the angle of the mouth to posterior border of the mandible (vii). Reflect the lower flap towards and up to the lower border of mandible (Fig. 2.2; line with dots). Direct and reflect the upper flap till the auricle. Subjacent to the skin, the facial muscles are directly encountered as these are inserted in the skin. Identify the various functional groups of facial muscles.

Trace the various motor branches of facial nerve emerging from the anterior border of parotid gland to supply these muscles. Amongst these motor branches on the face are the sensory branches of the three divisions of the trigeminal nerve. Try to identify all these with the help of their course given in the text (Fig. 2.18).

#### **Features**

The face, or countenance, extends superiorly from the adolescent position of hairline, inferiorly to the chin and the base of the mandible, and on each side to the auricle. The forehead is, therefore, common to both the face and the scalp.

#### SKIN

- 1 The facial skin is *very vascular*. Rich vascularity makes the face blush and blanch. Wounds of the face bleed profusely but heal rapidly. The results of plastic surgery on the face are excellent for the same reason.
- 2 The facial skin is *rich in sebaceous and sweat glands*. Sebaceous glands keep the face oily, but also cause *acne* in young adults. Sweat glands help in regulation of the body temperature.
- 3 Laxity of the greater part of the skin facilitates rapid spread of oedema. Renal oedema appears first in the eyelids and face before spreading to other parts of the body.
- 4 Boils in the nose and ear are acutely painful due to the *fixity* of the skin to the underlying cartilages.

5 Facial skin is very *elastic and thick* because the facial muscles are inserted into it. The wounds of the face, therefore, tend to gape.

#### SUPERFICIAL FASCIA

It contains: (i) The facial muscles, all of which are inserted into the skin, (ii) the vessels and nerves, to the muscles and to the skin, and (iii) a variable amount of fat. Fat is absent from the eyelids, but is well developed in the cheeks, forming the buccal pads that are very prominent in infants in whom they help in sucking.

The *deep fascia is absent* from the face, except over the parotid gland where it forms the parotid fascia, and over the buccinator where it forms the *buccopharyngeal fascia*.

#### **FACIAL MUSCLES**

The facial muscles, or the muscles of facial expression, are subcutaneous muscles. They bring about different facial expressions. These have small motor units.

*Embryologically,* they develop from the mesoderm of the second branchial arch, and are, therefore, supplied by the facial nerve.

Morphologically, they represent the best remnants of the panniculus carnosus, a continuous subcutaneous muscle sheet seen in some animals. All of them are inserted into the skin.

*Topographically,* the muscles are grouped under the following six heads.

Functionally, most of these muscles may be regarded primarily as regulators of the three openings situated on the face, namely the palpebral fissures, the nostrils and the oral fissure. Each opening has a single sphincter, and a variable number of dilators. Sphincters are naturally circular and the dilators radial in their arrangement. These muscles are better developed around the eyes and mouth than around the nose (Table 2.2).

Table 2.2:	Functional g	roups of facial muscles
Opening	Sphincter	Dilators
A. Palpebral fissure	Orbicularis oculi	<ol> <li>Levator palpebrae superioris</li> <li>Frontalis part of occipitofrontalis</li> </ol>
B. Oral fissure	Orbicularis oris	All the muscles around the mouth, except the orbicularis oris the sphincter, and the mentalis which does not mingle with orbicularis oris (see above)
C. Nostrils	Compressor naris	<ol> <li>Dilator naris</li> <li>Depressor septi</li> <li>Medial slip of levator labii superioris alaeque nasi</li> </ol>



#### Muscle of the Scalp

Occipitofrontalis described in scalp

#### Muscles of the Auricle

Situated around the ear

- 1 Auricularis anterior
- 2 Auricularis superior
- 3 Auricularis posterior

These are vestigeal muscles

#### Muscles of the Eyelids/Orbital Openings

- 1 Orbicularis oculi (Fig. 2.9 and Table 2.3)
- 2 Corrugator (Latin *to wrinkle*) supercilii (Fig. 2.9 and Table 2.3)
- 3 Levator palpebrae superioris (an extraocular muscle, supplied by sympathetic fibres and the third cranial nerve) is described in Chapter 13.

#### Muscles of the Nose

- 1 Procerus (Fig. 2.9)
- 2 Compressor naris.

- 3 Dilator naris
- 4 Depressor septi

#### Muscles around the Mouth

- 1 Orbicularis oris (Fig. 2.9)
- 2 Buccinator (Latin cheek) (Fig. 2.10)
- 3 Levator labii superioris alaeque nasi (Fig. 2.10)
- 4 Zygomaticus major (Fig. 2.9)
- 5 Levator labii superioris
- 6 Levator anguli oris
- 7 Zygomaticus minor
- 8 Depressor anguli oris (Fig. 2.10)
- 9 Depressor labii inferioris
- 10 Mentalis (Latin chin)
- 11 Risorius (Latin laughter)

#### Muscles of the Neck

Platysma (Greek broad)

Details of the other muscles are given in Table 2.3.

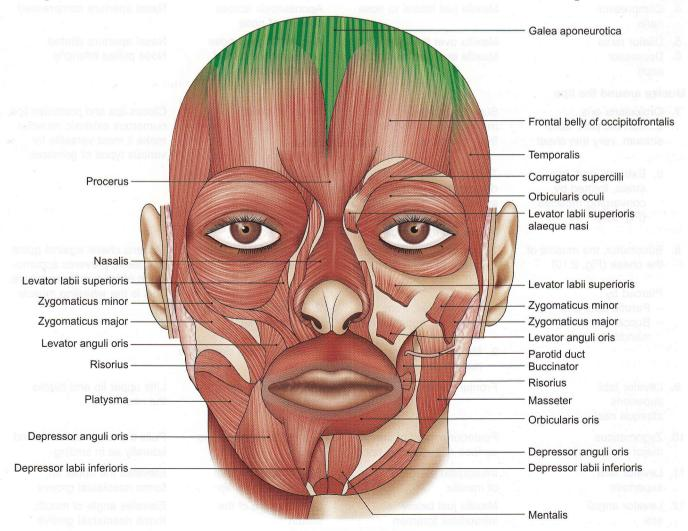

Fig. 2.9: The facial muscles



Table 2.3: The facial muscles				
Nar	ne	Origin	Insertion	Actions
Muscles of eyelid/orbital opening				
1.	Corrugator supercilii (Fig. 2.9)	Medial end of superciliary arch	Skin of mid-eyebrow	Vertical lines in forehead, as in frowning
2.	Orbicularis oculi (Fig. 2.9) a. Orbital part, on and around the orbital margin	Medial part of medial palpe- bral ligament, frontal process of maxilla and nasal part of frontal bone	Concentric rings return to the point of origin	Protects eye from bright light, wind and rain. Cause forceful closure of eyelids
	b. Palpebral part, in the lids	Lateral part of medial palpebral ligament	Lateral palpebral raphe	Closes lids gently as in blinking and sleeping
	c. Lacrimal part, lateral and deep to the lacrimal sac	Lacrimal fascia and posterior lacrimal crest, forms sheath for lacrimal sac	Pass laterally in front of tarsal plates of eyelids to the lateral palpebral raphe	Dilates lacrimal sac for sucking of lacrimal fluid into the sac, directs lacrimal puncta into lacus lacrimalis; supports the lower lid
Mus	scles around nasal opening			
3.	Procerus	Nasal bone and upper part of lateral nasal cartilage	Skin of forehead between eyebrows and on bridge of the nose	Causes transverse wrinkles
4.	Compressor naris	Maxilla just lateral to nose	Aponeurosis across dorsum of nose	Nasal aperture compressed
-	Dilator naris Depressor septi	Maxilla over the lateral incisor Maxilla over the medial incisor	Alar cartilage of nose Lower mobile part of nasal septum	Nasal aperture dilated Nose pulled inferiorly
Mu	cles around the lips			. *
7.	Orbicularis oris a. Intrinsic part, deep stratum, very thin sheet	Superior incisivus, from maxilla; inferior incisivus, from mandible	Angle of mouth	Closes lips and protrudes lips, numerous extrinsic muscles make it most versatile for various types of grimaces
	b. Extrinsic part, two strata, formed by converging muscles (Fig. 2.9)	Thickest middle stratum, derived from buccinator; thick superficial stratum, derived from elevators and depressors of lips and their angles	Lips and the angle of the mouth	
8.	Buccinator, the muscle of the cheek (Fig. 2.10)	Upper fibres, from maxilla opposite molar teeth	Upper fibres, straight to the upper lip	Flattens cheek against gums and teeth; prevents accumulation of food in the vestibule. This is the <i>whistling muscle</i>
	<ul><li>Parotid duct and</li><li>Buccal branch of mandibular nerve.</li></ul>	Lower fibres, from mandible, opposite molar teeth	Lower fibres, straight to the lower lip	The leader whomag maces
		<ol><li>Middle fibres, from pterygo- mandibular raphe</li></ol>	3. Middle fibres decussate	
9.	Levator labii superioris alaeque nasi	Frontal process of maxilla	Upper lip and alar cartilage of nose	Lifts upper lip and dilates the nostril
10.	Zygomaticus major	Posterior aspect of lateral surface of zygomatic bone	Skin at the angle of the mouth	Pulls the angle upwards and laterally as in smiling
11.	Levator labii superioris	Infraorbital margin of maxilla	Skin of upper lateral half of the upper lip	Elevates the upper lip, forms nasolabial groove
12.	Levator anguli	Maxilla just below infraorbital foremen	Skin of angle of the mouth	Elevates angle of mouth, forms nasolabial groove



	 Table 2.3: The facial	muscles (Contd)	
Name	Origin	Insertion	Actions
13. Zygomaticus minor	Anterior aspect of lateral surface of zygomatic bone	Upper lip medial to its angle	Elevates the upper lip
14. Depressor anguli oris	Oblique line of mandible below first molar, premolar and canine teeth	Skin at the angle of mouth and fuses with orbicularis oris	Draws angle of mouth downwards and laterally
15. Depressor labii inferioris	Anterior part of oblique line of mandible	Lower lip at midline, fuses with muscles from opposite said	Draws lower lip downward
16. Mentalis	Mandible inferior to incisor teeth	Skin of chin	Elevates and protrudes lower lip as it wrinkles skin on chin
17. Risorius	Fascia on the masseter muscle	Skin at the angle of the mouth	Retracts angle of mouth
Muscles of the neck			
18. Platysma (Fig. 2.9)	Upper parts of pectoral and deltoid fasciae Fibres run upwards and medially	Anterior fibres, to the base of the mandible; posterior fibres to the skin of the lower face and lip, and may be continuous with the risorius	Releases pressure of skin on the subjacent veins; depres- ses mandible; pulls the angle of the mouth downwards as in horror or fright

Modiolus: It is a compact, mobile fibromuscular structure present at about 1.25 cm lateral to the angle of the mouth opposite the upper second premolar tooth. The five muscles interlacing to form the modiolus are: zygomaticus major, buccinator, levator anguli oris, risorius and depressor anguli oris.

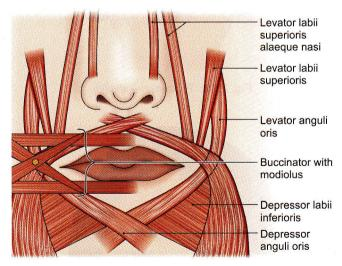

Fig. 2.10: Some of the facial muscles

A few of the *common facial expressions* and the muscles producing them are given below:

- 1 Smiling and laughing: Zygomaticus major (Fig. 2.11)
- 2 Sadness: Levator labii superioris and levator anguli oris (Fig. 2.12).
- 3 Grief: Depressor anguli oris.

- 4 Anger: Dilator naris and depressor septi.
- 5 *Frowning:* Corrugator supercilii and procerus. (Figs 2.13 and 2.14)
- 6 Horror, terror and fright: Platysma (Fig. 2.15)
- 7 Surprise: Frontalis (Fig. 2.16)
- 8 Doubt: Mentalis
- 9 Grinning: Risorius
- 10 Contempt: Zygomaticus minor.
- 11 Closing the mouth: Orbicularis oris
- 12 Whistling: Buccinator, and orbicularis oris (Fig. 2.17).

#### **Motor Nerve Supply**

The *facial nerve* is the motor nerve of the face. Its five terminal branches, temporal, zygomatic, buccal, marginal mandibular and cervical emerge from the parotid gland and diverge to supply the various facial muscles as follows.

Temporal—frontalis, auricular muscles, orbicularis oculi.

Zygomatic—orbicularis oculi.

Buccal—muscles of the cheek and upper lip (Fig. 2.18). Marginal mandibular—muscles of lower lip.

Cervical—platysma.





Fig. 2.11: Zygomaticus major — smile



Fig. 2.12: Levator labii superioris — sadness



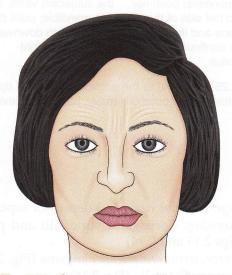

Fig. 2.13: Corrugator supercilii — frowning



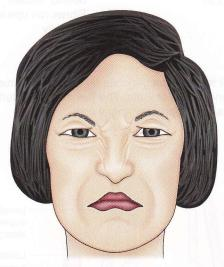

Fig. 2.14: Procerus — dislike



Fig. 2.15: Platysma — fright



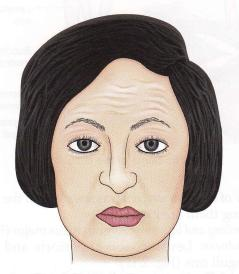

Fig. 2.16: Frontalis — surprise



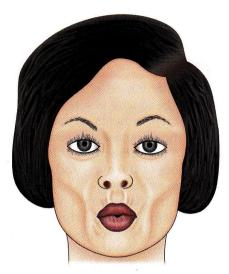

Fig. 2.17: Buccinator and orbicularis oris — whistling

This can be understood by putting your right wrist on the right ear and spreading five digits; the thumb over the temporal region, the index finger on the zygomatic bone, middle finger on the upper lip, the ring finger on the lower lip and the little finger over the neck (Fig. 2.18).

#### **CLINICAL ANATOMY**

- The facial nerve is examined by testing the following facial muscles (Fig. 2.19).
  - a. *Frontalis:* Ask the patient to look upwards without moving his head, and look for the normal horizontal wrinkles on the forehead (Fig. 2.19a).
  - b. Dilators of mouth: Showing the teeth (Fig. 2.19b).
  - c. *Orbicularis oculi:* Tight closure of the eyes (Fig. 2.19c).
  - d. *Buccinator*: Puffing the mouth and then blowing forcibly as in whistling (Fig. 2.19d).
- Infranuclear lesion (Fig. 2.20) of the facial nerve, at the stylomastoid foramen is known as Bell's palsy, upper and lower halves of the face on the same side get paralysed. The face becomes asymmetrical and is drawn up to the normal side.

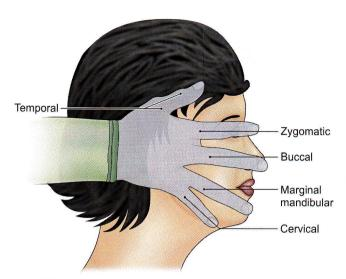

Fig. 2.18: Terminal branches of the facial nerve

The affected side is motionless. Wrinkles disappear from the forehead. The eye cannot be closed. Any attempt to smile draws the mouth to the normal side. During mastication, food accumulates between the teeth and the cheek. Articulation of labials is impaired.

• In supranuclear lesions of the facial nerve; usually a part of hemiplegia, with injury of corticonuclear fibres only the lower part of the opposite side of face is paralysed. The upper part with the frontalis and orbicularis oculi escapes due to its bilateral representation in the cerebral cortex (Fig. 2.21). Only while voluntary movements are affected emotional expressions remain normal as there are separate pathways for voluntary and emotional movements.

#### **Sensory Nerve Supply**

The *trigeminal nerve* through its three branches is the chief sensory nerve of the face (Fig. 2.22 and Table 2.4). The skin over the angle of the jaw and over the parotid gland is supplied by the great auricular nerve (C2, C3).

In addition to most of the skin of the face, the sensory distribution of the trigeminal nerve is also to the nasal



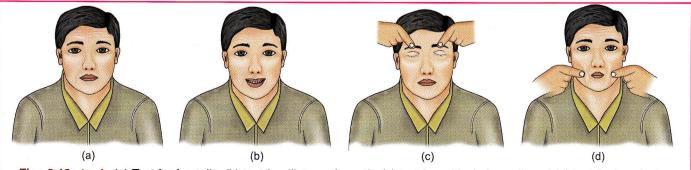

Figs 2.19a to d: (a) Test for frontalis, (b) test for dilators of mouth, (c) test for orbicularis oculi, and (d) test for buccinator



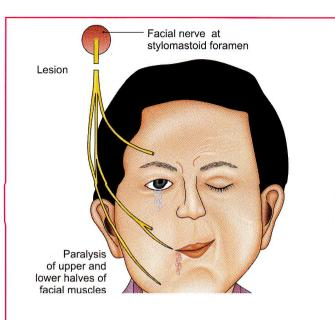

Fig. 2.20: Infranuclear lesion of right facial nerve or Bell's palsy



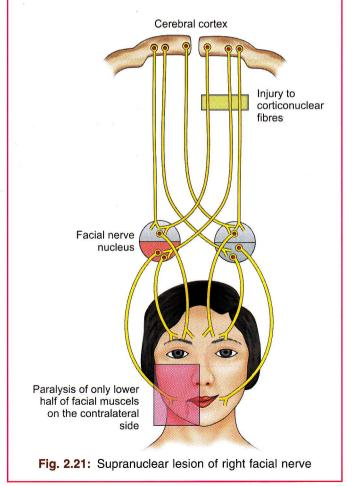

cavity, the paranasal air sinuses, the eyeball, the mouth cavity, palate, cheeks, gums, teeth and anterior twothirds of tongue and the supratentorial part of the dura

mater, including that lining the anterior and middle cranial fossae (Fig. 2.22).

#### **CLINICAL ANATOMY**

- The sensory distribution of the trigeminal nerve explains why headache is a uniformly common symptom in involvements of the nose (common cold, boils), the paranasal air sinuses (sinusitis), infections and inflammations of teeth and gums, refractive errors of the eyes, and infection of the meninges as in meningitis.
- Trigeminal neuralgia may involve one or more of the three divisions of the trigeminal nerve. It causes attacks of very severe burning and scalding pain along the distribution of the affected nerve. Pain is relieved either: (a) By injecting 90% alcohol into the affected division of the trigeminal ganglion, or (b) by sectioning the affected nerve, the main sensory root, or the spinal tract of the trigeminal nerve which is situated superficially in the medulla. The procedure is called medullary tractotomy.

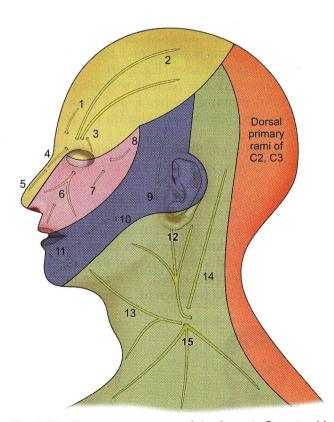

Fig. 2.22: The sensory nerves of the face. 1. Supratrochlear, 2. supraorbital, 3. palpebral branch of lacrimal, 4. infratrochlear, 5. external nasal, 6. infraorbital, 7. zygomaticofacial, 8. zygomaticotemporal, 9. auriculotemporal, 10. buccal, 11. mental, 12. great auricular, 13. transverse cutaneous nerve of neck, 14. lesser occipital, and 15. supraclavicular



Table 2.4: Cutaneous nerves of the face				
Source	Cutaneous nerve	Area of distribution		
Ophthalmic division of trigeminal nerve	<ol> <li>Supratrochlear nerve</li> <li>Supraorbital nerve</li> <li>Lacrimal nerve</li> <li>Infratrochlear</li> <li>External nasal</li> </ol>	<ol> <li>Upper eyelid and forehead</li> <li>Upper eyelid, frontal air sinus, scalp</li> <li>Lateral part of upper eyelid</li> <li>Medial parts of both eyelids</li> <li>Lower part of dorsum and tip of nose</li> </ol>		
<ul> <li>Maxillary division of trigeminal nerve</li> </ul>	<ol> <li>Infraorbital nerve</li> <li>Zygomaticofacial nerve</li> <li>Zygomaticotemporal nerve</li> </ol>	<ol> <li>Lower eyelid, side of nose and upper lip</li> <li>Upper part of cheek.</li> <li>Anterior part of temporal region</li> </ol>		
c. Mandibular division of trigeminal nerve	<ol> <li>Auriculotemporal nerve</li> <li>Buccal nerve</li> <li>Mental nerve</li> </ol>	<ol> <li>Upper two-thirds of lateral side of auricle, temporal region</li> <li>Skin of lower part of cheek</li> <li>Skin over chin</li> </ol>		
d. Cervical plexus	<ol> <li>Anterior division of great auricular nerve (C2, C3)</li> <li>Upper division of transverse (anterior)</li> </ol>	<ol> <li>Skin over angle of the jaw and over the parotid gland</li> <li>Lower margin of the lower jaw</li> </ol>		

cutaneous nerve of neck (C2, C3)

#### **ARTERIES OF THE FACE**

#### DISSECTION

Tortuous facial artery enters the face at the lower border of mandible. Dissect its course from the anteroinferior angle of masseter muscle running to the angle of mouth till the medial angle of eye, reflecting off some of the facial muscles if necessary.

Straight facial vein runs on a posterior plane than the artery.

Identify buccopharyngeal fascia on the external surface of buccinator muscle. Clean the deeply placed buccinator muscle situated lateral to the angle of mouth.

Identify parotid duct, running across the cheek 2 cm below the zygomatic arch. The duct pierces buccal pad of fat, buccopharyngeal fascia, buccinator muscle, mucous membrane of the mouth to open into its vestibule opposite second upper molar tooth (Fig. 2.26).

#### **Features**

The face is richly vascular. It is supplied by:

- 1 The facial artery,
- **2** The transverse facial artery, and
- 3 Arteries that accompany the cutaneous nerves.

These are small branches of ophthalmic, maxillary and superficial temporal arteries.

#### Facial Artery (Facial Part)

The facial artery is the chief artery of the face (Fig. 2.23). It is a branch of the external carotid artery given off in the carotid triangle just above the level of the tip of the greater cornua of the hyoid bone. In its cervical course, it passes through the submandibular region, and finally enters the face.

#### Course

- 1 It enters the face by winding around the base of the mandible, and by piercing the deep cervical fascia, at the anteroinferior angle of the masseter muscle. It can be palpated here and is called 'anaesthetist's artery'.
- 2 First it runs upwards and forwards to a point 1.25 cm lateral to the angle of the mouth. Then it ascends by the side of the nose up to the medial angle of the eye, where it terminates by supplying the lacrimal sac; and by anastomosing with the dorsal nasal branch of the ophthalmic artery.
- 3 The facial artery is very tortuous. The tortuosity of the artery prevents its walls from being unduly stretched during movements of the mandible, the lips and the cheeks.
- 4 It lies between the superficial and deep muscles of the face.

The course of the artery in the neck is described in submandibular region.

#### **Branches**

The anterior branches on the face are large and named. They are:

- 1 *Inferior labial*, to the lower lip.
- 2 *Superior labial*, to the upper lip and the anteroinferior part of the nasal septum.
- 3 *Lateral nasal*, to the ala and dorsum of the nose.

The posterior branches are *small* and unnamed.

#### **Anastomoses**

1 The large anterior branches anastomose with similar branches of the opposite side and with the mental artery. In the lips, anastomoses are large, so that cut arteries spurt from both ends.



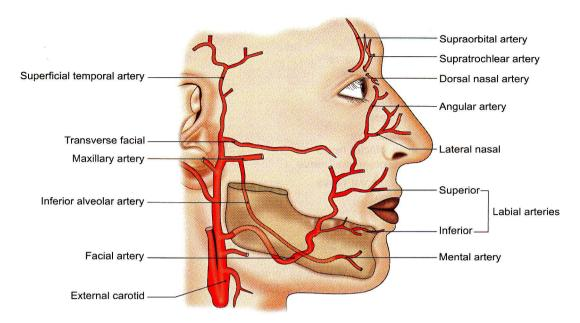

Fig. 2.23: Arteries of the face

- 2 Small posterior branches anastomose with the transverse facial and infraorbital arteries.
- 3 At the medial angle of the eye, terminal branches of the facial artery anastomose with branches of the ophthalmic artery. This is, therefore, a site for anastomoses between the branches of the external and internal carotid arteries.

#### **Transverse Facial Artery**

This small artery is a branch of the superficial temporal artery. After emerging from the parotid gland, it runs forwards over the masseter between the parotid duct and the zygomatic arch, accompanied by the upper buccal branch of the facial nerve. It supplies the parotid gland and its duct, masseter and the overlying skin, and ends by anastomosing with neighbouring arteries (Fig. 2.23).

#### Veins of the Face

- 1 The veins of the face accompany the arteries and drain into the common facial and retromandibular veins. They communicate with the cavernous sinus.
- 2 The veins on each side form a 'W-shaped' arrangement. Each corner of the 'W' is prolonged upwards into the scalp and downwards into the neck (Fig. 2.6).
- 3 The *facial vein* is the largest vein of the face with no valves. It begins as the angular vein at the medial angle of the eye. It is formed by the union of the supratrochlear and supraorbital veins. The angular vein continues as the facial vein, running downwards and backwards behind the facial artery, but with a straighter course. It crosses the anteroinferior angle of the masseter, pierces the

deep fascia, crosses the submandibular gland, and joins the anterior division of the retromandibular vein below the angle of the mandible to form the common facial vein. The latter drains into the internal jugular vein. It is represented by a line drawn just behind the facial artery. The other veins drain into neighbouring veins.

- 4 Deep connections of the facial vein include:
  - a. A communication between the supraorbital and superior ophthalmic veins.
  - b. Another connection with the pterygoid plexus through the *deep facial* vein which passes backwards over the buccinator. The connection between facial vein and cavernous sinus is shown in Flow chart 2.1.

#### **Dangerous Area of Face**

The facial vein communicates with the cavernous sinus through emissary veins. Infections from the face can

Flow chart 2.1: Connection between facial vein and cavernous sinus





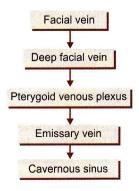

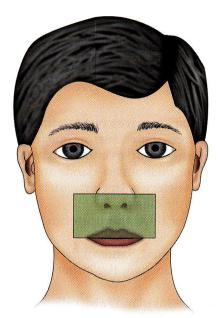

Fig. 2.24: Dangerous area of the face (stippled). Spread of infection from this area can cause thrombosis of the cavernous sinus

spread in a retrograde direction and cause thrombosis of the cavernous sinus. This is specially likely to occur in the presence of infection in the upper lip and in the lower part of the nose. This area is, therefore, called the dangerous area of the face (Fig. 2.24).

#### **CLINICAL ANATOMY**

The facial veins and its deep connecting veins are devoid of valves, making an uninterrupted passage of blood to cavernous sinus. Squeezing the pustules or pimples in the area of the upper lip or side of nose or even the cheeks may cause infection which may be carried to the cavernous sinus leading to its thrombosis. So the cheek area may also be included as the dangerous area (Fig. 2.24).

#### Lymphatic Drainage of the Face

The face has three lymphatic territories:

- 1 Upper territory, including the greater part of the forehead, lateral halves of eyelids, conjunctiva, lateral part of the cheek and parotid area, drains into the preauricular parotid nodes.
- 2 Middle territory, including a strip over the median part of the forehead, external nose, upper lip, lateral part of the lower lip, medial halves of the eyelids, medial part of the cheek, and the greater part of lower jaw, drains into the *submandibular nodes*.
- 3 Lower territory, including the central part of the lower lip and the chin, drains into the submental nodes (Fig. 2.25).

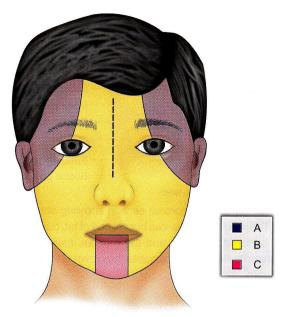

Fig. 2.25: The lymphatic territories of the face. Area (A) drains into the preauricular nodes, area (B) drains into the submandibular nodes, and area (C) drains into the submental nodes

#### Labial, Buccal and Molar Mucous Glands

The labial and buccal mucous glands are numerous. They lie in the submucosa of the lips and cheeks. The molar mucous glands, four or five, lie on the buccopharyngeal fascia around the parotid duct. All these glands open into the vestibule of the mouth (Fig. 2.26).

#### EYELIDS OR PALPEBRAE

#### DISSECTION

Give a circular incision around the roots of eyelids (Fig. 2.2-viii and ix). This will separate the orbital part of orbicularis oculi from the palpebral parts. Carefully reflect the palpebral part towards the palpebral fissure. Identify the structures present beneath the muscle as given in the text.

The upper and lower eyelids are movable curtains which protect the eyes from foreign bodies and bright light. They keep the cornea clean and moist. The upper eyelid is larger and more movable than the lower eyelid (Figs 2.27a and b).

#### **Features**

The space between the two eyelids is the palpebral fissure. The two lids are fused with each other to form the medial and lateral angles or canthi of the eye. At the inner canthus, there is a small triangular space, the lacus lacrimalis. Within it, there is an elevated lacrimal caruncle, made up of modified skin and skin glands.





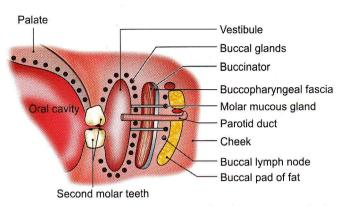

**Fig. 2.26:** Scheme of coronal section showing structures in the cheek. The parotid duct pierces buccal pad of fat, buccopharyngeal fascia, buccinator muscle and the mucous membrane to open into the vestibule of mouth opposite the crown of the upper second molar tooth

Lateral to the caruncle, the bulbar conjunctiva is pinched up to form a vertical fold called the *plica* semilunaris (Fig. 2.1).

Each eyelid is attached to the margins of the orbital opening. Its free edge is broad and has a rounded outer lip and a sharp inner lip. The outer lip presents two or more rows of eyelashes or cilia, except in the boundary of the lacus lacrimalis. At the point where eyelashes cease, there is a *lacrimal papilla* on the summit of which there is the *lacrimal punctum* (Fig. 2.1). Near the inner lip of the free edge, there is a row of openings of the tarsal glands.

#### Structure

Each lid is made up of the following layers from without inwards:

- **1** The *skin* is thin, loose and easily distensible by oedema fluid or blood.
- 2 The *superficial fascia* is without any fat. It contains the palpebral part of the orbicularis oculi.

- 3 The palpebral fascia of the two lids forms the orbital septum. Its thickenings form tarsal plates or tarsi in the lids and the palpebral ligaments at the angles. Tarsi are thin plates of condensed fibrous tissue located near the lid margins. They give stiffness to the lids (Fig. 2.27a).
  - The upper tarsus receives two tendinous slips from the *levator palpebrae superioris*, or one from voluntary part and another from involuntary part (Fig. 2.27b). *Tarsal glands* or meibomian glands are embedded in the posterior surface of the tarsi; their ducts open in a row behind the cilia.
- 4 The *conjunctiva* lines the posterior surface of the tarsus.

Apart from the usual glands of the skin, and mucous glands in the conjunctiva, the larger glands found in the lids are:

- a. Large sebaceous glands also called as *Zeis's glands* at the lid margin associated with cilia.
- b. Modified sweat glands or *Moll's glands* at the lid margin closely associated with Zeis's glands and cilia.
- c. Sebaceous or *tarsal glands*, these are also known as *meibomian glands*.

#### **CLINICAL ANATOMY**

- The Muller's muscle or involuntary part of levator palpebrae superioris is supplied by sympathetic fibres from the superior cervical ganglion. Paralysis of this muscle leads to partial ptosis. This is part of the Horner's syndrome.
- The palpebral conjunctiva is examined for anaemia and for conjunctivitis; the bulbar conjunctiva for jaundice.
- Conjunctivitis is one of the commonest diseases of the eye. It may be caused by infection or by allergy.



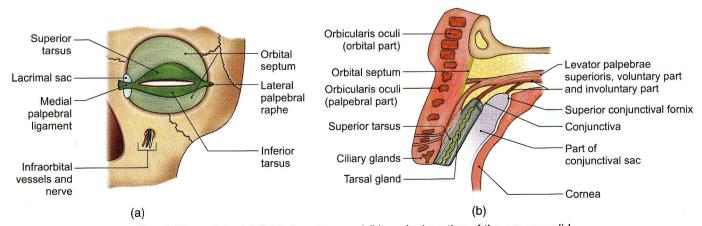

Figs 2.27a and b: (a) Orbital septum, and (b) sagittal section of the upper eyelid



#### **Blood Supply**

The eyelids are supplied by:

- 1 The superior and inferior palpebral branches of the ophthalmic artery
- 2 The lateral palpebral branch of the lacrimal artery. They form an arcade in each lid.
  - The veins drain into the ophthalmic and facial veins.

#### **Nerve Supply**

The upper eyelid is supplied by the lacrimal, supraorbital, supratrochlear and infratrochlear nerves from lateral to medial side.

The lower eyelid is supplied by the infraorbital and infratrochlear nerves (Fig. 2.22).

#### Lymphatic Drainage

The medial halves of the lids drain into the submandibular nodes, and the lateral halves into the preauricular nodes (Fig. 2.25).

#### **CLINICAL ANATOMY**

- Foreign bodies are often lodged in a groove situated 2 mm from the edge of each eyelid.
- Chalazion is inflammation of a tarsal gland, causing a localized swelling pointing inwards.
- Ectropion is due to eversion of the lower lacrimal punctum. It usually occurs in old age due to laxity of skin.
- Trachoma is a contagious granular conjunctivitis caused by the trachoma virus. It is regarded as the commonest cause of blindness.
- Stye or hordeolum is a suppurative inflammation of one of the glands of Zeis. The gland is swollen, hard and painful, and the whole of the lid is oedematous. The pus points near the base of one of the cilia.
- Blepharitis is inflammation of the eyelids, specially of the lid margin.

#### LACRIMAL APPARATUS

#### DISSECTION

On the lateral side of the upper lid cut the palpebral fascia. This will show the presence of the lacrimal gland deep in this area. Its palpebral part is to be traced in the upper eyelid. On the medial ends of both the eyelids look for lacrimal papilla. Palpate and dissect the medial palpebral ligament binding the medial ends of the eyelids. Try to locate the small lacrimal sac behind this ligament.

#### COMPONENTS

The structures concerned with secretion and drainage of the lacrimal or tear fluid constitute the lacrimal apparatus. It is made up of the following parts:

- 1 Lacrimal gland and its ducts (Figs 2.28a and b).
- **2** Conjunctival sac.
- 3 Lacrimal puncta and lacrimal canaliculi.
- 4 Lacrimal sac.
- 5 Nasolacrimal duct.

#### **Lacrimal Gland**

It is a *serous gland* situated chiefly in the lacrimal fossa on the anterolateral part of the roof of the bony orbit and partly on the upper eyelid. Small *accessory lacrimal glands* are found in the conjunctival fornices.

The gland is 'J' shaped, being indented by the tendon of the *levator palpebrae superioris* muscle. It has:

- a. An orbital part which is larger and deeper, and
- b. A *palpebral part* smaller and superficial, lying within the eyelid (Figs 2.28a and b).

About a dozen of its *ducts* pierce the conjunctiva of the upper lid and open into the conjunctival sac near the superior fornix. Most of the ducts of the orbital part pass through the palpebral part. Removal of the latter is functionally equivalent to removal of the entire gland. After removal, the conjunctiva and cornea are moistened by accessory lacrimal glands.

The gland is supplied by the lacrimal branch of the ophthalmic artery and by the *lacrimal nerve*. The nerve has both sensory and secretomotor fibres. Flow chart 2.2 shows the secretomotor fibres for lacrimal gland.

The lacrimal fluid secreted by the lacrimal gland flows into the conjunctival sac where it lubricates the front of the eye and the deep surface of the lids. Periodic blinking helps to spread the fluid over the eye. Most of the fluid evaporates. The rest is drained by the lacrimal canaliculi. When excessive, it overflows as *tears*.

#### **Conjunctival Sac**

The conjunctiva lining the deep surfaces of the eyelids is called palpebral conjunctiva and that lining the front of the eyeball is bulbar conjunctiva. The potential space between the palpebral and bulbar parts is the *conjunctival sac*. The lines along which the palpebral conjunctiva of the upper and lower eyelids is reflected on to the eyeball are called the superior and inferior *conjunctival fornices*.

The *palpebral conjunctiva* is thick, opaque, highly vascular, and adherent to the tarsal plate. The *bulbar conjunctiva* covers the sclera. It is thin, transparent, and loosely attached to the eyeball. Over the cornea, it is represented by the anterior epithelium of the cornea.





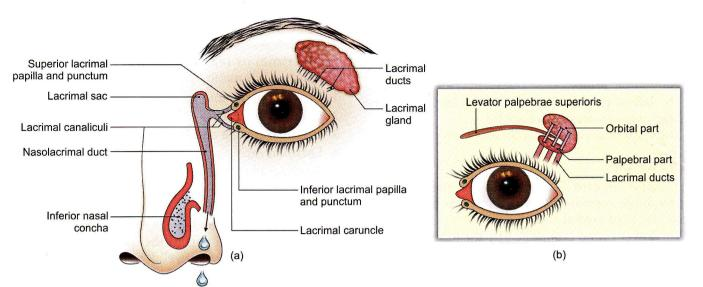

Figs 2.28a and b: Lacrimal apparatus: (a) Components, and (b) two parts of the lacrimal gland

Flow chart 2.2: Secretomotor fibres for lacrimal gland



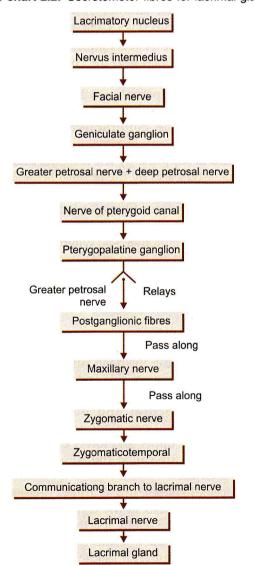

#### **Lacrimal Puncta and Canaliculi**

Each lacrimal canaliculus begins at the *lacrimal punctum*, and is 10 mm long. It has a vertical part which is 2 mm long and a horizontal part which is, 8 mm long. There is a dilated ampulla at the bend. Both canaliculi open close to each other in the lateral wall of the lacrimal sac behind the medial palpebral ligament.

#### Lacrimal Sac

It is membranous sac 12 mm long and 5 mm wide, situated in the lacrimal groove behind the medial palpebral ligament. Its upper end is blind. The lower end is continuous with the nasolacrimal duct.

The sac is related anteriorly to the medial palpebral ligament and to the orbicularis oculi. Medially, the lacrimal groove separates it from the nose. Laterally, it is related to the lacrimal fascia and the lacrimal part of the orbicularis oculi.

#### **Nasolacrimal Duct**

It is a membranous passage 18 mm long. It begins at the lower end of the lacrimal sac, runs downwards, backwards and laterally, and opens into the inferior meatus of the nose. A fold of mucous membrane called the *valve of Hasner* forms an imperfect valve at the lower end of the duct.

#### **CLINICAL ANATOMY**

- Inflammation of the lacrimal sac is called dacrocystitis.
- The ducts of lacrimal gland open through its palpebral part into the conjunctival sac. Because of this arrangement, the removal of palpebral part necessitates the removal of the orbital part as well.





- Excessive secretion of lacrimal fluid, i.e. tears is mostly due to emotional reasons. The tears not only flow on the cheeks but also flow out through nasolacrimal duct and the nasal cavity, due to stimulation of pterygopalatine ganglion.
- Excessive secretion of the lacrimal fluid overflowing on the cheeks is called epiphora. Epiphora may result due to obstruction in the lacrimal fluid pathway, either at the level of punctum or canaliculi or nasolacrimal duct.

#### **DEVELOPMENT OF FACE**

Five processes of face, one frontonasal, two maxillary and two mandibular processes form the face. Frontonasal process forms the forehead, the nasal septum, philtrum of upper lip and premaxilla bearing upper four incisor teeth.

Maxillary process forms whole of upper lip except the philtrum and most of the hard and soft palate except the part formed by the premaxilla.

Mandibular process forms the whole lower lip.

Cord of ectoderm gets buried at the junction of frontonasal and maxillary processes. Canalisation of ectodermal cord of cells gives rise to nasolacrimal duct.

#### **Mnemonics**

#### Bell's palsy

Blink reflex abnormal

Ear ache

Lacrimation (deficient)

Loss of taste in anterior two-thirds of tongue

**S**udden onset

**Palsy** of muscles of facial expression all symptoms are unilateral

#### Five branches of the facial nerve (VII)

Ten Zebras Bit My Cat

**T**emporal

**Z**ygomatic

Buccal

Marginal mandibular

**C**ervical

#### **FACTS TO REMEMBER**

- Forehead is common to both the scalp and the face
- There are 5 layers in scalp and 6 layers in the superficial temporal region
- Impulses from skin of the face reach the three branches of trigeminal nerve, whereas the muscles of facial expression are supplied by the facial nerve.
   To establish the reflex arc, nucleus of VII nerve

- comes closer to the spinal nucleus of V nerve at the level of lower pons. This is called "neurobiotaxis".
- Facial nerve though courses through the parotid gland, does not give any branch to the largest salivary gland.
- Buccinator is an accessory muscle of mastication, as it prevents food entering the vestibule of mouth.
- Part of the face is called as "dangerous area of face" as the facial vein communicates with cavernous venous sinus situated in the cranial cavity. Any infection from this part of face can infect the intracranial venous sinus, i.e. cavernous sinus.
- Levator palpebrae superioris is supplied partly by oculomotor nerve and partly by sympathetic fibres.
- The facial muscles are subcutaneous in position and represents morphologically remnants of panniculus carnosus.

#### **CLINICOANATOMICAL PROBLEMS**

#### Case 1

A man of about 30 years comes to OPD with inability to close his left eye, tears overflowing on the left cheek and saliva dribbling from his left angle of the mouth.

- What is the reason for his sad condition?
- What nerve is damaged and how is the integrity of the nerve tested?

**Ans:** The reason for the patient's sad condition is paralysis of his left facial nerve at the stylomastoid foramen. It is called Bell's palsy. It is treated by physiotherapy and medicines.

#### Facial nerve is tested by:

Asking the patient:

- To look upwards without moving his head, and look for the normal horizontal wrinkles on the forehead.
- ii. To show the teeth
- iii. Tightly close the eyes to test the orbicularis oculi muscle.
- iv. Puffing the mouth and then blowing out air forcibly to test the buccinator muscle.

#### Case 2

A teenage girl with infected acne tried to drain the pustules on her upper lip with her bare hands. After few days she noticed severe weakness in her eye muscles.

How are the pustules connected to nerves supplying eye muscles?

Ans: Infection from pustules travels via facial vein, deep facial vein, pterygoid venous plexus, emissary vein to cavernous venous sinus and III, IV and VI cranial nerves related in its lateral wall. Since the nerves are infected the extraocular muscles get weak and may get paralysed.





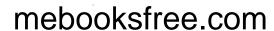

#### MULTIPLE CHOICE QUESTIONS

- 1. Nasolacrimal duct opens into:
  - a. Anterior part of inferior meatus
  - b. Vestibule of nose
  - c. Middle meatus
  - d. Superior meatus
- **2.** Dangerous area of face is named because of connection of cavernous sinus with facial vein through:
  - a. Maxillary vein
  - b. Anterior ethmoidal vein
  - c. Posterior ethmoidal vein
  - d. Deep facial vein
- 3. Which of the following muscle separates the orbital and palpebral parts of the lacrimal gland:
  - a. Superior oblique
  - b. Superior rectus

- c. Inferior oblique
- d. Levator palpabrae superioris
- 4. Infection in dangerous area of face usually leads to:
  - a. Superior sagittal sinus thrombosis
  - b. Transverse sinus thrombosis
  - c. Cavernous sinus thrombosis
  - d. Brain abscess
- 5. Supraorbital artery is a branch of:
  - a. Maxillary
- b. External carotid
- c. Ophthalmic
- d. Internal carotid
- **6.** Which of the following nerve ascends along with occipital artery in the scalp?
  - a. Greater occipital
- b. Lesser occipital
- c. Third occipital
- d. Suboccipital

# ANSWERS 1. a 2. d 3. d 4. c 5. c 6. a

# Side of the Neck

Life is a continuous process of adjustment
—Indira Gandhi

#### INTRODUCTION

The beauty of the neck lies in its deep or cervical fascia. The sternocleidomastoid is an important landmark between the anterior and posterior triangles. The posterior triangle contains the spinal root of accessory nerve deep to its fascial roof and the roots and trunks of brachial plexus deep to its fascial floor. It also contains a part of the subclavian artery, which continues as the axillary artery for the upper limb. Arteries like the rivers are named according to the regions they pass through. Congestive cardiac failure can be seen at a glance by the raised jugular venous pressure. This external jugular vein lies in the superficial fascia and if cut, leads to air embolism, unless the deep fascia pierced by the vein is also cut to collapse the vein.

#### **LANDMARKS**

- 1 The *sternocleidomastoid* muscle is seen prominently when the chin is turned to the opposite side. The ridge raised by the muscle extends from the clavicle and sternum to the mastoid process.
- 2 The *external jugular vein* crosses the sternocleidomastoid obliquely, running downwards and backwards from near the auricle to the clavicle. It is better seen in old age.
- 3 The *greater supraclavicular fossa* lies above and behind the middle one-third of the clavicle. It overlies the cervical part of the brachial plexus and the third part of the subclavian artery.
- 4 The *lesser supraclavicular fossa* is a small depression between the sternal and clavicular parts of the sternocleidomastoid. It overlies the internal jugular vein.
- 5 The *mastoid process* is a large bony projection behind the auricle.
- 6 The transverse process of the atlas vertebra can be felt on deep pressure midway between the angle of the

- mandible and the mastoid process, immediately anteroinferior to the tip of the mastoid process.
- 7 The *fourth cervical transverse process* is just palpable at the level of the upper border of the thyroid cartilage; and the *sixth cervical transverse process* at the level of the cricoid cartilage.
- 8 The anterior tubercle of the *transverse process of the sixth cervical vertebra* is the largest of all such processes and is called the *carotid tubercle* of Chassaignac. The common carotid artery can be best pressed against this tubercle, deep to the anterior border of the sternocleidomastoid muscle.
- 9 The *anterior border of the trapezius muscle* becomes prominent on elevation of the shoulder against resistance.

#### THE NECK

#### DISSECTION

Give a median incision from the chin downwards towards the suprasternal notch situated above the manubrium of sternum.

Make one incision in the skin of base of mandible. Continue it by oblique incision along posterior border of ramus of mandible up to mastoid process and further along the superior nuchal line till the external occipital protuberance.

One incision is given along the upper border of clavicle (Fig. 3.1a). Reflect only the skin up towards the anterior border of trapezius muscle.

Platysma, a part of the subcutaneous muscle is visible. Reflect the platysma towards the mandible. Identify the anterior or transverse cutaneous nerve of the neck in the upper part of superficial fascia. Anterior jugular vein running vertically close to the median plane is also encountered. Remove the superficial fascia till the deep fascia of neck is seen (Fig. 3.6).

External jugular vein is seen above the clavicle.

To open up the suprasternal space make a horizontal incision just above the sternum. Extend this incision along the anterior border of sternocleidomastoid muscle for 3–4 cm. Reflect the superficial lamina to expose the suprasternal space and identify its contents.

Define the attachments of investing layer, pretracheal layer, prevertebral layer and carotid sheath.

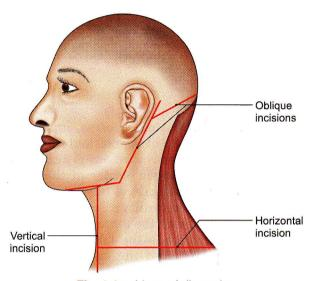

Fig. 3.1a: Lines of dissection

#### **BOUNDARIES**

The side of the neck is roughly quadrilateral in outline. It is *bounded* anteriorly, by the anterior median line; posteriorly, by the anterior border of trapezius; superiorly, by the base of mandible, a line joining angle of the mandible to mastoid process, and superior nuchal line; and inferiorly, by the clavicle.

This quadrilateral space is divided obliquely by the sternocleidomastoid muscle into the *anterior* and posterior triangles (Fig. 3.1b).

#### SKIN

The skin of the neck is supplied by the second, third and fourth cervical nerves. The anterolateral part is supplied by anterior primary rami through the (i) anterior cutaneous, (ii) great auricular, (iii) lesser occipital and (iv) supraclavicular nerves. A broad band of skin over the posterior part is supplied by dorsal or posterior primary rami (see Fig. 2.22).

First cervical spinal nerve has no cutaneous distribution. Cervical fifth, sixth, seventh, eighth and thoracic 1st nerves supply the upper limb through the brachial plexus; and, therefore, do not supply the neck. The territory of fourth cervical nerve extends into the pectoral region through the supraclavicular nerves and meets second thoracic dermatome at the level of the second costal cartilage.

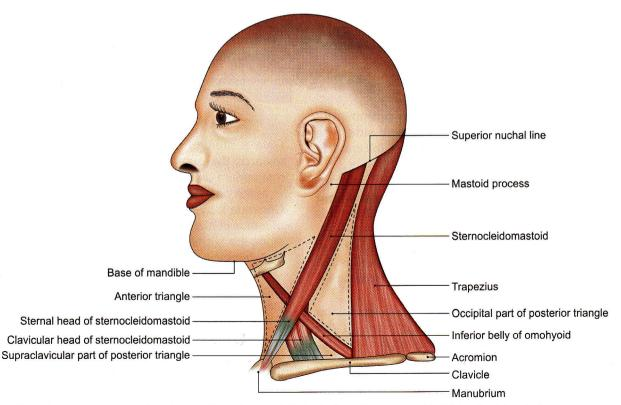

Fig. 3.1b: Boundaries of the posterior triangle. Note that the inferior belly of the omohyoid divides the triangle into upper or occipital and lower or supraclavicular parts



#### SUPERFICIAL FASCIA

Contains areolar tissue with platysma (see Table 2.3). Lying deep to platysma are cutaneous nerves (Fig. 3.6), superficial veins (see Fig. 2.6), lymph vessels, lymph nodes and small arteries.

#### **CLINICAL ANATOMY**

The surgeon has to stitch platysma muscle separately so that skin does not adhere to deeper neck muscles, otherwise the skin will get an ugly scar.

#### **DEEP CERVICAL FASCIA (FASCIA COLLI)**

The deep fascia of the neck is condensed to form the following layers:

- 1 Investing layer (Fig. 3.2)
- 2 Pretracheal layer
- 3 Prevertebral layer
- 4 Carotid sheath
- 5 Buccopharyngeal fascia
- 6 Pharyngobasilar fascia.

#### **INVESTING LAYER**

It lies deep to the platysma, and surrounds the neck like a collar. It forms the roof of the posterior triangle of the neck (Fig. 3.3).

#### **Attachments**

#### Superiorly

- a. External occipital protuberance
- b. Superior nuchal line
- c. Mastoid process
- d. External acoustic meatus
- e. Base of the mandible.

Between the angle of the mandible and the mastoid process, the fascia splits to enclose the parotid gland (Fig. 3.4).

The superficial lamina named as *parotid fascia* is thick and dense, and is attached to the zygomatic arch. The deep lamina is thin and is attached to the styloid process, the mandible and the tympanic plate. Between the styloid process and the angle of the mandible, the deep lamina is thick and forms the *stylomandibular ligament* which separates the parotid gland from the submandibular gland, and is pierced by the external carotid artery.

At the base of mandible, it encloses submandibular gland. The superficial lamina is attached to lower border of body of mandible and deep lamina to the mylohyoid line.

#### Inferiorly

- a. Spine of scapula,
- b. Acromion process,

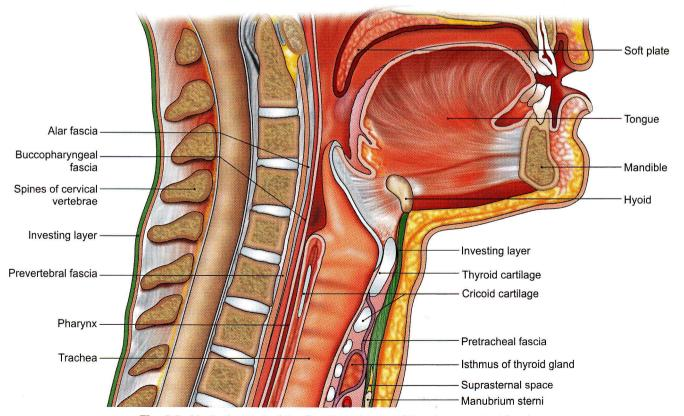

Fig. 3.2: Vertical extent of the first three layers of the deep cervical fascia



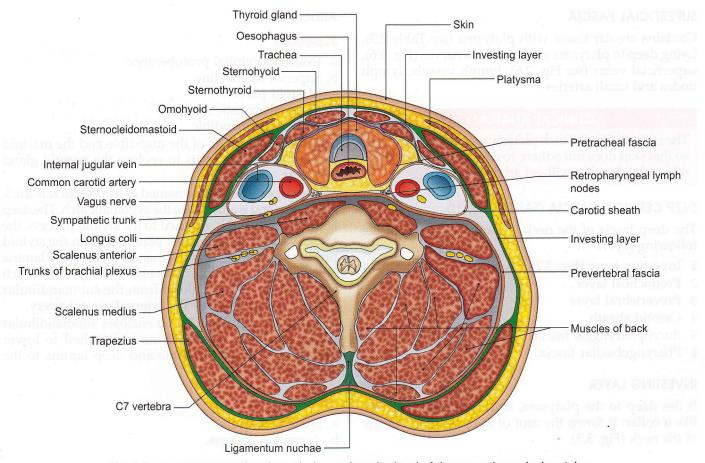

Fig. 3.3: Transverse section through the neck at the level of the seventh cervical vertebra

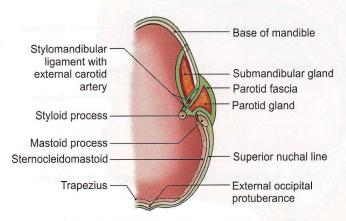

Fig. 3.4: Superior attachment of investing layer of deep cervical fascia

- c. Clavicle, and
- d. Manubrium.

The fascia splits to enclose the suprasternal and supraclavicular spaces, both of which are described below (Fig. 3.5).

#### Posteriorly

- a. Ligamentum nuchae; and
- b. Spine of seventh cervical vertebra.

#### Anteriorly

- a. Symphysis menti.
- b. Hyoid bone.

Both above and below the hyoid bone, it is continuous with the fascia of the opposite side.

#### Other Features

- 1 The investing layer of deep cervical fascia *splits* to enclose:
  - a. Muscles: Trapezius and sternocleidomastoid.
  - b. Salivary glands: Parotid and submandibular.
  - c. Spaces: Suprasternal and supraclavicular.

The *suprasternal space* or space of Burns contains:

- The sternal heads of the right and left sternocleidomastoid muscles (Fig. 3.5).
- The jugular venous arch,
- A lymph node, and
- The interclavicular ligament.

The *supraclavicular space* is traversed by:

- The external jugular vein (Fig. 3.6),
- The supraclavicular nerves, and
- Cutaneous vessels, including lymphatics.



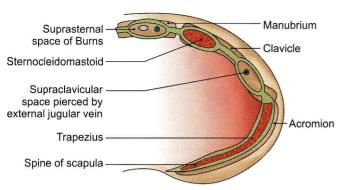

Fig. 3.5: Inferior attachment of investing layer of deep cervical fascia

- **2** It also forms *pulleys* to bind the tendons of the digastric and omohyoid muscles.
- 3 Forms roof of anterior and posterior triangles.
- 4 Forms stylomandibular ligament and parotidomasseteric fasciae.

#### **CLINICAL ANATOMY**

- Parotid swellings are very painful due to the unyielding nature of parotid fascia.
- While excising the submandibular salivary gland, the external carotid artery should be secured before dividing it, otherwise it may retract through the stylomandibular ligament and cause serious bleeding. The figure also shows the superior attachment of investing layer of deep cervical fascia (Fig. 3.4).
- Division of the external jugular vein in the supraclavicular space may cause air embolism and consequent death because the cut ends of the vein are prevented from retraction and closure by the fascia, attached firmly to the vein (Figs 3.5 and 3.6).

#### PRETRACHEAL FASCIA

The importance of this fascia is that it encloses and suspends the thyroid gland and forms its false capsule (Fig. 3.2).

#### **Attachments**

#### Superiorly

- **1** Hyoid bone in the median plane.
- **2** Oblique line of thyroid cartilage laterally.
- 3 Cricoid cartilage—more laterally.

#### Inferiorly

Below the thyroid gland, it encloses the inferior thyroid veins, passes behind the brachiocephalic veins, and finally blends with the arch of the aorta and fibrous pericardium.

#### On Either Side

It forms the front of the carotid sheath, and fuses with the fascia deep to the sternocleidomastoid (Fig. 3.3).

#### **Other Features**

- 1 The posterior layer of the thyroid capsule is thick. On either side, it forms a *suspensory ligament* for the thyroid gland known as *ligament of Berry* (*see* Fig. 8.4). The ligaments are attached chiefly to the cricoid cartilage, and may extend to the thyroid cartilage. They support the thyroid gland, and do not let it sink into the mediastinum. The capsule of the thyroid is very weak along the posterior borders of the lateral lobes.
- **2** The fascia provides a slippery surface for free movements of the trachea during swallowing.

#### **CLINICAL ANATOMY**

- Neck infections in front of the pretracheal fascia may bulge in the suprasternal area or extend down into the anterior mediastinum.
- The thyroid gland and all thyroid swellings move with deglutition because the thyroid is attached to cartilages of the larynx by the suspensory ligaments of Berry.

#### PREVERTEBRAL FASCIA

It lies in front of the prevertebral muscles, and forms the floor of the posterior triangle of the neck (Fig. 3.2).

#### **Attachments and Relations**

#### Superiorly

It is attached to the base of the skull (Fig. 3.2).

#### Inferiorly

It extends into the superior mediastinum where it splits into anterior and posterior layers. Anterior layer/alar fascia blends with buccopharyngeal fascia and posterior layer is attached to the anterior longitudinal ligament and to the body of the fourth thoracic vertebra.

#### Anteriorly

It is separated from the pharynx and buccopharyngeal fascia by the retropharyngeal space containing loose areolar tissue.

#### Laterally

It is lies deep to the trapezius and is attached to fascia of sternocleidomastoid muscle.

#### Other Features

1 The cervical and brachial plexuses lie behind the prevertebral fascia. The fascia is pierced by the four cutaneous branches of the cervical plexus (Fig. 3.6).



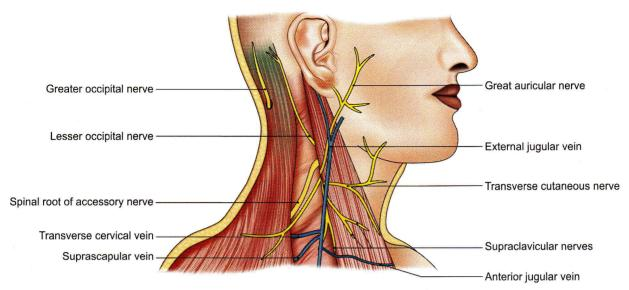

Fig. 3.6: Structures seen in relation to the fascial roof of the posterior triangle

- 2 As the trunks of the brachial plexus, and the subclavian artery, pass laterally through the interval between the scalenus anterior and the scalenus medius, they carry with them a covering of the prevertebral fascia known as the *axillary sheath* which extends into the axilla. The subclavian and axillary veins lie outside the sheath and as a result they can dilate during increased venous return from the limb.
- 3 Fascia provides a fixed base for the movements of the pharynx, the oesophagus and the carotid sheaths during movements of the neck and during swallowing.

#### **CLINICAL ANATOMY**

- Neck infections behind the prevertebral fascia arise usually from tuberculosis of the cervical vertebrae or cervical caries. Pus produced as a result may extend in various directions. It may pass forwards forming a chronic retropharyngeal abscess which may form a bulging in the posterior wall of the pharynx, in the median plane (Fig. 3.7). The pus may extend laterally through the axillary sheath and point in the posterior triangle, or in the lateral wall of the axilla. It may extend downwards into the superior mediastinum, where its descent is limited by fusion of the prevertebral fascia to the fourth thoracic vertebra.
- Neck infections in front of the prevertebral fascia in the retropharyngeal space usually arise from suppuration, i.e. formation of pus in the retropharyngeal lymph nodes. The pus forms an acute retropharyngeal abscess which bulges forwards in the paramedian position due to fusion of the buccopharyngeal fascia to the prevertebral fascia

in the median plane. The infection may extend down through the superior mediastinum into the posterior mediastinum (*see* Fig. 8.4).



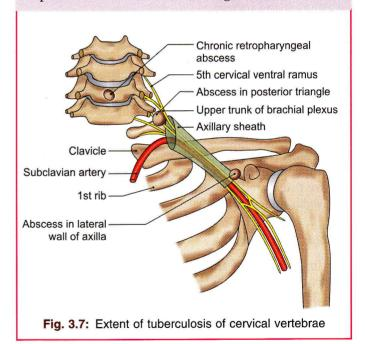

#### CAROTID SHEATH

It is a condensation of the fibroareolar tissue around the main vessels of the neck. It is formed on anterior aspect by pretracheal fascia and on posterior aspect by prevertebral fascia. The contents are the common or internal carotid arteries, internal jugular vein and the vagus nerve. It is thin over the vein (Figs 3.8a and b). In the upper part of sheath there are IX, XI, XII nerves also. These nerves pierce along with external carotid artery.





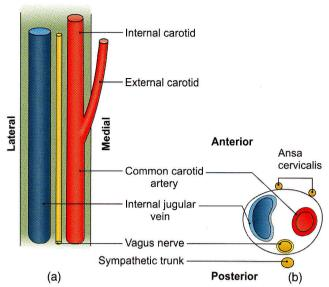

Figs 3.8a and b: Right carotid sheath with its contents: (a) Surface view, and (b) sectional view

#### Relations

- 1 The ansa cervicalis lies embedded in the anterior wall of the carotid sheath (Figs 3.8a and b).
- 2 The cervical sympathetic chain lies behind the sheath, plastered to the prevertebral fascia.
- 3 The sheath is overlapped by the anterior border of the sternocleidomastoid, and is fused to the layers of the deep cervical fascia.

#### **BUCCOPHARYNGEAL FASCIA**

This fascia covers the superior constrictor muscle externally and extends on to the superficial aspect of the buccinator muscle.

#### PHARYNGOBASILAR FASCIA

This fascia is especially thickened between the upper border of superior constrictor muscle and the base of the skull. It lies deep to the pharyngeal muscles (*see* Fig. 14.21).

#### POSTERIOR TRIANGLE

#### DISSECTION

Try to dissect and clean the cutaneous nerves which pierce the investing layer of fascia at the middle of posterior border of sternocleidomastoid muscle (Fig. 3.6). Demarcate the course of external jugular vein. Cut carefully the deep fascia of posterior border of sternocleidomastoid muscle and reflect it towards trapezius muscle. Identify the accessory nerve lying just deep to the investing layer seen at the middle of the posterior border of sternocleidomastoid muscle and across the

posterior triangle to reach the anterior border of trapezius which it supplies (Fig. 3.9).

Define the boundaries, roof, floor, divisions and contents of the posterior triangle (Fig. 3.1b).

Identify and clean the inferior belly of omohyoid. Find the transverse cervical artery along the upper border of this muscle. Trace it both ways. Deep to this muscle is the upper or supraclavicular part of brachial plexus. Identify the roots, trunks and their branches carefully. The branches are suprascapular nerve, dorsal scapular nerve, long thoracic nerve, nerve to subclavius (Fig. 3.10). Medial to the brachial plexus locate the third part of subclavian artery.

Follow the terminal part of external jugular vein through the deep fascia into the deeply placed subclavian vein. Identify suprascapular artery running just above the clavicle (Fig. 3.9).

Define the attachments and relations of sternocleidomastoid muscle. To expose scalenus anterior muscle cut across the clavicular head of sternocleidomastoid muscle and push it medially. Scalenus anterior muscle covered by well-defined prevertebral fascia can be identified. Clean the subclavian artery and upper part of brachial plexus deep to the scalenus anterior muscle.

#### **Features**

The posterior triangle is a space on the side of the neck situated behind the sternocleidomastoid muscle.

#### **Boundaries**

#### **Anterior**

Posterior border of sternocleidomastoid (Fig. 3.1b).

#### **Posterior**

Anterior border of trapezius.

#### Inferior or base

Middle one-third of clavicle.

#### Apex

Lies on the superior nuchal line where the trapezius and sternocleidomastoid meet.

#### Roof

The roof is formed by the *investing layer of deep cervical fascia*. The superficial fascia over the posterior triangle contains:

- 1 The platysma.
- 2 The external jugular and posterior external jugular veins.
- 3 Parts of the supraclavicular, great auricular, transverse cutaneous and lesser occipital nerves (Fig. 3.6).



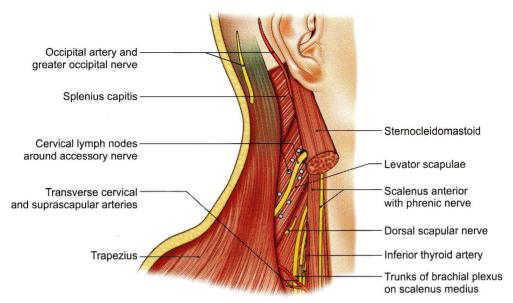

Fig. 3.9: The posterior triangle of neck and its contents

- 4 Unnamed arteries derived from the occipital, transverse cervical and suprascapular arteries.
- 5 Lymph vessels which pierce the deep fascia to end in the supraclavicular nodes.

The external jugular vein: It lies deep to the platysma (Fig. 3.6). It is formed by union of the posterior auricular vein with the posterior division of the retromandibular vein. It begins within the lower part of the parotid gland, crosses the sternocleidomastoid obliquely, pierces the anteroinferior angle of the roof of the posterior triangle, and opens into the subclavian vein (see Fig. 2.6).

Its tributaries are:

- a. The posterior external jugular vein.
- b. The transverse cervical vein.
- c. The suprascapular vein.
- d. The anterior jugular vein.

The oblique jugular vein connects the external jugular vein with the internal jugular vein across the middle one-third of the anterior border of the sternocleidomastoid.

#### **CLINICAL ANATOMY**

- The right external jugular vein is examined to assess the venous pressure; the right atrial pressure is reflected in it because there are no valves in the entire course of this vein and it is straight.
- As external jugular vein pierces the fascia, the margins of the vein get adherent to the fascia. So if the vein gets cut, it cannot close and air is sucked in due to negative intrathoracic pressure. That causes air embolism. To prevent this, the deep fascia has to be cut.

#### Floor

The floor of the posterior triangle is formed by the prevertebral layer of deep cervical fascia, covering the following muscles:

- Splenius capitis.
- Levator scapulae.
- 3 Scalenus medius (Fig. 3.9).
- 4 Semispinalis capitis may also form part of the floor.

#### **Division of the Posterior Triangle**

It is subdivided by the inferior belly of omohyoid into:

- 1 A larger upper part, called the *occipital triangle*.
- 2 A smaller lower part, called the *supraclavicular* or the *subclavian triangle* (Fig. 3.1b).

#### Contents of the Posterior Triangle

These are enumerated in Table 3.1. Some of the contents are considered below:

#### Relevant Features of the Contents of Posterior Triangle

- 1 The *spinal accessory nerve* emerges a little above the middle of the posterior border of the sternocleidomastoid. It runs through a tunnel in the fascia forming the roof of the triangle, passing downwards and laterally, and disappears under the anterior border of the trapezius about 5 cm above the clavicle (Figs 3.6 and 3.9). It is the only structure beneath the roof of triangle
- 2 The four *cutaneous branches of the cervical plexus* pierce the fascia covering the floor of the triangle, pass through the triangle and pierce the deep fascia at different points to become cutaneous (Fig. 3.6).
  - a. *Transverse cutaneous nerve*: Arises from ventral rami of C2 and C3 nerves runs transversely across



	 Table 3.1: Contents of the posterior trian	<b>gle</b> (Figs 3.6 and 3.9)
Contents	Occipital triangle	Subclavian triangle
A. Nerves	<ol> <li>Spinal accessory nerve</li> <li>Four cutaneous branches of cervical plexus:         <ul> <li>Lesser occipital (C2)</li> <li>Great auricular (C2, C3)</li> <li>Anterior cutaneous nerve of neck (C2, C3)</li> <li>Supraclavicular nerves (C3, C4)</li> </ul> </li> <li>Muscular branches:         <ul> <li>Two small branches to the levator scapulae (C3, C4)</li> <li>Two small branches to the trapezius (C3, C4)</li> <li>Nerve to rhomboids (proprioceptive) (C5)</li> </ul> </li> <li>C5, C6 roots of the brachial plexus</li> </ol>	<ol> <li>Three trunks of brachial plexus</li> <li>Nerve to serratus anterior (long thoracic, C5, C6, C7)</li> <li>Nerve to subclavius (C5, C6)</li> <li>Suprascapular nerve (C5, C6)</li> </ol>
B. Vessels	Transverse cervical artery and vein     Occipital artery	<ol> <li>Third part of subclavian artery and subclavian vein</li> <li>Suprascapular artery and vein</li> <li>Commencement of transverse cervical artery and termination of the corresponding vein</li> <li>Lower part of external jugular vein</li> </ol>
C. Lymph nodes	Along the posterior border of the sternocleidomastoid,	A few members of the supraclavicular chain

the sternocleidomastoid to supply skin and of neck, till the sternum.

more in the lower part—the supraclavicular nodes and a few at the upper angle—the occipital nodes

- b. Supraclavicular nerves: Formed from ventral rami of C3 and C4 nerves. Emerges at posterior border of sternocleidomastoid. It descends downwards and diverges into three branches. Medial one supplies the skin over the manubrium till manubriosternal joint. Intermediate nerve crosses the clavicle to supply skin of first intercostal space till the second rib. Lateral nerve runs across the lateral side of clavicle and acromion to supply skin over the upper half of the deltoid muscle.
- c. Great auricular nerve: It is the largest ascending branch of cervical plexus. Arises from ventral rami of C2 and C3 nerves. Ascends on the sternocleidomastoid muscle to reach parotid gland, where it divides into anterior and posterior branches. Anterior branch supplies lower one-third of skin on lateral surface of pinna and skin over the parotid gland and connects the gland to the auriculotemporal nerve. This cross connection is the anatomical basis for Frey's syndrome. Posterior branch supplies lower one-third of skin on medial surface of the pinna.
- d. Lesser occipital: Arises from ventral ramus of C2 segment of spinal cord. Seen at the posterior border of sternocleidomastoid muscle. It then winds around and ascends along its posterior border to supply skin of upper two-thirds of medial surface of pinna adjoining part of the scalp.
- 3 Muscular branches to the levator scapulae and to the trapezius (C3, C4) appear about the middle of the

- sternocleidomastoid. Those to the levator scapulae soon end in it; those to the trapezius run below and parallel to the accessory nerve across the middle of the triangle. Both nerves lie deep to the fascia of the floor.
- 4 Three trunks of the *brachial plexus* emerge between the scalenus anterior and medius, and carry the axillary sheath around them. The sheath contains the brachial plexus and the subclavian artery. These structures *lie deep* to *the floor* of posterior triangle. If prevertebral *fascia is left intact, all these structures are safe*.
- 5 The *nerve to the rhomboid* is from C5 root, pierces the scalenus medius and passes deep to the levator scapulae to reach the back where it lies deep or anterior to the rhomboid muscles (Fig. 3.10).
- 6 The *nerve to the serratus anterior* (C5, C6, C7) arises by three roots. The roots from C5 and C6 pierce the scalenus medius and join the root from C7 over the first digitation of the serratus anterior. The nerve passes behind the brachial plexus. It descends over the serratus anterior in the medial wall of the axilla and gives branches to the digitations of the muscle (Fig. 3.10).
- 7 The *nerve to the subclavius* (C5, C6) descends in front of the brachial plexus and the subclavian vessels, but behind the omohyoid, the transverse cervical and suprascapular vessels and the clavicle to reach the deep surface of the subclavius muscle. As it runs near the lateral margin of the scalenus anterior, it sometimes gives off the *accessory phrenic nerve* which joins the phrenic nerve in front of the scalenus anterior.





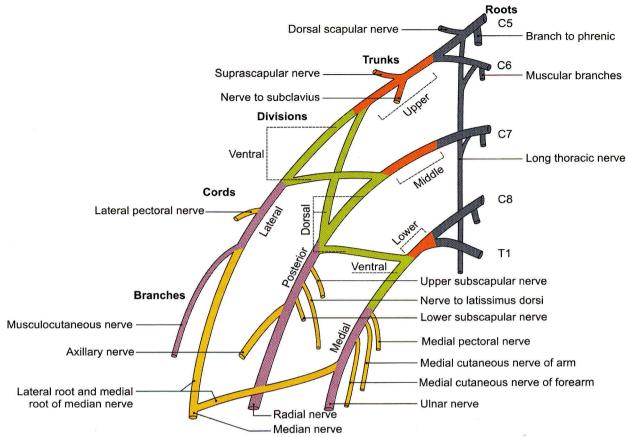

- Fig. 3.10: Brachial plexus
- 8 The *suprascapular nerve* (C5, C6) arises from the upper trunk of the brachial plexus and crosses the lower part of the posterior triangle just above and lateral to the brachial plexus, deep to the transverse cervical vessels and the omohyoid. It passes backwards over the shoulder to reach the scapula. It supplies the supraspinatus and infraspinatus muscles (Fig. 3.10).
- 9 The *subclavian artery* passes behind the tendon of the scalenus anterior, over the first rib.
- 10 The *transverse cervical artery* is a branch of the thyrocervical trunk. It crosses the scalenus anterior, the phrenic nerve, the upper trunks of the brachial plexus, the nerve to the subclavius, the suprascapular nerve, and the scalenus medius. At the anterior border of the levator scapulae, it divides into superficial and deep branches. The inferior belly of the omohyoid crosses the artery (Fig. 3.9).
- 11 The *suprascapular artery* is also a branch of the thyrocervical trunk. It passes laterally and backwards behind the clavicle.
- **12** The *occipital artery* crosses the apex of the posterior triangle superficial to the splenius capitis.
- 13 The subclavian vein passes in front of the tendon of scalenus anterior muscle.

#### **CLINICAL ANATOMY**

- The most common swelling in the posterior triangle is due to enlargement of the supraclavicular lymph nodes. While doing biopsy of the lymph node, one must be careful in preserving the accessory nerve which may get entangled amongst enlarged lymph nodes (Fig. 3.9).
- Supraclavicular lymph nodes are commonly enlarged in tuberculosis, Hodgkin's disease, and in malignant growths of the breast, arm or chest.
- Block dissection of the neck for malignant diseases is the removal of cervical lymph nodes along with other structures involved in the growth. This procedure does not endanger those nerves of the posterior triangle which lie deep to the prevertebral fascia, i.e. the brachial and cervical plexuses and their muscular branches.
- A cervical rib may compress the second part of subclavian artery. In these cases, blood supply to upper limb reaches via anastomoses around the scapula.
- Dysphagia caused by compression of the oesophagus by an abnormal subclavian artery is called dysphagia lusoria.



- Elective arterial surgery of the common carotid artery is done for aneurysms, AV fistulae or arteriosclerotic occlusions. It is better to expose the common carotid artery in its upper part where it is superficial. While ligating the artery, care should be taken not to include the vagus nerve or the sympathetic chain.
- Second part of the subclavian artery may get pressed by the scalenus anterior muscle, resulting in decreased blood supply to the upper limb. If the muscle is divided, the effects are abolished (Fig. 3.11).

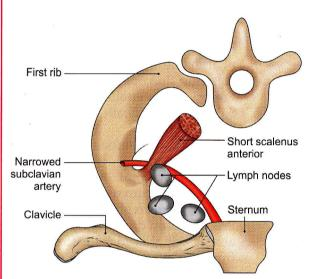

Fig. 3.11: Second part of subclavian artery narrowed by the short scalenus anterior

# STERNOCLEIDOMASTOID MUSCLE (STERNOMASTOID)

The sternocleidomastoid and trapezius are large superficial muscles of the neck. Both of them are supplied by the spinal root of the accessory nerve. The trapezius, because of its main action on the shoulder girdle, is considered with the upper limb (see Volume 1, Section 1). The sternocleidomastoid is described below.

#### ORIGIN

- 1 The *sternal head* is tendinous and arises from the superolateral part of the front of the manubrium sterni (Fig. 3.1b).
- 2 The *clavicular head* is musculotendinous and arises from the medial one-third of the superior surface of the clavicle. It passes deep to the sternal head, and the two heads blend below the middle of the neck. Between the two heads, there is a small triangular

depression of the lesser supraclavicular fossa, overlying the internal jugular vein.

#### INSERTION

It is inserted:

- 1 By a thick tendon into the lateral surface of *mastoid process*, from its tip to superior border.
- **2** By a thin aponeurosis into the lateral half of the *superior nuchal line* of the occipital bone.

#### **Nerve Supply**

- 1 The spinal accessory nerve provides the motor supply. It passes through the muscle.
- 2 Branches from the ventral rami of C2 are proprioceptive (Fig. 3.9).

#### **Blood Supply**

Arterial supply—one branch each from superior thyroid artery and suprascapular artery and, two branches from the occipital artery supply the big muscle. Veins follow the arteries.

#### **Actions**

- 1 When one muscle contracts:
  - a. It turns the chin to the opposite side.
  - b. It can also tilt the head towards the shoulder of same side.
- 2 When both muscles contract together:
  - a. They draw the head forwards, as in eating and in lifting the head from a pillow.
  - b. With the longus colli, they flex the neck against resistance.
  - c. It also helps in forced inspiration.

#### Relations

The sternocleidomastoid is enclosed in the investing layer of deep cervical fascia, and is pierced by the accessory nerve and by the four sternocleidomastoid arteries. It has the following relations:

#### Superficial

- 1 Skin
- 2 a. Superficial fascia.
  - b. Superficial lamina of the deep cervical fascia (Fig. 3.3).
- 3 Platysma.
- 4 External jugular vein, and superficial cervical lymph nodes lying along the vein (Fig. 3.6).
- 5 a. Great auricular.
  - b. Transverse or anterior cutaneous.
  - c. Medial supraclavicular nerves (Fig. 3.6).
  - d. Lesser occipital nerve
- 6 The parotid gland overlaps the muscle.



#### Deep

- 1 Bones and joints:
  - a. Mastoid process above
  - b. Sternoclavicular joint below.
- 2 Carotid sheath (Fig. 3.8).
- 3 Muscles:
  - a. Sternohyoid
  - b. Sternothyroid
  - c. Omohyoid
  - d. Three scaleni
  - e. Levator scapulae
  - f. Splenius capitis
  - g. Longissimus capitis
  - h. Posterior belly of digastric.
- 4 Arteries:
  - a. Common carotid
  - b. Internal carotid
  - c. External carotid
  - d. Sternocleidomastoid arteries, two from the occipital artery, one from the superior thyroid, one from the suprascapular
  - e. Occipital
  - f. Subclavian
  - g. Suprascapular
  - h. Transverse cervical (Fig. 3.9).
- 5 Veins:
  - a. Internal jugular
  - b. Anterior jugular
  - c. Facial
  - d. Lingual
- 6 Nerves:
  - a. Vagus
  - b. Parts of IX, XI, XII
  - c. Cervical plexus
  - d. Upper part of brachial plexus
  - e. Phrenic (Fig. 3.9)
  - f. Ansa cervicalis
- 7 Lymph nodes, deep cervical.

#### **CLINICAL ANATOMY**

- Figure 3.5 shows inferior attachment of investing layer of deep cervical fascia. Fascia of supraclavicular space is pierced by external jugular vein to drain into subclavian vein.
- Torticollis is a deformity in which the head is bent to one side and the chin points to the other side. This is a result of spasm or contracture of the muscles supplied by the spinal accessory nerve, these being the sternocleidomastoid and trapezius. Although there are many varieties of torticollis depending on the causes, the common types are:

- a. Rheumatic torticollis due to exposure to cold or draught.
- b. Reflex torticollis due to inflamed or suppurating cervical lymph nodes which irritate the spinal accessory nerve.
- c. Congenital torticollis due to birth injury.

Wry neck: Shortening of the muscle fibres due to intravascular clotting of veins within the muscle. It usually occurs during difficult delivery of the baby.

#### PHARYNGEAL SPACES

#### RETROPHARYNGEAL SPACE

Situation: Dead space behind pharynx.

Function: Acts as a bursa for expansion of

pharynx during deglutition

Boundaries: Anterior: Buccopharyngeal fascia

Posterior: Prevertebral fascia Sides: Carotid sheath (Fig. 3.3)

Superior: Base of skull

Open and continuous with superior Inferior:

mediastinum.

Contents: Retropharyngeal lymph nodes,

pharyngeal plexus of vessels and

nerves, loose areolar tissue.

Clinical Pus collection due to lymph node

abscess. It should be differentiated anatomy:

from cold abscess of spine of cervical

vertebrae (see Fig. 8.4).

#### LATERAL PHARYNGEAL SPACE

Situation:

Side of pharynx

Boundaries: Medial: Pharynx

Posterolateral: Parotid gland Anterolateral: Medial pterygoid Posterior: Carotid sheath

Contents:

Maxillary nerve and branches of

maxillary artery

Fibrofatty tissue fibrofatty

Clinical

Pus collection/Ludwig's angina.

anatomy:

#### **Mnemonics**

Cervical plexus: Arrangement of the important nerves "GLAST":



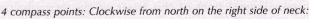

Great auricular Lesser occipital

Accessory nerve pops out between L and S

**S**upraclavicular Transverse cervical





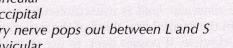

#### FACTS TO REMEMBER

Investing layer of deep cervical fascia encloses 2 muscles, 2 salivary glands, forms 2 pulleys, encloses, 2 spaces and forms roof of posterior triangle.

- Prevertebral fascia forms the axillary sheath.
- Pretracheal fascia suspends the thyroid gland.
- Cold abscess of caries spine can track down to the posterior triangle or axilla.
- Occipital part of posterior triangle contains the spinal root of accessory nerve as the most important constituent.
- Supraclavicular part of posterior triangle contains roots, trunks, branches of brachial plexus and third part of subclavian artery.
- Sternocleidomastoid divides the side of neck into anterior and posterior triangles.

#### CLINICOANATOMICAL PROBLEM

A middle-aged woman had a deep cut in the middle of her right posterior triangle of neck. The bleeding was arrested and wound was sutured. The patient later felt difficulty in combing her hair.

- What blood vessel is severed?
- Why did the patient have difficulty in combing her hair?

Ans: The external jugular vein was severed. It passes across the sternocleidomastoid muscle to join the subclavian vein above the clavicle. Her accessory nerve is also injured as it crosses the posterior triangle close to its roof, causing paralysis of trapezius muscle. The trapezius with serratus anterior causes overhead abduction required for combing the hair. Due to paralysis of trapezius, she felt difficulty in combing her hair.

#### **MULTIPLE CHOICE QUESTIONS**

- **1.** Which of the following structures is not seen in the posterior triangle of neck:
  - a. Spinal accessory nerve
  - b. Transverse cervical artery
  - c. Middle trunk of brachial plexus
  - d. Superior belly of omohyoid
- **2.** Spinal root of accessory nerve innervates:
  - a. Serratus anterior
  - b. Stylohyoid
  - c. Styloglossus
  - d. Sternocleidomastoid
- **3.** Suprasternal space contains all except one of the following structures:
  - a. Sternal heads of right and left sternocleidomastoid muscles
  - b. Jugular venous arch

- c. Interclavicular ligament
- d. Sternohyoid muscles
- **4.** Posterior triangle does not contain one of the following nerves:
  - a. Spinal accessory nerve
  - b. Lesser occipital nerve
  - c. Greater occipital nerve
  - d. Great auricular nerve
- **5.** Investing layer of cervical fascia encloses all *except*:
  - a. Two muscles
- b. Two salivary glands
- c. Axillary vessels
- d. Two spaces
- **6.** Ligament of Berry is formed by:
  - a. Investing layer of cervical fascia
  - b. Pretracheal layer
  - c. Prevertebral layer
  - d. Buccopharyngeal fascia

#### **ANSWERS**

1. d 2. d

d

3. d 4. c

5. c 6. b



# **Anterior Triangle of the Neck**

One picture is worth more than thousand words

—Anonymous

#### INTRODUCTION

The anterior triangle of the neck lies between midline of the neck and sternocleidomastoid muscle. It is subdivided into smaller triangles.

#### SURFACE LANDMARKS

- 1 The *mandible* forms the lower jaw (Fig. 4.1). The lower border of its horseshoe-shaped body is known as the *base of the mandible*. Anteriorly, this base forms the *chin*, and posteriorly it can be traced to the *angle of the mandible*.
- 2 The body of the U-shaped *hyoid bone* can be felt in the median plane just below and behind the chin, at the junction of the neck with the floor of the mouth. On each side, the body of hyoid bone is continuous posteriorly with the *greater cornua* which is overlapped in its posterior part by the sternocleidomastoid muscle.
- 3 The *thyroid cartilage* of the larynx forms a sharp protuberance in the median plane just below the hyoid bone. This protuberance is called the *laryngeal prominence or Adam's apple*. It is more prominent in males.

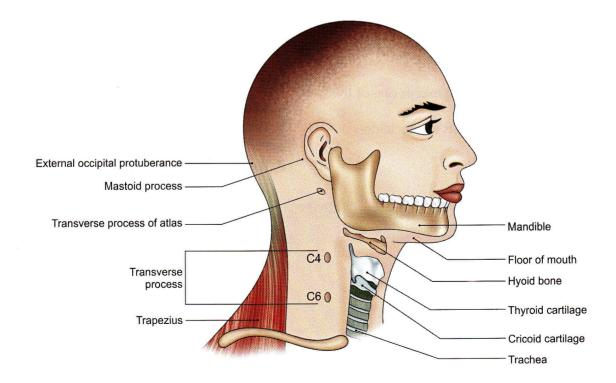

Fig. 4.1: Surface landmarks of neck



- 4 The rounded arch of the *cricoid cartilage* lies below the thyroid cartilage at the upper end of the trachea.
- 5 The trachea runs downwards and backwards from the cricoid cartilage. It is identified by its cartilaginous rings. However, it is partially masked by the *isthmus of the thyroid gland* which lies against second to fourth tracheal rings. The trachea is commonly palpated in the *suprasternal notch* which lies between the tendinous heads of origin of the right and left sternocleidomastoid muscles. In certain diseases, the trachea may shift to one side from the median plane. This indicates a shift in the mediastinum.

# STRUCTURES IN THE ANTERIOR MEDIAN REGION OF THE NECK

#### DISSECTION

The skin over the anterior triangle has already been reflected following dissection in chapter 3. Platysma is also reflected upwards. Identify the structures present in the superficial fascia and structures present in the anterior median region of neck.

#### **Features**

This region includes a strip 2 to 3 cm wide extending from the chin to the sternum. The structures encountered are listed below from superficial to deep.

#### Skin

It is freely movable over the deeper structures due to the looseness of the superficial fascia.

#### **Superficial Fascia**

It contains:

- 1 The upper decussating fibres of the *platysma* for 1 to 2 cm below the chin.
- 2 The anterior jugular veins beginning in the submental region below the chin. It descends in the superficial fascia about 1 cm from the median plane. About 2.5 cm above the sternum, it pierces the investing layer of deep fascia to enter the suprasternal space where it is connected to its fellow of the opposite side by a transverse channel, the jugular venous arch. The vein then turns laterally, runs deep to the sternocleidomastoid just above the clavicle, and ends in the external jugular vein at the posterior border of the sternocleidomastoid (Fig. 4.2).
- 3 A few small *submental lymph nodes* lying on the deep fascia below the chin (Fig. 4.3).
- 4 The terminal filaments of the *transverse* or anterior cutaneous nerve of the neck may be present in it.

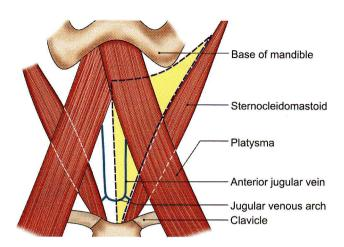

Fig. 4.2: Anterior triangles of the neck showing the platysma and the anterior jugular veins in the superficial fascia

#### Deep Fascia

Above the hyoid bone the investing layer of deep fascia is a single layer in the median plane, but splits on each side to enclose the submandibular salivary gland (see Fig. 7.6).

Between the hyoid bone and the cricoid cartilage, it is a single layer extending between the right and left sternocleidomastoid muscles.

Below the cricoid, the fascia splits to enclose the suprasternal space.

#### Deep Structures Lying above the Hyoid Bone

The *mylohyoid muscle* is overlapped by:

- a. Anterior belly of *digastric* above the hyoid bone.
- b. Superficial part of the *submandibular salivary gland* (Figs 4.3 and 4.4).
- c. Mylohyoid nerve and vessels.
- d. Submental branch of the facial artery.

The anteroinferior part of the *hyoglossus muscle* with its superficial relations may also be exposed during dissection. Structures lying in this corner are:

- a. The intermediate tendon of the *digastric* muscle with its fibrous pulley (Fig. 4.3).
- b. The bifurcated tendon of the *stylohyoid* muscle embracing the digastric tendon.

The *subhyoid bursa* lies between the posterior surface of the body of the hyoid bone and the thyrohyoid membrane. It lessens friction between these two structures during the movements of swallowing (Fig. 4.5).

#### Structures Lying Below the Hyoid Bone

These structures may be grouped into three planes:

- (1) Superficial plane containing the infrahyoid muscles,
- (2) a middle plane consisting of the pretracheal fascia



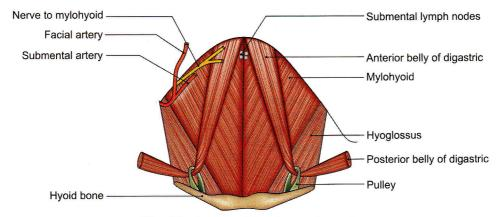

Fig. 4.3: Suprahyoid region, surface view

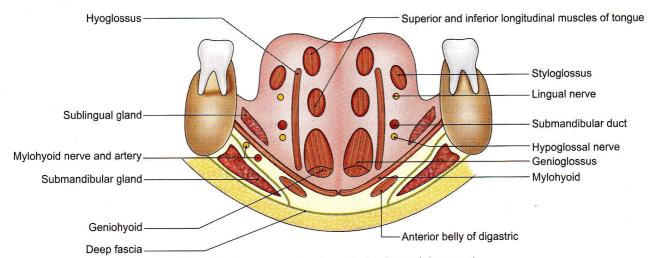

Fig. 4.4: Coronal section through the floor of the mouth

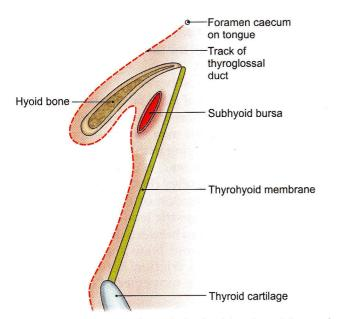

Fig. 4.5: Sagittal section through the hyoid region of the neck showing the subhyoid bursa and its relations

and the thyroid gland, and (3) a deep plane containing the larynx, trachea and structures associated with them.

- 1 Infrahyoid muscles:
  - a. Sternohyoid;
  - b. Sternothyroid;
  - c. Thyrohyoid; and
  - d. Superior belly of omohyoid. These are described in Table 4.1 and Fig. 4.6.
- 2 Pretracheal fascia: It forms the false capsule of the thyroid gland and the suspensory ligaments of Berry which attach the thyroid gland to the cricoid cartilage (see Fig. 8.4).
- 3 Deep to the pretracheal fascia there are:
  - a. The *thyrohyoid membrane* deep to the thyrohyoid muscle: it is pierced by the internal laryngeal nerve and the superior laryngeal vessels (Fig. 4.7).
  - b. Thyroid cartilage.
  - c. *Cricothyroid membrane* with the anastomosis of the cricothyroid arteries on its surface.
  - d. Arch of the cricoid cartilage.
  - e. *Cricothyroid muscle* supplied by the external laryngeal nerve.
  - f. *Trachea*, partly covered by the isthmus of the thyroid gland from the second to fourth rings.
  - g. Carotid sheaths lie on each side of the trachea (see Fig. 3.3).



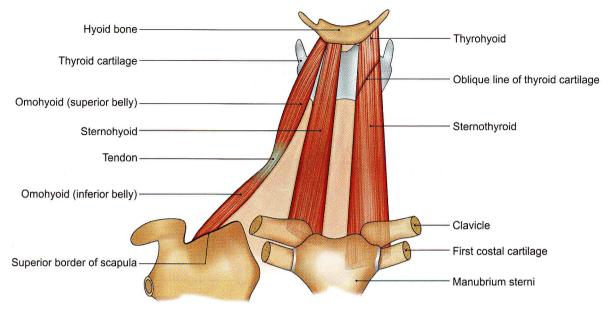

Fig. 4.6: The infrahyoid muscles

#### **CLINICAL ANATOMY**

- The common anterior midline swellings of the neck are:
  - a. Enlarged submental lymph nodes and sublingual dermoid in the submental region.
  - b. Thyroglossal cyst and inflamed subhyoid bursa just below the hyoid bone (Fig. 4.5).
  - c. Goitre, carcinoma of larynx and enlarged lymph nodes in the suprasternal region.
- Tracheostomy is an operation in which the trachea is opened and a tube inserted into it to facilitate breathing. It is most commonly done in the retrothyroid region after retracting the isthmus of the thyroid gland. A suprathyroid tracheostomy is liable to stricture, and an infrathyroid one is difficult due to the depth of the trachea and is also dangerous because numerous vessels lie anterior to the trachea here (Fig. 4.8).
- Cut throat wounds are most commonly situated just above or just below the hyoid bone. The main vessels of the neck usually escape injury because they are pushed backwards to a deeper plane during voluntary extension of the neck.
- Skin incisions to be made parallel to natural creases or Langer's lines (Fig. 4.9).
- Ludwig's angina is the cellulitis of the floor of the mouth. The infection spreads above the mylohyoid forcing the tongue upwards. Mylohyoid is pushed downwards. There is swelling within the mouth as well as below the chin.

#### SUBMENTAL AND DIGASTRICS TRIANGLES

#### DISSECTION

Remove the deep fascia from anterior bellies of digastric muscles to expose parts of two mylohyoid muscles. Clean the boundaries and contents of the submental triangle.

Cut the deep fascia from the mandible and reflect it downwards to expose the submandibular gland. Identify and clean anterior and posterior bellies of digastric muscles, which form the boundaries of digastric triangle. Identify the intermediate tendon of digastric after pulling the submandibular gland laterally. Clean the stylohyoid muscle which envelops the tendon of digastric and is lying along with the posterior belly of digastric muscle. Identify the contents of digastric triangle.

#### **ANTERIOR TRIANGLE**

#### **BOUNDARIES**

The boundaries of the anterior triangle of neck are:

The anterior median plane of the neck medially; sternocleidomastoid laterally; base of the mandible and a line joining the angle of the mandible to the mastoid process, superiorly (Fig. 4.10).

#### **SUBDIVISIONS**

The anterior triangle is subdivided (by the digastric muscle and the superior belly of the omohyoid into:

- a. Submental
- b. Digastric



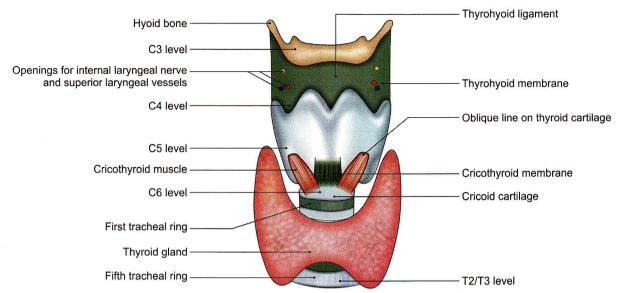

Fig. 4.7: The thyroid gland, the larynx and the trachea seen from the front

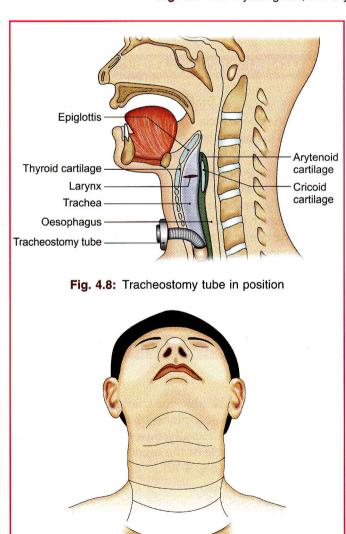

Fig. 4.9: Langer's lines in the neck

- c. Carotid
- d. Muscular triangles (Fig. 4.10).

#### SUBMENTAL TRIANGLE

This is a median triangle. It is bounded as follows.

On each side, there is the anterior belly of the corresponding digastric muscles. Its base is formed by the body of the hyoid bone. Its apex lies at the chin. The floor of the triangle is formed by the right and left mylohyoid muscles and the median raphe uniting them (Fig. 4.3).

#### Contents

- 1 Two to four small *submental lymph nodes* are situated in the superficial fascia between the anterior bellies of the digastric muscles. They drain:
  - a. Superficial tissues below the chin.
  - b. Central part of the lower lip.
  - c. The adjoining gums.
  - d. Anterior part of the floor of the mouth.
  - e. The tip of the tongue. Their efferents pass to the submandibular nodes.
- 2 Small submental veins join to form the anterior jugular veins.

#### **DIGASTRIC TRIANGLE**

The area between the body of the mandible and the hyoid bone is known as the submandibular region. The superficial structures of this region lie in the submental and digastric triangles. The deep structures of the floor of mouth and root of the tongue will be studied separately at a later stage under the heading of submandibular region in Chapter 7.



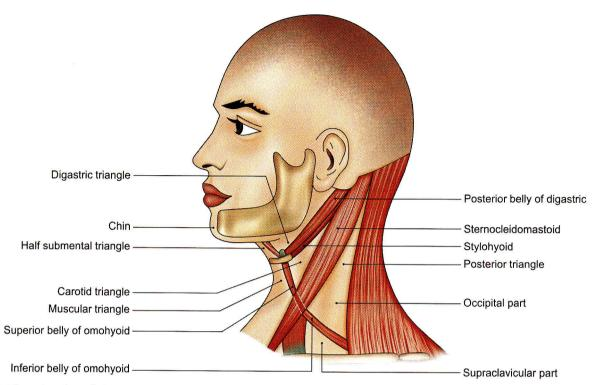

Fig. 4.10: The triangles of the neck. The anterior triangle is subdivided by digastrics and superior belly of omohyoid. Posterior triangle is subdivided by inferior belly of omohyoid

#### **Boundaries**

The boundaries of the digastric triangle are as follows.

Anteroinferiorly: Anterior belly of digastric.

*Posteroinferiorly:* Posterior belly of digastric and the stylohyoid.

Superiorly or base: Base of the mandible and a line joining the angle of the mandible to the mastoid process (Fig. 4.10).

#### Roof

The roof of the triangle is formed by:

- 1 Skin.
- **2** Superficial fascia, containing:
  - a. The platysma.
  - b. The cervical branch of the facial nerve.
  - c. The ascending branch of the transverse or anterior cutaneous nerve of the neck.
- 3 Deep fascia, which splits to enclose the submandibular salivary gland (see Fig. 7.6).

#### Floor

The *floor* is formed by the mylohyoid muscle anteriorly, and by the hyoglossus posteriorly. A small part of the middle constrictor muscle of the pharynx, appears in the floor (Fig. 4.11).

#### Contents

#### Anterior part of the triangle

Structures superficial to mylohyoid are:

- 1 Superficial part of the submandibular salivary gland (Fig. 4.3).
- 2 The facial vein and the submandibular lymph nodes are superficial to it and the facial artery is deep to it.
- 3 Submental artery
- 4 Mylohyoid nerve and vessels.
- **5** The hypoglossal nerve. Other relations will be studied in the submandibular region.

#### Posterior Part of the Triangle

- 1 Superficial structures are:
  - a. Lower part of the parotid gland.
  - b. The external carotid artery before it enters the parotid gland.
- 2 *Deep structures,* passing between the external and internal carotid arteries are:
  - a. The styloglossus.
  - b. The stylopharyngeus.
  - c. The glossopharyngeal nerve (Fig. 4.13).
  - d. The pharyngeal branch of the vagus nerve.
  - e. The styloid process.
  - f. A part of the parotid gland.



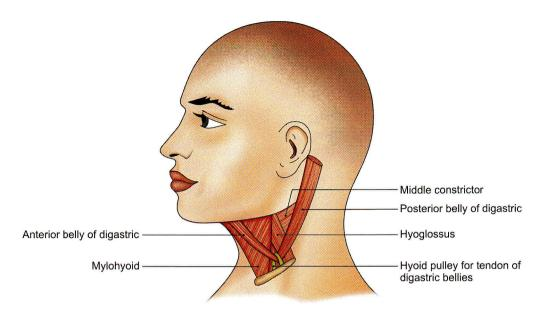

Fig. 4.11: Floor of the digastric triangle

- 3 Deepest structures include:
  - a. The internal carotid artery.
  - b. The internal jugular vein.
  - c. The vagus nerve.

Most of these structures will be studied later.

The *submandibular lymph nodes* are clinically very important because of their wide area of drainage. They are very commonly enlarged. The nodes lie beneath the deep cervical fascia on the surface of the submandibular salivary gland. They *drain*:

- a. Centre of the forehead.
- b. Nose with the frontal, maxillary and ethmoidal air sinuses.
- c. The inner canthus of the eye.
- d. The upper lip and the anterior part of the cheek with the underlying gum and teeth.
- e. The outer part of the lower lip with the lower gums and teeth excluding the incisors.
- f. The anterior two-thirds of the tongue excluding the tip, and the floor of the mouth. They also receive efferents from the submental lymph nodes. The *efferents* from the submandibular nodes pass mostly to the jugulo-omohyoid node and partly to the jugulodigastric node. These nodes are situated

along the internal jugular vein and are members of the deep cervical chain (see Fig. 8.28).

#### CAROTID TRIANGLE

#### DISSECTION

Clean the area situated between posterior belly of digastric and superior belly of omohyoid muscle, to expose the three carotid arteries with internal jugular vein. Trace IX, X, XI and XII nerves in relation to these vessels.

Carefully clean and preserve superior root, the loop and inferior root of ansa cervicalis in relation to anterior aspect of carotid sheath. Locate the sympathetic trunk situated posteromedial to the carotid sheath. Dissect the branches of external carotid artery.

Identify and preserve internal laryngeal nerve in the thyrohyoid interval. Trace it posterosuperiorly till vagus. Also look for external laryngeal nerve supplying the cricothyroid muscle.

The carotid triangle provides a good view of all the large vessels and nerves of the neck, particularly when its posterior boundary is retracted slightly backwards.

#### **BOUNDARIES**

*Anterosuperiorly:* Posterior belly of the digastric muscle; and the stylohyoid (Fig. 4.12).

Anteroinferiorly: Superior belly of the omohyoid.

*Posteriorly:* Anterior border of the sternocleidomastoid muscle.

#### Roof

- 1 Skin.
- 2 Superficial fascia containing:
  - a. The plastysma.
  - b. The cervical branch of the facial nerve.
  - c. The transverse cutaneous nerve of the neck.
- 3 Investing layer of deep cervical fascia.

#### Floor

It is formed by parts of:

- a. The middle constrictor of pharynx.
- b. The inferior constrictor of the pharynx (Fig. 4.12).
- c. Thyrohyoid membrane.





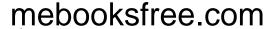

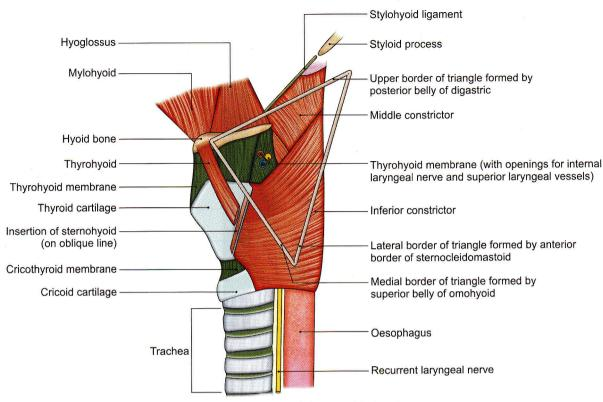

Fig. 4.12: Floor of the carotid triangle

#### CONTENTS

#### **Arteries**

- 1 The common carotid artery with the carotid sinus and the carotid body at its termination;
- Internal carotid artery; and
- The external carotid artery with its superior thyroid, lingual, facial, ascending pharyngeal and occipital branches (Fig. 4.12).

#### **Veins**

- 1 The internal jugular vein.
- 2 The common facial vein draining into the internal jugular vein.
- 3 A pharyngeal vein which usually ends in the internal jugular vein.
- 4 The lingual vein which usually terminates in the internal jugular vein.

#### **Nerves**

- 1 The vagus running vertically downwards.
- 2 The superior laryngeal branch of the vagus, dividing into the external and internal laryngeal nerves.
- 3 The spinal accessory nerve running backwards over the internal jugular vein.
- 4 The hypoglossal nerve running forwards over the external and internal carotid arteries. The hypoglossal nerve gives off the upper root of the ansa cervicalis or descendens hypoglossi, and another branch to the thyrohyoid.

5 Sympathetic chain runs (see Fig. 3.8b) vertically downwards posterior to the carotid sheath. Carotid sheath with its contents (see Fig. 3.8).

Lymph nodes: The deep cervical lymph nodes are situated along the internal jugular vein, and include the jugulodigastric node below the posterior belly of the digastric and the jugulo-omohyoid node above the inferior belly of the omohyoid (see Fig. 8.28).

#### **Common Carotid Artery**

The right common carotid artery is a branch of the brachiocephalic artery. It begins in the neck behind the right sternoclavicular joint (Fig. 4.13). The left common carotid artery is branch of the arch of the aorta. It begins in the thorax in front of the trachea opposite a point a little to the left of the centre of the manubrium. It ascends to the back of left sternoclavicular joint and enters the neck.

In the neck, both arteries have a similar course. Each artery runs upwards within the carotid sheath, under cover of the anterior border of the sternocleidomastoid. It lies in front of the lower four cervical transverse processes. At the level of the upper border of the thyroid cartilage, the artery ends by dividing into the external and internal carotid arteries (Fig. 4.14).

#### **Carotid Sinus**

The termination of the common carotid artery, or the beginning of the internal carotid artery shows a slight



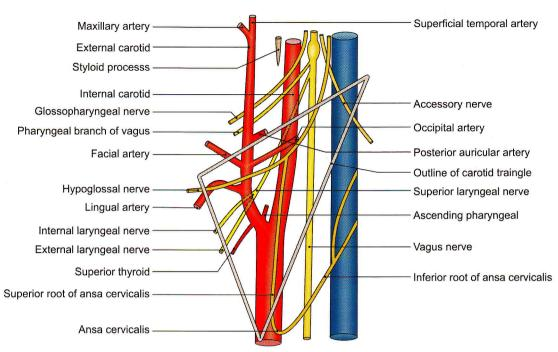

Fig. 4.13: The ninth, tenth, eleventh and twelfth cranial nerves and their branches related to the carotid arteries and to the internal jugular vein, in and around the carotid triangle

dilatation, known as the carotid sinus. In this region, the tunica media is thin, but the adventitia is relatively thick and receives a rich innervation from the glossopharyngeal and sympathetic nerves. The carotid sinus acts as a *baroreceptor* or *pressure receptor* and regulates blood pressure.

# Carotid body

Carotid body is a small, oval reddish brown structure situated behind the bifurcation of the common carotid artery. It receives a rich nerve supply mainly from the glossopharyngeal nerve, but also from the vagus and sympathetic nerves. It acts as a *chemoreceptor* and responds to changes in the oxygen, carbon dioxide and pH content of the blood.

Other *allied chemoreceptors* are found near the arch of the aorta, the ductus arteriosus, and the right subclavian artery. These are supplied by the vagus nerve.

# **CLINICAL ANATOMY**

- The carotid sinus is richly supplied by nerves. In some persons, the sinus may be hypersensitive. In such persons, sudden rotation of the head may cause slowing of heart. This condition is called as "carotid sinus syndrome".
- The supraventricular tachycardia may be controlled by carotid sinus massage, due to inhibitory effects of vagus nerve on the heart.
- The necktie should not be tied tightly, as it may compress both the internal carotid arteries, supplying the brain.

# **External Carotid Artery**

External carotid artery is one of the terminal branches of the common carotid artery. In general, it lies anterior to the internal carotid artery, and is the chief artery of supply to structures in the front of the neck and in the face (Fig. 4.14).

#### Course and Relations

- 1 The external carotid artery begins in the carotid triangle at the level of the upper border of the thyroid cartilage opposite the disc between the third and fourth cervical vertebrae. It runs upwards and slightly backwards and laterally, and terminates behind the neck of the mandible by dividing into the maxillary and superficial temporal arteries.
- 2 The external carotid artery has a *slightly curved course*, so that it is anteromedial to the internal carotid artery in its lower part, and anterolateral to the internal carotid artery in its upper part.
- 3 *In the carotid triangle,* the external carotid artery is comparatively superficial, and lies under cover of the anterior border of the sternocleidomastoid. The artery is crossed superficially by the cervical branch of the facial nerve, the hypoglossal nerve, and the facial, lingual and superior thyroid veins. Deep to the artery, there are:
  - a. The wall of the pharynx.
  - b. The superior laryngeal nerve which divides into the external and internal laryngeal nerves.
  - c. The ascending pharyngeal artery (Fig. 4.14).



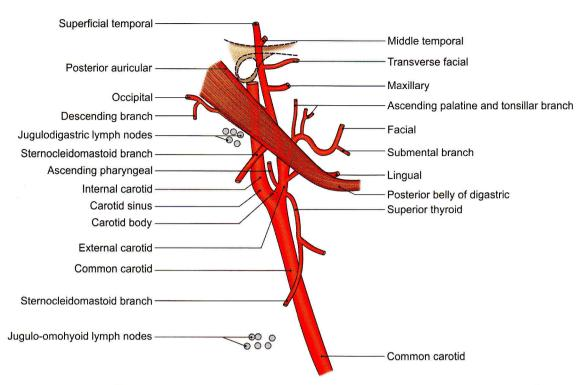

Fig. 4.14: Carotid arteries, branches of the external carotid artery

- 4 Above the carotid triangle, the external carotid artery lies deep in the substance of the parotid gland. Within the gland, it is related superficially to the retromandibular vein and the facial nerve (see Fig. 5.4). Deep to the external carotid artery, there are:
  - a. The internal carotid artery.
  - b. Structures passing between the external and internal carotid arteries; these being styloglossus, stylopharyngeus, IX nerve, pharyngeal branch of X, and styloid process.
  - c. Two structures deep to the internal carotid artery, namely the superior laryngeal nerve (Fig. 4.13) and the superior cervical sympathetic ganglion.

#### **Branches**

The external carotid artery gives off eight branches which may be grouped as follows.

#### Anterior

- 1 Superior thyroid (Fig. 4.14)
- 2 Lingual
- 3 Facial (see Appendix 1)

#### Posterior

- 1 Occipital
- 2 Posterior auricular.

#### Medial

Ascending pharyngeal.

#### **Terminal**

- 1 Maxillary
- 2 Superficial temporal (Fig. 4.14).

# Superior Thyroid Artery

The superior thyroid artery arises from the external carotid artery just below the level of the greater cornua of the hyoid bone.

It runs downwards and forwards parallel and just superficial to the external laryngeal nerve.

It passes deep to the three long infrahyoid muscles to reach the upper pole of the lateral lobe of the thyroid gland.

Its relationship to the external laryngeal nerve, which supplies the cricothyroid muscle is important to the surgeon during thyroid surgery. The artery and nerve are close to each other higher up, but diverge slightly near the gland. To avoid injury to the nerve, the superior thyroid artery is ligated as near the gland as possible (*see* Fig. 8.5).

Apart from its terminal branches to the thyroid gland, it gives one important branch, the *superior laryngeal artery* which pierces the thyrohyoid membrane in company with the internal laryngeal nerve (Fig. 4.7). The superior thyroid artery also gives a sternocleidomastoid branch to that muscle and a cricothyroid branch that anastomoses with the artery of the opposite side in front of the cricovocal membrane.



# **Lingual Artery**

The lingual artery arises from the external carotid artery opposite the tip of the greater cornua of the hyoid bone. It is tortuous in its course.

Its course is divided into three parts by the hyoglossus muscle.

The *first part* lies in the carotid triangle. It forms a characteristic upward loop which is crossed by the hypoglossal nerve (Fig. 4.15). The lingual loop permits free movements of the hyoid bone.

The *second part* lies deep to the hyoglossus along the upper border of hyoid bone. It is superficial to the middle constrictor of the pharynx.

The *third part* is called the arteria profunda linguae, or the *deep lingual artery*. It runs upwards along the anterior border of the hyoglossus, and then horizontally forwards on the undersurface of the tongue as the *fourth part*. In its vertical course, it lies between the genioglossus medially and the inferior longitudinal muscle of the tongue laterally. The horizontal part of the artery is accompanied by the lingual nerve.

During surgical removal of the tongue, the first part of the artery is ligated before it gives any branch to the tongue or to the tonsil.

# **Facial Artery**

The facial artery arises from the external carotid just above the tip of the greater cornua of the hyoid bone.

It runs upwards first in the neck as cervical part and then on the face as facial part. The course of the artery in both places is tortuous. The tortuosity in the neck allows free movements of the pharynx during deglutition. On the face, it allows free movements of the mandible, the lips and the cheek during mastication and during various facial expressions. The artery escapes traction and pressure during these movements.

The *cervical part* of the facial artery runs upwards on the superior constrictor of pharynx deep to the posterior belly of the digastric, with the stylohyoid and to the ramus of the mandible.

It grooves the posterior border of the submandibular salivary gland. Next the artery makes an S-bend (two loops) first winding down over the submandibular gland, and then up over the base of the mandible (*see* Fig. 7.8).

The *facial part* of the facial artery enters the face at anteroinferior angle of masseter muscle, runs upwards close to angle of mouth, side of nose till medial angle of eye. It is described in Chapter 2.

The cervical part of the facial artery gives off the ascending palatine, tonsillar, submental, and glandular branches for the submandibular salivary gland and lymph nodes.

The ascending palatine artery arises near the origin of the facial artery. It passes upwards between the styloglossus and the stylopharyngeus, crosses over the upper border of the superior constrictor and supplies the tonsil and the root of the tongue.

The *submental branch* is a large artery which accompanies the mylohyoid nerve, and supplies the submental triangle and the sublingual salivary gland.

#### Occipital Artery

The occipital artery arises from the posterior aspect of the external carotid artery, opposite the origin of the facial artery.

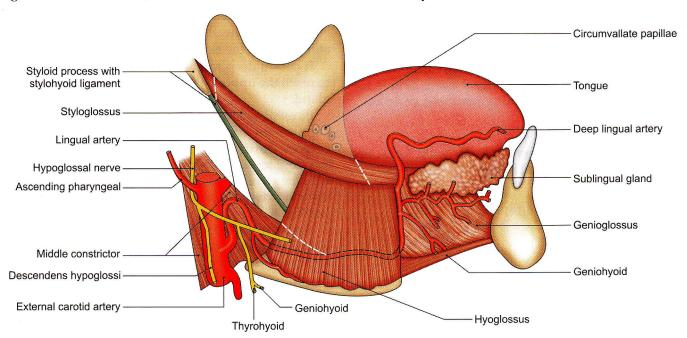

Fig. 4.15: The lingual artery

# mebooksfree.com



It is crossed at its origin by the hypoglossal nerve.

In the carotid triangle, the artery gives two sternocleidomastoid branches. The upper branch accompanies the accessory nerve, and the lower branch arises near the origin of the occipital artery.

The further course of the artery in scalp has been described in Chapter 10 (see Fig. 10.5).

# Posterior Auricular Artery

The posterior auricular artery arises from the posterior aspect of the external carotid just above the posterior belly of the digastric (Fig. 4.14).

It runs upwards and backwards deep to the parotid gland, but superficial to the styloid process. It crosses the base of the mastoid process, and ascends behind the auricle.

It supplies the back of the auricle, the skin over the mastoid process, and over the back of the scalp. It is cut in incisions for mastoid operations. Its *stylomastoid branch* enters the stylomastoid foramen, and supplies the middle ear, the mastoid antrum and air cells, the semicircular canals, and the facial nerve.

# **Ascending Pharyngeal Artery**

This is a small branch that arises from the medial side of the external carotid artery. It arises very close to the lower end of external carotid artery (*see* Fig. 14.16).

It runs vertically upwards between the side wall of the pharynx, and the tonsil, medial wall of the middle ear and, the auditory tube. It sends meningeal branches into the cranial cavity through the foramen lacerum, the jugular foramen and the hypoglossal canal.

#### Maxillary Artery

This is the larger terminal branch of the external carotid artery. It begins behind the neck of the mandible under cover of the parotid gland. It runs forwards deep to the neck of the mandible below the auriculotemporal nerve, and enters the infratemporal fossa where it will be studied at a later stage (*see* Chapter 6).

# Superficial Temporal Artery

- 1 It is the smaller terminal branch of the external carotid artery. It begins, behind the neck of the mandible under cover of the parotid gland (*see* Fig. 5.5a).
- 2 It runs vertically upwards, crossing the root of the zygoma or preauricular point, where its *pulsations* can be easily felt. About 5 cm above the zygoma, it divides into anterior and posterior branches which supply the temple and scalp. The anterior branch anastomoses with the supraorbital and supratrochlear branches of the ophthalmic artery.
- 3 In addition to the branches which supply the temple, the scalp, the parotid gland, the auricle and the facial muscles, the superficial temporal artery gives off a

transverse facial artery, already studied with the face, and a middle temporal artery which runs on the temporal fossa deep to the temporalis muscle.

# **Ansa Cervicalis or Ansa Hypoglossi**

This is a thin nerve loop that lies embedded in the anterior wall of the carotid sheath over the lower part of the larynx. It supplies the infrahyoid muscles (Fig 4.16).

#### **Formation**

It is formed by a superior and an inferior root. The *superior root* is the continuation of the descending branch of the hypoglossal nerve. Its fibres are derived from the first cervical nerve. This root descends over the internal carotid artery and the common carotid artery.

The *inferior root* or descending cervical nerve is derived from second and third cervical spinal nerves. As this root descends, it winds round the internal jugular vein, and then continues anteroinferiorly to join the superior root in front of the common carotid artery (Fig. 4.16).

# Distribution

Superior root: To the superior belly of the omohyoid.

Ansa cervicalis: To the sternohyoid, the sternothyroid and the inferior belly of the omohyoid.

Note that the thyrohyoid and geniohyoid are supplied by separate branches from the first cervical nerve through the hypoglossal nerve (Fig. 4.16).

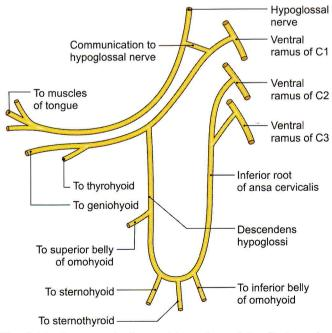

Fig. 4.16: Ansa cervicalis, and branches of the first cervical nerve distributed through the hypoglossal nerve



# MUSCULAR TRIANGLE

#### DISSECTION

Identify the infrahyoid muscles on each side of the median plane. Cut through the origin of sternocleido-mastoid muscle and reflect it upwards. Trace the nerve supply of infrahyoid muscles.

The superficial structures in the infrahyoid region are included in this triangle. The deeper structures (thyroid gland, trachea, oesophagus, etc.) will be studied separately at a later stage.

# **BOUNDARIES**

*Anteriorly:* Anterior median line of the neck from the hyoid bone to the sternum.

*Posterosuperiorly:* Superior belly of the omohyoid muscle (Fig. 4.6).

Posteroinferiorly: Anterior border of the sternocleidomastoid muscle.

#### Contents

The infrahyoid muscles are the chief contents of the triangle. These muscles may also be regarded arbitrarily as forming the floor of the triangle (Fig. 4.6).

The infrahyoid muscles are:

- a. Sternohyoid
- b. Sternothyroid
- c. Thyrohyoid
- d. Omohyoid.

These ribbon muscles have the following general features.

- a. They are arranged in two layers, superficial (sternohyoid and omohyoid) and deep (sternothyroid and thyrohyoid) (Fig. 4.6).
- b. All of them are supplied by the ventral rami of first, second and third cervical spinal nerves.
- c. Because of their attachment to the hyoid bone and to the thyroid cartilage, they move these structures.
- d. Sternohyoid, superior belly of omohyoid, sternothyroid lie superficial to the lateral or superficial convex surface of the thyroid gland.
- e. The anterior surface of isthmus of thyroid gland is covered by right and left sternothyroid and sternohyoid muscles.

The specific details of infrahyoid muscles are shown in Table 4.1.

	Tal	ole 4.1: Infrahyoid muscl	es	
Muscle	Proximal attachment	Distal attachment	Nerve supply	Actions
1. Sternohyoid (Fig. 4.6)	<ul> <li>a. Posterior surface of manubrium sterni</li> <li>b. Adjoining parts of the clavicle and the posterior sternoclavicular ligament</li> </ul>	Medial part of lower border of hyoid bone	Ansa cervicalis C1, C2, C3	Depresses the hyoid bone following its elevation during swallowing and during vocal movements
Sternothyroid:     It lies deep to the sternohyoid	<ul><li>a. Posterior surface of manubrium sterni</li><li>b. Adjoining part of first costal cartilage</li></ul>	Oblique line on the lamina of the thyroid cartilage	Ansa cervicalis C1, C2, C3	Depresses the larynx after it has been elevated in swallowing and in vocal movements
3. Thyrohyoid: It lies deep to the sternohyoid	Oblique line of thyroid cartilage	Lower border of the body and the greater cornua of the hyoid bone	C1 through hypoglossal nerve	<ul> <li>a. Depresses the hyoid bone</li> <li>b. Elevates the larynx when the hyoid is fixed by the suprahyoid muscles</li> </ul>
4. Omohyoid: It has an inferior belly, a common tendon and a superior belly. It arises by the inferior belly, and is inserted through the superior belly	<ul><li>a. Upper border of scapula near the suprascapular notch</li><li>b. Adjoining part of suprascapular ligament</li></ul>	Lower border of body of hyoid bone lateral to the sternohyoid. The central tendon lies on the internal jugular vein at the level of the cricoid cartilage and is bound to the clavicle by a fascial pulley	Superior belly by the superior root of the ansa cervicalis, and inferior belly by inferior root of ansa cervicalis	Depresses the hyoid bone following its elevation during swallowing or in vocal movements



#### **Mnemonics**



# External carotid artery branches

**S**uperior thyroid (anterior)

Ascending pharyngeal (medial)

Lingual (anterior)

Facial (anterior)

Occipital (posterior)

Posterior auricular (posterior)

Superficial temporal (terminal)

Maxillary (terminal)

# **FACTS TO REMEMBER**

- Apex of anterior triangle of neck is close to the sternum, while that of posterior triangle is close to the mastoid process.
- Submental triangle is half on each side of the midline.
- Maximum blood vessels are present in the carotid triangle
- Superficial temporal artery can be palpated at the preauricular point.

• The necktie should not be tied tightly, as it may compress both the internal carotid arteries, supplying the brain.

# CLINICOANATOMICAL PROBLEM

A patient is undergoing abdominal surgery. Anaesthetist is sitting at the head end of the table and monitoring patient's pulse by palpating arteries in the head and neck region

- What artery is the anaesthetist palpating?
- Name the other palpable arteries in the body.

Ans: The anaesthetist has been monitoring the pulse by palpating the common carotid artery at the anterior border of sternocleidomastoid muscle. He need not get up to feel the radial pulse repeatedly.

Other palpable arteries in head and neck are superficial temporal and facial. In upper limb palpable arteries are third part of axillary artery, brachial artery and radial pulse.

In abdomen one can feel abdominal aorta pulsation when one lies supine

Palpable arteries in lower limb are femoral at head of femur, popliteal, dorsalis pedis and posterior tibial.

# MULTIPLE CHOICE QUESTIONS

- 1. Only medial branch external carotid artery is:
  - a. Superior thyroid
  - b. Lingual
  - c. Ascending pharyngeal
  - d. Maxillary
- **2.** All the following are branches of external carotid *except*:
  - a. Posterior ethmoidal
  - b. Occipital
  - c. Lingual
  - d. Facial
- **3.** Muscles forming boundaries of carotid triangle are all *except*:
  - a. Posterior belly of digastric
  - b. Superior belly of omohyoid
  - Inferior belly of omohyoid
  - d. Sternocleidomastoid

- 4. Hyoid bone develops from:
  - a. 1st and 2nd arches b. 2nd and 3rd arches
  - c. 3rd and 4th arches d. 1st, 2nd and 3rd arches
- **5.** Which of the following is not a palpable artery in head and neck?
  - a. Facial artery
  - b. Superficial temporal artery
  - c. Lingual artery
  - d. Common carotid artery
- **6.** Which of the following is not a infrahyoid muscle?
  - a. Sternohyoid
- b. Sternothyoid
- c. Thyrohyoid
- d. Omohyoid-inferior belly
- 7. Which of the following nerve runs with vagus between internal carotid artery and internal jugular vein till the angle of the mandible?
  - a. Hypoglossal
- b. Accessory
- c. Glossopharyngeal d. Maxillary

#### **ANSWERS**

1. c 2. a 3. c 4. b 5. c 6. d 7. a



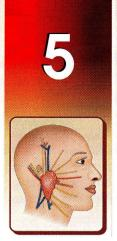

# **Parotid Region**

Eat, drink and feel no sorrow; For there may not be a tomorrow

# INTRODUCTION

Parotid region contains the largest serous salivary gland and the "queen of the face", the facial nerve. Parotid gland contains vertically disposed blood vessels and horizontally situated facial nerve and its various branches. Parotid gland gets affected by virus of mumps, which can extend the territory of its attack up to gonads as well. One must be careful of the branches of facial nerve while incising the parotid abscess by giving horizontal incision. Facial nerve is described in Chapter 24.

# **SALIVARY GLANDS**

There are three pairs of large salivary glands—the parotid, submandibular and sublingual. In addition, there are numerous small glands in the tongue, the palate, the cheeks and the lips. These glands produce saliva which keeps the oral cavity moist, and helps in chewing and swallowing. The saliva also contains enzymes that aid digestion.

# PAROTID GLAND

# DISSECTION

Carefully cut through the fascial covering of the parotid gland from the zygomatic arch above to the angle of mandible below. While removing tough fascia, dissect the structures emerging at the periphery of the gland.

Trace the duct of the parotid gland anteriorly till the buccinator muscle. Trace one or more of the branches of facial nerve till its trunk in the posterior part of the gland. The trunk can be followed till the stylomastoid foramen. Trace its posterior auricular branch. Trace the course of retromandibular vein and external carotid artery in the gland, removing the glands in pieces. Clean the facial nerve already dissected. Study the entire course of facial nerve from its beginning to the end.

Facial nerve is the main nerve of the face, supplying all the muscles of facial expression, carrying secretomotor fibres to submandibular, sublingual salivary glands, including those in tongue and floor of mouth. It is also secretomotor to glands in the nasal cavity, palate and the lacrimal gland. It is responsible enough for carrying the taste fibres from anterior two-thirds of tongue also except from the vallate papillae (see Chapter 24).

#### **Features**

(Para = around; otic = ear)

The parotid is the largest of the salivary glands. It weighs about 15 g. It is situated below the external acoustic meatus, between the ramus of the mandible and the sternocleidomastoid. The gland overlaps these structures. Anteriorly, the gland also overlaps the masseter muscle (Fig. 5.1). A part of this forward extension is often detached, and is known as the accessory parotid, and it lies between the zygomatic arch and the parotid duct.

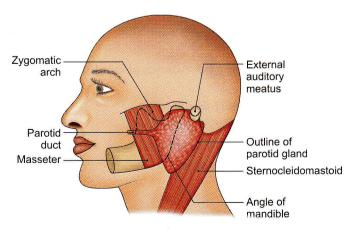

Fig. 5.1: Position of parotid gland



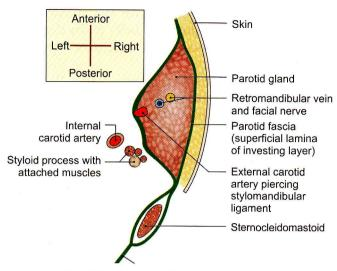

Fig. 5.2: Capsule of the parotid gland

# Capsule of Parotid Gland

The investing layer of the deep cervical fascia forms a capsule for the gland (Fig. 5.2). The fascia splits (between the angle of the mandible and the mastoid process) to enclose the gland. The superficial lamina, thick and adherent to the gland, is attached above to the zygomatic arch. The deep lamina is thin and is attached to the styloid process, the angle and posterior border of the ramus of the mandible and the tympanic plate. A portion of the deep lamina, extending between the styloid process and the mandible, is thickened to form the *stylomandibular ligament* which separates the

parotid gland from the submandibular salivary gland. The ligament is pierced by the external carotid artery.

# **CLINICAL ANATOMY**

- Parotid swellings are very painful due to the unyielding nature of the parotid fascia.
- Mumps is an infectious disease of the salivary glands (usually the parotid) caused by a specific virus. Viral parotitis or mumps characteristically does not suppurate. Its complications are orchitis and pancreatitis.

#### **External Features**

The gland resembles a three sided pyramid.

The apex of the pyramid is directed downwards (Fig. 5.3).

The gland has four surfaces:

- a. Superior (base of the pyramid)
- b. Superficial (Fig. 5.3)
- c. Anteromedial
- d. Posteromedial (Fig. 5.4a).

The surfaces are separated by three borders:

- a. Anterior (Fig. 5.4b)
- b. Posterior
- c. Medial/pharyngeal

# Relations

The *apex* (Fig. 5.3) overlaps the posterior belly of the digastric and the adjoining part of the carotid triangle. The cervical branch of the facial nerve and the two

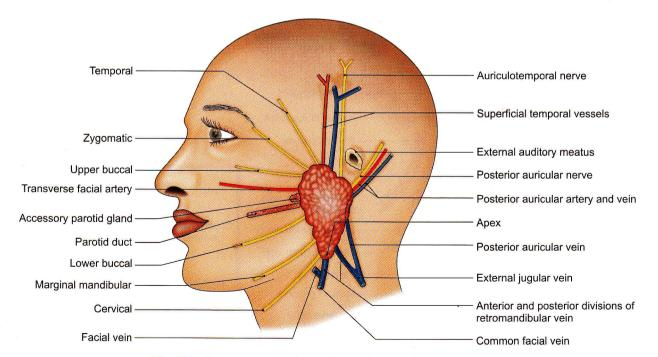

Fig. 5.3: Structures emerging at the periphery of the parotid gland



divisions of the retromandibular vein emerge near the apex.

# Surfaces

The *superior surface* or base forms the upper end of the gland which is small and concave. It is related to:

- a. The cartilaginous part of the external acoustic meatus.
- b. The posterior surface of the temporomandibular joint.
- c. The superficial temporal vessels.
- d. The auriculotemporal nerve (Fig. 5.3).

The *superficial surface* is the largest of the four surfaces. It is covered with:

- a. Skin
- b. Superficial fascia containing the anterior branches of the great auricular nerve, the preauricular or superficial parotid lymph nodes and the posterior fibres of the platysma and risorius.
- c. The parotid fascia which is thick and adherent to the gland (Fig. 5.2).
- d. A few deep parotid lymph nodes embedded in the gland (Fig. 5.1).

The anteromedial surface (Fig. 5.4a) is grooved by the posterior border of the ramus of the mandible. It is related to:

- a. The masseter
- b. The lateral surface of the temporomandibular joint.
- c. The posterior border of the ramus of the mandible
- d. The medial pterygoid
- e. The emerging branches of the facial nerve.

The *posteromedial surface* (Fig. 5.4a) is moulded to the mastoid and the styloid processes and the structures attached to them. Thus it is related to:

- a. The mastoid process, with the sternocleidomastoid and the posterior belly of the digastric.
- b. The styloid process, with structures attached to it.
- c. The external carotid artery enters the gland through this surface and the internal carotid artery lies deep to the styloid process (Fig. 5.4a).

#### **Borders**

The *anterior border* separates the superficial surface from the anteromedial surface. It extends from the anterior part of the superior surface to the apex. The following structures emerge at this border:

- a. The parotid duct.
- b. Most of the terminal branches of the facial nerve.
- c. The transverse facial vessels. In addition, the accessory parotid gland lies on the parotid duct close to this border (Fig. 5.3).

The *posterior border* separates the superficial surface from the posteromedial surface. It overlaps the sternocleidomastoid (Fig. 5.4b).

The *medial edge* or pharyngeal *border* separates the anteromedial surface from the posteromedial surface. It is related to the lateral wall of the pharynx (Fig. 5.4a).

# Structures within the parotid gland

From medial to the lateral side, these are as follows.

1 Arteries: The external carotid artery enters the gland through its posteromedial surface (Fig. 5.5a). The maxillary artery leaves the gland through its anteromedial surface. The superficial temporal artery gives transverse facial artery and emerges at the anterior part of the superior surface.





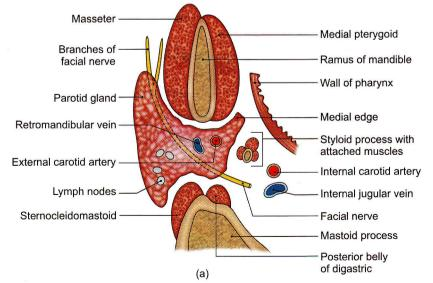

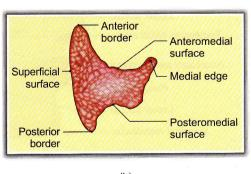

Figs 5.4a and b: (a) Horizontal section through the parotid gland showing its relations and the structures passing through it, and (b) gross features of parotid gland



- 2 *Veins:* The retromandibular vein is formed within the gland by the union of the superficial temporal and maxillary veins. In the lower part of the gland, the vein divides into anterior and posterior divisions which emerge close to the apex (lower pole) of the gland (Fig. 5.5b).
- 3 The *facial nerve* exits from cranial cavity through stylomastoid foramen and enters the gland through the upper part of its posteromedial surface, and divides into its terminal branches within the gland. The branches leave the gland through its anteromedial surface, and appear on the surface at the anterior border (Fig. 5.5c).

Facial nerve lies in relation to isthmus of the gland which separates large superficial part from small deep part of the gland. Facial nerve divides into two branches (Figs 5.5d and e):

- a. *Temporofacial*: Divides into temporal and zygomatic branches.
- b. Cervicofacial: Divides into buccal, marginal mandibular and cervical branches.

The various branches (5–6) of facial nerve radiate like a goose-foot from the curved anterior border of the parotid gland to supply the respective muscles of facial expression. This pattern of branching is called "pes anserinus".

4 Parotid lymph nodes.

# Patey's faciovenous plane

The gland is composed of a large superficial and a small deep part, the two being connected by an 'isthmus' around which facial nerve divides (Fig. 5.5d).

Accessory processes of parotid gland Facial process — along parotid duct



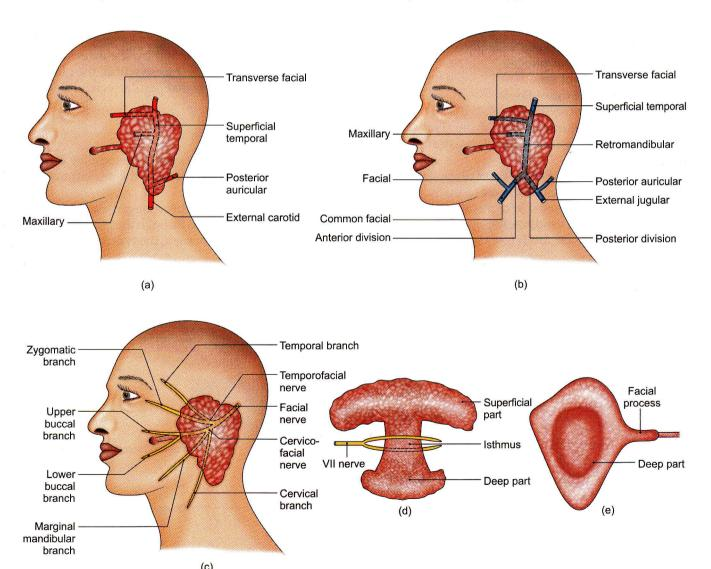

Figs 5.5a to e: Structures within the parotid gland: (a) Arteries, (b) veins, (c) nerves, (d) two parts of the parotid gland are separated by isthmus, and (e) superficial part overlapping the deep part



Pterygoid process — between mandibular ramus and medial pterygoid.

Glenoid process — between external acoustic meatus and temporomandibular joint

Poststyloid process

# Parotid Duct/Stenson's Duct (Dutch Anatomist 1638–86)

It is thick walled and is about 5 cm long. It emerges from the middle of the anterior border of the gland (Fig. 5.1). It runs forwards and slightly downwards on the masseter. Here its relations are:

# Superiorly

- 1 Accessory parotid gland.
- 2 The transverse facial vessels (Fig. 5.3).
- **3** Upper buccal branch of the facial nerve.

# Inferiorly

The lower buccal branch of the facial nerve.

At the anterior border of the masseter, the parotid duct turns medially and pierces:

- a. The buccal pad of fat.
- b. The buccopharyngeal fascia.
- c. The buccinator (obliquely).

Because of the oblique course of the duct through the buccinator, inflation of the duct is prevented during blowing.

The duct runs forwards for a short distance between the buccinator and the oral mucosa. Finally, the duct turns medially and opens into the vestibule of the mouth (gingivobuccal vestibule) opposite the crown of the upper second molar tooth (*see* Fig. 2.26).

# **CLINICAL ANATOMY**

- A *parotid abscess* may be caused by spread of infection from the opening of parotid duct in the mouth cavity (Fig. 5.6).
- Parotidectomy is the removal of the parotid gland. After this operation, at times, there may be regeneration of the secretomotor fibres in the auriculotemporal nerve which join the great auricular nerve. This causes stimulation of the sweat glands and hyperaemia in the area of its distribution, thus producing redness and sweating in the area of skin supplied by the nerve. This clinical entity is called *Frey syndrome*. Whenever, such a person chews there is increased sweating in the region supplied by auriculotemporal nerve. So it is also called 'auriculotemporal syndrome'.

# **Blood Supply**

The parotid gland is supplied by the external carotid artery and its branches that arise within the gland. The veins drain into the external jugular vein and internal jugular vein.

# **Nerve Supply**

1 Parasympathetic nerves are secretomotor (Fig. 5.7). They reach the gland through the auriculotemporal nerve.

The preganglionic fibres begin in the inferior salivatory nucleus; pass through the glossopharyngeal nerve, its tympanic branch, the tympanic plexus and





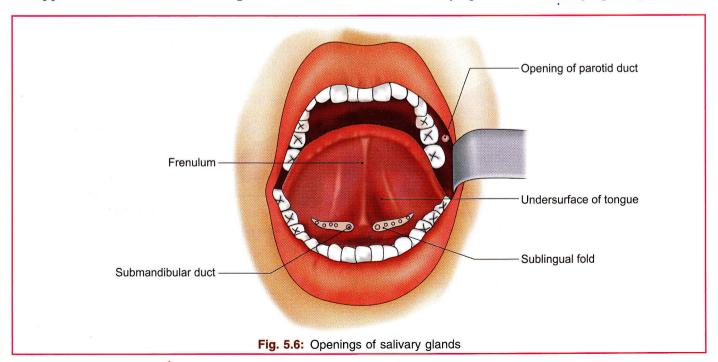

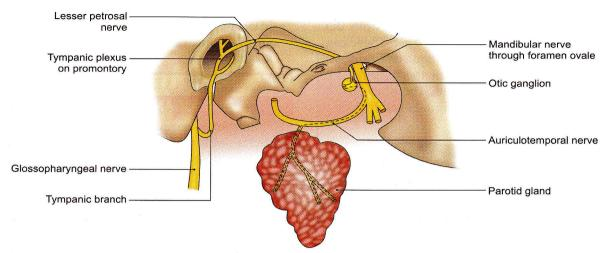

Fig. 5.7: Parasympathetic nerve supply to the parotid gland

the lesser petrosal nerve; and relay in the otic ganglion.

The postganglionic fibres pass through the auriculotemporal nerve and reach the gland. This is shown in Flow chart 5.1.

- 2 Sympathetic nerves are vasomotor, and are derived from the plexus around the middle meningeal artery.
- 3 Sensory nerves to the gland come from the auriculotemporal nerve, but the parotid fascia is innervated by the sensory fibres of the great auricular nerve (C2, C3).

# Lymphatic Drainage

Lymph drains first to the parotid nodes and from there to the upper deep cervical nodes.

Flow chart 5.1: Tracing nerve supply of parotid gland



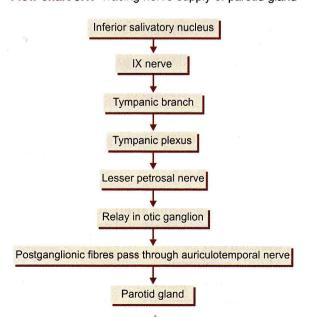

# **Parotid Lymph Nodes**

The parotid lymph nodes lie partly in the superficial fascia and partly deep to the deep fascia over the parotid gland (Fig. 5.1). They drain:

- a. Temple
- b. Side of the scalp
- c. Lateral surface of the auricle
- d. External acoustic meatus
- e. Middle ear
- f. Parotid gland
- g. Upper part of the cheek
- h. Parts of the eyelids and orbit.

Efferents from these nodes pass to the upper group of deep cervical nodes.

# **DEVELOPMENT**

The parotid gland is ectodermal in origin. It develops from the buccal epithelium just lateral to the angle of mouth. The outgrowth branches repeatedly to form the duct system and acini. The mesoderm forms the intervening connective tissue septa.

# **CLINICAL ANATOMY**

- A parotid abscess is best drained by horizontal incision known as Hilton's method (Fig. 5.8) below the angle of mandible
- During surgical removal of the parotid gland or parotidectomy, the facial nerve is preserved by removing the gland in two parts, superficial and deep separately. The plane of cleavage is defined by tracing the nerve from behind forwards.
- Mixed parotid tumour is a slow growing lobulated painless tumour without any involvement of the facial nerve. Malignant change of such a tumour is indicated by pain, rapid growth, fixity with hardness, involvement of the facial nerve, and enlargement of cervical lymph nodes.

 The parotid calculi may get formed within the parotid gland or in its Stenson's duct. These can be located by injecting a radiopaque dye through its opening in the vestibule of the mouth. The procedure is called 'Sialogram'. The duct can be examined by a spatula or bidigital examination.

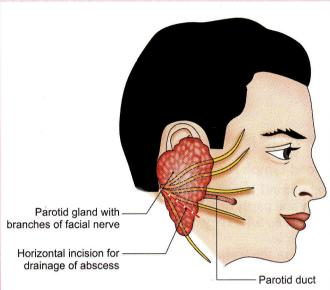

Fig. 5.8: Horizontal incision for draining parotid abscess. Branches of facial nerve also seen

# FACTS TO REMEMBER

- Facial nerve courses through the parotid gland, without supplying any structure in it.
- Skin over the parotid gland is supplied by great auricular nerve, C2, C3.
- Deepest structure in the substance of parotid gland is the external carotid artery
- Otic ganglion is the only parasympathetic ganglion with 4 roots
- Facial nerve divides into temporofacial and cervicofacial branches. The former gives temporal and zygomatic branches. The latter gives buccal, marginal mandibular and cervical branches

 Facial nerve passes through two foramina of skull, i.e internal acoustic meatus and stylomastoid foramen.

# **CLINICOANATOMICAL PROBLEM**

A young man complained of fever and sore throat, noted a swelling and felt pain on both sides of his face in front of the ear. Within a few days, he noted swellings below his jaw and below his chin. He suddenly started looking very healthy by facial appearance. The pain increased while chewing or drinking lemon juice. The physician noted enlargement of all three salivary glands on both sides of the face.

- Where do the ducts of salivary glands open?
- Why did the pain increase while chewing?
- Why did the pain increase while drinking lemon juice?

Ans: The duct of the parotid gland opens at a papilla in the vestibule of mouth opposite the 2nd upper molar tooth. The duct of submandibular gland opens at the papilla on the sublingual fold. The sublingual gland opens by 10–12 ducts on the sublingual fold.

The investing layer of cervical fascia encloses both the parotid and the submandibular glands and is attached to the lower border of the mandible. As mandible moves during chewing, the fascia gets stretched which results in pain. The fascia and skin are supplied by the great auricular nerve.

While drinking lemon juice, there is lot of pain, as the salivary secretion is stimulated by the acid of the lemon juice.

The investing layer of cervical fascia encloses: two muscles, the trapezius and the sternocleidomastoid; two spaces, the suprasternal space and the supraclavicular space; two glands, the parotid and the submandibular glands; and forms two pulleys, one for the intermediate tendon of digastric and one for the intermediate tendon of omohyoid muscle.

#### MULTIPLE CHOICE QUESTIONS

- **1.** Nerve carrying postganglionic parasympathetic fibres of the parotid gland is:
  - a. Facial
- b. Auriculotemporal
- c. Inferior alveolar
- d. Buccal
- **2.** Somata of postganglionic secretomotor fibres to parotid gland lie in:
  - a. Ciliary ganglion
  - b. Pterygopalatine ganglion

- c. Otic ganglion
- d. Submandibular ganglion
- **3.** Which of the following artery passes between the roots of the auriculotemporal nerve?
  - a. Maxillary
  - b. Middle meningeal
  - c. Superficial temporal
  - d. Accessory meningeal





- **4.** Vein formed by union of posterior division of retromandibular and posterior auricular vein is:
  - a. Internal jugular
- b. External jugular
- c. Common facial
- d. Anterior jugular
- **5.** All of the following are peripheral parasympathetic ganglia *except*:
  - a. Otic
- b. Ciliary
- c. Pterygopalatine
- d. Geniculate
- 6. Which artery is not inside the parotid gland?
  - a. External carotid
  - b. Internal carotid

- c. Superficial temporal
- d. Maxillary
- 7. One of the following nerves is not related to parotid gland:
  - a. Temporal branch of facial
  - b. Zygomatic branch of facial
  - c. Buccal branch of facial
  - d. Posterior superior alveolar branch of maxillary
- **8.** Pes anserinus is the arrangement in which of the following nerves?
  - a. Vagus
- b. Trigeminal
- c. Facial
- d. Glossopharyngeal

ANSWERS	
1.b 2.c 3.b 4.b 5.d 6.b 7.d 8.c	



# Temporal and Infratemporal Regions

Best physicians are: Doctor Quiet, Doctor Rest, Doctor Diet and Doctor Merryman —Regimen of Salerno

#### INTRODUCTION

Temporal and infratemporal regions include muscles of mastication, which develop from mesoderm of first branchial arch. Only one joint, the temporomandibular joint, is present on each side between the base of skull and mandible to allow movements during speech and mastication.

The parasympathetic ganglion is the otic ganglion, the only ganglion with four roots, i.e. sensory, sympathetic, motor and secretomotor or parasympathetic.

The blood supply of this region is through the maxillary artery. Middle meningeal artery is its most important branch, as its injury results in extradural haemorrhage.

# **TEMPORAL FOSSA**

In order to understand these regions, the osteology of the temporal fossa, and the infratemporal fossa should be studied. The *temporal fossa* lies on the side of the skull, and is bounded by the superior temporal line and the zygomatic arch.

#### **BOUNDARIES**

Anterior: Zygomatic and frontal bones (Fig. 6.1).

*Posterior*: Inferior temporal line and supramastoid crest.

Superior: Superior temporal line

Inferior: Zygomatic arch.

*Floor:* Parts of frontal, parietal, temporal and greater wing of sphenoid. Temporalis muscle is attached to the floor and inferior temporal line.

# **CONTENTS**

1 Temporalis muscle.

2 Middle temporal artery (branch of superficial temporal artery) (*see* Chapter 4).

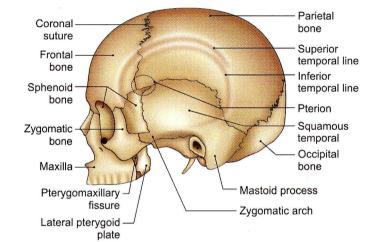

Fig. 6.1: Some features seen on the lateral side of the skull

- 3 Zygomaticotemporal nerve and artery.
- 4 Deep temporal nerves for supplying temporalis muscle.
- 5 Deep temporal artery, branch of maxillary artery.

# **INFRATEMPORAL FOSSA**

It is an irregular space below zygomatic arch.

# **BOUNDARIES**

Anterior: Posterior surface of body of maxilla.

Roof: Infratemporal surface of greater wing of sphenoid.

*Medial:* Lateral pterygoid plate and pyramidal process of palatine bone.

I - I - I D - - - - - - 1:1-

Lateral: Ramus of mandible (Fig. 6.2).

#### **CONTENTS**

- 1 Lateral pterygoid muscle.
- 2 Medial pterygoid muscle.

# mebooksfree.com



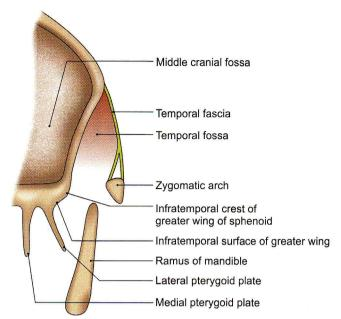

Fig. 6.2: Scheme to show the outline of the temporal and infratemporal fossae in a coronal section

- 3 Mandibular nerve with its branches.
- 4 Maxillary nerve with posterior superior alveolar nerve (*see* Chapter 15).
- 5 Chorda tympani, branch of VII nerve.
- 6 1st and 2nd parts of maxillary artery with their branches.
- 7 Posterior superior alveolar artery, branch of 3rd part of maxillary artery.
- 8 Accompanying veins.

# LANDMARKS ON THE LATERAL SIDE OF THE HEAD

The external ear or pinna is a prominent feature on the lateral aspect of the head.

- 1 The *zygomatic bone* forms the prominence of the cheek at the inferolateral corner of the orbit. The *zygomatic arch* bridges the gap between the eye and the ear.
- 2 The head of the mandible lies in front of the tragus. It is felt best during movements of the lower jaw.
- 3 The *mastoid process* is a large bony prominence situated behind the lower part of the auricle.
- 4 The superior *temporal line* forms the upper boundary of the temporal fossa which is filled up by the temporalis muscle.
- 5 The *pterion* is the area in the temporal fossa where four bones (frontal, parietal, temporal and sphenoid) adjoin each other across an H-shaped suture (Fig. 6.1).
- 6 The junction of the back of the head with the neck is indicated by the external occipital protuberance and the superior nuchal lines.

# **MUSCLES OF MASTICATION**

#### DISSECTION

Identify the masseter muscle extending from the zygomatic arch to the ramus of the mandible. Cut the zygomatic arch in front of and behind the attachment of masseter muscle and reflect it downwards. Divide the nerve and blood vessels to the muscle. Clean the ramus of mandible by stripping off the masseter muscle from it.

Give an oblique cut from the centre of mandibular notch to the lower end of anterior border of ramus of mandible. Turn this part of the bone including the insertion of temporalis muscle upwards. Strip the muscle from the skull and identify deep temporal nerves and vessels.

Make one cut through the neck of the mandible. Give another cut through the ramus at a distance of 4 cm from the neck. Remove the bone carefully in between these two cuts, avoiding injury to the underlying structures. The lateral pterygoid is exposed in the upper part and medial pterygoid in the lower part of the dissection.

#### **FEATURES**

The muscles of mastication move the mandible during mastication and speech. They are the masseter, the temporalis, the lateral pterygoid and the medial pterygoid. They develop from the mesoderm of the first branchial arch, and are supplied by the mandibular nerve which is the nerve of that arch. The muscles are enumerated in Table 6.1 and shown in Figs 6.3 to 6.5. Temporal fascia and relations of lateral and medial pterygoid muscles are described.

# **TEMPORAL FASCIA**

The temporal fascia is a thick aponeurotic sheet that roofs over the temporal fossa and covers the temporalis muscle. Superiorly, the fascia is single layered and is attached to the superior temporal line. Inferiorly, it splits into two layers which are attached to the inner and outer lips of the upper border of the zygomatic arch. The small gap between the two layers contains fat, a branch from the superficial temporal artery and the zygomaticotemporal nerve.

The superficial surface of the temporal fascia receives an expansion from the epicranial aponeurosis. This surface gives origin to the auricularis anterior and superior, and is related to the superficial temporal vessels, the auriculotemporal nerve, and the temporal branch of the facial nerve (*see* Fig. 5.3). The deep surface of the temporal fascia gives origin to some fibres of the temporalis muscle.

		- 60	
XIV.	38 ·		
100	20,5	905	
			i e

		Table 6.1: Muscles of mastication	of mastication		
Muscle	Origin	Fibres	Insertion	Nerve supply	Actions
Masseter     Quadrilateral, covers     lateral surface of     ramus of mandible,	a. Superficial layer (largest): from anterior 2/3 of lower border of zygomatic arch and	<ul> <li>a. Superficial fibres pass downwards and backwards at 45°</li> <li>b. Deep fibres pass</li> </ul>		Masseteric nerve, a branch of anterior division of mandibular nerve	a. Elevates mandible to close the mouth to bite b. Superficial fibres cause protrusion
has three layers (Fig. 6.3)	adjoining zygomatic process of maxilla b. <i>Deep layer:</i> from deep surface of zygomatic arch	vertically downwards c. Middle fibres pass vertically downwards	<ul><li>b. Deep layer: into rest of the ramus of the mandible</li><li>c. Middle layer: into the central part of ramus of mandible</li></ul>		
	c. Middle layer: from lower border of posterior 1/3rd of zyomatic arch	<u>.</u>			
2. <b>Temporalis</b> Fan-shaped, fills the temporal fossa (Fig. 6.4)	<ul><li>a. Temporal fossa,</li><li>excluding zygomatic</li><li>bone</li><li>b. Temporal fascia</li></ul>	Anterior fibres run vertically, middle obliquely and posterior horizontally. All converge and pass through gap deep to zygomatic arch	<ul><li>a. Margins and deep surface of coronoid process.</li><li>b. Anterior border of ramus of mandible</li></ul>	Two deep temporal branches from anterior division of mandibular nerve	<ul> <li>a. Elevates mandible</li> <li>b. Helps in side to side grinding movement</li> <li>c. Posterior fibres retract the protruded mandible</li> </ul>
3. <b>Lateral pterygoid</b> Short, conical, has upper and lower heads (Fig. 6.5)	a. <i>Upper head</i> (small): from infratemporal surface and crest of greater wing of sphenoid bone b. <i>Lower head</i> (larger): from lateral surface of lateral pterygoid plate. Origin is medial to insertion	Fibres run backwards and laterally and converge for insertion	a. Pterygoid fovea on the anterior surface of neck of mandible b. Anterior margin of articular disc and capsule of temporomandibular joint. Insertion is posterolateral and at a slightly higher level than origin	A branch from anterior division of mandibular nerve	a. Depress mandible to open mouth, with suprahyoid muscles b. Lateral and medial pterygoids protrude mandible c. Right lateral pterygoid and right medial pterygoid turn the chin to left side as part of grinding movements
4. Medial pterygoid Quadrilateral, has a small superficial and a large deep head (Fig. 6.5)	a. Superficial head (small slip): from tuberosity of maxilla and adjoining bone b. Deep head (quite large): from medial surface of lateral pterygoid plate and adjoining process of palatine bone	Fibres run downwards, backwards and laterally	Roughened area on the medial surface of angle and adjoining ramus of mandible, below and behind the mandibular foramen and mylohyoid groove	Nerve to medial pterygoid, branch of the main trunk of mandibular nerve	a. Elevates mandible b. Helps protrude mandible c. Right medial pterygoid with right lateral pterygoid turn the chin to left side



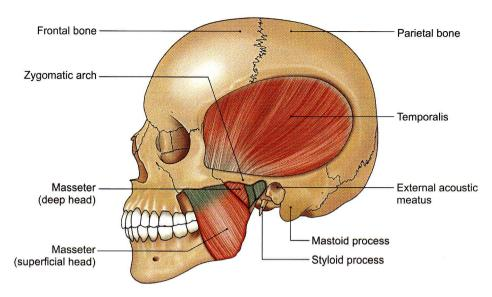

Fig. 6.3: Origin and insertion of the masseter muscle. Origin of temporalis also shown

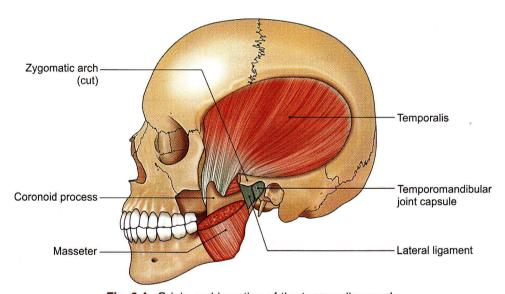

Fig. 6.4: Origin and insertion of the temporalis muscle

The fascia is extremely dense. In some species (e.g. tortoise), the temporal fascia is replaced by bone.

# **RELATIONS OF LATERAL PTERYGOID**

The lateral pterygoid may be regarded as the key muscle of this region because its relations provide a fair idea about the layout of structures in the infratemporal fossa. The relations are as follows:

# **Superficial**

- 1 Masseter (Fig. 6.5)
- 2 Ramus of the mandible
- 3 Tendon of the temporalis
- 4 The maxillary artery (Fig. 6.6).

# Deep

- 1 Mandibular nerve
- 2 Middle meningeal artery (Fig. 6.10).
- 3 Sphenomandibular ligament
- 4 Deep head of the medial pterygoid.

# Structures Emerging at the Upper Border

- 1 Deep temporal nerves (Fig. 6.6)
- 2 Masseteric nerve.

# Structures Emerging at the Lower Border

- 1 Lingual nerve
- 2 Inferior alveolar nerve
- 3 The middle meningeal artery passes upwards deep to it (Fig. 6.6).



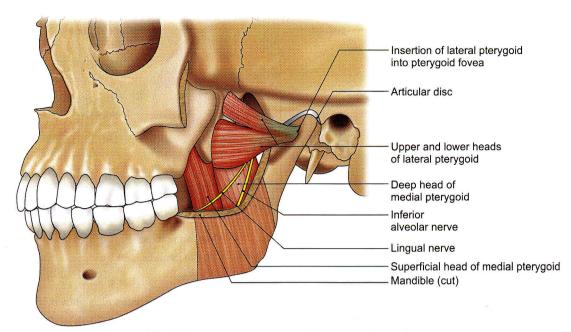

Fig. 6.5: The lateral and medial pterygoid muscles

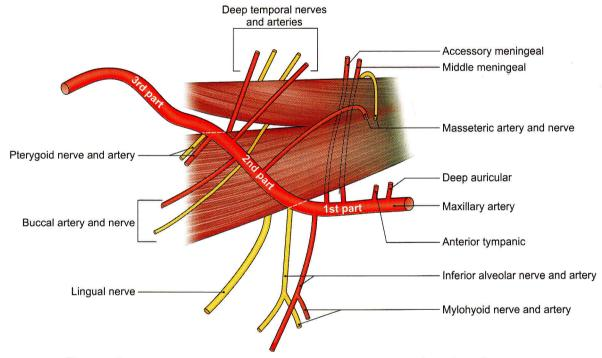

Fig. 6.6: Some relations of the lateral pterygoid muscle and branches of maxillary artery

# Structures Passing through the Gap Between the Two Heads

- 1 The maxillary artery enters the gap
- **2** The buccal branch of the mandibular nerve comes out through the gap (Fig. 6.6).

The pterygoid plexus of veins surrounds the lateral pterygoid.

#### **RELATIONS OF MEDIAL PTERYGOID**

The superficial and deep heads of medial pterygoid enclose the lower head of lateral pterygoid muscle (Fig. 6.5).

# **Superficial Relations**

The upper part of the muscle is separated from the lateral pterygoid muscle by:

# mebooksfree.com



- 1 The lateral pterygoid plate
- 2 The lingual nerve (Fig. 6.5).
- 3 The inferior alveolar nerve.

Lower down the muscle is separated from the ramus of the mandible by the lingual and inferior alveolar nerves, the maxillary artery, and the sphenomandibular ligament.

# **Deep Relations**

The relations are:

- 1 Tensor veli palatini
- **2** Superior constrictor of pharynx
- 3 Styloglossus
- 4 Stylopharyngeus attached to the styloid process.

# **MAXILLARY ARTERY**

# DISSECTION

External carotid artery divides into its two terminal branches, maxillary and superficial temporal on the anteromedial surface of the parotid gland. The maxillary artery, appears in this region. Identify some of its branches. Most important to be identified is the middle meningeal artery. Revise its course and branches from Chapter 12. Accompanying these branches are the veins and pterygoid venous plexus and the superficial content of infratemporal fossa. Remove these veins. Try to see its communication with the cavernous sinus and facial vein.

# **Features**

This is the larger terminal branch of the external carotid artery, given off behind the neck of the mandible. It has a wide territory of distribution, and supplies:

- 1 The external and middle ears, and the auditory tube (Fig. 6.7)
- 2 The dura mater
- 3 The upper and lower jaws and teeth
- 4 The muscles of the temporal and infratemporal regions
- 5 The nose and paranasal air sinuses
- 6 The palate
- 7 The root of the pharynx.

#### **COURSE AND RELATIONS**

For descriptive purposes, the maxillary artery is divided into three parts (Fig. 6.7 and Table 6.2).

- 1 The first (mandibular) part runs horizontally forwards, first between the neck of the mandible and the sphenomandibular ligament, below the auriculotemporal nerve, and then along the lower border of the lateral pterygoid.
- 2 The *second* (*pterygoid*) *part* runs upwards and forwards superficial to the lower head of the lateral pterygoid.
- 3 The third (pterygopalatine) part passes between the two heads of the lateral pterygoid and through the pterygomaxillary fissure, to enter the pterygopalatine fossa.

#### BRANCHES OF FIRST PART OF THE MAXILLARY ARTERY

- 1 The *deep auricular artery* supplies the external acoustic meatus, the tympanic membrane and the temporomandibular joint (Fig. 6.7).
- 2 The *anterior tympanic* branch supplies the middle ear including the medial surface of the tympanic membrane.
- 3 The *middle meningeal artery* has been described in Chapter 12. It lies between lateral pterygoid and



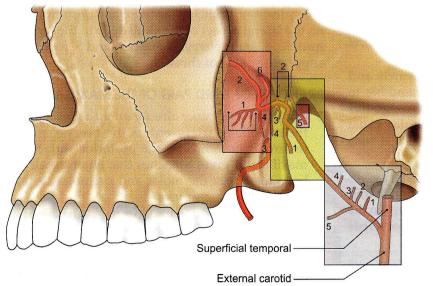

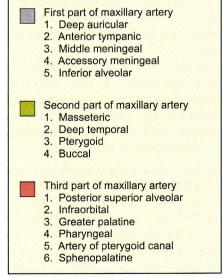

Fig. 6.7: Branches of three parts of the maxillary artery



	 Table 6.2: Branches of maxillary artery	(Figs 6.6 and 6.7)
Branches	Foramina transmitting	Distribution
A. Of first part		
1. Deep auricular	Foramen in the floor (cartilage or bone) of external acoustic meatus	Skin of external acoustic meatus, and outer surface of tympanic membrane
2. Anterior tympanic	Petrotympanic fissure	Inner surface of tympanic membrane
3. Middle meningeal	Foramen spinosum	Supplies more of bone and less of meninges; also 5th and 7th nerves, middle ear and tensor tympani
4. Accessory meningeal	Foramen ovale	Main distribution is extracranial to pterygoids
5. Inferior alveolar	Mandibular foramen	Lower teeth and mylohyoid muscle
B. Of second part		
1. Masseteric	_	Masseter
2. Deep temporal		Temporalis (two branches)
3. Pterygoid	<u> </u>	Lateral and medial pterygoids
4. Buccal		Skin of the cheek
C. Of third part		
<ol> <li>Posterior superior alveolar</li> </ol>	Alveolar canals in body of maxilla	Upper molar and premolar teeth and gums; maxillary sinus
2. Infraorbital	Inferior orbital fissure	Lower orbital muscles; lacrimal sac; maxillary sinus; upper incisor and canine teeth
3. Greater palatine	Greater palatine canal	Soft palate; tonsil; palatine glands and mucosa of upper gums
4. Pharyngeal	Pharyngeal (palatovaginal) canal	Roof of nose and pharynx; auditory tube; sphenoidal sinus
5. Artery of pterygoid canal	Pterygoid canal	Auditory tube; upper pharynx; and middle ear
6. Sphenopalatine (terminal part)	Sphenopalatine foramen	Lateral and medial walls of nose and various air sinuses

sphenomandibular ligament, then between two roots of auriculotemporal nerve, enters the skull through foramen spinosum to reach middle cranial fossa. It divides into a large frontal branch which courses towards the *pterion* and a smaller parietal branch (Figs 6.10 and 12.13).

- 4 The accessory meningeal artery enters the cranial cavity through the foramen ovale. Apart from the meninges, it supplies structures in the infratemporal fossa.
- 5 The *inferior alveolar artery* runs downwards and forwards medial to the ramus of the mandible to reach the mandibular foramen. Passing through this foramen, the artery enters the mandibular canal (within the body of the mandible) in which it runs downwards and then forwards.

Before entering the mandibular canal, the artery gives off a lingual branch to the tongue; and a mylohyoid branch that descends in the mylohyoid groove (on the medial aspect of the mandible) and runs forwards above the mylohyoid muscle (*see* Fig. 1.25).

Within the mandibular canal, the artery gives branches to the mandible and to the roots of the each tooth attached to the bone.

It also gives off a mental branch that passes through the mental foramen to supply the chin.

# BRANCHES OF SECOND PART OF THE MAXILLARY ARTERY

These are mainly muscular. These are 1. masseteric, 2. and 3. *deep temporal* branches (anterior and posterior) ascend on the lateral aspect of the skull deep to the temporalis muscle, 4. *to the pterygoid muscles*, and 5. *buccal branch* supplies the skin of cheek.

# BRANCHES OF THIRD PART OF THE MAXILLARY ARTERY

- 1 The posterior superior alveolar artery arises just before the maxillary artery enters the pterygomaxillary fissure. It descends on the posterior surface of the maxilla and gives branches that enter canals in the bone to supply the molar and premolar teeth, and the maxillary air sinus.
- 2 The *infraorbital artery* also arises just before the maxillary artery enters the pterygomaxillary fissure. It enters the orbit through the inferior orbital fissure. It then runs forwards in relation to the floor of the orbit, first in the infraorbital groove and then in the infraorbital canal to emerge on the face through the



infraorbital foramen. It gives off some *orbital branches*, for structures in the orbit; *middle superior alveolar branch* for premolar teeth and the *anterior superior alveolar* branches that enter apertures in the maxilla to reach the incisor and canine teeth attached to the bone.

After emerging on the face, the infraorbital artery gives branches to the lacrimal sac, the nose and the upper lip.

The remaining branches of the third part arise within the pterygopalatine fossa (Fig. 6.7).

- 3 The *greater palatine artery* runs downwards in the greater palatine canal to emerge on the posterolateral part of the hard palate through the greater palatine foramen. It then runs forwards near the lateral margin of the palate to reach the incisive canal (near the midline) through which some terminal branches enter the nasal cavity (*see* Fig. 15.15).
  - Branches of the artery supply the palate and gums. While still within the greater palatine canal, it gives off the *lesser palatine arteries* that emerge on the palate through the lesser palatine foramina, and run backwards into the soft palate and tonsil.
- 4 The *pharyngeal branch* runs backwards through a canal related to the inferior aspect of the body of the sphenoid bone (pharyngeal or palatinovaginal canal). It supplies part of the nasopharynx, the auditory tube and the sphenoidal air sinus.
- 5 The artery of the pterygoid canal runs backwards in the canal of the same name and helps to supply the pharynx, the auditory tube and the tympanic cavity.
- 6 The *sphenopalatine artery* passes medially through the sphenopalatine foramen to enter the cavity of the nose. It gives off *posterolateral nasal* branches to the lateral wall of the nose and to the paranasal sinuses; and *posteromedial branches* to the nasal septum. Sphenopalatine artery is the artery of "epistaxis" (see Fig. 15.15).

# PTERYGOID PLEXUS OF VEINS

It lies around and within the lateral pterygoid muscle. The tributaries of the plexus correspond to the branches of the maxillary artery. The plexus is drained by the maxillary vein which begins at the posterior end of the plexus and unites with the superficial temporal vein to form the retromandibular vein. Thus the maxillary vein accompanies only the first part of the maxillary artery.

The plexus communicates:

- a. With the inferior ophthalmic vein through the inferior orbital fissure.
- b. With the cavernous sinus through the emissary veins
- c. With the facial vein through the deep facial vein.

# TEMPOROMANDIBULAR JOINT

# DISSECTION

Cut the lateral pterygoid muscle close to its insertion. Dislodge the head of mandible from the articular disc. Locate the articular cartilages covering the head of the mandible and the mandibular fossa. Take out the articular disc as well and study its shape and its role in increasing the varieties of movements.

# Type of Joint

This is a synovial joint of the condylar variety.

# **Articular Surfaces**

The upper articular surface is formed by the following parts of the temporal bone:

- 1 Articular tubercle
- 2 Anterior part of mandibular fossa (Fig. 6.8).
- 3 Posterior nonarticular part formed by the tympanic plate.

The inferior articular surface is formed by the head of the mandible.

The articular surfaces are covered with *fibrocartilage*. The joint cavity is divided into upper and lower parts by an intra-articular disc.

# Ligaments

The ligaments are the fibrous capsule, the lateral ligament, the sphenomandibular ligament, and the stylomandibular ligament.

- 1 The *fibrous capsule* is attached *above* to the articular tubercle, the circumference of the mandibular fossa in front and the squamotympanic fissure behind, and *below* to the neck of the mandible. The capsule is loose above the intra-articular disc, and tight below it. The synovial membrane lines the fibrous capsule and the neck of the mandible (Fig. 6.9).
- 2 The *lateral temporomandibular ligament* reinforces and strengthens the lateral part of the capsular ligament. Its fibres are directed downwards and backwards. It is attached above to the articular tubercle, and below to the posterolateral aspect of the neck of the mandible.
- 3 The *sphenomandibular ligament* is an accessory ligament, that lies on a deep plane away from the fibrous capsule. It is attached superiorly to the spine of the sphenoid, and inferiorly to the lingula of the mandibular foramen. It is a remnant of the dorsal part of Meckel's cartilage.

The ligament is related *laterally* to:

- a. Lateral pterygoid muscle.
- b. Auriculotemporal nerve.
- c. Maxillary artery (Fig. 6.10).



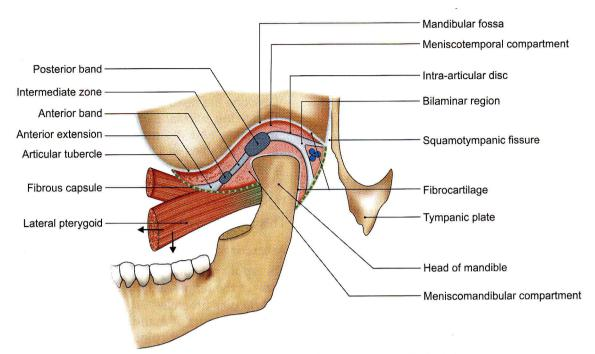

Fig. 6.8: Articular surfaces of the left temporomandibular joint

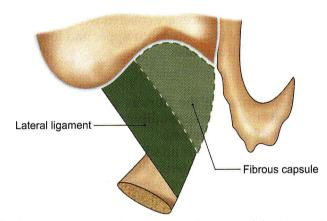

Fig. 6.9: Fibrous capsule and lateral ligament of the temporomandibular joint

The ligament is related medially to

- a. Chorda tympani nerve.
- b. Wall of the pharynx. Near its lower end, it is pierced by the mylohyoid nerve and vessels.
- 4 The *stylomandibular ligament* is another accessory ligament of the joint. It represents a thickened part of the *deep cervical fascia* which separates the parotid and submandibular salivary glands. It is attached above to the lateral surface of the styloid process, and below to the angle and adjacent part of posterior border of the ramus of the mandible (Fig. 6.10).

#### **ARTICULAR DISC**

The articular disc is an oval predominantly fibrous plate that divides the joint into an upper and a lower

compartments. The upper compartment permits *gliding* movements, and the lower, *rotatory* as well as *gliding* movements.

The disc has a concavo-convex superior surface, and a concave inferior surface. The periphery of the disc is attached to the fibrous capsule. The disc is composed of an anterior extension, anterior thick band, intermediate zone, posterior thick band and bilaminar region (Fig. 6.8) containing venous plexus. The disc represents the degenerated primitive insertion of lateral pterygoid. The disc prevents friction between the articulating surfaces.

It acts as a cushion and helps in shock absorption. It stabilises the condyle by filling up the space between articulating surfaces.

The proprioceptive fibres present in the disc help to regulate movements of the joint.

The disc helps in distribution of weight across the TMJ by increasing the area of contact.

# **RELATIONS OF TEMPOROMANDIBULAR JOINT**

#### Lateral

- 1 Skin and fasciae
- 2 Parotid gland (see Fig. 5.2)
- 3 Temporal branches of the facial nerve.

#### Medial

- 1 The tympanic plate separates the joint from the internal carotid artery.
- 2 Spine of the sphenoid, with upper end of the sphenomandibular ligament attached to it.



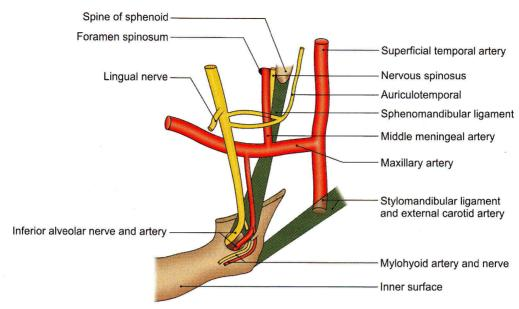

Fig. 6.10: Superficial relations of the sphenomandibular ligament seen after removal of the lateral pterygoid

- 3 Auriculotemporal and chorda tympani nerves.
- 4 Middle meningeal artery (Fig. 6.10).

#### **Anterior**

- 1 Lateral pterygoid
- 2 Masseteric nerve and artery (Fig 6.8).

#### Posterior

- 1 The parotid gland separates the joint from the external auditory meatus.
- 2 Superficial temporal vessels.
- 3 Auriculotemporal nerve (see Fig. 5.3).

# Superior

- 1 Middle cranial fossa
- 2 Middle meningeal vessels.

# Inferior

Maxillary artery and vein.

# **BLOOD SUPPLY**

Branches from superficial temporal and maxillary arteries. Veins follow the arteries.

# **NERVE SUPPLY**

Auriculotemporal nerve and masseteric nerve.

#### **MOVEMENTS**

- 1 Depression (open mouth) (Fig. 6.11)
- 2 Elevation (closed mouth)
- 3 Protrusion (protraction of chin)

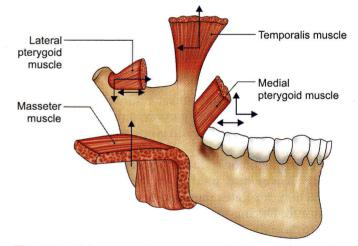

Fig. 6.11: Movements of temporomandibular joint (arrows) by muscles of mastication

- 4 Retrusion (retraction of chin)
- 5 Lateral or side to side movements during chewing or grinding.

Movements of this joint can be palpated by putting finger at preauricular point or into external auditory meatus. The movements at the joint can be divided into those between the upper articular surface and the articular disc, i.e. meniscotemporal compartment and those between the disc and the head of the mandible, i.e. meniscomandibular compartment. Most movements occur simultaneously at the right and left temporomandibular joints.

In forward movement or protraction of the mandible, the articular disc glides forwards over the upper articular surface, the head of the mandible moving with

Z

it. In retraction, the articular disc glides backwards over the upper articular surface taking the head of mandible with it. Mandible rotates around a horizontal axis extending from left to right condyle.

In slight opening of the mouth or depression of the mandible, the head of the mandible moves on the undersurface of the disc like a hinge. The movement occurs around a vertical axis passing through the condyle and posterior border of the ramus of mandible. In wide opening of the mouth, this hinge-like movement is followed by gliding of the disc and the head of the mandible, as in protraction. At the end of this movement, the head comes to lie under the articular tubercle. These movements are reversed in closing the mouth or elevation of the mandible.

Chewing movements involve side to side movements of the mandible. In these movements, the head of (say) right side glides forwards along with the disc as in protraction, but the head of the left side merely rotates on a vertical axis. As a result of this, the chin moves forwards and to left side (the side on which no gliding has occurred). Alternate movements of this kind on the two sides result in side to side movements of the jaw. Here the mandible rotates around an imaginary axis running along the mid sagittal plane.

# **Muscles Producing Movements**

*Depression* is brought about mainly by the lateral pterygoid. The digastric, geniohyoid and mylohyoid muscles help when the mouth is opened wide or against resistance:

The origin of only lateral pterygoid is anterior, slightly lower and medial to its insertion. During contraction, it rotates the head of mandible and opens the mouth. During wide opening, it pulls the articular disc forwards. So movement occurs in both the compartments. It is also done passively by gravity (Figs 6.8 and 6.11).

↑ *Elevation* is brought about by the masseter, the anterior vertical, middle oblique fibres of temporalis, and the medial pterygoid muscles of both sides. These are antigravity muscles.

← Protrusion is done by the lateral and medial pterygoids and superficial oblique fibres of masseter.

→ *Retraction* is produced by the posterior horizontal fibres of the temporalis and deep vertical fibres of masseter

Lateral or side to side movements, e.g. chewing from left side produced by right lateral pterygoid, right medial pterygoid which push the chin to left side. Then left temporalis (anterior fibres), left masseter (deep fibres). (→) chew the food. Chewing from right side involves left lateral pterygoid, left medial pterygoid, right temporalis and right masseter. Since so many muscles are involved, chewing becomes tiring.

# **CLINICAL ANATOMY**

- Dislocation of mandible: During excessive opening of the mouth, the head of the mandible of one or both sides may slip anteriorly into the infratemporal fossa, as a result of which there is inability to close the mouth. Reduction is done by depressing the jaw with the thumbs placed on the last molar teeth, and at the same time elevating the chin (Fig. 6.12).
- Derangement of the articular disc may result from any injury, like overclosure or malocclusion. This gives rise to clicking and pain during movements of the jaw.
- In operations on the temporomandibular joint, the VII nerve and auriculotemporal nerve, branch of mandibular division of V should be preserved with care (Fig. 6.13).

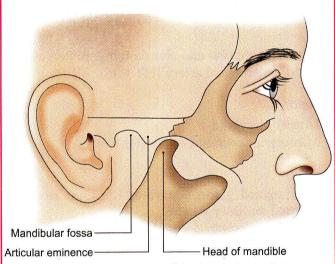

Fig. 6.12: Dislocation of the head of mandible

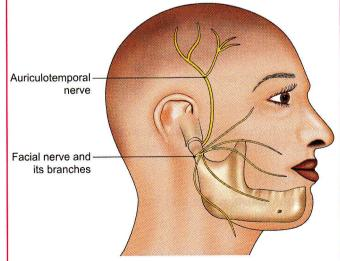

Fig. 6.13: Close relation of the two nerves to the temporomandibular joint



# MANDIBULAR NERVE

#### DISSECTION

Identify middle meningeal artery arising from the maxillary artery and trace it till the foramen spinosum. Note the two roots of auriculotemporal nerve surrounding the artery. Trace the origin of the auriculotemporal nerve from mandibular nerve (Fig. 6.10). Dissect all the other branches of the nerve. Identify the chorda tympani nerve joining the lingual branch of mandibular nerve. Lift the trunk of mandibular nerve laterally and locate the otic ganglion.

Trace all connections of the otic ganglion.

#### INTRODUCTION

This is the largest mixed branch of the trigeminal nerve. It is the nerve of the first branchial arch and supplies all structures derived from that arch (Fig. 6.14). Otic and submandibular ganglia are associated with this nerve.

#### **COURSE AND RELATIONS**

Mandibular nerve begins in the middle cranial fossa through a large sensory root and a small motor root. The sensory root arises from the lateral part of the trigeminal ganglion, and leaves the cranial cavity through the foramen ovale (Figs 6.17 and 12.13).

The motor root lies deep to the trigeminal ganglion and to the sensory root. It also passes through the foramen ovale to join the sensory root just below the foramen thus forming the main trunk. The main trunk lies in the infratemporal fossa, on the tensor veli palatini, deep to the lateral pterygoid. After a short course, the main trunk divides into a small anterior trunk and a large posterior trunk (Fig. 6.14).

# **BRANCHES**

From the main trunk:

- a. Meningeal branch
- b. Nerve to the medial pterygoid.

From the anterior trunk:

- a. A sensory branch, the buccal nerve
- b. Motor branches, the masseteric and deep temporal nerves and the nerve to the lateral pterygoid.

From the posterior trunk:

- a. Auriculotemporal
- b. Lingual
- c. Inferior alveolar nerves.

#### Meningeal Branch or Nervus Spinosus

Meningeal branch enters the skull through the *foramen spinosum* with the middle meningeal artery and supplies the dura mater of the middle cranial fossa.

# Nerve to Medial Pterygoid

Nerve to medial pterygoid arises close to the otic ganglion and supplies the medial pterygoid from its deep surface. This nerve gives a motor root to the otic ganglion which does not relay and supplies the tensor veli palatini, and the tensor tympani muscles (Fig. 6.15).

# **Buccal Nerve**

Buccal nerve is the only sensory branch of the anterior division of the mandibular nerve. It passes between the two heads of the lateral pterygoid, runs downwards and forwards, and supplies the skin of cheek and mucous membrane related to the buccinator (Fig. 6.6). It also supplies the labial aspect of gums of molar and premolar teeth.

# Masseteric Nerve

Masseteric nerve emerges at the upper border of the lateral pterygoid just in front of the temporomandibular joint, passes laterally through the mandibular notch in company with the masseteric vessels, and enters the deep surface of the masseter. It also supplies the temporomandibular joint (*see* Fig. 1.24).

# **Deep Temporal Nerves**

Deep temporal nerves are two nerves, anterior and posterior. They pass between the skull and the lateral pterygoid, and enter the deep surface of the temporalis.

# Nerve to Lateral Pterygoid

Nerve to lateral pterygoid enters the deep surface of the muscle.

#### Auriculotemporal Nerve

Auriculotemporal nerve arises by two roots which run backwards, encircle the middle meningeal artery, and unite to form a single trunk (Figs 6.14 and 6.15). The nerve continues backwards between the neck of the mandible and the sphenomandibular ligament, above the maxillary artery. Behind the neck of the mandible, it turns upwards and ascends on the temple behind the superficial temporal vessels.

The auricular part of the nerve supplies the skin of the tragus; and the upper parts of the pinna, the external acoustic meatus and the tympanic membrane. (Note that the lower parts of these regions are supplied by the great auricular nerve and the auricular branch of the vagus nerve). The temporal part supplies the skin of the temple (see Fig. 2.5). In addition, the auriculotemporal nerve also supplies the parotid gland (secretomotor and also sensory) and the temporomandibular joint (see Table 1.3).



Table 6.3: Branches of the mandibular nerve (CN V3
--

Muscular	Sensory	Others
Temporalis and masseter	Meningeal Auriculotemporal	Carries taste fibres
Medial and lateral pterygoids	Inferior alveolar and mental	Carries secreto- motor fibres
Tensor veli palatini and tensor tympani	Lingual	Articular
Mylohyoid and digastric (anterior belly)	Buccal	

#### Relations

It begins 1 cm below the skull. It runs first between the tensor veli palatini and the lateral pterygoid, and then between the lateral and medial pterygoids.

About 2 cm below the skull, it is joined by the chorda tympani nerve.

Emerging at the lower border of the lateral pterygoid, the nerve runs downwards and forwards between the ramus of the mandible and the medial pterygoid. Next it lies in direct contact with the mandible, medial to the third molar tooth between the origins of the superior constrictor and the mylohyoid muscles (*see* Fig. 1.25).

It soon leaves the gum and runs over the hyoglossus deep to the mylohyoid. Finally, it lies on the surface of the genioglossus deep to the mylohyoid. Here it winds around the submandibular duct and divides into its terminal branches (*see* Fig. 7.4).

# Inferior Alveolar Nerve

Inferior alveolar nerve is the larger terminal branch of the posterior division of the mandibular nerve (Fig. 6.14). It runs vertically downwards lateral to the medial pterygoid and to the sphenomandibular ligament. It enters the mandibular foramen and runs in the mandibular canal. It is accompanied by the inferior alveolar artery (see Fig. 1.25).

#### **Branches**

- 1 The *mylohyoid branch* contains all the motor fibres of the posterior division. It arises just before the inferior alveolar nerve enters the mandibular foramen. It pierces the sphenomandibular ligament with the mylohyoid artery, runs in the mylohyoid groove, and supplies the mylohyoid muscle and the anterior belly of the digastric (Fig. 6.10).
- 2 While running in the mandibular canal the inferior alveolar nerve gives branches that supply the lower teeth and gums.
- 3 The *mental nerve* emerges at the mental foramen and supplies the skin of the chin, and the skin and mucous membrane of the lower lip (Fig. 6.14). Its

incisive branch supplies the labial aspect of gums of canine and incisor teeth.

# **OTIC GANGLION**

It is a peripheral parasympathetic ganglion which relays secretomotor fibres to the parotid gland. Topographically, it is intimately related to the mandibular nerve, but functionally it is a part of the glossopharyngeal nerve (Figs 6.15 and 6.16).

#### SIZE AND SITUATION

It is 2 to 3 mm in size, and is situated in the infratemporal fossa, just below the foramen ovale. It lies medial to the mandibular nerve, and lateral to the tensor veli palatini. It surrounds the origin of the nerve to the medial pterygoid (Fig. 6.15).

#### **CONNECTIONS AND BRANCHES**

The secretomotor *motor or parasympathetic root* is formed by the lesser petrosal nerve. Its origin and course is shown in Flow chart 6.1.

The *sympathetic root* is derived from the plexus on the middle meningeal artery. It contains postganglionic fibres arising in the superior cervical ganglion. The fibres pass through the otic ganglion without relay and reach the parotid gland via the auriculotemporal nerve. They are vasomotor in function.

The *sensory root* comes from the auriculotemporal nerve and is sensory to the parotid gland.

Flow chart 6.1: Secretomotor fibres for parotid gland





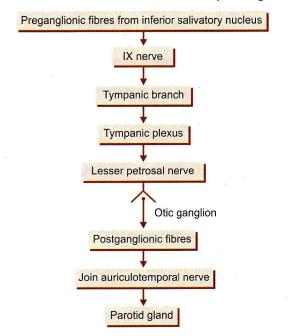

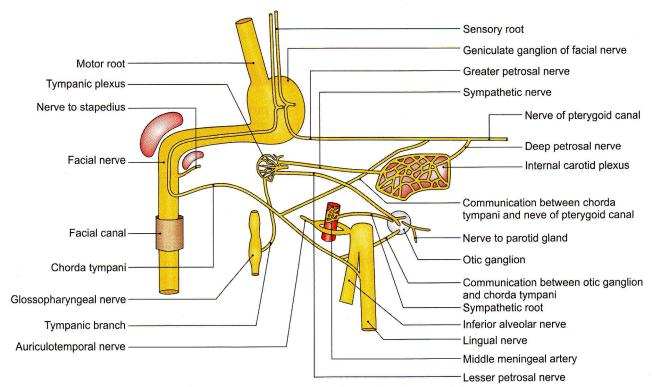

Fig. 6.16: Connections of otic ganglion (schematic)

Other fibres passing through the ganglion are as follows:

- a. The nerve to medial pterygoid gives a motor root to the ganglion which passes through it without relay and supplies medially placed tensor veli palatini and laterally placed tensor tympani muscles.
- b. The chorda tympani nerve is connected to the otic ganglion and also to the nerve of the pterygoid canal (Fig. 6.16). These connections provide an alternative pathway of taste from the anterior two-thirds of the tongue.

#### **CLINICAL ANATOMY**

- The motor part of the mandibular nerve is tested clinically by asking the patient to clench her/his teeth and then feeling for the contracting masseter and temporalis muscles on the two sides. If one masseter is paralysed, the jaw deviates to the paralysed side, on opening the mouth by the action of the normal lateral pterygoid of the opposite side. The activity of the pterygoid muscles is tested by asking the patient to move the chin from side to side.
- Referred pain: In cases with cancer of the tongue, pain radiates to the ear and to the temporal fossa, over the distribution of the auriculotemporal nerve as both lingual and auriculotemporal are branches of mandibular nerve. Sometimes the lingual nerve

- is divided to relieve intractable pain of this kind . This may be done where the nerve lies in contact with the mandible below and behind the last molar tooth, covered only by mucous membrane.
- Mandibular neuralgia: Trigeminal neuralgia of the mandibular division is often difficult to treat. In such cases, the sensory root of the nerve may be divided behind the ganglion, and this is now the operation of choice when pain is confined to the distribution of the maxillary and mandibular nerves. During division, the ophthalmic fibres that lie in the superomedial part of the root are spared, to preserve the corneal reflex thus avoiding damage to the cornea (Fig. 6.17).
- Lingual nerve lies in contact with mandible, medial to the third molar tooth. In extraction of malplaced 'wisdom' tooth, care must be taken not to injure the lingual nerve (Fig. 6.18). Its injury results in loss of all sensations from anterior twothirds of the tongue.
- A lesion at the foramen ovale leads to paraesthesia along the mandible, tongue, temporal region and paralysis of the muscles of mastication. This also leads to loss of jaw-jerk reflex.
- The mandibular nerve supplies both the efferent and afferent loops of the jaw-jerk reflex, as it is a mixed nerve. Tapping the chin causes contraction of the pterygoid muscles.



- In extraction of mandibular teeth, inferior alveolar nerve needs to be anaesthetised. The drug is given into the nerve before it enters the mandibular canal (Fig. 6.18).
- *Inferior alveolar nerve:* Inferior alveolar nerve as it travels the mandibular canal can be damaged by the fracture of the mandible. This injury can be assessed by testing sensation over the chin.
- During extraction of the 3rd molar, the buccal nerve may get involved by the local anaesthesia causing temporary numbness of the cheek.

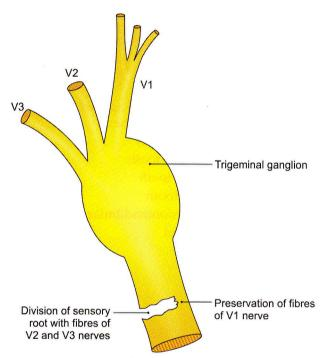

Fig. 6.17: Partial cutting of the sensory root of trigeminal nerve

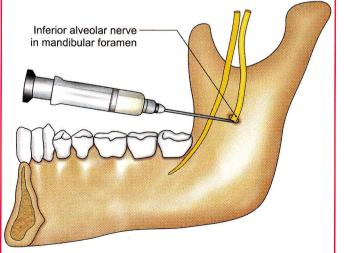

Fig. 6.18: Injection given in mandibular foramen for anaesthetising the inferior alveolar nerve before extraction of last molar tooth

#### **Mnemonics**

# -

# Function of Lateral vs. Medial pterygoid muscles

"La": Jaw is open, so lateral pterygoid opens mouth. "Me": Jaw is closed, so medial pterygoid closes the mouth.

# **FACTS TO REMEMBER**

- Mandibular nerve is the only mixed branch of trigeminal nerve
- The nerve is associated with two parasympathetic ganglia, i.e. otic and submandibular ganglia
- Maxillary artery gives many branches; some accompany branches of maxillary nerve and others branches of mandibular nerve as there is no mandibular artery
- Only muscle of mastication which depresses the TMJ is the lateral pterygoid muscle
- Spine of sphenoid is related to chorda tympani and auriculotemporal nerves. Injury to the spine will hamper the secretion of 3 salivary glands.
- Auriculotemporal nerve and branches of facial nerve are related to temporomandibular joint.

# **CLINICOANATOMICAL PROBLEM**

A patient of carcinoma in anterior two-thirds of tongue complains of pain in his lower teeth, temporal region and the temporomandibular joint.

- Why is pain of tongue referred to lower teeth?
- Which are the other areas of referred pain?

Ans: Sensations from anterior two-thirds of the tongue are carried by lingual, branch of mandibular nerve. Since there are too many pain impulses due to disease, these impulses course through other branches of the nerve, where it is gets referred. So pain is felt in lower teeth, from where sensations are carried by inferior alveolar nerve. The mandibular nerve also carries sensation from temporomandibular joint and temporal region so the pain also gets referred to these regions.

Examples of referred pain are:

- Pain of gallbladder is referred to right shoulder;
- Pain of myocardial ischaemia is felt in the chest and medial side of left arm
- Pain of foregut derived organs is felt in epigastrium
- Pain of midgut derived organs is felt in periumbilical region
- Pain of hindgut derived organs is felt in suprapubic region



# MULTIPLE CHOICE QUESTIONS

- 1. Action of lateral pterygoid muscle is:
  - a. Elevation and retraction of mandible
  - b. Depression and retraction of mandible
  - c. Elevation and protrusion of mandible
  - d. Depression and protrusion of mandible
- 2. Which of the following muscles is used for opening the mouth?
  - a. Medial pterygoid b. Temporalis
  - c. Lateral pterygoid d. Masseter
- 3. Which of the following ligaments is not a ligament of temporomandibular joint?
  - a. Pterygomandibular
  - b. Sphenomandibular
  - c. Lateral ligament
  - d. Stylomandibular
- **4.** Which one is not a branch of maxillary artery?
  - a. Anterior tympanic
  - b. Anterior ethmoidal
  - c. Middle meningeal
  - d. Inferior alveolar
- 5. Which of the following is not a muscle of mastication?
  - a. Medial pterygoid b. Masseter
- - c. Temporalis
- d. Orbicularis oris

- **6.** Dislocated mandible can be reversed by:
  - a. Depressing the jaw posteriorly and elevating the chin
  - b. Depressing the jaw and depressing the chin
  - c. Elevating the jaw and elevating the chin
  - d. Depressing the chin and elevating the jaw posteriorly
- 7. Nervus spinosus is a branch of:
  - a. Maxillary nerve
- b. Mandibular nerve
- c. Ophthalmic nerve d. 2nd cervical nerve
- **8.** Lingual nerve is the branch of:
  - a. Facial nerve
  - b. Glossopharyngeal nerve
  - c. Mandibular nerve
  - d. Hypoglossal nerve
- 9. Lingual nerve can be pressed against a bone inside the mouth near the roots of the:
  - a. Third upper molar tooth
  - b. Second upper molar tooth
  - c. Third lower molar tooth
  - d. First lower molar tooth
- 10. Nerve piercing sphenomandibular ligament is:
  - a. Nerve to mylohyoid
  - b. Inferior alveolar
  - c. Buccal
  - d. Lingual

ANSWERS	And the second s
1. d 2. c 3. a 4. b 5. d 6. a 7. b 8. c	<b>9.</b> c <b>10.</b> a



# **Submandibular Region**

Life is loo short for men to take it loo seriously —George Bernard Shaw

# INTRODUCTION

Submandibular region includes deeper structures in the area between the mandible and hyoid bone including the floor of the mouth and the root of the tongue.

The submandibular region contains the suprahyoid muscles, submandibular and sublingual salivary glands and submandibular ganglion. Chorda tympani from facial nerve provides preganglionic secretomotor fibres to the glands. Chorda tympani also carries fibres of sensation of taste from anterior two-thirds of tongue except from the circumvallate papillae, from where it is carried by the glossopharyngeal nerve.

# SUPRAHYOID MUSCLES

# DISSECTION

Cut the facial artery and vein present at the anteroinferior angle of masseter muscle. Separate the origin of anterior belly of digastric muscle from the digastric fossa near the symphysis menti. Push the mandible upwards. Clean and expose the posterior belly of digastric muscle and its accompanying stylohyoid muscle. Identify the digastrics, stylohyoid, mylohyoid, geniohyoid, hyoglossus.

#### **Features**

The suprahyoid muscles are the digastric, the stylohyoid, the mylohyoid and the geniohyoid. The muscles are in following layers:

- 1 First layer formed by digastric (Greek *two bellies*) and stylohyoid (Fig. 7.1).
- **2** Second layer formed by mylohyoid (Greek *pertaining to hyoid bone*) (Fig. 7.2).
- 3 Third layer formed by geniohyoid and hyoglossus (Fig. 7.4).

4 Fourth layer formed by genioglossus (Fig. 7.4). The muscles are described in Table 7.1.

# **RELATIONS OF POSTERIOR BELLY OF DIGASTRIC**

# Superficial

- 1 Mastoid process with the sternocleidomastoid, splenius capitis and the longissimus capitis (Figs 5.4a and 7.3).
- **2** The stylohyoid.
- 3 The parotid gland with retromandibular vein.
- 4 Submandibular salivary gland (Fig. 7.3) and lymph nodes.
- 5 Angle of the mandible with medial pterygoid.

#### Deep

- 1 Transverse process of the atlas with superior oblique and the rectus capitis lateralis.
- 2 Internal carotid, external carotid, lingual, facial and occipital arteries
- 3 Internal jugular vein.
- 4 Vagus, accessory and hypoglossal cranial nerves (Fig. 7.3).
- 5 The hyoglossus muscle.

# **Upper Border**

- 1 The posterior auricular artery (see Fig. 4.14).
- 2 The stylohyoid muscle.

# **Lower Border**

Lower border is related to occipital artery (see Fig. 4.14).

# **RELATIONS OF MYLOHYOID**

# **Superficial**

- 1 Anterior belly of the digastric (Fig. 7.1)
- 2 Superficial part of the submandibular salivary gland.
- 3 Mylohyoid nerve and vessels.
- 4 Submental branch of the facial artery.

# mebooksfree.com

26.0
<b>*</b>
Section 1985

			Table 7.1: Suprahyoid muscles	yoid muscles		
	Muscle	Origin	Fibres	Insertion	Nerve supply	Actions
•	<ol> <li>Digastric (DG) has two bellies united by an intermediate tendon (Figs 7.1 and 7.2)</li> </ol>	a. Anterior belly (DGA): from digastric fossa of mandible b. Posterior belly (DGP): from mastoid notch of temporal bone	a. Anterior belly runs downwards and backwards b. Posterior belly runs downwards and forwards	Both heads meet at the intermediate tendon which perforates SH and is held by a fibrous pulley to the hyoid bone	a. Anterior belly by nerve to mylohyoid b. Facial nerve	a. Depresses mandible when mouth is opened widely or against resistance; it is secondary to lateral pterygoid b. Elevates hyoid bone
	2. <b>Stylohyoid</b> (SH). Small muscle, lies on upper border of DGP (Fig. 7.9)	Posterior surface of styloid process	Tendon is perforated by DGP tendon	Junction of body and greater cornua of hyoid bone (see Fig. 1.47)	Facial nerve	<ul><li>a. Pulls hyoid bone upwards and backwards</li><li>b. With other hyoid muscles, it fixes the hyoid bone</li></ul>
sfree cor	3. Mylohyoid (MH). Flat, triangular muscle; two mylohyoids form floor of mouth cavity, deep to DGA (Figs 7.1 and 7.2)	Mylohyoid line of mandible ( <i>see</i> Fig. 1.23)	Fibres run medially and slightly downwards	a. Posterior fibres: body of hyoid bone (see Fig. 1.47) b. Middle and anterior fibres; median raphe, between mandible and hyoid bone	Nerve to mylohyoid	a. Elevates floor of mouth in first stage of deglutition b. Helps in depression of mandible, and elevation of hyoid bone
	<ol> <li>Geniohyoid (GH). Short and narrow muscle; lies above medial part of MH (Fig. 7.4)</li> </ol>	Inferior mental spine (genial tubercle)	Runs backwards and downwards	Anterior surface of body of hyoid bone	C1 through hypo- glossal nerve	<ul><li>a. Elevates hyoid bone</li><li>b. May depress mandible when hyoid is fixed</li></ul>
	5. <b>Hyoglossus</b> . It is a muscle of tongue. It forms important landmark in this region (Fig. 7.4)	Whole length of greater cornua and lateral part of body of hyoid bone (see Fig. 1.47)	Fibres run upwards and forwards	Side of tongue between styloglossus and inferior longitudinal muscle of tongue	Hypoglossal (XII) nerve	Depresses tongue makes dorsum convex, retracts the protruded tongue



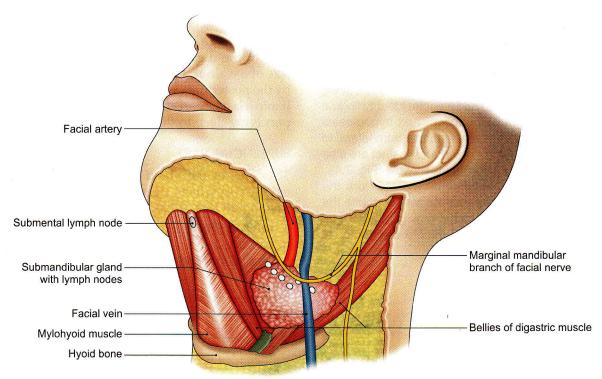

Fig. 7.1: Relation of marginal mandibular branch of facial nerve to the submandibular gland and its lymph nodes

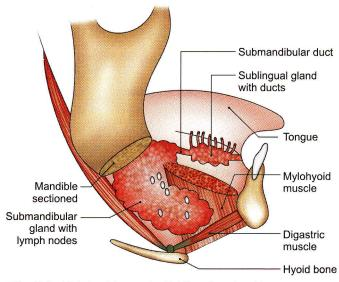

Fig. 7.2: Mylohyoid muscle dividing the gland into two parts

#### Deep

- 1 Hyoglossus with its superficial relations, namely the styloglossus, the lingual nerve, the submandibular ganglion, the deep part of the submandibular salivary gland, the submandibular duct, the hypoglossal nerve, and the venae comitantes hypoglossi (Figs 7.2 and 7.4).
- **2** The genioglossus with its superficial relations, namely the sublingual salivary gland, the lingual

nerve, submandibular duct, the lingual artery, and the hypoglossal nerve (Fig. 7.4).

# **RELATIONS OF HYOGLOSSUS**

# Superficial

Styloglossus, lingual nerve, submandibular ganglion, deep part of the submandibular gland, submandibular duct, hypoglossal nerve and veins accompanying it.

# Deep

- 1 Inferior longitudinal muscle of the tongue.
- 2 Genioglossus.
- 3 Middle constrictor of the pharynx.
- 4 Glossopharyngeal nerve.
- 5 Stylohyoid ligament.
- 6 Lingual artery.

Structures passing deep to posterior border of hyoglossus, from above downwards:

- 1 Glossopharyngeal nerve.
  - Stylohyoid ligament.
- 3 Lingual artery (Fig. 7.4).

# SUBMANDIBULAR SALIVARY GLAND

#### DISSECTION

Submandibular gland is seen in the digastric triangle. On pushing the superficial part of the gland posteriorly,



the entire mylohyoid muscle is exposed. The deep part of the gland lies on the superior surface of the muscle. Separate the facial artery from the deep surface of gland and identify its branches in neck. The hyoglossus muscle is recognised as a quadrilateral muscle lying on deeper plane than mylohyoid muscle. Identify lingual nerve with submandibular ganglion, and hypoglossal nerve running on the hyoglossus muscle from lateral to the medial side. Deep part of gland and its duct are also visible on this surface of hyoglossus muscle (Fig. 7.4).

Carefully release the hyoglossus muscle from the hyoid bone and reflect it towards the tongue. Note the structures deep to the muscle, e.g. genioglossus muscle, lingual artery, vein and middle constrictor of the pharynx.

# **FEATURES**

This is a large salivary gland, situated in the anterior part of the digastric triangle. The gland is about the size of a walnut. It is roughly J-shaped, being indented by the posterior border of the mylohyoid which divides it into a larger part superficial to the muscle, and a small part lying deep to the muscle (Fig. 7.5).

# SUPERFICIAL PART

This part of the gland fills the digastric triangle. It extends upwards deep to the mandible up to the mylohyoid line. It has:

- a. Inferior (Fig. 7.1)
- b. Lateral
- c. Medial surfaces.

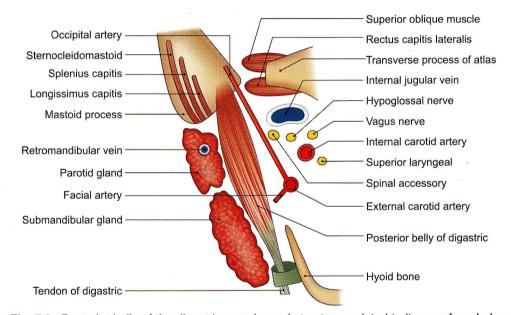

Fig. 7.3: Posterior belly of the digastric muscle, and structures related to it, seen from below

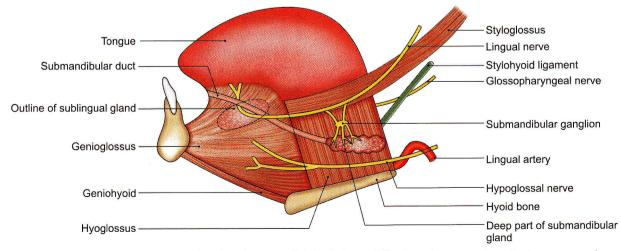

Fig. 7.4: Submandibular region showing the superficial relations of the hyoglossus and genioglossus muscles

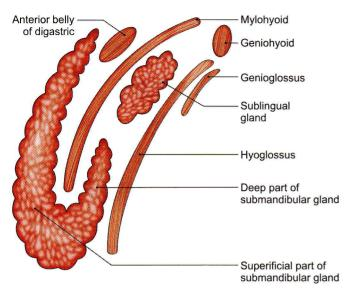

Fig. 7.5: Horizontal section through the submandibular region showing the location of the submandibular and sublingual glands

The gland is partially enclosed between two layers of deep cervical fascia. The superficial (Fig. 7.6) layer of fascia covers the inferior surface of the gland and is attached to the base of the mandible. The deep layer covers the medial surface of the gland and is attached to the mylohyoid line of the mandible (Fig. 7.6).

#### Relations

The inferior surface is covered by:

- a. Skin
- b. Platysma
- c. Cervical branch of the facial nerve
- d. Deep fascia
- e. Facial vein (Fig. 7.7).
- f. Submandibular lymph nodes (Fig. 7.1).

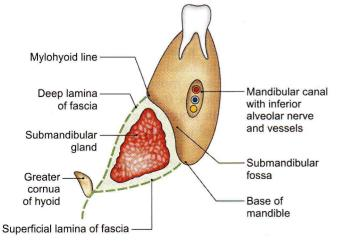

Fig. 7.6: Fascial covering of the superficial part of the submandibular salivary gland

The lateral surface is related to:

- a. The submandibular fossa on the mandible.
- b. Insertion of the medial pterygoid (Fig. 7.7).
- c. The facial artery (Figs 7.8 and 7.9).

The medial surface is related to:

Mylohyoid, hyoglossus and styloglossus muscles from before backwards (Fig. 7.9).

Inferiorly: It overlaps stylohyoid and the posterior belly of the digastric (Figs 7.1 and 7.2).

# **DEEP PART**

This part is small in size. It lies deep to the mylohyoid, and superficial to the hyoglossus and the styloglossus (Fig. 7.4). Posteriorly, it is continuous with the superficial part round the posterior border of the mylohyoid (Fig. 7.5). Anteriorly, it extends up to the posterior end of the sublingual gland.

#### Relations

Present in between mylohyoid and hyoglossus

Laterally – Mylohyoid

Medially - Hyoglossus

- Lingual nerve with submandibular Above

ganglion

Below Hypoglossal nerve

# SUBMANDIBULAR DUCT/WHARTON'S DUCT

(ENGLISH SCIENTIST: 1614-73)

It is thin walled, and is about 5 cm long. It emerges at the anterior end of the deep part of the gland and runs forwards on the hyoglossus, between the lingual and hypoglossal nerves. At the anterior border of the hyoglossus, the duct is crossed by the lingual nerve (Fig. 7.4). It opens on the floor of the mouth, on the summit of the sublingual papilla, at the side of the frenulum of the tongue (Fig. 7.2).

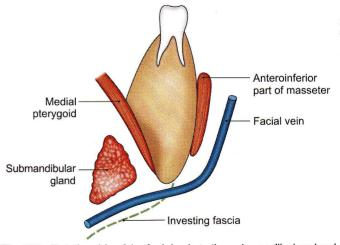

Fig. 7.7: Relationship of the facial vein to the submandibular gland and to the mandible

# mebooksfree.com



# **Blood Supply and Lymphatic Drainage**

It is supplied by the facial artery.

The facial artery arises from the external carotid just above the tip of the greater cornua of the hyoid bone.

The cervical part of the facial artery runs upwards on the superior constrictor of pharynx deep to the posterior belly of the digastric, and stylohyoid to the ramus of the mandible. It grooves the posterior end of the submandibular salivary gland. Next the artery makes an S-bend (two loops) first winding down over the submandibular gland, and then up over the base of the mandible (Figs 7.8 and 7.9).

The veins drain into the common facial or lingual vein. Lymph passes to submandibular lymph nodes.

# **Nerve Supply**

It is supplied by branches from the submandibular ganglion. These branches convey:

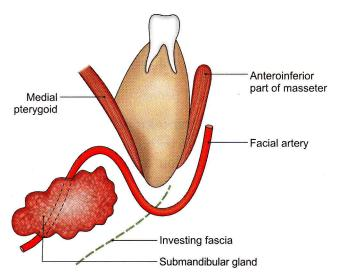

Fig. 7.8: Relationship of the facial artery to the submandibular gland and to the mandible

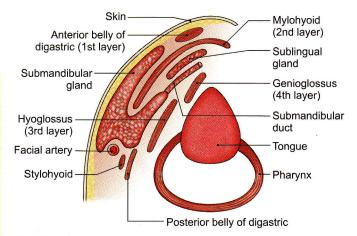

Fig. 7.9: Schematic horizontal section through the submandibular region

Flow chart 7.1: Secretomotor fibres to the glands



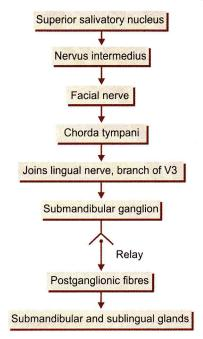

- 1 Secretomotor fibres (see Table 1.3)
- Sensory fibres from the lingual nerve
- 3 Vasomotor sympathetic fibres from the plexus on the facial artery.

The secretomotor pathway is shown in Flow chart 7.1.

#### SUBLINGUAL SALIVARY GLAND

This is smallest of the three salivary glands. It is almondshaped and weighs about 3 to 4 g. It lies above the mylohyoid, below the mucosa of the floor of the mouth, medial to the sublingual fossa of the mandible and lateral to the genioglossus (Figs 7.2, 7.3 and 7.7).

# Relations

Front – Meet with opposite side gland

Behind – Comes in contact with deeper part of

submandibular gland

Above - Mucous membrane of mouth

Below - Mylohyoid muscle Lateral - Sublingual fossa

Medial – Genioglossus muscles

About 15 ducts emerge from the gland. Most of them open directly into the floor of the mouth on the summit of the sublingual fold. A few of them join the submandibular duct.

The gland receives its blood supply from the lingual and submental arteries. The nerve supply is similar to that of the submandibular gland.

#### SUBMANDIBULAR GANGLION

This is a parasympathetic peripheral ganglion. It is a relay station for secretomotor fibres to the submandibular



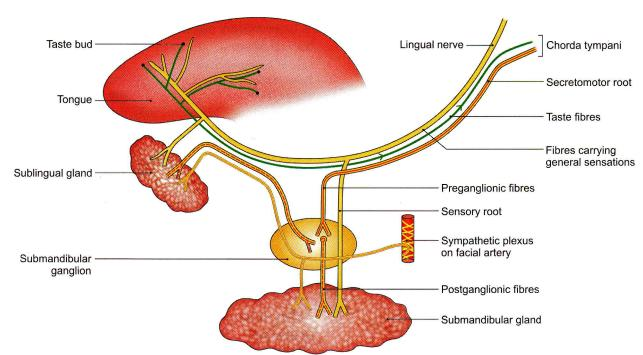

Fig. 7.10: Connection of the submandibular ganglion

and sublingual salivary glands. Topographically, it is related to the lingual nerve, but functionally, it is connected to the chorda tympani branch of the facial nerve (*see* Table 1.3 and Flow chart 7.1).

The fusiform ganglion lies on the hyoglossus muscle just above the deep part of the submandibular salivary gland, suspended from the lingual nerve by two roots (Fig. 7.8).

# **CONNECTIONS AND BRANCHES**

- 1 The secretomotor fibres pass from the lingual nerve to the ganglion through the posterior root. These are parasympathetic preganglionic fibres that arise in the *superior salivatory nucleus* and pass through nervus intermedius till the facial nerve, the chorda tympani and the lingual nerve to reach the ganglion or relay. Postganglionic fibres for the submandibular gland reach the gland through five or six branches from the ganglion. Postganglionic fibres for the sublingual and anterior lingual glands re-enter the lingual nerve through the anterior root and travel to the gland through the distal part of the lingual nerve (Flow chart 7.1).
- 2 The sympathetic fibres are derived from the plexus around the facial artery. It contains postganglionic fibres arising in the superior cervical ganglion. They pass through submandibular ganglion without relay, and supply vasomotor fibres to the submandibular and sublingual glands (Fig. 7.10).
- 3 Sensory fibres reach the ganglion through the lingual nerve (Table 7.2).

# **CLINICAL ANATOMY**

- The chorda tympani supplying secretomotor fibres to submandibular and sublingual salivary glands lies medial to the spine of sphenoid (see Fig. 6.10). The auriculotemporal nerve supplying secretomotor fibres to the parotid gland is related to lateral aspect of spine of sphenoid. Injury to spine may involve both these nerves with loss of secretion from all three salivary glands.
- Submandibular lymph nodes lie both within and outside the submandibular salivary gland. The gland is to be removed if lymph nodes are affected in any disease especially carcinoma of tongue (Fig. 7.1).
- Mylohyoid muscle divides the gland into superficial and deep parts (Fig. 7.5). Lymph nodes lie around and within the gland. Cancer of the tongue or of the gland may metastasise into the mandible also (Fig. 7.2).
- The duct of submandibular gland may get impacted by a small stone, which can be demonstrated on radiographs.
- Secretion of submandibular gland is more viscous, so there are more chances of the gland getting calculi or small stones.
- Submandibular gland can be manually palpated by putting one finger within the mouth and one finger outside, in relation to the position of the gland (Fig. 7.11). The enlarged lymph nodes lying on the surface of the gland and within its substance can also be palpated.



Table 7. 2: Comparison of the three salivary glands			
	Parotid	Submandibular	Sublingual
Location	In relation to external ear, angle of mandible, mastoid process ( <i>see</i> Fig. 5.1)	Lies in submandibular fossa close to angle of mandible	Lies in sublingual fossa on the base of the mandible
Size Relation to fascia	Largest Enclosed by investing layer of cervical fascia	Medium sized Enclosed by investing layer of cervical fascia	Smallest Not enclosed
Type of gland	Purely serous secreting	Mixed, both serous and mucus secreting.	Purely mucus secreting
Gross features	Comprises 3 surfaces, 3 borders, apex and base one artery, one vein, one nerve and lymph nodes lie within the gland (see Chapter 5)	Comprises 3 surfaces, inferior, lateral and medial. One artery which indents the posterior end of the gland. only lymph nodes lie within it	Related closely to lingual nerve and submandibular duct
Secretomotor root	From IX cranial nerve	From VII cranial nerve	From VII cranial nerve
Sympathetic root	Plexus around middle meningeal artery	Plexus around facial artery	Same as submandibular gland
Sensory	Auriculotemporal	Lingual nerve	Lingual nerve
Development	Ectoderm	Endoderm	Endoderm
Opening or the duct	Vestibule of mouth opposite 2nd upper molar tooth	Papilla on in sublingual fold in the floor of the mouth	10–12 ducts open on sublingual fold in the floor of the mouth.

• Excision of the submandibular gland for calculus or tumour is done by an incision below the angle of the jaw. Since the marginal mandibular branch of the facial nerve passes posteroinferior to the angle of the jaw before crossing it, the incision must be placed more than 4 cm below the angle to preserve the nerve (Fig. 7.1).

The nerve also passes across the lymph nodes of submandibular region. One should be careful of the nerve while doing biopsy of lymph node.

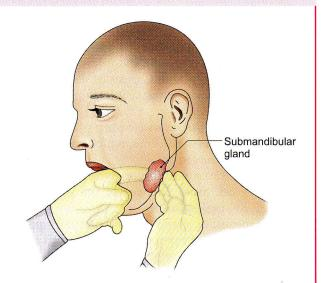

Fig. 7.11: Bimanual palpation of submandibular gland and lymph nodes

# FACTS TO REMEMBER

- Chorda tympani nerve carries secretomotor fibres to the submandibular ganglion. It also carries taste from most of the anterior two-thirds of tongue.
- The submandibular lymph nodes are also present in the submandibular gland. In cancer of the tongue, this gland is also excised to get rid off the lymph nodes with secondaries from the tongue.
- Facial artery is tortuous to accommodate to the movements of pharynx. It is the chief artery of the palatine tonsil.
- Suprahyoid muscles are disposed in four layers:

1st layer: Digastrics and stylohyoid

2nd layer: Mylohyoid

3rd layer: Geniohyoid and hyoglossus 4th layer: Genioglossus (Fig. 7.9)

#### CLINICOANATOMICAL PROBLEM

A patient is diagnosed with cancer of the tongue. The lesion was on the dorsum of tongue close to its lateral border.

- Where does all the lymph from cancerous lesion drain?
- Which other parts have be removed during the surgery to remove the lesion?



Ans: The lymph from dorsum of tongue close to lateral border chiefly drains into the submandibular group of lymph nodes. Few lymph vessels may even cross the midline to drain into the opposite submandibular lymph nodes. These lymph nodes are present within and outside the submandibular salivary gland. So during removal of lymph nodes

this salivary gland is also to be removed. The incision in the neck is to be placed about 4 cm below the angle of mandible, to preserve the marginal mandibular branch of facial nerve as it passes posteroinferior to the angle of the jaw before crossing it. If this branch is injured muscles of lower lip would get paralysed (Fig. 7.1).

# MULTIPLE CHOICE QUESTIONS

- **1.** One of the following statements about chorda tympani nerve is not true:
  - a. Branch of facial nerve
  - b. Joins lingual nerve in infratemporal fossa
  - c. Carries postganglionic parasympathetic fibres
  - d. Carries taste fibres from most of the anterior twothirds of tongue
- **2.** Nerve carrying preganglionic parasympathetic fibres to submandibular ganglion:
  - a. Greater petrosal
- b. Lesser petrosal
- c. Deep petrosal
- d. Chorda tympani
- **3.** Which of the following nerves lies posteroinferior to angle of mandible?
  - a. Zygomatic branch of facial
  - b. Buccal branch of facial

- c. Marginal mandibular branch of facial
- d. Cervical branch of facial
- **4.** Submandibular lymph nodes drain all of the following areas *except*:
  - a. Lateral side of tongue
  - b. External nose, upper lip
  - c. Lateral halves of eyelids
  - d. Medial halves of eyelids
- **5.** Which muscle divides the submandibular gland into a superficial and deep parts?
  - a. Hyoglossus
  - b. Mylohyoid
  - c. Geniohyoid
  - d. Anterior belly of digastric

# **ANSWERS**

1.c 2.d 3.c 4.c 5.b



# Structures in the Neck

The extirpation of the thyroid gland for goitre typifies perhaps better than any operation, the supreme triumphs of the surgeon's art
—William S Halsted

#### INTRODUCTION

The thyroid gland lies in front of the neck. Skin incision for its surgery should be horizontal, for better healing and for cosmetic reasons. Branches of subclavian artery anastomose with those of axillary artery around the scapula.

Scalenus anterior is important. It may compress the subclavian artery to cause "scalenus anterior syndrome".

Lymph nodes are clinically important in deciding the prognosis and treatment of malignancies.

*Contents:* There are numerous structures in the neck. For convenience, they may be grouped as follows:

- a. Glands: Thyroid and parathyroid.
- b. *Thymus:* Involutes at puberty.
- c. Arteries: Subclavian and carotid.
- d. *Veins:* Subclavian, internal jugular and brachiocephalic.
- e. *Nerves:* Glossopharyngeal, vagus, accessory, hypoglossal described in Chapter 24.
- f. Sympathetic trunk: Has three cervical ganglia.
- g. Lymph nodes and thoracic duct.
- h. Styloid apparatus.

# **GLANDS**

# DISSECTION

Sternocleidomastoid muscle has already been reflected laterally from its origin. Cut the sternothyroid muscle near its origin and reflect it upwards. Clean the surface of trachea and identify inferior thyroid vein and remains of the thymus gland (darker in colour than fat).

On the 2nd–4th tracheal rings lies the isthmus of the thyroid gland. Pyramidal lobe if present projects from the upper border of the isthmus. On each side of isthmus are the lateral lobes of the gland. Clean the lobes and

identify the vessels of thyroid gland. Identify the recurrent laryngeal nerves tucked between the lateral surfaces of trachea and oesophagus. Look for beaded thoracic duct present on the left of oesophagus. Trace the superior and inferior thyroid arteries. Identify cricothyroid and inferior constrictor muscles lying medial to the lobes of thyroid gland.

# Thyroid gland

Cut the isthmus of the thyroid gland and turn one of the lobes laterally. Locate an anastomosis between the posterior branch of superior thyroid and ascending branch of inferior thyroid arteries supplying the gland. Identify the two parathyroid glands just lateral to this anastomotic vessel.

# THYROID GLAND

The thyroid (shield like) is an endocrine gland, situated in the lower part of the front and sides of the neck. It regulates the basal metabolic rate, stimulates somatic and psychic growth, and plays an important role in calcium metabolism.

The gland consists of right and left *lobes* that are joined to each other by the *isthmus* (Fig. 8.1). A third, pyramidal lobe, may project upwards from the isthmus (or from one of the lobes). Sometimes a fibrous or fibromuscular band (levator glandulae thyroidae) descends from the body of the hyoid bone to the isthmus or to the pyramidal lobe (Fig. 8.2).

# **Situation and Extent**

- 1 The gland lies against vertebrae C5, C6, C7 and T1, embracing the upper part of the trachea (Fig. 8.2).
- **2** Each lobe extends from the middle of thyroid cartilage to the fourth or fifth tracheal ring.
- 3 The isthmus extends from the second to the fourth tracheal ring.



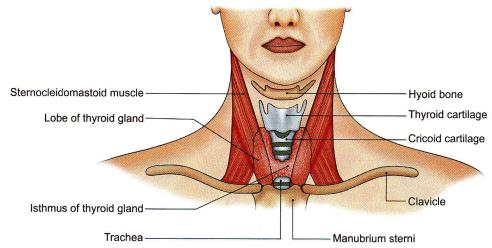

Fig. 8.1: Position of thyroid gland

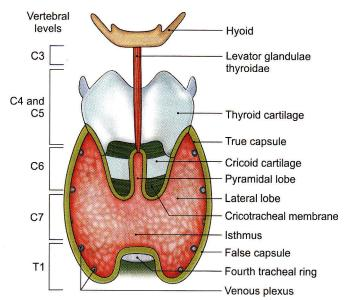

Fig. 8.2: Scheme to show the location and subdivisions of the thyroid gland including the false capsule

# **Dimensions and Weight**

Each lobe measures about 5 cm  $\times$  2.5 cm  $\times$  2.5 cm, and the isthmus 1.2 cm  $\times$  1.2 cm. On an average, the gland weighs about 25 g. However, it is larger in females than in males, and further increases in size during menstruation and pregnancy.

#### Capsules of Thyroid

1 The *true capsule* is the peripheral condensation of the connective tissue of the gland.

A dense capillary plexus is present deep to the true capsule. To avoid haemorrhage during operations, the thyroid is removed along with the true capsule. It can be compared with the prostate in which the venous plexus lies between the two capsules of the gland; and, therefore, during prostatectomy both capsules are left behind (Figs 8.3a and b).

2 The *false capsule* is derived from the pretracheal layer of the deep cervical fascia (Fig. 8.2). It is thin along the posterior border of the lobes, but thick on the inner surface of the gland where it forms a suspensory ligament (of Berry), which connects the lobe to the cricoid cartilage (Fig. 8.4).

# **Parts and Relations**

The lobes are conical in shape having:

- a. An apex
- b. A base



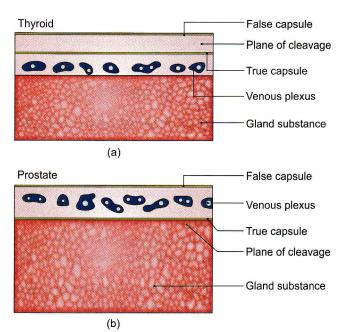

**Figs 8.3a and b:** Schemes of comparing the relationship of the venous plexuses related to: (a) The thyroid gland, and (b) the prostate, with the true and false capsules around these organs. Note the plane of cleavage along which the organ is separated from neighbouring structures during surgical removal



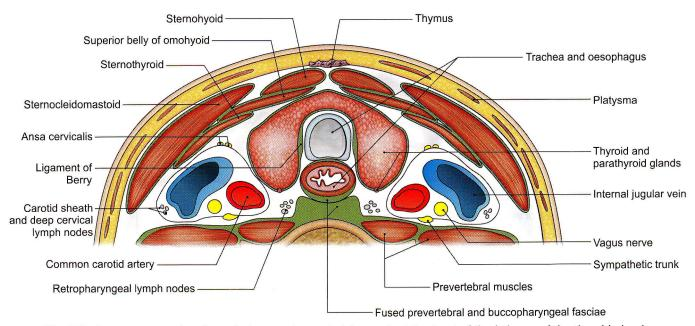

Fig. 8.4: Transverse section through the anterior part of the neck at the level of the isthmus of the thyroid gland

- c. Three Surfaces: Lateral, medial and posterolateral.
- d. Two Borders: Anterior and posterior.

The *apex* is directed upwards and slightly laterally. It is limited superiorly by the attachment of the sternothyroid to the oblique line of thyroid cartilage. The apex is related to superior thyroid artery and external laryngeal nerve (Fig. 8.5).

The *base* is at level with the 4th or 5th tracheal ring. It is related to inferior thyroid artery and recurrent laryngeal nerve (Fig. 8.7).

The *lateral* or *superficial surface* is convex, and is covered by:

- a. The sternohyoid
- b. The superior belly of the omohyoid
- c. The sternothyroid
- d. The anterior border of the sternocleidomastoid (Fig. 8.4).

The *medial surface* is related to:

- a. Two tubes, trachea and oesophagus
- b. Two muscles, inferior constrictor and cricothyroid
- c. Two nerves, external laryngeal and recurrent laryngeal (Fig. 8.5).

The *posterolateral* or *posterior surface* is related to the carotid sheath and overlaps the common carotid artery (Fig. 8.4).

The *anterior border* is thin and is related to the anterior branch of superior thyroid artery (Fig. 8.7).

The *posterior border* is thick and rounded and separates the medial and posterior surfaces. It is related to:

- a. Inferior thyroid artery.
- b. Anastomosis between the posterior branch of superior and ascending branch of inferior thyroid arteries.

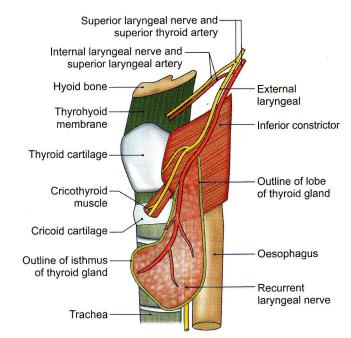

Fig. 8.5: Deep relations of the thyroid gland

- c. Parathyroid glands.
- d. Thoracic duct only on the left side (Fig. 8.7).

The *isthmus* connects the lower parts of the two lobes. It has:

- a. Two surfaces: Anterior and posterior.
- b. Two borders: Superior and inferior.

The *anterior surface* is covered by:

- a. The right and left sternothyroid and sternohyoid muscles.
- b. The anterior jugular veins.
- c. Fascia and skin (Fig. 8.4).

The *posterior surface* is related to the second to fourth tracheal rings.

The *upper border* is related to anterior branches of the right and left superior thyroid arteries (Fig. 8.6) which anastomose here.

Lower border: Inferior thyroid veins leave the gland at this border (Fig. 8.8).

# **Arterial Supply**

The thyroid gland is supplied by the superior and inferior thyroid arteries.

1 The *superior thyroid artery* is the first anterior branch of the external carotid artery (Figs 8.6 and 8.7). It runs downwards and forwards in intimate relation to the external laryngeal nerve. After giving branches to adjacent structures, it pierces the pretracheal fascia to reach the upper pole of the lobe where the nerve deviates medially. At the upper pole the artery divides into anterior and posterior branches.

The *anterior branch* descends on the anterior border of the lobe and continues along the upper border of the isthmus to anastomose with its fellow of the opposite side.

The *posterior branch* descends on the posterior border of the lobe and anastomoses with the ascending branch of inferior thyroid artery (Fig. 8.7).

2 The *inferior thyroid artery* is a branch of thyrocervical trunk (which arises from the subclavian artery).

It runs first upwards, then medially, and finally downwards to reach the lower pole of the gland. During its course, it passes behind the carotid sheath

and the middle cervical sympathetic ganglion; and in front of the vertebral vessels; and gives off branches to adjacent structures (Fig. 8.7).

Its terminal part is intimately related to the recurrent laryngeal nerve, while proximal part is away from the nerve.

The artery divides into 4 to 5 glandular branches which pierce the fascia separately to reach the lower part of the gland. One *ascending branch* anastomoses with the posterior branch of the superior thyroid artery, and supplies the parathyroid glands.

Sometimes (in 3% of individuals), the thyroid is also supplied by the *lowest thyroid artery (thyroidea ima artery)* which arises from the brachiocephalic trunk or directly from the arch of the aorta. It enters the lower part of the isthmus. *Accessory thyroid arteries* arising from tracheal and oesophageal arteries also supply the thyroid.

# **Venous Drainage**

The thyroid is drained by the superior, middle and inferior thyroid veins.

The *superior thyroid vein* emerges at the upper pole and accompanies the superior thyroid artery. It ends in the internal jugular vein (Fig. 8.8).

The *middle thyroid vein* is a short, wide channel which emerges at the middle of the lobe and soon enters the internal jugular vein.

The *inferior thyroid veins* emerge at the lower border of isthmus. They form a plexus in front of the trachea, and drain into the left brachiocephalic vein.

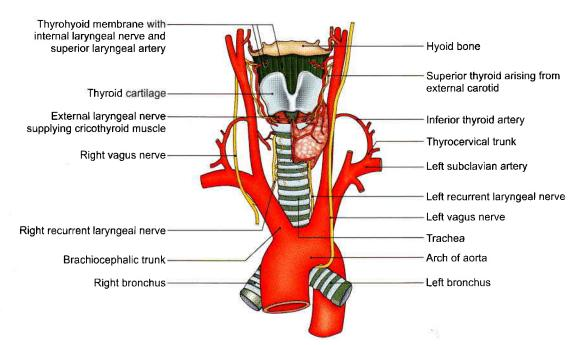

Fig. 8.6: Arterial supply of anterior aspect of thyroid gland



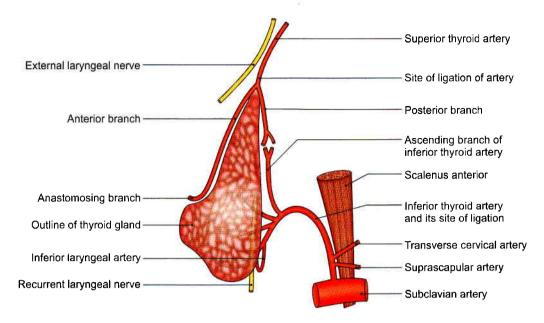

Fig. 8.7: Arterial supply of posterior surface of thyroid gland

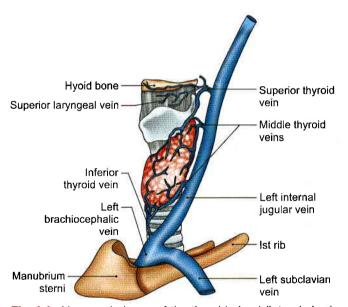

Fig. 8.8: Venous drainage of the thyroid gland (lateral view)

A *fourth thyroid vein* (Kocher) may emerge between the middle and inferior veins, and drain into the internal jugular vein.

# Lymphatic Drainage

Lymph from the upper part of the gland reaches the upper deep cervical lymph nodes either directly or through the prelaryngeal nodes. Lymph from the lower part of the gland drains to the lower deep cervical nodes directly, and also through the pretracheal and paratracheal nodes.

# **Nerve Supply**

Nerves are derived mainly from the middle cervical ganglion and partly from the superior and inferior cervical ganglia. These are vasoconstrictor.

# HISTOLOGY

The thyroid gland is made up of the following two types of secretory cells.

- 1 Follicular cells lining the follicles of the gland secrete tri-iodothyronin and tetraiodothyronin (thyroxin) which stimulate basal metabolic rate and somatic and psychic growth of the individual. During active phase, the lining of the follicles is columnar, while in resting phase, it is cuboidal. Follicles contain the colloid in their lumina (Fig. 8.9).
- 2 Parafollicular cells (C cells) are fewer and light cells lie in between the follicles. They secrete thyrocalcitonin which promotes deposition of calcium salts in skeletal and other tissues, and tends to produce hypocalcaemia. These effects are opposite to those of parathormone.

#### **DEVELOPMENT**

The thyroid develops from a *median endodermal thyroid* diverticulum which grows down in front of the neck from the floor of the primitive pharynx, just caudal to the tuberculum impar (Figs 8.10a to d).

The lower end of the diverticulum enlarges to form the gland. The rest of the diverticulum remains narrow and is known as the *thyroglossal duct*. Most of the duct



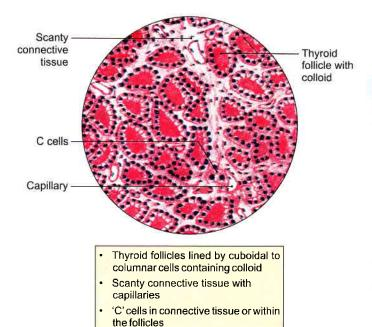

Fig. 8.9: Histology of thyroid gland



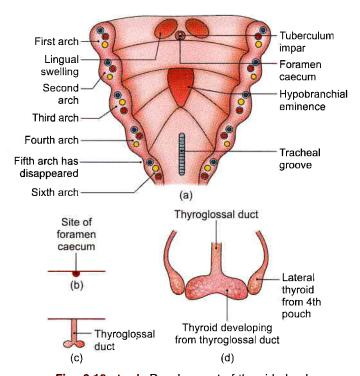

Figs 8.10a to d: Development of thyroid gland

soon disappears. The position of the upper end is marked by the *foramen caecum* of the tongue, and the lower end often persists as the *pyramidal lobe*. The gland becomes functional during third month of development.

Remnants of the thyroglossal duct may form thyroglossal cysts, or a thyroglossal fistula. Thyroid

tissue may develop at abnormal sites along the course of the duct resulting in lingual or retrosternal thyroids. Accessory thyroids may be present.

# CLINICAL ANATOMY

- Any swelling of the thyroid gland (goitre) should be palpated from behind (Fig. 8.11).
- Removal of the thyroid (thyroidectomy) with true capsule may be necessary in hyperthyroidism.
- In subtotal thyroidectomy, the posterior parts of both lobes are left behind. This avoids the risk of simultaneous removal of the parathyroids and also of postoperative myxoedema (caused by deficiency of thyroid hormones).
- During thyroidectomy, the superior thyroid artery is ligated near the gland to save the external laryngeal nerve; and the inferior thyroid artery is ligated away from the gland to save the recurrent laryngeal nerve (Fig. 8.7).
- Hypothyroidism causes cretinism in infants and myxoedema in adults.
- Benign tumours of the gland may displace and even compress neighbouring structures, like the carotid sheath, the trachea, etc. Malignant growths tend to invade and erode neighbouring structures. Pressure symptoms and nerve involvements are common in carcinoma of the glands.



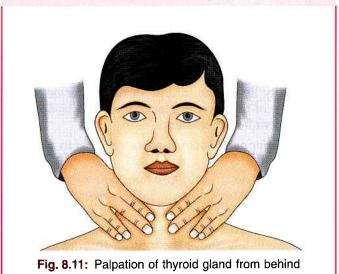

# **PARATHYROID GLANDS**

Parathyroid glands are two pairs (superior and inferior) of small endocrine glands, that usually lie on the posterior border of the thyroid gland, within the false capsule (Fig. 8.12a). The *superior parathyroids* are also referred to as *parathyroid IV* because they develop from the endoderm of the *fourth pharyngeal pouch*. The *inferior* 





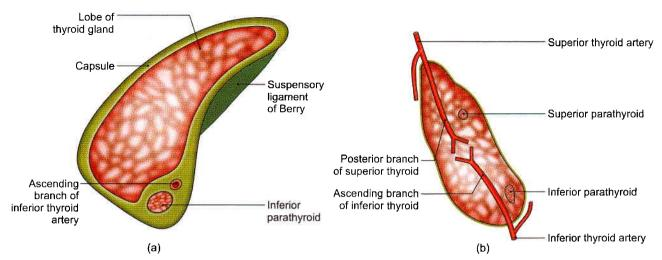

Figs 8.12a and b: Schemes to show the location of the parathyroid glands: (a) Transverse section through the left lobe of the thyroid gland, and (b) posterior view of the left lobe of the thyroid gland

parathyroids, similarly, are also called parathyroid III because they develop from the third pouch (Fig. 8.12).

The parathyroids secrete the hormone *parathormone* which controls the metabolism of calcium and phosphorus along with thyrocalcitonin.

Each parathyroid gland is oval or lentiform in shape, measuring  $6 \times 4 \times 2$  mm (the size of a split pea). Each gland weighs about 50 mg.

# **Position**

The anastomosis between the superior and inferior thyroid arteries is usually a good guide to the glands because they usually lie close to it (Fig. 8.12b).

The *superior parathyroid* is more constant in position and usually lies at the middle of the posterior border of the lobe of the thyroid gland. It is usually dorsal to the recurrent laryngeal nerve.

The *inferior parathyroid* is more variable in position. It may lie:

- a. Within the thyroid capsule, below the inferior thyroid artery and near the lower pole of the thyroid lobe (Fig. 8.12a).
- b. Behind and outside the thyroid capsule, immediately above the inferior thyroid artery.
- c. Within the substance of the lobe near its posterior border. It is usually ventral to the recurrent laryngeal nerve.

# **Vascular Supply**

The parathyroid glands receive a rich blood supply from the inferior thyroid artery and from the anastomosis between the superior and inferior thyroid arteries. The veins and lymphatics of the gland are associated with those of the thyroid and the thymus.

# **Nerve Supply**

Vasomotor nerves are derived from the middle and superior cervical ganglia. Parathyroid activity is controlled by blood calcium levels; low levels stimulate and high levels inhibit the activity of the glands.

# CLINICAL ANATOMY

- Tumours of the parathyroid glands lead to excessive secretion of parathormone (hyperparathyroidism). This leads to increased removal of calcium from bone making them weak and liable to fracture. Calcium levels in blood increase (hypercalcaemia) and increased urinary excretion of calcium can lead to the formation of stones in the urinary tract.
- Hypoparathyroidism may occur spontaneously or from accidental removal of the glands during thyroidectomy. This results in hypocalcaemia leading to increased neuromuscular irritability causing muscular spasm and convulsions (tetany) (Fig. 8.13).
- Parathyroid glands are tough glands and will continue to function if these are transplanted from an excised thyroid gland into the sternocleidomastoid muscle.



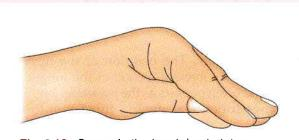

Fig. 8.13: Spasm in the hand due to tetany

# **THYMUS**

The thymus (Greek thyme leaf) is an important lymphoid organ, situated in the anterior and superior mediastina of the thorax, extending above into the lower part of the neck. It is well developed at birth, continues to grow up to puberty, and thereafter, undergoes gradual atrophy and replacement by fat.

The thymus is a bilobed structure, made up of two pyramidal lobes of unequal size which are connected together by areolar tissue (Fig. 8.4).

Each lobe develops from the endoderm of the third pharyngeal pouch. It lies on the pericardium, the great vessels of the superior mediastinum, and the trachea.

The thymus weighs 10–15 g at birth, 30–40 g at puberty, and only 10 g after mid-adult life. Thus after puberty, it becomes inconspicuous due to replacement by fat.

# **Blood Supply**

The thymus is supplied by branches from the internal thoracic and inferior thyroid arteries. Its veins drain into the left brachiocephalic, internal thoracic and inferior thyroid veins.

# **Nerve Supply**

Vasomotor nerves are derived from the stellate ganglion. The capsule is supplied by the phrenic nerve and by the descendens cervicalis.

## **Functions**

- 1 The thymus controls lymphopoiesis, and maintains an effective pool of circulating lymphocytes, competent to react to innumerable antigenic stimuli.
- 2 It controls development of the peripheral lymphoid tissues of the body during the neonatal period. By puberty, the main lymphoid tissues are fully developed.
- 3 The cortical lymphocytes of the thymus arise from stem cells of bone marrow origin. Most (95%) of the lymphocytes (T lymphocytes) produced are autoallergic (act against the host or 'self' antigens), short-lived (3–5 days) and never move out of the organ. They are destroyed within the thymus by phagocytes. Their remnants are seen as Hassall's corpuscles.

The remaining 5% of the T lymphocytes are long-lived (3 months or more), and move out of the thymus to join the circulating pool of lymphocytes where they act as immunologically competent but uncommitted cells, i.e. they can react to any unfamiliar, new antigen. On the other hand, the other circulating lymphocytes (from lymph nodes, spleen, etc.) are committed cells, i.e. they can mount an

- immune response only when exposed to a particular antigen. Thymic lymphopoiesis, lympholysis and involution are all intrinsically controlled.
- **4** The medullary epithelial cells of the thymus are thought to secrete:
  - a. *Lymphopoietin*, which stimulates lymphocyte production both in the cortex of the thymus and in peripheral lymphoid organs.
  - b. The *competence-inducing factor*, which may be responsible for making new lymphocytes competent to react to antigenic stimuli.
- 5 Normally there are no germinal centres in the thymic cortex. Such centres appear in autoimmune diseases. This may indicate a defect in the normal function of the thymus.

#### CLINICAL ANATOMY

- Involution of the thymus is enhanced by hypertrophy of the adrenal cortex, injection of cortisone or of androgenic hormone. The involution is delayed by castration and adrenal ectomy.
- Thymic hyperplasia or tumours are often associated with myasthenia gravis, characterized by excessive fatiguability of voluntary muscles.
  - The precise role of the thymus in this disease is uncertain; it may influence, directly or indirectly, the transmission at the neuromuscular junction. Figure 8.14 shows drooping of eyelids.
- Thymic tumours may press on the trachea, oesophagus and the large veins of the neck, causing hoarseness, cough, dysphagia and cyanosis.



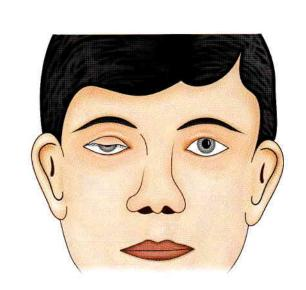

Fig. 8.14: Myasthenia gravis



# **BLOOD VESSELS**

#### DISSECTION

Identify scalenus anterior muscle in the anteroinferior part of the neck. Subclavian artery gets divided into three parts by this muscle. Identify vertebral, internal thoracic artery and the thyrocervical trunk with its branches arising from the first part of the artery, costocervical arising from second part and either dorsal scapular or none from the third part.

# SUBCLAVIAN ARTERY

This is the principal artery which continues as axillary artery for the upper limb. It also supplies a considerable part of the neck and brain through its branches (Fig. 8.15).

# Origin

On the *right side*, it is branch of the brachiocephalic artery. It arises posterior to the sternoclavicular joint. On the *left side*, it is a branch of the arch of the aorta. It ascends and enters the neck posterior to the left sternoclavicular joint. Both arteries pursue a similar course in the neck (Fig. 8.16).

#### Course

- 1 Each artery arches laterally from the sternoclavicular joint to the outer border of the first rib where it ends by becoming continuous with the axillary artery (Fig. 8.16).
- 2 The scalenus anterior muscle crosses the artery anteriorly and divides it into three parts. The first part is medial, the second part posterior, and the third part lateral to scalenus anterior.

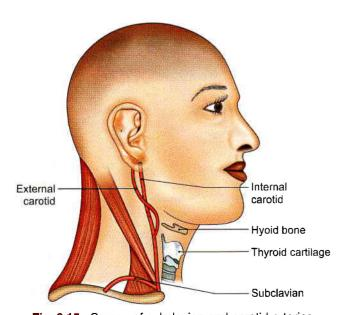

Fig. 8.15: Course of subclavian and carotid arteries

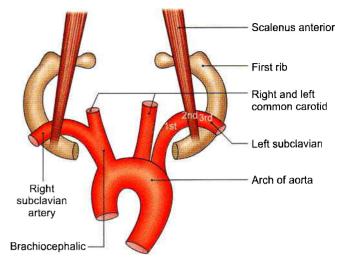

Fig. 8.16: Origin and course of the subclavian arteries

#### Relations of the First Part

#### Anterior

Immediate relations from medial to lateral side are:

- 1 Common carotid artery
- 2 Vagus
- 3 Internal jugular vein
- 4 The sternothyroid and the sternohyoid muscles
- 5 Sternocleidomastoid.

# Posterior (posteroinferlor)

- 1 Suprapleural membrane
- 2 Cervical pleura
- **3** Apex of lung (Fig. 8.17).

#### Relations of the Second Part

#### Anterior

- 1 Scalenus anterior
- 2 Right phrenic nerve deep to the prevertebral fascia
- 3 Sternocleidomastoid.

# **Posterior** (posteroinferior)

- Suprapleural membrane
- 2 Cervical pleura
- 3 Apex of lung.

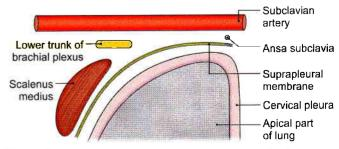

Fig. 8.17: Schematic transverse section through the lower part of neck to show the relations of the left subclavian artery

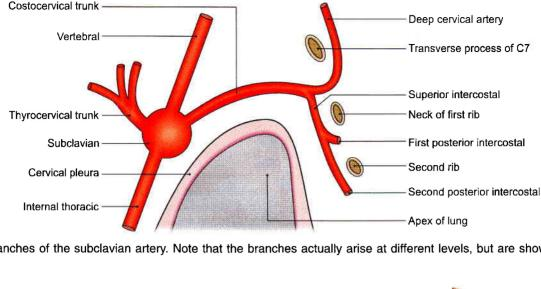

Fig. 8.18: Branches of the subclavian artery. Note that the branches actually arise at different levels, but are shown at one level schematically

# Superior

Upper and middle trunks of the brachial plexus.

# Relations of the Third Part

#### Anterior

- 1 Middle one-third of the clavicle
- 2 The posterior border of the sternocleidomastoid.

# **Posterior** (posteroinferior)

- 1 Scalenus medius
- 2 Lower trunk of brachial plexus
- 3 Suprapleural membrane
- 4 Cervical pleura
- 5 Apex of lung.

# Superior

Upper and middle trunks of brachial plexus.

#### Inferior

First rib (Fig. 8.18).

# **Branches**

The subclavian artery gives off four branches. These

- 1 Vertebral artery (Fig. 8.18).
- **2** Internal thoracic artery.
- 3 Thyrocervical trunk, which divides into three branches:
  - a. Inferior thyroid (Fig. 8.19).
  - b. Suprascapular.
  - c. Transverse cervical arteries.
- 4 Costocervical trunk, which divides into two branches:
  - a. Superior intercostal.
  - b. Deep cervical arteries.
- 5 Dorsal scapular artery—occasionally.

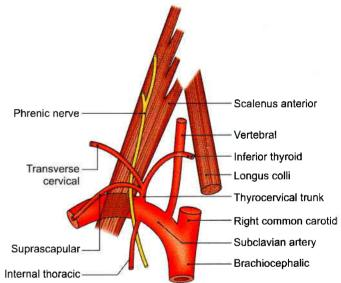

Fig. 8.19: Branches of the right subclavian artery

#### Vertebral Artery

Vertebral artery is the first and largest branch of the first part of the subclavian artery. It runs a long course and ends in the cranial cavity by supplying the brain.

It is divided into four parts. The first part extends from its origin to the foramen transversarium of the sixth cervical vertebra (see Fig. 9.2). This part runs upwards and backwards into the angle between the scalenus anterior and the longus colli muscles, behind the common carotid artery, the vertebral vein and the inferior thyroid artery (Fig. 8.19). Details of all the four parts are described in the section on the prevertebral region (see Chapter 9).

# Internal Thoracic Artery

Internal thoracic artery arises from the inferior aspect of the first part of the subclavian artery opposite the



origin of the thyrocervical trunk. The origin lies near the medial border of the scalenus anterior (Fig. 8.19). The artery runs downwards and medially in front of the cervical pleura. Anteriorly, the artery is related to the sternal end of the clavicle. The artery enters the thorax by passing behind the first costal cartilage. It runs till 6th intercostal space where it ends by dividing into superior epigastric and musculophrenic arteries. For course of the artery in the thorax *see* Chapter 14, Volume 1.

# Thyrocervical Trunk

Thyrocervical trunk is a short, wide vessel which arises from the front of the first part of the subclavian artery, close to the medial border of the scalenus anterior, and between the phrenic and vagus nerves. It almost immediately divides into the inferior thyroid, suprascapular and transverse cervical arteries (Figs 8.18 and 8.19).

The *inferior thyroid artery* is described with the thyroid gland. In addition to glandular branches to the thyroid, it gives:

- The ascending cervical artery which runs upwards in front of the transverse processes of cervical vertebrae.
- b. The inferior laryngeal artery which accompanies the recurrent laryngeal nerve, and enters the larynx deep to the lower border of the inferior constrictor (Fig. 8.7).
- c. Other branches which supply the pharynx, the trachea, the oesophagus and surrounding muscles.

The *suprascapular artery* runs laterally and downwards, and crosses the scalenus anterior and the phrenic nerve.

It lies behind the internal jugular vein and the sternocleidomastoid. It then crosses the trunks of the brachial plexus and runs in the posterior triangle, behind and parallel with the clavicle, to reach the superior border of the scapula.

It crosses above the suprascapular ligament and takes part in the anastomoses around the scapula (*see* Chapter 6, Volume 1). In addition to branches to surrounding muscles, the artery also supplies the clavicle, scapula, shoulder and acromioclavicular joints.

The *transverse cervical artery* runs laterally above the suprascapular artery (see Fig. 3.9).

It crosses the scalenus anterior and the phrenic nerve passing behind the internal jugular vein and the sternocleidomastoid (Fig. 8.19).

It then crosses the brachial plexus and the floor of the posterior triangle to reach the anterior border of trapezius, where it divides into a superficial and deep branches. The superficial branch accompanies the spinal root of accessory nerve till the lower end of the muscle. The deep branch passes deep to levator scapulae and takes part in the anastomoses around the scapula (*see* Chapter 6, Volume 1).

Sometimes the two branches may arise separately; the superficial from thyrocervical trunk and the deep from the third part of subclavian artery. Then these are named as superficial cervical and dorsal scapular arteries.

# **Dorsal Scapular Artery**

This artery arises occasionally from the third part of subclavian artery. If transverse cervical does not divide into superficial and deep branches but continues as superficial branch, the distribution of deep branch is taken over by dorsal scapular artery.

#### Costocervical Trunk

Costocervical trunk arises from the posterior surface of the second part of the subclavian artery on the right side; but from the first part of the artery on the left side. It arches backwards over the cervical pleura, and divides into the descending superior intercostal and ascending deep cervical arteries at the neck of the first rib (Fig. 8.18).

The *superior intercostal artery* descends in front of the neck of the first rib, and divides into the first and second posterior intercostal arteries.

The *deep cervical artery* is analogous to the posterior branch of a posterior intercostal artery. It passes backwards between the transverse process of the 7th cervical vertebra and the neck of the first rib. It then ascends between the semispinalis capitis and cervicis up to the axis vertebra. It anastomoses with the occipital and vertebral arteries.

# **CLINICAL ANATOMY**

- The third part of the subclavian artery can be effectively compressed against the first rib after depressing the shoulder. The pressure is applied downwards, backwards, and medially in the angle between the sternocleidomastoid and the clavicle.
- A cervical rib may compress the subclavian artery, diminishing the radial pulse (Fig. 8.20).
- The right subclavian artery may arise from the descending thoracic aorta. In that case, it passes posterior to the oesophagus which may be compressed and the condition is known as (dysphagia lusoria).
- An aneurysm may form in the third part of the subclavian artery. Its pressure on the brachial plexus causes pain, weakness, and numbness in the upper limb.



• Obstruction to the subclavian artery proximal to the origin of vertebral artery may lead to "stealing of blood from the brain through the opposite vertebral artery. This may provide necessary blood to the affected side. The nervous symptoms incurred are called "subclavian steal syndrome" (Fig. 8.21).

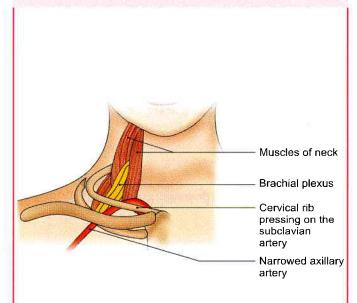

Fig. 8.20: The cervical rib pressing on the subclavian artery narrowing the axillary artery and diminishing the radial pulse



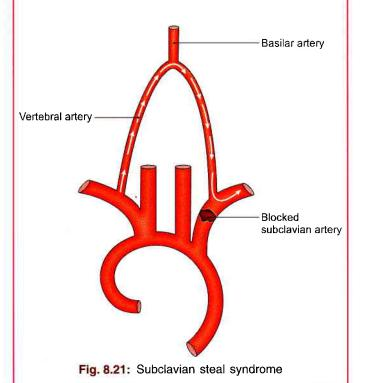

# **COMMON CAROTID ARTERY**

## DISSECTION

The common carotid artery has been exposed in the carotid triangle. Clean it in its entire course. Identify the internal carotid artery and trace it till it leaves the neck.

#### Veins

Identify the tributaries of subclavian, internal jugular and brachiocephalic veins.

#### **Features**

The *origin* and *course* of the common carotid arteries has been described in Chapter 4. The relations of the artery in the neck are given:

The common carotid artery is enclosed in the *carotid sheath*. The three contents of the sheath are:

- a. The common carotid artery, medially
- b. The internal jugular vein, laterally
- c. The vagus in between the artery and the vein, posteriorly (see Fig. 3.8).

#### Relations

#### **Anterior Relations**

- 1 The common carotid artery is crossed by the superior belly of the omohyoid at the level of cricoid cartilage (*see* Fig. 4.14).
- 2 Below the omohyoid, the artery is deeply situated, and is covered by:
  - a. The sternocleidomastoid
  - b. The anterior jugular vein
  - c. The sternohyoid
  - d. The sternothyroid and the middle thyroid vein.

#### **Posterior Relations**

- 1 Transverse process of vertebrae C4–8, and the muscles attached to their anterior tubercles (longus colli, longus capitis, scalenus anterior)
- **2** The inferior thyroid artery crosses medially at the level of the cricoid cartilage
- 3 Vertebral artery (Fig. 8.22)
- 4 On the left side the thoracic duct crosses laterally behind the artery at the level of vertebra C7, in front of the vertebral vessels.

#### **Medial Relations**

- 1 Thyroid gland
- 2 Larynx and pharynx; trachea, oesophagus and recurrent laryngeal nerve (Fig. 8.5).

#### Lateral Relation

Internal jugular vein.



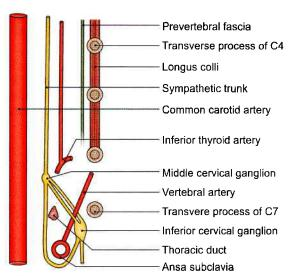

Fig. 8.22: Schematic sagittal section showing posterior relations of the common carotid artery

# Posterolateral Relation

Vagus nerve (Fig. 8.4).

#### CLINICAL ANATOMY

The pulsation of common carotid artery can be felt by compressing against the carotid tubercle, i.e. the anterior tubercle of the transverse process of vertebra C6 which lies at the level of the cricoid cartilage.

# INTERNAL CAROTID ARTERY

The internal carotid artery is one of the two terminal branches of the common carotid artery. It begins at the level of the upper border of the thyroid cartilage opposite the disc between the third and fourth cervical vertebrae, and ends inside the cranial cavity by supplying the brain. This is the principal artery of the brain and the eye. It also supplies the related bones and meninges.

For convenience of description, the course of the artery is divided into four parts:

- a. Cervical part, in the neck
- b. Petrous part, within the petrous temporal bone (see Fig. 12.15)
- c. Cavernous part, within the cavernous sinus
- d. Cerebral part in relation to base of the brain.

# **Cervical Part**

- 1 It ascends vertically in the neck from its origin to the base of the skull to reach the lower end of the carotid canal. This part is enclosed in the carotid sheath (with the internal jugular vein and the vagus).
- 2 No branches arise from the internal carotid artery in the neck.

- 3 Its initial part usually shows a dilatation, the *carotid* sinus which acts as a baroreceptor (see Fig. 4.14).
- 4 The lower part of the artery (in the carotid triangle) is comparatively superficial. The upper part, above the posterior belly of the digastric, is deep to the parotid gland, the styloid apparatus, and many other structures.

# Relations

# Anterior or superficial

- 1 In the carotid triangle:
  - a. Anterior border of sternocleidomastoid
  - b. The external carotid artery is anteromedial to it.
- 2 Above the carotid triangle (Fig. 8.23):
  - a. Posterior belly of the digastric
  - b. Stylohyoid
  - c. Stylopharyngeus
  - d. Styloid process
  - e. Parotid gland with structures within it.

#### Posterior

- 1 Superior cervical ganglion
- 2 Carotid sheath
- 3 The glossopharyngeal, vagus, accessory and hypoglossal nerves at the base of the skull.

## Medial

- 1 Pharynx
- **2** The external carotid is anteromedial to it below the parotid.

#### Lateral

- Internal jugular vein
- 2 Temporomandibular joint (at the base of the skull).

# **Petrous Part**

- 1 In the carotid canal, the artery first runs upwards, and then turns forwards and medially at right angles. It emerges at the apex of the petrous temporal bone, in the posterior wall of the foramen lacerum where it turns upwards and medially.
- 2 *Relations:* The artery is surrounded by venous and sympathetic plexuses. It is related to the middle ear and the cochlea (posterosuperiorly); the auditory tube and tensor tympani (anterolaterally); and the trigeminal ganglion (superiorly) (*see* Fig. 12.13).
- 3 Branches:
  - a. *Caroticotympanic* branches enter the middle ear, and anastomose with the anterior and posterior tympanic arteries (*see* Fig. 12.15).
  - b. The *pterygoid branch* (small and inconstant) enters the pterygoid canal with the nerve of that canal and anastomoses with the greater palatine artery.





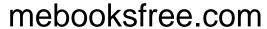

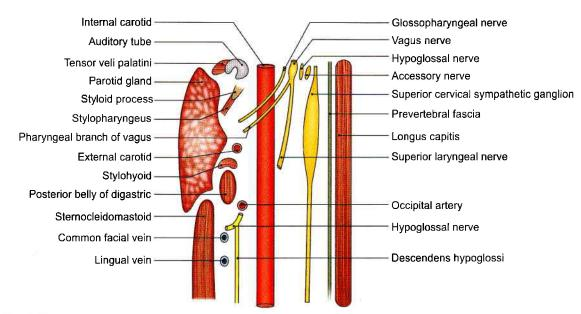

Fig. 8.23: Schematic sagittal section showing the anterior and posterior relations of the internal carotid artery

# Cavernous and Cerebral Parts of Internal Carotid Artery

Cavernous part runs in the cavernous sinus (*see* Fig. 12.15). Cerebral part lies at base of skull and gives ophthalmic, anterior cerebral, middle cerebral and anterior choroidal arteries (*see* Chapter 31).

# SUBCLAVIAN VEIN

# Course

It is a continuation of the axillary vein. It begins at the outer border of the first rib, and ends at the medial border of the scalenus anterior by joining the internal jugular vein to form the brachiocephalic vein.

#### It lies:

- a. In front of the subclavian artery, the scalenus anterior and the right phrenic nerve
- b. Behind the clavicle and the subclavius
- c. Above the first rib and pleura.

# Its tributaries are:

- a. The external jugular vein (Fig. 8.24)
- b. The dorsal scapular vein
- c. The thoracic duct on the left side
- d. The right lymphatic duct on the right side.

# INTERNAL JUGULAR VEIN

#### Course

- 1 It is a direct continuation of the sigmoid sinus. It begins at the jugular foramen, and ends behind the sternal end of the clavicle by joining the subclavian vein to form the brachiocephalic vein.
- 2 The origin is marked by a dilation, the *superior bulb* which lies in the jugular fossa of the temporal bone,

beneath the floor of the middle ear cavity. The termination of the vein is marked by the *inferior bulb* which lies beneath the lesser supraclavicular fossa.

## Relations

# Superficial

- 1 Sternocleidomastoid
- 2 Posterior belly of digastric
- 3 Superior belly of omohyoid
- 4 Parotid gland
- 5 Styloid process
- 6 The internal carotid artery, and the glossopharyngeal, vagus, accessory and hypoglossal cranial nerves (at the base of skull).

#### Posterior

- 1 Transverse process of atlas
- 2 Cervical plexus
- 3 Scalenus anterior
- 4 First part of subclavian artery.

#### Medial

- 1 Internal carotid artery
- 2 Common carotid artery
- 3 Vagus nerve.

# **Tributaries**

- 1 Inferior petrosal sinus
- **2** Common facial vein
- 3 Lingual vein
- 4 Pharyngeal veins
- 5 Superior thyroid vein
- 6 Middle thyroid vein (Fig. 8.24).



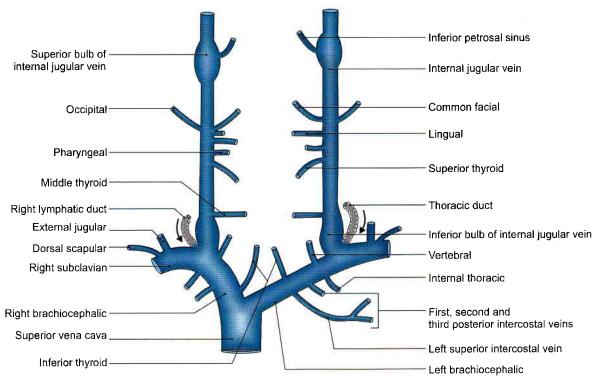

Fig. 8.24: The veins of the neck

The thoracic duct opens into the angle of union between the left internal jugular vein and the left subclavian vein. The right lymphatic duct opens similarly on the right side.

In the middle of the neck, the internal jugular vein may communicate with the external jugular vein through the oblique jugular vein which runs across the anterior border of the sternocleidomastoid.

# **CLINICAL ANATOMY**

- Deep to the lesser supraclavicular fossa, the internal jugular vein is easily accessible for recording of venous pulse tracings. The vein can be cannulated by direct puncture in the interval between sternal and clavicular heads of sternocleidomastoid muscle.
- In congestive cardiac failure or any other disease where venous pressure is raised, the internal jugular vein is markedly dilated and engorged.

# BRACHIOCEPHALIC VEIN

- 1 The right brachiocephalic vein (2.5 cm long) is shorter than the left (6 cm long) (Fig. 8.24).
- 2 Each vein is formed behind the sternoclavicular joint, by the union of the internal jugular vein and the subclavian vein.
- 3 The right vein runs vertically downwards. The left vein runs obliquely downwards and to the right behind the upper half of the manubrium sterni. The

- two brachiocephalic veins unite at the lower border of the right first costal cartilage to form the superior vena cava.
- 4 The *tributaries* correspond to the branches of the first part of the subclavian artery. These are as follows:

# **Right Brachiocephalic**

- a. Vertebral
- b. Internal thoracic
- c. Inferior thyroid
- d. First posterior intercostal.

# Left Brachiocephalic

- a. Vertebral (Fig. 8.24)
- b. Internal thoracic
- c. Inferior thyroid
- d. First posterior intercostal.
- e. Left superior intercostal.
- f. Thymic and pericardial veins.

# CERVICAL PART OF SYMPATHETIC TRUNK

# DISSECTION

The course of IX–XII cranial nerves has been seen in different chapters. Now trace these nerves and their branches. Read their course and branches in Chapter 24.



# Sympathetic Trunk

The sympathetic trunk has been identified as lying posteromedial to the carotid sheath. Trace it upwards and downwards and locate the three cervical ganglia.

Dissect the formation and branches of the cervical plexus. Identify the phrenic nerve on the surface of scalenus anterior muscle behind the prevertebral fascia.

#### **Features**

The cervical parts of the right and left sympathetic trunks are situated one on each side of the cervical part of the vertebral column, behind the carotid sheath (common carotid and internal carotid arteries) and in front of the prevertebral fascia.

# **FORMATION**

There are *no white rami communicans* (i.e. incoming root) in the neck and this part of the trunk is formed by fibres which emerge from segments T1 to T4 of the spinal cord, and then ascend into the neck (Fig. 8.25). Grey rami communicans (i.e. outgoing roots) are present.

# **RELATIONS**

#### **Anterior**

- a. Internal carotid artery
- b. Common carotid artery
- c. Carotid sheath (Fig. 8.4)
- d. Inferior thyroid artery.

#### **Posterior**

- a. Prevertebral fascia
- b. Longus capitis and cervicis muscles
- c. Transverse processes of the lower six cervical vertebrae.

# **GANGLIA**

Theoretically there should be eight sympathetic ganglia corresponding to the eight cervical nerves, but due to fusion there are only three ganglia, superior, middle and inferior.

# **Superior Cervical Ganglion**

# Size and shape

This is the largest of the three ganglia. It is spindle-shaped, and about 2.5 cm long (Fig. 8.25).

#### Situation and formation

It lies just below the skull, opposite the second and third cervical vertebrae, behind the carotid sheath and in front of the prevertebral fascia (longus capitis). It is formed by fusion of the upper 4 cervical ganglia.

*Communications.* With cranial nerves IX, X and XII, and with the external and recurrent laryngeal nerves.

## **Branches**

- 1 Grey rami communicans pass to the ventral rami of upper four cervical nerves (Fig. 8.25).
- 2 The internal carotid nerve arises from the upper end of the ganglion and forms a plexus around the

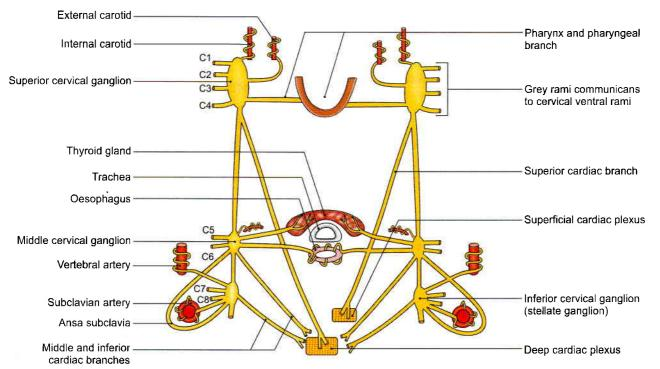

Fig. 8.25: The cervical sympathetic trunks and their branches



internal carotid artery. A part of this plexus supplies the dilator pupillae (*see* Chapter 19). Some of these fibres form the deep petrosal nerve for pterygopalatine ganglion; others give fibres along long ciliary nerve for the ciliary ganglion.

- 3 The external carotid branches form a plexus around the external carotid artery. Some of these fibres form the sympathetic roots of the otic and submandibular ganglia (*see* Table 1.3).
- 4 Pharyngeal branches take part in the formation of the pharyngeal plexus.
- 5 The left superior cervical cardiac branch goes to the superficial cardiac plexus while the right branch goes to the deep cardiac plexus.

# **Middle Cervical Ganglion**

# Size and Shape

This ganglion is very small. It may be divided into 2 to 3 smaller parts, or may be absent.

#### Situation

It lies in the lower part of the neck, in front of vertebra C6 just above the inferior thyroid artery, behind the carotid sheath (Fig. 8.7)).

#### **Formation**

It is formed by fusion of the fifth and sixth cervical ganglia connections. It is connected with the inferior cervical ganglion directly, and also through a loop that winds round the subclavian artery. This loop is called the ansa subclavia.

#### **Branches**

- 1 Grey rami communicans are given to the ventral rami of the 5th and 6th cervical nerves.
- 2 Thyroid branches accompany the inferior thyroid artery to the thyroid gland. They also supply the parathyroid glands (Fig. 8.25).
- 3 Tracheal and oesophageal branches.
- 4 The middle cervical cardiac branch is the largest of the sympathetic cardiac branches. It goes to the deep cardiac plexus.

# Inferior Cervical Ganglion

# Size Shape and Formation

It is formed by fusion of 7th and 8th cervical ganglia. This is often fused with the first thoracic ganglion and is then known as the *cervicothoracic ganglion* or *stellate ganglion* because it is star-shaped.

It is situated between the transverse process of vertebra C7 and the neck of the first rib. It lies behind the vertebral artery, and in front of ramus of spinal nerve C8. A cervicothoracic ganglion extends in front of the neck of the first rib.

# **Branches**

- 1 Grey rami communicans are given to the ventral rami of nerves C7 and C8.
- 2 Vertebral branches form a plexus around the vertebral artery.
- 3 Subclavian branches form a plexus around the subclavian artery. This plexus is joined by branches from the ansa subclavia (Fig. 8.25).
- 4 An inferior cervical cardiac branch goes to the deep cardiac plexus.

# CLINICAL ANATOMY

- The head and neck are supplied by sympathetic nerves arising from the upper four thoracic segments of the spinal cord. Most of these preganglionic fibres pass through the stellate ganglion to relay in the superior cervical ganglion.
- Injury to cervical sympathetic trunk produces Horner's syndrome. It is characterized by:
  - a. Ptosis—drooping of the upper eyelid.
  - b. Miosis—constriction of the pupil (Fig. 8.26).
  - c. Anhydrosis—loss of sweating on that side of the face.
  - d. Enophthalmos—retraction of the eyeball.
  - e. Loss of the ciliospinal reflex—pinching the skin on the nape of the neck does not produce dilatation of the pupil (which normally takes place).
- Horner's syndrome can also be caused by a lesion within the central nervous system anywhere at or above the first thoracic segment of the spinal cord involving sympathetic fibres.



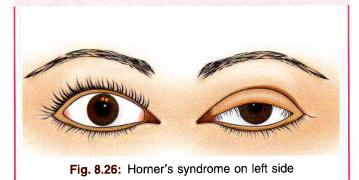

# LYMPHATIC DRAINAGE OF HEAD AND NECK

# DISSECTION

Identify the lymph nodes in the submental, the submandibular, the parotid, the mastoid and the occipital regions including the deep cervical nodes. Dissect the main lymph trunk present at the root of the neck.



#### **Features**

Lymph nodes in head and neck are as follows:

- a. Superficial group
- b. Deep group
- c. Deepest group

# SUPERFICIAL GROUP

# **Buccal and Mandibular Nodes**

The buccal node lies on the buccinator, and the mandibular node at the lower border of the mandible near the anteroinferior angle of the masseter, in close relation to the mandibular branch of the facial nerve. They drain part of the cheek and the lower eyelid. Their efferents pass to the anterosuperior group of deep cervical nodes (Fig. 8.27).

# **Preauricular Nodes**

Drain parotid gland, temporal region, middle ear, etc.

# Postauricular (Mastoid) Nodes

The postauricular nodes lie on the mastoid process superficial to the sternocleidomastoid and deep to the auricularis posterior. They drain a strip of scalp just above and behind the auricle, the upper half of the medial surface and margin of the auricle, and the posterior wall of the external acoustic meatus. Their efferents pass to the posterosuperior group of deep cervical nodes (Fig. 8.4).

## Occipital Nodes

The occipital nodes lie at the apex of the posterior triangle superficial to the attachment of the trapezius. They drain the occipital region of the scalp. Their efferents pass to the supraclavicular members of the posteroinferior group of deep cervical nodes.

# **Anterior Superficial Cervical Nodes**

The anterior cervical nodes lie along the anterior jugular vein and are unimportant. The suprasternal lymph node is a member of this group. They drain the skin of the anterior part of the neck below the hyoid bone. Their efferents pass to the deep cervical nodes of both sides (Fig. 8.27).

# **Lateral Superficial Cervical Nodes**

The superficial cervical nodes lie along the external jugular vein superficial to the sternocleidomastoid. They drain the lobule of the auricle, the floor of the external acoustic meatus, and the skin over the lower parotid region and the angle of the jaw. Their efferents pass round both borders of the muscle to reach the upper and lower deep cervical nodes.

# **DEEP GROUP**

It comprises five levels (Fig. 8.28).

# Submental and Submandibular Nodes

Submental nodes lie deep to the chin. These drain the lymph from tip of tongue and anterior part of floor of mouth. The submandibular nodes drain lateral surface of tongue, lower gums and teeth and central area of forehead.

# **Upper Lateral Group around Internal Jugular Vein**

The *jugulodigastric node* (Fig. 8.28) is a member of this group. It lies below the posterior belly of the digastric, between the angle of the mandible and the anterior

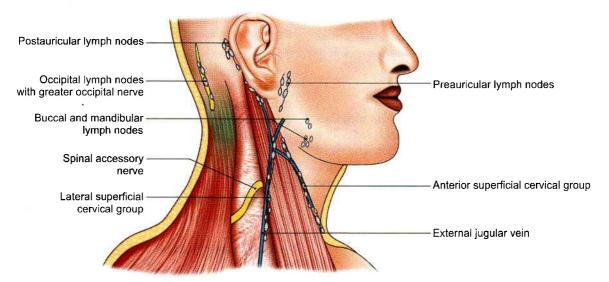

Fig. 8.27: Superficial lymph nodes of the neck



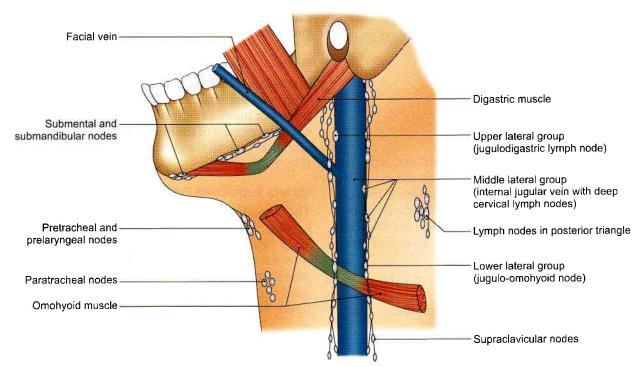

Fig. 8.28: Deep and deepest groups of lymph nodes in the neck

border of the sternocleidomastoid, in the triangle bounded by the posterior belly of the digastric, the facial vein and the internal jugular vein. It is the main node draining the *tonsil*.

# Middle Lateral Group around Internal Jugular Vein

These drain thyroid and parathyroid glands. They receive efferents from prelaryngeal, pretracheal and paratracheal lymph nodes.

# Lower Lateral Nodes around Internal Jugular Vein

The *jugulo-omohyoid node* is a this group. It lies just above the intermediate tendon of the omohyoid, under cover of the posterior border of the sternocleidomastoid. It is the main lymph node of the *tongue*.

# Lymph Nodes in Posterior Triangle

Efferents of the deep cervical lymph nodes join together to form the *jugular lymph trunks*, one on each side. The left jugular trunk opens into the thoracic duct. The right trunk may open either into the right lymphatic duct, or directly into the angle of junction between the internal jugular and subclavian veins.

#### **DEEPEST GROUP**

# Prelaryngeal and Pretracheal Nodes

The prelaryngeal and pretracheal nodes lie deep to the investing fascia, the prelaryngeal nodes on the

cricothyroid membrane, and the pretracheal in front of the trachea below the isthmus of the thyroid gland. They drain the larynx, the trachea and the isthmus of the thyroid. They also receive afferents from the anterior cervical nodes. Their efferents pass to the nearby deep cervical nodes.

# **Paratracheal Nodes**

The paratracheal nodes lie on the sides of the trachea and oesophagus along the recurrent laryngeal nerves. They receive lymph from the oesophagus, the trachea and the larynx, and pass it on to the deep cervical nodes.

# **Retropharyngeal Nodes**

The retropharyngeal nodes (Fig. 8.4) lie in front of the prevertebral fascia and behind the buccopharyngeal fascia covering the posterior wall of the pharynx. They extend laterally in front of the lateral mass of the atlas and along the lateral border of the longus capitis. They drain the pharynx, the auditory tube, the soft palate, the posterior part of the hard palate, and the nose. Their efferents pass to the upper lateral group of deep cervical nodes (Fig. 8.28).

Waldeyer's ring comprises lingual, palatine, tubal and nasopharyngeal tonsils (see Fig. 14.13).

# MAIN LYMPH TRUNKS AT THE ROOT OF THE NECK

1 The *thoracic duct* is the largest lymph trunk of the body. It begins in the abdomen from the upper end



of the cisterna chyli, traverses the thorax, and ends on the left side of the root of the neck by opening into the angle of junction between the left internal jugular vein and the left subclavian vein (*see* Fig. 20.7, Vol. 1). Before its termination, it forms an arch at the level of the transverse process of vertebra C7 rising 3 to 4 cm above the clavicle. The relations of the arch are:

#### Anterior:

- a. Left common carotid artery (Fig. 8.22)
- b. Vagus
- c. Internal jugular vein.

#### Posterior:

- a. Vertebral artery and vein (Fig. 8.22)
- b. Sympathetic trunk
- c. Thyrocervical trunk and its branches
- d. Prevertebral fascia (see Fig. 9.5)
- e. Phrenic nerve
- f. Scalenus anterior.

Apart from its tributaries in the abdomen and thorax, the thoracic duct receives (in the neck):

- a. The left jugular trunk
- b. The left subclavian trunk
- c. The left bronchomediastinal trunk.

It drains most of the body, except for the right upper limb, the right halves of the head, the neck and the thorax and the superior surface of the liver.

- 2 The right *jugular trunk* drains half of the head and neck.
- 3 The right *subclavian trunk* drains the upper limb.
- 4 The *bronchomediastinal trunk* drains the lung, half of the mediastinum and parts of the anterior walls of the thorax and abdomen.
- **5** On the right side, the subclavian, jugular and bronchomediastinal trunks unite to form the *right lymph trunk* which ends in a manner similar to the thoracic duct (Fig. 8.24).

# CLINICAL ANATOMY

- The deep cervical lymph nodes lie on the internal jugular vein. These nodes often become adherent to the vein in malignancy or in tuberculosis. Therefore, during operation on such patients the vein is also resected. These are examined from behind with the neck slightly flexed.
- Superficial cervical, supraclavicular and lymph nodes of anterior triangle can easily be palpated (Fig. 8.29).
- Chronic infection of the palatine tonsil causes enlargement of jugulodigastric lymph nodes which adhere to the internal jugular vein.
- Painful enlargement of the submandibular lymph nodes is common because infections in tongue,

- mouth and cheek are quite common. These nodes may be affected by tubercular bacteria.
- Spinal root of accessory nerve may get entangled in the enlarged lymph nodes situated in the posterior triangle of neck. While taking biopsy of the lymph node, one must be careful not to injure the accessory nerve lest trapezius gets damaged (see Fig. 3.9).

The left supraclavicular nodes are called Virchow's lymph nodes. Cancer from stomach and testis may metastasize into these lymph nodes, which may become palpable.



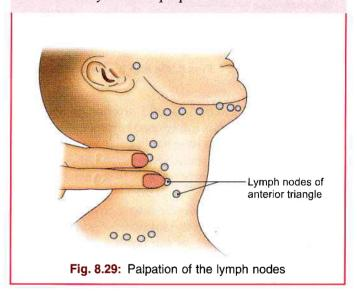

# STYLOID APPARATUS

The styloid process with its attached structures is called the styloid apparatus. The structures attached to the process are three muscles and two ligaments. The muscles are the stylohyoid, styloglossus and stylopharyngeus and ligaments are the stylohyoid and stylomandibular (Figs 8.30a and b).

The apparatus is of diverse origin. The styloid process, the stylohyoid ligament and stylohyoid muscle are derived from the second branchial arch; the stylopharyngeus from the third arch; the styloglossus from occipital myotomes; and the stylomandibular ligament from a part of the deep fascia of neck.

The five attachments resemble the reins of a chariot. Two of these reins (ligaments) are nonadjustable, whereas the other three (muscles) are adjustable and are controlled each by a separate cranial nerve, seventh, ninth and twelfth nerves.

The *styloid process* is a long, slender and pointed bony process projecting downwards, forwards and slightly medially from the temporal bone. It descends between





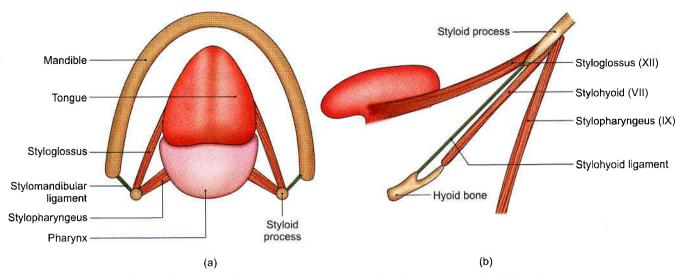

Figs 8.30a and b: The styloid apparatus: (a) Superior view, and (b) lateral view

the external and internal carotid arteries to reach the side of the pharynx. It is interposed between the parotid gland laterally and the internal jugular vein medially.

The styloglossus muscle arises from the anterior surface of the styloid process and is inserted into the side of the tongue.

The stylopharyngeus muscle arises from the medial surface of the base of the styloid process and is inserted on the posterior border of the lamina of the thyroid cartilage (see Fig. 14.23).

Stylohyoid extends between posterior surface of styloid process and hyoid bone.

The stylomandibular ligament is attached laterally to styloid process above and angle of mandible below.

The stylohyoid ligament extends from the tip of the styloid process to the lesser cornua of the hyoid bone.

#### **Features**

- 1 External carotid artery crosses tip of styloid process superficially.
- Facial nerve crosses the base of styloid process laterally after it emerges from stylomastoid foramen.

#### **DEVELOPMENT OF THE ARTERIES**

Brachoicephalic

: Right aortic sac

artery

Right subclavian

artery

Proximal part from the right 4th aortic arch artery and

remaining part from right 7th cervical intersegmental artery.

Left subclavian

artery

Common carotid :

Only left 7th cervical intersegmental artery.

Third aortic arch proximal to

external carotid bud.

Internal carotid artery

Third aortic arch, distal

to the external carotid bud and original dorsal aorta cranial to the attachment of third aortic

External carotid artery

Develop as sprout from the

third aortic arch.

Pulmonary trunk : Arch of aorta

Part of truncus arteriosus.

Left aortic sac

Left 4th aortic arch

Left dorsal aorta.

# **FACTS TO REMEMBER**

- Isthmus of thyroid gland acts as a shield for trachea.
- Parathyroid glands lie along the anastomotic channel between posterior branch of superior thyroid artery and ascending branch of inferior thyroid artery.
- Internal carotid artery comprises 4 parts: Cervical, petrous, cavernous and cerebral.
- Superior cervical ganglion gives grey rami communicates (grc) to C1–C4 nerves.
- Middle cervical ganglion gives grc to C5, C6 nerves.
- Inferior cervical ganglion gives grc to C7, C8 nerves.
- Scalenus anterior can press upon the subclavian artery and brachial plexus, causing nervous and vascular changes in upper limb.
- Phrenic nerve (C4) supplies motor fibres to musculature of diaphragm. It carries sensory fibres from peritoneum underlying diaphragm, mediastinal pleura and pericardium.
- Styloid apparatus comprises styloglossus (XII), stylohyoid (VII), stylopharyngeus muscles (IX); and stylohyoid and stylomandibular ligaments.





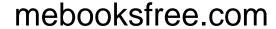

# CLINICOANATOMICAL PROBLEM

A 40-year-old woman complained of a swelling in front of her neck, nervousness and loss of weight. Her diagnosis was hyperthyroidism. Partial thyroidectomy was performed, and she complained of hoarseness after the operation.

- Why does thyroid swelling move up and down during deglutition?
- Why does she complain of hoarseness after the operation?
- Which other gland can be removed with thyroid?

**Ans:** The thyroid gland is suspended from cricoid cartilage by the pretracheal fascia and ligament of Berry. So all the swellings associated with thyroid gland move with deglutition.

She complains of hoarseness. It may be due to injury of the recurrent laryngeal nerve as it lies close to the inferior thyroid artery near the lower pole of the gland.

The parathyroid gland lying on the back of thyroid gland can be removed. Parathyroid controls calcium level in the blood.

# MULTIPLE CHOICE QUESTIONS

- **1.** Where should the superior thyroid artery should be ligated during thyroidectomy?
  - a. Close to its origin from external carotid artery
  - b. Close to the upper pole of the lateral lobe
  - c. Anterior and posterior branches separately
  - d. Anywhere in its course
- **2.** Where should inferior thyroid artery be ligated during thyroidectomy?
  - a. Away from the gland
  - b. At its distal or terminal part
  - c. Anywhere in its course
  - d. The branches ligated separately
- 3. Horner's syndrome produces all symptoms except:
  - a. Partial ptosis
- b. Miosis
- c. Anhydrosis
- d. Exophthalmos
- 4. Which of the following muscles is not supplied by ansa cervicalis?
  - a. Sternohyoid
  - b. Sternothyroid
  - c. Inferior belly of omohyoid
  - d. Geniohyoid
- **5.** One of the following is not a branch of subclavian artery:
  - a. Internal thoracic
  - b. Vertebral

- c. Costocervical trunk
- d. Subscapular
- **6.** One of the following symptoms is not seen in Horner's syndrome:
  - a. Complete ptosis
- b. Miosis
- c. Anhydrosis
- d. Enophthalmos
- **7.** One of the following statements about parathyroid gland is not true:
  - a. Inferior parathyroid arises from 3rd pharyngeal pouch
  - b. Parathyroid glands are supplied by superior thyroid artery
  - c. Superior parathyroid arises from 4th pharyngeal pouch
  - d. Thymus develops along with inferior parathyroid gland
- **8.** Which one is not a branch of thyrocervical trunk?
  - a. Inferior thyroid
  - b. Suprascapular
  - c. Transverse cervical
  - d. Deep cervical
- 9. Which one is not a component of carotid sheath?
  - a. Internal carotid artery
  - b. Vagus nerve
  - c. Sympathetic trunk
  - d. Internal jugular vein

	ANSWERS		er i algebra. Le algorie la proprie de l La companya de la proprie d
1. b 2. a 3. d 4. d 5. d	6. a	7. b	8. d 9. c



# Prevertebral and Paravertebral Regions

I profess to learn and to leach anatomy not from books but from dissections, not from the tenets of philosophers but from the fabric of nature

—William Harvey

## INTRODUCTION

The prevertebral region contains four muscles, vertebral artery and joints of the neck. Vertebral artery, a branch of subclavian artery, comprises four parts — 1st, 2nd and 3rd are in the neck and the fourth part passes through the foramen magnum to reach the subarachnoid space and the vertebral arteries of two sides unite to form a single median basilar artery which gives branches to supply a part of cerebral cortex, cerebellum, internal ear and pons. Congenital or acquired diseases of cervical vertebrae or their joints give rise to lots of symptoms related to branches of vertebral artery.

The apical ligament of dens is a continuation of notochord. Transverse ligament, which is a part of cruciate ligament, keeps the dens of axis in position. If this ligament is injured by disease or in "capital punishment", there is immediate death due to injury to vasomotor centres in medulla oblongata. Trachea and oesophagus are contents of prevertebral region.

The paravertebral region contains three scalene muscles, cervical plexus, its branches including the phrenic nerve. This region also includes the cervical pleura.

# PREVERTEBRAL MUSCLES (Anterior Vertebral Muscles)

The four prevertebral or anterior vertebral muscles are the longus colli (cervicis), the longus capitis, the rectus capitis anterior and the rectus capitis lateralis (Fig. 9.1). These are weak flexors of the head and neck. They extend from the base of the skull to the superior mediastinum. They partially cover the anterior aspect of the vertebral column. They are covered anteriorly by the thick prevertebral fascia. The muscles are described in Table 9.1.

# VERTEBRAL ARTERY

#### DISSECTION

Remove the scalenus anterior muscle. Identify deeply placed anterior and posterior intertransverse muscles. Cut through the anterior intertransverse muscles to expose the second part of vertebral artery. First part was seen as the branch arising from the first part of the subclavian artery. Its third part was seen in the suboccipital triangle. The fourth part lies in the cranial cavity.

#### **Features**

The vertebral artery is one of the two principal arteries which supply the brain. In addition, it also supplies the spinal cord, the meninges, and the surrounding muscles and bones. It arises from the posterosuperior aspect of the first part of the subclavian artery near its commencement. It runs a long course, and ends in the cranial cavity by supplying the brain (Fig. 9.2). The artery is divided into four parts.

#### **First Part**

The first part extends from the origin of the artery (from the subclavian artery) to the transverse process of the sixth cervical vertebra.

This part of the artery runs upwards and backwards in the triangular space between the scalenus anterior and the longus colli muscles called as the scalenovertebral triangle (Fig. 9.3).

#### SCALENOVERTEBRAL TRIANGLE

The triangle is present at the root of the neck.



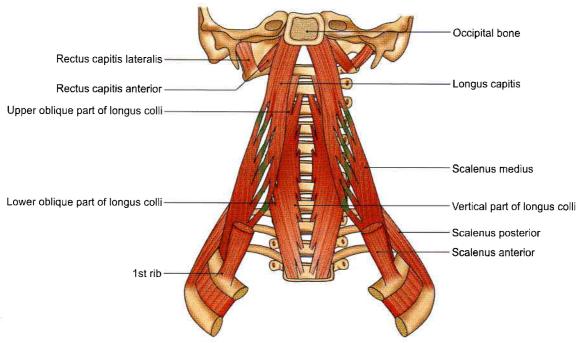

Fig. 9.1: The prevertebral muscles

CONTRACTOR STREET, SE	Table 9.1: The	prevertebral muscles		
Muscle	Origin from	Insertion into	Nerve supply	Actions
1. Longus colli (cervicis). This muscle extends from the atlas to the third thoracic vertebra It has upper and lower oblique parts and a middle vertical part (Fig. 9.1)	<ul> <li>a. The upper oblique part is from the anterior tubercles of the transverse processes of cervical vertebrae 3, 4, 5</li> <li>b. Lower oblique part is from bodies of upper 2–3 thoracic vertebrae</li> <li>c. Middle vertical part is from bodies of upper 3 thoracic and lower 3 cervical vertebrae</li> </ul>	into the anterior tubercle of the atlas b. Lower oblique part is into the anterior tubercles of the transverse processes of 5th and 6th cervical vertebrae	Ventral rami of a nerves C3–C8	<ul> <li>a. Flexes the neck</li> <li>b. Oblique parts flex the neck laterally</li> <li>c. Lower oblique part rotates the neck to the opposite side</li> </ul>
Longus capitis.     It overlaps the longus colli. It is thick above and narrow below	Anterior tubercles of transverse processes of cervical 3–6 vertebrae	Inferior surface of basilar part of occipital bone	Ventral rami of nerves C1–C3	Flexes the head
3. Rectus capitis anterior. This is a very short and flat muscle. It lies deep to the longus capitis	Anterior surface of lateral mass of atlas in front of the occipital condyle	Basilar part of the occipital bone	Ventral ramus of nerve C1	Flexes the head
4. Rectus capitis lateralis. This is a short, flat muscle	Upper surface of transverse process of atlas	Inferior surface of jugular process of the occipital bone	Ventral rami of nerves C1, C2	Flexes the head laterally

# **Boundaries**

*Medial:* Lower oblique part of longus colli

Lateral: Scalenus anterior

Apex: Transverse process of cervical C6 vertebra

Base: 1st part of subclavian artery

Posterior wall: Transverse process of C7, Ventral ramus of C8 nerve, neck of 1st rib and cupola of pleurae

Contents: 1st part of vertebral artery, cervical part

Contents: 1st part of vertebral artery, cervical part of sympathetic trunk (Fig. 9.3).



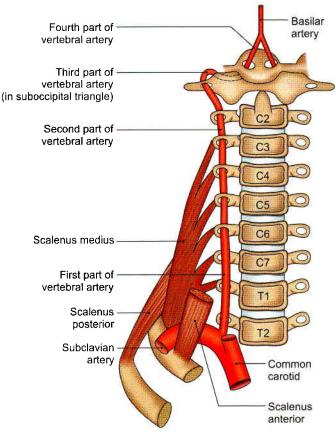

Fig. 9.2: Scheme showing parts of the vertebral artery, as seen from the front

# Relations

#### Anterior

- 1 Carotid sheath with common carotid artery
- 2 Vertebral vein
- 3 Inferior thyroid artery
- 4 Thoracic duct on left side (Fig. 9.3).

#### Posterior

- 1 Transverse process of 7th cervical vertebra (Fig. 9.2)
- 2 Stellate ganglion
- 3 Ventral rami of nerves C7, C8.

## **Second Part**

The second part runs through the foramina transversaria of the upper six cervical vertebrae. Its course is vertical up to the axis vertebra. It then runs upwards and laterally to reach the foramen transversarium of the atlas vertebra.

#### Relations

- 1 The ventral rami of second to sixth cervical nerves lie posterior to the vertebral artery.
- 2 The artery is accompanied by a venous plexus and a large branch from the stellate ganglion (see Fig. 8.25).

#### **Third Part**

Third part lies in the suboccipital triangle. Emerging from the foramen transversarium of the atlas, the artery

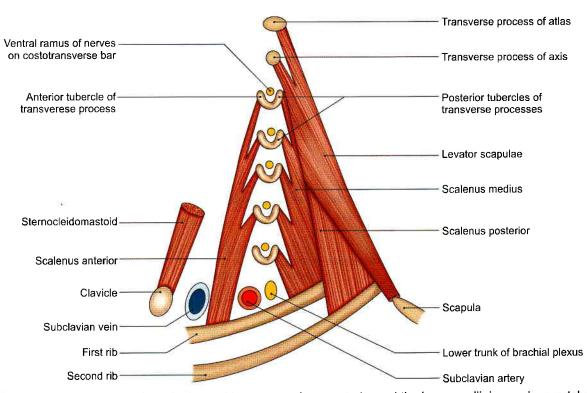

Fig. 9.3: Structures present in the triangular interval between scalenus anterior and the longus colli, i.e. scalenovertebral triangle



winds medially around the posterior aspect of the lateral mass of the atlas. It runs medially lying on the posterior arch of this bone, and enters the vertebral canal by passing deep to the lower arched margin of the posterior atlanto-occipital membrane.

#### Relations

Anterior: Lateral mass of atlas.

Posterior: Semispinalis capitis.

Lateral: Rectus capitis lateralis.

*Medial:* Ventral ramus of the first cervical nerve.

# Inferior:

- 1 Dorsal ramus of the first cervical nerve (see Fig. 10.6)
- **2** The posterior arch of the atlas (*see* Fig. 10.6).

#### Fourth Part

- 1 The fourth part extends from the posterior atlantooccipital membrane to the lower border of the pons.
- 2 In the vertebral canal, it pierces the dura and the arachnoid, and ascends in front of the roots of the hypoglossal nerve. As it ascends, it gradually inclines medially to reach the front of the medulla. At the lower border of the pons, it unites with its fellow of the opposite side to form the basilar artery (Fig. 9.2).

# **BRANCHES OF VERTEBRAL ARTERY**

First part has no branches.

#### **Cervical Branches**

- 1 Spinal branches from the *second part* enter the vertebral canal through the intervertebral foramina, and supply the spinal cord, the meninges and the vertebrae.
- 2 Muscular branches arise from the *third part* and supply the suboccipital muscles.

# **Cranial Branches**

These arise from the *fourth part*. They are:

- 1 Meningeal branches
- **2** The posterior spinal
- 3 The *anterior spinal* artery
- **4** The posterior inferior cerebellar artery
- 5 *Medullary* arteries

These are described in Chapter 31

# **DEVELOPMENT OF VERTEBRAL ARTERY**

Different parts of vertebral artery develop in the following ways.

*First part:* From a branch of dorsal division of 7th cervical intersegmental artery.

Second part: From postcostal anastomosis.

Third part: From spinal branch of the first cervical intersegmental artery.

Fourth part: From preneural branch of first cervical intersegmental artery.

# SCALENE MUSCLES

#### DISSECTION

Clean and define the cervical parts of the trachea and oesophagus.

Scalenus anterior has been seen in relation to subclavian artery. Identify scalenus medius as one of the muscle forming floor of posterior triangle of neck. Scalenus posterior lies deep to the medius.

Identify the relations of the cervical pleura.

#### **Features**

There are usually three scalene muscles, the scalenus anterior, the scalenus medius and the scalenus posterior. The scalenus medius is the largest, and the scalenus posterior the smallest, of three. These muscles extend from the transverse processes of cervical vertebrae to the first two ribs. They can, therefore, either elevate these ribs or bend the cervical part of the vertebral column laterally (Fig. 9.4).

These muscles are described in Table 9.2.

# **Additional Features of the Scalene Muscles**

- 1 Sometimes a fourth, rudimentary scalene muscle, the *scalenus minimus* is present. It arises from the anterior border of the transverse process of vertebra C7 and is inserted into the inner border of the first rib behind the groove for the subclavian artery and into the dome of the cervical pleura. The *suprapleural membrane* is regarded as the expansion this muscle. Contraction of the scalenus minimus pulls the dome of the cervical pleura.
- 2 Relations of scalenus anterior. The scalenus anterior is a key muscle of the lower part of the neck because of its intimate relations to many important structures in this region. It is a useful surgical landmark.

# Anterior:

- a. Phrenic nerve covered by prevertebral fascia.
- b. Lateral part of carotid sheath containing the internal jugular vein.
- c. Sternocleidomastoid (Fig. 9.5).
- d. Clavicle.

# Posterior:

- a. Brachial plexus.
- b. Subclavian artery.
- c. Scalenus medius.
- d. Cervical pleura covered by the suprapleural membrane (Fig. 9.6).



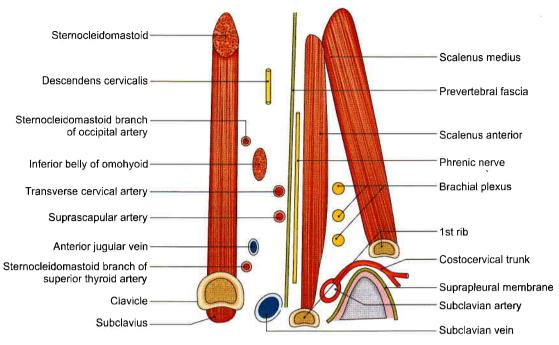

Fig. 9.4: Lateral view of the scalene muscles with a few related structures

Table 9.2: The scalene muscles						
Muscle	Origin from	Insertion into	Nerve supply	Actions		
1. Scalenus anterior (Fig. 9.4)	Anterior tubercles of transverse processes of cervical vertebrae, 3, 4, 5 and 6	Scalene tubercle and adjoining ridge on the superior surface of the first rib (between subclavian artery and vein)	Ventral rami of nerves C4–C6	<ul> <li>a. Anterolateral flexion of cervical spine</li> <li>b. Rotates cervical spine to opposite side</li> <li>c. Elevates the first rib during inspiration</li> <li>d. Stabilises the neck along with other muscles</li> </ul>		
2. Scalenus medius (Fig. 9.5)	<ul> <li>a. Posterior tubercles of transverse processes of cervical vertebrae</li> <li>3, 4, 5, 6, 7</li> <li>b. Transverse process of axis and sometimes also of the atlas vertebra</li> </ul>	Superior surface of the first rib behind the groove for the subclavian artery	Ventral rami of nerves C3–C8	<ul><li>a. Lateral flexion of the cervical spine.</li><li>b. Elevation of first rib</li><li>c. Stabilises neck along with other muscles</li></ul>		
3. Scalenus posterior (Fig. 9.4)	r Posterior tubercles of transverse processes of cervical vertebrae 4, 5, 6	Outer surface of the second rib behind the tubercle for the serratus anterior	Ventral rami of nerves C6–C8	<ul> <li>a. Lateral flexion of cervica spine</li> <li>b. Elevation of the second rib</li> <li>c. Stabilises neck along with other muscles</li> </ul>		

The *medial border* of the muscle is related:

- a. In its lower part to an inverted 'V'-shaped interval, formed by the diverging borders of the scalenus anterior and the longus colli. This interval contains many important structures as follows:
  - i. Vertebral vessels running vertically from the base to the apex of this space.
- ii. Inferior thyroid artery arching medially at the level of the 6th cervical transverse process.
- iii. Sympathetic trunk.
- iv. The first part of the subclavian artery traverses the lower part of the gap.
- v. On the left side, the thoracic duct arches laterally at the level of the seventh cervical transverse process (Fig. 9.5).



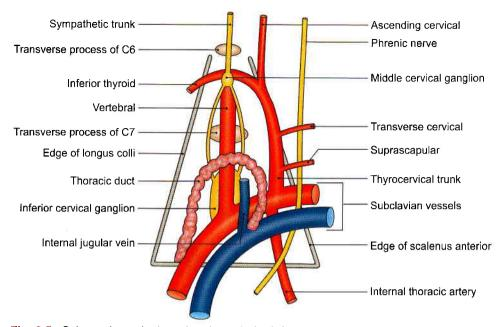

Fig. 9.5: Schematic sagittal section through the left scalenus anterior to show its relations

- vi. The carotid sheath covers all the structures mentioned above.
- vii. The sternocleidomastoid covers the carotid sheath (see Fig. 8.4).
- b. In its upper part, the scalenus anterior is separated from the longus capitis by the ascending cervical artery.

The *lateral border* of the muscle is related to the trunks of the brachial plexus and the subclavian artery which emerges at this border and enter the posterior triangle (Fig. 9.5).

# **CERVICAL PLEURA**

The cervical pleura covers the apex of the lung. It rises into the root of the neck, about 5 cm above the first costal cartilage and 2.5 cm above the medial one-third of the clavicle. The pleural dome is strengthened on its outer surface by the suprapleural membrane so that the root of the neck is not puffed up and down during respiration (*see* Chapter 12, Vol. 1).

## Relations

#### Anterior

- 1 Subclavian artery and its branches
- **2** Scalenus anterior (Fig. 9.6).

#### **Posterior**

Neck of the first rib with the following structures in front of it.

- 1 Sympathetic trunk (see Chapter 13, Volume 1)
- 2 First posterior intercostal vein

- **3** Superior intercostal artery,
- 4 The first thoracic nerve.

#### Lateral

- i. Scalenus medius
- ii. Lower trunk of the brachial plexus.

#### Medial

- 1 Vertebral bodies
- 2 Oesophagus
- 3 Trachea
- 4 Left recurrent laryngeal nerve
- 5 Thoracic duct (on left side)
- **6** Large arteries and veins of the neck.

# CERVICAL PLEXUS

#### **FORMATION**

The cervical plexus is formed by the ventral rami of the upper four cervical nerves (Fig. 9.7). The rami emerge between the anterior and posterior tubercles of the cervical transverse processes, grooving the costotransverse bars. The four roots are connected with one another to form three loops (Fig. 9.8).

#### Position and Relations of the Plexus

The plexus is related:

- 1 *Posteriorly*, to the muscles which arise from the posterior tubercles of the transverse processes, i.e. the levator scapulae and the scalenus medius.
- **2** *Anteriorly,* to the prevertebral fascia, the internal jugular vein and the sternocleidomastoid.



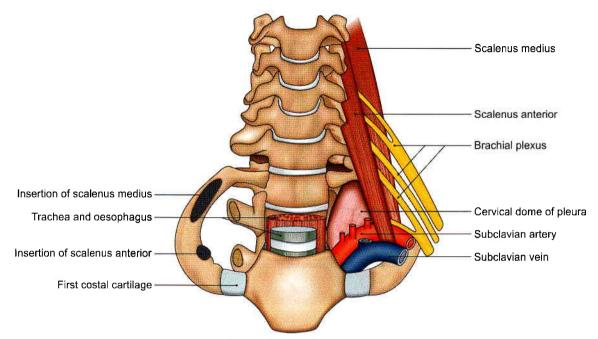

Fig. 9.6: Relations of the cervical pleura

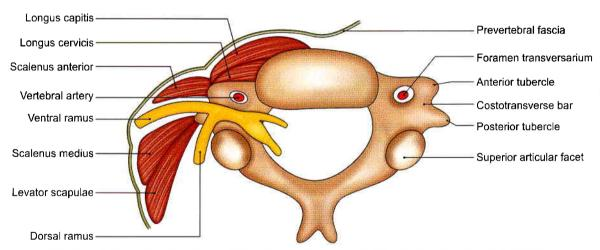

Fig. 9.7: Scheme to show the position of a cervical nerve relative to the muscles of the region

## **Branches**

# Superficial (Cutaneous) Branches

- 1 Lesser occipital (C2)
- 2 Great auricular (C2, C3)
- 3 Transverse (anterior) cutaneous nerve of the neck (C2, C3)
- **4** Supraclavicular (C3, C4) These are described in Chapter 3.

# **Deep Branches**

# Communicating Branches

- 1 Grey rami pass from the superior cervical ganglion to the roots of C1–C4 nerves.
- **2** A branch from C1 joins the hypoglossal nerve and carries fibres for supply of the thyrohyoid and

- geniohyoid muscles (directly) and the superior belly of the omohyoid through the ansa cervicalis.
- 3 A branch from C2 to the sternocleidomastoid and branches from C3 and C4 to the trapezius communicate with the accessory nerve.

#### Muscular Branches

Muscles supplied solely by cervical plexus:

- 1 Rectus capitis anterior from C1.
- 2 Rectus capitis lateralis from C1, C2.
- 3 Longus capitis from C1–C3.
- 4 Lower root of ansa cervicalis (descendens cervicalis) from C2, C3 (to sternohyoid, sternothyroid and inferior belly of omohyoid.

Muscles supplied by cervical plexus along with the brachial plexus or the spinal accessory nerve:



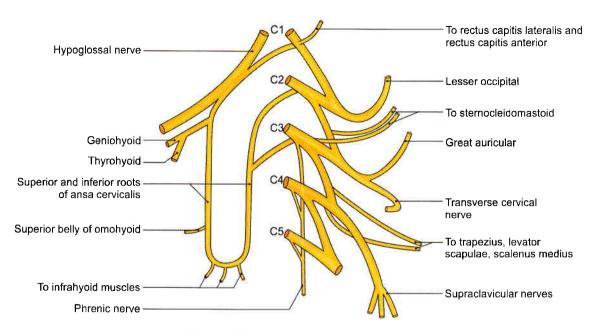

Fig. 9.8: Cervical plexus and its branches

- a. Sternocleidomastoid from C2 along with accessory nerve (Fig. 9.8).
- b. Trapezius from C3, C4 along with accessory nerve.
- c. Levator scapulae from C3, C4 with C5 (dorsal scapular nerve).
- d. Phrenic nerve from C3, C4, C5.
- e. Longus colli from C3-C8.
- f. Scalenus medius from C3-C8.
- g. Scalenus anterior from C4–C6.
- h. Scalenus posterior from C6–C8.

# **PHRENIC NERVE**

This is a mixed nerve carrying motor fibres to the diaphragm and sensory fibres from the diaphragm, pleura, pericardium, and part of the peritoneum.

# Origin

Phrenic nerve arises chiefly from the fourth cervical nerve but receives contributions from third and fifth cervical nerves. The contribution from C5 may come directly from the root or indirectly through the nerve to the subclavius. In the latter case, the contribution is known as the *accessory phrenic nerve*.

#### Course and Relations in the Neck

- 1 The nerve is formed at the lateral border of the scalenus anterior, opposite the middle of the sternocleidomastoid, at the level of the upper border of the thyroid cartilage.
- 2 It runs vertically downwards on the anterior surface of the scalenus anterior (Fig. 9.9). Since the muscle is oblique, the nerve appears to cross it obliquely from its lateral to its medial border. In this part of its

- course, the nerve is related anteriorly to the prevertebral fascia, the inferior belly of the omohyoid, the transverse cervical artery, the suprascapular artery, the internal jugular vein, the sternocleidomastoid, and the thoracic duct on left side (Fig. 9.5).
- 3 After leaving the anterior surface of scalenus anterior, the nerve runs downwards on the cervical pleura behind the commencement of the brachiocephalic vein. Here it crosses the internal thoracic artery (either anteriorly or posteriorly) from lateral to medial side, and enters the thorax behind the first costal cartilage. On the left side, the nerve leaves (crosses) the medial margin of the scalenus anterior at a higher level and crosses in front of the first part of the subclavian artery.

# CLINICAL ANATOMY

The accessory phrenic nerve is commonly a branch from the nerve to the subclavius. It lies lateral to the phrenic nerve and descends behind, or sometimes in front of the subclavian vein. It joins the main nerve usually near the first rib, but occasionally the union may even be below the root of the lung.

# TRACHEA

The trachea is a noncollapsible, wide tube forming the beginning of the lower respiratory passages. It is kept patent because of the presence of C-shaped cartilaginous 'rings' in its wall. The cartilages are deficient posteriorly, this part of the wall being made up of



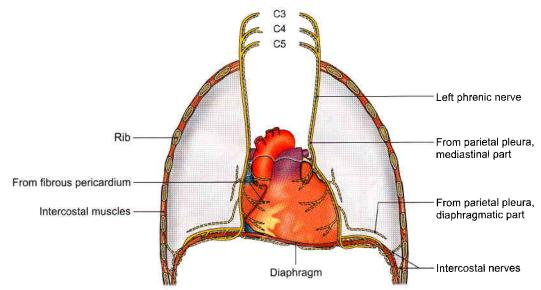

Fig. 9.9: Formation, course and distribution of phrenic nerve

muscle (trachealis) and fibrous tissue. The soft posterior wall allows expansion of the oesophagus during passage of food.

## **DIMENSIONS**

The trachea (Latin *rough air vessel*) is about 10 to 15 cm long. Its upper half lies in the neck and its lower half in the superior mediastinum. The external diameter measures 2 cm in the male and 1.5 cm in the female. The lumen is smaller in the living than in cadavers. It is about 3 mm at 1 year of age, and corresponds to the age in years during childhood, with a maximum of 12 mm at puberty.

# **CERVICAL PART OF TRACHEA**

- 1 The trachea begins at the lower border of the cricoid cartilage opposite the lower border of vertebra C6. It runs downwards and slightly backwards in front of the oesophagus, follows the curvature of the spine, and enters the thorax in the median plane.
- 2 In the neck, the trachea is comparatively superficial and has the following relations.

#### **Anterior**

- 1 Isthmus of the thyroid gland covering the second and third tracheal rings (see Fig. 8.1).
- 2 Inferior thyroid veins below the isthmus (see Fig. 8.8).
- 3 Pretracheal fascia enclosing the thyroid and the inferior thyroid veins.
- 4 Sternohyoid and sternothyroid muscles (see Fig. 8.4).
- 5 Investing layer of the deep cervical fascia and the suprasternal space.
- 6 The skin and superficial fascia.
- 7 In children, the left brachiocephalic vein extends into the neck and, then, lies in front of the trachea.

# **Posterior**

- 1 Oesophagus
- 2 Longus colli
- 3 Recurrent laryngeal nerve in the tracheo-oesophageal groove (see Fig. 8.5).

#### On Each Side

- 1 The corresponding lobe of the thyroid glands.
- 2 The common carotid artery within the carotid sheath (*see* Fig. 8.4).

#### **Vessels and Nerves**

The trachea is supplied by branches from the inferior thyroid arteries. Its veins drain into the left brachiocephalic vein. Lymphatics drain into the pretracheal and paratracheal nodes.

Parasympathetic nerves (from the vagus through the recurrent laryngeal nerve) are sensory and secretomotor to the mucous membrane, and motor to the trachealis muscle. Sympathetic nerves (from the cervical ganglion) are vasomotor.

# CLINICAL ANATOMY

- The trachea may be compressed by pathological enlargements of the thyroid, the thymus, lymph nodes and the aortic arch. This causes dyspnoea, irritative cough, and often a husky voice.
- Tracheostomy is an emergency operation done in cases of laryngeal obstruction (foreign body, diphtheria, carcinoma, etc.). It is commonly done in the retrothyroid region after retracting the isthmus of the thyroid gland.



# **OESOPHAGUS**

The oesophagus is a muscular food passage lying between the trachea and the vertebral column. Normally, its anterior and posterior walls are in contact. The oesophagus expands during the passage of food by pressing into the posterior muscular part of the trachea (see Fig. 8.4).

The oesophagus is a downward continuation of the pharynx and begins at the lower border of the cricoid cartilage, opposite the lower border of the body of vertebra C6. It passes downwards behind the trachea, traverses the superior and posterior mediastina of the thorax, and ends by opening into the cardiac end of the stomach in the abdomen. It is about 25 cm long.

The cervical part of the oesophagus is related:

- a. *Anteriorly*, to the trachea and to the right and left recurrent laryngeal nerves.
- b. *Posteriorly*, to the longus colli muscle and the vertebral column.
- c. *On each side*, to the corresponding (*see* Fig. 3.3) lobe of the thyroid gland; and on the left side, to the thoracic duct.

The cervical part of the oesophagus is supplied by the inferior thyroid arteries. Its veins drain into the left brachiocephalic vein. Its lymphatics pass to the deep cervical lymph nodes. The oesophagus is narrowest at its junction with the pharynx, the junction being the narrowest part of the gastrointestinal tract, except for the vermiform appendix.

For thoracic part of oesophagus study *see* Chapter 20, Volume 1.

# CLINICAL ANATOMY

Oesophagus has four natural constrictions. While passing any instrument, one must be careful at these sites (Fig. 9.10).

# JOINTS OF THE NECK

# Typical Cervical Joints between the Lower Six Cervical Vertebrae

These correspond in structure to typical intervertebral joints already described in Chapter 13, Vol. 1. The only additional point to be noted is that in the cervical region the supraspinous ligaments are replaced by the ligamentum nuchae.

The *ligamentum nuchae* is triangular in shape. Its apex lies at the seventh cervical spine and its base at the external occipital crest. Its anterior border is attached to cervical spines, while the posterior border is free and provides attachment to the investing layer of deep



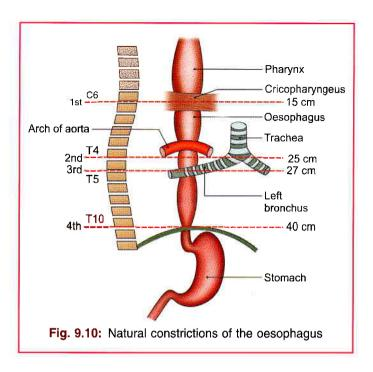

cervical fascia. The ligament gives origin to the splenius, rhomboids and trapezius muscles.

# Joints between the Atlas, the Axis and the Occipital Bone

- 1 The atlanto-occipital and the atlantoaxial joints are designed to permit free movements of the head on the neck (vertebral column).
- 2 The axis vertebra and the occipital bone are connected together by very strong ligaments. Between these two bones, the atlas is held like a washer. The axis of movement between the atlas and skull is transverse, permitting flexion and extension (nodding), whereas the axis of movement between the axis and the atlas is vertical, permitting rotation of the head (Fig. 9.11).

# **Atlanto-occipital Joints**

# Types and Articular Surfaces

These are synovial joints of the ellipsoid variety.

Above: The occipital condyles, which are convex (Fig. 9.12).

*Below:* The superior articular facets of the atlas vertebra. These are concave. The articular surfaces are elongated, and are directed forwards and medially.

# Ligaments

- 1 The *fibrous capsule (capsular ligament)* surrounds the joint. It is thick posterolaterally and thin anteromedially.
- 2 The *anterior atlanto-occipital membrane* extends from the anterior margin of the foramen magnum above,



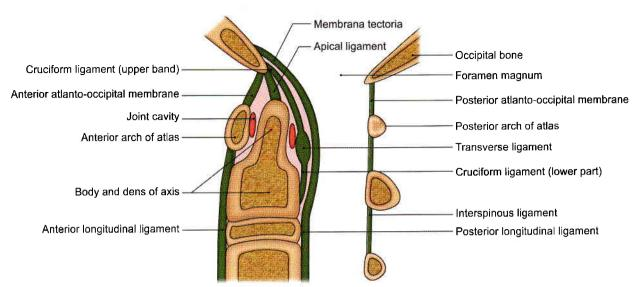

Fig. 9.11: Median section through the foramen magnum and upper two cervical vertebrae showing the ligaments in this region

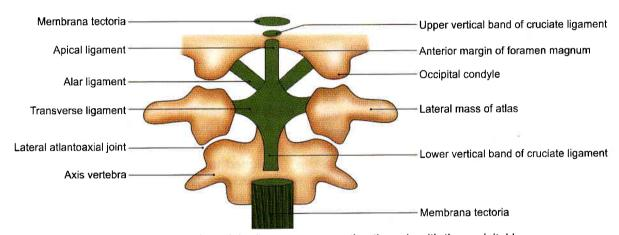

Fig. 9.12: Posterior view of the ligaments connecting the axis with the occipital bone

to the upper border of the anterior arch of the atlas below (Fig. 9.11). Laterally, it is continuous with the anterior part of the capsular ligament, and anteriorly it is strengthened by the cord-like anterior longitudinal ligament.

3 The posterior atlanto-occipital membrane extends from the posterior margin of the foramen magnum above, to the upper border of the posterior arch of the atlas below. Inferolaterally, it has a free margin which arches over the vertebral artery and the first cervical nerve. Laterally, it is continuous with the posterior part of the capsular ligament.

# Arterial and Nerve Supply

The joint is supplied by the vertebral artery and by the first cervical nerve.

#### Movements

Since these are ellipsoid joints, they permit movements around two axes. Flexion and extension (nodding)

occur around a transverse axis. Slight lateral flexion is permitted around an anteroposterior axis.

- 1 *Flexion* is brought about by the longus capitis and the rectus capitis anterior.
- **2** Extension is done by the rectus capitis posterior major and minor, the obliquus capitis superior, the semispinalis capitis, the splenius capitis, and the upper part of the trapezius.
- 3 *Lateral bending* is produced by the rectus capitis, the semispinalis capitis, the splenius capitis, the sternocleidomastoid, and the trapezius (Fig. 9.13).

#### **Atlantoaxial Joints**

# Types and Articular Surfaces

These joints comprise:

1 A pair of lateral atlantoaxial joints between the inferior facets of the atlas and the superior facets of the axis. These are plane joints.



2 A median atlantoaxial joint between the dens (odontoid process) and the anterior arch and between dens and transverse ligament of the atlas. It is a pivot joint. The joint has two separate synovial cavities, anterior and posterior.

# Ligaments

The lateral atlantoaxial joints are supported by:

- a. A capsular ligament all around.
- b. The lateral part of the anterior longitudinal ligament.
- c. The ligamentum flavum.

The median atlantoaxial joint is strengthened by the following:

- a. The anterior smaller part of the joint between the anterior arch of the atlas and the dens is surrounded by a loose capsular ligament.
- b. The posterior larger part of the joint between the dens and transverse ligament (often called a bursa) is often continuous with one of the atlanto-occipital joints. Its main support is the transverse ligament which forms a part of the cruciform ligament of the atlas (Fig. 9.12).

The *transverse ligament* (Fig. 9.12) is attached on each side to the medial surface of the lateral mass of the atlas. In the median plane, its fibres are prolonged upwards to the basiocciput and downwards to the body of the axis, thus forming the *cruciform ligament of the atlas vertebra*. The transverse ligament embraces the narrow neck of the dens, and prevents its dislocation.

#### Movements

Movements at all three joints are rotatory and take place around a vertical axis. The dens forms a pivot around which the atlas rotates (carrying the skull with it). The movement is limited by the alar ligaments (Figs 9.12 and 9.13a to c).

The rotatory movements are brought about by the obliquus capitis inferior, the rectus capitis posterior major and the splenius capitis of one side, acting with the sternocleidomastoid of the opposite side.

# Ligaments Connecting the Axis with the Occipital Bone

These ligaments are the membrana tectoria, the cruciate ligament, the apical ligament of the dens and the alar ligaments. They support both the atlanto-occipital and atlantoaxial joints.

1 The *membrana tectoria* is an upward continuation of the posterior longitudinal ligament. It lies posterior to the transverse ligament. It is attached inferiorly to the posterior surface of the body of the axis and superiorly to the basiocciput (within the foramen magnum) (Fig. 9.11).



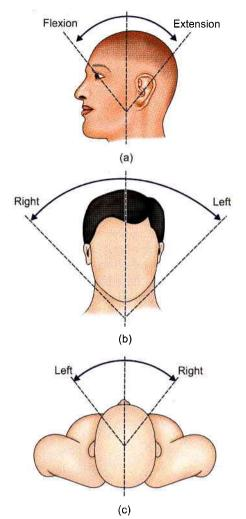

Figs 9.13a to c: Various movements of the neck

- 2 Cruciate ligament (see transverse ligament).
- 3 The *apical ligament of the dens* extends from the apex of the dens close to the anterior margin of the foramen magnum behind the attachment of the cruciate ligament. It is the continuation of the notochord.
- 4 The *alar ligament*, one on each side, extends from the upper part of the lateral surface of the dens to the medial surface of the occipital condyles. These are strong ligaments which limit the rotation and flexion of the head. They are relaxed during extension (Fig. 9.12).

#### **CLINICAL ANATOMY**

• Death in execution by hanging is due to dislocation of the dens following rupture of the transverse ligament of the dens, which then crushes the spinal cord and medulla. However, hanging can also cause fracture through the axis, or separation of the axis from the third cervical vertebra (Fig. 9.14).



- Cervical spondylosis. Injury or degenerative changes of old age may rupture the thin lateral parts of the annulus fibrosus (of the intervertebral disc) resulting in prolapse of the nucleus pulposus. This is known as disc prolapse or spondylosis and may be lateral or median (Fig. 9.15). Although it is commonest in the lumbar region, it may occur in the lower cervical region. This causes shooting pain along the distribution of the cervical nerve pressed. A direct posterior prolapse may compress the spinal cord.
- Cervical vertebrae may be fractured or, dislocated by a fall on the head with acute flexion of the neck. In the cervical region, the vertebrae can dislocate without any fracture of the articular processes due to their horizontal position.
- Pithing of frog takes place when the cruciate ligament of median atlantoaxial joint ruptures, crushing the vital centres in medulla oblongata, resulting in immediate death. This occurs in judicial hanging as well.
- The degenerative changes or spondylitis may occur in the cervical spine, leading to narrowed intervertebral foramen, causing pressure on the spinal nerves (Fig. 9.16).

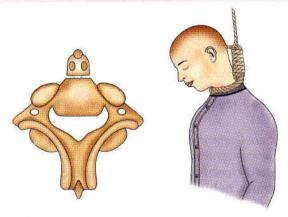

Fig. 9.14: Fracture of the dens during hanging

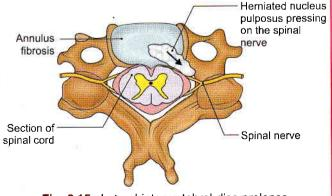

Fig. 9.15: Lateral intervertebral disc prolapse



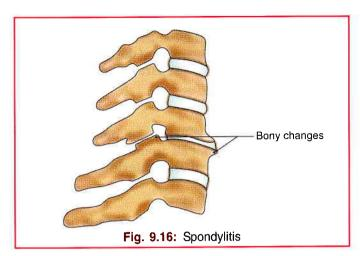

# FACTS TO REMEMBER

- Vertebral artery comprises 4 parts
  - a. First part in neck
  - b. Second part in forearm transversaria of C6 to C1 vertebrae
  - c. Third part on the posterior arch of atlas.
  - d. Fourth part through foramen magnum in the cranial cavity
- Apical ligament is a remnant of notochord
- Median atlantoaxial joint is a pivot type of joint, permitting movement of 'No'
- Atlanto-occipital joint is an ellipsoid joint permitting movement of 'Yes'
- Transverse ligament of atlas is part of the cruciate ligament. It keeps the dens of axis in position.

# CLINICOANATOMICAL PROBLEMS

#### Case 1

A person is to be hanged till death for his most unusual and rare crime

- What anatomical changes occur during this procedure?
- Name the ligaments of median atlantoaxial joint.

Ans: Death in execution by hanging is due to dislocation of the dens of the axis vertebra following rupture of the transverse ligament of the dens. Dens all of a sudden is pushed backwards with great force, crushing the lowest part of medulla oblongata which houses the vasomotor centres

The ligaments of atlantoaxial joint are:

- Transverse ligament of dens
- Upper part of vertical band
- Lower part of vertical band

These three parts form cruciform ligament of the atlas vertebra



There are two joint cavities. The anterior one between the posterior surface of anterior arch of atlas and dens It is surrounded by loose capsular ligament.

The posterior, larger one is between the dens and the transverse ligament of the dens.

#### Case 2

A man aged 55 years complained of dysphagia in eating solid and even soft food and liquids. There was a large lymph node felt at the anterior border of sternocleidomastoid muscle. The diagnosis on biopsy was cancer of cervical part of oesophagus.

How was the large lymph node formed?

- Why did the patient have dysphagia?
- Where can the cancer spread around oesophagus?

Ans: The pain during eating or drinking is due to cancer of the oesophagus. The cancer obliterates increasing part of the lumen, giving rise to pain. The lymphatic drainage of cervical part of oesophagus goes to inferior group of deep cervical lymph nodes. These had metastasized to the lymph node at the anterior border of sternocleidomastoid muscle. Since trachea lies just anterior to oesophagus, the cancer can spread to trachea or any of the principal bronchi. It may even of cause narrowing of trachea or bronchi.

#### MULTIPLE CHOICE QUESTIONS

- 1. How many synovial cavities are there in median atlantoaxial joint?
  - a. One
- b. Three
- c. Two
- d. Four
- **2.** Which of the following ligament is the upward continuation of membrana tectoria?
  - a. Posterior longitudinal
  - b. Ligamentum nuchae
  - c. Ligamentum flava
  - d. Anterior longitudinal
- 3. Which ligament mentioned below is chiefly elastic?
  - a. Anterior longitudinal
  - b. Ligamenta flava

- c. Ligamentum nuchae
- d. Posterior longitudinal
- 4. Where is the intervertebral disc absent?
  - a. Between first and second cervical vertebrae
  - b. Between thoracic twelve and first lumbar vertebrae
  - c. Between thoracic one and cervical seven vertebrae
  - d. Between lumbar five and first sacral vertebrae
- **5.** Which of the following joints do not have a fibrocartilaginous intra-articular disc?
  - a. Temporomandibular
  - b. Shoulder
  - c. Sternoclavicular
  - d. Inferior radioulnar

#### **ANSWERS**

1. c 2. a

3. b

4. a

5. b



# **Back of the Neck**

I bend, but do not break

#### INTRODUCTION

The vertebral column at back provides a median axis for the body. There are big muscles from the sacrum to the skull in different strata which keep the spine straight. The only triangle in the upper most part of back is the suboccipital triangle containing the third part of the vertebral artery, which enters the skull to supply the brain. If it gets pressed, many symptoms appear.

# THE MUSCLES

#### DISSECTION

Extend the incision from external occipital protuberance (i), to the spine of the seventh cervical vertebra. Give a horizontal incision from spine of 7th cervical vertebra or vertebra prominens (iv), till the acromion (v). This will expose the upper part and apex of posterior triangle of neck. Look for the occipital artery at its apex.

Extend the incision from vertebra prominens to spine of lumbar 5 vertebra. Reflect the skin laterally along an oblique line from spine of T12 (ii), till the deltoid tuberosity (iii) (Fig. 10.1).

Close to the median plane in the superficial fascia are seen the greater occipital nerve and occipital artery.

Cut through trapezius muscle vertically at a distance of 2 cm from the median plane. Reflect it laterally and identify the accessory nerve, superficial branch of transverse cervical artery and ventral rami of 3rd and 4th cervical nerves.

Latissimus dorsi has already been exposed by the students dissecting the upper limb. Otherwise extend the incision from T12 spine till L5 spine. Reflect the skin till lateral side of the trunk and define the margins of broad thin latissimus dorsi. This muscle and trapezius form the first layer of muscles.

The second layer comprises splenius muscle, levator scapulae, rhomboid major, rhomboid minor, serratus

posterior superior and serratus posterior inferior muscles. The splenius is the highest of these muscles.

Levator scapulae forms part of the muscular floor of the posterior triangle. It is positioned between scalenus medius below and splenius capitis above. Follow its nerve and blood supply from dorsal scapular nerve and deep branch of transverse cervical artery, respectively.

Spinal root of accessory nerve and proprioceptive fibres from C3 and C4 to trapezius muscle lie on the levator scapulae.

Rhomboid minor and major lie on same plane as levator scapulae. Both are supplied by dorsal scapular nerve (C5).

Deep to the two rhomboid muscles is thin aponeurotic serratus posterior superior muscle from spines of C7 and T1–T2 vertebrae to be inserted into 2–5th ribs. Serratus posterior inferior muscle arises from T11–T12 spines and thoracolumbar fascia and is inserted into 9th–12th ribs.

The third layer is composed of erector spinae or sacrospinalis with its three subdivisions and semispinalis with its three divisions (Figs 10.2a to c).

Erector spinae arises from the dorsal surface of sacrum and ascends up the lumbar region. There it divides into three subdivisions, the medial one is spinalis, inserted into the spines, the intermediate one is longissimus inserted into the transverse processes and the lateral one is iliocostalis, inserted into the ribs. Each of these divisions is made of short parts, fresh slips arising from the area where the lower slips are inserted (Fig. 10.3).

Deep to erector spinae is the semispinalis again made up of three parts: semispinalis thoracis, semispinalis cervicis and semispinalis capitis.

Both these muscles are innervated by the dorsal rami of cervical, thoracic, lumbar and sacral nerves.

Muscles of fourth layer are the multifidus, rotatores, interspinales, intertransversii and suboccipital muscles (Fig. 10.4).

# mebooksfree.com



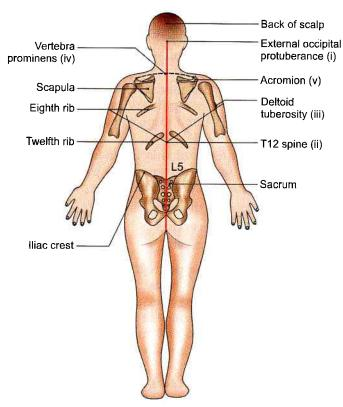

Fig. 10.1: Lines of dissection

# **Nerve Supply of Skin**

The skin of the nape or back of the neck, and of the back of the scalp (Fig. 10.1) is supplied by medial branches of the dorsal rami of C2 the greater occipital nerve; C3 the third occipital nerve and C4. Each posterior primary ramus divides into a medial and a lateral branch, both of which supply the intrinsic muscles of the back. The medial branch in this region supplies the skin as well. The dorsal ramus of C1 does not divide into medial and lateral branches, and is distributed only to the muscles bounding the suboccipital triangle.

The *ligamentum nuchae* is a triangular fibrous sheet that separates muscles of the two sides of the neck. It is better developed and is more elastic in quadrupeds in whom it has to support a heavy head.

#### MUSCLES OF THE BACK

The *muscles* of the entire back can be grouped into the following four layers from superficial to the deeper plane.

- 1 Trapezius and latissimus dorsi (see Chapter 5 in Volume 1).
- 2 Levator scapulae, rhomboids (two), serratus posterior superior have been studied in Chapter 5, Volume 1. Serratus posterior inferior is mentioned in Chapter 24, Volume 2. Splenius is described briefly here.

Splenius muscles are two in number. These are splenius cervicis and splenius capitis. These cover the deeper muscles like a bandage (Figs 10.2a and b).

Origin: From lower half of ligamentum nuchae and spines of upper 6 thoracic vertebrae. These curve in a half spiral fashion and separate into splenius cervicis and splenius capitis.

Splenius cervicis gets inserted into the posterior tubercles of transverse processes of C1–C4 vertebrae.



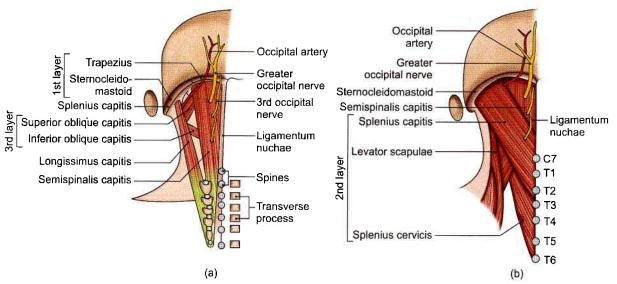

Figs 10.2a and b: Three layers of muscles covering the suboccipital triangle: (a) First and third layers, and (b) second layer of muscles



Splenius capitis forms the floor of the posterior triangle and gets inserted into the mastoid process beneath the sternocleidomastoid muscle (Fig. 10.5). It is supplied by dorsal rami of C1–C6 nerves.

**3** a. Erector spinae or sacrospinalis is the true muscle of the back, supplied by posterior rami of the spinal nerves. It extends from the sacrum to the skull (Fig. 10.3).

Origin from the back of sacrum between median and lateral sacral crests, from the dorsal segment of iliac crest and related ligaments. Soon it splits into three columns: Iliocostalis, longissimus, and spinalis:

i. *Iliocostalis* is the lateral column and comprises iliocostalis lumborum, Iliocostalis thoracis and iliocostalis cervicis.

These are short slips and are inserted into angles of the ribs and posterior tubercles of cervical transverse process. Origin of the higher slips is medial to the insertion of the lower slips.

ii. *Longissimus* is the middle column and is composed of:

Longissimus thoracis—inserted into transverse processes of thoracic vertebrae.

Longissimus cervicis—inserted into transverse process of C2–C6 vertebrae.

Longissimus capitis—inserted into mastoid process (Fig. 10.3).

- iii. *Spinalis* is the medial column, extending between lumbar and cervical spines. Its parts are: spinalis lumborum, spinalis thoracis, and spinalis cervicis.
- b. The other muscle of this layer is semispinalis extending between transverse processes and spines of the vertebrae. It has three parts:
  - i. Semispinalis thoracis (Fig. 10.4).
  - ii. Semispinalis cervicis
  - iii. Semispinalis capitis

It only lies in the upper half of vertebral column. Semispinalis capitis is its biggest component. It arises from transverse processes of C3–T4 vertebrae, passes up next to the median plane, and gets inserted into the medial area between superior and inferior nuchal lines of the occipital bone.

4 Multifidus, rotatores, interspinales, intertransversii and suboccipital muscles. Multifidus is one of the oblique deep muscles. It arises from mammillary

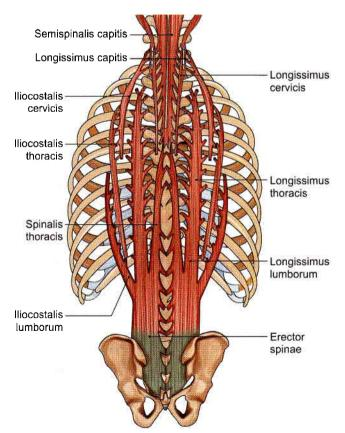

Fig. 10.3: The erector spinae/sacrospinalis muscle with its three columns



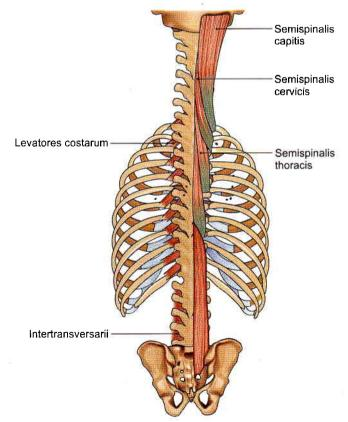

**Fig. 10.4:** Splenius cervicis and capitis; three parts of semispinalis—the multifidus, levator costarum and intertransversalis muscles



process of lumbar vertebrae to be inserted into 2–3 higher spinous processes. Rotatores are the deepest group. These pass from root of transverse process to the root of the spinous process. These are well developed in thoracic region. Interspinales lie between the adjacent spines of the vertebrae. These are better developed in cervical and lumbar regions. Intertransversii connect the transverse processes of the adjacent vertebrae. Suboccipital muscles are described below in the suboccipital triangle (Fig. 10.4).

# SUBOCCIPITAL TRIANGLE

#### DISSECTION

It is deep triangle in the area between the occiput and the spine of second cervical, the axis vertebra. The deepest muscles are the muscles of suboccipital triangle.

Cut the attachments of trapezius from superior nuchal line and reflect it towards the spine of scapula. Cut the splenius capitis from its attachment on the mastoid process and reflect it downwards. Clean the superficial fascia over the semispinalis capitis medially and longissimus capitis laterally. Reflect longissimus capitis downwards from the mastoid process.

Cut through semispinalis capitis and turn it towards lateral side. Define the boundaries and contents of the suboccipital triangle.

#### Muscle Layers in Neck

In the *suboccipital region* between the occiput and the spine of the axis vertebra, the four muscular layers are represented by:

- Trapezius.
- Splenius capitis.
- Semispinalis capitis and longissimus capitis.
- The four suboccipital muscles.

The arteries found in the back of the neck are:

- a. Occipital,
- b. Deep cervical,
- c. Third part of the vertebral artery and
- d. Minute twigs from the second part of the vertebral artery.

The *suboccipital venous plexus* is known for its extensive layout and complex connections.

The suboccipital triangle is a muscular space situated deep in the suboccipital region.

#### **Exposure of Suboccipital Triangle**

In order to expose the triangle, the following layers are reflected (Fig. 10.5).

- 1 The *skin* is very thick.
- 2 The *superficial fascia* is fibrous and dense. It contains:

- a. The greater and third occipital nerves.
- b. The terminal part of the occipital artery, with accompanying veins.
- **3** The fibres of the *trapezius* run downwards and laterally over the triangle. The sternocleidomastoid overlaps the region laterally.
- 4 The *splenius capitis* runs upwards and laterally for insertion into the mastoid process deep to the sternocleidomastoid.
- 5 The *semispinalis capitis* runs vertically upwards for insertion into the medial part of the area between the superior and inferior nuchal lines. In the same plane laterally there lies the *longissimus capitis* which is inserted into the mastoid process deep to the splenius.

Reflection of the semispinalis capitis exposes the *suboccipital triangle*.

#### **Boundaries**

# Superomedially

Rectus capitis posterior major muscle supplemented by the rectus capitis posterior minor (Fig. 10.5).

# Superolaterally

Superior oblique capitis muscle.

#### Inferiorly

Inferior oblique capitis muscle.

#### Roof

#### Medially

Dense fibrous tissue covered by the *semispinalis capitis*.

#### Laterally

Longissimus capitis and occasionally the splenius capitis.

#### Floor

- 1 Posterior arch of atlas.
- **2** Posterior atlanto-occipital membrane.

#### Contents

- **1** Third part of vertebral artery (Fig. 10.6).
- **2** Dorsal ramus of nerve C1—suboccipital nerve.
- **3** Suboccipital plexus of veins.

#### **Suboccipital Muscles**

The suboccipital muscles are described in Table 10.1.

#### Dorsal Ramus of First Cervical Nerve

It emerges between the posterior arch of the atlas and the vertebral artery, and soon breaks up into branches which supply the four suboccipital muscles and the



Table 10.1: The suboccipital muscles					
Muscle	Origin	Insertion	Nerve supply	Actions	
Rectus capitis posterior major (Fig. 10.5)	Spine of axis	Lateral part of the area below the inferior nuchal line	Suboccipital nerve or dorsal ramus Cl	<ol> <li>Mainly postural</li> <li>Acting alone it turns the chin to the same side</li> <li>Acting together the two muscles extend the head</li> </ol>	
2. Rectus capitis posterior minor (Fig. 10.5)	Posterior tubercle of atlas	Medial part of the area below the inferior nuchal line	59	<ol> <li>Mainly postural</li> <li>Extends the head</li> </ol>	
Obliquus capitis superior (superior oblique)	Transverse process of atlas	Lateral area between the nuchal lines	n	<ol> <li>Mainly postural</li> <li>Extends the head</li> <li>Flexes the head laterally</li> </ol>	
4. Obliquus capitis inferior (inferior oblique Fig. 10.5)	Spine of axis atlas	Transverse process of	"	<ol> <li>Mainly postural</li> <li>Turns chin to the same side</li> </ol>	

and the semispinalis capitis muscles at the apex of the posterior triangle. Finally, it pierces the trapezius 2.5 cm from the midline and comes to lie along the greater occipital nerve. In the superficial fascia of the scalp, it has a tortuous course.

Its branches in this region are:

- a. Mastoid,
- b. Meningeal, and
- c. Muscular.

One of the muscular branches is large, it is called the *descending branch* and has superficial and deep branches. The superficial branch anastomoses with the superficial branch of the transverse cervical artery; while the deep branch descends between the semispinalis capitis and cervicis, and anastomoses with the vertebral and deep cervical arteries. It also gives two branches to sternocleidomastoid muscle.

#### Deep Cervical Artery

It is a branch of the costocervical trunk of the subclavian artery. It passes into the back of the neck just above the neck of the first rib. It ascends deep to the *semispinalis capitis* and anastomoses with the descending branch of the occipital artery.

#### Suboccipital Plexus of Veins

It lies in and around the suboccipital triangle, and drains the:

- 1 Muscular veins
- 2 Occipital veins
- 3 Internal vertebral venous plexus
- 4 Condylar emissary vein. It itself drains into the deep cervical and vertebral plexus of veins.

#### CLINICAL ANATOMY

- Neck rigidity, seen in cases with meningitis, is due to spasm of the extensor muscles. This is caused by irritation of the nerve roots during their passage through the subarachnoid space which is infected. Passive flexion of neck and straight leg raising test cause pain as the nerves are stretched (Figs 10.7a and b).
- Cisternal puncture is done when lumbar puncture fails. The patient either sits up or lies down in the left lateral position. A needle is introduced in the midline above the spine of axis in forward and upward direction parallel to an imaginary line extending from external acoustic meatus to nasion. It passes through the posterior atlanto-occipital membrane between the posterior arch of atlas and the posterior margin of foramen magnum. The needle enters the cerebellomedullary cistern and small amount of CSF is withdrawn.
- Neurosurgeons approach the posterior cranial fossa through this region.

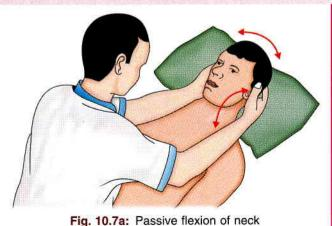

Fig. 10.7a: Passive flexion of neck





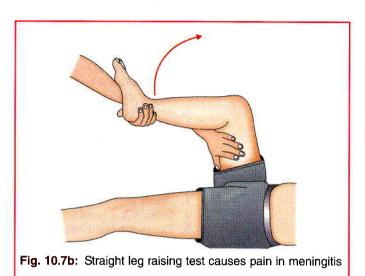

# FACTS TO REMEMBER

Muscles of the back are disposed in four layers:

- Muscles of 1st and 2nd layer are supplied by nerves of upper limb except trapezius, splenius capitis and splenius cervicis.
- Muscles of 3rd and 4th layers are true muscles of the back, supplied by dorsal primary rami

- Artery lying on posterior arch of atlas is the third part of vertebral artery
- Greater occipital nerve is the thickest cutaneous nerve of the body.

#### CLINICOANATOMICAL PROBLEM

A child aged 8 years has been having high grade fever with bad throat. On 4th day he could not move his neck during drinking water or milk as there was severe pain in the neck.

- Why is there pain even in drinking water?
- How has it become such a serious condition?

Ans: Due to bad throat, the infection from pharynx reached middle ear via pharyngotympanic tube, from where it infected the meninges of the brain. This is a serious condition and is called meningitis. The child shows neck rigidity. It is due to spasm of the extensor muscles and is caused by irritation of nerve roots during their passage through subarachnoid space, which is infected.

Passive flexion of neck and straight leg raising test result in pain as the nerves are stretched (Figs 10.7a and b).

#### MULTIPLE CHOICE QUESTIONS

- 1. Which action is not done by trapezius muscles?
  - a. Protraction of scapula
  - b. Shrugging of shoulder
  - c. Retraction of scapula
  - d. Overhead abduction of scapula
- **2.** Sacrospinalis does not form:
  - a. Spinalis
- b. Longissimus
- c. Iliocostalis
- d. Splenius
- 3. Which part of vertebral artery lies in the sub-occipital triangle?
  - a. 1st part
- b. 3rd part
- c. 2nd part
- d. 4th part

- **4.** Dorsal ramus of one of the cervical nerve has no cutaneous branch:
  - a. 1st cervical
- b. 2nd cervical
- c. 3rd cervical
- d. 4th cervical
- 5. Which is the thickest cutaneous nerve of the body?
  - a. Greater occipital
  - b. Lesser occipital
  - c. Great auricular
  - d. Third occipital
- **6.** Which of the following cervical nerves is known as suboccipital nerve?
  - a. 1st

- b. 2nd
- c. 3rd
- d. 4th

# ANSWERS 1. a 2. d 3. b 4. a 5. a 6. a



# **Contents of Vertebral Canal**

Remember that your patient is a human being like yourself. Your knowledge of anatomy may save his or her life —Richard Snell

When the vertebrae are put in a sequence, their vertebral foramina lie one below the other forming a continuous canal which is called the *vertebral canal*. This canal contains the three meninges with their spaces and the spinal cord including the cauda equina. The intervertebral foramina are a pair of foramina between the pedicles of the adjacent vertebrae. Each foramen contains dorsal and ventral roots, trunk and dorsal and ventral primary rami of the spinal nerve, and spinal vessels.

# REMOVAL OF SPINAL CORD

#### DISSECTION

Clean the spines and laminae of the entire vertebral column by removing all the muscles attached to them. Trace the dorsal rami of spinal nerves towards the intervertebral foramina. Saw through the spines and laminae of the vertebrae carefully and detach them so that the spinal medulla/spinal cord encased in the meninges becomes visible.

Clean the external surface of dura mater enveloping the spinal cord by removing fat and epidural plexus of veins. Carefully cut through a small part of the dura mater by a fine median incision. Extend this incision above and below. See the delicate arachnoid mater. Incise it. Push the spinal cord to one side and try to identify the ligamentum denticulatum. Define the attachments of the dorsal and ventral nerve roots on the surface of spinal cord and their union to form the trunk of the spinal nerve. Cut the trunk of all spinal nerves on both the sides. Gently pull the spinal cord with caudaequina out from the vertebral canal.

# **CONTENTS**

The vertebral canal contains the following structures from without inwards (Fig. 11.1).

- **1** Epidural or extradural space.
- **2** Thick dura mater or pachymeninx.
- **3** Subdural capillary space.
- 4 Delicate arachnoid mater.
- **5** Wide subarachnoid space containing cerebrospinal fluid (CSF).
- **6** Firm pia mater. The arachnoid and pia together form the leptomeninges.
- 7 Spinal cord or spinal medulla and the cauda equina. The spinal cord is considered along with the brain in Chapter 23. The other contents are described below.

#### **Epidural Space**

Epidural space lies between the spinal dura mater, and the periosteum with ligaments lining the vertebral canal.

It contains:

- a. Loose areolar tissue.
- b. Semiliquid fat.

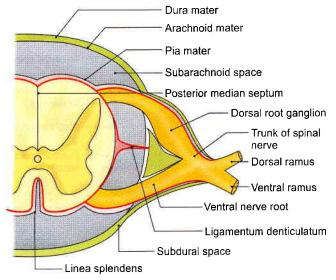

Fig. 11.1: Schematic transverse section showing the spinal meninges

# mebooksfree.com



- Spinal arteries on their way to supply the deeper contents.
- d. The internal vertebral venous plexus.

The *spinal arteries* arise from different sources at different levels; they enter the vertebral canal through the intervertebral foramina, and supply the spinal cord, the spinal nerve roots, the meninges, the periosteum and ligaments.

Venous blood from the spinal cord drains into the epidural or internal vertebral plexus.

# **Spinal Dura Mater**

Spinal dura mater is a thick, tough fibrous membrane which forms a loose sheath around the spinal cord (Fig. 11.2). It is continuous with the meningeal layer of the cerebral dura mater. The spinal dura extends from the foramen magnum to the lower border of the second sacral vertebra; whereas the spinal cord ends at the lower border of first lumbar vertebra. The dura gives tubular prolongations to the dorsal and ventral nerve roots and to the spinal nerves as they pass through the intervertebral foramina.

#### **Subdural Space**

Subdural space is a capillary or potential space between the dura and the arachnoid, containing a thin film of serous fluid. This space permits movements of the dura over the arachnoid. The space is continued for a short distance on to the spinal nerves, and is in free communication with the lymph spaces of the nerves.

#### **Arachnoid Mater**

Arachnoid mater is a thin, delicate and transparent membrane that loosely invests the entire central nervous system (Fig. 11.2). Inferiorly, it extends, like

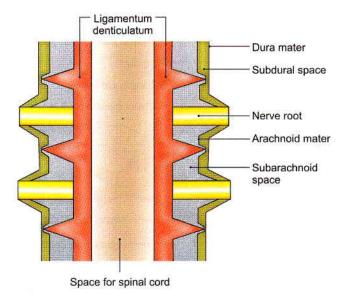

Fig. 11.2: Ligamentum denticulatum and its relationship to the dura mater and to the arachnoid mater

the dura, up to the lower border of the second sacral vertebra. It is adherent to the dura only where some structures pierce the membrane, and where the ligamentum denticulata are attached to the dura mater.

# Subarachnoid Space

Subarachnoid space is a wide space between the pia and the arachnoid, filled with cerebrospinal fluid (CSF). It surrounds the brain and spinal cord like a water cushion. The spinal subarachnoid space is wider than the space around the brain. It is widest below the lower end of the spinal cord where it encloses the cauda equina. *Lumbar puncture* is usually done in the lower widest part of the space, between third and fourth lumbar vertebrae.

# **Spinal Pia Mater**

Spinal pia mater is thicker, firmer, and less vascular than the cerebral pia, but both are made up of two layers:

- a. An outer epi-pia containing larger vessels.
- b. An inner *pia-glia or pia-intima* which is in contact with nervous tissue.

Between the two layers, there are many small blood vessels and also cleft like spaces which communicate with the subarachnoid space. The pia mater closely invests the spinal cord, and is continued below the spinal cord as the *filum terminale*.

Posteriorly, the pia is adherent to the posterior median septum of the spinal cord, and is also connected to the arachnoid by a fenestrated *subarachnoid septum*.

Anteriorly, the pia is folded into the anterior median fissure of the spinal cord. It thickens at the mouth of the fissure to form a median, longitudinal glistening band, called the *linea splendens* (Fig. 11.1).

On each side between the ventral and dorsal nerve roots, the pia forms a narrow vertical ridge, called the *ligamentum denticulatum*. This is so called because it gives off a series of triangular tooth-like processes which project from its lateral free border (Fig. 11.3). Each ligament has 21 processes; the first at the level of the foramen magnum, and the last between twelfth thoracic and first lumbar spinal nerves. Each process passes through the arachnoid to the dura between two *adjacent spinal nerves*. The processes suspend the spinal cord in the middle of the subarachnoid space.

The *filum terminale* is a delicate, thread-like structure about 20 cm long. It extends from the apex of the conus medullaris to the dorsum of the first piece of the coccyx. It is composed chiefly of pia mater, although a few nerve fibres rudiments of 2nd and 3rd coccygeal nerves are found adherent to the upper part of its outer surface. The central canal of the spinal cord extends into it for about 5 mm.

The filum terminale is subdivided into a part lying within the dural sheath called the *filum terminale* 



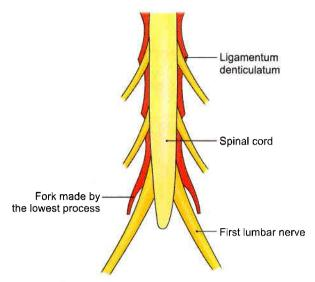

Fig. 11.3: Ligamentum denticulatum

*internum*; and a part lying outside the dural sheath, below the level of the second sacral vertebra called the *filum terminale externum*. The filum terminale internum is 20 cm long, and the externum is 5 cm long.

*Pial sheaths* surround the nerve roots crossing the subarachnoid space, and the vessels entering the substance of the spinal cord.

#### **CLINICAL ANATOMY**

# Leptomeningitis

- Inflammation due to infection of leptomeninges, i.e. pia mater and arachnoid mater is known as meningitis. This is commonly tubercular or pyogenic. It is characterized by fever, marked headache, neck rigidity, often accompanied by delirium and convulsions, and a changed biochemistry of CSF. CSF pressure is raised, its proteins and cell content are increased, and sugars and chloride are selectively diminished.
- Lumbar puncture in adult: Patient is lying on side with maximally flexed spine. A line is taken between highest points of iliac spine at L4 level. Skin locally anaesthetized, and lumbar puncture needle with trocar inserted carefully between L3 and L4 spines. Needle courses through skin fat, supraspinous and interspinous ligaments, ligamentum flava, epidural space, dura, arachnoid, subarachnoid space to release CSF (Fig. 11.4).
- Lumbar puncture in infant, children: During 2nd month of life, spinal cord usually reaches L3 level. Lumbar puncture needle is introduced in flexed spine between L4 and L5.
- *Cisternal puncture:* This procedure is rather difficult and dangerous. Cerebellomedullary cistern is

- approached through posterior atlanto-occipital membrane.
- Lumbar epidural: The epidural space is the space between vertebral canal and dura mater. The epidural space is deeper in the midline. The procedure is same as lumbar puncture, the needle should reach only in the epidural space and not deep to it in the dura mater. Epidural space is utilized for giving anaesthesia or analgesia (Fig. 11.5).
- Caudal epidural: The needle is passed through sacral hiatus, which lies equidistant from the right and left posterior superior iliac spines. The needle passes through posterior sacrococcygeal ligament and enters the sacral canal. Then the hub of needle is lowered so that it passes along sacral canal. This space lies below S2 (Fig. 11.6).

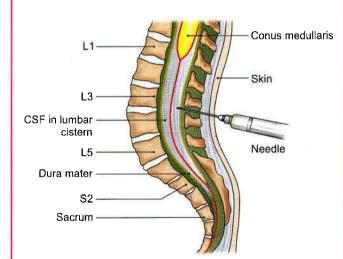

Fig. 11.4: Lumbar puncture in an adult

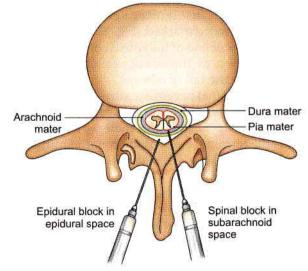

Fig. 11.5: Lumbar epidural anaesthesia and spinal block





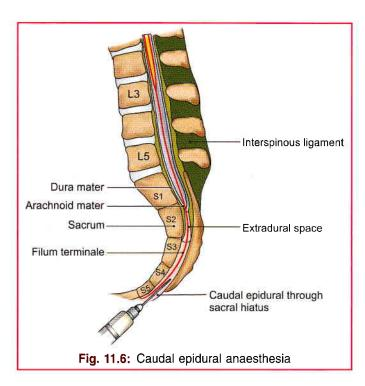

#### SPINAL NERVES

The spinal cord gives rise to thirty-one pairs of *spinal nerves*: eight cervical, twelve thoracic, five lumbar, five sacral, and one coccygeal. Each nerve is attached to the cord by two roots, ventral motor and dorsal sensory. Each dorsal nerve root bears a ganglion. The *ventral and dorsal nerve roots* unite in the intervertebral foramen to form the *nerve trunk* which soon divides into ventral and dorsal *rami* (Fig. 11.7).

The uppermost nerve roots pass horizontally from the spinal cord to reach the intervertebral foramina. Lower down they have to pass with increasing obliquity, as the spinal cord is much shorter than the vertebral column. Below the termination of the spinal cord at the level of first lumbar vertebra, the obliquity becomes much more marked (Fig. 11.3).

Below the lower end of the spinal cord, the roots form a bundle known as the *cauda equina* because of its resemblance to the tail of a horse.

The roots of spinal nerves are surrounded by sheaths derived from the meninges. The *pial and arachnoid sheaths* extend up to the dura mater. The *dural sheath* encloses the terminal parts of the roots, continues over the nerve trunk, and is lost by merging with the epineurium of the nerve.

An intervertebral foramen contains:

- a. The ends of the nerve roots.
- b. The dorsal root ganglion.
- c. The nerve trunk.
- d. The beginning of the dorsal and ventral rami
- e. A spinal artery.
- f. An intervertebral vein (Fig. 11.1).

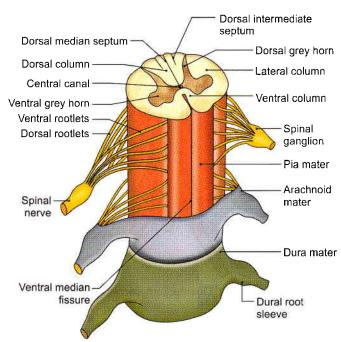

Fig. 11.7: Formation of spinal nerve

#### **CLINICAL ANATOMY**

#### Vertebral canal

- Compression of the spinal cord by a tumour gives rise to paraplegia or quadriplegia, depending on the level of compression.
- Spinal tumours may arise from dura mater—meningioma, glial cells—glioma, nerve roots—neurofibroma, ependyma-ependymoma, and other tissues. Apart from compression of the spinal cord, the tumour causes obstruction of the subarachnoid space so that pressure of CSF is low below the level of lesion (Froin's syndrome). There is yellowish discolouration of CSF below the level of obstruction. CSF reveals high level of protein but the cell content is normal. Queckenstedt's test does not show a sudden rise and a sudden fall of CSF pressure by coughing or by brief pressure over the jugular veins. Spinal block can be confirmed either by myelography CT scan or MRI scan.
- Compression of the cauda equina gives rise to flaccid paraplegia, saddle anaesthesia and sphincter disturbances. This is called the cauda equina syndrome.
- Compression of roots of spinal nerves may be caused by prolapse of an intervertebral disc, by osteophytes (formed in osteoarthritis), by a cervical rib, or by an extramedullary tumour. Such compression results in shooting pain along the distribution of the nerve.



#### **VERTEBRAL SYSTEM OF VEINS**

The vertebral venous plexus assumes importance in cases of:

- 1 Carcinoma of the prostate causing secondaries in the vertebral column and the skull.
- 2 Chronic empyema (collection of pus in the pleural cavity) causing brain abscess by septic emboli.

# Anatomy of the Vertebral Venous Plexus

The vertebral venous system is made up of a valveless, complicated network of veins with a longitudinal pattern. It runs parallel to and anastomoses with the superior and inferior venae cavae. This network has three intercommunicating subdivisions (Fig. 11.8).

- 1 The epidural plexus: Lies in the vertebral canal outside the dura mater. The plexus consists of a postcentral and a prelaminar portion. Each portion is drained by two vessels. The plexus drains the structures in the vertebral canal, and is itself drained at regular intervals by segmental veins—vertebral, posterior intercostal, lumbar and lateral sacral.
- 2 *Plexus within the vertebral bodies:* It drains backwards into the epidural plexus, and anterolaterally into the external vertebral plexus.
- 3 External vertebral venous plexus: It consists of anterior vessels lying in front of the vertebral bodies, and the posterior vessels on the back of the vertebral arches and on adjacent muscles. It is drained by segmental veins.

The suboccipital plexus of veins is a part of the external plexus. It lies in the suboccipital triangle. It receives the occipital veins of the scalp, is connected with the transverse sinus by emissary veins, and drains into the subclavian veins.

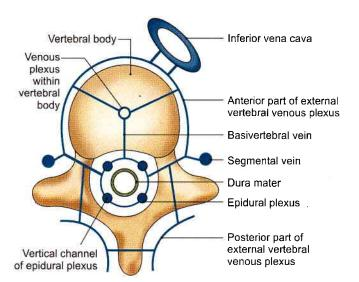

Fig. 11.8: The vertebral system of veins

#### **Communications and Implications**

Valveless vertebral system of veins communicates:

- 1 Above with the intracranial venous sinuses.
- 2 Below with the pelvic veins, the portal vein, and the caval system of veins.

The veins are *valveless* and the blood can flow in them in either direction. An increase in intrathoracic or intraabdominal pressure, brought about by coughing and straining, may cause blood to flow in the plexus away from the heart, either upwards or downwards. Such periodic changes in venous pressure are clinically important because they make possible the spread of tumours or infections. For example, cells from pelvic, abdominal, thoracic and breast tumours may enter the venous system, and may ultimately lodge in the vertebrae, the spinal cord, the skull, or the brain.

The common primary sites of tumours causing secondaries in vertebrae are the breast and the prostate.

#### FACTS TO REMEMBER

- Spinal cord in adult ends at lower border of lumbar one vertebra
- Spinal dura mater and arachnoid mater extend till sacral two vertebra.
- Spinal pia mater comprises an outer epi-pia and an inner pia-intima.
- Ligamentum denticulata of pia mater are two vertical ridges with 21 tooth like processes which suspend the spinal cord in the subarachnoid space. The lowest or 21st process lies between T12 and L1 spinal nerves.
- Through the vertebral venous plexus, secondaries of prostate or breast can reach up to the cranial cavity.

#### CLINICOANATOMICAL PROBLEM

A patient suffering from cancer of prostate gland has developed secondaries in the brain

• What route is taken by cancer cells to reach the brain from the prostate gland, a pelvic organ?

Ans: The veins from prostate drain into prostatic venous plexus which communicates with the pelvic veins. These veins send small tributaries through pelvic sacral foramina into the vertebral canal. The vertebral canal lodges vertebral venous plexus which continues up the whole height of the vertebral canal and drains into segmental veins in abdominal cavity, thoracic cavity, in the neck and in basilar venous plexus. Thus cancer cells "climb" up to reach basilar venous plexus which has connections with cerebral veins. These cells travel through the cerebral veins to settle in brain resulting in secondaries. This plexus is valveless and dangerous.



# **MULTIPLE CHOICE QUESTIONS**

- 1. Where does main part of vertebral venous plexus lie?
  - a. Subdural space
  - b. Epidural space
  - c. Subarachnoid space
  - d. Outside the vertebrae
- **2.** Contents of thoracic part of vertebral canal are following *except*:
  - a. Duramater
  - b. Arachnoid mater

- c. Pia mater
- d. Cauda equina
- 3. Intervertebral foramen contains all except:
  - a. Ends of nerve roots
  - b. Nerve trunk
  - c. Sympathetic ganglion
  - d. Spinal artery
- 4. Subarachnoid space extends till:
  - a. S1 vertebra
- b. S2 vertebra
- c. L1 vertebra
- d. L3 vertebra

# ANSWERS

1 h 2 d 3

4. b

# **Cranial Cavity**

Happiness is when head, heart and hand work in harmony

—Krishna Garg

#### INTRODUCTION

Cranial cavity, the highest placed cavity, contains the brain, meninges, venous sinuses, all cranial nerves, four petrosal nerves, parts of internal carotid artery and a part of the vertebral artery besides the special senses. The anterior branch of middle meningeal artery lies at the pterion and is prone rupture resulting in extradural haemorrhage.

# **CRANIAL CAVITY**

#### DISSECTION

Detach the epicranial aponeurosis if not already done laterally till the inferior temporal line. In the region of the temple, detach the temporalis muscle with its overlying fascia and reflect these downwards over the pinna.

#### Removal of Skull Cap or Calvaria

Draw a horizontal line across the skull 1 cm above the orbital margins and 1 cm above the inion. Saw through the skull. Be careful in the temporal region as skull is rather thin there. Separate the inner table of skull from the fused endosteum and dura mater.

# Removal of the Brain

To remove the brain and its enveloping meninges, the structures leaving or entering the brain through various foramina of the skull have to be carefully detached/incised. Start from the anterior aspect by detaching falx cerebri from the crista galli.

Put 2–3 blocks under the shoulders so that head falls backwards. This will expose the olfactory bulb, which may be lifted from the underlying anterior cranial fossa. Identify optic nerve, internal carotid artery, infundibulum passing towards hypophysis cerebri. Divide all three structures. Cut through the oculomotor and trochlear nerves in relation to free margin of

tentorium cerebelli (Figs 12.1a to c and 12.2). Divide the attachment of tentorium from the petrous temporal bone.

Identify and divide trigeminal, abducent, facial, and vestibulo-cochlear nerves. Then cut glossopharyngeal, vagus, accessory and hypoglossal nerves. All these nerves have to be cut first on one side and then on the other side. Lastly identify the two vertebral arteries entering the skull through foramen magnum on each side of the spinal medulla. With a sharp knife cut through these structures. Thus the whole brain with the meninges can be gently removed from the skull. Preserve it in 5% formaldehyde.

Cut through the dura mater on the ventral aspect of brain till the inferolateral borders along the superciliary margin. Pull upwards the fold of dura mater present between the adjacent medial surfaces of cerebral hemispheres. This will be possible till the occipital lobe of brain. Pull backwards a similar but much smaller fold between two lobes of cerebellum, i.e. falx cerebelli.

Separating the cerebrum from the cerebellum is a double fold of dura mater called tentorium cerebelli. Pull it out in a horizontal plane by giving incision along the petrous temporal bone.

Learn about the folds of dura mater, i.e. falx cerebri, tentorium cerebelli, falx cerebelli, diaphragma sellae including trigeminal cave from the specimen with the help of base of skull. Make a paper model of these dural folds for recapitulation.

#### **Contents**

The convex upper wall of the cranial cavity is called the *vault*. It is uniform and smooth. The base of the cranial cavity is uneven and presents three cranial fossae (anterior, middle and posterior) lodging the uneven base of the brain (Figs 12.1a to c).

The cranial cavity contains the brain and meninges; the outer dura mater, the middle arachnoid mater, and

# mebooksfree.com



the inner pia mater. The dura mater is the thickest of the three meninges. It encloses the cranial venous sinuses, and has a distinct blood supply and nerve supply. The dura is separated from the arachnoid by a potential subdural space. The arachnoid is separated from the pia by a wider subarachnoid space filled with cerebrospinal fluid (CSF). The arachnoid, pia, subarachnoid space and CSF are dealt with the brain; the dura is described here.

#### **Cerebral Dura Mater**

The dura mater is the outermost, thickest and toughest membrane covering the brain (*dura* = hard) (mater = mother).

There are two layers of dura:

- a. An outer or *endosteal layer* which serves as an internal periosteum or endosteum or endocranium for the skull bones.
- b. An inner or *meningeal layer* which surrounds the brain. The meningeal layer is continuous with the spinal dura mater.

The two layers are fused to each other at all places, except where the cranial venous sinuses are enclosed between them.

# Endosteal Layer or Endocranium

- 1 The endocranium is continuous:
  - a. With the periosteum lining the outside of the skull or perioranium through the sutures and foramina.
  - b. With the periosteal lining of the orbit through the superior orbital fissure.
- 2 It provides sheaths for the cranial nerves, the sheaths fuse with the epineurium outside the skull. Over the optic nerve, the dura forms a sheath which becomes continuous with the sclera.
- 3 Its outer surface is adherent to the inner surface of the cranial bones by a number of fine fibrous and

vascular processes. The adhesion is most marked at the sutures, on the base of the skull and around the foramen magnum.

# Meningeal Layer

At places, the meningeal layer of dura mater is folded on itself to form partitions which divide the cranial cavity into compartments which lodge different parts of the brain (Figs 12.1a to c). The folds are:

- Falx cerebri,
- Tentorium cerebelli,
- Falx cerebelli,
- Diphragma sellae.

#### Falx cerebri

The falx cerebri is a large sickle-shaped fold of dura mater occupying the median longitudinal fissure between the two cerebral hemispheres (Fig. 12.1). It has two ends:

- 1 The *anterior end* is narrow, and is attached to the crista galli.
- **2** The *posterior end* is broad, and is attached along the median plane to the upper surface of the tentorium cerebelli.

The falx cerebri has two margins:

- 1 The *upper margin* is convex and is attached to the lips of the sagittal sulcus.
- **2** The *lower margin* is concave and free.

The falx cerebri has right and left surfaces each of which is related to the medial surface of the corresponding cerebral hemisphere.

Three important venous sinuses are present in relation to this fold. The *superior sagittal sinus* lies along the upper margin; the *inferior sagittal* sinus along the lower margin; and the *straight sinus* along the line of attachment of the falx to the tentorium cerebelli (Figs 12.1a and b).



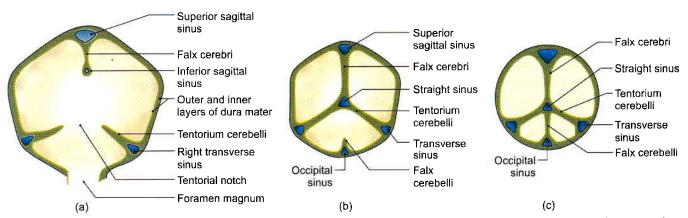

**Figs 12.1a to c:** Coronal sections through the posterior cranial fossa showing folds of dura mater and the venous sinuses enclosed in them: (a) Section through the tentorial notch (anterior part of the fossa), (b) section through the middle part of the fossa, and (c) section through the posterior-most part



#### Tentorium cerebelli

The tentorium cerebelli is a tent-shaped fold of dura mater, forming the roof of the posterior cranial fossa. It separates the cerebellum from the occipital lobes of the cerebrum, and broadly divides the cranial cavity into supratentorial and infratentorial compartments. The infratentorial compartment, in other words, is the posterior cranial fossa containing the hindbrain and the lower part of the midbrain.

The tentorium cerebelli has a free margin and an attached margin (Fig. 12.2). The *anterior free margin* is U-shaped and free. The ends of the 'U' are attached anteriorly to the anterior clinoid processes. This margin bounds the *tentorial notch* which is occupied by the midbrain and the anterior part of the superior vermis. The *outer or attached margin* is convex. Posterolaterally,

it is attached to the lips of the transverse sulci on the occipital bone, and on the posteroinferior angle of the parietal bone. Anterolaterally, it is attached to the superior border of the petrous temporal bone and to the posterior clinoid processes. Along the attached margin, there are the transverse and superior petrosal venous sinuses.

The *trigeminal* or *Meckel's cave* is a recess of dura mater present in relation to the attached margin of the tentorium. It is formed by evagination of the inferior layer of the tentorium over the trigeminal impression on the petrous temporal bone. It contains the trigeminal ganglion (Fig. 12.3).

The free and attached margins of the tentorium cerebelli cross each other near the apex of the petrous temporal bone. Anterior to the point of crossing, there

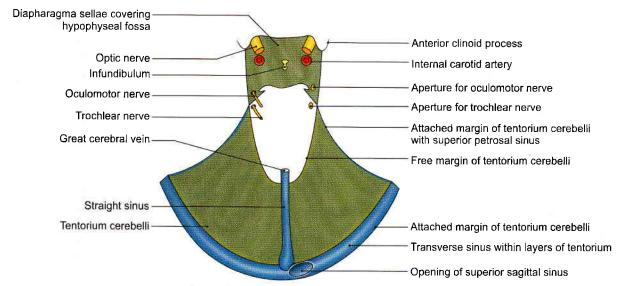

Fig. 12.2: Tentorium cerebelli seen from above

is a triangular area which forms the posterior part of the roof of the cavernous sinus, and is pierced by the third and fourth cranial nerves.

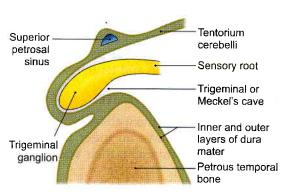

Fig. 12.3: Parasagittal section through the petrous temporal bone and meninges to show the formation of the trigeminal cave

The tentorium cerebelli has two surfaces. The *superior surface* is convex and slopes to either side from the median plane. The falx cerebri is attached to this surface, in the midline; the straight sinus lies along the line of this attachment. The superior surface is related to the occipital lobes of the cerebrum. The *inferior surface* is concave and fits the convex superior surface of the cerebellum. The falx cerebelli is attached to its posterior part (Fig. 12.1c).

#### Falx cerebelli

The falx cerebelli is a small sickle-shaped fold of dura mater projecting forwards into the posterior cerebellar notch (Fig. 12.1c).

The *base* of the sickle is attached to the posterior part of the inferior surface of the tentorium cerebelli in the median plane. The *apex* of the sickle is frequently divided into two parts which are lost on the sides of the foramen magnum.



The *posterior margin* is convex and is attached to the internal occipital crest. It encloses the occipital sinus. The *anterior margin* is concave and free.

# Diaphragma sellae

The diaphragma sellae is a small circular, horizontal fold of dura mater forming the roof of the hypophyseal fossa.

Anteriorly, it is attached to the tuberculum sellae. Posteriorly, it is attached to the dorsum sellae. On each side, it is continuous with the dura mater of the middle cranial fossa (Fig. 12.4).

The diaphragma has a central aperture through which the stalk of the hypophysis cerebri passes.

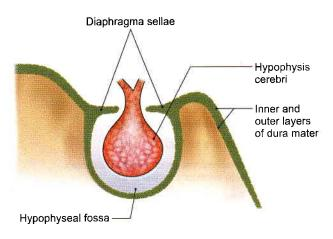

Fig. 12.4: Diaphragma sellae as seen in a sagittal section through the hypophyseal fossa

# **Blood Supply**

The outer layer is richly vascular. The inner meningeal layer is more fibrous and requires little blood supply.

- **1** The vault or supratentorial space is supplied by the middle meningeal artery.
- 2 The anterior cranial fossa and the dural lining is supplied by meningeal branches of the anterior ethmoidal, posterior ethmoidal and ophthalmic arteries.
- 3 The middle cranial fossa is supplied by the middle meningeal, accessory meningeal, and internal carotid arteries; and by meningeal branches of the ascending pharyngeal artery.
- 4 The posterior cranial fossa is supplied by meningeal branches of the vertebral, occipital and ascending pharyngeal arteries.

# **Nerve Supply**

1 The dura of the *vault* has only a few sensory nerves which are derived mostly from the ophthalmic division of the trigeminal nerve.

#### CLINICAL ANATOMY

- Pain sensitive intracranial structures are:
  - a. The large cranial venous sinuses and their tributaries from the surface of the brain.
  - b. Dural arteries.
  - c. The dural floor of the anterior and posterior cranial fossae.
  - d. Arteries at the base of the brain.
- Headache may be caused by:
  - a. Dilatation of intracranial arteries.
  - b. Dilatation of extracranial arteries.
  - c. Traction or distension of intracranial pain sensitive structures.
  - d. Infection and inflammation of intracranial and extracranial structures supplied by the sensory cranial and cervical nerves.
- Extradural and subdural haemorrhages are both common. An extradural haemorrhage can be distinguished from a subdural haemorrhage because of the following differences.
  - a. The extradural haemorrhage is arterial due to injury to middle meningeal artery, whereas subdural haemorrhage is venous in nature.
  - b. Symptoms of cerebral compression are late in extradural haemorrhage.
  - c. In an extradural haemorrhage, paralysis first appears in the face and then spreads to the lower parts of the body. In a subdural haemorrhage, the progress of paralysis is haphazard.
  - d. In an extradural haemorrhage, there is no blood in the CSF; while it is a common feature of subdural haemorrhage.
- 2 The dura of the floor has a rich nerve supply and is quite sensitive to pain.
  - a. The *anterior cranial fossa* is supplied mostly by the anterior ethmoidal nerve and partly by the maxillary nerve.
  - b. The *middle cranial fossa* is supplied by the maxillary nerve in its anterior half, and by branches of the mandibular nerve and from the trigeminal ganglion in its posterior half.
  - c. The *posterior cranial fossa* is supplied chiefly by recurrent branches from first, second and third cervical spinal nerves and partly by meningeal branches of the ninth and tenth cranial nerves.

# **VENOUS SINUSES OF DURA MATER**

These are venous spaces, the walls of which are formed by dura mater. They have an inner lining of endothelium. There is no muscle in their walls. They have no valves.

Venous sinuses receive venous blood from the brain, the meninges, and bones of the skull. Cerebrospinal fluid is poured into some of them.



Cranial venous sinuses communicate with veins outside the skull through *emissary veins*. These communications help to keep the pressure of blood in the sinuses constant (*see* Table 1.1).

There are 23 venous sinuses, of which 8 are paired and 7 are unpaired.

# Paired Venous Sinuses

There is one sinus each on right and left side.

- 1 Cavernous sinus.
- 2 Superior petrosal sinus (Fig. 12.3).
- 3 Inferior petrosal sinus.
- **4** Transverse sinus (Fig. 12.2).
- 5 Sigmoid sinus.
- 6 Sphenoparietal sinus.
- 7 Petrosquamous sinus.
- 8 Middle meningeal sinus/veins.

# Unpaired Venous Sinuses

These are median in position.

- **1** Superior sagittal sinus (Fig. 12.1).
- 2 Inferior sagittal sinus.
- **3** Straight sinus (Fig. 12.2).
- 4 Occipital sinus.
- 5 Anterior intercavernous sinus.
- 6 Posterior intercavernous sinus.
- 7 Basilar plexus of veins.

# **CAVERNOUS SINUS**

#### DISSECTION

Define the cavernous sinuses situated on each side of the body of the sphenoid bone. Cut through it between the anterior and posterior ends and locate its contents. Define its connections with the other venous sinuses and veins.

#### Introduction

Each cavernous sinus is a large venous space situated in the middle cranial fossa, on either side of the body of the sphenoid bone. Its interior is divided into a number of spaces or caverns by trabeculae. The trabeculae are much less conspicuous in the living than in the dead (Fig. 12.5).

The floor and medial wall of the sinus is formed by the endosteal dura mater. The lateral wall, and roof are formed by the meningeal dura mater.

Anteriorly, the sinus extends up to the medial end of the superior orbital fissure and posteriorly, up to the apex of the petrous temporal bone. It is about 2 cm long, and 1 cm wide (see Fig. 1.18).

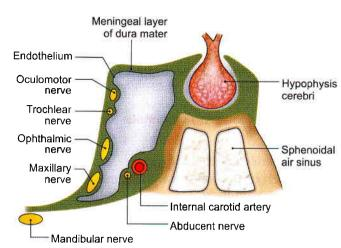

Fig. 12.5: Coronal section through the middle cranial fossa showing the relations of the cavernous sinus

#### **Relations**

Structures outside the sinus:

- 1 *Superiorly:* Optic tract, optic chiasma, olfactory tract, internal carotid artery and anterior perforated substance (*see* Fig. 24.1).
- 2 *Inferiorly:* Foramen lacerum and the junction of the body and greater wing of the sphenoid bone (*see* Fig. 1.18).
- 3 *Medially:* Hypophysis cerebri and sphenoidal air sinus (Fig. 12.5).
- 4 Laterally: Temporal lobe with uncus.
- 5 Below laterally: Mandibular nerve
- 6 Anteriorly: Superior orbital fissure and the apex of the orbit.
- 7 *Posteriorly:* Apex of the petrous temporal and the crus cerebri of the midbrain.

# Structures with in the Lateral Wall of the Sinus, from above Downwards

- 1 *Oculomotor nerve*: In the anterior part of the sinus, it divides into superior and inferior divisions which leave the sinus by passing through the superior orbital fissure.
- **2** *Trochlear nerve:* In the anterior part of the sinus, it crosses superficial to the oculomotor nerve, and enters the orbit through the superior orbital fissure.
- 3 Ophthalmic nerve: In the anterior part of the sinus, it divides into the lacrimal, frontal and nasociliary nerves (see Figs 13.4 and 13.6).
- 4 Maxillary nerve: It leaves the sinus by passing through the foramen rotundum on its way to the pterygopalatine fossa.
- 5 *Trigeminal ganglion:* The ganglion and its dural cave project into the posterior part of the lateral wall of the sinus (Fig. 12.3).

Structures passing through the medial aspect of the sinus:

a. *Internal carotid artery* with the venous and sympathetic plexus around it.



b. *Abducent nerve*, inferolateral to the internal carotid artery.

The structures in the lateral wall and on the medial aspect of the sinus are separated from blood by the endothelial lining.

# **Tributaries or Incoming Channels**

# From the Orbit

- 1 The superior ophthalmic vein.
- **2** A branch of the inferior ophthalmic vein or sometimes the vein itself.
- 3 The central vein of the retina may drain either into the superior ophthalmic vein or into the cavernous sinus (Fig. 12.6).

#### From the Brain

- 1 Superficial middle cerebral vein.
- 2 Inferior cerebral veins from the temporal lobe (Fig. 12.7).

# From the Meninges

- 1 Sphenoparietal sinus.
- 2 The frontal trunk of the middle meningeal vein may drain either into the pterygoid plexus through the foramen ovale or into the sphenoparietal or cavernous sinus.

# **Draining Channels or Communications**

The cavernous sinus drains:

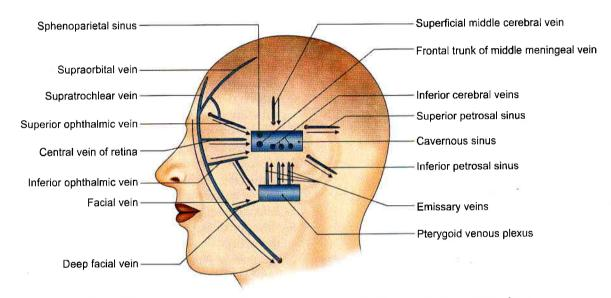

Fig. 12.6: Side view of the tributaries and communications of the cavernous sinus

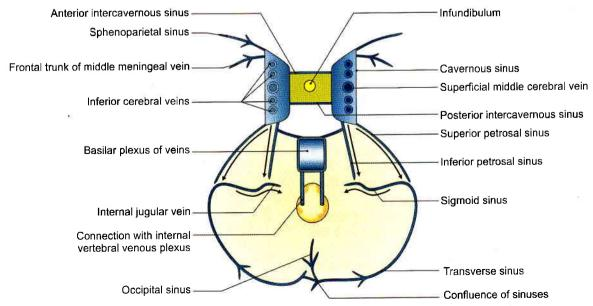

Fig. 12.7: Superior view of the tributaries and communications of the cavernous sinus





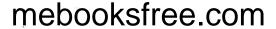

- 1 Into the transverse sinus through the superior petrosal sinus.
- 2 Into the internal jugular vein through the inferior petrosal sinus and through a plexus around the internal carotid artery.
- 3 Into the pterygoid plexus of veins through the emissary veins passing through the foramen ovale, the foramen lacerum and the emissary sphenoidal foramen (Table 12.1).
- 4 Into the facial vein through the superior ophthalmic vein.
- 5 The right and left cavernous sinuses communicate with each other through the anterior and posterior intercavernous sinuses and through the basilar plexus of veins (Fig. 12.7).

All these communications are valveless, and blood can flow through them in either direction.

# Factors Helping Expulsion of Blood from the Sinus

- 1 Expansile pulsations of the internal carotid artery within the sinus.
- **2** Gravity.
- **3** Position of the head.

#### CLINICAL ANATOMY

- Thrombosis of the cavernous sinus may be caused by sepsis in the dangerous area of the face, in nasal cavities, and in paranasal air sinuses. This gives rise to the following symptoms.
  - a. Nervous symptoms:
    - Severe pain in the eye and forehead in the area of distribution of ophthalmic nerve.
    - Involvement of the third, fourth and sixth cranial nerves resulting in paralysis of the muscles supplied.
  - b. *Venous symptoms:* Marked oedema of eyelids, cornea and root of the nose, with exophthalmos due to congestion of the orbital veins.
- A communication between the cavernous sinus and the internal carotid artery may be produced by head injury. When this happens the eyeball protrudes and pulsates with each heart beat. It is called the *pulsating exophthalmos*.

## **Superior Sagittal Sinus**

The superior sagittal sinus occupies the upper convex, attached margin of the falx cerebri (Figs 12.8 and 12.9).

It begins anteriorly at the crista galli by the union of tiny meningeal veins. Here it communicates with the veins of the frontal sinus, and occasionally with the veins of the nose, through the foramen caecum. As the sinus runs upwards and backwards, it becomes progressively larger in size. It is triangular on crosssection. It ends near the internal occipital protuberance by turning to one side, usually the right, and becomes continuous with the right transverse sinus (Figs 12.8 and 12.9). It generally communicates with the opposite sinus. The junction of all these sinuses is called the *confluence of sinuses*.

The *interior* of the sinus shows:

- a. Openings of the superior cerebral veins.
- b. Openings of venous lacunae, usually three on each side.
- c. Arachnoid villi and granulations projecting into the lacunae as well as into the sinus (Fig. 12.9).
- d. Numerous fibrous bands crossing the inferior angle of the sinus.

#### **Tributaries**

The superior sagittal sinus receives these tributaries.

- a. Superior cerebral veins which never open into the venous lacunae (Fig. 12.9).
- b. Parietal emissary veins.
- c. Venous lacunae, usually three on each side which first, receive the diploic and meningeal veins, and then open into the sinus.
- d. Occasionally, a vein from the nose opens into the sinus when the foramen caecum is patent.

# CLINICAL ANATOMY

Thrombosis of the superior sagittal sinus may be caused by spread of infection from the nose, scalp and diploe. This gives rise to:

- a. A considerable rise in intracranial tension due to defective absorption of CSF.
- b. Delirium and sometimes convulsions due to congestion of the superior cerebral veins.
- c. Paraplegia of the upper motor neuron type due to bilateral involvement of the paracentral lobules of cerebrum where the lower limbs and perineum are represented.

# Inferior Sagittal Sinus

The inferior sagittal sinus, a small channel lies in the posterior two-thirds of the lower, concave free margin of the falx cerebri. It ends by joining the great cerebral vein to form the straight sinus (Fig. 12.8).

#### Straight Sinus

The straight sinus lies in the median plane within the junction of falx cerebri and the tentorium cerebelli. It is formed anteriorly by the union of the inferior sagittal sinus with the great cerebral vein, and ends at the internal occipital protuberance by continuing as the transverse sinus usually left (Fig. 12.8). In addition to the veins forming it, it also receives a few of the superior cerebellar veins.



Fig. 12.8: Scheme to show the intracranial venous sinuses. Lateral view

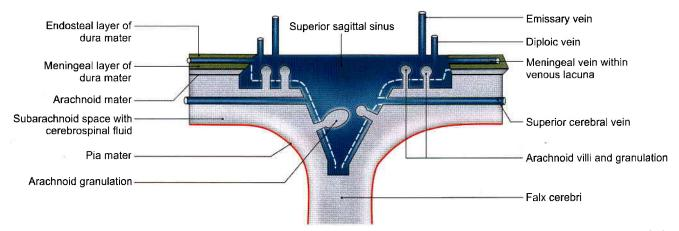

Fig. 12.9: Coronal section through superior sagittal sinus showing arrangement of the meninges, the arachnoid villi and granulations, and the various (emissary, diploic, meningeal and cerebral) veins in its relation

At the termination of the great cerebral vein into the sinus, there exists a ball valve mechanism, formed by a sinusoidal plexus of blood vessels, which regulates the secretion of CSF.

#### **Transverse Sinus**

The transverse sinuses are large sinuses (Fig. 12.8). The right sinus usually larger than the left, is situated in the posterior part of the attached margin of the tentorium cerebelli. The right transverse sinus is usually a continuation of the superior sagittal sinus, and the left sinus a continuation of the straight sinus. Each sinus extends from the internal occipital protuberance to the posteroinferior angle of the parietal bone at the base of mastoid process where it bends downwards and becomes the sigmoid sinus. Its *tributaries* are:

- 1 Superior petrosal sinus
- 2 Inferior cerebral veins

- 3 Inferior cerebellar veins
- 4 Diploic (posterior temporal) vein
- 5 Inferior anastomotic vein.

#### Sigmoid Sinuses

Each sinus right or left is the direct continuation of the transverse sinus (Fig. 12.8). It is S-shaped: hence the name. It extends from the posterior ferior angle of the parietal bone to the posterior part of the jugular foramen where it becomes the superior bulb of the internal jugular vein. It grooves the mastoid part of the temporal bone, where it is separated anteriorly from the mastoid antrum and mastoid air cells by only a thin plate of bone. Its tributaries are:

- 1 The mastoid and condylar emissary veins.
- 2 Cerebellar veins.
- 3 The internal auditory vein.

# mebooksfree.com



#### CLINICAL ANATOMY

- Thrombosis of the sigmoid sinus is always secondary to infection in the middle ear or otitis media, or in the mastoid process called mastoiditis.
- During operations on the mastoid process, one should be careful about the sigmoid sinus, so that it is not exposed.
- Spread of infection or thrombosis from the sigmoid and transverse sinuses to the superior sagittal sinus may cause impaired CSF drainage into the latter and may, therefore, lead to the development of hydrocephalus. Such a hydrocephalus associated with sinus thrombosis following ear infection is known as otitic hydrocephalus.

#### Other Sinuses

The *occipital sinus* is small, and lies in the attached margin of the falx cerebelli. It begins near the foramen magnum and ends in the confluence of sinuses (Figs 12.1 and 12.8).

The *sphenoparietal sinuses*, right and left lie along the posterior free margin of the lesser wing of the sphenoid bone, and drain into the anterior part of the cavernous sinus. Each sinus may receive the frontal trunk of the middle meningeal vein (Fig. 12.8).

The *superior petrosal sinuses* lie in the anterior part of the attached margin of the tentorium cerebelli along the upper border of the petrous temporal bone. It drains the cavernous sinus into the transverse sinus (Fig. 12.7).

The *inferior petrosal sinuses* right and left lie in the corresponding petro-occipital fissure, and drain the cavernous sinus into the superior bulb of the internal jugular vein.

The *basilar plexus of veins* lies over the clivus of the skull. It connects the two inferior petrosal sinuses and communicates with the internal vertebral venous plexus.

The *middle meningeal veins* form two main trunks, one frontal or anterior and one parietal or posterior, which accompany the two branches of the middle meningeal artery. The *frontal trunk* may end either in the pterygoid plexus through the foramen ovale, or in the sphenoparietal or cavernous sinus. The *parietal trunk* usually ends in the pterygoid plexus through the foramen spinosum. The meningeal veins are nearer to the bone than the arteries, and are, therefore, more liable to injury in fractures of the skull.

The anterior and posterior *intercavernous sinuses* connect the cavernous sinuses. They pass through the diaphragma sellae, one in front and the other behind the infundibulum (Fig. 12.8).

Table 12.1: Emissary veins: Valveless and communicate intracranial with extracranial veins

Sinus	Connection	Veins
Superior sagittal sinus	Parietal emissary vein Foramen caecum Middle meningeal vein	Veins of scalp, nasal veins Pterygoid veins
Transverse sinus Sigmoid sinus	Petrosquamous Mastoid vein Hypoglossal vein Posterior condylar vein	External jugular Posterior auricular IJV Suboccipital vein
Cavernous sinus	Emissary veins Veins around ICA Ophthalmic vein Inferior petrosal	Pterygoid veins IJV Facial vein IJV

ICA - Internal carotid artery; IJV - Internal jugular vein

# HYPOPHYSIS CEREBRI (PITUITARY GLAND)

#### DISSECTION

Identify diaphragma sellae over the hypophyseal fossa. Incise it radially and locate the hypophysis cerebri lodged in its fossa. Take it out and examine it in detail with the hand lens (Figs 12.10 and 12.11).

#### Introduction

The hypophysis cerebri is a small endocrine gland situated in relation to the base of the brain. It is often called the master of the endocrine orchestra because it produces a number of hormones which control the secretions of many other endocrine glands of the body (Fig. 12.10).

The gland lies in the hypophyseal fossa or sella turcica or pituitary fossa. The fossa is roofed by the diaphragma sellae. The stalk of the hypophysis cerebri

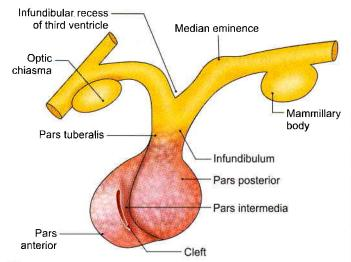

Fig. 12.10: Parts of the hypophysis cerebri as seen in a sagittal section



pierces the diaphragma sellae and is attached above to the floor of the third ventricle.

The gland is oval in shape, and measures 8 mm anteroposteriorly and 12 mm transversely. It weighs about 500 mg.

#### **Relations**

# Superiorly

- 1 Diaphragma sellae (Fig. 12.4).
- 2 Optic chiasma.
- 3 Tubercinerium.
- 4 Infundibular recess of the third ventricle.

# Inferiorly

- 1 Irregular venous channels between the two layers of dura mater lining the floor of the hypophyseal fossa.
- 2 Hypophyseal fossa.
- 3 Sphenoidal air sinuses (Fig. 12.5).

#### On each side

The cavernous sinus with its contents (Fig. 12.5).

# Subdivisions/Parts and Development

The gland has two main parts: *Adenohypophysis* and *neurohypophysis* which differ from each other embryologically, morphologically and functionally. The adenohypophysis develops as an upward growth called the Rathke's pouch from the ectodermal roof of the stomodeum. The neurohypophysis develops as a downward growth from the floor of the diencephalon, and is connected to the hypothalamus by neural pathways. Further subdivisions of each part are given below.

# Adenohypophysis

- 1 Anterior lobe or pars anterior, pars distalis, or pars glandularis: This is the largest part of the gland (Fig. 12.10).
- 2 Intermediate lobe or pars intermedia: This is in the form of a thin strip which is separated from the anterior lobe by an intraglandular cleft, a remnant of the lumen of Rathke's pouch.
- 3 *Tuberal lobe* or *pars tuberalis*: It is an upward extension of the anterior lobe that surrounds and forms part of the infundibulum.

# Neurohypophysis

- 1 Posterior lobe or neural lobe, pars posterior: It is smaller than the anterior lobe and lies in the posterior concavity of the larger anterior lobe.
- 2 Infundibular stem, which contains the neural connections of the posterior lobe with the hypothalamus.
- 3 *Median eminence* of the tubercinerium which is continuous with the infundibular stem.

# **Arterial Supply**

The hypophysis cerebri is supplied by the following branches of the internal carotid artery.

- 1 One superior hypophyseal artery on each side (Fig. 12.11).
- 2 One inferior hypophyseal artery on each side. Each superior hypophyseal artery supplies:
  - a. Ventral part of the hypothalamus.
  - b. Upper part of the infundibulum.
  - c. Lower part of the infundibulum through a separate long descending branch, called the trabecular artery.

Each inferior hypophyseal artery divides into medial and lateral branches which join one another to form an arterial ring around the posterior lobe. Branches from this ring supply the posterior lobe and also anastomose with branches from the superior hypophyseal artery.

The anterior lobe or pars distalis is supplied exclusively by *portal vessels* arising from capillary tufts formed by the superior hypophyseal arteries (Fig. 12.11). The long portal vessels drain the median eminence and the upper infundibulum, and the short portal vessels drain the lower infundibulum. The portal vessels are of great functional importance because they carry the *hormone releasing factors* from the hypothalamus to the anterior lobe where they control the secretory cycles of different glandular cells.

#### **Venous Drainage**

Short veins emerge on the surface of the gland and drain into neighbouring dural venous sinuses. The hormones pass out of the gland through the venous blood, and are carried to their target cells.

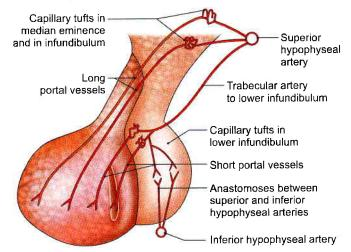

Fig. 12.11: Arterial supply of the hypophysis cerebri. Note that the neurohypophysis is supplied by the superior and inferior hypophyseal arteries, and the adenohypophysis, exclusively by the portal vessels



#### **Hormones**

#### Anterior Lobe

Chromophilic cells 50%

- 1 Acidophils/alpha-cells; about 43%
  - a. Somatotrophs: Secrete growth hormone (STH, GH).
  - b. Mammotrophs (prolactin cells): Secrete lactogenic hormone.
  - c. Corticotrophs: Secrete ACTH.
- 2 Basophils/beta-cells, about 7% of cells
  - a. Thyrotrophs: Secrete TSH.
  - b. Gonadotrophs: Secrete FSH.
  - c. Luteotrophs: Secrete LH or ICSH.

*Chromophobic cells 50%* represent the non-secretory phase of the other cell types, or their precursors.

#### Intermediate Lobe

It is made up of numerous basophil cells, and chromophobe cells surrounding masses of colloid material. It secretes the melanocyte stimulating hormone (MSH).

#### Posterior Lobe

It is composed of:

- 1 A large number of nonmyelinated fibres hypothalamo-hypophyseal tract.
- **2** Modified neurological cells, called *pituicytes*. They have many dendrites which terminate on or near the sinusoids.

# Hypothalamo-hypophyseal portal system

The hypothalamo-hypophyseal tract begins in the preoptic and paraventricular nuclei of the hypothalamus. Its short fibres terminate in relation to capillary tufts of portal vessels, providing the possibility for a neural control of the secretory activity of the anterior lobe. The long fibres of the neurosecretory tract pass to the posterior lobe and terminate near vascular sinusoids.

The hormones related to the posterior lobe are:

- a. Vasopressin (ADH) which acts on kidney tubules.
- b. *Oxytocin* which promotes contraction of the uterine and mammary smooth muscle.

These hormones are actually secreted by the hypothalamus, from where these are transported through the hypothalamo-hypophyseal tract to the posterior lobe of the gland.

# **CLINICAL ANATOMY**

Pituitary tumours give rise to two main categories of symptoms:

- A. *General symptoms* due to pressure over surrounding structures:
  - a. The sella turcica is enlarged in size.
  - b. Pressure over the central part of optic chiasma causes bitemporal hemianopia (Fig. 12.12).

- c. Pressure over the hypothalamus may cause one of the hypothalamic syndromes like obesity of Frolich's syndrome in cases with Rathke's pouch tumours.
- d. A large tumour may press upon the third ventricle, causing a rise in intracranial pressure.
- B. Specific symptoms depending on the cell type of the tumour.
  - a. Acidophil or eosinophil adenoma causes acromegaly in adults and gigantism in younger patients.
  - b. Basophil adenoma causes Cushing's syndrome.
  - c. Chromophobe adenoma causes effects of hypopituitarism.
  - d. Posterior lobe damage causes diabetes insipidus, although the lesion in these cases usually lies in the hypothalamus.

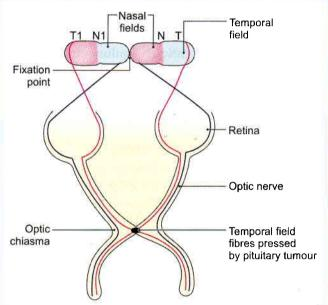

Fig. 12.12: Bitemporal hemianopia due to pressure of pituitary tumour on the central part of optic chiasma

# TRIGEMINAL GANGLION

#### DISSECTION

Identify trigeminal ganglion situated on the anterior surface of petrous temporal bone near its apex. Define the three branches emerging from its convex anterior surface.

#### Introduction

This is the *sensory ganglion* of the fifth cranial nerve. It is homologous with the dorsal nerve root ganglia of spinal nerves. All such ganglia are made up of pseudounipolar nerve cells, with a 'T'-shaped arrange-



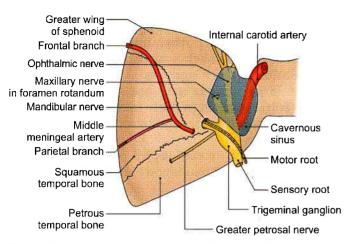

Fig. 12.13: Superior view of the middle cranial fossa showing some of its contents

ment of their process; one process arises from the cell body which then divides into a central and a peripheral process.

The ganglion is crescentic or semilunar in shape, with its convexity directed anterolaterally. The three divisions of the trigeminal nerve emerge from this convexity. The posterior concavity of the ganglion receives the sensory root of the nerve (Fig. 12.13).

# **Situation and Meningeal Relations**

The ganglion lies on the *trigeminal impression*, on the anterior surface of the petrous temporal bone near its apex. It occupies a special space of dura mater, called the *trigeminal or Meckel's cave*. There are two layers of dura below the ganglion (Fig. 12.3). The cave is lined by pia-arachnoid, so that the ganglion along with the motor root of the trigeminal nerve is surrounded by CSF. The ganglion lies at a depth of about 5 cm from the preauricular point.

#### **Relations**

# Medially

- 1 Internal carotid artery.
- **2** Posterior part of cavernous sinus.

#### Laterally

Middle meningeal artery.

#### Superiorly

Parahippocampal gyrus.

# Inferiorly

- 1 Motor root of trigeminal nerve.
- **2** Greater petrosal nerve.
- 3 Apex of the petrous temporal bone.
- 4 The foramen lacerum (Fig. 12.13).

#### **Associated Root and Branches**

The central processes of the ganglion cells form the large sensory root of the trigeminal nerve which is attached to pons at its junction with the middle cerebellar peduncle.

The peripheral processes of the ganglion cells form three divisions of the trigeminal nerve, namely the ophthalmic, maxillary and mandibular.

The small *motor root* of the trigeminal nerve is attached to the pons superomedial to the sensory root. It passes under the ganglion from its medial to the lateral side, and joins the mandibular nerve at the foramen ovale.

# **Blood Supply**

The ganglion is supplied by twigs from:

- 1 Internal carotid
- 2 Middle meningeal
- 3 Accessory meningeal arteries
- 4 By the meningeal branch of the ascending pharyngeal artery.

#### CLINICAL ANATOMY

- Intractable facial pain due to trigeminal neuralgia or carcinomatosis may be abolished by injecting alcohol into the ganglion. Sometimes cutting of the sensory root is necessary (Fig. 12.14).
- Congenital cutaneous naevi on the face (port wine stains) map out accurately the areas supplied by one or more divisions of the V cranial nerve.

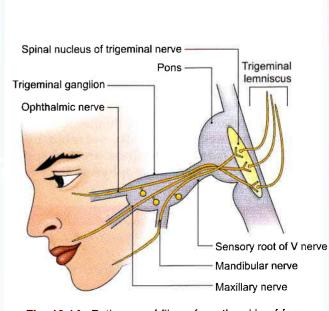

Fig. 12.14: Pathways of fibres from the skin of face



# MIDDLE MENINGEAL ARTERY

#### DISSECTION

Dissect the middle meningeal artery which enters the skull through foramen spinosum. It is an important artery for the supply of endocranium, inner table of skull and diploe. Examine the other structures seen in cranial fossae after removal of brain. These are the cranial nerves, internal carotid artery, petrosal nerves and fourth part of vertebral artery.

#### Introduction

The middle meningeal artery is important to the surgeon because this artery is the commonest source of extradural haemorrhage, which is an acute surgical emergency (Fig. 12.13).

# Origin

The artery is a branch of the first part of the maxillary artery, given off in the infratemporal fossa (see Figs 6.6 and 6.7).

#### **Course and Relations**

- 1 In the infratemporal fossa, the artery runs upwards and medially deep to the lateral pterygoid muscle and superficial to the sphenomandibular ligament. Here it passes through a loop formed by the two roots of the auriculotemporal nerve (see Fig. 6.15).
- 2 It enters the middle cranial fossa through the foramen spinosum (Fig. 12.13).
- 3 In the middle cranial fossa, the artery has an extradural course, but the middle meningeal veins are closer to the bone than the artery. Here the artery runs forwards and laterally for a variable distance, grooving the squamous temporal bone, and divides into a frontal and parietal branch (Fig. 12.13).
- 4 The *frontal* or *anterior branch* is larger than the parietal branch. First it runs forwards and laterally towards the lateral end of the lesser wing of the sphenoid. Then it runs obliquely upwards and backwards, parallel to, and a little in front of the central sulcus of the cerebral hemisphere. Thus after crossing the pterion, the artery is closely related to the motor area of the cerebral cortex (*see* Fig. 1.9a).
- 5 The *parietal* or *posterior branch* runs backwards over, or near, the superior temporal sulcus of the cerebrum, about 4 cm above the level of the zygomatic arch. It ends in front of the posteroinferior angle of the parietal bone by dividing into branches.

# **Branches**

The middle meningeal artery supplies only small branches to the dura mater. It is predominantly a

periosteal artery supplying bone and red bone marrow in the diploe.

Within the cranial cavity, it gives off:

- a. The ganglionic branches to the trigeminal ganglion.
- b. A *petrosal branch* to the hiatus for the greater petrosal nerve.
- c. A superior tympanic branch to the tensor tympani.
- d. Temporal branches to the temporal fossa.
- e. *Anastomotic branch* that enters the orbit and anastomoses with the lacrimal artery.

# **CLINICAL ANATOMY**

- The middle meningeal artery is of great surgical importance because it can be torn in head injuries resulting in *extradural haemorrhage*. The frontal or anterior branch is commonly involved. The haematoma presses on the motor area, giving rise to hemiplegia of the opposite side. The anterior division can be approached surgically by making a hole in the skull over the pterion, 4 cm above the midpoint of the zygomatic arch (see Fig. 1.8).
- Rarely, the parietal or posterior branch is implicated, causing contralateral deafness. In this case, the hole is made at a point 4 cm above and 4 cm behind the external acoustic meatus.

# OTHER STRUCTURES SEEN IN CRANIAL FOSSAE AFTER REMOVAL OF BRAIN

#### DISSECTION

Identify following structures in the anterior cranial fossa.

Crista galli, cribriform plate of ethmoid, orbital part of frontal bone, lesser wing of sphenoid.

Identify following structures in the middle cranial fossa: Middle meningeal vessels, diaphragma sellae pierced by infundibulum, oculomotor nerves, internal carotid arteries, optic nerve, posterior cerebral artery, great cerebral vein.

Identify following structures in the posterior cranial fossa: Facial, vestibulo-cochlear, glossopharyngeal, vagus, accessory, hypoglossal nerves, vertebral arteries, spinal root of accessory nerve.

#### Various Structures

The structures seen after removal of the brain are: 12 cranial nerves, cavernous part of internal carotid artery, four petrosal nerves and fourth part of the vertebral artery.

#### Cranial Nerves

The *first* or *olfactory nerve* is seen in the form of 15 to 20 filaments on each side that pierce the cribriform plate of the ethmoid bone (*see* Fig. 24.1).



The *second* or *optic nerve* passes through the optic canal with the ophthalmic artery.

The *third* or *oculomotor* and *fourth* or *trochlear nerves* pierce the posterior part of the roof of the cavernous sinus formed by crossing of the free and attached margins of the tentorium cerebelli; next they run in the lateral wall of the cavernous sinus. They enter the orbit through the superior orbital fissure (*see* Fig. 13.4).

The *fifth* or *trigeminal nerve*, has a large sensory root and a small motor root. The roots cross the apex of the petrous temporal bone beneath the superior petrosal sinus, to enter the middle cranial fossa (Fig. 12.13).

The *sixth* or *abducent nerve* pierces the lower part of the posterior wall of the cavernous sinus near the apex of the petrous temporal bone. It runs forwards by the side of the dorsum sellae beneath the petrosphenoidal ligament to reach the centre of the cavernous sinus (Fig. 12.5).

The seventh or facial and eighth or stato-acoustic or vestibulo-cochlear nerves pass through the internal acoustic meatus with the labyrinthine vessels (see Fig. 24.1).

The *ninth* or *glossopharyngeal*, *tenth* or *vagus* and *eleventh* or *accessory nerves* pierce the dura mater at the jugular foramen and pass out through it. The *glossopharyngeal* nerve is enclosed in a separate sheath of dura mater, while vagus and accessory nerves are enclosed in one sheath. The spinal part of the accessory nerve first enters the posterior cranial fossa through the foramen magnum, and then passes out through the jugular foramen along with cranial part (*see* Fig. 24.1).

The two parts of the *twelfth* or *hypoglossal* nerve pierce the dura mater separately opposite the hypoglossal canal and then pass out through it.

# Internal Carotid Artery

The internal carotid artery begins in the neck as one of the terminal branches of the common carotid artery at the level of the upper border of the thyroid cartilage. Its course is divided into the four parts (Fig. 12.15). These are:

# Cervical part

In the neck, it lies within the carotid sheath. This part gives no branches (*see* Fig. 3.8).

# Petrous part

Within the petrous part of the temporal bone, in the carotid canal. It gives caroticotympanic branches and artery of pterygoid canal (Fig. 12.15).

# Cavernous part

Within the cavernous sinus (*see* Fig. 31.3). This part of the artery gives off:

- 1 Cavernous branches to the trigeminal ganglion.
- 2 The superior and inferior hypophyseal branches to the hypophysis cerebri.

# Cerebral part

This part lies at the base of the brain after emerging from the cavernous sinus (*see* Fig. 31.1). It gives off the following arteries:

- Ophthalmic
- 2 Anterior cerebral
- 3 Middle cerebral
- 4 Posterior communicating.
- 5 Anterior choroidal.

Of these, the ophthalmic artery supplies structures in the orbit; while the others supply the brain.

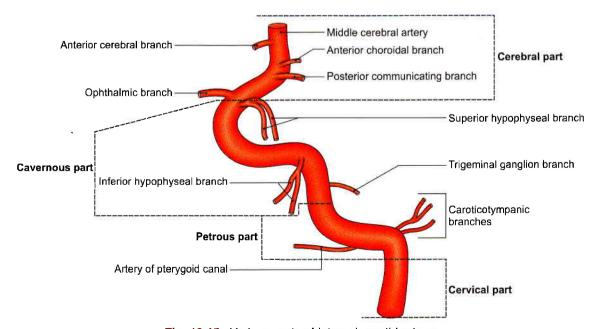

Fig. 12.15: Various parts of internal carotid artery

# mebooksfree.com



The curvatures of the petrous, cavernous and cerebral parts of the internal carotid artery together form an 'S'-shaped figure, the carotid siphon of angiograms.

#### **Petrosal Nerves**

- 1 The *greater petrosal nerve* (Fig. 12.13) carries gustatory and parasympathetic fibres. It arises from the geniculate ganglion of the facial nerve, and enters the middle cranial fossa through the hiatus for the greater petrosal nerve on the anterior surface of the petrous temporal bone. It proceeds towards the foramen lacerum, where it joins the deep petrosal nerve which carries sympathetic fibres to form the nerve of the pterygoid canal (*see* Table 1.3).
  - The nerve of the pterygoid canal passes through the pterygoid canal to reach the pterygopalatine ganglion. The parasympathetic fibres relay in this ganglion. Postganglionic parasympathetic fibres arising in the ganglion ultimately supply the lacrimal gland and the mucosal glands of the nose, palate and pharynx (see Fig. 15.16b). The gustatory or taste fibres do not relay in the ganglion and are distributed to the palate.
- 2 The *deep petrosal nerve*, sympathetic in nature, is a branch of the sympathetic plexus around the internal carotid artery. It contains postganglionic fibres from the superior cervical sympathetic ganglion. The nerve joins the greater petrosal nerve to form the nerve of the pterygoid canal. The sympathetic fibres in it are distributed through the branches of the pterygopalatine ganglion (*see* Table 1.3).
- 3 The lesser petrosal nerve, parasympathetic in nature, is a branch of the tympanic plexus, deriving its preganglionic parasympathetic fibres from the tympanic branch of the glossopharyngeal nerve. It emerges through the hiatus for the lesser petrosal nerve, situated just lateral to the hiatus for the greater petrosal nerve, passes out of the skull through the foramen ovale, and ends in the otic ganglion (see Fig. 6.15). Postganglionic fibres arising in the ganglion supply the parotid gland through the auriculotemporal nerve (see Table 1.3).
- 4 The *external petrosal nerve*, sympathetic in nature is an inconstant branch from the sympathetic plexus around the middle meningeal artery to the geniculate ganglion of the facial nerve.

# Fourth Part of the Vertebral Artery

It enters the posterior cranial fossa through the foramen magnum after piercing the dura mater near the skull. It has been studied in Chapter 9

#### **Mnemonics**

# Cavernous sinus contents O TOM CAT



Oculomotor nerve (III)

Trochlear nerve (IV)

Ophthalmic nerve (V1)

**M**axillary nerve (V2)

Carotid artery (internal)

Abducent nerve (VI)

T: Nothing

# FACTS TO REMEMBER

- Meningeal layer of dura matter forms falx cerebri and falx cerebelli in sagittal plane and tentorium cerebelli and diaphragma sellae in horizontal plane.
- Only spinal ganglia present in the cranial cavity is the trigeminal ganglion.
- Only mixed branch of trigeminal is the mandibular branch. The other two are purely sensory.
- Anterior branch of middle meningeal artery lies on the inner aspect of *pterion* and is liable to injury, leading to extradural haemorrhage.

#### CLINICOANATOMICAL PROBLEM

A young person complains of little painful papules on the right side of forehead along a nerve on the right side. There is redness of the eyes with severe pain.

- What is the diagnosis?
- Trace the pathway of pain impulses

Ans: The diagnosis is 'herpes zoster'.

The pathway of pain impulses is shown in Flow chart 12.1

Flow chart 12.1: Pathway of pain impulses





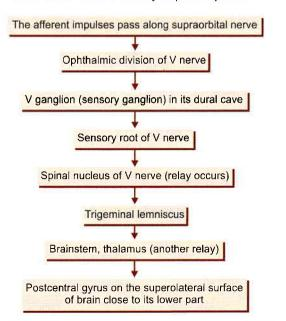

#### MULTIPLE CHOICE QUESTIONS

- **1.** One of the following structures is not related to cavernous sinus:
  - a. Trochlear nerve
  - b. Oculomotor nerve
  - c. Optic nerve
  - d. Ophthalmic nerve
- 2. Which is true about cavernous sinus?
  - a. Oculomotor nerve in medial wall
  - b. Trochlear nerve on medial wall
  - c. Optic tract inferiorly
  - d. Drains into transverse sinus
- 3. Correct position of VI nerve in cavernous sinus is:
  - a. Medial to the internal carotid artery
  - b. Lateral to the artery
  - c. Inferolateral to the artery
  - d. Posterior to the artery
- 4. If III, IV, VI and ophthalmic nerves are paralysed the infection is localized to:
  - a. Brainstem
  - b. Base of skull
  - c. Cavernous sinus
  - d. Apex of orbit

- 5. Which is not a part of internal carotid artery?
  - a. Cervical part
  - b. Petrous part
  - c. Cerebral part
  - d. Ophthalmic part
- **6.** Rupture of which commonly injured artery causes extradural haemorrhage:
  - a. Trunk of middle meningeal artery
  - b. Anterior branch of middle meningeal artery
  - c. Posterior branch of middle meningeal artery
  - d. None of the above
- 7. Which of the petrosal nerve carries preganglionic fibres to the otic ganglion?
  - a. Greater petrosal nerve
  - b. Deep petrosal nerve
  - c. Lesser petrosal nerve
  - d. External petrosal nerve
- 8. Arachnoid villi drain into which of the following sinus?
  - a. Transverse sinus
  - b. Straight sinus
  - c. Superior sagittal sinus
  - d. Sigmoid sinus

	ANSWERS	
1. c 2. d 3. c 4. c	5. d 6. b	7. c 8. c

# **Contents of the Orbit**

My heart leaps up when I behold a rainbow in the sky
—William Wordsworth

# INTRODUCTION

The orbits are bony cavities lodging the eyeballs, extraocular muscles, nerves, blood vessels and lacrimal gland. Out of 12 pairs of cranial nerves; II, III, IV, VI, a part of V, and some sympathetic fibres are dedicated to the contents of orbit only. Nature has provided orbit for the safety of the eyeball. We must also try and look after our orbits and their contents.

# **ORBITS**

# DISSECTION

Strip the endosteum from the floor of the anterior cranial fossa. Gently break the orbital plate of frontal bone forming the roof of the orbit and remove it in pieces so that orbital periosteum is clearly visible. Medially, the ethmoidal vessels and nerves should be preserved. Posteriorly, identify the optic canal and superior orbital fissure and structures traversing these. Define the orbital fascia and fascial sheath of eyeball.

Divide the orbital periosteum along the middle of the orbit anteroposteriorly. Cut through it horizontally close to anterior margin of orbit.

#### **Features**

The orbits are pyramidal cavities, situated one on each side of the root of the nose. They provide sockets for rotatory movements of the eyeball. The long axis of the each orbit passes backwards and medially. The medial walls are parallel to each other at a distance of 2.5 cm but the lateral walls are set at right angles to each other.

#### **Contents**

- 1 *Eyeball:* Eyeball occupies anterior one-third of orbit. It is described in Chapter 19.
- **2** Fascia: Orbital and bulbar.
- 3 Muscles: Extraocular and intraocular.

- 4 *Vessels:* Ophthalmic artery, superior and inferior ophthalmic veins, and lymphatics.
- 5 *Nerves:* Optic, oculomotor, trochlear and abducent; branches of ophthalmic and maxillary nerves, and sympathetic nerves.
- 6 Lacrimal gland: It has already been studied in Chapter 2.
- 7 Orbital fat.

#### Visual Axis and Orbital Axis

Axis passing through centres of anterior and posterior poles of the eyeball is known as visual axis. It makes an angle of 20–25° with the orbital axis (*see* Fig. 1.23), i.e. line passing through optic canal and centre of base of orbit, i.e. opening on the face.

#### Orbital Fascia or Periorbita

It forms the *periosteum* of the bony orbit. Due to the loose connection to bone, it can be easily stripped. Posteriorly, it is continuous with the dura mater and with the sheath of the optic nerve. Anteriorly, it is continuous with the periosteum lining the bones around the orbital margin (Fig. 13.1).

There is a gap in the periorbita over the inferior orbital fissure. This gap is bridged by connective tissue with some smooth muscle fibres in it. These fibres constitute the orbitalis muscle.

- a. At the upper and lower margins of the orbit, the orbital fascia sends off flap-like continuations into the eyelids. These extensions form the *orbital septum*.
- b. A process of the fascia holds the fibrous pulley of the tendon of the superior oblique muscle in place.
- c. Another process forms the *lacrimal fascia* which bridges the lacrimal groove.

#### Fascial Sheath of Eyeball or Bulbar Fascia

1 *Tenon's capsule* forms a thin, loose membranous sheath around the eyeball, extending from the optic

# mebooksfree.com



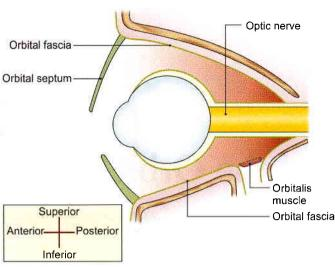

Fig. 13.1: Orbital fascia and fascial sheath of the eyeball as seen in a parasagittal section

nerve to the sclerocorneal junction or limbus. It is separated from the sclera by the episcleral space which is traversed by delicate fibrous bands. The eyeball can freely move within this sheath.

- **2** The *sheath* is pierced by:
  - a. Tendons of the various extraocular muscles.
  - b. Ciliary vessels and nerves around the entrance of the optic nerve.
- 3 The sheath gives off a number of expansions.
  - a. A tubular sheath covers each orbital muscle.
  - b. The *medial check ligament* is a strong triangular expansion from the sheath of the medial rectus muscle; it is attached to the lacrimal bone.
  - c. The *lateral check ligament* is a strong triangular expansion from the sheath of the lateral rectus muscle; it is attached to the zygomatic bone (Fig. 13.2).
- 4 The lower part of Tenon's capsule is thickened, and is named the *suspensory ligament of the eye* or the *suspensory ligament of Lockwood* (Fig. 13.3). It is expanded in the centre and narrow at its extremities, and is slung like a hammock below the eyeball. It is formed by union of the margins of the sheaths of the inferior rectus and the inferior oblique muscles with the medial and lateral check ligaments.

# EXTRAOCULAR MUSCLES

# DISSECTION

Identify and preserve the trochlear nerve entering the superior oblique muscle in the superomedial angle of the orbit. Find the frontal nerve lying in the midline on the levator palpebrae superioris. It divides into two terminal divisions in the anterior part of orbit.

Beneath the levator palpebrae superioris is the superior rectus muscle. The upper division of oculomotor nerve lies between these two muscles, supplying both of them. Along the lateral wall of the orbit look for lacrimal nerve and artery to reach the superolateral corner of the orbit.

Follow the tendon of superior oblique muscle passing superolaterally beneath the superior rectus to be inserted into sclera behind the equator. After identification, divide frontal nerve, levator palpebrae superioris and superior rectus in the middle of the orbit and reflect them apart. Identify the optic nerve and other structures crossing it. These are nasociliary nerve, ophthalmic artery and superior ophthalmic vein. Along with the optic nerve find two long ciliary nerves and 12–20 short ciliary nerves. Remove the orbital fat and look carefully in the posterior part of the interval between the optic nerve and lateral rectus muscle along the lateral wall of the orbit and identify the pin head sized ciliary ganglion. Trace the roots connecting it to the nasociliary nerve and nerve to inferior oblique muscle.

Lastly, identify the abducent nerve closely adherent to the medial surface of lateral rectus muscle.

Incise the inferior fornix of conjunctiva and palpebral fascia. Elevate the eyeball and remove the fat and fascia to identify the origin of inferior oblique muscle from the floor of the orbit anteriorly.

Identify the levator palpebrae superioris and superior rectus above the eyeball, superior oblique superomedially, medial rectus medially, lateral rectus laterally, and inferior rectus inferiorly.

The voluntary muscles are miniature ribbon muscles, having short tendons of origin and long tendons of insertion.

#### TYPES OF EXTRAOCULAR MUSCLES

#### **Voluntary Muscles**

- 1 Four recti:
  - a. Superior rectus.
  - b. Inferior rectus.
  - c. Medial rectus.
  - d. Lateral rectus.
- 2 Two obliqui:
  - a. Superior oblique.
  - b. Inferior oblique.
- 3 The levator palpebrae superioris elevates the upper eyelid.

# **Involuntary Muscles**

1 The superior tarsal muscle is the deeper portion of the levator palpebrae superioris. It is inserted on the upper margin of the superior tarsus. It elevates the upper eyelid.

Fig. 13.2: Orbital fascia and fascial sheath of the eyeball as seen in transverse section

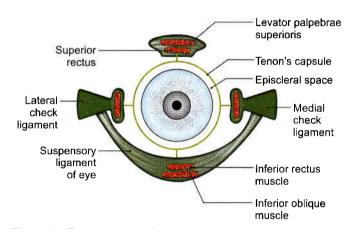

Fig. 13.3: Fascial sheath of the eyeball as seen in coronal section

- 2 The inferior tarsal muscle extends from the fascial sheath of the inferior rectus and inferior oblique to the lower margin of the inferior tarsus. It possibly depresses the lower eyelid.
- 3 The orbitalis bridges the inferior orbital fissure. Its action is uncertain (Fig. 13.1).

# **Voluntary Muscles**

#### Origin

1 The four recti arise from a *common annular tendon* or *tendinous ring* of zinn. The ring is attached to the middle part of superior orbital fissure (Fig. 13.4). The lateral rectus has an additional small tendinous head which arises from the orbital surface of the

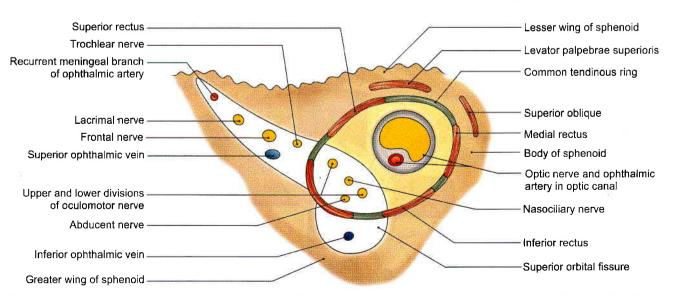

Fig. 13.4: Apical part of the orbit showing the origins of the extraocular muscles, the common tendinous ring and the structures passing through superior orbital fissure

# mebooksfree.com



- greater wing of the sphenoid bone lateral to the tendinous ring. Through the gap between the two heads abducent nerve passes.
- **2** The superior oblique arises from the undersurface of lesser wing of the sphenoid, superomedial to the optic canal.
- 3 The inferior oblique arises from the orbital surface of the maxilla, lateral to the lacrimal groove. The muscle is situated near the anterior margin of the orbit.
- 4 The levator palpebrae superioris arises from the orbital surface of the lesser wing of the sphenoid bone, anterosuperior to the optic canal and to the origin of the superior rectus.

#### Insertion

1 The recti are inserted into the sclera, a little posterior to the limbus (corneo-scleral junction). The average distances of the insertions from the cornea are: superior 7.7 mm; inferior 6.5 mm, medial 5.5 mm; lateral 6.9 mm (Fig. 13.5).

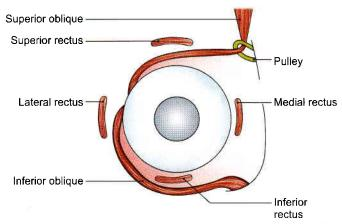

Fig. 13.5: Scheme to show the insertion of the oblique muscles of the eyeball

- 2 The tendon of the superior oblique passes through a fibrocartilaginous pulley attached to the trochlear fossa of the frontal bone. The tendon then passes laterally, downwards and backward below the superior rectus. It is inserted into the sclera behind the equator of the eyeball, between the superior rectus and the lateral rectus.
- 3 The inferior oblique is fleshy throughout. It passes laterally, upwards and backwards below the inferior rectus and then deep to the lateral rectus. The inferior oblique is inserted close to the superior oblique a little below and posterior to the latter.
- 4 The flat tendon of the levator splits into a superior or voluntary and an inferior or involuntary lamellae. The superior lamella of the levator is inserted into the anterior surface of the superior tarsus, and into the skin of the upper eyelid. The inferior lamella (smooth part) is inserted into the upper margin of the superior tarsus (see Fig. 2.27b) and into superior conjunctival fornix.

# Nerve Supply

- 1 The superior oblique is supplied by the IV cranial or trochlear nerve (SO4) (Fig. 13.6).
- 2 The lateral rectus is supplied by the VI cranial or abducent nerve (LR6).
- 3 The remaining five extraocular muscles; superior, inferior and medial recti; inferior oblique and part of levator palpebrae superioris are all supplied by the III cranial or oculomotor nerve.

#### **Actions**

- 1 The movements of the eyeball are as follows.
  - a. Around a transverse axis
    - Upward rotation or elevation (33°).
    - Downwards rotation or depression (33°).

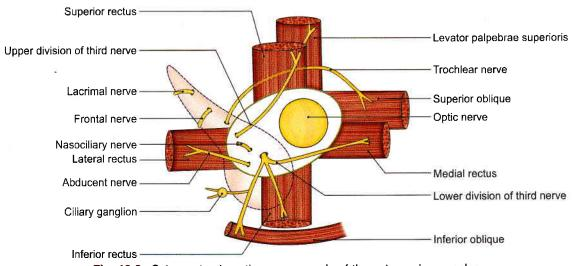

Fig. 13.6: Scheme to show the nerve supply of the extraocular muscles



- b. Around a vertical axis
  - Medial rotation or adduction (50°).
  - Lateral rotation or abduction (50°).
- c. Around an anteroposterior axis
  - Intortion
  - · Extortion.

The rotatory movements of the eyeball upwards, downwards, medially or laterally, are defined in terms of the direction of movement of the centre of the pupil. The tortions are defined in terms of the direction of movement of the upper margin of the pupil at 12 o'clock position.

- d. The movements given above can take place in various combinations.
- 2 Actions of individual muscles shown in Fig. 13.7a and Table 13.1.
- 3 *Single* or *pure movements* are produced by combined actions of muscles. Similar actions get added together, while opposing actions cancel each other enabling pure movements.
  - a. *Upward rotation or elevation:* By the superior rectus and the inferior oblique (Fig. 13.7b).
  - b. *Downward rotation or depression:* By the inferior rectus and the superior oblique.
  - c. *Medial rotation or adduction:* By the medial rectus, the superior rectus and the inferior rectus.
  - d. *Lateral rotation or abduction:* By the lateral rectus, the superior oblique and the inferior oblique.
  - e. *Intortion*: By the superior oblique and the superior rectus.
  - f. *Extortion:* By the inferior oblique and the inferior rectus.
- **4** Combined movements of the eyes

Normally, movements of the two eyes are harmoniously coordinated. Such coordinated movements of both eyes are called *conjugate ocular movements* (Fig. 13.7c).

#### CLINICAL ANATOMY

- Weakness or paralysis of a muscle causes squint or strabismus, which may be concomitant or paralytic. Concomitant squint is congenital; there is no limitation of movement, and no diplopia (Fig. 13.8). In paralytic squint, movements are limited, diplopia and vertigo are present, head is turned in the direction of the function of paralysed muscle, and there is a false orientation of the field of vision.
- Nystagmus is characterized by involuntary, rhythmical oscillatory movements of the eyes. This is due to incoordination of the ocular muscles. It may be either vestibular or cerebellar, or even congenital.

# **VESSELS OF THE ORBIT**

#### DISSECTION

Trace the ophthalmic artery after it was seen to cross over the optic nerve along with nasociliary nerve and superior ophthalmic vein. Identify its branches especially the central artery of the retina which is an 'end artery'.

#### **OPHTHALMIC ARTERY**

# **Origin**

The ophthalmic artery is a branch of the cerebral part of the internal carotid artery, given off medial to the anterior clinoid process close to the optic canal (Figs 13.9 and 13.10).

#### **Course and Relations**

- 1 The artery enters the orbit through the optic canal, lying inferolateral to the optic nerve. Both the artery and nerve lie in a common dural sheath.
- 2 In the orbit, the artery pierces the dura mater, ascends over the lateral side of the optic nerve, and crosses above the nerve from lateral to medial side along with the nasociliary nerve. It then runs forwards along the medial wall of the orbit between the superior oblique and the medial rectus muscles, and parallel to the nasociliary nerve.
- 3 It terminates near the medial angle of the eye by dividing into the supratrochlear and dorsal nasal branches (Fig. 13.9).

#### **Branches**

While still within the dural sheath, the ophthalmic artery gives off the *central artery of the retina*. After piercing the dura mater, it gives off a large lacrimal branch that runs along the lateral wall of the orbit. The main artery runs towards the medial wall of the orbit giving off a number of branches. The various branches are described below.

# Central Artery of Retina

The central artery of retina (Fig. 13.10) is the first and most important branch of the ophthalmic artery. It first lies below the optic nerve. It pierces the dural sheath of the nerve and runs forwards for a short distance between these two. It then enters the substance of the nerve and runs forwards in its centre to reach the optic disc (Fig. 13.9). Here it divides into branches that supply the retina (*see* Fig. 19.10).

The central artery of the retina is an *end artery*. It does not have effective anastomoses with other arteries. Occlusion of the artery results in blindness. The intraocular part of the artery can be seen, in the living, through an ophthalmoscope.



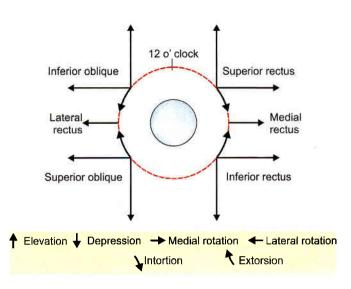

Fig. 13.7a: Scheme to show the action of the extraocular muscles

## Branches Arising from the Lacrimal Artery

- 1 Branches are given to the lacrimal gland.
- 2 Two zygomatic branches enter canals in the zygomatic bone. One branch appears on the face through the zygomaticofacial foramen. The other appears on the temporal surface of the bone through the zygomaticotemporal foramen.
- 3 Lateral palpebral branches supply the eyelids.
- 4 A recurrent meningeal branch runs backwards to enter the middle cranial fossa through the superior orbital fissure.
- 5 Muscular branches supply the muscles of the orbit.

## Branches Arising from the Main Trunk

1 The posterior (long and short) ciliary arteries supply chiefly the choroid and iris. The eyeball is also supplied through anterior ciliary branches which are

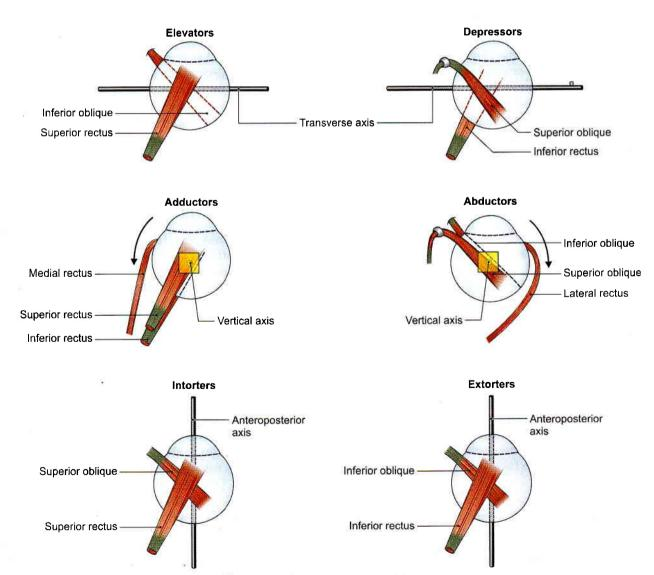

Fig. 13.7b: Single movement of the eye



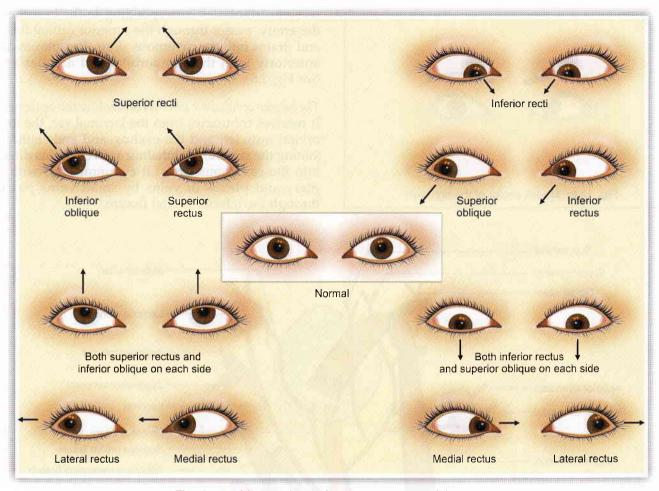

Fig. 13.7c: Muscles for conjugate movements of the eyes

	Table 13.1: Ac	tions of individual muscles	
Muscle	Vertical axis	Main action horizontal axis	Anteroposterior axis
Superior rectus (SR)	Elevates	Adducts	Rotates medially (intorsion)
Inferior rectus (IR)	Depresses	Adducts	Rotates laterally (extorsion)
Superior oblique (SO)	Depresses	Abducts	Rotates medially (intorsion)
Inferior oblique (IO)	Elevates	Abducts	Rotates laterally (extorsion)
Medial rectus (MR)	<b>3</b>	Adducts	S <u>=2</u> 0
Lateral rectus (LR)	_	Abducts	e of him had became standing

given off from arteries supplying muscles attached to the eyeball (Fig. 13.10).

- 2 The supraorbital and supratrochlear branches supply the skin of the forehead.
- 3 The anterior and posterior ethmoidal branches enter foramina in the medial wall of the orbit to supply the ethmoidal air sinuses. They then enter the anterior cranial fossa. The terminal branches of the anterior artery enter the nose and supply part of it.
- 4 The medial palpebral branches supply the eyelids.
- 5 The dorsal nasal branch supplies the upper part of the nose.

## CLINICAL ANATOMY

- The anterior ciliary arteries arise from the muscular branches of ophthalmic artery. The muscular arteries are important in this respect.
- The central artery of retina is the only arterial supply to most of the nervous layer, the retina of the eye. If this artery is blocked, there is sudden blindness.

#### **OPHTHALMIC VEINS**

The superior ophthalmic vein: It accompanies the ophthalmic artery. It lies above the optic nerve. It





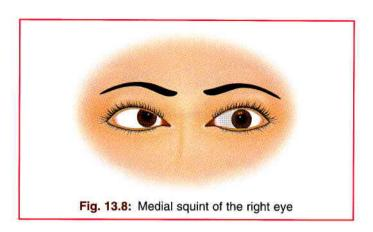

receives tributaries corresponding to the branches of the artery, passes through the superior orbital fissure, and drains into the cavernous sinus. It communicates anteriorly with the supraorbital and angular veins (see Fig. 2.6).

The inferior ophthalmic vein: It runs below the optic nerve. It receives tributaries from the lacrimal sac, the lower orbital muscles, and the eyelids, and ends either by joining the superior ophthalmic vein or drains directly into the cavernous sinus. It communicates with the pterygoid plexus of veins by small veins passing through the inferior orbital fissure.

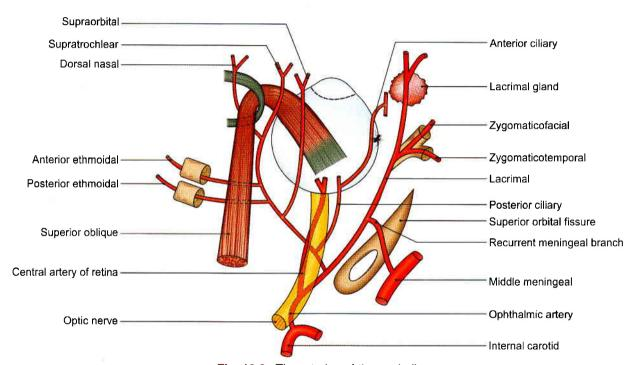

Fig. 13.9: The arteries of the eyeball

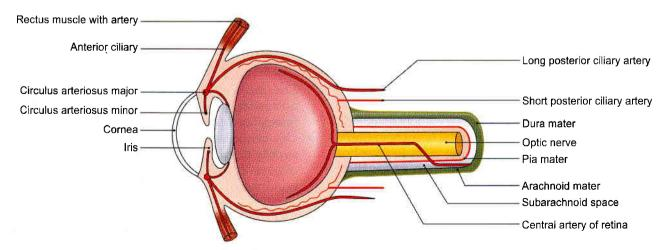

Fig. 13.10: Branches of ophthalmic artery



## Lymphatics of the Orbit

The lymphatics drain into the preauricular parotid lymph nodes (*see* Fig. 2.25).

## **NERVES OF THE ORBIT**

These are:

- 1 Optic,
- 2 Oculomotor with ciliary ganglion,
- 3 Trochlear,
- 4 Branches of ophthalmic and maxillary divisions of the trigeminal,
- 5 Abducent, and
- 6 Sympathetic nerves.

Only optic nerve, ciliary ganglion and sympathetic nerves are described in this Chapter. III, IV and VI cranial nerves are described in Chapter 24.

#### **OPTIC NERVE**

The optic nerve is the nerve of sight. It is made up of the axons of cells in the ganglionic layer of the retina. It emerges from the eyeball 3 or 4 mm nasal to its posterior pole. It runs backwards and medially, and passes through the optic canal to enter the middle cranial fossa where it joins the optic chiasma.

The nerve is about 4 cm long, out of which 25 mm are intraorbital, 5 mm intracanalicular, and 10 mm intracranial. The entire nerve is enclosed in three meningeal sheaths. The subarachnoid space extends around the nerve up to the eyeball (Fig. 13.10).

#### Relations in the Orbit

- 1 At the apex of the orbit, the nerve is closely surrounded by the recti muscles. The ciliary ganglion lies between the optic nerve and the lateral rectus.
- 2 The central artery and vein of the retina pierce the optic nerve inferomedially about 1.25 cm behind the eyeball (Fig. 13.9).
- 3 The optic nerve is crossed superiorly by the ophthalmic artery, the nasociliary nerve and the superior ophthalmic vein.
- 4 The optic nerve is crossed inferiorly by the nerve to the medial rectus.
- 5 Near the eyeball, the nerve is surrounded by fat containing the ciliary vessels and nerves (*see* Fig. 19.2).

## Structure

- 1 There are about 1.2 million myelinated fibres in each optic nerve, out of which about 53% cross in the optic chiasma.
- 2 The optic nerve is not a nerve in the strict sense. It is actually a tract. It cannot regenerate after it is cut. Developmentally, the optic nerve and the retina are a direct prolongation of the brain.

#### CLINICAL ANATOMY

- The anastomoses between tributaries of facial vein and ophthalmic veins may result in spread of infection from the orbital and nasal regions to the cavernous sinus leading to its thrombosis.
- Optic neuritis is characterized by pain in and behind the eye on ocular movements and on pressure. The papilloedema is less but loss of vision is more. When the optic disc is normal as seen by an ophthalmoscope the same condition is called retrobulbar neuritis.
- The common causes are demyelinating diseases of the central nervous system, any septic focus in the teeth or paranasal sinuses, meningitis, encephalitis, syphilis, and even vitamin B deficiency.
- Optic nerve has no neurilemma sheath, and has no power of regeneration. It is a tract and not a nerve.
- Optic atrophy may be caused by a variety of diseases. It may be primary or secondary.

#### **CILIARY GANGLION**

Ciliary ganglion is a peripheral parasympathetic ganglion placed in the course of the oculomotor nerve. It lies near the apex of the orbit between the optic nerve and the tendon of the lateral rectus muscle. It has parasympathetic, sensory and sympathetic roots.

The parasympathetic root arises from the nerve to the inferior oblique (Fig. 13.11). It contains preganglionic fibres that begin in the *Edinger-Westphal nucleus*. The fibres relay in the ciliary ganglion. Postganglionic fibres arising in the ganglion pass through the short ciliary nerves and supply the sphincter pupillae and the ciliaris

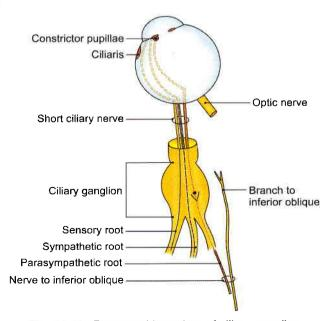

Fig. 13.11: Roots and branches of ciliary ganglion



muscle (see Table 1.3). These intraocular muscles are used in accommodation.

The *sensory root* comes from the nasociliary nerve. It contains sensory fibres for the eyeball. The fibres do not relay in the ganglion (Fig. 13.11).

The *sympathetic root* is a branch from the internal carotid plexus. It contains postganglionic fibres arising in the superior cervical ganglion (preganglionic fibres reach the ganglion from lateral horn of T1 spinal segment) which pass along internal carotid, ophthalmic and long ciliary arteries. They pass out of the ciliary ganglion without relay in the short ciliary nerves to supply the blood vessels of the eyeball. They also supply the dilator pupillae.

#### **Branches**

The ganglion gives off 8 to 10 short ciliary nerves which divide into 15 to 20 branches, and then pierce the sclera around the entrance of the optic nerve. They contain fibres from all the three roots of the ganglion.

#### LACRIMAL NERVE

This is the smallest of the three terminal branches of ophthalmic nerve (Fig. 13.12a). It enters the orbit through lateral part of superior orbital fissure and runs forwards along the upper border of lateral rectus muscle, in company with lacrimal artery. Anteriorly, it receives communication from zygomaticotemporal nerve, passes deep to the lacrimal gland, and ends in the lateral part of the upper eyelid.

The lacrimal nerve supplies the lacrimal gland, the conjunctiva and the upper eyelid. Its own fibres to the gland are sensory. The secretomotor fibres to the gland come from the greater petrosal nerve through its communication with the zygomaticotemporal nerve (see Table 1.3).

#### **FRONTAL NERVE**

This is the largest of the three terminal branches of the ophthalmic nerve (Figs 13.12a and b). It begins in the lateral wall of the anterior part of the cavernous sinus. It enters the orbit through the lateral part of the superior orbital fissure, and runs forwards on the superior surface of the levator palpebrae superioris. At the middle of the orbit, it divides into a small supratrochlear branch and a large supraorbital branch.

The *supratrochlear nerve* emerges from the orbit above the trochlea about one finger breadth from the median plane. It supplies the conjunctiva, the upper eyelid, and a small area of the skin of the forehead above the root of the nose (*see* Figs 2.5 and 2.22).

The *supraorbital nerve* emerges from the orbit through the supraorbital notch or foramen about two fingers breadth from the median plane. It divides into medial and lateral branches which runs upwards over the forehead and scalp. It supplies the conjunctiva, the central part of the upper eyelid, the *frontal air sinus* and the skin of the forehead and scalp up to the vertex, or even up to the lambdoid suture.



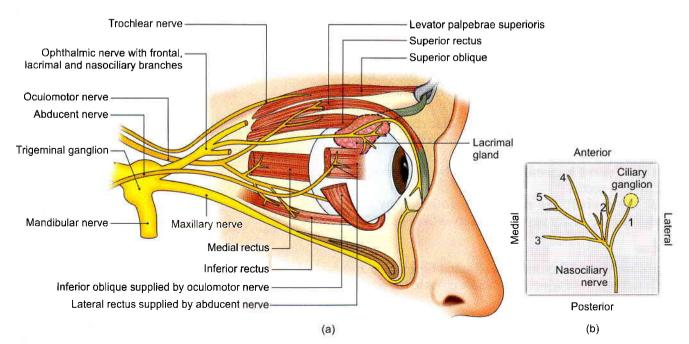

Figs 13.12a and b: (a) Branches of right ophthalmic nerve including III, IV, VI cranial nerves and the extraocular muscles, and (b) branches of nasociliary: 1. Branch to ciliary ganglion, 2. long ciliary, 3. posterior ethmoidal, 4. infratrochlear, and 5. anterior ethmoidal



#### **NASOCILIARY NERVE**

This is one of the terminal branches of the ophthalmic division of the trigeminal nerve (Fig. 13.12b). It begins in the lateral wall of the anterior part of the cavernous sinus. It enters the orbit through the middle part of the superior orbital fissure between the two divisions of the oculomotor nerve (Fig. 13.4). It crosses above the optic nerve from lateral to medial side along with ophthalmic artery and runs along the medial wall of the orbit between the superior oblique and the medial rectus. It ends at the anterior ethmoidal foramen by dividing into the infratrochlear and anterior ethmoidal nerves. Its branches are as follows.

- 1 A communicating branch to the ciliary ganglion forms the sensory root of the ganglion. It is often mixed with the sympathetic root (Fig. 13.12b).
- 2 Two or three *long ciliary nerves* run on the medial side of the optic nerve, pierce the sclera, and supply sensory nerves to the cornea, the iris and the ciliary body. They also carry sympathetic nerves to the dilator pupillae (Fig. 13.11).
- 3 The *posterior ethmoidal nerve* passes through the posterior ethmoidal foramen and supplies the ethmoidal and sphenoidal air sinuses.
- 4 The *infratrochlear nerve* is the smaller terminal branch of the nasociliary nerve given off at the anterior ethmoidal foramen. It emerges from the orbit below the trochlea for the tendon of the superior oblique and appears on the face above the medial angle of the eye. It supplies the conjunctiva, the lacrimal sac and caruncle, the medial ends of the eyelids and the upper half of the external nose (*see* Fig. 2.22).
- 5 The anterior ethmoidal nerve is the larger terminal branch of the nasociliary nerve. It leaves the orbit by passing through the anterior ethmoidal foramen. It appears, for a very short distance, in the anterior cranial fossa, above the cribriform plate of the ethmoid bone. It then descends into the nose through a slit at the side of the anterior part of the crista galli. In the nasal cavity, it lies deep to the nasal bone. It gives off two internal nasal branches, medial and lateral to the mucosa of the nose. Finally, it emerges at the lower border of the nasal bone as the external nasal nerve which supplies the skin of the lower half of the nose.

## INFRAORBITAL NERVE

It is the continuation of the maxillary nerve. It enters the orbit through the *inferior orbital fissure*. It then runs forwards on the floor of the orbit or the roof of the maxillary sinus, at first in the *infraorbital groove* and then in the *infraorbital canal* remaining outside the periosteum of the orbit. It emerges on the face through the *infraorbital foramen* and terminates by dividing into

palpebral, nasal and labial branches (see Fig. 2.22). The nerve is accompanied by the infraorbital branch of the third part of the maxillary artery and the accompanying vein.

#### **Branches**

- 1 The *middle superior alveolar nerve* arises in the infraorbital groove, runs in the lateral wall of the maxillary sinus, and supplies the upper premolar teeth.
- 2 The *anterior superior alveolar nerve* arises in the infraorbital canal, and runs in a sinuous canal having a complicated course in the anterior wall of the maxillary sinus. It supplies the upper incisor and canine teeth, the maxillary sinus, and the anteroinferior part of the nasal cavity where it communicates with branches of anterior ethmoidal and anterior palatine nerves (*see* Fig. 15.16).
- 3 *Terminal branches palpebral, nasal and labial* supply a large area of skin on the face. They also supply the mucous membrane of the upper lip and cheek (*see* Fig. 2.22).

## ZYGOMATIC NERVE

It is a branch of the maxillary nerve, given off in the pterygopalatine fossa. It enters the orbit through the lateral end of the inferior orbital fissure, and runs along the lateral wall, outside the periosteum, to enter the zygomatic bone. Just before or after entering the bone it divides into its two terminal branches, the zygomaticofacial and zygomaticotemporal nerves which supply the skin of the face and of the anterior part of the temple (see Fig. 2.22). The communicating branch to the lacrimal nerve, which contains secretomotor fibres to the lacrimal gland, arises from the zygomaticotemporal nerve, and runs in the lateral wall of the orbit (see Chapter 2).

## SYMPATHETIC NERVES OF THE ORBIT

Sympathetic nerves arise from the internal carotid plexus and enter the orbit through the following sources.

- 1 The dilator pupillae of the iris is supplied by sympathetic nerves that pass through the ophthalmic nerve, the nasociliary nerve, and its long ciliary branches.
- **2** Other sympathetic nerves enter the orbit as follows:
  - a. A plexus surrounds the ophthalmic artery.
  - b. A direct branch from the internal carotid plexus passes through the superior orbital fissure and joins the ciliary ganglion.
  - c. Other filaments pass along the oculomotor, trochlear, abducent, and ophthalmic nerves. All these sympathetic nerves are vasomotor in function.



## BRANCHES OF OPHTHALMIC DIVISION OF TRIGEMINAL NERVE

Following are the branches of ophthalmic division of trigeminal nerve.

1 Frontal Supratrochlear

Supraorbital

2 Nasociliary Branch to ciliary ganglion

2–3 long ciliary nerves
Posterior ethmoidal
Infratrochlear
Anterior ethmoidal

3 Lacrimal Branch to the upper eyelid and

secretomotor fibres to lacrimal gland.

## **Mnemonics**

## Extraocular muscles; cranial nerve innervation "LR6SO4 rest 3"

Lateral rectus by VI Superior oblique by IV

**Rest** are by **III** cranial nerve, i.e. levator palpebrae superioris, superior rectus, medial rectus, inferior rectus and inferior oblique.

## FACTS TO REMEMBER

- Levator palpebrae superioris is partly supplied by III nerve and partly by sympathetic fibres
- Central artery of retina is an end artery.
- Nerve supply of extraocular muscles is LR6, SO4, Rest (levator palpebrae sup., SR, MR, IR and IO) by 3.

- Edinger Westphal is the nucleus for the supply of ciliaris muscles and constrictor pupillae muscles.
   The fibres supply these muscles after relaying in the ciliary ganglion.
- Elevation and depression of the cornea occurs around a transverse axis.
- Adduction and abduction of the cornea takes place around a vertical axis.
- Intortion and extortion occurs around an anteroposterior axis.

#### CLINICOANATOMICAL PROBLEM

A hypertensive and diabetic lady with high cholesterol and lipids develops sudden blindness in her right eye.

- What has caused blindness in this particular case?
- Name the other end arteries in the body.

Ans: Hypertension cause atheromatous changes in the arteries. Most of the nervous layers of retina are supplied by a single "end artery" with no anastomoses with any other artery. This artery is also vulnerable to blockage due to various changes in blood chemistry. If it gets blocked, the result is blindness of that eye.

Other end arteries are:

- · Labyrinthine artery for the inner ear
- Coronary arteries are functional end arteries though these do anastomose
- Central branches of cerebral arteries
- Segmental branches of the kidney and spleen

## MULTIPLE CHOICE QUESTIONS

- 1. Which nucleus is related to ciliary ganglion?
  - a. Superior salivatory b. Lacrimatory
  - c. Inferior salivatory d. Edinger-Westphal
- **2.** Ophthalmic artery is a branch of which of the following artery?
  - a. Internal carotid
- b. External carotid
- c. Maxillary
- d. Vertebral
- 3. Supraorbital artery is a branch of:
  - a. Maxillary
- b. External carotid
- c. Ophthalmic
- d. Internal carotid
- 4. Which of the following is true about ocular muscles?
  - a. Medial rectus is supplied by III nerve
  - b. Superior oblique turns the centre of cornea upwards and laterally

- c. Inferior oblique arises from medial wall of the orbit
- d. Lateral rectus is supplied by IV nerve.
- **5.** Which nerve does not transverse the middle part of superior orbital fissure?
  - a. Two divisions of III nerve
  - b. Frontal nerve
  - c. VI nerve
  - d. Nasociliary nerve
- 6. Which out of the following arteries is an end-artery?
  - a. Lacrimal artery
  - b. Zygomaticotemporal
  - c. Central artery of retina
  - d. Anterior ethmoidal artery

#### ANSWERS

1. d 2. a 3. c 4. a 5. b 6. c





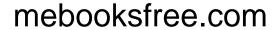

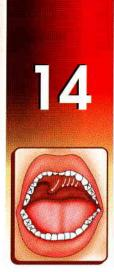

# **Mouth and Pharynx**

At times it is better to keep your mouth shut and let people wonder if you are a foot than to open it and remove all their doubts

—James Sinclaire

#### INTRODUCTION

Oral cavity is used for ingestion of food and fluids. It is continued posteriorly into the oropharynx, the middle part of the muscular pharynx. In its upper part opens the posterior part of the nasal cavity and the inlet of larynx opens into its lower part. Roof of oral cavity is formed by the hard and the soft palates. Biggest occupant of the oral cavity is the tongue, described in Chapter 17. The cavity also contains thirty-two teeth in an adult.

#### **IDENTIFICATION**

Identify the structures in your own oral cavity. These are the vestibule, lips, cheeks, oral cavity proper and teeth.

#### **Oral Cavity**

The oral or mouth cavity is divided into an outer, smaller portion, the vestibule, and an inner larger part, the oral cavity proper.

#### Vestibule

- 1 The vestibule of the mouth is a narrow space bounded externally by the lips and cheeks, and internally, by the teeth and gums.
- 2 It communicates:
  - a. With the exterior through the oral fissure.
  - b. With the mouth open it communicates freely with the oral cavity proper. Even when the teeth are occluded a small communication remains behind the third molar tooth.
- 3 The parotid duct opens on the inner surface of the cheek opposite the crown of the upper second molar tooth (Fig. 14.1). Numerous labial and buccal glands (mucous) situated in the submucosa of the lips and cheeks open into the vestibule. Four or five molar

- glands (mucous), situated on the buccopharyngeal fascia also open into the vestibule.
- 4 Except for the teeth, the entire vestibule is lined by mucous membrane. The mucous membrane forms median folds that pass from the lips to the gums, and are called the *frenula of the lips*.

#### CLINICAL ANATOMY

- The papilla of the parotid duct in the vestibule of the mouth provides access to the parotid duct for the injection of the radiopaque dye to locate calculi in the duct system or the gland (Fig. 14.1).
- Koplik's spots are seen as white pin point spots around the opening of the parotid duct in measles.
   These are diagnostic of the disease.

#### LIDS

- 1 The lips are fleshy folds lined externally by skin and internally by mucous membrane. The *mucocutaneous junction* lines the 'edge' of the lip, part of the mucosal surface is also normally seen.
- **2** Each lip is *composed* of:
  - a. Skin.
  - b. Superficial fascia.
  - c. The orbicularis oris muscle.
  - d. The submucosa, containing mucous labial glands and blood vessels.
  - e. Mucous membrane.
- 3 The lips bound the *oral fissure*. They meet laterally at the angles of the mouth. The inner surface of each lip is supported by a *frenulum* which ties it to the gum. The outer surface of the upper lip presents a median vertical groove, the philtrum.
- 4 *Lymphatics* of the central part of the lower lip drain to the submental nodes; the lymphatics from the rest of the lower lip pass to the submandibular nodes.



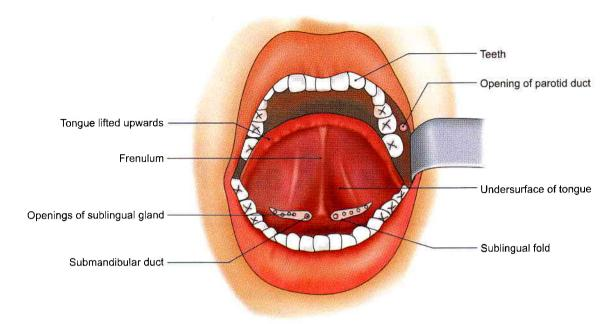

Fig. 14.1: Interior of the mouth cavity

## Cheeks (buccae)

- 1 The cheeks are fleshy flaps, forming a large part of each side of the face. They are continuous in front with the lips, and the junction is indicated by the *nasolabial sulcus* (*furrow*) which extends from the side of the nose to the angle of the mouth.
- **2** Each cheek is *composed of:* 
  - a. Skin.
  - b. Superficial fascia containing some facial muscles, the parotid duct, mucous molar glands, vessels and nerves.
  - c. The buccinator covered by buccopharyngeal fascia and pierced by the parotid duct.
  - d. Submucosa, with mucous buccal glands.
  - e. Mucous membrane.
- 3 The *buccal pad of fat* is best developed in infants. It lies on the buccinator partly deep to the masseter and partly in front of it.
- 4 The *lymphatics* of the cheek drain chiefly into the submandibular and preauricular nodes, and partly also to the buccal and mandibular nodes.

#### **Oral Cavity Proper**

1 It is *bounded* anterolaterally by the teeth, the gums and the alveolar arches of the jaws. The roof is formed by the hard palate and the soft palate. The *floor* is occupied by the tongue posteriorly, and presents the sublingual region anteriorly, below the tip of the tongue. Posteriorly, the cavity communicates with the pharynx through the *oropharyngeal isthmus* (*isthmus of fauces*) which is bounded superiorly by the soft palate, inferiorly by the tongue, and on each side by the palatoglossal arches.

- 2 The sublingual region presents the following features.
  - a. In the median plane, there is a fold of mucosa passing from the inferior aspect of the tongue to the floor of the mouth. This is the *frenulum* of the tongue (*see* Fig. 17.2).
  - b. On each side of the frenulum, there is a *sublingual* papilla. On the summit of this papilla, there is the opening of submandibular duct.
  - c. Running laterally and backwards from the *sublingual papilla*, there is the sublingual fold which overlies the sublingual gland. A few sublingual ducts open on the edge of this fold.
- 3 Lymphatics from the anterior part of the floor of the mouth pass to the submental nodes. Those from the hard palate and soft palate pass to the retropharyngeal and upper deep cervical nodes. The gums and the rest of the floor drain into the submandibular nodes.

## Gums (gingivae)

- 1 The gums are the soft tissues which envelop the alveolar processes of the upper and lower jaws and surround the necks of the teeth. These are composed of dense fibrous tissue covered by stratified squamous epithelium.
- 2 Each gum has two parts:
  - a. The free part surrounds the neck of the tooth like a collar.
  - b. The *attached part* is firmly fixed to the alveolar arch of the jaw. The fibrous tissue of the gum is continuous with the periosteum lining the alveoli (periodontal membrane).
- 3 Nerve supply of guns is shown in Table 14.1.



Table	14.1:	Nerve	supply	y of gums
-------	-------	-------	--------	-----------

Upper gums	Nerve Supply
Labial side ( <i>see</i> Fig. 15.16)	Posterior, middle and anterior superior alveolar nerves (V2)
Lingual side (see Figs 15.6 and 15.11)	Anterior palatine and nasopalatine nerves (from pterygopalatine ganglion)
Lower gums	
Labial side	Buccal branch of mandibular

and incisive branch of mental

nerve (V3)

Lingual side Lingual nerve (V3)

3 *Lymphatics* of the upper gums pass to the submandibular nodes. The anterior part of the lower gums drains into the submental nodes, whereas the posterior part drains into the submandibular nodes.

#### CLINICAL ANATOMY

Ludwig's angina is the cellulitis of the floor of the mouth. The tongue is forced upwards leading to swelling both below the chin and within the mouth. The disease is usually caused due to a carious molar tooth.

#### Teeth

The teeth form part of the masticatory apparatus and are fixed to the jaws. In man, the teeth are replaced only once (diphyodont) in contrast with non-mammalian vertebrates where teeth are constantly replaced throughout life (polyphyodont). The teeth of the first set (dentition) are known as milk, or deciduous teeth, and the second set, as permanent teeth.

The deciduous teeth are 20 in number. In each half of each jaw, there are two incisors, one canine, and two molars (Fig. 14.2a).

The permanent teeth are 32 in number, and consist of two incisors (Latin to cut) one canine (Latin dog) two premolars (Latin millstone) and three molars in each half of each jaw (Fig. 14.2b).

## Parts of a Tooth

Each tooth has three parts:

- 1 A *crown*, projecting above or below the gum.
- 2 A root, embedded in the jaw beneath the gum.
- 3 A neck, between the crown and root and surrounded by the gum (Fig. 14.3).

#### Structure

Structurally, each tooth is composed of:

- 1 The pulp in the centre
- **2** The dentine surrounding the pulp.



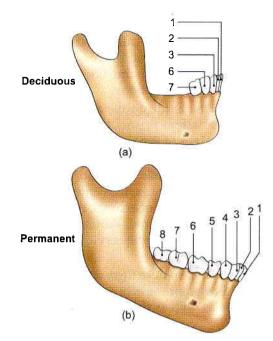

Figs 14.2a and b: Deciduous and permanent teeth (a) and (b): 1. Central incisor, 2. lateral incisor, 3. canine, 4. 1st premolar, 5. 2nd premolar, 6. 1st molar, 7. 2nd molar, and 8. 3rd molar

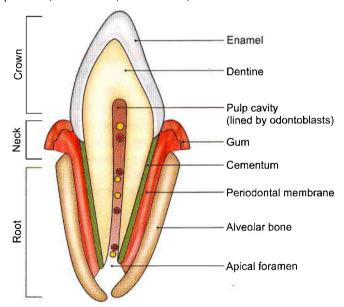

Fig. 14.3: Parts of a tooth

- 3 The enamel covering the projecting part of dentine, or crown.
- 4 The cementum surrounding the embedded part of the dentine.
- 5 The periodontal membrane.

The *pulp* is loose fibrous tissue containing vessels, nerves and lymphatics, all of which enter the pulp cavity through the apical foramen. The pulp is covered by a layer of tall columnar cells, known as odontoblasts which are capable of replacing dentine any time in life.



The *dentine* is a calcified material containing spiral tubules radiating from the pulp cavity. Each tubule is occupied by a protoplasmic process from one of the odontoblasts. The calcium and organic matter are in the same proportion as in bone.

The enamel is the hardest substance in the body. It is made up of crystalline prisms lying roughly at right angles to the surface of the tooth.

The cementum resembles bone in structure, but like enamel and dentine it has no blood supply, nor any nerve supply. Over the neck, the cementum commonly overlaps the cervical end of enamel; or, less commonly, it may just meet the enamel. Rarely, it stops short of the enamel (10%) leaving the cervical dentine covered only by gum.

The *periodontal membrane* (*ligament*) holds the root in its socket. This membrane acts as a periosteum to both the cementum as well as the bony socket.

## Form and Function (crowns and roots)

- 1 The shape of a tooth is adapted to its function. The incisors are cutting teeth, with chisel-like crowns. The upper and lower incisors overlap each other like the blades of a pair of scissors. The canines are holding and tearing teeth, with conical and rugged crowns. These are better developed in carnivores. Each premolar has two cusps and is, therefore, also called a bicuspid tooth. The molars are grinding teeth, with square crowns, bearing four or five cusps on their crowns.
- 2 The incisors, canines and premolars have single roots, with the exception of the first upper premolar which has a bifid root. The upper molars have three roots, of which two are lateral and one is medial. The lower molars have only two roots, an anterior and a posterior.

#### Eruption of Teeth

The deciduous teeth begin to erupt at about the sixth month, and all get erupted by the end of the second year or soon after. The teeth of the lower jaw erupt slightly earlier than those of the upper jaw. The approximate ages of eruption are given in Table 14.2. Blood supply of teeth—Both upper and lower are supplied by branches of maxillary artery.

#### Nerve Supply of Teeth

The pulp and periodontal membrane have the same nerve supply which is as follows:

The *upper teeth* are supplied by the posterior superior alveolar, middle superior alveolar, and the anterior superior alveolar nerves (maxillary nerve).

The *lower teeth* are supplied by the inferior alveolar nerve (mandibular nerve) (Fig. 14.4).

## Table 14.2: Usual time of eruption of teeth and time of shedding of deciduous teeth

Tooth	Eruption time	Shedding time
Deciduous (Fig. 14.2a)		
Medial incisor	6-8 months	6-7 years
Lateral incisor	8-10 months	7-8 years
First molar	12-16 months	8-9 years
Canine	16-20 months	10-12 years
Second molar	20-24 months	10-12 years
Permanent (Fig. 14 9h)		

remanent (rig. 14.20)	
First molar	6-7 years
Medial incisor	7-8 years
Lateral incisor	8-9 years
First premolar	10-11 years
Second premolar	11-12 years
Canine	12-13 years
Second molar	13-14 years
Third molar	17-25 years

## STAGES OF DEVELOPMENT OF DECIDUOUS TEETH

- 1 By 6th week of development, the epithelium covering the convex border of alveolar process of upper and lower jaws become thickened to form C-shaped dental lamina, which projects into the underlying mesoderm.
- 2 Dental laminae of upper and lower jaws develop 10 centres of proliferation from which dental buds grow into underlying mesenchyme. This is the bud stage (Figs 14.5a and b)
- 3 The deeper enlarged parts of the tooth bud is called enamel organ.
- 4 The enamel organ of dental bud is invaginated by mesenchyme of dental papilla making it cap shaped. This is the *cap stage* (Fig. 14.5c).

The dental papilla together with enamel organ is known as the tooth germ. The cell of enamel organ adjacent to dental papilla cells get columnar and are known as ameloblasts.

The mesenchymal cells now arrange themselves along the ameloblasts and are called odontoblasts. The two cell layers are separated by a basement membrane. The rest of the mesenchymal cells form the "pulp of the tooth". This is the bell stage (Fig. 14.5d).

Now ameloblasts lay enamel on the outer aspect, while odontoblasts lay dentine on the inner aspect. Later ameloblasts disappear while odontoblasts remain.

The root of the tooth is formed by laying down of layers of dentine, narrowing the pulp space to a canal for the passage of nerve and blood vessels only (Fig. 14.5e). The dentine in the root is covered by mesenchymal cells which differentiate into cementoblasts for laying down the cementum. Outside this is the periodontal ligament connecting root to the socket in the bone.



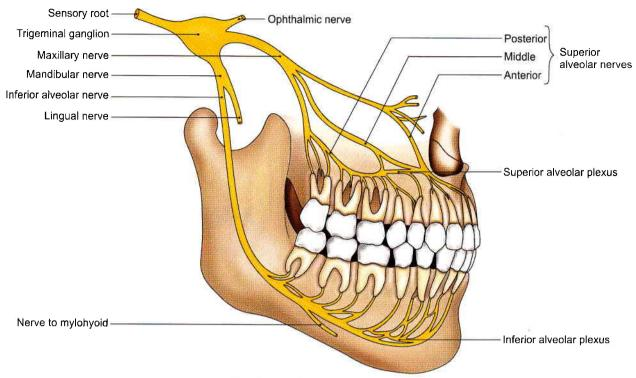

Fig. 14.4: Nerve supply of teeth

Ectoderm forms enamel of tooth. Neural crest cells form dentine, dental pulp, cementum and periodontal ligament.

Formation of permanent teeth: These develop from the dental buds arising from the dental lamina and lie on the medial side of each developing milk tooth.

## CLINICAL ANATOMY

- Being the hardest and chemically the most stable tissues in the body, the teeth are selectively preserved after death and may be fossilized. Because of this, the teeth are very helpful in medicolegal practice for identification of otherwise unrecognizable dead bodies. The teeth also provide by far the best data to study evolutionary changes and the relationship between ontogeny and phylogeny.
- In scurvy (caused by deficiency of vitamin C), the gums are swollen and spongy, and bleed on touch. In gingivitis, the edges of the gums are red and bleed easily.
- · Improper oral hygiene may cause gingivitis and suppuration with pocket formation between the teeth and gums. This results in a chronic pus discharge at the margin of the gums. The condition is known as pyorrhoea alveolaris (chronic periodontitis). Pyorrhoea is common cause of foul breath for which the patient hardly ever consults a dentist because the condition is painless.

- Decalcification of enamel and dentine with consequent softening and gradual destruction of the tooth is known as dental caries. A caries tooth is tender on mastication.
- Infection of apex of root (apical abscess) occurs only when the pulp is dead. The condition can be recognized in a good radiograph.
- Irregular dentition is common in rickets and the upper permanent incisors may be notched, the notching corresponds to a small segment of a large circle. In congenital syphilis, also the same teeth are notched, but the notching corresponds to a large segment of a small circle (Hutchinson's teeth).
- The third molar teeth also called wisdom teeth usually erupt between 18 and 20 years. These may not erupt normally due to less space and may get impacted causing enormous pain.
- Time of eruption of the teeth helps in assessing the age of the person.
- The upper canine teeth are called as the "eye teeth" as these have long roots which reach up to the medial angle of the eye. Infection of these roots may spread in the facial vein and even lead to thrombosis of the cavernous sinus.
- The upper teeth need separate injections of the anaesthetic on both the buccal and palatal surfaces of the maxillary process just distal to the tooth. The thin layer of bone permits rapid diffusion of the drug up to the tooth.





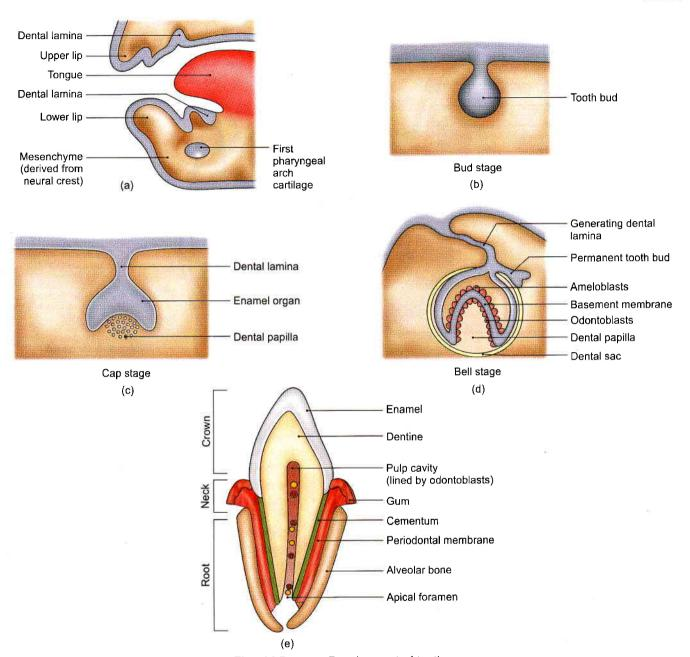

Figs 14.5a to e: Development of tooth

## HARD AND SOFT PALATES

## DISSECTION

Cut through the centre of the frontal bone, internasal suture, intermaxillary sutures, chin, hyoid bone, thyroid, cricoid and tracheal cartilages; carry the incision through the septum of nose, nasopharynx, tongue, and both the palates.

Cut through the centre of the remaining occipital bone and cervical vertebrae. This will complete the *sagittal* section of head and neck.

Hard palate: Strip the mucoperiosteum of hard palate. Soft palate: Remove the mucous membrane of the soft palate in order to identify its muscles. Also remove the mucous membrane over palatoglossal and palatopharyngeal arches and salpingopharyngeal fold to visualise the subjacent muscles.

#### HARD PALATE

It is a partition between the nasal and oral cavities. Its anterior two-thirds are formed by the palatine processes of the maxillae; and its posterior one-third by the horizontal plates of the palatine bones (Fig. 14.6).



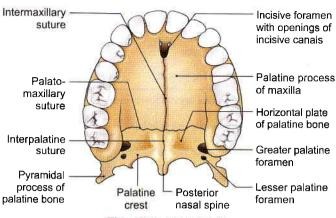

Fig. 14.6: Hard palate

The *anterolateral margins* of the palate are continuous with the alveolar arches and gums.

The *posterior margin* gives attachment to the soft palate.

The *superior surface* forms the floor of the nose.

The *inferior surface* forms the roof of the oral cavity.

#### Vessels and Nerves

Arteries: Greater palatine branch of maxillary artery (see Figs 6.6 and 6.7).

Veins: Drain into the pterygoid plexus of veins.

*Nerves:* Greater palatine and nasopalatine branches of the pterygopalatine ganglion suspended by the maxillary nerve.

*Lymphatics:* The lymphatics drain mostly to the upper deep cervical nodes and partly to the retropharyngeal nodes.

#### **SOFT PALATE**

It is a movable, muscular fold, suspended from the posterior border of the hard palate.

It separates the nasopharynx from the oropharynx, and is often looked upon as traffic controller at the crossroads between the food and air passages (Fig. 14.7).

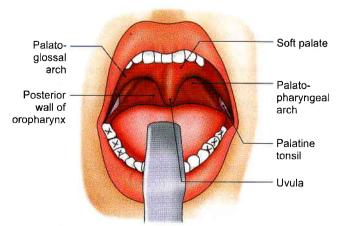

Fig. 14.7: Soft palate with palatine tonsils

The soft palate has two surfaces, anterior and posterior; and two borders, superior and inferior.

The *anterior (oral) surface* is concave and is marked by a median raphe.

The posterior surface is convex, and is continuous superiorly with the floor of the nasal cavity.

The *superior border* is attached to the posterior border of the hard palate, blending on each side with the pharynx (Fig. 14.9).

The inferior border is free and bounds the pharyngeal isthmus. From its middle, there hangs a conical projection, called the uvula (Fig. 14.7). From each side of the base of the uvula (Latin *small grape*) two curved folds of mucous membrane extend laterally and downwards. The anterior fold is called the *palatoglossal arch* or anterior pillar of fauces. It contains the palatoglossus muscle and reaches the side of the tongue at the junction of its oral and pharyngeal parts. This fold forms the lateral boundary of the oropharyngeal isthmus or isthmus of fauces. The posterior fold is called the *palatopharyngeal* arch or posterior pillar of fauces. It contains the palatopharyngeus muscle. It forms the posterior boundary of the tonsillar fossa, and merges inferiorly with the lateral wall of the pharynx.

#### Structure

The soft palate is a fold of muçous membrane containing the following parts:

The palatine aponeurosis which is the flattened tendon of the tensor veli palatini forms the fibrous basis of the palate. Near the median plane, the aponeurosis splits to enclose the musculus uvulae.

The levator veli palatini and the palatopharyngeus lie on the superior surface of the palatine aponeurosis.

The palatoglossus lies on the inferior or anterior surface of the palatine aponeurosis.

Numerous mucous glands, and some taste buds are present.

#### Muscles of the Soft Palate

They are as follows:

- 1 Tensor palati (tensor veli palatini) (Figs 14.8a and b).
- **2** Levator palati (levator veli palatini).
- 3 Musculus uvulae.
- 4 Palatoglossus.
- 5 Palatopharyngeus (Fig. 14.14). Details of the muscles are given in Table 14.3.

## **Nerve Supply**

1 Motor nerves. All muscles of the soft palate except the tensor veli palatini are supplied by the pharyngeal plexus. The fibres of this plexus are derived from the cranial part of the accessory nerve through the vagus. The tensor veli palatini is supplied by the mandibular nerve.





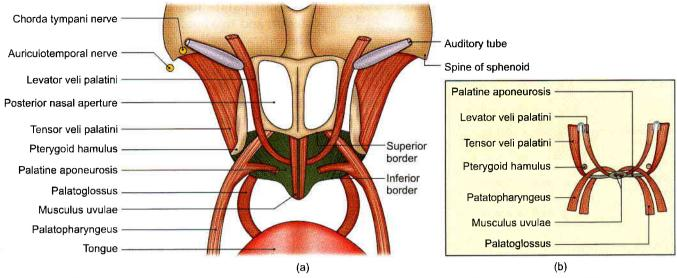

Figs. 14.8a and b: (a) Attachment of the muscles of the soft palate, and (b) muscles of soft palate

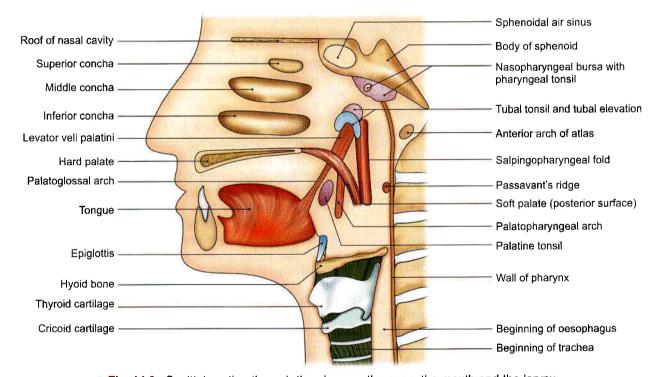

Fig. 14.9: Sagittal section through the pharynx, the nose, the mouth and the larynx

- 2 General sensory nerves are derived from:
  - a. The middle and posterior lesser palatine nerves, which are branches of the maxillary nerve through the pterygopalatine ganglion (*see* Fig. 15.16).
  - b. The glossopharyngeal nerve.
- 3 Special sensory or gustatory nerves carrying taste sensations from the oral surface are contained in the lesser palatine nerves. The fibres travel through the greater petrosal nerve to the geniculate ganglion of the facial nerve and from there to the nucleus of the tractus solitarius (Flow chart 14.1).
- 4 Secretomotor nerves are also contained in the lesser palatine nerves. They are derived from the superior salivatory nucleus and travel through the greater petrosal nerve (Flow chart 14.2).

## Passavant's Ridge

Some of the upper fibres of the palatopharyngeus pass circularly deep to the mucous membrane of the pharynx, and form a sphincter internal to the superior constrictor. These fibres constitute Passavant's muscle which on contraction raises a ridge called the



	 Table 14.3: Muscles of the soft palate				
M	uscle	Origin	Insertion	Actions	
1.	Tensor veli palatini This is a thin, triangular muscle (Fig. 14.8)	<ul> <li>a. Lateral side of auditory tube</li> <li>b. Adjoining part of the base of the skull (greater wing and scaphoid fossa of sphenoid bone)</li> </ul>	Muscle descends, converges to form a delicate tendon which winds round the pterygoid hamulus, passes through the origin of the buccinator, and flattens out to form the palatine aponeurosis.  Aponeurosis is attached to:  a. Posterior border of hard palate b. Inferior surface of palate behind the palatine crest	<ul> <li>a. Tightens the soft palate, chiefly the anterior part</li> <li>b. Opens the auditory tube to equalize air pressure between the middle ear and the nasopharynx</li> </ul>	
2.	Levator veli palatini This is a cylindrical muscle that lies deep to the tensor veli palatini	<ul> <li>a. Inferior aspect of auditory tube</li> <li>b. Adjoining part of inferior surface of petrous temporal bone</li> </ul>	Muscle enters the pharynx by passing over the upper concave margin of the superior constrictor, runs downwards and medially and spreads out in the soft palate. It is inserted into the upper surface of the palatine aponeurosis	<ul><li>a. Elevates soft palate and closes the pharyngeal isthmus</li><li>b. Opens the auditory tube, like the tensor veli palatini</li></ul>	
3.	Musculus uvulae This is a longitudinal strip placed on each side of the median plane, within the palatine aponeurosis	a. Posterior nasal spine     b. Palatine aponeurosis	Mucous membrane of uvula	Pulls up the uvula	
4.	Palatoglossus	Oral surface of palatine aponeurosis	Descends in the palatoglossal arch, to the side of the tongue at the junction of its oral and pharyngeal parts	Pulls up the root of the tongue, approximates the palatoglossal arches, and thus closes the oropharyngeal isthmus	
5.	Palatopharyngeus It consists of two fasciculi that are separated by the levator veli palatini (also see Passavant's ridge)	•	Descends in the palatopharyngeal arch and spreads out to form the greater part of longitudinal muscle coat of pharynx. It is inserted into:  a. Posterior border of the lamina of the thyroid cartilage  b. Wall of the pharynx and its median raphe	Pulls up the wall of the pharynx and shortens it during swallowing	

Passavant's ridge on the posterior wall of the nasopharynx. When the soft palate is elevated it comes in contact with this ridge, the two together closing the pharyngeal isthmus between the nasopharynx and the oropharynx.

## Morphology of Palatopharyngeus

In mammals with an acute sense of smell, the epiglottis lies above the level of the soft palate, and is supported by two vertical muscles (stylopharyngeus and salpingopharyngeus) and by a sphincter formed by palatopharyngeus. The palatopharyngeal sphincter clasps the inlet of the larynx.

In man, the larynx descends and pulls the sphincter downwards leading to the formation of the human palatopharyngeus muscle. However, some fibres of the sphincter are left behind and form a sphincter inner to the superior constrictor at the level of the hard palate. These fibres constitute Passavant's muscle. Passavant's muscle is best developed in cases of cleft palate, as this compensates to some extent for the deficiency in the palate.

## Movements and Functions of the Soft Palate

The palate controls two gates, upper air way or the pharyngeal isthmus and the upper food way or oropharyngeal isthmus. The upper air way crosses the upper food way (Fig. 14.10). The soft palate can completely close them, or can regulate their size according to requirements. Through these movements, the soft palate plays an important role in chewing, swallowing, speech, coughing, sneezing, etc. A few specific roles are given below.

1 It isolates the mouth from the oropharynx during chewing, so that breathing is unaffected.



## Flow chart 14.1: Gustatory nerves



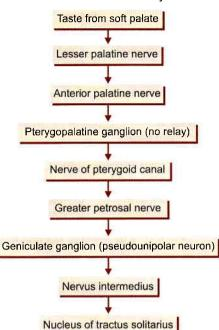

- 2 It separates the oropharynx from the nasopharynx by locking Passavant's ridge during the second stage of swallowing, so that food does not enter the nose.
- 3 By varying the degree of closure of the pharyngeal isthmus, the quality of voice can be modified and various consonants are correctly pronounced.
- 4 During sneezing, the blast of air is appropriately divided and directed through the nasal and oral cavities without damaging the narrow nose. Similarly during coughing, it directs air and sputum into the mouth and not into the nose (Fig. 14.10).

### **Blood Supply**

#### Arteries

- 1 Greater palatine branch of maxillary artery (see Fig. 6.6).
- **2** Ascending palatine branch of facial artery.
- 3 Palatine branch of ascending pharyngeal artery (Fig. 14.16).

#### Vaine

They pass to the pterygoid and tonsillar plexuses of veins.

## Lymphatics

Drain into the upper deep cervical and retropharyngeal lymph nodes.

## **DEVELOPMENT OF PALATE**

The premaxilla or primitive palate carrying upper four incisor teeth is formed by the fusion of medial nasal folds, which are folds of frontonasal process.

#### Flow chart 14.2: Secretomotor nerves



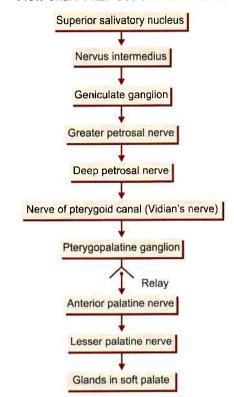

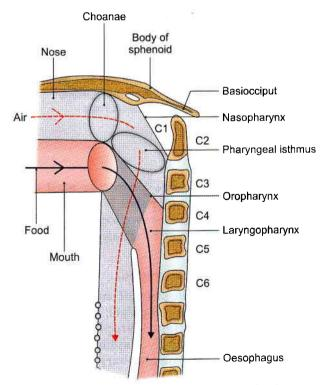

Fig. 14.10: Crossing of upper airway and upper food passages

The rest of the palate is formed by the shelf-like palatine processes of maxilla and horizontal plates of palatine bone. Most of the palate gets ossified to form



the hard palate. The unossified posterior part of fused palatal processes forms the soft palate.

#### **STRUCTURE**

Soft palate comprises epithelium, connective tissue and muscles. Epithelium is from the ectoderm of maxillary process. The muscles are derived from 1st, 4th and 6th branchial arches and accordingly are innervated by mandibular and vagoaccessory complex.

#### CLINICAL ANATOMY

- Cleft palate is a congenital defect caused by nonfusion of the right and left palatal processes. It may be of different degrees. In the least severe type, the defect is confined to the soft palate. In the most severe cases, the cleft in the palate is continuous with harelip (Fig. 14.11).
- Paralysis of the soft palate in lesions of the vagus nerve produces:
  - a. Nasal regurgitation of liquids
  - b. Nasal twang in voice
  - c. Flattening of the palatal arch
  - d. Deviation of uvula to normal side (Fig. 14.12).



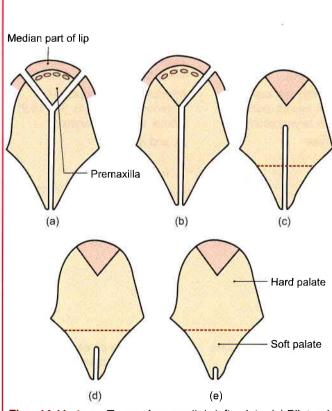

**Figs. 14.11a to e:** Types of congenital cleft palate: (a) Bilateral complete, (b) unilateral complete cleft palate, (c) partial midline cleft, (d) cleft of soft palate, and (e) bifid uvula



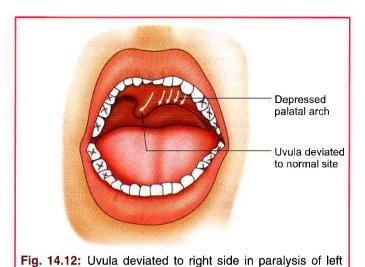

## **PHARYNX**

#### DISSECTION

Identify the structures in the interior of three parts of pharynx, i.e. nasopharynx, oropharynx and laryngopharynx. Clean the surfaces of buccinator muscle and adjoining superior constrictor muscles by removing connective tissue and buccopharyngeal fascia over these muscles. Detach the medial pterygoid muscle from its origin and reflect it downwards. This will expose the superior constrictor muscle completely.

#### Introduction

vagus nerve

The pharynx (Latin *throat*) is a wide muscular tube, situated behind the nose, the mouth and the larynx. Clinically, it is a part of the upper respiratory passages where infections are common. The upper part of the pharynx transmits only air, the lower part (below the inlet of the larynx), only food, but the middle part is a common passage for both air and food (Figs 14.9 and 14.10).

## **Dimensions of Pharynx**

Length: About 12 cm.

#### Width:

- 1 Upper part is widest (3.5 cm) and noncollapsible
- 2 Middle part is narrow
- 3 The lower end is the narrowest part of the gastro-intestinal tract (except for the appendix).

#### **Boundaries**

#### Superiorly

Base of the skull, including the posterior part of the body of the sphenoid and the basilar part of the occipital bone, in front of the pharyngeal tubercle.



### Inferiorly

The pharynx is continuous with the oesophagus at the level of the sixth cervical vertebra, corresponding to the lower border of the cricoid cartilage.

## **Posteriorly**

The pharynx glides freely on the prevertebral fascia which separates it from the cervical vertebral bodies.

## Anteriorly

It communicates with the nasal cavity, the oral cavity and the larynx. Thus the anterior wall of the pharynx is incomplete.

### On each side

- 1 The pharynx is attached to:
  - a. Medial pterygoid plate
  - b. Pterygomandibular raphe
  - c. Mandible
  - d. Tongue
  - e. Hyoid bone
  - f. Thyroid and cricoid cartilages.
- 2 It communicates on each side with the middle ear cavity through the auditory tube.

- 3 The pharynx is related on either side to:
  - a. The styloid process and the muscles attached to it.
  - The common carotid, internal carotid, and external carotid arteries, and the cranial nerves related to them.

## Parts of the Pharynx

The cavity of the pharynx is divided into:

- 1 The nasal part, nasopharynx (Fig. 14.9)
- 2 The oral part, oropharynx (Table 14.3)
- 3 The laryngeal part, laryngopharynx (Fig 14.18). Comparison between nosopharynx, oropharynx and laryngopharynx shown in Table 14.4.

### WALDEYER'S LYMPHATIC RING

In relation to the naso-oropharyngeal isthmus, there are several aggregations of lymphoid tissue that constitute Waldeyer's lymphatic ring (Fig. 14.13). The most important aggregations are the right and left palatine tonsils usually referred to simply as the tonsils. Posteriorly and above, there is the nasopharyngeal tonsil; laterally and above, there are the tubal tonsils, and inferiorly, there is the lingual tonsil over the posterior part of the dorsum of the tongue.

T that silver I	able 14.4: Comparison between	en nasopharynx, oropharynx and lar	yngopharynx
Particulars	Nasopharynx	Oropharynx	Laryngopharynx
a. Situation b. Extent	Behind nose Base of skull (body of sphenoid) to soft palate	Behind oral cavity. Soft palate to upper border of epiglottis (Fig. 14.9)	Behind larynx. Upper border of epiglottis to lower border of cricoid cartilage
c. Communications	Anteriorly with nose (Fig 14.9) Below with oropharynx	<ol> <li>Anteriorly with oral cavity,</li> <li>Above with nasopharynx</li> <li>Below with laryngopharynx</li> </ol>	Inferiorly with oesophagus Anteriorly with larynx (Fig.14.9) Above with oropharynx
d. Nerve supply	Pharyngeal branches of pterygopalatine ganglion	IX and X nerves	IX and X nerves
e. Relations: i. Anterior	Posterior nasal aperture	Oral cavity	Inlet of larynx,     Posterior surface of cricoid cartilage
			3. Arytenoid cartilage
ii. Posterior and roof	Body of sphenoid bone and basiocciput and anterior arch of atlas. Presence of a. Nasopharyngeal tonsil prominent in children b. Nasopharyngeal bursa—mucus diverticulum	Body of second and third cervical vertebrae	Fourth and fifth cervical vertebrae
iii. Lateral wall	Opening of auditory tube above this is tubal elevation with tubal tonsil	Tonsillar fossa containing palatine tonsils	Piriform fossa on each side of inlet of larynx, bounded by aryepiglottic fold medially and thyroid cartilage laterally.
f. Lining epithelium	Ciliated columnar epithelium	Stratified squamous nonkeratinised epithelium	Stratified squamous nonkerati- nised epithelium
g. Function	Passage for air (respiratory function)	Passage for air and food	Passage for food



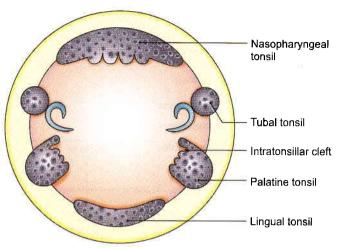

Fig. 14.13: Waldeyer's lymphatic ring

## CLINICAL ANATOMY

- · Hypertrophy or enlargement of the nasopharyngeal tonsil or adenoids may obstruct the posterior nasal aperture and may interfere with nasal respiration and speech leading to mouth breathing. These tonsils usually regress by puberty.
- Hypertrophy of the tubal tonsil may occlude the auditory or pharyngotympanic tube leading to middle ear problems.

## Palatine Tonsil (the tonsil)

#### Features

The palatine tonsil (Latin swelling) occupies the tonsillar sinus or fossa between the palatoglossal and palatopharyngeal arches (Figs 14.7, 14.13 and 14.14). It can be seen through the mouth.

The tonsil is almond-shaped. It has two surfaces medial and lateral; two borders, anterior and posterior and two poles, upper and lower.

The medial surface is covered by stratified squamous epithelium continuous with that of the mouth. This surface has 12 to 15 crypts. The largest of these is called the intratonsillar cleft (Fig. 14.13).

The lateral surface is covered by a sheet of fascia which forms the hemicapsule of the tonsil. The capsule is an extension of the pharyngobasilar fascia. It is only loosely attached to the muscular wall of the pharynx, formed here by the superior constrictor and by the styloglossus, but anteroinferiorly the capsule is firmly adherent to the side of the tongue (suspensory ligament of tonsil) just in front of the insertion of the palatoglossus and the palatopharyngeus muscle. This firm attachment keeps the tonsil in place during swallowing.

The tonsillar artery enters the tonsil by piercing the superior constrictor just behind the firm attachment (Fig. 14.15).

The palatine vein or external palatine or paratonsillar vein descends from the palate in the loose areolar tissue on the lateral surface of the capsule, and crosses the tonsil before piercing the wall of the pharynx. The vein may be injured during removal of the tonsil or tonsillectomy (Fig. 14.15).

The bed of the tonsil is formed from within outwards by:

- a. The pharyngobasilar fascia (Fig. 14.14).
- b. The superior constrictor and palatopharyngeus muscles.
- c. The buccopharyngeal fascia.
- d. In the lower part, the styloglossus.
- e. The glossopharyngeal nerve.

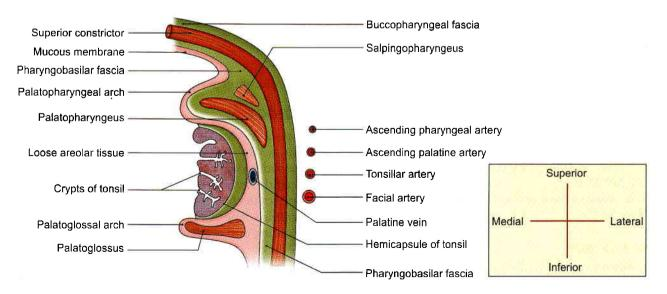

Fig. 14.14: Horizontal section through the tonsil showing its deep relations



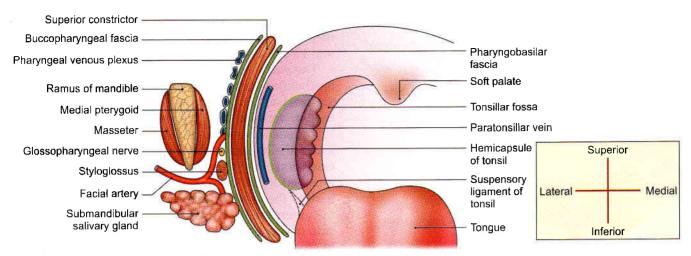

Fig. 14.15: Vertical section through the tonsil, showing its deep relations

Still more laterally, there are the facial artery with its tonsillar and ascending palatine branches. The internal carotid artery is 2.5 cm posterolateral to the tonsil.

The *anterior border* is related to the palatoglossal arch with its muscle (Fig. 14.7).

The *posterior border* is related to the palatopharyngeal arch with its muscle.

The *upper pole* is related to the soft palate, and the *lower pole*, to the tongue (Fig. 14.15).

The *plica triangularis* is a triangular vestigial fold of mucous membrane covering the anteroinferior part of the tonsil. The *plica semilunaris*, is a similar semilunar fold that may cross the upper part of the tonsillar sinus.

The *intratonsillar cleft* is the largest crypt of the tonsil. It is present in its upper part (Fig. 14.13). It is sometimes wrongly named the supratonsillar fossa. The mouth of cleft is semilunar in shape and parallel to dorsum of tongue. It represents the internal opening of the second pharyngeal pouch. A peritonsillar abscess or quinsy often begins in this cleft.

## **Arterial Supply of Tonsil**

- 1 Main source: Tonsillar branch of facial artery.
- 2 Additional sources:
  - a. Ascending palatine branch of facial artery.
  - b. Dorsal lingual branches of the lingual artery.
  - c. Ascending pharyngeal branch of the external carotid artery.
  - d. The greater palatine branch of the maxillary artery (Fig. 14.16).

## Venous Drainage

One or more veins leave the lower part of deep surface of the tonsil, pierce the superior constrictor, and join the palatine, pharyngeal, or facial veins.

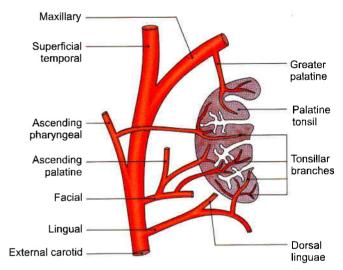

Fig. 14.16: Arterial supply of the palatine tonsil

### Lymphatic Drainage

Lymphatics pass to jugulodigastric node (*see* Fig. 8.28). There are no afferent lymphatics to the tonsil.

## Nerve Supply

Glossopharyngeal and lesser palatine nerves.

#### **HISTOLOGY**

The palatine tonsil is situated at the oropharyngeal isthmus. Its oral aspect is covered with stratified squamous nonkeratinised epithelium, which dips into the underlying tissue to form the crypts. The lymphocytes lie on the sides of the crypts in the form of nodules. The structure of tonsil is not differentiated into cortex and medulla (Fig. 14.17).

### **DEVELOPMENT**

The tonsil develops from ventral part of second pharyngeal pouch. The lymphocytes are mesodermal in origin.

Fig. 14.17: Histology of palatine tonsil

## **CLINICAL ANATOMY**

- The tonsils are large in children. They retrogress after puberty.
- The tonsils are frequently sites of infection, specially in children. Infection may spread to surrounding tissue forming a peritonsillar abscess.
- Enlarged and infected tonsils often require surgical removal. The operation is called tonsillectomy. A knowledge of the relationship of the tonsil is of importance to the surgeon.
- Tonsillectomy is usually done by the guillotine method. Haemorrhage after tonsillectomy is checked by removal of clot from the raw tonsillar bed. This is to be compared with the method for checking postpartum haemorrhage from the uterus. These are the only two organs in the body where bleeding is checked by removal of clots. In

- other parts of the body, clot formation is encouraged.
- Tonsillitis may cause referred pain in the ear as glossopharyngeal nerve supplies both these areas.
- Suppuration in the peritonsillar area is called *quinsy*. A peritonsillar abscess is drained by making an incision in the most prominent point of the abscess.
- Tonsils are often sites of a septic focus. Such a focus can lead to serious disease like pulmonary tuberculosis, meningitis, etc. and is often the cause of general ill health.

## Laryngeal Part of Pharynx (laryngopharynx)

This is the lower part of the pharynx situated behind the larynx. It extends from the upper border of the epiglottis to the lower border of the cricoid cartilage.

The anterior wall presents:

- a. The inlet of the larynx.
- b. The posterior surfaces of the cricoid and arytenoid cartilages.

The *posterior wall* is supported mainly by the fourth and fifth cervical vertebrae, and partly by the third and sixth vertebrae. In this region, the posterior wall of the pharynx is formed by the superior, middle and inferior constrictors of the pharynx.

The *lateral wall* presents a depression called the *piriform fossa*, one on each side of the inlet of the larynx (Fig. 14.18). The fossa is bounded medially by the aryepiglottic fold, and laterally by the thyroid cartilage and the thyrohyoid membrane. Beneath the mucosa of fossa, there lies the internal laryngeal nerve. Removal

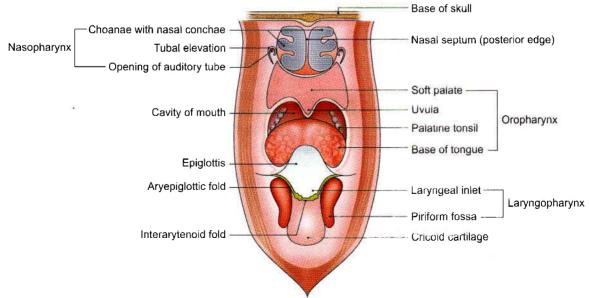

Fig. 14.18: The three regions of the pharynx



of foreign bodies from the piriform fossa may damage the internal laryngeal nerve, leading to anaesthesia in the supraglottic part of the larynx (Fig. 14.19).

## Structure of Pharynx

The wall of the pharynx is composed of the following five layers (Fig. 14.20) from within outwards.

- 1 Mucosa
- 2 Submucosa
- 3 Pharyngobasilar fascia or pharyngeal aponeurosis. This is a fibrous sheet internal to the pharyngeal muscles. It is thickest in the upper part where it fills the gap between the upper border of the superior constrictor and the base of the skull, and also posteriorly where it forms pharyngeal raphe. Superiorly, the fascia is attached to basiocciput, the petrous temporal bone, the auditory tube, posterior border of the medial pterygoid plate, and pterygomandibular raphe. Inferiorly, it is gradually lost deep to muscles, and hardly extend beyond the superior constrictor.
- 4 The *muscular coat* consists of an outer circular layer made up of the three constrictors (superior, middle and inferior) and an inner longitudinal layer made up of the stylopharyngeus, the salpingopharyngeus and the palatopharyngeus muscles. These muscles are described later.
- 5 The *buccopharyngeal fascia* covers the outer surface of the constrictors of the pharynx and extends forwards across the pterygomandibular raphe to cover the buccinator. Like the pharyngobasilar fascia, the buccopharyngeal fascia is best developed in the upper part of the pharynx.

Between the buccopharyngeal fascia, and the muscular coat there are the pharyngeal plexuses of veins and nerves (Fig. 14.20).

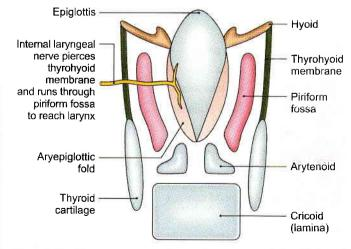

Fig. 14.19: Posterior view of the piriform fossa after removal of the tongue: Internal laryngeal nerve is shown only on left side

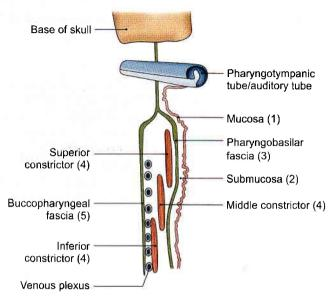

Fig. 14.20: Structure of the pharynx

## Muscles of the Pharynx

## Preliminary Remarks about the Constrictors of the Pharynx

The muscular basis of the wall of the pharynx is formed mainly by the three pairs of constrictors—superior, middle and inferior. The origins of the constrictors are situated anteriorly in relation to the posterior openings of the nose, the mouth and the larynx. From here their fibres pass into the lateral and posterior walls of the pharynx, the fibres of the two sides meeting in the mid line in a fibrous raphe.

The three constrictors are so arranged that the inferior overlaps middle which in turn overlaps the superior. The fibres of the superior constrictor reach the base of the skull posteriorly, in the middle line. On the sides, however, there is a gap between the base of the skull and the upper edge of the superior constrictor. This gap is closed by the pharyngobasilar fascia which is thickened in this situation (Fig. 14.21). The lower edge of the inferior constrictor becomes continuous with the circular muscle of the oesophagus. These muscles develop from IV and VI pharyngeal arch (see Table A1.5 in Appendix 1).

## Origin of Constrictors

- 1 The *superior constrictor* takes origin (Fig. 14.21) from the following (from above downwards):
  - a. Pterygoid hamulus (pterygopharyngeus).
  - b. Pterygomandibular raphe (buccopharyngeus).
  - c. Medial surface of the mandible at the posterior end of the mylohyoid line, i.e. near the lower attachment of the pterygomandibular raphe (see Fig. 1.25) (mylopharyngeus).
  - d. Side of posterior part of tongue (glossopharyngeus).



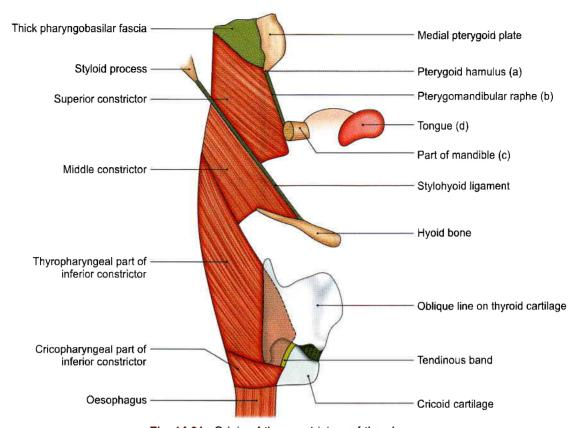

Fig. 14.21: Origin of the constrictors of the pharynx

- 2 The *middle constrictor* takes origin from:
  - a. The lower part of the stylohyoid ligament
  - b. Lesser cornua of hyoid bone
  - c. Upper border of the greater cornua of the hyoid bone (see Fig. 1.47).
- 3 The *inferior constrictor* consists of two parts. One part the thyropharyngeus arises from the thyroid cartilage. The other part the cricopharyngeus arises from the cricoid cartilage.

The thyropharyngeus arises from:

- a. The oblique line on the lamina of thyroid cartilage, including the inferior tubercle (Fig. 14.21).
- b. A tendinous band that crosses the cricothyroid muscle and is attached above to the inferior tubercle of the thyroid cartilage.
- c. The inferior cornua of the thyroid cartilage.

The cricopharyngeus arises from the cricoid cartilage behind the origin of the cricothyroid muscle.

#### Insertion of Constrictors

All the constrictors of the pharynx are inserted into a median raphe on the posterior wall of the pharynx. The upper end of the raphe reaches the base of the skull where it is attached to the pharyngeal tubercle on the basilar part of the occipital bone (Fig. 14.22).

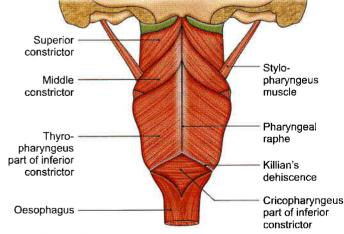

Fig. 14.22: Insertion of the constrictors of pharynx

## Longitudinal Muscle Coat

The pharynx has three muscles that run longitudinally. The stylopharyngeus arises from the styloid process. It passes through the gap between the superior and middle constrictors to run downwards on the inner surface of the middle and inferior constrictors. The fibres of the palatopharyngeus descend from the sides of the palate and run longitudinally on the inner aspect of the constrictors (Fig. 14.23). The salpingopharyngeus





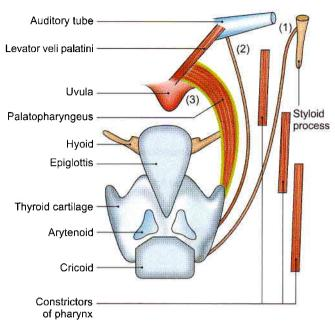

**Fig. 14.23:** Longitudinal muscles of pharynx: 1. Stylopharyngeus, 2. salpingopharyngeus, and 3. palatopharyngeus

descends from the auditory tube to merge with palatopharyngeus.

# STRUCTURES IN BETWEEN PHARYNGEAL MUSCLES

### DISSECTION

Define the attachments of middle and inferior constrictors of pharynx, and the structures situated traversing through the gaps between the three constrictor muscles. Identify structures above the superior constrictor muscle and below the inferior constrictor muscle.

Cut through the tensor veli palatini and reflect it downwards. Remove the fascia and identify the mandibular nerve again with otic ganglion medial to it. Identify the branches of the mandibular nerve. Locate the middle meningeal artery at the foramen spinosum, as it lies just posterior to mandibular nerve.

#### **Features**

1 The large gap between the upper concave border of the superior constrictor and the base of the skull is semilunar and is known as the sinus of Morgagni. It is closed by the upper strong part of the pharyngobasilar fascia (Fig. 14.24).

The structures passing through this gap are:

- a. The auditory tube.
- b. The levator veli palatini muscle.
- c. The ascending palatine artery (Fig. 14.24).
- d. Palatine branch of ascending pharyngeal artery.

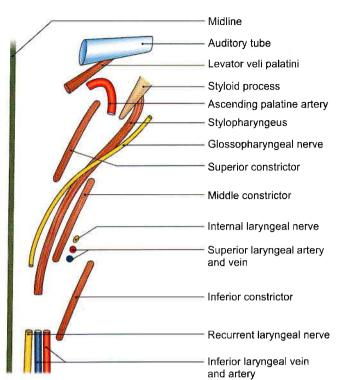

Fig. 14.24: Schematic coronal section through the pharynx, showing the gaps between pharyngeal muscles and the structures related to them

- **2** The structures passing through the *gap between the superior and middle constrictors* are: The stylopharyngeus muscle and the glossopharyngeal nerve.
- 3 The internal laryngeal nerve and the superior laryngeal vessels pierce the thyrohyoid membrane in the *gap between the middle and inferior constrictors*.
- 4 The recurrent laryngeal nerve and the inferior laryngeal vessels pass through the *gap between the lower* border of the inferior constrictor and the oesophagus.

#### Killian's Dehiscence

In the posterior wall of the pharynx, the lower part of the thyropharyngeus is a single sheet of muscle, not overlapped internally by the superior and middle constrictors. This weak part lies below the level of the vocal folds or upper border of the cricoid lamina and is limited inferiorly by the thick cricopharyngeal sphincter. This area is known as Killian's dehiscence. Pharyngeal diverticula are formed by outpouching of the dehiscence (Figs 14.25a and b). Such diverticula are normal in the pig. Pharyngeal diverticula are often attributed to neuromuscular incoordination in this region which may be due to the fact that different nerves supply the two parts of the inferior constrictor (Fig. 14.21). The propulsive thyropharyngeus is supplied by the pharyngeal plexus, and sphincteric cricopharyngeus, by the recurrent laryngeal nerve. If the cricopharyngeus fails





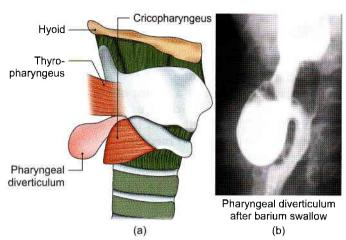

Figs 14.25a and b: (a) Pharyngeal diverticulum, and (b) pharyngeal diverticulum after barium swallow

to relax when the thyropharyngeus contracts, the bolus of food is pushed backwards, and tends to produce a diverticulum.

## **Nerve Supply and Actions**

The nerve supply of the muscles of the pharynx is considered below. For actions, *see* text on deglutition.

## **Nerve Supply**

The pharynx is supplied by the pharyngeal plexus of nerves which lies chiefly on the middle constrictor. The plexus is formed by:

- 1 The pharyngeal branch of the vagus carrying fibres of the cranial accessory nerve.
- **2** The pharyngeal branches of the glossopharyngeal nerve.
- 3 The pharyngeal branches of the superior cervical sympathetic ganglion.

Motor fibres are derived from the cranial accessory nerve through the branches of the vagus. They supply all muscles of pharynx, except the stylopharyngeus which is supplied by the glossopharyngeal nerve.

The inferior constrictor receives an additional supply from the external and recurrent laryngeal nerves.

Sensory fibres or general visceral afferent from the pharynx travel mostly through the glossopharyngeal nerve, and partly through the vagus. However, the nasopharynx is supplied by the maxillary nerve through the pterygopalatine ganglion; and the soft palate and tonsil, by the lesser palatine and glossopharyngeal nerves.

*Taste* sensations from the vallecula and epiglottic area pass through the internal laryngeal branch of the vagus.

The parasympathetic *secretomotor* fibres to the pharynx are derived from the lesser palatine branches of the pterygopalatine ganglion (*see* Fig. 15.15)

## **Blood Supply**

The arteries supplying the pharynx are as follows.

- 1 Ascending pharyngeal branch of the external carotid artery.
- **2** Ascending palatine and tonsillar branches of the facial artery.
- 3 Dorsal lingual branches of the lingual artery.
- 4 The greater palatine, pharyngeal and pterygoid branches of the maxillary artery.

The veins form a plexus on the posterolateral aspect of the pharynx. The plexus receives blood from the pharynx, the soft palate and the prevertebral region. It drains into the internal jugular and facial veins.

## Lymphatic Drainage

Lymph from the pharynx drains into the retropharyngeal and deep cervical lymph nodes.

#### **CLINICAL ANATOMY**

- Difficulty in swallowing is known as dysphagia.
- Pharyngeal diverticulum: Read Killian's dehiscence, above (Fig. 14.25a).

## **Deglutition** (Swallowing)

Swallowing of food occurs in three stages described below.

### First Stage

- 1 This stage is voluntary in character.
- 2 The anterior part of the tongue is raised and pressed against the hard palate by the intrinsic muscles of the tongue, especially the superior longitudinal and transverse muscles. The movement takes place from anterior to the posterior side. This pushes the food bolus (Greek *lump*) into the posterior part of the oral cavity.
- 3 The soft palate closes down on to the back of the tongue, and helps to form the bolus.
- 4 Next, the hyoid bone is moved upwards and forwards by the suprahyoid muscles. The posterior part of the tongue is elevated upwards and backwards by the styloglossi; and the palatoglossal arches are approximated by the palatoglossi. This pushes the bolus through the oropharyngeal isthmus to the oropharynx, and the second stage begins.

#### Second Stage

- 1 It is involuntary in character. During this stage, the food is pushed from the oropharynx to the lower part of the laryngopharynx.
- 2 The nasopharyngeal isthmus is closed by elevation of the soft palate by levator veli palatini and tenser veli palatini and by approximation to it of the



- posterior pharyngeal wall (ridge of Passavant). This prevents the food bolus from entering the nose.
- 3 The inlet of larynx is closed by approximation of the aryepiglottic folds by aryepiglottic and oblique arytenoid. This prevents the food bolus from entering the larynx (*see* Fig. 16.10).
- 4 Next, the larynx and pharynx are elevated behind the hyoid bone by the longitudinal muscles of the pharynx, and the bolus is pushed down over the posterior surface of the epiglottis, the closed inlet of the larynx and the posterior surface of the arytenoid cartilages, by gravity, and by contraction of the superior and middle constrictors and of the palatopharyngeus.

## Third Stage

- 1 This is also involuntary in character. In this stage, food passes from the lower part of the pharynx to the oesophagus.
- 2 This is brought about by the inferior constrictors of the pharynx.

#### **DEVELOPMENT**

The primitive gut extends from the buccopharyngeal membrane cranially, to the cloacal membrane caudally. It is divided into four parts — the pharynx, the foregut, the midgut and the hindgut. The pharynx extends from buccopharyngeal membrane to the tracheobronchial diverticulum. It is divided into upper part, the nasopharynx; middle part, the oropharynx; and the lower part, the laryngopharynx.

## **AUDITORY TUBE**

Auditory tube is also known as the pharyngotympanic tube or the eustachian tube.

The auditory tube is a trumpet-shaped channel which connects the middle ear cavity with the nasopharynx. It is about 4 cm long, and is directed downwards, forwards and medially. It forms an angle of 45 degrees with the sagittal plane and 30 degrees with the horizontal plane. The tube is divided into bony and cartilaginous parts (Fig. 14.26).

#### **BONY PART**

The bony part forms the posterior and lateral one-third of the tube. It is 12 mm long, and lies in the petrous temporal bone near the tympanic plate. Its lateral end is wide and opens on the anterior wall of the middle ear cavity. The medial end is narrow (isthmus) and is jagged for attachment of the cartilaginous part. The lumen of the tube is oblong being widest from side to side.

### Relations

- 1 Superior: Canal for the tensor tympani (see Fig. 18.13).
- 2 Medial: Carotid canal.
- 3 *Lateral*: Chorda tympani, spine of sphenoid, auriculotemporal nerve (Fig. 14.8) and the temporomandibular joint.

## **CARTILAGINOUS PART**

The cartilaginous part forms the anterior and medial two-thirds of the tube. It is 25 mm long, and lies in the

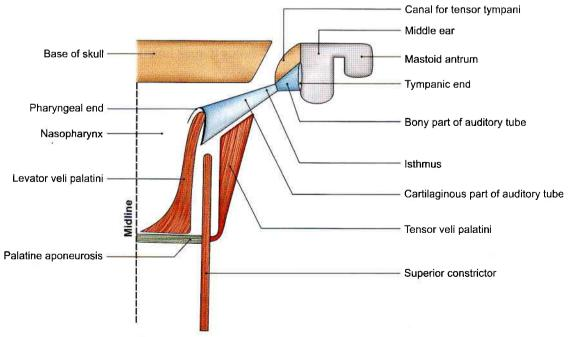

Fig. 14.26: Scheme showing anatomy of auditory tube



sulcus tubae, a groove between the greater wing of the sphenoid and the apex of the petrous temporal.

It is made up of a triangular plate of cartilage which is curled to form the superior and medial walls of the tube. The lateral wall and floor are completed by a fibrous membrane. The apex of the plate is attached to the medial end of the bony part. The base is free and forms the tubal elevation in the nasopharynx (Fig. 14.9).

#### **Relations**

- 1 Anterolaterally: Tensor veli palatini, mandibular nerve and its branches, otic ganglion, chorda tympani, middle meningeal artery and medial pterygoid plate (see Fig. 6.15).
- 2 *Posteromedially:* Petrous temporal and levator veli palatini.
- 3 The levator veli palatini is attached to its inferior surface, and the salpingopharyngeus to lower part near the pharyngeal opening.

## **Vascular Supply**

The arterial supply of the tube is derived from the ascending pharyngeal and middle meningeal arteries and the artery of the pterygoid canal.

The veins drain into the pharyngeal and pterygoid plexuses of veins. Lymphatics pass to the retropharyngeal nodes.

### **Nerve Supply**

- 1 At the ostium, by the pharyngeal branch of the pterygopalatine ganglion suspended by the maxillary nerve.
- **2** Cartilaginous part, by the nervus spinosus branch of mandibular nerve.
- 3 Bony part, by the tympanic plexus formed by glossopharyngeal nerve.

#### **Function**

The tube provides a communication of the middle ear cavity with the exterior, thus ensuring equal air pressure on both sides of the tympanic membrane.

The tube is usually closed. It opens during swallowing, yawning and sneezing, by the actions of the tensor and levator veli palatini muscles.

#### CLINICAL ANATOMY

- Infections may pass from the throat to the middle ear through the auditory tube. This is more common in children because the tube is shorter, wider and straighter in them (Fig. 14.27).
- Inflammation of the auditory tube (eustachian catarrh) is often secondary to an attack of common cold, or of sore throat. This causes pain in the ear which is aggravated by swallowing, due to

blockage of the tube. Pain is relieved by instillation of decongestant drops in the nose, which help to open the ostium. The ostium is commonly blocked in children by enlargement of the tubal tonsil.

• Pharyngeal spaces (see Chapter 3).



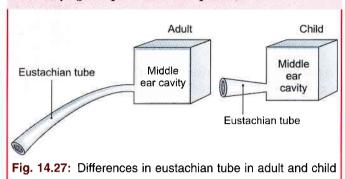

## **Mnemonics**

Tonsils: The four types "PPLT (people) have tonsils"



**P**haryngeal

**P**alatine

Lingual and

**T**ubal

## FACTS TO REMEMBER

- Both the maxillary and mandibular teeth are supplied by the branches of maxillary artery only.
- Upper teeth are supplied by branches of maxillary nerve.
- Lower teeth are supplied by branches of mandibular nerve
- Waldeyer's ring consists of lingual tonsil, palatine tonsils, tubal tonsils and nasopharyngeal tonsils,
- All the 3 constrictors and 2 longitudinal muscles of pharynx are supplied by vagoaccessory complex, only stylopharyngeus is supplied by IX nerve.
- All the muscles of soft palate are supplied by vagoaccessory complex except tensor veli palatini, supplied by V3 nerve.
- Tonsillar branch of facial is the main artery of the palatine tonsil.
- Tonsils have only efferent lymph vessels but no afferent lymph vessel.
- Killian's dehiscence is a potential gap between thyropharyngeus and cricopharyngeus.



#### CLINICOANATOMICAL PROBLEM

A 12-year-old boy complained of sore throat and ear ache. He had 102°F temperature and difficulty in swallowing. He was also a mouth breather.

- What is Waldeyer's lymphatic ring?
- Explain the basis of boy's ear ache.
- What lymph node would likely to be swollen and tender?

Ans: Major collections of lymphoid tissue at the oropharyngeal junction are called the tonsils. These lie in a ring form called the Waldeyer's lymphatic ring. The components of this ring are lingual tonsil anteriorly, palatine tonsil laterally,

tubal tonsil posterolaterally and pharyngeal tonsil posteriorly.

The ear ache may be due to infection of the throat reaching the middle ear. The pharyngotympanic tube from the region of nasopharynx communicates with the anterior wall of the middle ear cavity carrying the infection from pharynx to the ear causing the ear ache IX nerve supplies both the pharynx and the middle ear. So the pain of pharynx is referred to the ear.

The jugulodigastric lymph node belonging to upper group of deep cervical group is most likely to be tender and swollen, as the lymphatics from the tonsil, penetrate the wall of the pharynx to reach these lymph nodes.

### MULTIPLE CHOICE QUESTIONS

- 1. The communication between vestibule and oral cavity proper lies:
  - a. Behind 1st molar tooth
  - b. Behind 2nd molar tooth
  - c. Behind 3rd molar tooth
  - d. No communication
- 2. The joint between tooth and gum is:
  - a. Syndesmosis
  - b. Gomphosis
  - c. Sutures
  - d. Primary cartilaginous joint
- 3. The first permanent tooth to erupt is:
  - a. First molar
- b. First premolar
- c. Second molar
- d. Canine
- **4.** Most of muscles of soft palate are supplied by vagoaccessory complex *except*:
  - a. Levator veli palatini
  - b. Tensor veli palatini
  - c. Palatoglossus
  - d. Musculus uvulae
- **5.** Which one of the following is not a component of Waldeyer's ring?
  - a. Tubal tonsil
- b. Pharyngeal tonsil
- c. Palatine tonsil
- d. Submental lymph nodes
- **6.** Which of the following structures does not form bed of the tonsil?
  - a. Superior constrictor
  - b. Pharyngobasilar fascia

- c. Buccinator muscle
- d. Buccopharyngeal fascia
- 7. Which one of the following muscles of pharynx is not supplied by vagoaccessory complex?
  - a. Superior constrictor
  - b. Stylopharygeus
  - c. Palatopharyngeus
  - d. Salpingopharyngeus
- **8.** Which walls of cartilaginous part of auditory tube are formed by fibrous membrane?
  - a. Lateral wall and floor
  - b. Medial wall and floor
  - c. Superior wall and medial wall
  - d. Superior wall and floor
- **9.** Paralysis of unilateral soft palate result in following effects *except*:
  - a. Depressed palatal arch
  - b. Uvula deviated to paralysed side
  - c. Nasal twang of voice
  - d. Nasal regurgitation of liquids
- **10.** Tonsillitis pain is referred to pain in ear as both are supplied by:
  - a. Auricular branch of vagus
  - b. Glossopharyngeal nerve
  - c. Sympathetic fibres
  - d. Cranial root of XI nerve

	ANSWERS	
1. c 2. b 3. a 4. l	5. d 6. c 7. b 8. a	9. b 10. b

# **Nose and Paranasal Sinuses**

Did God give us flowers and trees and also provide the attergies?

—EY Harburg

#### INTRODUCTION

Sense of smell perceived in the upper part of nasal cavity by olfactory nerve rootlets ends in olfactory bulb, which is connected to uncus and also to the dorsal nucleus of vagus in medulla oblongata. Good smell of food, thus stimulates secretion of gastric juice through vagus nerve.

Most of the mucous membrane of the nasal cavity is respiratory and is continuous with various paranasal sinuses. Since nose is the most projecting part of the face, its integrity must be maintained and efforts should be made to see that nose is "not cut". Great mythological war has been fought for "cutting the nose".

Environmental pollution causes inhalation of unwanted gases and particles, leading to frequent attacks of sinusitis, respiratory diseases including asthma.

Nasal mucous membrane is quite vascular. Sometimes picking of the nose may cause bleeding from "Little's area". Bleeding from nose is called *epistaxis*.

## NOSE

The nose performs two functions. It is a respiratory passage. It is also the organ of smell. The receptors for smell are placed in the upper one-third of the nasal cavity. This part is lined by olfactory mucosa. The rest of the nasal cavity is lined by respiratory mucosa. The respiratory mucosa is highly vascular and warms the inspired air.

The secretions of numerous serous glands make the air moist; while the secretions of mucous glands trap dust and other particles. Thus the nose acts as an air conditioner where the inspired air is warmed, moistened and cleansed before it is passed on to the delicate lungs.

The *olfactory mucosa* lines the upper one-third of the nasal cavity including the roof formed by cribriform

plate and the medial and lateral walls up to the level of the superior concha. It is thin and less vascular than the respiratory mucosa. It contains receptors called olfactory cells.

For descriptive purposes, the nose is divided into two main parts, the external nose and nasal cavity.

#### **EXTERNAL NOSE**

Some features of the external nose have been described in Chapter 2. These are root, dorsum, tip, anterior nares, nasal septum and columella.

The external nose has a skeletal framework that is partly bony and partly cartilaginous. The bones are the nasal bones, which form the bridge of the nose, and the frontal processes of the maxillae. The cartilages are the superior and inferior nasal cartilages, the septal cartilage, and small alar cartilages (Figs 15.1a and b). The skin over the external nose is supplied by the external nasal, infratrochlear and infraorbital nerves (see Fig. 2.22).

#### **NASAL CAVITY**

The nasal cavity extends from the external nares or nostrils to the posterior nasal apertures, and is subdivided into right and left halves by the nasal septum (Fig. 15.2). Each half has a roof, a floor, and medial and lateral walls. Each half measures about 5 cm in height, 5–7 cm in length, and 1.5 cm in width near the floor. The width near the roof is only 1–2 mm.

The *roof* is about 7 cm long and 2 mm wide. It slopes downwards, both in front and behind. The middle horizontal part is formed by the cribriform plate of the ethmoid. The anterior slope is formed by the nasal part of the frontal bone, nasal bone, and the nasal cartilages. The posterior slope is formed by the inferior surface of the body of the sphenoid bone (Fig. 15.5).

The *floor* is about 5 cm long and 1.5 cm wide. It is formed by the palatine process of the maxilla and the





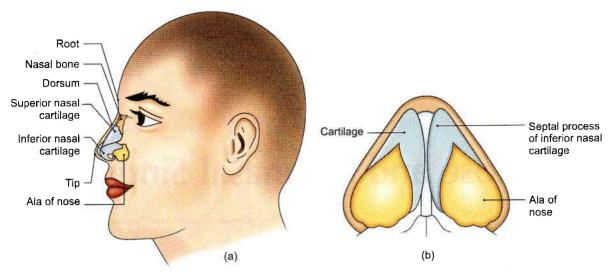

Figs 15.1a and b: (a) Skeleton of the external nose, and (b) inferior nasal cartilage

horizontal plate of the palatine bone. It is concave from side to side and is slightly higher anteriorly than posteriorly (Fig. 15.2).

#### CLINICAL ANATOMY

- Common cold or rhinitis is the commonest infection of the nose. It may be infective of allergic or both. It commonly occurs during change of the seasons.
- The paranasal air sinuses may get infected from the nose. Maxillary sinusitis is the commonest of such infections.
- The relations of the nose to the anterior cranial fossa through the cribriform plate (Fig. 15.5), and to the lacrimal apparatus through the nasolacrimal duct are important in the spread of infection (see Fig. 2.28).

 Fracture of cribriform plate of ethmoid with tearing off of the meninges may tear the olfactory nerve rootlets. In such cases, CSF may drip from the nasal cavity. It is called CSF rhinorrhoea (Fig. 15.3).

## **NASAL SEPTUM**

#### DISSECTION

Take the sagittal section of Head and Neck, prepared in Chapter 14.

Dissect and remove mucous membrane of the septum of nose in small pieces. The mucous membrane is covering both surfaces of the septum of the nose.

Dissect and preserve the nerves lying in the mucous membrane. Remove the entire mucous membrane to see the details in the interior of the nasal cavity.

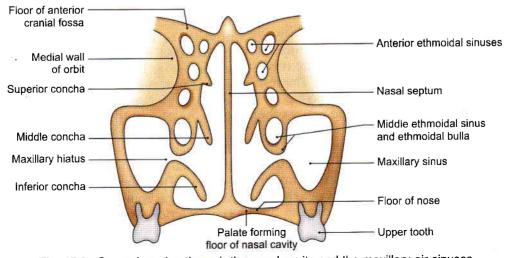

Fig. 15.2: Coronal section through the nasal cavity and the maxillary air sinuses





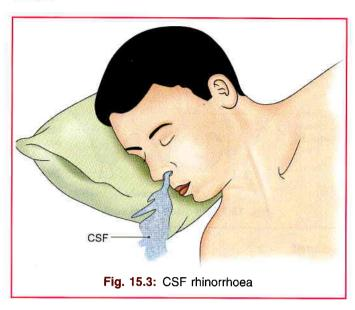

#### **Features**

The *nasal septum* is median osseocartilaginous partition between the two halves of the nasal cavity. On each side, it is covered by mucous membrane and forms the medial wall of both nasal cavities.

The *bony part* is formed almost entirely by:

- a. The vomer, and
- b. The perpendicular plate of ethmoid. However, its margins receive contributions from the nasal spine of the frontal bone, the rostrum of the sphenoid, and the nasal crests of the nasal, palatine and maxillary bones (Fig. 15.4).

The *cartilaginous part* is formed by:

- a. The septal cartilage, and
- b. The septal processes of the inferior nasal cartilages (Fig. 15.1b).

The *cuticular part* or lower end is formed by fibrofatty tissue covered by skin. The lower margin of the septum is called the *columella*.

The nasal septum is rarely strictly median. Its central part is usually *deflected* to one or the other side. The

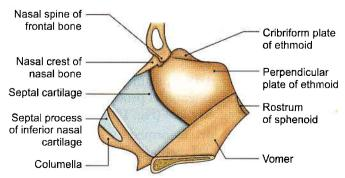

Fig. 15.4: Formation of the nasal septum

deflection is produced by overgrowth of one or more of the constituent parts.

The septum has:

- Four borders—superior, inferior, anterior and posterior.
- b. Two surfaces—right and left.

## **Arterial Supply**

Anterosuperior part is supplied by the anterior and posterior ethmoidal arteries (Fig. 15.5).

Anteroinferior part by the superior labial branch of facial artery.

*Posterosuperior part* is supplied by the sphenopalatine artery. *It is the main artery*.

*Posteroinferior part* by branches of greater palatine artery.

The anteroinferior part or vestibule of the septum contains anastomoses between the septal ramus of the superior labial branch of the facial artery, branch of sphenopalatine artery, greater palatine and of anterior ethmoidal artery. These form a large capillary network called the *Kiesselbach's plexus*. This is a common site of bleeding from the nose or epistaxis, and is known as *Little's area*.

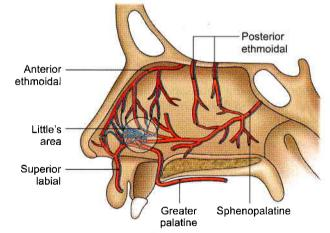

Fig. 15.5: Roof of the nasal cavity and arterial supply of nasal septum

## Venous Drainage

The veins form a plexus which is more marked in the lower part of septum or Little's area. The plexus drains anteriorly into the facial vein, posteriorly through the sphenopalatine vein to pterygoid venous plexus.

#### **Nerve Supply**

- 1 *General sensory nerves*, arising from trigeminal nerve, are distributed to whole of the septum (Fig. 15.6).
  - The anterosuperior part of the septum is supplied by the internal nasal branches of the anterior ethmoidal nerve.





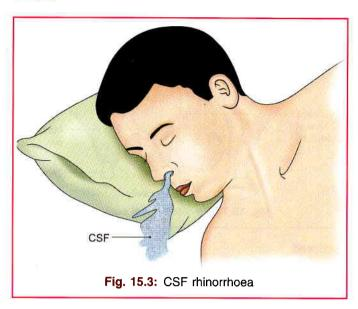

#### **Features**

The *nasal septum* is median osseocartilaginous partition between the two halves of the nasal cavity. On each side, it is covered by mucous membrane and forms the medial wall of both nasal cavities.

The *bony part* is formed almost entirely by:

- a. The vomer, and
- b. The perpendicular plate of ethmoid. However, its margins receive contributions from the nasal spine of the frontal bone, the rostrum of the sphenoid, and the nasal crests of the nasal, palatine and maxillary bones (Fig. 15.4).

The *cartilaginous part* is formed by:

- a. The septal cartilage, and
- b. The septal processes of the inferior nasal cartilages (Fig. 15.1b).

The *cuticular part* or lower end is formed by fibrofatty tissue covered by skin. The lower margin of the septum is called the *columella*.

The nasal septum is rarely strictly median. Its central part is usually *deflected* to one or the other side. The

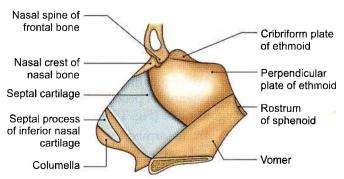

Fig. 15.4: Formation of the nasal septum

deflection is produced by overgrowth of one or more of the constituent parts.

The septum has:

- a. Four borders—superior, inferior, anterior and posterior.
- b. Two surfaces—right and left.

## **Arterial Supply**

Anterosuperior part is supplied by the anterior and posterior ethmoidal arteries (Fig. 15.5).

Anteroinferior part by the superior labial branch of facial artery.

*Posterosuperior part* is supplied by the sphenopalatine artery. *It is the main artery*.

*Posteroinferior part* by branches of greater palatine artery.

The anteroinferior part or vestibule of the septum contains anastomoses between the septal ramus of the superior labial branch of the facial artery, branch of sphenopalatine artery, greater palatine and of anterior ethmoidal artery. These form a large capillary network called the *Kiesselbach's plexus*. This is a common site of bleeding from the nose or epistaxis, and is known as *Little's area*.

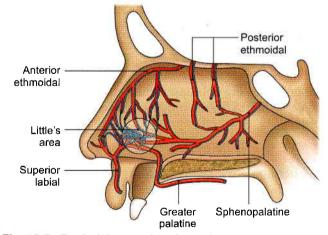

Fig. 15.5: Roof of the nasal cavity and arterial supply of nasal septum

## **Venous Drainage**

The veins form a plexus which is more marked in the lower part of septum or Little's area. The plexus drains anteriorly into the facial vein, posteriorly through the sphenopalatine vein to pterygoid venous plexus.

#### **Nerve Supply**

- 1 *General sensory nerves*, arising from trigeminal nerve, are distributed to whole of the septum (Fig. 15.6).
  - The anterosuperior part of the septum is supplied by the internal nasal branches of the anterior ethmoidal nerve.



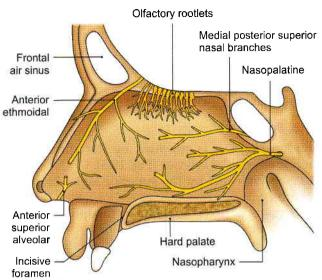

Fig. 15.6: Nerve supply of nasal septum

- b. Its anteroinferior part is supplied by anterior superior alveolar nerve.
- c. The posterosuperior part is supplied by the medial posterior superior nasal branches of the pterygopalatine ganglion
- d. The posteroinferior part is supplied by the nasopalatine branch of the pterygopalatine ganglion. *It is the main nerve*.
- 2 Special sensory nerves or olfactory nerves are confined to the upper part or olfactory area.

## Lymphatic Drainage

Anterior half to the submandibular nodes.

*Posterior half* to the retropharyngeal and deep cervical nodes.

## CLINICAL ANATOMY

- Sphenopalatine artery is the artery of epistaxis.
- Little's area on the septum is a common site of bleeding from the nose or epistaxis (Fig. 15.5).
- Pathological deviation of the nasal septum is often responsible for repeated attacks of common cold, allergic rhinitis, sinusitis, etc. It requires surgical correction (Fig. 15.7).

## LATERAL WALL OF NOSE

#### DISSECTION

Remove with scissors the anterior part of inferior nasal concha. This will reveal the opening of the nasolacrimal duct. Pass a thin probe upwards through the nasolacrimal duct into the lacrimal sac at the medial angle of the eye. Remove all the three nasal conchae to expose the meatuses lying below the respective concha. This will expose the openings of the sinuses present there.



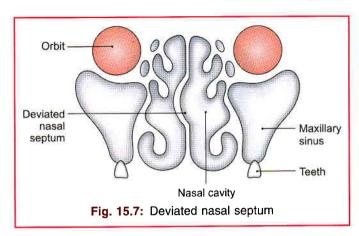

## **Features**

The lateral wall of the nose is irregular owing to the presence of three shelf-like bony projections called *conchae*. The conchae increase the surface area of the nose for effective air-conditioning of the inspired air (Fig. 15.2).

The lateral wall separates the nose:

- a. From the orbit above, with the ethmoidal air sinuses intervening.
- b. From the maxillary sinus below.
- c. From the lacrimal groove and nasolacrimal canal in front.

The lateral wall can be subdivided into three parts.

- a. A small depressed area in the anterior part is called the vestibule. It is lined by modified skin containing short, stiff, curved hairs called *vibrissae*.
- b. The middle part is known as the *atrium* of the middle meatus.
- c. The posterior part contains the conchae. Spaces separating the conchae are called meatuses (Fig. 15.8).

The *skeleton of the lateral wall* is partly bony, partly cartilaginous, and partly made up only of soft tissues.

The *bony part* is formed from before backwards by the following bones:

- a. Nasal.
- b. Frontal process of maxilla.
- c. Lacrimal.
- d. Labyrinth of ethmoid with superior and middle conchae.
- e. Inferior nasal concha, made up of spongy bone only.
- f. Perpendicular plate of palatine bone together with its orbital and sphenoidal processes.
- g. Medial pterygoid plate (Fig. 15.9).

The cartilaginous part is formed by:

- a. The superior nasal cartilage (Fig. 15.1).
- b. The inferior nasal cartilage.
- c. 3 or 4 small cartilages of the ala.



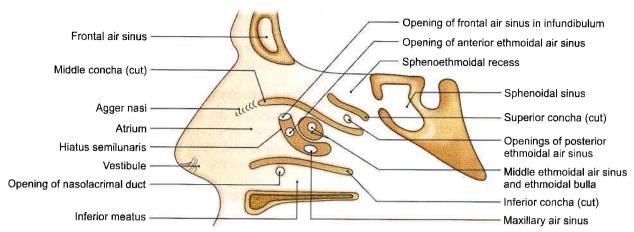

Fig. 15.8: Lateral wall of the nasal cavity seen after removing the conchae

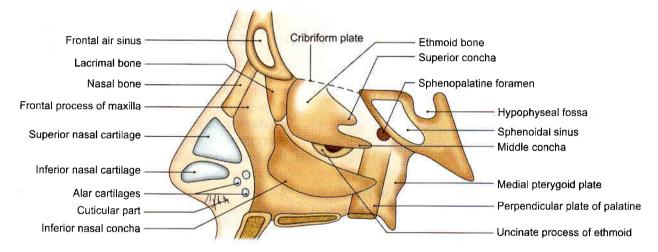

Fig. 15.9: Formation of the lateral wall of the nasal cavity

The *cuticular lower part* is formed by fibrofatty tissue covered with skin.

## CHONCHAE AND MEATUSES

### DISSECTION

Trace the nasopalatine nerve till the sphenopalatine foramen. Try to find few nasal branches of the greater palatine nerve.

Gently break the perpendicular plate of palatine bone to expose the greater palatine nerve, branch of the pterygopalatine ganglion. Follow the nerve and its accompanying vessels to the hard palate. Identify the lesser palatine nerves and trace them till the soft palate.

### **Features**

The *nasal conchae* are curved bony projections directed downwards and medially. The following three conchae are usually found:

- 1 The *inferior concha* (Latin *shell*) is an independent bone.
- 2 The *middle concha* is a projection from the medial surface of ethmoidal labyrinth (Fig. 15.9).
- 3 The *superior concha* is also a projection from the medial surface of the ethmoidal labyrinth. This is the smallest concha situated just above the posterior part of the middle concha (Fig. 15.2).

The *meatuses of the nose* are passages beneath the overhanging conchae. Each meatus communicates freely with the nasal cavity proper (Fig. 15.8).

- 1 The *inferior meatus* lies underneath the inferior concha, and is the largest of the three meatuses. The nasolacrimal duct opens into it at the junction of its anterior one-third and posterior two-thirds. The opening is guarded by the lacrimal fold, or *Hasner's valve*.
- 2 The *middle meatus* lies underneath the middle concha. It presents the following features:
  - The ethmoidal bulla, is a rounded elevation produced by the underlying middle ethmoidal sinuses which open at upper margin of bulla.



- b. The *hiatus semilunaris*, is a deep semicircular sulcus below the bulla.
- c. The *infundibulum* is a short passage at the anterior end of the hiatus.
- d. The *opening of frontal air sinus* is seen in the anterior part of hiatus semilunaris (Fig. 15.8).
- e. The opening of the anterior ethmoidal air sinus is present behind the opening of frontal air sinus.
- f. The *opening of maxillary air sinus* is located in posterior part of the hiatus semilunaris. It is often represented by two openings.
- 3 The *superior meatus* lies below the superior concha. This is the shortest and shallowest of the three meatuses. It receives the *openings of the posterior ethmoidal air sinuses*.

The *sphenoethmoidal recess* is a triangular fossa just above the superior concha. It receives the *opening of the sphenoidal air sinus* (Fig. 15.8).

The atrium of the middle meatus is a shallow depression just in front of the middle meatus and above the vestibule of the nose. It is limited above by a faint ridge of mucous membrane, the agger nasi, which runs forwards and downwards from the upper end of the anterior border of the middle concha (Fig. 15.8).

## **Arterial Supply**

- 1 The *anterosuperior quadrant* is supplied by the anterior ethmoidal artery assisted by the posterior ethmoidal artery.
- 2 The *anteroinferior quadrant*, is supplied by branches from the facial artery (Fig. 15.10).
- 3 The *posterosuperior quadrant*, is supplied by few branches of the sphenopalatine artery.

4 The *posteroinferior quadrant* is supplied by branches from greater palatine artery which pierce the perpendicular plate of palatine bone and passes up through the incisive fossa.

## **Venous Drainage**

The veins form a plexus which drains anteriorly into the facial vein; posteriorly, into the pharyngeal plexus of veins; and from the middle part, to the pterygoid plexus of veins.

## **Nerve Supply**

- 1 *General sensory nerves* derived from the branches of trigeminal nerve are distributed to whole of the lateral wall:
  - a. *Anterosuperior quadrant* is supplied by the anterior ethmoidal nerve branch of ophthalmic nerve (Fig. 15.11).
  - b. *Anteroinferior quadrant* is supplied by the anterior superior alveolar nerve, branch of infraorbital, continuation of maxillary nerve.
  - c. *Posterosuperior quadrant* is supplied by the lateral posterior superior nasal branches from the pterygopalatine ganglion.
  - d. *Posteroinferior quadrant* is supplied by the anterior palatine branch from the pterygopalatine ganglion.
- 2 Special sensory nerves or olfactory nerves are distributed to the upper part of the lateral wall just below the cribriform plate of the ethmoid up to the superior concha.

Note that the olfactory mucosa lies partly on the lateral wall and partly on the nasal septum.

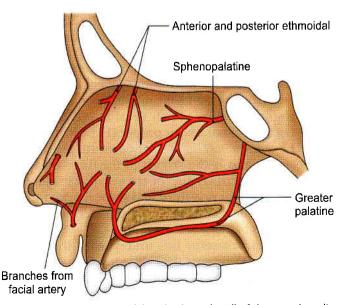

Fig. 15.10: Arteries supplying the lateral wall of the nasal cavity

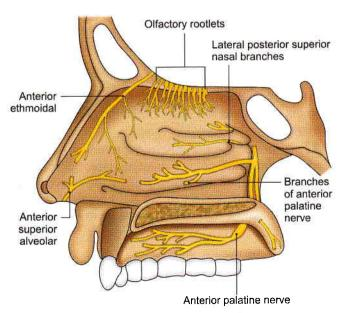

Fig. 15.11: Nerve supply of lateral wall of nasal cavity



## Lymphatic Drainage

Lymphatics from the anterior half of the lateral wall pass to the submandibular nodes, and from the posterior half, to the retropharyngeal and upper deep cervical nodes.

## **CLINICAL ANATOMY**

Hypertrophy of the mucosa over the inferior nasal concha is a common feature of allergic rhinitis, which is characterized by sneezing, nasal blockage and excessive watery discharge from the nose.

## PARANASAL SINUSES

#### DISSECTION

Remove the thin medial walls of the ethmoidal air cells, and look for the continuity with the mucous membrane of the nose. Remove the medial wall of maxillary air sinus extending anteriorly from opening of nasolacrimal duct till the greater palatine canal posteriorly. Now maxillary air sinus can be seen. Remove part of the roof of maxillary air sinus so that the maxillary nerve and pterygopalatine ganglion are identifiable in the pterygopalatine fossa.

Trace the infraorbital nerve in infraorbital canal in floor of orbit. Try to locate the sinuous course of anterior superior alveolar nerve into the upper incisor teeth.

#### **Features**

Paranasal sinuses are air filled spaces present within some bones around the nasal cavities. The sinuses, are frontal, maxillary, sphenoidal and ethmoidal. All of them open into the nasal cavity through its lateral wall (Fig. 15.12). The function of the sinuses is to make the skull lighter and add resonance to the voice. In infections of the sinuses or sinusitis, the voice is altered.

The sinuses are rudimentary, or even absent at birth. They enlarge rapidly during the ages of 6 to 7 years, i.e. time of eruption of permanent teeth and then after puberty. From birth to adult life, the growth of the sinuses is due to enlargement of the bones; in old age it is due to resorption of the surrounding cancellous bone.

The anatomy of individual sinuses is important as they are frequently infected.

#### Frontal Sinus

- 1 The frontal sinus lies in the frontal bone deep to the superciliary arch. It extends upwards above the medial end of the eyebrow, and backwards into the medial part of the roof of the orbit (Fig. 15.12).
- 2 It *opens* into the middle meatus of nose at the anterior end of the hiatus semilunaris either through the

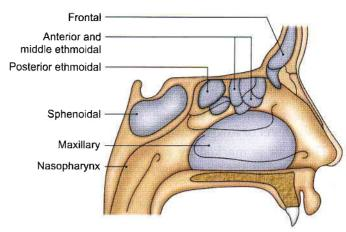

Fig. 15.12: Lateral wall of nasal cavity with location of paranasal sinuses

- infundibulum or through the frontonasal duct (Fig. 15.8).
- 3 The right and left sinuses are usually unequal in size; and rarely one or both may be absent. Their *average* height, width and anteroposterior depth are each about 2.5 cm. The sinuses are better developed in males than in females.
- 4 They are rudimentary or absent at birth. They are well developed between 7 and 8 years of age, but reach full size only after puberty.
- 5 Arterial supply: Supraorbital artery. Venous drainage: Into the supraorbital and superior ophthalmic veins.

*Lymphatic drainage:* To submandibular nodes. *Nerve supply:* Supraorbital nerve.

#### **Maxillary Sinus**

- 1 The maxillary sinus lies in the body of the maxilla (Fig. 15.2), and is the largest of all the paranasal sinuses. It is pyramidal in shape, with its base directed medially towards the lateral wall of the nose, and the apex directed laterally in the zygomatic process of the maxilla.
- 2 It *opens* into the middle meatus of the nose in the lower part of the hiatus semilunaris (Fig. 15.8). *The opening is nearer the roof* (Fig. 15.13).
- 3 In an isolated maxilla, the opening or hiatus of the maxillary sinus is large. However, in the intact skull the size of opening is reduced to 3 or 4 mm as it is overlapped by the following:
  - a. From above, by the uncinate process of the ethmoid, and the descending part of lacrimal bone.
  - b. From below, by the inferior nasal concha.
  - c. From behind, by the perpendicular plate of the palatine bone (Fig. 15.9). It is further reduced in size by the thick mucosa of nose.



- 4 The size of sinus is variable. Average measurements are: height—3.5 cm, width—2.5 cm and anteroposterior depth—3.5 cm (Fig. 15.12).
- 5 Its *roof* is formed by the floor of orbit, and is traversed by the infraorbital nerve. The *floor* is formed by the alveolar process of maxilla, and lies about 1 cm below the level of floor of the nose. The level corresponds to the level of lower border of the ala of nose.
  - The floor is marked by several conical elevations produced by the roots of upper molar and premolar teeth.
  - The roots may even penetrate the bony floor to lie beneath the mucous lining. The canine tooth may project into the anterolateral wall.
- 6 The maxillary sinus is the first paranasal sinus to *develop*.
- 7 Arterial supply: Facial, infraorbital and greater palatine arteries.
  - *Venous drainage* into the facial vein and the pterygoid plexus of veins.
  - Lymphatic drainage into the submandibular nodes.
  - *Nerve supply:* Posterior superior alveolar nerves from maxillary and anterior and middle superior alveolar nerves from infraorbital.

## Sphenoidal Sinus

- 1 The right and left sphenoidal sinuses lie within the body of sphenoid bone (Fig. 15.12). They are separated by a septum. The two sinuses are usually unequal in size. Each sinus opens into the sphenoethmoidal recess of corresponding half of the nasal cavity (Fig. 15.8).
- 2 Each sinus is related superiorly to the optic chiasma and the hypophysis cerebri; and laterally to the internal carotid artery and the cavernous sinus (*see* Fig. 12.5).
- 3 Arterial supply: Posterior ethmoidal and internal carotid arteries.
  - Venous drainage: Into pterygoid venous plexus and cavernous sinus.
  - *Lymphatic drainage:* To the retropharyngeal nodes. *Nerve supply:* Posterior ethmoidal nerve and orbital branches of pterygopalatine ganglion.

## **Ethmoidal Sinuses**

1 Ethmoidal sinuses are numerous small intercommunicating spaces which lie within the labyrinth of the ethmoid bone (Fig. 15.2). They are completed from above by the orbital plate of the frontal bone, from behind by the sphenoidal conchae and the orbital process of the palatine bone, and anteriorly by the lacrimal bone. The sinuses are divided into anterior, middle and posterior groups (Fig. 15.12).

- 2 The anterior ethmoidal sinus is made up of 1 to 11 air cells, opens into the anterior part of the hiatus semilunaris of the nose. It is supplied by the anterior ethmoidal nerve and vessels. Its lymphatics drain into the submandibular nodes.
- 3 The *middle ethmoidal sinus* consisting of 1 to 7 air cells open into the middle meatus of the nose. It is supplied by the anterior ethmoidal nerve and vessels and the orbital branches of the pterygopalatine ganglion. Lymphatics drain into the submandibular nodes (Fig. 15.8).
- 4 The posterior ethmoidal sinus consisting of 1 to 7 air cells open into the superior meatus of the nose. It is supplied by the posterior ethmoidal nerve and vessels and the orbital branches of the pterygopalatine ganglion. Lymphatics drain into the retropharyngeal nodes.

## **CLINICAL ANATOMY**

- Infection of a sinus is known as sinusitis. It causes headache and persistent, thick, purulent discharge from the nose. Diagnosis is assisted by transillumi nation and radiography. A diseased sinus is opaque.
- The maxillary sinus is most commonly involved. It may be infected from the nose or from a caries tooth. Drainage of the sinus is difficult because its ostium lies at a higher level than its floor. Hence, the sinus is drained surgically by making an artificial opening near the floor in one of the following two ways:
  - a. Antrum puncture can be done by breaking the lateral wall of the inferior meatus and pushing in fluid and letting it drain through the natural orifice with head in dependent position (Fig. 15.13).
  - b. An opening can be made at the canine fossa through the vestibule of the mouth, deep to the upper lip (Caldwell-Luc operation).
- Carcinoma of the maxillary sinus arises from the mucosal lining. Symptoms depend on the direction of growth.
  - a. Invasion of the orbit causes proptosis and diplopia. If the infraorbital nerve is involved, there is facial pain and anaesthesia of the skin over the maxilla.
  - b. Invasion of the floor may produce a bulging and even ulceration of the palate.
  - c. Forward growth obliterates the canine fossa and produces a swelling of the face.
  - d. Backward growth may involve the palatine nerves and produce severe pain referred to the upper teeth.

- e. Growth in a medial direction produces nasal obstruction, epistaxis and epiphora.
- f. Growth in a lateral direction produces a swelling on the face and a palpable mass in the labiogingival groove.
- Frontal sinusitis and ethmoiditis can cause oedema of the lids secondary to infection of the sinuses.
- Pain from ethmoid air sinus may be referred to forehead, as both are supplied by ophthalmic division of trigeminal nerve.
- Pain of maxillary sinusitis may be referred to upper teeth and infraorbital skin as all these are supplied by the maxillary nerve.



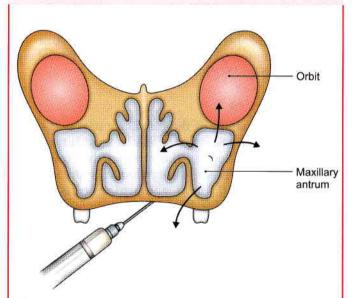

**Fig. 15.13:** Antrum puncture. Directions to show the invasion of the carcinoma of maxillary sinus

## PTERYGOPALATINE FOSSA

This is small pyramidal space situated deeply, below the apex of the orbit (Fig. 15.14).

#### **BOUNDARIES**

Study the boundaries on the skull.

*Anterior:* Superomedial part of the posterior surface of the maxilla.

*Posterior:* Root of the pterygoid process and adjoining part of the anterior surface of the greater wing of the sphenoid.

*Medial:* Upper part of the perpendicular plate of the palatine bone. The orbital and sphenoidal processes of the bone also take part.

*Lateral:* The fossa opens into the infratemporal fossa through the pterygomaxillary fissure.

Superior: Undersurface of the body of sphenoid.

*Inferior:* Closed by the pyramidal process of the palatine bone in the angle between the maxilla and the pterygoid process.

#### **COMMUNICATIONS**

*Anteriorly:* With the orbit through the medial end of the inferior orbital fissure (Fig. 15.14).

## Posteriorly:

- 1 Middle cranial fossa through the foramen rotundum.
- 2 Foramen lacerum through the pterygoid canal.
- 3 Pharynx through the palatinovaginal canal.

Medially: With the nose through sphenopalatine foramen.

Laterally: With the infratemporal fossa through the pterygomaxillary fissure.

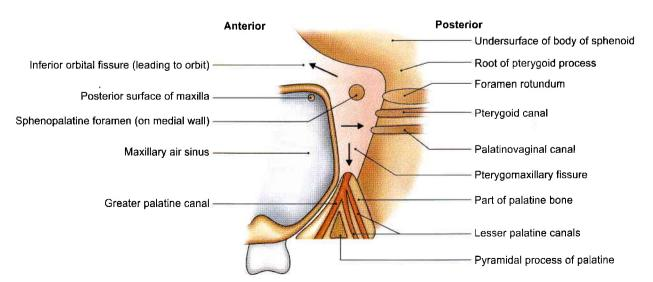

Fig. 15.14: Scheme to show the pterygopalatine fossa and its communications

## mebooksfree.com



*Inferiorly:* With the oral cavity through the greater and lesser palatine canals.

#### **CONTENTS**

- 1 Third part of the maxillary artery and its branches which bear the same names as the branches of the pterygopalatine ganglia and accompany all of them.
- 2 Maxillary nerve and its two branches, zygomatic and posterior superior alveolar.
- 3 Pterygopalatine ganglion and its numerous branches containing fibres of the maxillary nerve mixed with autonomic nerves.

## **Maxillary Nerve**

It arises from the trigeminal ganglion, runs forwards in the lateral wall of the cavernous sinus below the ophthalmic nerve, and leaves the middle cranial fossa by passing through the foramen rotundum (see Fig. 12.13). Next, the nerve crosses the upper part of pterygopalatine fossa, beyond which it is continued as the infraorbital nerve.

In the middle cranial fossa maxillary nerve gives a meningeal branch.

In the pterygopalatine fossa, the nerve is related to the pterygopalatine ganglion, and gives off the ganglionic, posterior superior alveolar and zygomatic nerves.

## Ganglionic Branches

The pterygopalatine ganglion is suspended by the ganglionic branches.

## Posterior Superior Alveolar Nerve

Enters the posterior surface of the body of the maxilla, and supplies the three upper molar teeth and the adjoining part of the gum.

## Zygomatic Nerve

It is a branch of the maxillary nerve, given off in the pterygopalatine fossa. It enters the orbit through the lateral end of the inferior orbital fissure, and runs along the lateral wall, outside the periosteum, to enter the zygomatic bone. Just before or after entering the bone, it divides into two terminal branches, the zygomaticofacial and zygomaticotemporal nerves which supply the skin of the face and of the anterior part of the temple (see Fig. 2.22). The communicating branch to the lacrimal nerve, which contains secretomotor fibres to the lacrimal gland, arises from the zygomaticotemporal nerve, and runs in the lateral wall of the orbit (Fig. 15.15).

## Infraorbital Nerve

It is the continuation of the maxillary nerve. It enters the orbit through the *inferior orbital fissure*. It then runs forwards on the floor of the orbit or the roof of the maxillary sinus, at first in the *infraorbital groove* and then in the *infraorbital canal* remaining outside the periosteum of the orbit. It emerges on the face through the *infraorbital foramen* and terminates by dividing into palpebral, nasal and labial branches. The nerve is accompanied by the infraorbital branch of the third part

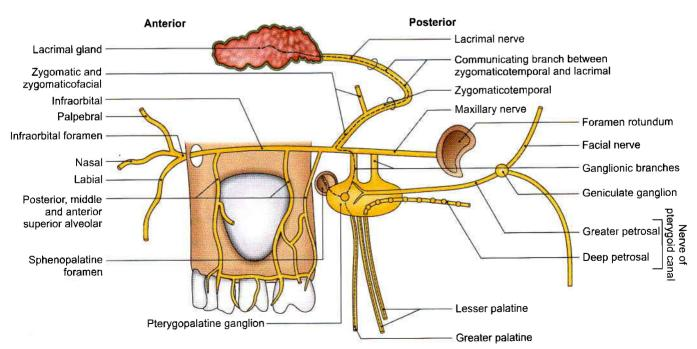

Fig. 15.15: Maxillary nerve with pterygopalatine ganglion, postganglionic fibres are dashed



of the maxillary artery and the accompanying vein (see Fig. 2.22).

#### **Branches**

- 1 The *middle superior alveolar nerve* arises in the infraorbital groove, runs in the lateral wall of the maxillary sinus, and supplies the upper premolar teeth.
- 2 The *anterior superior alveolar nerve* arises in the infraorbital canal, and runs in a sinuous canal having a complicated course in the anterior wall of the maxillary sinus. It supplies the upper incisor and canine teeth, the maxillary sinus, and the anteroinferior part of the nasal cavity.
- 3 Terminal branches palpebral, nasal and labial supply a large area of skin on the face. They also supply the mucous membrane of the upper lip and cheek (see Fig. 2.22).

## PTERYGOPALATINE GANGLION/SPHENO-PALATINE GANGLION/GANGLION OF HAY FEVER

## DISSECTION

Trace the connections, and branches of pterygopalatine ganglion. It is responsible for supplying secretomotor fibres to the glands of nasal cavity, palate, pharynx and the lacrimal gland. It is also called *Hay fever ganglion* as inflammation of the ganglion causes allergic sinusitis.

#### **Features**

Pterygopalatine is the largest parasympathetic peripheral ganglion. It serves as a relay station for secretomotor fibres to the lacrimal gland and to the mucous glands of the nose, paranasal sinuses, palate and pharynx. Topographically, it is related to the maxillary nerve, but functionally it is connected to facial nerve through its greater petrosal branch.

The flattened ganglion lies in the pterygopalatine fossa just below the maxillary nerve, in front of the pterygoid canal and lateral to the sphenopalatine foramen (Figs 15.15 and 15.16).

#### CONNECTIONS

1 The parasympathetic root of the ganglion is formed by the nerve of the pterygoid canal. It carries preganglionic fibres that arise from neurons present near the superior salivatory and lacrimatory nuclei, and pass through the nervus intermedius, the facial nerve, the geniculate ganglion, the greater petrosal nerve and the nerve of the pterygoid canal to reach the ganglion. The fibres relay in the ganglion. Postganglionic fibres arise in the ganglion to supply secretomotor nerves

- to the lacrimal gland and to the mucous glands of the nose, the paranasal sinuses, the palate and the nasopharynx (Fig. 15.2).
- 2 The *sympathetic root* is also derived from the nerve of the pterygoid canal. It contains postganglionic fibres arising in the *superior cervical sympathetic ganglion* which pass through the internal carotid plexus, the *deep petrosal nerve* and the *nerve of the pterygoid* canal to reach the ganglion. The fibres pass through the ganglion without relay, and supply vasomotor nerves to the mucous membrane of the nose, the paranasal sinuses, the palate and the nasopharynx (*see* Table 1.3).
- 3 The *sensory roots* come from the maxillary nerve. Its fibres pass through the ganglion without relay. They emerge in the branches described below (Fig. 15.15).

#### **BRANCHES**

The branches of the ganglion are actually branches of the maxillary nerve. They also carry parasympathetic and sympathetic fibres which pass through the ganglion. The branches are:

- 1 *Orbital branches* pass through the inferior orbital fissure, and supply the periosteum of the orbit, and the orbitalis muscle which is involuntary (Fig. 15.15).
- 2 Palatine branches the greater or anterior palatine nerve descends through the greater palatine canal, and supplies the hard palate and the labial aspect of the upper gums. The lesser or middle and posterior palatine nerves supply the soft palate and the tonsil (Figs 15.16a and b).
- 3 Nasal branches enter the nasal cavity through the sphenopalatine foramen (Fig. 15.15). The lateral posterior superior nasal branches, about six in number supply the posterior parts of the superior and middle conchae (Fig. 15.11).
  - The medial posterior superior nasal branches, two or three in number supply the posterior part of the roof of the nose and of the nasal septum (Fig. 15.6). The largest of these nerves is known as the nasopalatine nerve which descends up to the anterior part of the hard palate through the incisive foramen (Fig. 15.6).
- 4 The *pharyngeal branch* passes through the palatinovaginal canal and supplies the part of the nasopharynx behind the auditory tube (Figs 15.16a and b).
- 5 *Lacrimal branch*: The postganglionic fibres pass back into the maxillary nerve to leave it through its zygomatic nerve and its zygomaticotemporal branch, a communicating branch to lacrimal nerve to supply the secretomotor fibres to the lacrimal gland (Fig. 15.15).

Flow chart 15.1 shows the pathway for secretomotor fibres to lacrimal gland.





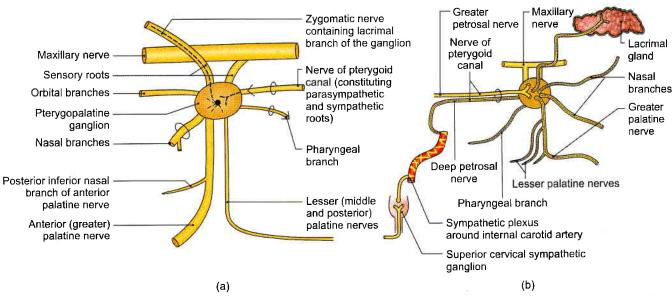

Figs 15.16a and b: (a) Connections of the pterygopalatine ganglion, and (b) roots and branches of pterygopalatine ganglion

Flow chart 15.1: The secretomotor fibres for lacrimal gland



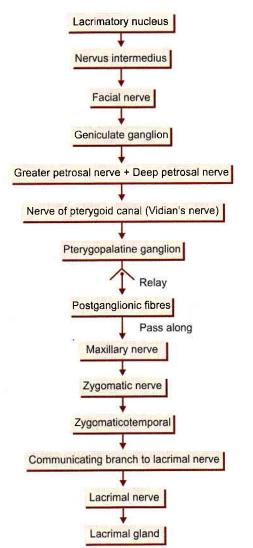

## **CLINICAL ANATOMY**

- Trigeminal neuralgia affecting its maxillary branch produces symptoms in the area of its distribution. The nerve can be anaesthetized at the foramen rotundum.
- The pterygopalatine ganglion if irritated or infected causes congestion of the glands of palate and nose including the lacrimal gland producing running nose and lacrimation. The condition is called hay fever. The ganglion is called 'ganglion of hay fever.
- Maxillary nerve carries the afferent limb fibres of the sneeze reflex as it carries general sensation from the nasal mucous membrane.

#### SUMMARY OF PTERYGOPALATINE FOSSA

It contains three or multiple of three structures:

Three contents:

- Maxillary nerve
- 3rd part of maxillary artery
- Pterygopalatine ganglion.

Three names of ganglion:

- Sphenopalatine
- Pterygopalatine
- Ganglion of hay fever.

Three structures traversing in openings in posterior wall:

- Maxillary nerve through foramen rotundum.
- Nerve of pterygoid canal through pterygoid canal.
- Pharyngeal branch through palatinovaginal canal.

Three structures through inferior orbital fissure:

- Infraorbital nerve.
- Zygomatic nerve.
- Orbital branches of the ganglion.

mebooksfree.com



Three structures through inferior openings:

- Anterior palatine nerve and greater palatine vessels.
- Two posterior palatine nerves and lesser palatine vessels.

Three structures through medial opening:

- Nasopalatine nerve and sphenopalatine vessels.
- Medial posterior superior nasal branches.
- Lateral posterior superior nasal branches.

Three roots of the ganglion: Sensory, sympathetic and secretomotor.

- $3 \times 2$  branches of the ganglion: Orbital, pharyngeal, for lacrimal gland, anterior palatine, posterior palatine and nasopalatine branches.
- 3 × 2 branches of 3rd part of maxillary artery: Posterior superior alveolar, infraorbital, *sphenopalatine*, pharyngeal, artery of pterygoid canal and greater palatine.

## FACTS TO REMEMBER

- Artery of epistaxis is sphenopalatine
- Upper few mm of lateral wall of nose and septum of nose are lined by olfactory epithelium with bipolar neurons in it.
- Most of the nerves and blood vessels to the lateral wall of nose and septum of nose are common. The difference is in their magnitude.
- Maxillary sinusitis is the commonest chronic sinusitis.
- Into the middle meatus of nose drain 4 sets of air sinuses.

- Sinusitis may occur due to air pollution.
- Pterygopalatine ganglion is the ganglion of "hay fever". It gives secretomotor fibres to lacrimal gland, nasal, palatal and pharyngeal gland.
- Pain of maxillary sinusitis is referred to upper teeth; of ethmoidal sinusitis to medial side of orbit and of frontal sinusitis to forehead.

## CLINICOANATOMICAL PROBLEM

A child during hot summer months is playing in the park. He picks up his nose, and it starts bleeding

- What is the source of the bleeding?
- Name the arteries supplying septum of the nose.

Ans: The source of the nasal bleeding or epistaxis is injury to the large capillary plexus situated at the anteroinferior part of the septum of nose. It is called Kiesselbach's plexus and the area is also known as Little's area.

The arteries supplying the septum of nose are:

- 1. Anterior ethmoidal, branch of ophthalmic which is a branch of internal carotid
- 2. Superior labial, a branch of facial artery, which in turn is a branch of external carotid artery
- 3. Large sphenopalatine artery. This is the continuation of 3rd part of maxillary artery, one of the terminal branches of external carotid artery.
- 4. Some branches from greater palatine artery, a branch of maxillary artery.

### MULTIPLE CHOICE QUESTIONS

- 1. Which of the following is the artery of epistaxis?
  - a. Anterior ethmoidal b. Greater palatine
  - c. Sphenopalatine
- d. Superior labial
- **2.** Which one of the following air sinuses does not drain in the middle meatus of nose?
  - a. Anterior ethmoidal air sinuses
  - b. Middle ethmoidal air sinuses
  - c. Posterior ethmoidal air sinuses
  - d. Maxillary air sinus
- **3.** Which of the following air sinus is first to develop?
  - a. Maxillary air sinus
  - b. Ethmoidal air sinus

- c. Frontal air sinus
- d. Sphenoidal air sinus
- 4. Nerve to pterygoid canal is formed by:
  - a. Greater petrosal and deep petrosal
  - b. Lesser petrosal and deep petrosal
  - c. Greater petrosal and external petrosal
  - d. Lesser petrosal and external petrosal
- 5. Which air sinus is most commonly infected?
  - a. Ethmoidal
- b. Frontal
- c. Maxillary
- d. Sphenoidal
- **6.** Length of auditory tube in adult person is:
  - a. 36 mm
- b. 3.6 mm
- c. 46 mm
- d. 48 mm

## **ANSWERS**

1. c 2. c 3. a 4. a 5. c 6. a



# Larynx

Always laugh with others, never at them

—Thacker

#### INTRODUCTION

The larynx (Latin *upper windpipe*) is the organ for production of voice or phonation. It is also an air passage, and acts as a sphincter at the inlet of the lower respiratory passages. The upper respiratory passages include the nose, the nasopharynx and the oropharynx.

Larynx or voice box is well developed in humans. Its capabilities are greatly enhanced by the large "vocalisation area" in the lower part of motor cortex. Our speech is guided and controlled by the cerebral cortex. God has given us two ears and one mouth; to hear more, contemplate and speak less according to time and need.

A man's language is an "index of intellect". One speaks during the expiratory phase of respiration. Larynx is a part of the respiratory system allowing two-way flow of gases. It is kept patent because an adult is breathing about 15 times per minute, unlike the oesophagus which opens at the time of eating or drinking only.

## ANATOMY OF LARYNX

#### DISSECTION

Identify sternothyroid muscle in the sagittal section of head and neck and define its attachments on the thyroid cartilage. Define the attachments of inferior constrictor muscle from both cricoid and thyroid cartilages including the fascia overlying the cricothyroid muscle.

Cut through the inferior constrictor muscle to locate articulation of inferior horn of thyroid cartilage with cricoid cartilage, i.e. cricothyroid joint. Define the median cricothyroid ligament.

Identify ligament thyrohyoid muscle. Remove this muscle to identify thyrohyoid membrane. Identify superior laryngeal vessels and internal laryngeal nerve piercing this membrane.

Identify epiglottis, thyroepiglottic and hyoepiglottic ligaments.

Strip the mucous membrane from the posterior surfaces of arytenoid and cricoid cartilages. Identify posterior cricoarytenoid, transverse arytenoid and oblique arytenoid muscles.

Recurrent laryngeal nerve was seen to enter larynx deep to the inferior constrictor muscle.

Identify cricothyroid muscle, which is the only intrinsic muscle of larynx placed on the external aspect of larynx. Remove the lower half of lamina of thyroid cartilage including the inferior horn of thyroid cartilage. Visualise the thyroarytenoid muscle in the vocal fold.

#### SITUATION AND EXTENT

The larynx lies in the anterior midline of the neck, extending from the root of the tongue to the trachea. In the adult male, it lies in front of the third to sixth cervical vertebrae, but in children and in the adult female it lies at a little higher level (Figs 16.1a to c).

#### SIZE

The length of the larynx is 44 mm in males and 36 mm in females. At puberty, the male larynx grows rapidly and becomes larger, seen as prominent angle of thyroid cartilage (Adam's apple); which makes his voice louder and low pitched. The pubertal growth of the female larynx is negligible, and her voice is high pitched. Internal diameter up to 3 yrs it is 3 mm and adult it is 12 mm.

#### **CONSTITUTION OF LARYNX**

The larynx is made up of a skeletal framework of cartilages. The cartilages are connected by joints, ligaments and membranes; and are moved by a number of muscles. The cavity of the larynx is lined by mucous membrane.

## mebooksfree.com





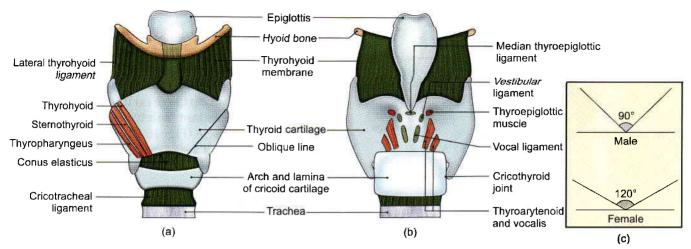

Figs 16.1a to c: Skeleton of the larynx: (a) Anterior view, (b) posterior view, and (c) angle of thyroid laminae in male and female

## Cartilages of Larynx

The larynx contains nine cartilages, of which three are unpaired and three, paired.

## **Unpaired Cartilages**

- 1 Thyroid (Greek shield like)
- 2 Cricoid (Greek ring like)
- 3 Epiglottis (Greek leaf like) (Fig. 16.1a)

## **Paired Cartilages**

- 1 Arytenoid (Greek cup shaped) (Fig. 16.1b)
- 2 Corniculate (Latin horn shaped)
- 3 Cuneiform (Latin wedge shaped)

#### Thyroid Cartilage

This cartilage is V-shaped in cross-section. It consists of right and left laminae (Fig. 16.1a). Each lamina is roughly quadrilateral. The laminae are placed obliquely relative to the midline, their posterior borders are far apart, but the anterior borders approach each other at an angle that is about 90 degrees in the male and about 120 degrees in the female (Fig. 16.1c).

The lower parts of the anterior borders of the right and left laminae fuse and form a median projection called the *laryngeal prominence*. The upper parts of the anterior borders do not meet. They are separated by the *thyroid notch*. The posterior borders are free. They are prolonged upwards and downwards as the superior and inferior cornua or horns. The superior cornua is connected with the greater cornua of the hyoid bone by the lateral *thyrohyoid ligament*.

The inferior cornua articulates with the cricoid cartilage to form the *cricothyroid joint* (Fig. 16.2).

The inferior border of the thyroid cartilage is convex in front and concave behind. In the median plane, it is connected to the cricoid cartilage by the *conus elasticus*.

The *outer surface* of each lamina is marked by an oblique line which extends from the superior thyroid

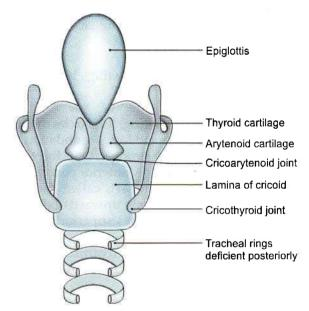

Fig. 16.2: Cartilages of the larynx: Posterior view

tubercle in front of the root of superior cornua to the inferior thyroid tubercle behind the middle of inferior border. The (i) thyrohyoid, (ii) sternothyroid and (iii) thyropharyngeus part of inferior constrictor of pharynx are attached to the oblique line.

## Attachments

Lower border and inferior cornua gives insertion to triangular cricothyroid. Along the posterior border connecting superior and inferior cornua is the insertion of (i) palatopharyngeus, (ii) salpingopharyngeus, (iii) stylopharyngeus (Fig. 16.3).

On inner aspect are attached

- a. Median thyroepiglottic ligament,
- b. Thyroepiglottic muscle on each side,
- c. Vestibular fold on each side,
- d. Vocal fold on each side,



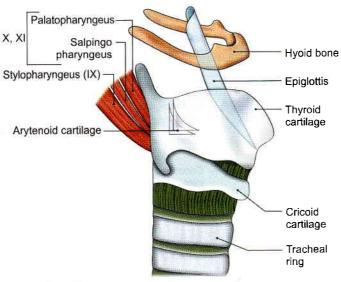

Fig. 16.3: Cartilages of the larynx: Lateral view

- e. Thyroarytenoid and
- f. Vocalis muscle on each side (Figs 16.1 and 16.4).

## Cricoid Cartilage

This cartilage is shaped like a ring. It encircles the larynx below the thyroid cartilage and forms foundation stone of larynx. It is thicker and stronger than the thyroid cartilage. The ring has a narrow anterior part called the *arch*, and a broad posterior part, called the *lamina* (Fig. 16.2). The lamina projects upwards behind the thyroid cartilage, and articulates superiorly with the arytenoid cartilages.

The inferior cornua of the thyroid cartilage articulates with the side of the cricoid cartilage at the junction of the arch and lamina.

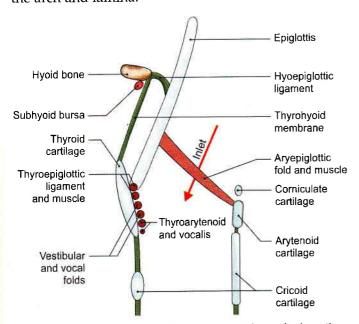

Fig. 16.4: Cartilages of the larynx as seen in sagittal section

#### Attachments

Anterior part of arch of cricoid gives origin to triangular *cricothyroid muscle*, a tensor of vocal cord (Fig. 16.9).

Anterolateral aspect of arch gives origin to *lateral* cricoarytenoid muscle, an adductor of vocal cord.

Lamina of cricoid cartilage on its outer aspects gives origin to a very important "safety muscle", the posterior cricoarytenoid muscle (Fig. 16.10).

Cricothyroid and quadrate membranes are also attached (Fig. 16.5a).

## **Epiglottic Cartilage/Epiglottis**

This is a *leaf-shaped* cartilage placed in the anterior wall of the upper part of the larynx. Its *upper end* is broad and free, and projects upwards behind the hyoid bone and the tongue (Fig. 16.5b).

The *lower end* or thyroepiglottic ligament is pointed and is attached to the upper part of the angle between the two laminae of the thyroid cartilage (Figs 16.1b and 16.4).

#### Attachments

The right and left margins of the cartilage provide attachment to the aryepiglottic folds. Its *anterior surface* is connected:

- a. To the tongue by a median *glossoepiglottic fold* (see Fig. 17.1)
- b. To the hyoid bone by the hyoepiglottic ligament (Fig. 16.4). The *posterior surface* is covered with mucous membrane, and presents a tubercle in the lower part (Fig. 16.15).

Thyroepiglottic muscle is attached between thyroid cartilage and margins of epiglottis. It keeps the inlet of larynx patent for breathing.

*Aryepiglottic muscle* closes inlet during swallowing (Fig. 16.11a).

## Arytenoid Cartilage

These are two small *pyramid-shaped* cartilages lying on the upper border of the lamina of the cricoid cartilage. The *apex* of the arytenoid cartilage is curved posteromedially and articulates with the corniculate cartilage. Its *base* is concave and articulates with the lateral part of the upper border of the cricoid lamina. It is prolonged anteriorly to form the *vocal process*, and laterally to form the *muscular process* (Fig. 16.3). The *surfaces* of the cartilage are anterolateral, medial and posterior (Figs 16.2 to 16.4).

#### Attachments

Vocal process: Vocal fold and vocalis muscle is attached.

Above vocal process: Vestibular fold attached.

Muscular process: Posterior aspect gives insertion to posterior cricoarytenoid.





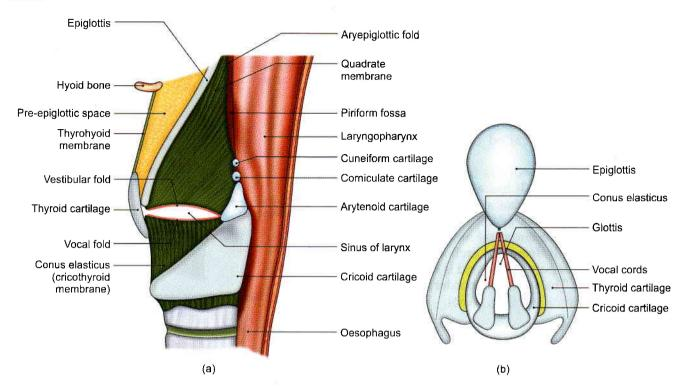

Figs 16.5a and b: (a) Ligaments and membranes of the larynx. Note the quadrate membrane and the conus elasticus, and (b) vocal cords and inlet of larynx seen

Anterior aspect gives insertion to lateral cricoarytenoid.

*Posterior surface:* Transverse arytenoid across the two cartilages.

Between base and apex of arytenoid is *oblique* arytenoid which continues as aryepiglottic muscle into two sides of epiglottis.

Quadrangular or quadrate membrane is attached between arytenoid, epiglottis and thyroid cartilages.

## Corniculate Cartilages

These are two small conical nodules which articulate with the apex of the arytenoid cartilages, and are directed posteromedially. They lie in the posterior parts of the aryepiglottic folds (Fig. 16.5a).

#### Cuneiform Cartilages

These are two small rod-shaped pieces of cartilage placed in the aryepiglottic folds just ventral to the corniculate cartilages (Fig. 16.5a).

## **Histology of Laryngeal Cartilages**

The thyroid, cricoid cartilages, and the basal parts of the arytenoid cartilages are made up of the hyaline cartilage. They may ossify after the age of 25 years. The other cartilages of the larynx, e.g. epiglottis, corniculate, cuneiform and processes of the arytenoid are made of the elastic cartilage and do not ossify.

## **Laryngeal Joints**

The *cricothyroid joint* is a *synovial* joint between the inferior cornua of the thyroid cartilage and the side of the cricoid cartilage. It permits rotatory movements around a transverse axis passing through both cricothyroid joints permitting tension and relaxation of vocal cords. There is some gliding movement also in different directions (Fig. 16.2).

The *cricoarytenoid joint* is also a *synovial* joint between the base of the arytenoid cartilage and the upper border of the lamina of the cricoid cartilage. It permits rotatory movements around a vertical axis permitting adduction and abduction of the vocal cords and also gliding movements in all directions (Fig. 16.2).

## Laryngeal Ligaments and Membranes Extrinsic

- 1 The *thyrohyoid membrane* connects the thyroid cartilage to the hyoid bone. Its median and lateral parts are thickened to form the median and lateral thyrohyoid ligaments (Fig. 16.5). The membrane is pierced by the internal laryngeal nerve, and by the superior laryngeal vessels.
- 2 The *hyoepiglottic ligament* connects the upper end of the epiglottic cartilage to the hyoid bone (Fig. 16.4).
- 3 The *cricotracheal ligament* connects the cricoid cartilage to the upper end of the trachea (Fig. 16.1).



#### Intrinsic

The intrinsic ligaments are part of a broad sheet of fibroelastic tissue, known as the *fibroelastic membrane* of the larynx. This membrane is placed just outside the mucous membrane. It is interrupted on each side by the sinus of the larynx. The part of the membrane above the sinus is known as the *quadrate membrane*, and the part below the sinus is called the *conus elasticus* (Fig. 16.5a).

The *quadrate membrane* extends from the arytenoid cartilage to the epiglottis. It has a lower free border which forms the *vestibular fold* and an upper border which forms the *aryepiglottic fold*.

The conus elasticus or cricovocal membrane extends upwards and medially from the arch of the cricoid cartilage. The anterior part is thick and is known as the cricothyroid ligament. The upper free border of the conus elasticus forms the vocal fold (Fig. 16.5b).

## **Cavity of Larynx**

- 1 The cavity of the larynx extends from the inlet of the larynx to the lower border of the cricoid cartilage. The *inlet of the larynx* is placed obliquely. It looks backwards and upwards, and opens into the laryngopharynx. The inlet is *bounded anteriorly*, by the epiglottis; *posteriorly*, by the interarytenoid fold of mucous membrane; and *on each side*, by the aryepiglottic fold (Fig. 16.5).
  - Internal diameter: Up to 3 years, 3 mm; every year it increases by 1 mm up to 12 years.
- 2 Within the cavity of larynx, there are two folds of mucous membrane on each side. The upper fold is the *vestibular fold*, and the lower fold is the *vocal fold*. The space between the right and left vestibular folds is the *rima vestibuli*; and the space between the vocal folds is the *rima glottidis* (Fig. 16.6).

The vocal fold is attached anteriorly to the middle of the angle of the thyroid cartilage on its posterior aspect; and posteriorly to the vocal process of the arytenoid cartilage (Fig. 16.11b).

The rima glottidis is limited posteriorly by an interarytenoid fold of mucous membrane.

The rima, therefore, has an anterior intermembranous part (three-fifth) and a posterior intercartilaginous part (Fig. 16.15a).

The rima is the narrowest part of the larynx. It is longer (23 mm) in males than in females (17 mm).

- 3 The vestibular and vocal folds divide the cavity of the larynx into three parts.
  - a. The part above the vestibular fold is called the *vestibule* of the larynx or supraglottis.
  - b. The part between the vestibular and vocal folds is called the sinus or *ventricle* of the larynx (Fig. 16.6).

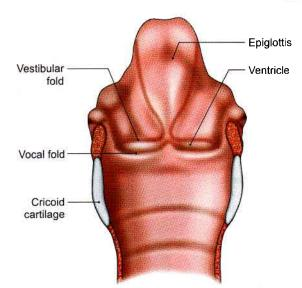

Fig. 16.6: Posterior view of spread out larynx

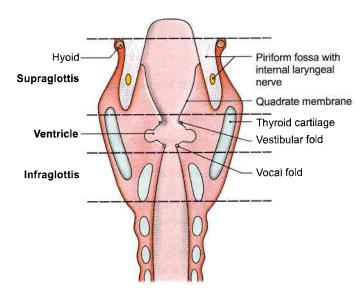

Fig. 16.7: Cavity of larynx and position of piriform fossa

c. The part below the vocal folds is called the *infra-glottis* (Fig. 16.7).

The sinus of Morgagni or ventricle of the larynx is a narrow fusiform cleft between the vestibular and vocal folds. The anterior part of the sinus is prolonged upwards as a diverticulum between the vestibular fold and the lamina of the thyroid cartilage. This extension is known as the saccule of the larynx. The saccule contains mucous glands which help to lubricate the vocal folds. It is often called oil can of larynx.

## Mucous Membrane of Larynx

1 The anterior surface and upper half of the posterior surface of the epiglottis, the upper parts of the aryepiglottic folds, and the vocal folds are lined by the *stratified squamous epithelium*. The rest of the



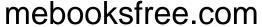

- laryngeal mucous membrane is covered with the ciliated columnar epithelium.
- 2 The mucous membrane is loosely attached to the cartilages of the larynx except over the vocal ligaments and over the posterior surface of the epiglottis where it is thin and firmly adherent.
- 3 The *mucous glands* are absent over the vocal cords, but are plentiful over the anterior surface of the epiglottis, around the cuneiform cartilages and in the vestibular folds. The glands are scattered over the rest of the larynx.

#### CLINICAL ANATOMY

- Since the larynx or glottis is the narrowest part of the respiratory passages, foreign bodies are usually lodged here.
- Infection of the larynx is called laryngitis. It is characterized by hoarseness of voice.
- Laryngeal oedema may occur due to a variety of causes. This can cause obstruction to breathing.
- Misuse of the vocal cords may produce nodules on the vocal cords mostly at the junction of anterior one-third and posterior two-thirds. These are called Singer's nodules or Teacher's nodules (Fig. 16.8).
- Fibreoptic flexible laryngoscopy: Under local anaesthesia flexible laryngoscope is passed and larynx well visualised.
- *Microlaryngoscopy:* This procedure is performed under operating microscope. Vocal cord tumors and diseases are excised by this method.
- External examination of larynx: Head is flexed in sitting position. Examiner stands behind and palpates larynx and neck with finger tips for tumour, swelling, lymphadenitis, etc.
- Speech analysis is also necessary in laryngeal diseases.
- Foreign body in larynx: At times fish bones may get impacted in the vallecula or piriform fossa. Often these bones just scratch the mucosa on their way down, and the person gets a feeling of foreign body sensation, due to a dull visceral pain caused by the scratch.
- Piriform fossa lies between quadrate membrane and medial side of thyroid cartilage. It is traversed by internal laryngeal nerve. Piriform fossa is used to smuggle out precious stones, diamonds, etc. It is called *smuggler's fossa* (Fig. 16.7).
- The mucous membrane of the larynx is supplied by X nerve through superior laryngeal or recurrent laryngeal nerves. So laryngeal tumours may also cause referred pain in the ear partly supplied by auricular branch of X nerve.

- Large foreign bodies may block laryngeal inlet leading to suffocation.
- Small foreign bodies may lodge in laryngeal ventricle, cause reflex closure of the glottis and suffocation.
- Inflammation of upper larynx may cause oedema of supraglottis part. It does not extend below vocal cords because mucosa is adherent to vocal ligament.



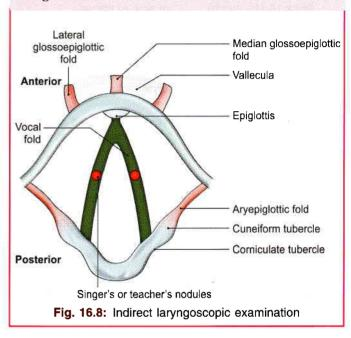

#### Intrinsic Muscles of Larynx

The attachments of intrinsic muscles of larynx are presented in Table 16.1 and their main action shown in Table 16.2.

#### Nerve Supply

All intrinsic muscles of the larynx are supplied by the recurrent laryngeal nerve except for the cricothyroid which is supplied by the external laryngeal nerve.

#### Actions

The vocal process and muscular processes move in opposite directions. Any muscle which pulls the muscular process medially, pushes the vocal process laterally, resulting in abduction of vocal cords. This is done by only one pair of muscle, the posterior cricoarytenoid.

Muscles which pull the muscular process forward and laterally will push the vocal process medially causing adduction of vocal cords (Fig. 16.11b). This is done by lateral cricoarytenoid and transverse arytenoid.

The cricothyroid causes rocking movement of thyroid forwards and downwards at cricothyroid joints, thus tensing and lengthening the vocal cords (Fig. 16.9).



Table 16.1: Intrinsic muscles of the larynx				
Muscle		Origin	Fibres	Insertion
1.	Cricothyroid The only muscle outside the larynx (Fig. 16.9)	Lower border and lateral surface of cricoid	Fibres pass backwards and upwards	Inferior cornua and lower border of thyroid cartilage. It is called 'tuning fork of larynx'
2.	Posterior cricoarytenoid triangular (Fig. 16.10)	Posterior surface of the lamina of cricoid	Upwards and laterally	Posterior aspect of muscular process of arytenoid
3.	Lateral cricoarytenoid (Figs 16.11a and b)	Lateral part of upper border of arch of cricoid	Upwards and backwards	Anterior aspect of muscular process of arytenoid
4.	Transverse arytenoid Unpaired muscle (Fig. 16.10)	Posterior surface of one arytenoid	Transverse	Posterior surface of another arytenoid
5,6	. <b>Oblique arytenoid</b> and <b>aryepiglottic</b> (Fig. 16.10)	Muscular process of one arytenoid	Oblique	Apex of the other arytenoid. Some fibres are continued as <i>aryepiglottic</i> muscle to the edge of the epiglottis
7,8	. <b>Thyroarytenoid and</b> <b>thyroepiglottic</b> (Figs 16.11a and b)	Thyroid angle and adjacent cricothyroid ligament	Backwards and upwards	Anterolateral surface of arytenoid cartilage. Some of the upper fibres of thyroarytenoid curve upwards into the aryepiglottic fold to reach the edge of epiglottis, known as <i>thyroepiglottic</i>
9.	Vocalis (Fig. 16.12)	Vocal process of arytenoid cartilage	Pass forwards	Vocal ligament and thyroid angle.

Table 16.2: Muscles acting on the larynx			
Movement	Muscle		
1. Elevation of larynx	Thyrohyoid, mylohyoid		
2. Depression of larynx	Sternothyroid, sternohyoid		
3. Opening inlet of larynx	Thyroepiglottic		
4. Closing inlet of larynx	Aryepiglottic		
5. Abductor of vocal cords	Posterior cricoarytenoid only		
6. Adductor of vocal cords	Lateral cricoarytenoid transverse and oblique arytenoids		
<ol><li>Tensor of vocal cords and modulation of voice</li></ol>	Cricothyroid		
8. Relaxor of vocal cords	Thyroarytenoid and vocalis		

The thyroarytenoid pulls the arytenoid forward, relaxing the vocal cords (Table 16.2 and Fig. 16.11).

- a. Muscles which abduct the vocal cords: Only posterior cricoarytenoids (safety muscle of larynx).
- b. Muscles which adduct the vocal cords:
  - i. Lateral cricoarytenoids
  - ii. Transverse arytenoid
  - iii. Cricothyroids (tuning fork of larynx)
  - iv. Thyroarytenoids (Figs 16.11a and b).
- c. Muscles which tense the vocal cords: Cricothyroids (Fig. 16.9).
- d. Muscles which relax the vocal cords:
  - i. Thyroarytenoids (Fig. 16.12)
  - ii. Vocalis.

- e. Muscles which close the inlet of the larynx:
  - i. Oblique arytenoids
  - ii. Aryepiglottic (Fig. 16.11).
- f. Muscles which open the inlet of larynx: Thyroepiglotticus (Fig. 16.11).

#### CLINICAL ANATOMY

- When any foreign object enters the larynx severe protective coughing is excited to expel the object. However, damage to the internal laryngeal nerve produces anaesthesia of the mucous membrane in the supraglottic part of the larynx breaking the reflex arc so that foreign bodies can readily enter it.
- Damage to the external laryngeal nerve causes some weakness of phonation due to loss of the tightening effect of the cricothyroid on the vocal cord.
- When both recurrent laryngeal nerves are interrupted, the vocal cords lie in the cadaveric position in between abduction and adduction and phonation is completely lost. Deep breathing also becomes difficult through the partially opened glottis (Fig. 16.13).
- When only one recurrent laryngeal nerve is paralysed, the opposite vocal cord compensates for it and phonation is possible but there is





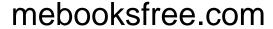

hoarseness of voice. There is failure of forceful explosive part of voluntary and reflex coughing (Figs 16.14a and b).

- Tumours in the piriform fossa cause dysphagia. These also cause referred pain in the ear. Pain of pharyngeal tumours may be referred to the ear, as X nerve carries sensation both from the pharynx and the external auditory meatus and the tympanic membrane.
- Recurrent laryngeal nerve: Mediastinal tumours may press on the left recurrent laryngeal nerve, as it is given off in the thorax. The pressure on the nerve may present as alteration in the voice. Right recurrent laryngeal nerve is given off in the neck, so it is not affected by mediastinal tumours.

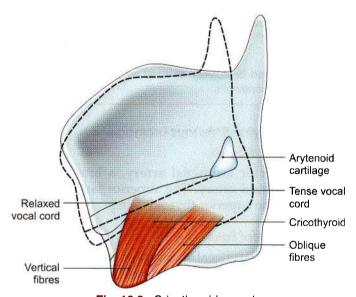

Fig. 16.9: Cricothyroid muscle

#### MOVEMENTS OF VOCAL FOLDS

Movements of the vocal folds affect the shape and size of the rima glottidis.

- 1 During quiet breathing or condition of rest, the intermembranous part of the rima is triangular, and the intercartilaginous part is quadrangular (Fig. 16.15a).
- 2 During phonation or speech, the glottis is reduced to a chink by the adduction of the vocal folds (Figs 16.15b and 16.16).
- 3 During forced inspiration, both parts of the rima are triangular, so that the entire rima is lozenge-shaped; the vocal folds are fully abducted (Fig. 16.15c) (i.e. diamond shaped glottis).
- 4 During whispering, the intermembranous part of the rima glottidis is closed, but the intercartilaginous part is widely open (Fig. 16.15d) (i.e. funnel shaped glottis).

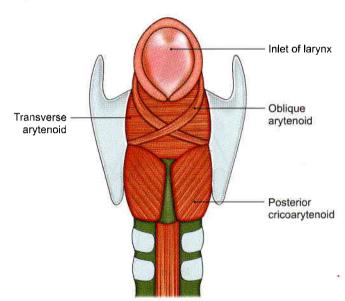

Fig. 16.10: Muscles of larynx: Posterior view

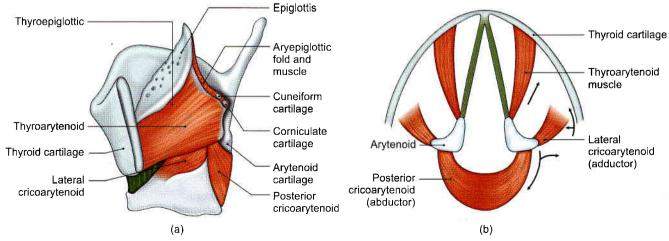

Figs 16.11a and b: Muscles of the larynx: (a) Lateral view, and (b) horizontal view





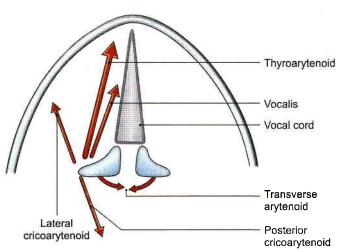

**Fig. 16.12:** Scheme to show the direction of pull of some intrinsic muscles of the larynx





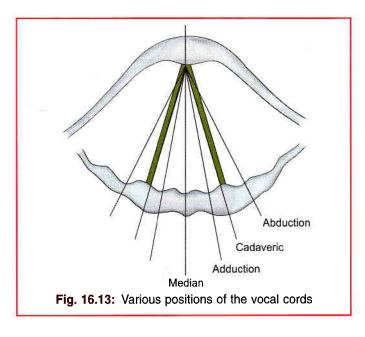

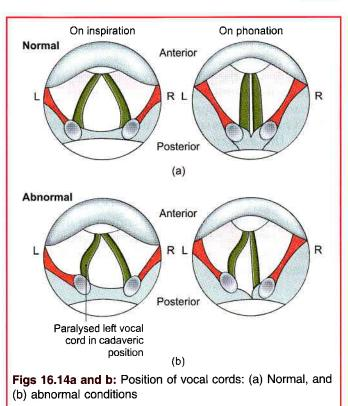

## **Arterial Supply and Venous Drainage**

## Up to the Vocal Folds

By the superior laryngeal artery, a branch of the superior thyroid artery. The superior laryngeal vein drains into the superior thyroid vein.

#### Below the Vocal Folds

By the inferior laryngeal artery, a branch of the inferior thyroid artery. The inferior laryngeal vein drains into the inferior thyroid vein.



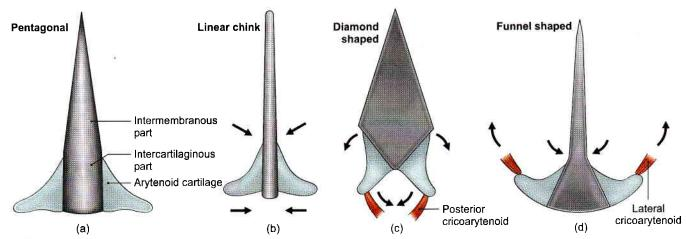

Figs 16.15a to d: Rima glottidis: (a) In quiet breathing, (b) In phonation or speech, (c) During forced inspiration, and (d) During whispering





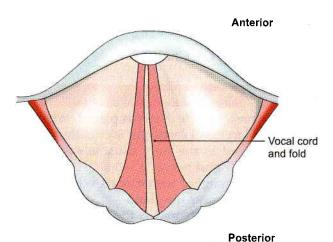

**Fig. 16.16:** Direct laryngoscopic view of vocal cords in adducted position

## **Nerve Supply**

#### **Motor Nerves**

Recurrent laryngeal nerve supplies posterior cricoarytenoid, lateral cricoarytenoid, transverse and oblique arytenoid, aryepiglottic, thyroarytenoid, thyroepiglottic muscles. It supplies all intrinsic muscles except cricothyroid.

External laryngeal nerve only supplies cricothyroid muscle.

#### Sensory Nerves

The internal laryngeal nerve supplies the mucous membrane up to the level of the vocal folds. The recurrent laryngeal nerve supplies it below the level of the vocal folds.

## Lymphatic Drainage

Lymphatics from the part above the vocal folds drain along the superior thyroid vessels to the anterosuperior group of deep cervical nodes by piercing thyrohyoid membrane.

Those from the part below the vocal folds drain to the posteroinferior group of deep cervical nodes. A few of them drain into the prelaryngeal nodes by piercing cricothyroid.

#### CLINICAL ANATOMY

- The larynx can be examined either directly through a laryngoscope (direct laryngoscopy); or indirectly through a laryngeal mirror (indirect laryngoscopy) (Fig. 16.17).
- By laryngoscopy, one can inspect the base of the tongue, the valleculae, the epiglottis, the aryepiglottic folds, the piriform fossae, the vestibular folds, and the vocal folds (Fig. 16.8).
- Tumours of the vocal cords can be diagnosed early, because there are changes in the voice.

- Tumours in subglottic area present late so are diagnosed late and have poor prognosis.
- Laryngotomy: The needle is inserted in the midline of cricothyroid membrane, below the thyroid prominence. This is done as an emergency procedure (Fig. 16.18).
- Tracheostomy is a permanent procedure. Part of 2nd—4th rings of trachea are removed after incising the isthmus of the thyroid gland.
- If the patient is unconscious, one must remember A-Airway, B-Breathing, C-Circulation in that order. For the patency of airway, pull the tongue out and also endotracheal tube needs to be passed. The tube should be passed between the right and left vocal cords down to the trachea.

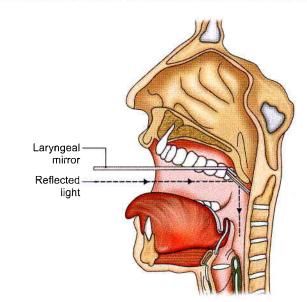

Fig. 16.17: Parts of larynx seen by laryngoscopy

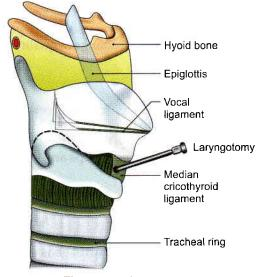

Fig. 16.18: Laryngotomy

#### **INFANT'S LARYNX**

Cavity of infant's larynx is short and funnel-shaped.

- Size is one-third of an adult. Lumen is very narrow.
- Position is higher than in adult.
- Epiglottis lies at C2 and during elevation, it reaches C1, so that infant can use nasal airway for breathing while suckling.
- Laryngeal cartilages are softer, more pliable than in adult
- Thyroid cartilage is shorter and broader.
- Vocal cords are only 4–4.5 mm long, shorter than in childhood and in adult.
- Supraglottic and subglottic mucosa are lax, swelling results in respiratory obstruction.
- One must be careful while giving anaesthesia to an infant (birth to one year).

## **MECHANISM OF SPEECH**

The mechanism of speech involves the following four processes.

- Expired air from lungs.
- Vibrators.
- · Resonators.
- Articulators.

#### **Expired Air**

As the air is forced out of lungs and larynx, it produces voice. Loudness or intensity of voice depends on the force of expiration of air.

#### **Vibrators**

The expired air causes vibrations of the vocal cords. Pitch of voice depends on the rate of vibration of vocal cords. Vowels are produced in the larynx.

#### Resonators

The column of air between vocal cords and nose and lips act as resonators. Quality of sound depends on resonators. One can make out change of quality of voice even on the telephone.

#### **Articulators**

These are formed by palate, tongue, teeth and lips. These narrow or stop the exhaled air. Many of the consonants are produced by the intrinsic muscles of tongue. Consonants produced by lips are – Pa, Pha, Ba, Bha, Ma

Labiodental—Ta, Tha, Da, Dha, Na Lingual—Cha, Ja, Jha Palatal—Ka, Kha, Ga, Gha.

## FACTS TO REMEMBER

- Only intrinsic muscle of larynx placed on the outer aspect of laryngeal cartilages is cricothyroid.
- Cricothyroid is the only muscle supplied by external laryngeal nerve.
- External laryngeal nerve runs with superior thyroid artery near the gland
- Posterior cricoarytenoid is the only abductor of vocal cord and so it is a life saving muscle.
- Piriform fossa is called smuggler's fossa as precious stones, etc. can be hidden here.
- The primary function of larynx is to protect the lower respiratory tract. Phonation has developed with evolution and is related to motor speech area of the cerebral cortex.

#### CLINICOANATOMICAL PROBLEM

Due to a severe infection of the voice box and with high temperature, a patient is not able to speak and breathe at all.

- Paralysis of which muscles causes extreme difficulty in breathing
- · Name the muscles of larynx and their actions

Ans: Due to infection of the larynx, the branches of recurrent laryngeal nerve supplying posterior cricoarytenoid muscles are infected. Since this pair of muscle is the only abductor of vocal cord, the vocal cords get adducted, resulting in extreme difficulty in breathing. Tracheostomy is the main line of treatment if infection is not controlled.

Movement of larynx	Muscles
Abduction of vocal cord	Posterior
	cricoarytenoid
Adduction of vocal cord	Lateral cricoarytenoid
	Transverse arytenoid
	Oblique arytenoid
Opening inlet of larynx	Thyroepiglottic
Closing inlet of larynx	Aryepiglottic
Tensor of vocal cord	Cricothyroid
Relaxor of vocal cord	Thyroarytenoid

## MULTIPLE CHOICE QUESTIONS

- 1. Which histological type of cartilage is epiglottis?
  - a. Fibrous
- b. Elastic
- c. Hyaline
- d. Fibroelastic

- **2.** Which is the only abductor of the vocal cord?
  - a. Lateral cricoarytenoid
  - b. Thyroarytenoid



- c. Posterior cricoarytenoid
- d. Thyroepiglottic
- **3.** Recurrent laryngeal nerve supplies all muscles *except*:
  - a. Posterior cricoarytenoid
  - b. Oblique arytenoids
  - c. Lateral cricoarytenoid
  - d. Cricothyroid
- **4.** Angle of anterior borders of laminae of thyroid cartilage in adult male is:
  - a. 90°

b. 100°

- c. 80°
- d. 120°
- **5.** Which of the following muscles is not inserted in the posterior border of thyroid cartilage?
  - a. Palatopharyngeus
  - b. Salpingopharyngeus

- c. Stylopharyngeus
- d. Levator veli palatini
- 6. Which muscle is not attached to cricoid cartilage?
  - a. Cricothyroid
  - b. Oblique arytenoid
  - c. Lateral cricoarytenoid
  - d. Posterior cricoarytenoid
- 7. Which of the following muscle is the 'safety' muscle of larynx?
  - a. Lateral cricoarytenoid
  - b. Posterior cricoarytenoid
  - c. Oblique arytenoid
  - d. Transverse arytenoids
- **8.** Pain of pharyngeal tumours is referred to ear due to which of the following nerves?
  - a. IX

b. X

c. V

d. VII





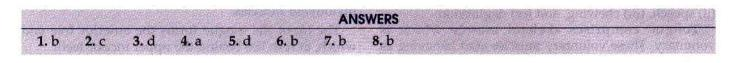

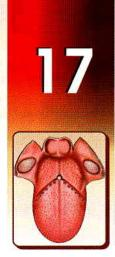

# **Tongue**

Tongue is not steel, yet it cuts Taste makes waist

#### INTRODUCTION

The tongue is a muscular organ situated in the floor of the mouth. It is associated with the functions of (i) taste, (ii) speech, (iii) chewing, and (iv) deglutition.

Tongue comprises skeletal muscle which is voluntary. These voluntary muscles start behaving as involuntary in any classroom – funny?

Thanks to the taste buds that the multiple hotels, restaurants, fast food outlets, *chat—pakori* shops, etc. are flourishing. One need not be too fussy about the taste of the food. Nutritionally, it should be balanced and hygienic.

#### EXTERNAL FEATURES

#### DISSECTION

In the sagittal section, identify fan-shaped genioglossus muscle. Cut the attachments of buccinator, superior constrictor muscles and the intervening pterygomandibular raphe and reflect these downwards exposing the lateral surface of the tongue. Look at the superior, inferior surfaces of your own tongue with the help of hand lens.

#### **PARTS**

The tongue has:

- 1 A root,
- 2 A tip, and
- 3 A body, which has:
  - a. A curved upper surface or dorsum (Fig. 17.1).
  - b. An inferior surface.

The dorsum is divided into oral and pharyngeal parts by a V-shaped, the sulcus terminalis. The inferior surface is confined to the oral part only.

The *root* is attached to the styloid process and soft palate above, and to mandible and the hyoid bone

below. Because of these attachments, we are not able to swallow the tongue itself. In between the mandible and hyoid bones, it is related to the geniohyoid and mylohyoid muscles.

The *tip* of the tongue forms the anterior free end which, at rest, lies behind the upper incisor teeth.

The *dorsum* of the tongue (Fig. 17.1) is convex in all directions. It is divided into:

- An oral part or anterior two-thirds.
- A pharyngeal part or posterior one-third, by a faint V-shaped groove, the sulcus terminalis. The two limbs of the 'V' meet at a median pit, named the foramen caecum. They run laterally and forwards up to the palatoglossal arches. The foramen caecum represents the site from which the thyroid diverticulum grows down in the embryo. The oral and pharyngeal parts of the tongue differ in their development, topography, structure, and function Table 17.3.
- Small posteriormost part
- 1 The *oral or papillary part of the tongue* is placed on the floor of the mouth. Its *margins* are free and in contact with the gums and teeth. Just in front of the palatoglossal arch, each margin shows 4 to 5 vertical folds, named the *foliate papillae*.

The *superior surface* of the oral part shows a median furrow and is covered with papillae which make it rough (Fig. 17.1).

The *inferior surface* is covered with a smooth mucous membrane, which shows a median fold called the *frenulum linguae*.

On either side of the frenulum, there is a prominence produced by the deep lingual veins. More laterally there is a fold called the *plica fimbriata* that is directed

# mebooksfree.com



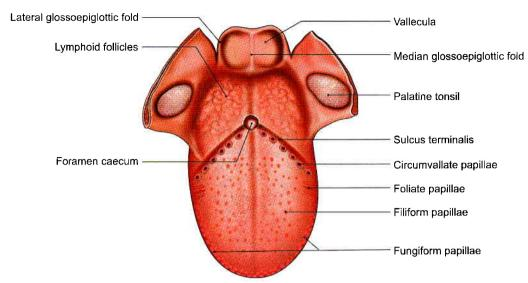

Fig. 17.1: The dorsum of the tongue, epiglottis and palatine tonsil

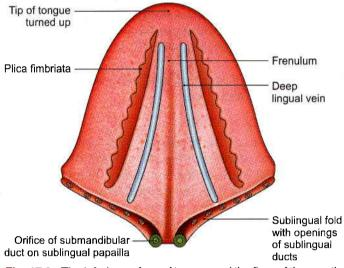

Fig. 17.2: The inferior surface of tongue and the floor of the mouth

forwards and medially towards the tip of the tongue (Fig. 17.2).

- 2 The pharyngeal or lymphoid part of the tongue lies behind the palatoglossal arches and the sulcus terminalis. Its posterior surface, sometimes called the base of the tongue, forms the anterior wall of the oropharynx. The mucous membrane has no papillae, but has many *lymphoid follicles* that collectively constitute the *lingual tonsil* (Fig. 17.1). Mucous glands are also present.
- 3 The posteriormost part of the tongue is connected to the epiglottis by three-folds of mucous membrane. These are the median glossoepiglottic fold and the right and left lateral glossoepiglottic folds. On either side of the median fold, there is a depression called the *vallecula* (Fig. 17.1). The lateral folds separate the vallecula from the piriform fossa.

## **CLINICAL ANATOMY**

- Glossitis is usually a part of generalized ulceration of the mouth cavity or stomatitis. In certain anaemias, the tongue becomes smooth due to atrophy of the filiform papillae.
- The presence of a rich network of lymphatics and of loose areolar tissue in the substance of the tongue is responsible for enormous swelling of the tongue in *acute glossitis*. The tongue fills up the mouth cavity and then protrudes out of it.
- The undersurface of the tongue is a good site along with the bulbar conjunctiva for observation of jaundice.
- In unconscious patients, the tongue may fall back and obstruct the air passages. This can be prevented either by lying the patient on one side with head down (the 'tonsil position') or by keeping the tongue out mechanically.
- Lingual tonsil in the posterior one-third of tongue forms part of Waldeyer's ring (see Fig. 14.13).

#### PAPILLAE OF THE TONGUE

These are projections of mucous membrane or corium which give the anterior two-thirds of the tongue its characteristic roughness. These are of the following three types.

- 1 Vallate or circumvallate papillae: They are large in size 1–2 mm in diameter and are 8–12 in number. They are situated immediately in front of the sulcus terminalis. Each papilla is a cylindrical projection surrounded by a circular sulcus. The walls of the papilla have taste buds.
- The *fungiform papillae* are numerous near the tip and margins of the tongue, but some of them are also



scattered over the dorsum. These are smaller than the vallate papillae but larger than the filiform papillae. Each papilla consists of a narrow pedicle and a large rounded head. They are distinguished by their bright red colour (Fig. 17.3).

- 3 The *filiform papillae* or *conical papillae* cover the presulcal area of the dorsum of the tongue, and give it a characteristic velvety appearance. They are the smallest and most numerous of the lingual papillae. Each is pointed and covered with keratin; the apex is often split into filamentous processes.
- 4 Few foliate papillae are also present.

## MUSCLES OF THE TONGUE

A middle fibrous septum divides the tongue into right and left halves. Each half contains four intrinsic and four extrinsic muscles.

#### Intrinsic Muscles

- 1 Superior longitudinal
- 2 Inferior longitudinal

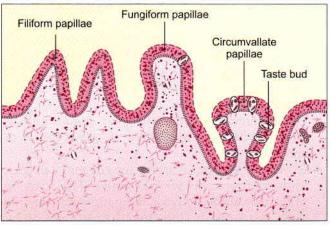

Fig. 17.3: Types of papillac and taste buds

- 3 Transverse
- 4 Vertical.

The *intrinsic muscles* (Fig. 17.4) occupy the upper part of the tongue, and are attached to the submucous fibrous layer and to the median fibrous septum. They *alter the shape of the tongue*. The *superior longitudinal muscle* lies beneath the mucous membrane.

The *inferior longitudinal muscle* is a narrow band lying close to the inferior surface of the tongue between the genioglossus and the hyoglossus.

The *transverse muscle* extends from the median septum to the margins. The *vertical muscle* is found at the borders of the anterior part of the tongue (Fig. 17.4).

## **Extrinsic Muscles**

- 1 Genioglossus
- 2 Hyoglossus
- 3 Styloglossus
- 4 Palatoglossus

The *extrinsic muscles* connect the tongue to the mandible via genioglossus; to the hyoid bone through hyoglossus; to the styloid process via styloglossus, and the palate via palatoglossus. These are described in Table 17.1.

The actions of intrinsic and extrinsic muscles are mentioned in Table 17.2.

## **Arterial Supply of Tongue**

It is derived from the tortuous *lingual artery* a branch of the external carotid artery. The root of the tongue is also supplied by the tonsillar artery a branch of facial artery, and ascending pharyngeal branch of external carotid (Fig. 17.6). See Chapter 4 and Appendix 1 for the course and branches of the lingual artery.

#### **Venous Drainage**

The arrangement of the vena comitantes/veins of the tongue is variable. Two venae comitantes accompany

Table 17.1: Extrinsic muscles of tongue				
Muscle	Origin	Insertion	Actions	
Palatoglossus (Fig. 17.6)	Oral surface of palatine aponeurosis	Descends in the palatoglossal arch to the side of tongue at the junction of oral and pharyngeal parts	Pulls up the root of tongue, approximates the palatoglossal arches and thus closes the oropharyngeal isthmus	
<b>Hyoglossus</b> (Fig. 17.6)	Whole length of greater cornua and lateral part of hyoid bone	Side of tongue between styloglossus and inferior longitudinal muscle of tongue	Depresses tongue, makes dorsum convex, retracts the protruded tongue	
Styloglossus (Fig. 17.6)	Tip and part of anterior surface of styloid process	Into the side of tongue	Pulls tongue upwards and back wards, i.e. retracts the tongue.	
Genioglossus fan shaped bulky muscle (Fig. 17.5)	Upper genial tubercle of mandible	Upper fibres into the tip of tongue Middle fibres into the dorsum Lower fibres into the hyoid bone	Retracts the tongue Depresses the tongue Pulls the posterior part of tongue forwards and protrude the tongue forwards. It is a <i>life-saving muscle</i>	



Table 17.2:	Summary	of the action	s of muscles
-------------	---------	---------------	--------------

Intrinsic muscles Actions

Superior longitudinal Shortens the tongue makes its

dorsum concave

Inferior longitudinal Shortens the tongue makes its

dorsum convex

Transverse Makes the tongue narrow and

elongated

Vertical (Fig. 17.4) Makes tongue broad and flattened.

Extrinsic muscles Actions

Genioglossus (Fig. 17.5). Protrudes the tongue
Hyoglossus (Fig. 17.6). Depresses the tongue
Styloglossus (Fig. 17.6). Retracts the tongue
Palatoglossus. Elevates the tongue

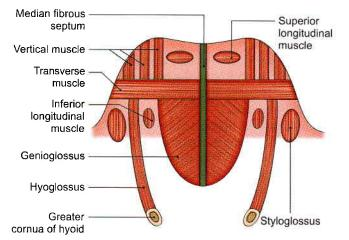

Fig. 17.4: Coronal section of the tongue showing arrangement of the intrinsic muscles and extrinsic muscles

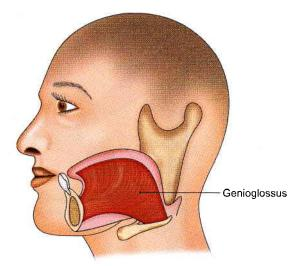

Fig. 17.5: Genioglossus

the lingual artery, and one vena comitant accompanies the hypoglossal nerve. The deep lingual vein is the largest and principal vein of the tongue. It is visible on the inferior surface of the tongue. It runs backwards and crosses the genioglossus and the hypoglossus below the hypoglossal nerve.

These veins unite at the posterior border of the hyoglossus to form the lingual vein which ends in the internal jugular vein.

## Lymphatic Drainage

- 1 The tip of the tongue drains bilaterally to the submental nodes (Figs 17.7a and b).
- 2 The right and left halves of the remaining part of the anterior two-thirds of the tongue drain unilaterally to

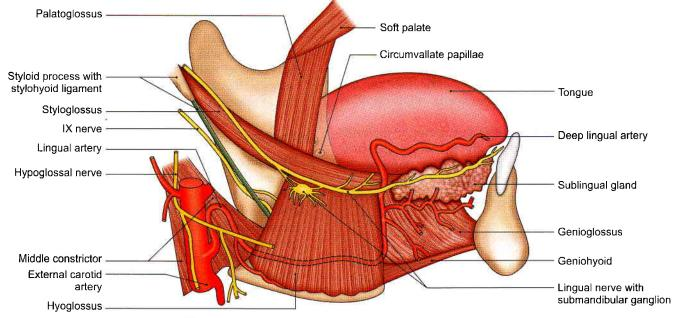

Fig. 17.6: Arterial supply and extrinsic muscles of tongue





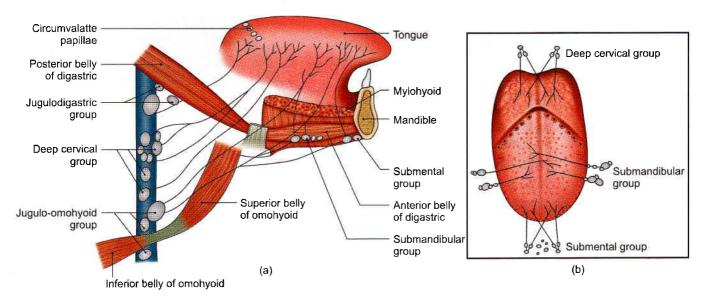

Figs 17.7a and b: Lymphatic drainage of tongue: (a) Lateral surface, and (b) dorsum

the submandibular nodes. A few central lymphatics drain bilaterally to the deep cervical nodes.

- 3 The posteriormost part and posterior one third of the tongue drain bilaterally into the upper deep cervical lymph nodes including jugulodigastric nodes.
- 4 The whole lymph finally drains to the *jugulo-omohyoid* nodes. These are known as the lymph nodes of the tongue.

#### **Nerve Supply**

#### **Motor Nerves**

All the intrinsic and extrinsic muscles, except the palatoglossus, are supplied by the hypoglossal nerve. The palatoglossus is supplied by the cranial root of the accessory nerve through the pharyngeal plexus.

So seven out of eight muscles are supplied by XII nerve (Fig. 17.8).

## Sensory Nerves

The lingual nerve is the nerve of general sensation and the chorda tympani is the nerve of taste for the anterior two-thirds of the tongue except vallate papillae (Fig. 17.8).

The glossopharyngeal nerve is the nerve for both general sensation and taste for the posterior one-third of the tongue including the circumvallate papillae.

The posteriormost part of the tongue is supplied by the vagus nerve through the internal laryngeal branch (Table 17.3).

## **CLINICAL ANATOMY**

 Carcinoma of the tongue is quite common. The affected side of the tongue is removed surgically.
 All the deep cervical lymph nodes are also removed, i.e. block dissection of neck because recurrence of malignant disease occurs in lymph nodes. Carcinoma of the posterior one-third of the tongue is more dangerous due to bilateral lymphatic spread.

- Sorbitrate is taken sublingually for immediate relief from angina pectoris. It is absorbed fast because of rich blood supply of the tongue and bypassing of portal circulation.
- Genioglossus is called the 'safety muscle of the tongue' because if it is paralysed, the tongue will fall back on the oropharynx and block the air passage. During anaesthesia, the tongue is pulled forwards to clear the air passage.
- Genioglossus is the only muscle of the tongue which protrudes it forwards. It is used for testing the integrity of hypoglossal nerve. If hypoglossal nerve of right side is paralysed, the tongue on protrusion will deviate to the right side. Normal left genioglossus will pull the base to left side and apex will get pushed to right side (apex and base lie at opposite ends) (Figs 17.9 and 17.10a and b).

## HISTOLOGY

- 1 The bulk of the tongue is made up of striated muscles.
- 2 The *mucous membrane* consists of a layer of connective tissue (corium), lined by stratified squamous epithelium. On the oral part of the dorsum, it is thin, forms papillae, and is adherent to the muscles. On the pharyngeal part of the dorsum, it is very rich in lymphoid follicles. On the inferior surface, it is thin and smooth. Numerous glands, both mucous and serous lie deep to the mucous membrane.
- 3 Taste buds are most numerous on the sides of the circumvallate papillae, and on the walls of the



Table 17.3: Comparison of the parts of the tongue				
	Anterior two-thirds	Posterior one-third	Posteriormost part and vallecula	
Situation	Lies in mouth cavity	Oropharynx	Oropharnx	
Structure	Contains papillae	Contains lymphoid tissue		
Function	Chewing	Deglutition	Deglutition	
Sensory nerve	Lingual (post-trematic branch of 1st arch)	Glossopharyngeal	Internal laryngeal branch of vagus	
Sensation of taste	Chorda tympani except circum- vallate papillae (pre-trematic branch of 2nd arch)	Glossopharyngeal including the vallate papillae	Internal laryngeal branch of vagus	
Development of epithelium from endoderm	Lingual swellings of I arch. Tuberculum impar which soon disappears	Third arch which forms large ventral part of hypobranchial eminence	Fourth arch which forms small dorsal part of hypobranchial eminence	

Muscles develop from occipital myotomes, so the cranial nerve XII (hypoglossal nerve) supplies all intrinsic and three extrinsic muscles. Only palatoglossus is supplied by cranial root of accessory through pharyngeal plexus and is developed from mesoderm of sixth arch

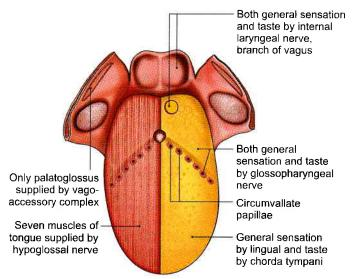

Fig. 17.8: Nerve supply of tongue







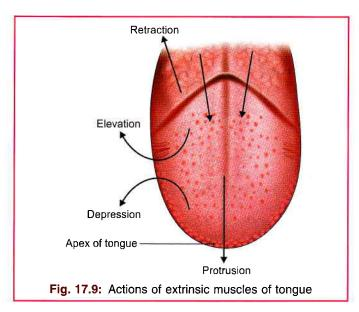

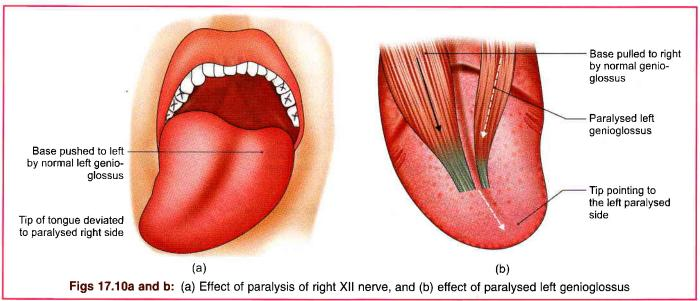

surrounding sulci. Taste buds are numerous over the foliate papillae and over the posterior one-third of the tongue; and sparsely distributed on the fungiform papillae, the soft palate, the epiglottis and the pharynx. There are no taste buds on the middorsal region of the oral part of the tongue.

#### **DEVELOPMENT OF TONGUE**

#### **Epithelium**

1 Anterior two-thirds: From two lingual swellings, which arise from the first branchial arch (Fig. 17.11). Therefore, it is supplied by lingual nerve (post-trematic) of 1st arch and chorda tympani (pre-trematic) of 2nd arch.

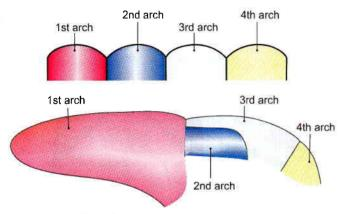

Fig. 17.11: Development of tongue

- **2** *Posterior one-third:* From cranial large part of the hypobranchial eminence, i.e. from the third arch. Therefore, it is supplied by the glossopharyngeal nerve (Table 17.3).
- **3** Posteriormost part from the fourth arch. This is supplied by the vagus nerve.

#### **Muscles**

The muscles develop from the occipital myotomes which are supplied by the hypoglossal nerve.

#### **Connective Tissue**

The connective tissue develops from the local mesenchyme.

## **TASTE PATHWAY**

- The taste from anterior two-thirds of tongue except from vallate papillae is carried by *chorda tympani* branch of facial till the geniculate ganglion. The central processes go to the *tractus solitarius* in the medulla.
- Taste from posterior one-third of tongue including the circumvallate papillae is carried by cranial nerve *IX* till the inferior ganglion. The central processes also reach the *tractus solitarius* (Fig. 17.12).

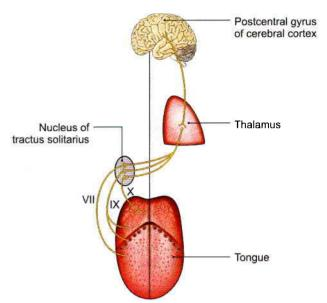

Fig. 17.12: Taste pathways

- Taste from posteriormost part of tongue and epiglottis travels through *vagus* nerve till the inferior ganglion of vagus. These *central* processes also reach *tractus solitarius*.
- After a relay in tractus solitarius, the *solitario-thalamic tract* is formed which becomes a part of *trigeminal lemniscus* and reaches postero-ventromedial nucleus of thalamus of the opposite side. Another relay here takes them to *lowest part of postcentral gyrus*, which is the area for taste.

## **CLINICAL ANATOMY**

- Injury to any part of the pathway causes abnormality in appreciation of taste.
- Referred pain is felt in the ear in diseases of posterior part of the tongue, as ninth and tenth nerves are common supply to both the regions. Other examples of referred pain are seen in Fig. 17.13.



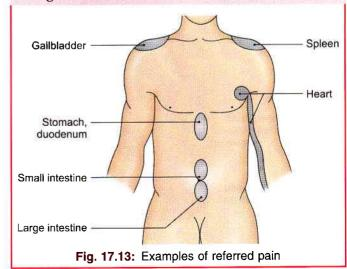

mebooksfree.com



## **FACTS TO REMEMBER**

- All 4 intrinsic muscles of tongue are supplied by
- Out of 4 extrinsic muscles of tongue 3 are supplied by XII nerve. Only palatoglossus is supplied by vagoaccessory complex.
- Lingual artery is a tortuous artery as it moves up and down with movements of pharynx
- Tongue is kept in position by its attachment to neighbouring structures through the 4 pairs of extrinsic muscles
- Circumvallate papillae are only 10–12 in number, but have maximum number of taste buds. The taste from here is carried by IX nerve.
- Nerve supply correlates with development. Anterior two thirds develop from 1st arch, the nerves being lingual and chorda tympani. Chorda tympani is pre-trematic branch of the second arch.
- Posterior one-third develops from cranial part of 3rd arch. So it is supplied by IX nerve.
- Posteriormost part develops from 4th arch. So it is supplied by internal laryngeal branch of X.
- Sorbitrate, the drug for prevention of angina is taken sublingually as it reaches the blood very fast, bypassing the portal circulation.
- Genioglossus is the life saving muscle as it protrudes the tongue forwards.

#### CLINICOANATOMICAL PROBLEM

A patient is diagnosed as "medial medullary syndrome on right side

- What is the effect on tongue?
- Name the nuclear column to which XII nerve
- Name the muscles of tongue?

Ans: In medial medullary syndrome, XII nerve, pyramidal fibres and medial lemniscus are damaged due to blockage of anterior spinal artery

- a. There is contralateral hemiplegia due to damage to pyramid of medulla oblongata
- b. Loss of sense of vibration and position due to damage to medial lemniscus
- c. Paralysis of muscles of tongue on the same side due to paralysis of XII nerve. The tip of tongue on protrusion will get protruded to the side of lesion. XII nerve belongs to general somatic efferent column (GSE).

Muscles of tongue are intrinsic and extrinsic:

Intrinsic muscle Superior longitudinal Inferior longitudinal Transverse Vertical

Extrinsic muscle Genioglossus Hyoglossus Palatoglossus Styloglossus

## MULTIPLE CHOICE QUESTIONS

- 1. Epithelium of tongue develops from all the following arches *except*:
  - a. I arch
- b. II arch
- c. III arch
- d. IV arch
- 2. Muscles of tongue are mostly supplied by XII nerve except:
  - a. Genioglossus
  - b. Palatoglossus
  - c. Hyoglossus
  - d. Styloglossus

- 3. Lymph from tongue drains into all following lymph nodes *except*:
  - a. Submandibular
- b. Submental
- c. Deep cervical
- d. Preauricular
- **4.** Taste from the tongue is carried by all nerves *except*:
  - a. VII
- b. IX

c. X

- d. XI
- 5. Sensory fibres from tongue is carried by all nerves except:
  - a. V

b. VIII

c. IX

d. X

## **ANSWERS**

1. b 2. b 3. d 4. d 5. b



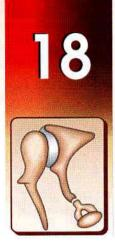

Ear

Nature is wonderful. A million years ago SHE didn't know we are going to wear spectacles, yet look at the way she placed our ears "The ear is an engineering marvel."

## INTRODUCTION

Tympanic membrane comprises all the three embryonic layers—outer layer is ectodermal, inner layer is endodermal while middle one is mesodermal in origin. The ossicles of the ear are the only bones fully formed at birth.

One hears with the ears. The centre for hearing is in the temporal lobe of brain above the ear. Reading aloud is a quicker way of memorising, as the ear, temporal lobes and motor speech area are also activated. The labyrinth is also supplied by an "end artery" like the retina.

Noise pollution within the four walls of the homes from the music albums and advertisements emitted from the television sets cause a lot of damage to the cochlear nerves and temporal lobes, besides causing irritation, hypertension and obesity.

The ear is an organ of hearing. It is also concerned in maintaining the equilibrium of the body. It consists of three parts: The external ear, the middle ear and the internal ear.

## Features of the Temporal Bone

- 1 External auditory meatus is for air waves.
- 2 Internal auditory meatus is for passage of VII, VIII nerves and labyrinthine vessels.
- 3 Suprameatal triangle is the landmark for mastoid antrum. It is bounded by supramastoid crest, posterosuperior margin of external acoustic meatus and a tangent drawn from the crest to the margin. Mastoid antrum lies about 15 mm deep to the suprameatal triangle in adult (see Fig. 1.9b).
- 4 Tympanic canaliculus lies on the inferior surface of petrous temporal bone between carotid canal and jugular fossa.
- 5 Petrotympanic fissure gives passage to anterior tympanic artery, anterior ligament of malleus and chorda tympani nerve.

- **6** Stylomastoid foramen gives passage to posterior tympanic artery for middle ear and facial nerve.
- 7 Hiatus for greater petrosal nerve gives passage to nerve of the same name and a branch of middle meningeal artery.
- 8 Tegmen tympani on the anterior face of petrous temporal bone, forms roof of the middle ear, mastoid antrum and canal for tensor tympani muscle.
- 9 The aqueduct of vestibule opens on posterior aspect of petrous temporal bone. It is plugged by ductus endolymphaticus.
- 10 Organ of Corti is the end organ for hearing, situated in the cochlear duct.
- **11** Crista is an end organ in the semicircular canal. These are kinetic balance receptors.
- **12** Macula are end organs in the utricle and saccule and are static balance receptors.

## **EXTERNAL EAR**

The external ear consists of:

- The auricle or pinna.
- The external acoustic meatus.

#### **AURICLE/PINNA**

The auricle is the part seen on the surface, the part the layman calls the ear. The greater part of it is made up of a single crumpled plate of elastic cartilage which is lined on both sides by skin. It supports the spectacles. However, the lowest part of the auricle is soft and consists only of fibrofatty tissue covered by skin: This part is called the *lobule* for wearing the ear rings. The rest of the auricle is divided into a number of parts. These are helix, antihelix, concha, tragus, scaphoid fossa

mebooksfree.com



(see Fig. 20.2). In particular, note the large depression called the *concha*; it leads into the external acoustic meatus.

In relation to the auricle, there are a number of muscles. These are all vestigeal in man. In lower animals, the *intrinsic* muscles alter the shape of the auricle, while the *extrinsic* muscles move the auricle as a whole.

## **Nerve Supply**

The upper two-thirds of the lateral surface of the auricle are supplied by the auriculotemporal nerve; and the lower one-third by the great auricular nerve (Figs 18.1a and b). The upper two-thirds of the medial surface are supplied by the lesser occipital nerve; and the lower one-third by the great auricular nerve. The root of the auricle is supplied by the auricular branch of the vagus (Figs 18.1a and b). The auricular muscles are supplied through branches of the facial nerve.

## **Blood Supply**

The blood supply of the auricle is derived from the posterior auricular and superficial temporal arteries (Fig. 18.2). The *lymphatics* drain into the preauricular, and postauricular lymph nodes (Figs 18.1a and b).

## **EXTERNAL ACOUSTIC MEATUS**

#### DISSECTION

Expose the external auditory meatus by cutting the tragus of the auricle. Put a probe into the external auditory meatus and remove the anterior wall of cartilaginous and bony parts of the external auditory meatus with the scissors. Be slow and careful not to damage the tympanic membrane.

#### **Features**

The external auditory meatus conducts sound waves from the concha to the tympanic membrane. The canal is S-shaped. Its outer part is directed medially, forwards and upwards. The middle part is directed medially, backwards and upwards. The inner part is directed medially, forwards and downwards. The meatus can be straightened for examination by pulling the auricle upwards, backwards and slightly laterally.

The meatus or canal is about 24 mm long, of which the medial two-thirds or 16 mm is bony, and the lateral one-third or 8 mm is cartilaginous. Due to the obliquity of the tympanic membrane, the anterior wall and floor are longer than the posterior wall and roof (Figs 18.3a and b).

The canal is oval in section. The greatest diameter is vertical at the lateral end, and anteroposterior at the medial end. The bony part is narrower than the cartilaginous part. The narrowest point, the *isthmus*, lies about 5 mm from the tympanic membrane.

The *bony part* is formed by the tympanic plate of the temporal bone which is C-shaped in cross-section. The posterosuperior part of the plate is deficient. Here the wall of the meatus is formed by a part of the squamous temporal bone. The meatus is lined by thin skin, firmly adherent to the periosteum.

The *cartilaginous part* is also C-shaped in section; and the gap of the 'C' is filled with fibrous tissue. The lining skin is adherent to the perichondrium, and contains hairs, sebaceous glands, and ceruminous or wax glands. *Ceruminous glands* are modified sweat glands.

## **Blood Supply**

The outer part of the canal is supplied by the superficial temporal and posterior auricular arteries, and the inner part, by the deep auricular branch of the maxillary artery.



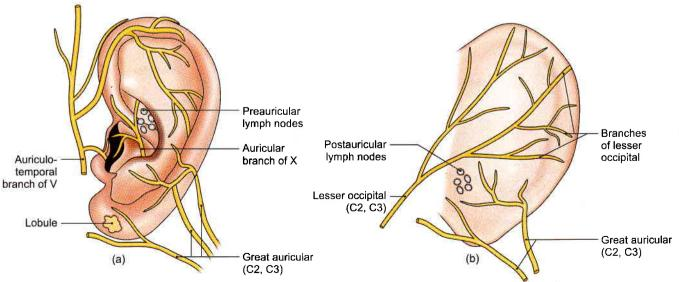

Figs 18.1a and b: Pinna of the ear: (a) Nerve supply and lymph nodes on the lateral surface, and (b) nerve supply on the medial surface





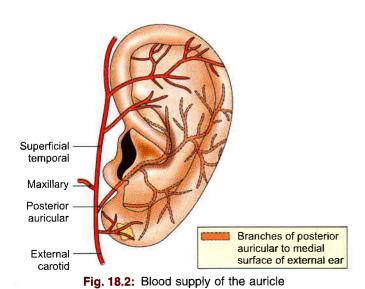

## Lymphatics

The lymphatics pass to preauricular, postauricular and superficial cervical lymph nodes.

## **Nerve Supply**

The skin lining the anterior half of the meatus is supplied by the auriculotemporal nerve, and that lining the posterior half, by the auricular branch of the vagus.

## TYMPANIC MEMBRANE

This is a thin, translucent partition between the external acoustic meatus and the middle ear.

It is oval in shape, measuring  $9 \times 10$  mm. It is placed obliquely at an angle of 55 degrees with the floor of the meatus. It faces downwards, forwards and laterally (Figs 18.4a and b).

The membrane has outer and inner surfaces.

The outer surface of the membrane is lined by thin skin. It is concave.

The inner surface provides attachment to the handle of the malleus which extends up to its centre. The inner surface is convex. The point of maximum convexity lies at the tip of the handle of the malleus and is called the *umbo*.

The membrane is thickened at its circumference which is fixed to the tympanic sulcus of the temporal bone on the tympanic plate. Superiorly, the sulcus is deficient. Here the membrane is attached to the tympanic notch. From the ends of the notch, two bands, the anterior and posterior malleolar folds, are prolonged to the lateral process of the malleus.

While the greater part of the tympanic membrane is tightly stretched and is, therefore, called the *pars tensa*, the part between the two malleolar folds is loose and is called the pars flaccida. The pars flaccida is crossed internally by the chorda tympani (Fig. 18.5). This part is more liable to rupture than the pars tensa.

The membrane is held tense by the inward pull of the tensor tympani muscle which is inserted into the upper end of the handle of the malleus.

#### Structure

The tympanic membrane is composed of the following three layers:

- 1 The outer cuticular layer of skin (Fig. 18.4a).
- 2 The *middle fibrous layer* made up of superficial radiating fibres and deep circular fibres. The circular fibres are minimal at the centre and maximal at the periphery (Fig. 18.4b). The fibrous layer is replaced by loose areolar tissue in the pars flaccida (Fig. 18.5).
- 3 The *inner mucous layer* (Fig. 18.4a) is lined by a low ciliated columnar epithelium.



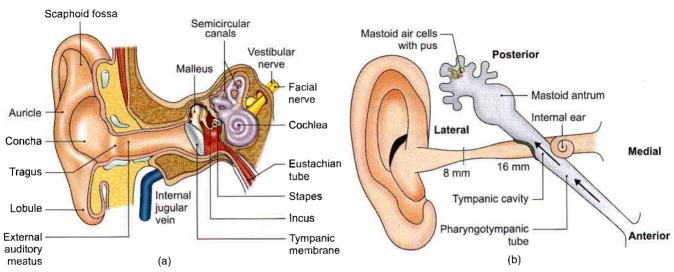

Figs 18.3a and b: (a) The normal ear, and (b) otitis media causing mastoid abscess





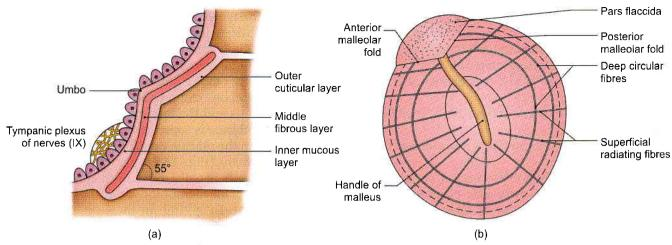

Figs 18.4a and b: (a) Tympanic membrane as seen in section, and (b) fibres of tympanic membrane

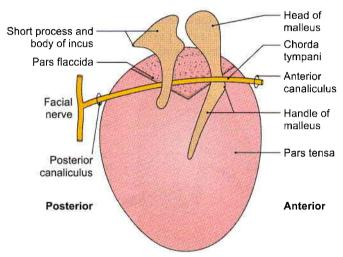

Fig. 18.5: Inner surface of the tympanic membrane

## **Blood Supply**

- 1 The outer surface is supplied by the deep auricular branch of the maxillary artery.
- **2** The inner surface is supplied by the anterior tympanic branch of the maxillary artery (*see* Fig. 6.6) and by the posterior tympanic branch of the stylomastoid branch of the posterior auricular artery.

#### **Venous Drainage**

Veins from the outer surface drain into the external jugular vein. Those from the inner surface drain into the transverse sinus and into the venous plexus around the auditory tube.

## Lymphatic Drainage

Lymphatics pass to the preauricular and retropharyngeal lymph nodes.

## **Nerve Supply**

1 *Outer surface:* The anteroinferior part is supplied by the auriculotemporal nerve, and the posterosuperior

- part by the auricular branch of the vagus nerve with a communicating branch from facial nerve (Fig. 18.1).
- 2 *Inner surface:* This is supplied by the tympanic branch of the glossopharyngeal nerve through the tympanic plexus (Fig. 18.4a).

## CLINICAL ANATOMY

- As already stated, for examination of the meatus and tympanic membrane, the auricle should be drawn upwards, backwards and slightly laterally. However, in infants, the auricle is drawn downwards and backwards because the canal is only cartilaginous and the outer surface of the tympanic membrane is directed mainly downwards (Fig. 18.6).
- Boils and other infections of the external auditory meatus cause little swelling but are extremely painful, due to the fixity of the skin to the underlying bone and cartilage. Ear should be dried after head bath or swimming.
- Irritation of the auricular branch of the vagus in the external ear by ear wax or syringing may reflexly produce persistent cough called ear *cough*, vomiting or even death due to sudden cardiac inhibition. On the other hand, mild stimulation of this nerve may reflexly produce increased appetite.
- Accumulation of wax in the external acoustic meatus is often a source of excessive itching, although fungal infection and foreign bodies should be excluded. Troublesome impaction of large foreign bodies like seeds, grains, insects is common. Syringing is done to remove these (Fig. 18.7).
- Involvement of the ear in herpes zoster of the geniculate ganglion depends on the connection between the auricular branch of the vagus and the facial nerve within the petrous temporal bone.



- Small pieces of skin from the lobule of the pinna are commonly used for demonstration of lepra bacilli to confirm the diagnosis of leprosy.
- Pinna is used as grafting material.
- Hair on pinna in male represents y-linked inheritance.
- A good number of ear traits follow mendelian inheritance.
- Infection of elastic cartilage may cause perichondritis.
- Bleeding within the auricle occurs between the perichondrium and auricular cartilage. If left untreated fibrosis occurs as haematoma compromises blood supply to cartilage. Fibrosis leads to "cauliflower ear". It is usually seen in wrestlers.
- Tympanic membrane is divided into an upper smaller sector, the pars flaccida bounded by anterior and posterior malleolar folds and a larger sector, the pars tensa. Behind pars flaccida lies the chorda tympani, so disease in pars flaccida should be treated carefully (Fig. 18.8).

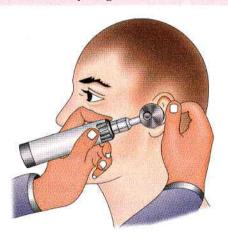

Fig. 18.6: Otoscopic examination

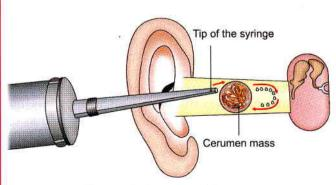

Fig. 18.7: Syringing of the ear

- When the tympanic membrane is illuminated for examination, the concavity of the membrane produces a 'cone of light' over the *anteroinferior quadrant* which is the farthest or deepest quadrant with its apex at the umbo (Fig. 18.9). Through the membrane, one can see the underlying handle of the malleus and the long process of the incus.
- The membrane is sometimes incised to drain pus present in the middle ear. The procedure is called *myringotomy* (Fig. 18.9). The incision for myringotomy is usually made in the posteroinferior quadrant of the membrane where the bulge is most prominent. In giving an incision, it has to be remembered that the chorda tympani nerve runs downwards and forwards across the inner surface of the membrane, lateral to the long process of the incus, but medial to the neck of the malleus. If the nerve is injured taste from most of anterior two-thirds of tongue is not perceived. Also salivation from submandibular and sublingual glands gets affected.

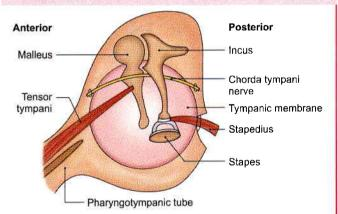

Fig. 18.8: Care to be taken in disease of pars flaccida



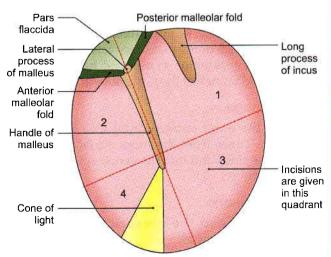

**Fig. 18.9:** The left tympanic membrane seen through the external acoustic meatus. 1. Posterosuperior quadrant, 2. anterosuperior quadrant, 3. posteroinferior quadrant, and 4. anteroinferior quadrant



## MIDDLE EAR

#### DISSECTION

Remove the dura mater and endosteum from the floor of the middle cranial fossa. Identify greater petrosal nerve emerging from a canaliculus on the anterior surface of petrous temporal bone. Trace it as it passes inferior to trigeminal ganglion to reach the carotid canal.

Carefully break the roof of the middle ear formed by tegmen tympani which is a thin plate of bone situated parallel and just lateral to the greater petrosal nerve. Cavity of the middle ear can be visualised. Try to put a probe in the anteromedial part of the cavity of middle ear till it appears at the opening in the lateral wall of nasopharynx. Identify the posterior wall of the middle ear which has an opening in its upper part. This is the aditus to mastoid antrum which in turn connects the cavity to the mastoid air cells.

#### Ear ossicles

Identify the bony ossicles. Locate the tendon of tensor tympani muscle passing from the malleus towards the medial wall of the cavity where it gets continuous with the muscle. Trace the tensor tympani muscle traversing in a semicanal above the auditory tube. Break one wall of the pyramid to visualise the stapedius muscle. Just superior to the attachment of tendon of tensor tympani, look for chorda tympani traversing the tympanic membrane.

#### **Features**

The middle ear is also called the tympanic cavity, or tympanum.

The middle ear is a narrow air filled space situated in the petrous part of the temporal bone between the external ear and the internal ear (Fig. 18.10).

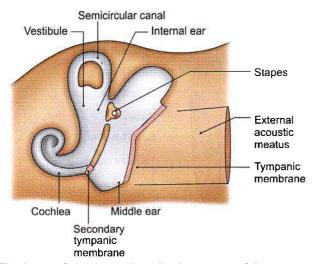

Fig. 18.10: Scheme to show the three parts of the ear

## **Shape and Size**

The middle ear is shaped like a cube. Its lateral and medial walls are large, but the other walls are narrow, because the cube is compressed from side to side. Its vertical and anteroposterior diameters are both about 15 mm. When seen in coronal section the cavity of the middle ear is biconcave, as the medial and lateral walls are closest to each other in the centre. The distances separating them are 6 mm near the roof, 2 mm in the centre, and 4 mm near the floor (Fig. 18.11).

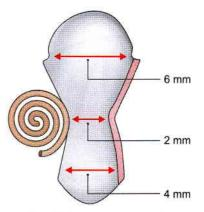

Fig. 18.11: Measurements

#### **Parts**

The cavity of the middle ear can be subdivided into the tympanic cavity proper which is opposite the tympanic membrane; and the epitympanic recess which lies above the level of the tympanic membrane.

#### Communications

The middle ear communicates anteriorly with the nasopharynx through the auditory tube, and posteriorly with the mastoid antrum and mastoid air cells through the aditus to the mastoid antrum (Fig. 18.12a).

The middle ear is likened to a pistol in the sloping course of the aditus to the epitympanic recess and the auditory tube (Fig. 18.12a). The trigger of pistol is tympanic cavity. Outlet is auditory tube. Handle is aditus to mastoid antrum and mastoid air cells (Fig. 18.12b).

#### **CONTENTS**

The middle ear contains the following.

- 1 Three small bones or ossicles namely the malleus, the incus and the stapes. The upper half of the malleus, and the greater part of the incus lie in the epitympanic recess.
- 2 Ligaments of the ear ossicles.
- 3 Two muscles, the tensor tympani and the stapedius.
- 4 Vessels supplying and draining the middle ear.
- 5 Nerves: Chorda tympani and tympanic plexus.
- 6 Air.





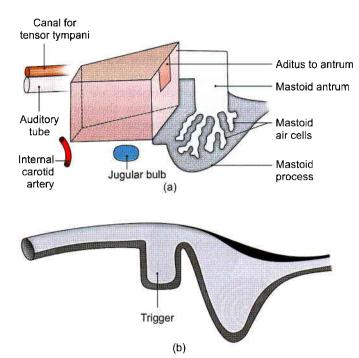

Figs 18.12a and b: (a) Scheme to show some relationships of the middle ear cavity, and (b) note that the cavity resembles a pistol

The mucous membrane lining the middle ear cavity invests all the contents and forms several vascular folds which project into the cavity. This gives the cavity a honeycombed appearance.

#### **BOUNDARIES**

#### **Roof or Tegmental Wall**

1 The roof separates the middle ear from the middle cranial fossa. It is formed by a thin plate of bone called the *tegmen tympani*. This plate is prolonged

- backwards as the roof of the canal for the tensor tympani (Fig. 18.13).
- 2 In young children, the roof presents a gap at the unossified petrosquamous suture where the middle ear is in direct contact with the meninges. In adults, the suture is ossified and transmits a vein from the middle ear to the superior petrosal sinus.

## Floor or Jugular Wall

The floor is formed by a thin plate of bone which separates the middle ear from the superior bulb of the internal jugular vein. This plate is a part of the temporal bone (Fig. 18.13).

Near the medial wall, the floor presents the tympanic canaliculus which transmits the tympanic branch of the glossopharyngeal nerve to the medial wall of the middle ear.

#### Anterior or Carotid Wall

The anterior wall is narrow due to the approximation of the medial and lateral walls, and because of descent of the roof.

The uppermost part of the anterior wall bears the opening of the canal for the tensor tympani.

The middle part has the opening of the auditory tube.

The inferior part of the wall is formed by a thin plate of bone which forms the posterior wall of the carotid canal. The plate separates the middle ear from the internal carotid artery. This plate of bone is perforated by the superior and inferior sympathetic carotico-tympanic nerves and the tympanic branch of the internal carotid artery (Fig. 18.14).

The bony septum between the canals for the tensor tympani and for the auditory tube is continued posteriorly on the medial wall as a curved lamina called

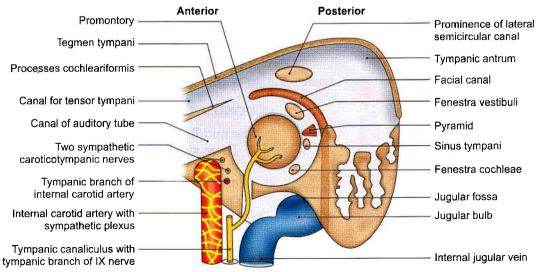

Fig. 18.13: Scheme to show the landmarks on the medial wall of the middle ear. Some related structures are also shown



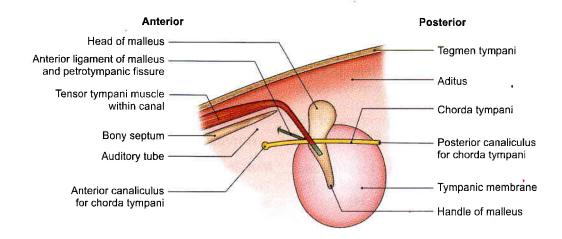

Fig. 18.14: Lateral wall of the middle ear viewed from the medial side

the *processes cochleariformis*. Its posterior end forms a pulley around which the tendon of the tensor tympani turns laterally to reach the upper part of the handle of the malleus.

#### Posterior or Mastoid Wall

The posterior wall presents these features from above downwards.

- 1 Superiorly, there is an opening or *aditus* through which the epitympanic recess communicates with the mastoid or tympanic antrum (Figs 18.12 and 18.13).
- 2 The *fossa incudis* is a depression which lodges the short process of the incus.
- 3 A conical projection, called the *pyramid*, lies near the junction of the posterior and medial walls. It has an opening at its apex for passage of the tendon of the stapedius muscle.
- 4 Lateral to pyramid and near the posterior edge of the tympanic membrane, is the *posterior canaliculus for the chorda tympani* through which the nerve enters the middle ear cavity.

#### Lateral or Membranous Wall

- 1 The lateral wall separates the middle ear from the external acoustic meatus. It is formed:
  - Mainly by the tympanic membrane along with the tympanic ring and sulcus.
  - b. Partly by the squamous temporal bone, in the region of the epitympanic recess (Figs 18.13 and 18.5).
- 2 Near the tympanic notch, there are two small apertures.
  - a. The *petrotympanic fissure* lies in front of the upper end of the bony rim. It lodges the anterior process of the malleus and transmits the tympanic branch of the maxillary artery.
  - b. The *anterior canaliculus for the chorda tympani* nerve lies either in the fissure or just in front of it. The

nerve leaves the middle ear through this canaliculus to emerge at the base of the skull (Figs 18.5 and 18.13).

## **Medial or Labyrinthine Wall**

The medial wall separates the middle ear from the internal ear. It presents the following features.

- 1 The *promontory* is a rounded bulging produced by the first turn of the cochlea. It is grooved by the tympanic plexus (Fig. 18.13).
- 2 The *fenestra vestibuli* is an oval opening posterosuperior to the promontory. It leads into the vestibule of the internal ear and is closed by the foot-plate of the stapes.
- 3 The *prominence of the facial canal* runs backwards just above the fenestra vestibuli, to reach the lower margin of the aditus. The canal then descends behind the posterior wall to end at the stylomastoid foramen.
- 4 The *fenestra cochleae* is a round opening at the bottom of a depression posteroinferior to the promontory. It opens into the scala tympani of the cochlea, and is closed by the *secondary tympanic membrane*.
- 5 The *sinus tympani* is a depression behind the promontory, opposite the ampulla of the posterior semicircular canal.
- **6** The *processus cochleariformis* (see the anterior wall).
- 7 Prominence of lateral semicircular canal above the facial canal.

#### **Ear Ossicles**

## Malleus

The malleus (Latin *hammer*) is so called because it resembles a hammer. It is the largest, and the most laterally placed ossicle. It has the following parts:

1 The rounded *head* lies in the epitympanic recess. It articulates posteriorly with the body of the incus. It



- provides attachment to the superior and lateral ligaments (Fig. 18.5).
- 2 The *neck* lies against the pars flaccida and is related medially to the chorda tympani nerve (Fig. 18.14).
- 3 The *anterior process* is connected to the petrotympanic fissure by the anterior ligament.
- 4 The *lateral process* projects from the upper end of the handle and provides attachment to the malleolar folds.
- 5 The *handle* extends downwards, backwards and medially, and is attached to the upper half of the tympanic membrane (Figs 18.4b and 18.14).

#### Incus or Anvil

It is so called because it resembles an anvil, used by blacksmiths. It resembles a molar tooth and has the following parts:

- 1 The *body* is large and bears an articular surface that is directed forwards. It articulates with the head of the malleus.
- 2 The *long process* projects downwards just behind and parallel with the handle of the malleus. Its tip bears a lentiform nodule directed medially which articulates with the head of the stapes (Figs 18.9 and 18.15).

## Stapes

This bone is so called because it is shaped like a stirrup. It is the smallest, and the most medially placed ossicle of the ear (Fig. 18.15).

It has the following parts:

- a. The small *head* has a concave facet which articulates with the lentiform nodule of the incus.
- b. The narrow *neck* provides insertion, posteriorly, to the thin tendon of the stapedius.
- c. *Two limbs* or crura; anterior, the shorter and less curved; and posterior, the longer which diverge from the neck and are attached to the footplate.
- d. The *footplate*, a *footpiece* or *base*, is oval in shape, and fits into the fenestra vestibuli.

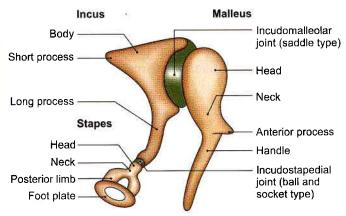

Fig. 18.15: Ossicles of the left ear, seen from the medial side

## Joints of the Ossicles

- 1 The *incudomalleolar joint* is a saddle joint.
- 2 The *incudostapedial joint* is a ball and socket joint. Both of them are synovial joints. They are surrounded by capsular ligaments. Accessory ligaments are three for the malleus, and one each for the incus and the stapes which stabilize the ossicles. All ligaments are extremely elastic (Fig. 18.15).

#### **Muscles of the Middle Ear**

There are two muscles, the tensor tympani and the stapedius. Both act simultaneously to damp down the intensity of high-pitched sound waves and thus protect the internal ear (Fig. 18.8).

The *tensor tympani* lies in a bony canal that opens at its lateral end on the anterior wall of the middle ear, and at the medial end on the base of the skull. The auditory tube lies just below this canal.

The muscle arises from the walls of the canal in which it lies. Some fibres arise from the cartilaginous part of the auditory tube, and some from the base of the skull.

The muscle ends in a tendon which reaches the medial wall of the middle ear and bends sharply around the processus cochleariformis. It then passes laterally across the tympanic cavity to be inserted into the handle of the malleus.

The tensor tympani is supplied by the *mandibular nerve*. The fibres pass through the nerve to the medial pterygoid, and through the otic ganglion, without any relay.

It develops from the mesoderm of first branchial arch.

The *stapedius* lies in a bony canal that is related to the posterior wall of the middle ear. Posteriorly, and below, this canal is continuous with the vertical part of the canal for the facial nerve. Anteriorly, the canal opens on the summit of the pyramid.

The muscle arises from the walls of this canal. Its tendon emerges through the pyramid and passes forwards to be inserted into the posterior surface of the neck of the stapes.

The stapedius is supplied by the facial nerve. It develops from the mesoderm of the second branchial arch.

#### **Arterial Supply**

The main arteries of the middle ear are as follows.

- 1 The anterior tympanic branch of the maxillary artery which enters the middle ear through the petrotympanic fissure.
- 2 The posterior tympanic branch of the stylomastoid branch of the posterior auricular artery which enters through the stylomastoid foramen.

## **Venous Drainage**

Veins from the middle ear drain into the superior petrosal sinus and the pterygoid plexus of the veins.





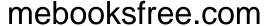

# Lymphatic Drainage

Lymphatics pass to the preauricular and retropharyngeal lymph nodes.

# **Nerve Supply**

The nerve supply is derived from the tympanic plexus which lies over the promontory. The plexus is formed by the following.

- 1 The tympanic branch of the glossopharyngeal nerve. Its fibres are distributed to the mucous membrane of the middle ear, the auditory tube, the mastoid antrum and air cells. It also gives off the lesser petrosal nerve.
- 2 The superior and inferior caroticotympanic nerves arise from the sympathetic plexus around the internal carotid artery. These fibres are vasomotor to the mucous membrane.

#### **FUNCTIONS OF THE MIDDLE EAR**

- 1 It transmits sound waves from the external ear to the internal ear through the chain of ear ossicles, and thus transforms the air-borne vibrations from the tympanic membrane to liquid-borne vibrations in the internal ear.
- 2 The intensity of the sound waves is increased ten times by the ossicles. It may be noted that the frequency of sound does not change.

# TYMPANIC OR MASTOID ANTRUM

# DISSECTION

Clean the mastoid temporal bone off all the muscles and identify suprameatal triangle and supramastoid crest. Use a fine chisel to remove the bone of the triangle till the mastoid antrum is reached. Examine the extent of mastoid air cells.

Remove the posterior and superior walls of external auditory meatus till the level of the roof of mastoid antrum. Identify the chorda tympani nerve at the posterosuperior margin of tympanic membrane.

Look for arcuate eminence on the anterior face of petrous temporal bone. Identify internal acoustic meatus on the posterior face of petrous temporal bone, with the nerves in it. Try to break off the superior part of petrous temporal bone above the internal acoustic meatus. Identify the facial nerve as it passes towards the aditus. Identify the sharp bend of the facial nerve with the geniculate ganglion.

Identify the facial nerve turning posteriorly into the medial wall. Trace it above the fenestra vestibuli till it turns inferiorly in the medial wall of aditus.

Identify facial nerve at the stylomastoid foramen. Try to break the bone vertically along the lateral edge of

the foramen to expose the whole of facial nerve canal. Facial nerve is described in detail in Chapter 24. Learn it from there.

Break off more of the superior surface of the petrous temporal bone. Remove the bone gently. Examine the holes in the bone produced by semicircular canals and look for the semicircular ducts lying within these canals. Note the branches of vestibulo-cochlear nerve entering the bone at the lateral end of the meatus. Study the internal ear from the models in the museum.

#### **Features**

Mastoid antrum is a small, circular, air filled space situated in the posterior part of the petrous temporal bone. It is of adult size at birth, size of a small pea, or 1 cm in diameter and has a capacity of about one milliliter (Fig. 18.13).

#### **BOUNDARIES**

- 1 *Superiorly:* Tegmen tympani, and beyond it the temporal lobe of the cerebrum.
- 2 *Inferiorly:* Mastoid process containing the mastoid air cells.
- 3 Anteriorly: It communicates with the epitympanic recess through the aditus. The aditus is related medially to the ampullae of the superior and lateral semicircular canals, and posterosuperiorly to the facial canal.
- 4 *Posteriorly:* It is separated by a thin plate of bone from the sigmoid sinus. Beyond the sinus there is the cerebellum.
- 5 Medially: Petrous temporal bone.
- 6 Laterally: It is bounded by part of the squamous temporal bone. This part corresponds to the suprameatal triangle seen on the surface of the bone. This wall is 2 mm thick at birth, but increases in thickness at the rate of about 1 mm per year up to a maximum of about 12 to 15 mm.

#### **MASTOID AIR CELLS**

Mastoid air cells are a series of intercommunicating spaces of variable size present within the mastoid process. Their number varies considerably. Sometimes there are just a few, and are confined to the upper part of the mastoid process. Occasionally, they may extend beyond the mastoid process into the squamous or petrous parts of the temporal bone (Fig. 18.12).

#### Vessels, Lymphatics and Nerves

The mastoid antrum and air cells are supplied by the *posterior tympanic artery* derived from the stylomastoid branch of the posterior auricular artery. The *veins* drain into the mastoid emissary vein, the posterior auricular vein and the sigmoid sinus.



*Lymphatics* pass to the postauricular and upper deep cervical lymph nodes.

*Nerves* are derived from the tympanic plexus formed by the glossopharyngeal nerve and from the meningeal branch of the mandibular nerve.

#### CLINICAL ANATOMY

- Fracture of the middle cranial fossa breaks the roof
  of the middle ear, rupture the tympanic
  membrane, and thus cause bleeding through the
  ear along with discharge of CSF.
- Throat infections commonly spread to the middle ear through the auditory tube and cause otitis media. The pus from the middle ear may take one of the following courses:
  - a. It may be discharged into the external ear following rupture of the tympanic membrane.
  - b. It may erode the roof and spread upwards, causing meningitis and brain abscess.
  - c. It may erode the floor and spread downwards, causing thrombosis of the sigmoid sinus and the internal jugular vein (Fig. 18.16).
  - d. It may spread backwards, causing mastoid abscess (Fig. 18.3).
  - Chronic otitis media and mastoid abscess are responsible for persistent discharge of pus through the ear. Otitis media is more common in children than in adults.
- Inflammation of the auditory tube (eustachian catarrh) is often secondary to an attack of common cold. This causes pain in the ear which is aggravated by swallowing, due to blockage of the tube. Pain is relieved by installation of decongestant drops in the nose which helps to open the ostium.
- Otosclerosis: Sometimes bony fusion takes place between the foot plate of the stapes and the

- margins of the fenestra vestibuli. This leads to deafness. The condition may be surgically corrected by putting a prosthesis (Figs 18.17a and b).
- Mastoid abscess is secondary to otitis media. It is difficult to treat. A proper drainage of pus from the mastoid requires an operation through the suprameatal triangle. The facial nerve should not be injured during this operation (Fig. 18.18).
- Infection from the mastoid antrum and air cells can spread to any of the structures related to them including the temporal lobe of the cerebrum, the cerebellum, and the sigmoid sinus.
- The ear on infected side is displaced laterally and can be appreciated from the back.
- Hyperacusis: Due to paralysis of stapedius muscle, movements of stapes are dampened; so sounds get distorted and get too high in volume. This is called hyperacusis.

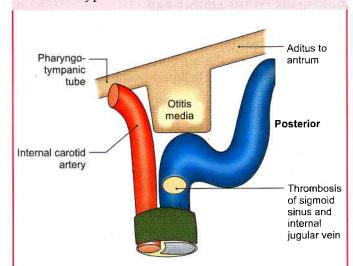

Fig. 18.16: Otitis media causing thrombosis of the sigmoid sinus and the internal jugular vein







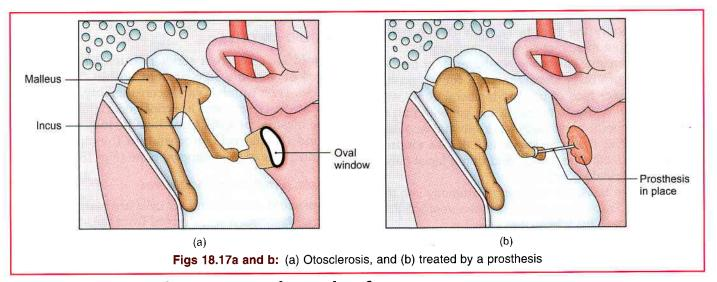

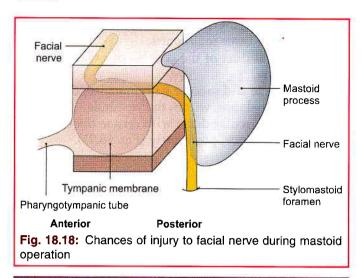

# **INTERNAL EAR**

The internal ear, or labyrinth, lies in the petrous part of the temporal bone. It consists of the bony labyrinth within which there is a membranous labyrinth. The membranous labyrinth is filled with a fluid called endolymph. It is separated from the bony labyrinth by another fluid called the perilymph.

#### **BONY LABYRINTH**

The bony labyrinth consists of three parts:

- Cochlea anteriorly.
- Vestibule, in the middle.
- Semicircular canals posteriorly (Fig. 18.19).

#### Cochlea

The bony cochlea resembles the shell of a common snail. It forms the anterior part of the labyrinth. It has a conical

central axis known as the *modiolus* around which the cochlear canal makes two and three quarter turns.

The modiolus is directed forwards and laterally. Its apex points towards the anterosuperior part of the medial wall of the middle ear and the base towards the fundus of the internal acoustic meatus.

A spiral ridge of the bone, the *spiral lamina*, projects from the modiolus and partially divides the cochlear canal into the scala vestibuli above, and the scala tympani below. These relationships apply to the lowest part or basal turn of the cochlea. The division between the two passages is completed by the basilar membrane. The scala vestibuli communicates with the scala tympani at the apex of the cochlea by a small opening, called the *helicotrema*.

#### Vestibule

This is the central part of the bony labyrinth. It lies medial to the middle ear cavity. Its lateral wall opens into the middle ear at the fenestra vestibuli which is closed by the footplate of the stapes.

Three semicircular canals open into its posterior wall. The medial wall is related to the internal acoustic meatus, and presents the *spherical recess* in front, and the *elliptical recess* behind. The two recesses are separated by a *vestibular crest* which splits inferiorly to enclose the *cochlear recess* (Fig. 18.19).

Just below the elliptical recess, there is the opening of a diverticulum, the aqueduct of the vestibule which opens at a narrow fissure on the posterior aspect of the petrous temporal bone, posterolateral to the internal acoustic meatus. It is plugged in life by the ductus endolymphaticus and a vein; no perilymph escapes through it.

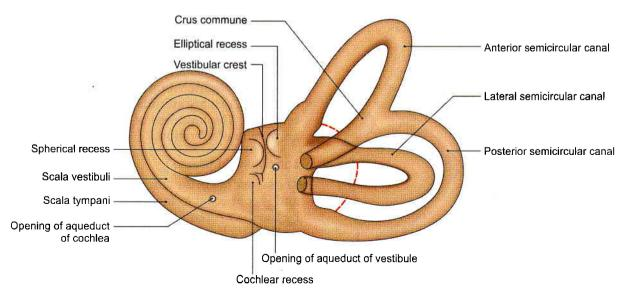

Fig. 18.19: Scheme to show some features of the bony labyrinth (seen from the lateral side)



# **Semicircular Canals**

There are three bony semicircular canals: (1) An anterior or superior, (2) posterior, and (3) lateral; each has two ends. They lie posterosuperior to the vestibule, and are set at right angles to each other. Each canal describes two-thirds of a circle, and is dilated at one end to form the *ampulla*. These three canals open into the vestibule by five openings.

The *anterior* or *superior semicircular canal* lies in a vertical plane at right angles to the long axis of the petrous temporal bone. It is convex upwards. Its position is indicated by the arcuate eminence seen on the anterior surface of the petrous temporal bone. Its ampulla is situated anterolaterally. Its posterior end unites with the upper end of the posterior canal to form the *crus commune* which opens into the medial wall of the vestibule.

The posterior semicircular canal also lies in a vertical plane parallel to the long axis of the petrous temporal bone. It is convex backwards. Its ampulla lies at its lower end. The upper end joins the anterior canal to form the crus commune.

The *lateral semicircular canal* lies in the horizontal plane with its convexity directed posterolaterally. The ampulla lies anteriorly, close to the ampulla of the anterior canal.

Note that the lateral semicircular canals of the two sides lie in the same plane. The anterior canal of one side lies in the plane of the posterior canal of the other side (Figs 18.19 and 18.20).

#### MEMBRANOUS LABYRINTH

It is in the form of a complicated, but continuous closed cavity filled with endolymph. The epithelium of the membranous labyrinth are specialized to form receptors for sound, i.e. organ of Corti; for static balance, the maculae; and for kinetic balance, the cristae.

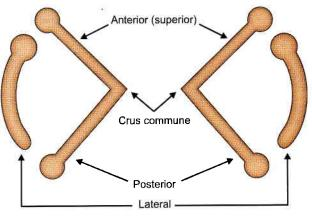

Fig. 18.20: The semicircular canals

Like the bony labyrinth, the membranous labyrinth also consists of three main parts:

- a. The spiral duct of the cochlea or organ of Corti, anteriorly.
- b. The utricle and saccule with maculae, the organs of static balance, within the vestibule.
- c. The semicircular ducts with cristae the organs of kinetic balance, posteriorly (Fig. 18.21).

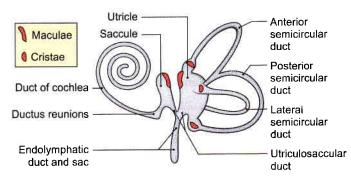

Fig. 18.21: Parts of the membranous labyrinth (as seen from the lateral side)

# Duct of the Cochlea or the Scala Media

The spiral duct occupies the middle part of the cochlear canal between the scala vestibuli and the scala tympani. It is triangular in cross-section. The floor is formed by the *basilar membrane*; the roof by the *vestibular* or *Reissner's membrane*; and the outer wall by the bony wall of the cochlea. The basilar membrane supports the spiral *organ of Corti* which is the end organ for hearing (Fig. 18.22). The organ of Corti is innervated by peripheral processes of bipolar cells located in the *spiral ganglion*. This ganglion is located in the spiral canal present within the modiolus at the base of the spiral lamina. The central processes of the ganglion cells form the cochlear nerve.

Posteriorly, the duct of the cochlea is connected to the saccule by a narrow *ductus reunions*.

The sound waves reaching the endolymph through the vestibular membrane make appropriate parts of the basilar membrane vibrate, so that different parts of the organ of Corti are stimulated by different frequencies of sound. The loudness of the sound depends on the amplitude of vibration.

#### Saccule and Utricle

The *saccule* lies in the anteroinferior part of the vestibule, and is connected to the basal turn of the cochlear duct by the ductus reunions.

The *utricle* is larger than the saccule and lies in the posterosuperior part of the vestibule. It receives *the end of three* semicircular ducts through *five openings*. The duct of the saccule unites with the duct of the utricle to form the *ductus endolymphaticus*. The ductus endo-



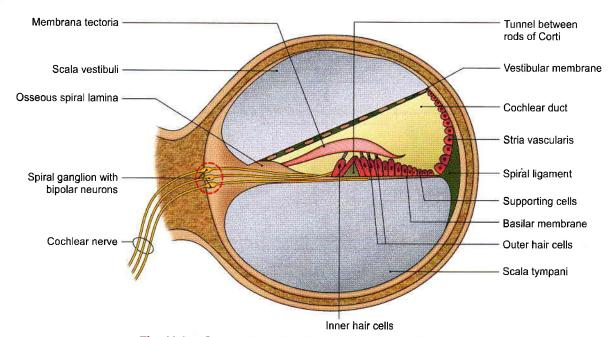

Fig. 18.22: Schematic section through one turn of the cochlea

lymphaticus ends in a dilatation, the saccus endolymphaticus. The ductus and saccus occupy the aqueduct of the vestibule.

The medial walls of the saccule and utricle are thickened to form a *macula* in each chamber. The maculae are end organs that give information about the position of the head. They are static balance receptors. They are supplied by peripheral processes of neurons in the vestibular ganglion (*see* Fig. 24.45).

Saccule gets stimulated by linear motions, e.g. going in "lift". Utricle gets stimulated by horizontal linear motion, e.g. going in car.

#### **Semicircular Ducts**

The three semicircular ducts lie within the corresponding bony canals. Each duct has an ampulla corresponding to that of the bony canal. In each ampulla, there is an end organ called the ampullary crest or *crista* or cupola (*see* Fig. 24.49). Cristae respond to pressure changes in the endolymph caused by movements of the head.

#### **BLOOD SUPPLY OF LABYRINTH**

The arterial supply is derived mainly from the labyrinthine branch of the basilar artery which accompanies the vestibulocochlear nerve; and partly from the stylomastoid branch of the posterior auricular artery.

The labyrinthine vein drains into the superior petrosal sinus or the transverse sinus. Other inconstant veins emerge at different points and open separately into the superior and inferior petrosal sinuses and the internal jugular vein.

#### **DEVELOPMENT**

- 1 External auditory meatus: Dorsal part of 1st ectodermal cleft.
- 2 Auricle: Tubercles appearing on 1st and 2nd branchial arches around the opening of external auditory meatus.
- 3 *Middle ear cavity and auditory tube:* Tubotympanic recess (*see* Tables A1.6 and A1.7 in Appendix 1).
- 4 Ossicles
  - a. *Malleus and incus:* From 1st arch cartilage.
  - b. *Stapes:* From 2nd arch cartilage (see Table A1.5 in Appendix 1).
- 5 Muscles
  - a. Tensor tympani: From 1st pharyngeal arch mesoderm.
  - b. Stapedius: From 2nd pharyngeal arch mesoderm.
- 6 Membranous labyrinth from ectodermal vesicle on each side of hind brain vesicle. Organ of Corti—ectodermal.

#### Vestibulocochlear Nerve

This nerve is described in Chapter 24.

#### **CLINICAL ANATOMY**

- Endolymph is produced by striae vascularis. This
  process requires melanocytes. The disorders of
  melanocytes, i.e. albinism, are associated with
  deafness.
- Acoustic neuroma is a tumour of Schwann cells of VIII nerve. If neuroma extends into internal auditory meatus, VII nerve will get pressed. There will be VIII nerve paralysis and VII nerve paralysis as well.
- Reasons of ear ache are depicted in Flow chart 18.1.





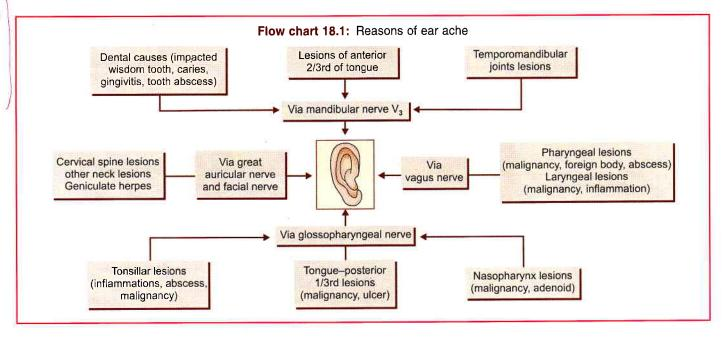

#### **Mnemonics**

Ear: Bones of middle ear MISs

**M**–Malleus

I–Incus Ss–Stapes



- Tympanic membrane develops from ectoderm, mesoderm and endoderm
- Outer aspect of tympanic membrane is supplied by part of V and X nerves
- Syringing the ear may cause slowing of the heart rate and feeling of nausea.
- Malleus and incus develop from 1st pharyngeal arch, while stapedius develops from second pharyngeal arch.
- Tensor tympani develops from 1st arch and is supplied by V3, while stapedius develops from 2nd arch and is supplied by VII nerve
- Suprameatal triangle (Macewen's triangle) dermarcates the position of mastoid antrum at a depth of 12–13 mm in adult.
- Eustachian tube equalizes the pressure on both sides of the tympanic membrane. This tube connects the nasopharynx to the anterior wall of middle ear.
- Malleus, incus and stapes are bone within bone, as these 3 bony ossicles lie within the petrous temporal bone.

- There are 2 synovial joints between these three bony ossicles, which are fully developed at birth.
- Ear is an engineering marvel
- One may slowly become deaf to soft sounds, if one is continuously exposed to lot of loud sounds.

#### CLINICOANATOMICAL PROBLEM

A young boy has only deformity of the auricle/pinna. No treatment is done and he is fine in studies, games, etc.

- · What are the uses of the auricle
- Name its nerve supply

**Ans:** There is hardly any medical use of the pinna in human. It is mainly cosmetic. However, there are other uses. These are

- Lobule, the lowest part of auricle is used for wearing ear rings of different shape, size, colour and quality.
- It is used for supporting glasses. Nature knew million of years ago that human would need glasses, and the auricles were not removed.
- A small bit of skin is taken to examine lepra bacilli
- · Hairy pinna is the only symptom of Y-chromosome
- Pinna used to be pulled as a part of punishment for disobedience.

Nerve Supply: Medial surface in its upper 2/3rd part is supplied by lesser occipital and in its lower 1/3rd part by great auricular. Lateral surface in its upper 2/3rd part is supplied by auriculotemporal nerve and in its lower 1/3rd part by great auricular again.



# MULTIPLE CHOICE QUESTIONS

- **1.** Tegmen tympani forms the roof of the following *except:* 
  - a. Mastoid antrum
  - b. Tympanic cavity
  - c. Canal for tensor tympani
  - d. Internal auditory meatus
- 2. Which nerve supplies stapedius muscle:
  - a. Oculomotor
- b. Trochlear
- c. Trigeminal
- d. Facial
- **3.** By how many openings do the semicircular canals open in the vestibule:
  - a. 3

b. 5

c. 4

d. 2

- 4. Which of the following nerve supplies the outer aspect of the tympanic membrane?
  - a. Auricular branch of vagus
  - b. Greater occipital
  - c. Lesser occipital
  - d. Anterior ethmoidal
- **5.** Which of the following nerve supplies middle ear cavity?
  - a. Facial
- b. Trigeminal
- c. Glossopharyngeal d. Vagus
- **6.** Derivatives of all the germ layers; ectoderm, mesoderm and endoderm are present in:
  - a. Heart
- b. Tympanic membrane
- c. Cornea
- d. Urachus

## ANSWERS

1.d 2.d 3.b 4.a 5.c 6.b

#### NOISE POLLUTION

"Noise pollution leads to mind body suffering Plug the ears, decrease volume, seek policing

Sweet soft "lecture" induces happy sleeping Loud prolonged noise causes auditory crippling

One should not even mind job changing But do not, at any cost lose your hearing

> Lest one's very dear cell phone One would not be hearing"



# **Eyeball**

Our eyes are placed in front because it is more important to look ahead than look back

#### INTRODUCTION

Sense of sight perceived through retina of the eyeball is one of the five special senses. Its importance is obvious in the varied ways of natural protection. Bony orbit, projecting nose and various coats protect the precious retina. Each and every component of its three coats is assisting the retina to focus the light properly. Lots of advances have been made in correcting the defects of the eye. Eyes can be donated at the time of death, and a "will" can be prepared accordingly.

About 75% of afferents reach the brain through the eyes. Adequate rest to eye muscles is important. Could a good place for rest be the "classroom" where palpebral part of orbicularis oculi closes the eyes gently? The eyeball is the organ of sight. The camera closely resembles the eyeball in its structure. It is almost spherical in shape and has a diameter of about 2.5 cm. It is made up of three concentric coats. The outer or fibrous coat comprises the sclera and cornea. The middle or vascular coat also called the uveal tract consists of choroid, the ciliary body and the iris. The inner or nervous coat is the retina (Fig. 19.1).

Light entering the eyeball passes through several *refracting media*. From before backwards these are the cornea, the aqueous humour, the lens and the vitreous body.

#### OUTER COAT

#### DISSECTION

Use the fresh eyeball of the goats for this dissection. Clean the eyeball by removing all the tissues from its surface. Cut through the fascial sheath around the margin of the cornea. Clean and identify the nerve with posterior ciliary arteries and ciliary nerves close to the posterior pole of the eyeball. Identify venae vorticosae piercing the sclera just behind the equator.

Incise only the sclera at the equator and then cut through it all around and carefully strip it off from the choroid. Anteriorly, the ciliary muscles are attached to the sclera, offering some resistance. As the sclera is steadily separated, the aqueous humour will escape from the anterior chamber of the eye. On dividing the optic nerve fibres, the posterior part of sclera can be removed.

#### **SCLERA**

The sclera (*skleros*=hard) is opaque and forms the posterior five-sixths of the eyeball. It is composed of dense fibrous tissue which is firm and maintains the shape of the eyeball. It is thickest behind, near the entrance of the optic nerve, and thinnest about 6 mm behind the sclerocorneal junction where the recti muscles are inserted. However, it is weakest at the entrance of the optic nerve. Here the sclera shows numerous perforations for passage of fibres of the optic nerve. Because of its sieve-like appearance, this region is called the *lamina cribrosa* (*crib*=sieve).

The *outer surface* of the sclera is white and smooth, it is covered by Tenon's capsule (*see* Fig. 7.3). Its anterior part is covered by conjunctiva through which it can be seen as the white of the eye. The *inner surface* is brown and grooved for the ciliary nerves and vessels. It is separated from the choroid by the *perichoroidal space* which contains a delicate cellular tissue, termed the *suprachoroidal lamina* or *lamina fusca of the sclera*.

The sclera is continuous anteriorly with the cornea at the *sclerocorneal junction or limbus* (Fig. 19.1). The deep part of the limbus contains a circular canal, known as the *sinus venosus sclerae or the canal of Schlemm*. The aqueous humour drains into the anterior scleral or ciliary veins through this sinus.

The sclera is fused posteriorly with the *dural sheath* of the optic nerve. It provides insertion to the extrinsic



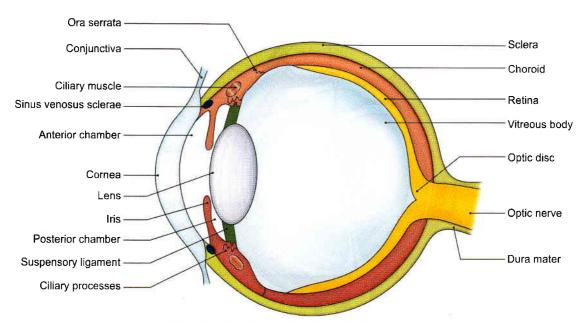

Fig. 19.1: Sagittal section through the eyeball

muscles of the eyeball: The recti in front of the equator, and the oblique muscles behind the equator.

The sclera is pierced by a number of structures:

- a. The *optic nerve* pierces it a little inferomedial to the posterior pole of the eyeball.
- b. The *ciliary nerves and arteries* pierce it around the entrance of the optic nerve.
- c. The *anterior ciliary arteries* derived from muscular arteries to the recti pierce it near the limbus.
- d. Four *venae vorticosae* or the choroid veins pass out through the sclera just behind the equator (Figs 19.2 and 19.3).

The sclera is almost avascular. However, the loose connective tissue between the conjunctiva and sclera called as the *episclera* is vascular.

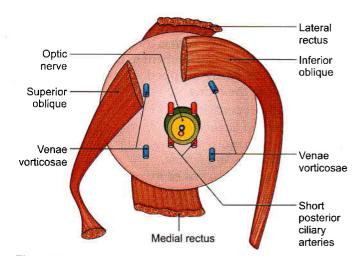

Fig. 19.2: Structures piercing the posterior aspect of the eyeball

# CORNEA

#### DISSECTION

Identify the cornea. Make an incision around the corneoscleral junction and remove the cornea so that the iris is exposed for examination. Identify the middle coat comprising choroid, ciliary body and iris deep to the sclera. Lateral to iris is the ciliary body with ciliary muscles and ciliary processes.

Strip off the iris, ciliary processes, anterior part of choroid. Remove the lens and put it in water. As the lens is removed, the vitreous body also escapes. Only the posterior part of choroid and subjacent retina is left.

#### **Features**

The cornea is transparent. It replaces the sclera over the anterior one-sixth of the eyeball. Its junction with the sclera is called the *sclerocorneal junction or limbus*.

The cornea is more convex than the sclera, but the curvature diminishes with age. It is separated from the iris by a space called the *anterior chamber of the eye*.

The cornea is avascular and is nourished by lymph which circulates in the numerous corneal spaces and by the lacrimal fluid.

It is supplied by branches of the ophthalmic nerve (through the ciliary ganglion) and the short ciliary nerves. Pain is the only sensation aroused from the cornea.

#### Histology

Structurally, the cornea consists of these layers, from before backwards:



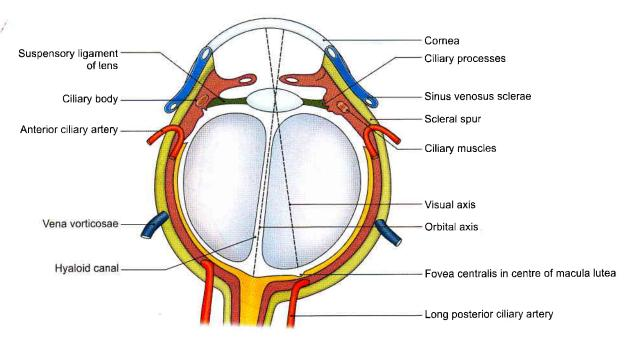

Fig. 19.3: Structures piercing the eyeball seen in a sagittal section

- 1 Corneal epithelium (stratified squamous non-keratinized type).
- 2 Bowman's membrane or anterior elastic lamina.
- 3 The substantia propria.
- 4 Descemet's membrane or posterior elastic lamina.
- **5** Simple squamous *mesothelium*.

## **CLINICAL ANATOMY**

- Cornea can be grafted from one person to the other, as it is avascular.
- Injury to cornea may cause opacities. These opacities may interfere with vision.
- Eye is a very sensitive organ and even a dust particle gives rise to pain.
- Bulbar conjunctiva is vascular. Inflammation of the conjunctiva leads to conjunctivitis. The look of palpebral conjunctiva is used to judge haemoglobin level.
- The anteroposterior diameter of the eyeball and shape and curvature of the cornea determine the focal point. Changes in these result in myopia or short-sightedness, hypermetropia or long-sightedness (Fig. 19.4).

# MIDDLE COAT

#### **CHOROID**

Choroid is a thin pigmented layer which separates the posterior part of the sclera from the retina. Anteriorly, it ends at the *ora serrata* by merging with the ciliary body. Posteriorly, it is perforated by the optic nerve to which it is firmly attached.



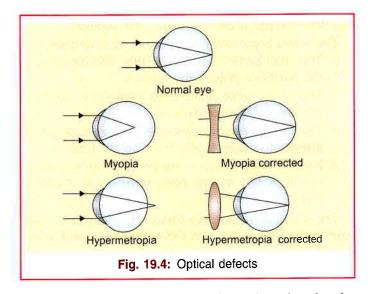

Its *outer surface* is separated from the sclera by the suprachoroidal lamina which is traversed by the ciliary vessels and nerves. Its attachment to the sclera is loose, so that it can be easily stripped. The *inner surface* is firmly united to the retina.

Structurally, it consists of:

- a. Suprachoroid lamina.
- b. Vascular lamina.
- c. The choriocapillary lamina.
- d. The inner basal lamina or membrane of Bruch.

#### **CILIARY BODY**

Ciliary body is a thickened part of the uveal tract lying just posterior to the corneal limbus. It is continuous anteriorly with the iris and posteriorly with the choroid.



It suspends the lens and helps it in accommodation for near vision.

- 1 The ciliary body is triangular in cross-section. It is thick in front and thin behind (Fig. 19.5). The scleral surface of this body contains the ciliary muscle. The posterior part of the vitreous surface is smooth and black (pars plana). The anterior part is ridged anteriorly (pars plicata) to form about 70 ciliary processes. The central ends of the processes are free and rounded.
- 2 Ciliary zonule is thickened vitreous membrane fitted to the posterior surfaces of ciliary processes. The posterior layer lines hyaloid fossa and anterior thick layer form the suspensory ligament of lens (Fig. 19.6).
- 3 The *ciliary muscle* (Fig. 19.7) is a ring of unstriped muscle which are longitudinal or meridional, radial and circular. The longitudinal or meridional *fibres* arise from a projection of sclera or scleral spur near the limbus. They radiate backwards to the suprachoroidal

lamina. The radial fibres are obliquely placed and get continuous with the circular fibres.

The *circular fibres* lie within the anterior part of the ciliary body and are nearest to the lens. The contraction of *all the parts* relaxes the suspensory ligament so that the lens becomes more convex (Fig. 19.8). All parts of the muscle are supplied by parasympathetic nerves. The pathway involves the Edinger-Westphal nucleus, oculomotor nerve and the ciliary ganglion (*see* Fig. 24.10).

## **IRIS**

- 1 This is the anterior part of the uveal tract. It forms a circular curtain with an opening in the centre, called the *pupil*. By adjusting the size of the pupil, it controls the amount of light entering the eye, and thus behaves like an adjustable diaphragm (Fig. 19.3).
- 2 It is placed vertically between the cornea and the lens, thus divides the anterior segment of the eye into

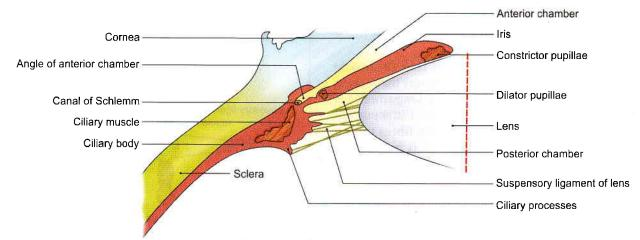

Fig. 19.5: Components of ciliary body and iris

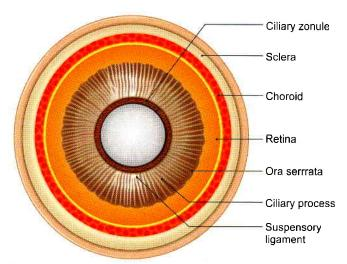

Fig. 19.6: Anterior part of the inner aspect of the eyeball seen after vitreous has been removed

anterior and posterior chambers, both containing aqueous humour. Its peripheral margin is attached to the middle of the anterior surface of the ciliary body and is separated from the cornea by the iridocorneal angle or angle of the anterior chamber. The central free margin forming the boundary of the pupil rests against the lens (Fig. 19.1).

The anterior surface of the iris is covered by a single layer of mesothelium, and the posterior surface by a double layer of deeply pigmented cells which are continuous with those of the ciliary body (Fig. 19.7). The main bulk of the iris is formed by stroma made up of blood vessels and loose connective tissue in which there are pigment cells. The long posterior and the anterior ciliary arteries join to form the *major arterial circle* at the periphery of the iris. From this circle vessels converge towards the free margin of



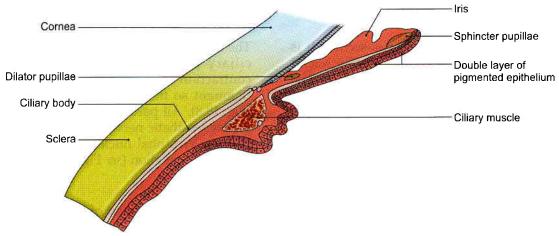

Fig. 19.7: Epithelium lining the iris

the iris and join together to form the *minor arterial circle* of the iris (*see* Fig. 13.10).

The colour of the iris is determined by the number of pigment cells in its connective tissue. If the pigment cells are absent, the iris is blue in colour due to the diffusion of light in front of the black posterior surface.

4 The iris contains a well-developed ring of muscle called the *sphincter pupillae* which lies near the margin of the pupil. Its nerve supply (parasympathetic) is similar to that of the ciliary muscle. The *dilator pupillae* is an ill-defined sheet of radial muscle fibres placed near the posterior surface of the iris. It is supplied by sympathetic nerves (Fig. 19.7).

#### CLINICAL ANATOMY

- While looking at infinite far the light rays run parallel; ciliary muscle is relaxed, suspensory ligament is tense and lens is flat (Fig. 19.8a).
- While reading a book, the ciliary muscles contract and suspensory ligament is relaxed making the lens more convex (Fig. 19.8b).
- Human vision is coloured, binocular and three-dimensional. Normally, right and left eyes are focused on one object (Fig. 19.9a). In squinting, fixing eye (F) focuses on the object, but the squinting eye (S) is "turned inwards" resulting in a convergent squint (Fig. 19.9b).

# INNER COAT/RETINA

1 This is the thin, delicate inner layer of the eyeball. It is continuous posteriorly with the optic nerve. The outer surface of the retina (formed by pigment cells) is attached to the choroid, while the inner surface is in contact with the hyaloid membrane (of the vitreous).



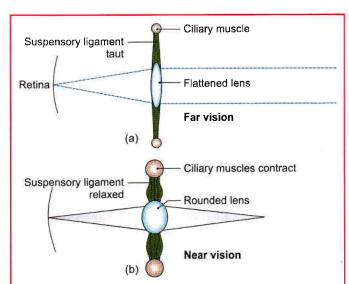

Figs 19.8a and b: (a) Relaxed ciliary muscles with flattened lens, and (b) contracted ciliary muscles with round lens



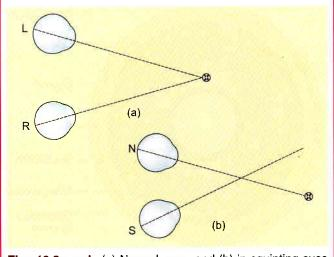

Figs 19.9a and: (a) Normal eyes, and (b) in squinting eyes



Opposite the entrance of the optic nerve (inferomedial to the posterior pole) there is a circular area known as the *optic disc*. It is 1.5 mm in diameter.

- 2 The retina diminishes in thickness from behind forwards and is divided into optic, ciliary and iridial parts. The *optic part of the retina* contains nervous tissue and is sensitive to light. It extends from the optic disc to the posterior end of the ciliary body. The anterior margin of the optic part of the retina forms a wavy line called the ora serrata (Fig. 19.1). Beyond the ora serrata, the retina is continued forwards as a thin, non-nervous insensitive layer that covers the ciliary body and iris, forming the *ciliary and iridial parts of the retina*. These parts are made up of two layers of epithelial cells (Fig. 19.7).
- 3 The depressed area of the optic disc is called the *physiological cup* (Fig. 19.3). It contains no rods or cones and is therefore insensitive to light, i.e. it is the *physiological blind spot*. At the posterior pole of the eye 3 mm lateral to the optic disc, there is another depression of similar size, called the *macula lutea*. It is avascular and yellow in colour. The centre of the macula is further depressed to form the *fovea centralis*. This is the thinnest part of the retina. It contains cones only, and is the site of maximum acuity of vision (Fig. 19.3).
- 4 The rods and cones are the light receptors of the eye. The *rods* contain a pigment called *visual purple*. They can respond to dim light (*scotopic vision*). The periphery of the retina contains only rods, but the fovea has none at all. The *cones* respond only to bright light (*photopic vision*) and are sensitive to colour. The fovea centralis has only cones. Their number diminishes towards the periphery of the retina.
- 5 The retina is composed of ten layers (Fig. 19.17):
  - a. The outer pigmented layer.
  - b. Layer of rods and cones.
  - c. External limiting membrane.
  - d. Outer nuclear layer.
  - e. Outer plexiform layer.
  - f. Inner nuclear layer (bipolar cells)
  - g. Inner plexiform layer.
  - h. Ganglion cell layer.
  - i. Nerve fibre layer.
  - j. The internal limiting membrane.
- 6 The retina is supplied by the *central artery*. This is an end artery. In the optic disc, it divides into an upper and a lower branch, each giving off nasal and temporal branches. The artery supplies the deeper layers of the retina up to the bipolar cells. The rods and cones are supplied by diffusion from the capillaries of the choroid. The retinal veins run with the arteries (*see* Figs 13.10, 13.11 and 19.10).

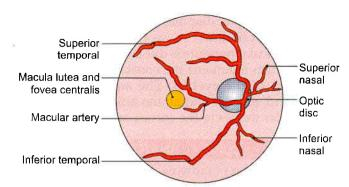

Fig. 19.10: Distribution of central artery of the retina

#### CLINICAL ANATOMY

Retinal detachment occurs between outer single pigmented layer and inner nine nervous layers. Actually, it is an inter-retinal detachment. Silicone sponge is put over the detached retina, which is kept in position by a "band" (Figs 19.11a and b).



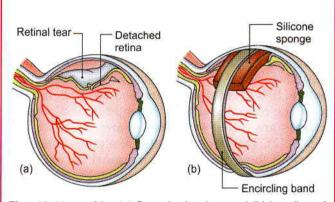

Figs 19.11a and b: (a) Detached retina, and (b) banding of the retina

# AQUEOUS HUMOUR

This is a clear fluid which fills the space between the cornea in front and the lens behind the anterior segment. This space is divided by the iris into anterior and posterior chambers which freely communicate with each other through the pupil.

The aqueous humour is secreted into the posterior chamber from the capillaries in the ciliary processes. It passes into the anterior chamber through the pupil. From the anterior chamber, it is drained into the anterior ciliary veins through the spaces of the iridocorneal angle or angle of anterior chamber (located between the fibres of the ligamentum pectinatum) and the canal of Schlemm (Fig. 19.5).

Interference with the drainage of the aqueous humour into the canal of Schlemm results in an increase of intraocular pressure (glaucoma). This produces



cupping of the optic disc and pressure atrophy of the retina causing blindness.

The intraocular pressure is due chiefly to the aqueous humour which maintains the constancy of the optical dimensions of the eyeball. The aqueous is rich in ascorbic acid, glucose and amino acids, and nourishes the avascular tissues of the cornea and lens.

#### **CLINICAL ANATOMY**

Over production of aqueous humour or lack of its drainage or combination of both raise the intraocular pressure. The condition is called glaucoma. It must be treated urgently.

# LENS

#### DISSECTION

Give an incision in the anterior surface of lens and with a little pressure of fingers and thumb press the body of lens outside from the capsule.

#### **Features**

The lens is a transparent biconvex structure which is placed between the anterior and posterior segments of the eye. It is circular in outline and has a diameter of 1 cm. The central points of the anterior and posterior surfaces are called the anterior and posterior poles (Fig. 19.12). The line connecting the poles constitutes the axis of the lens, while the marginal circumference is termed the equator. The chief advantage of the lens is that it can vary its dioptric power. It contributes about 15 dioptres to the total of 58 dioptric power of the eye.

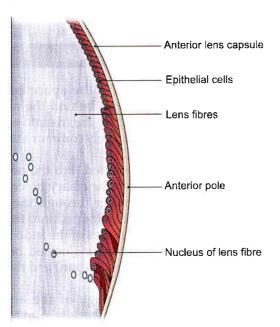

Fig. 19.12: The lens

A dioptre is the inverse of the focal length in meters. A lens having a focal length of half meter has a power of two dioptres.

The posterior surface of the lens is more convex than the anterior. The anterior surface is kept flattened by the tension of the suspensory ligament. When the ligament is relaxed by contraction of the ciliary muscle, the anterior surface becomes more convex due to elasticity of the lens substance.

The lens is enclosed in a transparent, structureless elastic *capsule* which is thickest anteriorly near the circumference. Deep to capsule, the anterior surface of the lens is covered by a *capsular epithelium*. At the centre of the anterior surface, the epithelium is made up of a single layer of cubical cells, but at the periphery, the cells elongate to produce the *fibres* of the lens. The fibres are concentrically arranged to form the lens substance. The centre (nucleus) of the lens is firm (and consists of the oldest fibres), whereas the periphery (cortex) is soft and is made up of more recently formed fibres (Fig. 19.12).

The suspensory ligament of the lens (or the zonule of Zinn) retains the lens in position and its tension keeps the anterior surface of the lens flattened. The ligament is made up of a series of fibres which are attached peripherally to the ciliary processes, to the furrows between the ciliary processes, and to the ora serrata. Centrally, the fibres are attached to the lens, mostly in front, and a few behind the equator (Fig. 19.5).

#### CLINICAL ANATOMY

- Lens becomes opaque with increasing age (cataract). Since the opacities cause difficulty in vision, lens has to be replaced.
- The central artery of retina is an end-artery.
   Blockage of the artery leads to sudden blindness.
- Left third nerve paralysis causes partial ptosis and dilated pupil. The cornea is turned downwards and outwards (Fig. 19.13).
- Horner's syndrome results in partial ptosis and meiosis (Fig. 19.14).
- It brainstem death, both the pupils are dilated and fixed (Fig. 19.15).
- Eye sees everyone. One can see the interior of the eye by ophthalmoscope. Through the ophthalmoscope, one can see the small vessels in the retina and judge the changes in diabetes and hypertension (Figs 19.16a and b). In addition, one can also examine the optic disc for evidence of papilloedema, caused by raised intracranial pressure.

# VITREOUS BODY

It is a colourless, jelly-like transparent mass which fills the posterior segment (posterior 4/5th) of the eyeball.





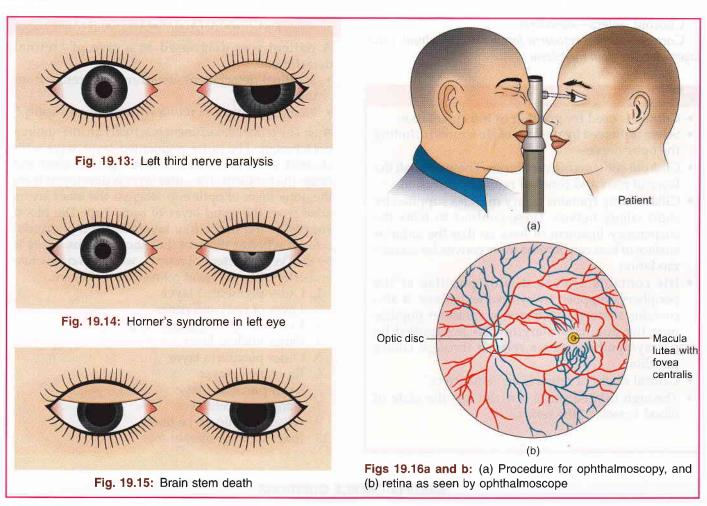

It is enclosed in a delicate homogeneous *hyaloid membrane*. Behind it is attached to the optic disc, and in front to the ora serrata; in between it is free and lies in contact with the retina. The anterior surface of the vitreous body is indented by the lens and ciliary processes (Fig. 19.1).

## **DEVELOPMENT**

Optic vesicle forms optic cup. It is an outpouching from the *forebrain* vesicle.

Lens from *lens placode* (ectodermal)

Retina—pigment layer from the *outer layer of optic cup*; nervous layers from the *inner layer of optic cup*.

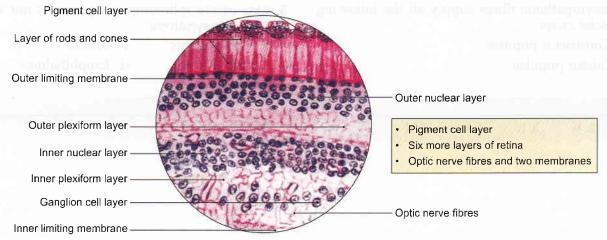

Fig. 19.17: Histological layers of the retina

0

Choroid, sclera—mesoderm

Cornea—surface ectoderm forms the epithelium, other layers develop from mesoderm.

# FACTS TO REMEMBER

- Cornea is used for grafting or transplantation
- Sclera is pierced by number of structures including the optic nerve
- Choroid contains big capillaries. These nourish the layer of rods and cones of retina by diffusion.
- Ciliary body contains ciliary muscles supplied by short ciliary nerves. These contract to relax the suspensory ligament of lens, so that the anterior surface of lens can become more convex for accommodation.
- Iris contains a weak dilator pupillae at the periphery, supplied by sympathetic fibres. It also contains a strong constrictor or sphincter pupillae near the pupillary margin. This is supplied by parasympathetic fibres relayed through ciliary ganglion.
- Central artery of retina is an "end artery"
- Through dilated pupil one can see the state of blood vessels of the retina.

## CLINICOANATOMICAL PROBLEM

A patient was diagnosed as a case of "retinal detachment"

- Is retinal detachment, detachment of retina from the choroid?
- Name the layers of retina with its blood supply?

Ans: The retinal detachment is actually an inter-retinal detachment. The outer pigmented layer stays with choroid, while the inner nine layers get detached and cause the problem. The outer layer is developed from the outer layer of optic cup whereas the inner layers arise from the inner layer of optic cup. The blood supply of the outer five layers is from choroidal arteries whereas those of the inner nervous layers is by the "central artery of retina", which is an absolute end artery. The layers of retina (Fig. 19.17) are:

- 1. Outer pigmented layer
- 2. Layer of rods and cones
- External limiting membrane
- 4. Outer nuclear layer
- 5. Outer plexiform layer
- 6. Bipolar cell layer
- 7. Inner plexiform layer
- 8. Ganglionic cell layer
- 9. Layer of optic nerve fibres
- 10. Inner limiting membrane

#### **MULTIPLE CHOICE QUESTIONS**

- **1.** Which of the following muscles does not develop from mesoderm?
  - a. Muscles of heart
- b. Muscles of iris
- c. Deltoid
- d. Superior rectus
- 2. Which of the following nerves supplies the cornea?
  - a. Supraorbital
- b. Nasociliary
- c. Lacrimal
- d. Infraorbital
- **3.** Parasympathetic fibres supply all the following muscles *except*:
  - a. Constrictor pupillae
  - b. Dilator pupillae

- c. Radial fibres of ciliaris muscle
- d. Circular fibres of ciliaris muscle
- 4. Retina consists of following number of layers:
  - a. Eight layers
  - b. Ten layers
  - c. Nine layers
  - d. Eleven layers
- **5.** One of the following symptoms is not seen in Horner's syndrome:
  - a. Partial ptosis
- b. Miosis
- c. Anhydrosis
- d. Exophthalmos

## ANSWERS

1. b 2. b 3. b 4. b 5. d



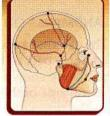

# Surface Marking and Radiological Anatomy

Prayer does not change God, it changes us

—B. Graham

#### INTRODUCTION

The bony and soft tissue landmarks on the head, face and neck help in surface marking of various structures. These landmarks are of immense value to the clinician for locating the part to be examined or to be operated.

# SURFACE LANDMARKS

#### LANDMARKS ON THE FACE

Some important named features to be identified on the living face have been described in Chapter 2. Other landmarks are as follows.

1 The *supraorbital margin* lies beneath the upper margin of the eyebrow. The *supraorbital notch* is palpable at

the junction of the medial one-third with the lateral two-thirds of the supraorbital margin (except in those cases in which the notch is converted into a foramen). A vertical line drawn from the supraorbital notch to the base of the mandible, passing midway between the lower two premolar teeth, crosses the infraorbital foramen 5 mm below the infraorbital margin, and the mental foramen midway between the upper and lower borders of the mandible (Fig. 20.1).

2 The *superciliary arch* is a curved bony ridge situated immediately above the medial part of each supraorbital margin. The *glabella* is the median elevation connecting the two superciliary arches and corresponds to the elevation between the two eyebrows.

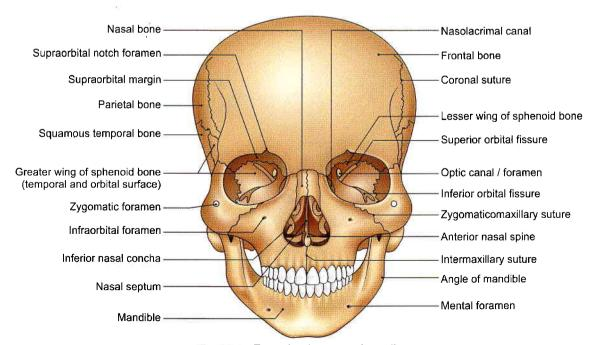

Fig. 20.1: Foramina in norma frontalis



3 The *nasion* is the point where the internasal and frontonasal sutures meet. It lies a little above the floor of the depression at the root of the nose, below the glabella (Fig. 20.1).

#### LANDMARKS ON THE LATERAL SIDE OF THE HEAD

The external ear or pinna is a prominent feature on the lateral aspect of the head. The named features on the pinna are shown in Fig. 20.2. Other landmarks on the lateral side of the head are as follows.

1 The *zygomatic bone* forms the prominence of the cheek at the inferolateral corner of the orbit. The *zygomatic arch* bridges the gap between the eye and the ear. It

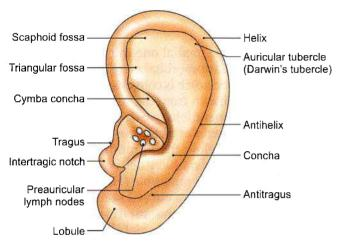

Fig. 20.2: Named features on the pinna

- is formed anteriorly by the temporal process of the zygomatic bone, and posteriorly by the zygomatic process (zygoma) of the temporal bone. The *preauricular point* lies on the posterior root of the zygoma immediately in front of the upper part of the tragus (Fig. 20.3).
- 2 The head of the mandible lies in front of the tragus. It is felt best during movements of the lower jaw. The *coronoid process* of the mandible can be felt below the lowest part of the zygomatic bone when the mouth is opened. The process can be traced downwards into the anterior border of the *ramus* of the mandible. The posterior border of the ramus, though masked by parotid gland, can be felt through the skin. The outer surface of the ramus is covered by the masseter which can be felt when the teeth are clenched. The lower border of the mandible can be traced posteriorly into the *angle* of the mandible (Fig. 20.3).
- 3 The *parietal eminence* is the most prominent part of the parietal bone, situated far above and a little behind the auricle.
- 4 The *mastoid process* is a large bony prominence situated behind the lower part of the auricle. The *supramastoid crest*, about 2.5 cm long, begins immediately above the external acoustic meatus and soon curves upwards and backwards. The crest is continuous anteriorly with the posterior root of the zygoma, and posterosuperiorly with the temporal line (Fig. 20.3).

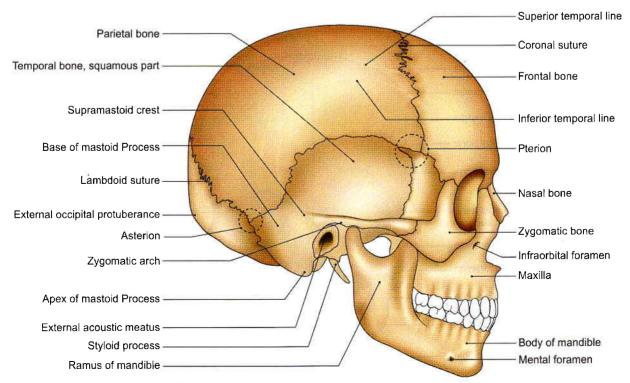

Fig. 20.3: Parts of mandible seen in norma lateralis

- 5 The temporal line forms the upper boundary of the temporal fossa which is filled up by the temporalis muscle. The upper margin of the contracting temporalis helps in defining this line which begins at the zygomatic process of the frontal bone, arches posterosuperiorly across the coronal suture, passes a little below the parietal eminence, and turns downwards to become continuous with the supramastoid crest. The area of the temporal fossa on the side of the head, above the zygomatic arch, is called the temple or temporal region.
- 6 The *pterion* is the area in the temporal fossa where four bones (frontal, parietal, temporal and sphenoid) adjoin each other across an H-shaped suture. The centre of the pterion is marked by a point 4 cm above the midpoint of the zygomatic arch, falling 3.5 cm behind the frontozygomatic suture. Deep to the pterion lie the anterior branch of the middle meningeal artery, the middle meningeal vein, and deeper still the stem of the lateral sulcus of the cerebral hemisphere (at the *Sylvian point*) dividing into three rami. The pterion is a common site for trephining (making a hole in the skull) during operation (Fig. 20.4). Surface marking of middle meningeal artery is given later.
- 7 The junction of the back of the head with the neck is indicated by the external occipital protuberance and the superior nuchal lines. The *external occipital*

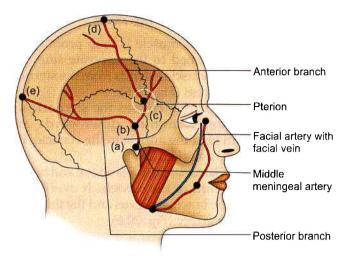

Fig. 20.4: Middle meningeal artery (a to e) and facial artery with facial vein

protuberance is a bony projection felt in the median plane on the back of the head at the upper end of the nuchal furrow. The *superior nuchal lines* are indistinct curved ridges which extend from the protuberance to the mastoid processes. The back of the head is called the *occiput*. The most prominent median point situated on the external occipital protuberance is known as the *inion*. However, the posterior most point on the occiput lies a little above the protuberance (Fig. 20.5).

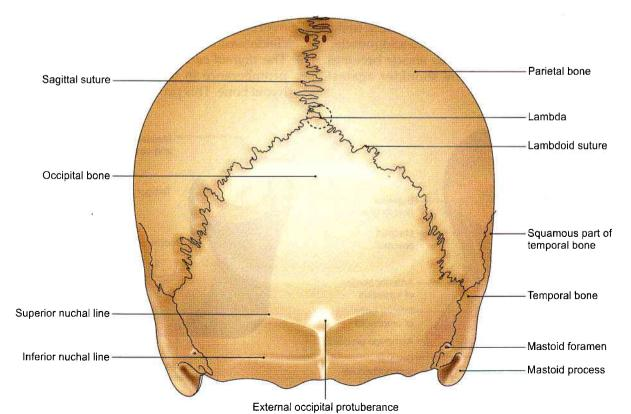

Fig. 20.5: Structures felt in norma occipitalis



#### LANDMARKS ON THE SIDE OF THE NECK

- 1 The *sternocleidomastoid* muscle is seen prominently when the face is turned to the opposite side. The ridge raised by the muscle extends from the sternum to the mastoid process (Fig. 20.6).
- 2 The *external jugular vein* crosses the sternocleidomastoid obliquely, running downwards and backwards from near the auricle to the clavicle. It is better seen in old age (Fig. 20.7).
- 3 The *greater supraclavicular fossa* lies above and behind the middle one-third of the clavicle. It overlies the cervical part of the brachial plexus and the third part of the subclavian artery (Fig. 20.6).
- 4 The *lesser supraclavicular fossa* is a small depression between the sternal and clavicular parts of the sternocleidomastoid. It overlies the internal jugular vein.
- 5 The *mastoid process* is a large bony projection behind the auricle (concha) (Fig. 20.6).
- 6 The transverse process of the atlas vertebra can be felt on deep pressure midway between the angle of the mandible and the mastoid process, immediately anteroinferior to the tip of the mastoid process. The fourth cervical transverse process is just palpable at the level of the upper border of the thyroid cartilage; and the sixth cervical transverse process at the level of the cricoid cartilage. The anterior tubercle of the transverse process of the sixth cervical vertebra is the largest of all such processes and is called the carotid tubercle (of Chassaignac). The common carotid artery can be best pressed against this tubercle, deep to the anterior border of the sternocleidomastoid muscle.
- 7 The anterior border of the trapezius muscle becomes prominent on elevation of the shoulder against resistance (Fig. 20.6).

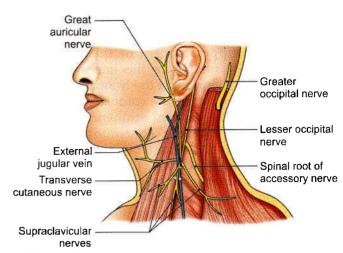

Fig. 20.7: External jugular vein and cutaneous nerves

# LANDMARKS ON THE ANTERIOR ASPECT OF THE NECK

- 1 The *mandible* forms the lower jaw. The lower border of its horseshoe-shaped body is known as the *base of the mandible* (Fig. 20.8). Anteriorly, this base forms the *chin*, and posteriorly it can be traced to the *angle of the mandible*. Numerous structures are attached to mandible.
- 2 The body of the U-shaped *hyoid bone* can be felt in the median plane just below and behind the chin, at the junction of the neck with the floor of the mouth. On each side, the body of hyoid bone is continuous posteriorly with the *greater cornua* which is overlapped in its posterior part by the sternocleidomastoid muscle (Fig. 20.9).
- 3 The *thyroid cartilage* of the larynx forms a sharp protuberance in the median plane just below the hyoid bone. This protuberance is called the *laryngeal*

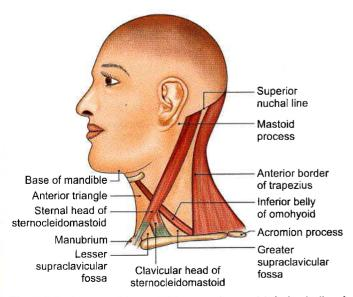

Fig. 20.6: Sternocleidomastoid, trapezius and inferior belly of omohyoid

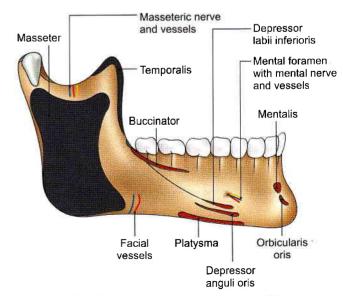

Fig. 20.8: Attachments on the mandible



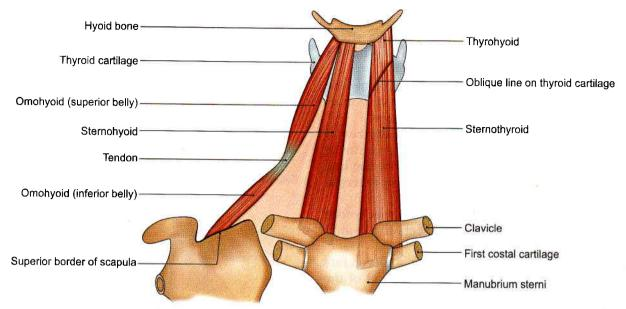

Fig. 20.9: Attachments on hyoid bone and thyroid cartilage

prominence or Adam's apple. It is more prominent in males than in females (Fig. 20.10).

- 4 The rounded arch of the *cricoid cartilage* lies below the thyroid cartilage at the upper end of the trachea (Fig. 20.10).
- 5 The trachea runs downwards and backwards from the cricoid cartilage. It is identified by its cartilaginous rings. However, it is partially masked by

the *isthmus of the thyroid gland* which lies against the second to fourth tracheal rings. The trachea is commonly palpated in the *suprasternal notch* which lies between the tendinous heads of origin of the right and left sternocleidomastoid muscles. In certain diseases, the trachea may shift to one side from the median plane. This indicates a shift in the mediastinum (Fig. 20.10).

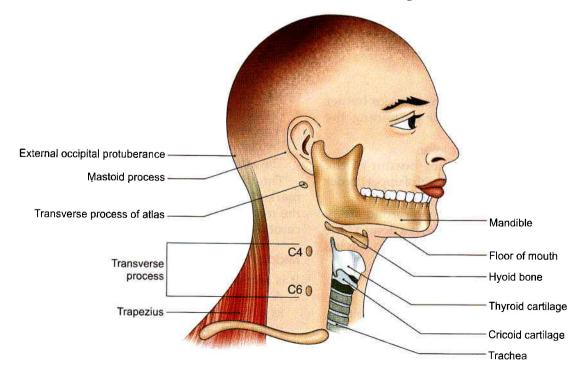

Fig. 20.10: Landmarks on anterior aspect of neck



#### OTHER IMPORTANT LANDMARKS

- 1 The *frontozygomatic suture* can be felt as a slight depression in the upper part of the lateral orbital margin.
- 2 The *marginal tubercle* lies a short distance below the frontozygomatic suture along the posterior border of the frontal process of the zygomatic bone.
- 3 The *Frankfurt's plane* is represented by a horizontal line joining the infraorbital margin to the centre of the external acoustic meatus. Posteriorly, the line passes through a point just below the external occipital protuberance (*see* Fig. 1.1).
- 4 The *jugal point* is the anterior end of the upper border of the zygomatic arch where it meets the frontal process of the zygomatic bone.
- 5 The *mandibular notch* is represented by a curved line concave upwards, extending from the head of the mandible to the anterior end of the zygomatic arch. The notch is 1–2 cm deep (Fig. 20.8).

# SURFACE MARKING OF VARIOUS STRUCTURES

# **ARTERIES**

# **Facial Artery**

It is marked on the face by joining these three points.

- A point on the base of the mandible at the anterior border of the masseter muscle.
- A second point 1.2 cm lateral to the angle of the mouth.
- A point at the medial angle of the eye.

The artery is tortuous in its course and is more so between the first two points (Fig. 20.4).

# **Common Carotid Artery**

It is marked by a broad line along the anterior border of the sternocleidomastoid muscle by joining the following two points.

- A point on the sternoclavicular joint.
- A second point on the anterior border of the sternocleidomastoid muscle at the level of upper border of the thyroid cartilage (Fig. 20. 11).

The thoracic part of the left common carotid artery is marked by a broad line extending from a point a little to the left of the centre of the manubrium to the left sternoclavicular joint.

# **Internal Carotid Artery**

It is marked by a broad line joining these two points.

- A point on the anterior border of the sternocleidomastoid muscle at the level of the upper border of the thyroid cartilage.
- A second point on the posterior border of the condyle of the mandible.

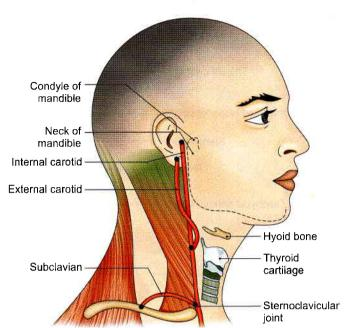

Fig. 20.11: Some arteries of head and neck

## **External Carotid Artery**

The artery is marked by joining these two points.

- A point on the anterior border of the sternocleidomastoid muscle at the level of the upper border of the thyroid cartilage.
- A second point on the posterior border of the neck of the mandible.

The artery is slightly convex forwards in its lower half and slightly concave forwards in its upper half (Fig. 20.11).

#### Subclavian Artery

It is marked by a broad curved line, convex upwards, by joining these two points.

- A point on the sternoclavicular joint.
- A second point at the middle of the lower border of the clavicle (Fig. 20.11).

The artery rises about 2 cm above the clavicle.

The thoracic part of the left subclavian artery is marked by a broad vertical line along the left border of the manubrium a little to the left of the left common carotid artery.

#### Middle Meningeal Artery

It is marked by joining these points.

- a. A point immediately above the middle of the zygoma. The artery enters the skull opposite this point (Fig. 20.4).
- b. A second point 2 cm above the first point. The artery divides deep to this point.
- c. A third point (centre of pterion) 3.5 cm behind and 1.5 cm above the frontozygomatic suture.



- d. A fourth point midway between the nasion and inion.
- e. A fifth point (lambda) 6 cm above the external occipital protuberance.

The line joining points (a) and (b) represents the stem of the middle meningeal artery inside the skull.

The line joining points (b), (c) and (d) represents the anterior (frontal) branch. It first runs upwards and forwards (b), (c) and then upwards and backwards, towards the point (d).

The line joining points (b) and (e) represents the posterior (parietal) branch. It runs backwards and upwards, towards the point (e) (Fig. 20.4).

#### **VEINS/SINUSES**

#### **Facial Vein**

It is represented by a line drawn just behind the facial artery (Fig. 20.4).

## **External Jugular Vein**

The vein is usually visible through the skin and can be made more prominent by blowing with the mouth and nostrils closed (Fig. 20.12).

It can be marked, if not visible, by joining these points.

- The first point a little below and behind the angle of the mandible.
- The second point on the clavicle just lateral to the posterior border of the sternocleidomastoid (Fig. 20.12).

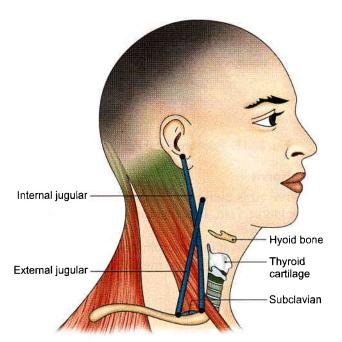

Fig. 20.12: Internal and external jugular veins

## Internal Jugular Vein

Internal jugular vein is marked by a broad line by joining these two points.

- The first point on the neck medial to the lobule of the ear.
- The second point at the medial end of the clavicle (Fig. 20.12).

The lower bulb of the vein lies beneath the lesser supraclavicular fossa between the sternal and clavicular heads of the sternocleidomastoid muscle.

#### Subclavian Vein

Subclavian vein is represented by a broad line along the clavicle extending from a little medial to its midpoint to the medial end of the bone.

## **Superior Sagittal Sinus**

Superior sagittal sinus is marked by two lines (diverging posteriorly) joining these two points.

- One point at the glabella.
- Two points at the inion, situated side by side, 1.2 cm apart (Fig. 20.13).

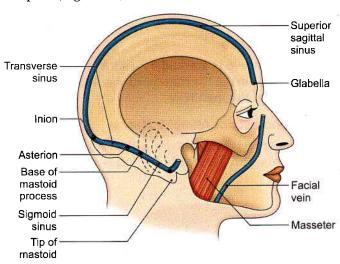

Fig. 20.13: Superior sagittal, transverse and sigmoid sinuses

#### **Transverse Sinus**

Transverse sinus is marked by two parallel lines, 1.2 cm apart extending between the following points.

- Two points at the inion, situated one above the other and 1.2 cm apart (Fig. 20.13).
- Two points at asterion 3.75 cm behind external auditory meatus and 1.25 cm above this point (Fig. 20.3).
- Two points at the base of the mastoid process, situated one in front of the other and 1.2 cm apart.

# Sigmoid Sinus

Sigmoid sinus is marked by two parallel lines situated 1.2 cm apart and extending between the following two points:



- Two points at the base of the mastoid process, situated one in front of the other and 1.2 cm apart (Fig. 20.13).
- Two similar points near the posterior border and 1.2 cm above the tip of mastoid process.

#### **NERVES**

# **Facial Nerve**

Facial nerve is marked by a short horizontal line joining the following two points.

- A point at the middle of the anterior border of the mastoid process. The stylomastoid foramen lies 2 cm deep to this point.
- A second point behind the neck of mandible. Here the nerve divides into its five branches to the facial muscles (*see* Figs 5.3 and 20.14).

# **Auriculotemporal Nerve**

Auriculotemporal nerve is marked by a line drawn first backwards from the posterior part of the mandibular notch (site of mandibular nerve) across the neck of the mandible, and then upwards across the preauricular point (Fig. 20.14).

# **Mandibular Nerve**

Mandibular nerve is marked by a short vertical line in the posterior part of the mandibular notch just in front of the head of the mandible.

# **Lingual and Inferior Alveolar Nerves**

Lingual nerve is marked by a curved line running downwards and forwards by joining these points (Fig. 20.14).

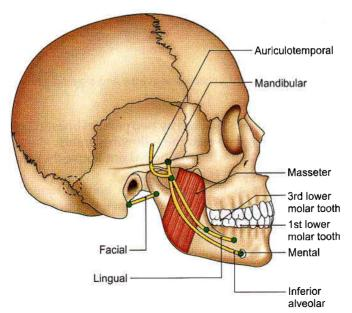

Fig. 20.14: Position of facial and some branches of mandibular nerves

- The first point on the posterior part of the mandibular notch, in line with the mandibular nerve.
- The second point a little below and behind the last lower molar tooth.
- The third point opposite the first lower molar tooth. The concavity in the course of the nerve is more marked between the 2nd and 3rd points and is directed upwards.

Inferior alveolar nerve lies a little below and parallel to the lingual nerve.

# Glossopharyngeal Nerve

Glossopharyngeal nerve is marked by joining the following points.

- The first point on the anteroinferior part of the tragus.
- The second point anterosuperior to the angle of the mandible.

From 2nd point, the nerve runs forwards for a short distance above the lower border of the mandible. The nerve describes a gentle curve in its course (Fig. 20.15).

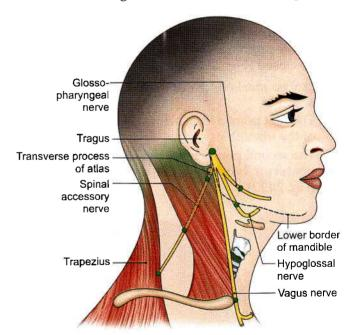

Fig. 20.15: Position of last four cranial nerves

#### **Vagus Nerve**

The nerve runs along the medial side of the internal jugular vagus vein. It is marked by joining these two points.

- The first point at the anteroinferior part of the tragus.
- The second point at the medial end of the clavicle (Fig. 20.15).

# Accessory Nerve (spinal part)

Accessory nerve (spinal part) is marked by joining the following four points.



- The first point at the anteroinferior part of the tragus (Fig. 20.15).
- The second point at the tip of the transverse process of the atlas.
- The third point at the middle of the posterior border of the sternocleidomastoid muscle.
- The fourth point on the anterior border of the trapezius 6 cm above the clavicle (Fig. 20.15).

# Hypoglossal Nerve

Hypoglossal nerve is marked by joining these points.

- The first point at the anteroinferior part of the tragus.
- The second point, posterosuperior to the tip of the greater cornua of the hyoid bone.
- The third point, midway between the angle of the mandible and the symphysis menti.

The nerve describes a gentle curve in its course (Fig. 20.15).

# **Phrenic Nerve**

Phrenic nerve is marked by a line joining the following points.

- A point on the side of the neck at the level of the upper border of the thyroid cartilage and 3.5 cm from the median plane.
- The second point at the medial end of the clavicle (Fig. 20.16).

#### Cervical Sympathetic Chain

Cervical sympathetic chain is marked by a line joining the following points.

- A point at the sternoclavicular joint.
- The second point at the posterior border of the condyle of the mandible.

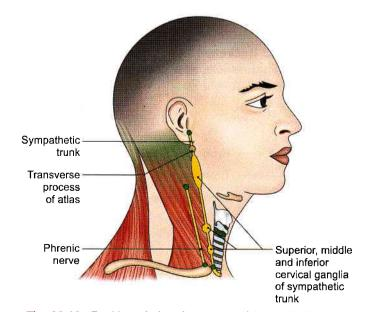

Fig. 20.16: Position of phrenic nerve and sympathetic trunk

The superior cervical ganglion extends from the transverse process of the atlas to the tip of the greater cornua of the hyoid bone. The middle cervical ganglion lies at the level of the cricoid cartilage, and the inferior cervical ganglion, at a point 3 cm above the sternoclavicular joint (Fig. 20.16).

# **Trigeminal Ganglion**

Trigeminal ganglion lies a little in front of the preauricular point at a depth of about 4.5 cm.

#### **GLANDS**

#### **Parotid Gland**

Parotid gland is marked by joining these four points with each other (Fig. 20.17).

- a. The first point at the upper border of the head of the mandible.
- b. The second point, just above the centre of the masseter muscle.
- c. The third point, posteroinferior to the angle of the mandible.
- d. The fourth point on the upper part of the anterior border of the mastoid process.

The anterior border of the gland is obtained by joining the points (a), (b), (c); the posterior border, by joining the points (c), (d); and the superior curved border with its concavity directed upwards and backwards, by joining the points (a), (d) across the lobule of the ear (Fig. 20.17).

#### **Parotid Duct**

To mark this duct first draw a line joining these two points.

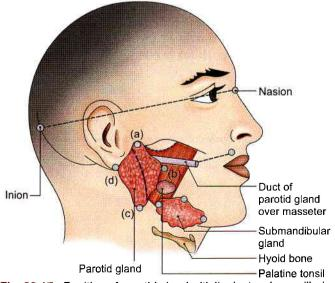

Fig. 20.17: Position of parotid gland with its duct, submandibular gland and palatine tonsil

à

- One point at the lower border of the tragus.
- A second point midway between the ala of the nose and the red margin of the upper lip.

The middle-third of this line represents the parotid duct (Fig. 20.17).

#### **Submandibular Gland**

The submandibular salivary gland is marked by an oval area over the posterior half of the base of the mandible, including the lower border of the ramus. The area extends 1.5 cm above the base of the mandible, and below to the greater cornua of the hyoid bone (Fig. 20.17).

# **Thyroid Gland**

The isthmus of thyroid gland is marked by two transverse parallel lines (each 1.2 cm long) on the trachea, the upper 1.2 cm and the lower 2.5 cm below the arch of the cricoid cartilage.

Each lobe extends up to the middle of the thyroid cartilage, below to the clavicle, and laterally to be overlapped by the anterior border of sternocleidomastoid muscle. The upper pole of the lobe is pointed, and the lower pole is broad and rounded (Fig. 20.18).

#### **Palatine Tonsil**

Palatine tonsil is marked by an oval (almond-shaped) area over the masseter just anterosuperior to the angle of the mandible (Fig. 20.17).

#### **PARANASAL SINUSES**

#### Frontal Sinus

Frontal sinus is marked by a triangular area formed by joining these three points.

- 1 The first point at the nasion.
- 2 The second point 2.5 cm above the nasion.
- 3 The third point at the junction of medial one-third and lateral two-thirds of the supraorbital margin, i.e. at the supraorbital notch.

## **Maxillary Sinus**

The roof of maxillary sinus is represented by the inferior orbital margin; the floor, by the alveolus of the maxilla; the base, by the lateral wall of the nose. The apex lies on the zygomatic process of the maxilla.

# RADIOLOGICAL ANATOMY

In routine clinical practice, the following X-ray pictures of the skull are commonly used.

- 1 Lateral view for general survey of the skull.
- 2 A special posteroanterior view (in Water's position) to study the paranasal sinuses.
- 3 Anteroposterior and oblique views for the study of cervical vertebrae.

## LATERAL VIEW OF SKULL (PLAIN SKIAGRAM)

The radiogram is studied systematically as described here.

#### **Cranial Vault**

- 1 Shape and size: It is important to be familiar with the normal shape and size of the skull so that abnormalities, like oxycephaly (a type of craniostenosis), hydrocephalus, microcephaly, etc. may be diagnosed.
- 2 Structure of cranial bones: The bones are unilamellar during the first three years of life. Two tables separated by diploe appear during the fourth year, and the differentiation reaches its maximum by about 35 years when diploic veins produce characteristic markings in radiograms. The sites of the external occipital protuberance and frontal bone are normally thicker than the rest of the skull. The squamous temporal and the upper part of the occipital bone are thin.

Generalized thickened bones are found in Paget's disease. Thalassaemia, a congenital haemolytic

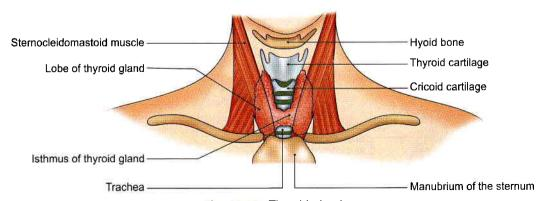

Fig. 20.18: Thyroid gland



anaemia, is associated with thickening and a characteristic sun-ray appearance of the skull bones. A localized hyperostosis may be seen over a meningioma. In multiple myeloma and secondary carcinomatous deposits, the skull presents large punched out areas. Fractures are more extensive in the inner table than in the outer table.

3 *Sutures:* The coronal and lambdoid sutures are usually visible clearly. The coronal suture runs downwards and forwards in front of the central sulcus of the brain. The lambdoid suture traverses the posteriormost part of the skull.

Obliteration of sutures begins first on the inner surface (between 30 and 40 years) and then on the outer surface (between 40 and 50 years). Usually the lower part of the coronal suture is obliterated first, followed by the posterior part of the sagittal suture. Premature closure of sutures occurs in craniostenosis, a hereditary disease. Sutures are opened up in children by an increase in intracranial pressure.

# 4 Vascular markings:

- a. Middle meningeal vessels: The anterior branch runs about 1 cm behind the coronal suture. The posterior branch runs backwards and upwards at a lower level across the upper part of the shadow of the auricle.
- b. The transverse sinus may be seen as a curved dark shadow, convex upwards, extending from the internal occipital protuberance to the petrous temporal.
- c. The diploic venous markings are seen as irregularly anastomosing, worm-like shadows produced by the frontal, anterior temporal, posterior temporal and occipital diploic veins. These markings become more prominent in raised intracranial pressure.
- 5 *Cerebral moulding*, indicating normal impressions of cerebral gyri, can be seen. In raised intracranial tension, the impressions become more pronounced and produce a characteristic *silver beaten* (or *copper beaten*) *appearance* of the skull.
- 6 Arachnoid granulations may indent the parasagittal area of the skull to such an extent as to simulate erosion by a meningioma.

# 7 Normal intracranial calcifications:

- a. Pineal concretions (brain sand) appear by the age of 17 years. The pineal body is located 2.5 cm above and 1.2 cm behind the external acoustic meatus. When visible it serves as an important radiological landmark.
- b. Other structures which may become calcified include the choroid plexuses, arachnoid granulations, falx cerebri, and other dural folds.

- 8 *The auricle:* The curved margin of the auricle is seen above the petrous temporal.
- **9** The *frontal sinus* produces a dark shadow in the anteroinferior part of the skull vault.

#### **Base of Skull**

- 1 The *floor of the anterior cranial fossa* slopes backwards and downwards. The shadows of the two sides are often seen situated one above the other. The surface is irregular due to gyral markings. It also forms the roof of the orbit (Fig. 20.19).
- 2 The *hypophyseal fossa* represents the middle cranial fossa in this view. It is overhung anteriorly by the anterior clinoid process (directed posteriorly), and posteriorly by the posterior clinoid process. It measures 8 mm vertically and 14 mm anteroposteriorly. The interclinoid distance is not more than 4 mm. The fossa is enlarged in cases of pituitary tumours, arising particularly from acidophil or chromophobe cells.
- 3 The *sphenoidal air sinus* lies anteroinferior to the hypophyseal fossa. The shadows of the orbit, the nasal cavities, and the ethmoidal and maxillary sinuses lie superimposed on one another, below the anterior cranial fossa.
- 4 The petrous part of the temporal bone produces a dense irregular shadow posteroinferior to the hypophyseal fossa. Within this shadow there are two dark areas representing the external acoustic meatuses of the two sides; each shadow lies immediately behind the head of the mandible of that side. Similar dark shadows of the internal acoustic meatuses may also be seen. The posterior part of the dense shadow merges with the mastoid air cells producing a honeycomb appearance.

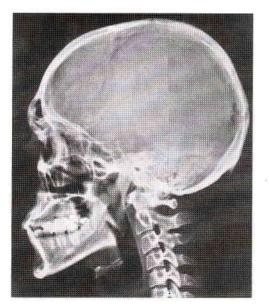

Fig. 20.19: Lateral view of the skull and cervical vertebrae



**5** In addition to the features mentioned above, the *mandible* lies anteriorly forming the lower part of the facial skeleton. The *upper cervical vertebrae* lie posteriorly and are seen as a pillar supporting the skull.

# SPECIAL PA VIEW OF SKULL FOR PARANASAL SINUSES

This picture is taken with the head extended in such a way that the chin rests against the film and the nose is raised from it (Water's position). This view shows the frontal and maxillary sinuses clearly (Fig. 20.20).

The frontal sinuses are seen immediately above the nose and medial parts of the orbits. The nasal cavities are flanked on each side by the orbits above, and the maxillary sinuses below. The normal sinuses are clear and radiolucent, i.e. they appear dark. If a sinus is infected, the shadow is either hazy or radiopaque.

#### **CERVICAL VERTEBRAE**

The cervical vertebrae can be visualised in anteroposterior view of the neck and in oblique view of the neck. In the anteroposterior view, the body of cervical vertebrae, intervertebral discs, pedicles and

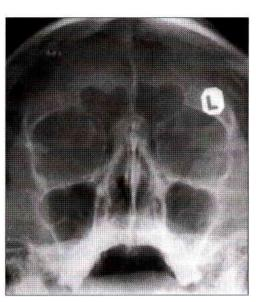

Fig. 20.20: X-ray of skull showing paranasal sinuses

spines are seen. In the oblique view, the adjacent inferior articular and superior articular processes and intervertebral foramen are visualised.



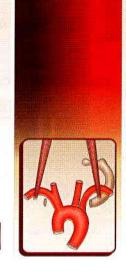

# Appendix 1

What mallers is not to add years to your life but life to your years

—Alexis Carrel

#### INTRODUCTION

The appendix contains upper cervical nerves, sympathetic trunk of the neck Table A1.1.

The four parasympathetic ganglia are shown in Flow charts A1.1 to A1.4.

Summary of the arteries are depicted in Tables A1.2 to A1.4.

The pharyngeal arches, pouches and clefts are shown in Tables A1.5 to A1.7. It also includes the clinical terms.

# **CERVICAL PLEXUS**

Ventral rami of C1, C2, C3, C4 form the cervical plexus. C1 runs along hypoglossal and supplies geniohyoid and thyrohyoid. It also gives superior limb of ansa cervicalis, which supplies superior belly of omohyoid and joins with inferior limb to form ansa. Inferior limb of ansa cervicalis is formed by ventral rami of C2, C3. Branches from ansa supply sternohyoid, sternothyroid, inferior belly of omohyoid. Cervical plexus also gives four cutaneous branches lesser occipital (C2), great auricular (C2, C3), supraclavicular (C3, C4) and transverse or anterior nerve of neck (C2, C3) (see Figs 3.6, 4.16 and 9.8).

# PHRENIC NERVE

Phrenic nerve arises primarily from ventral rami of C4 with small contributions from C3 and C5 nerve roots or through nerve to subclavius. It is the only motor supply to its own half of diaphragm and sensory to mediastinal pleura, peritoneum and fibrous pericardium. Inflammation of peritoneum under diaphragm causes referred pain in the area of supraclavicular nerves supply, especially tip of the shoulders as their root value is also ventral rami of C3 and C4 (see Fig. 9. 9).

# SYMPATHETIC TRUNK

Branches of cervical sympathetic ganglia of sympathetic trunk are given in Table A1.1.

# PARASYMPATHETIC GANGLIA

#### SUBMANDIBULAR GANGLION

#### Situation

The submandibular ganglion lies superficial to hyoglossus muscle in the submandibular region.

	Table A1.1: Branches of	cervical sympathetic ganglia	
	Superior cervical ganglion	Middle cervical ganglion	Inferior cervical ganglion
Arterial branches	<ul> <li>i. Along internal carotid artery as internal carotid nerve</li> </ul>	Along inferior thyroid artery	Along subclavian and vertebral arteries
	<li>ii. Along common carotid and external carotid arteries</li>		
Grey rami communicans	Along 1-4 cervical nerves	Along 5 and 6 cervical nerves	Along 7 and 8 cervical nerves
Along cranial nerves	Along cranial nerves IX, X, XI and XII		
Visceral branches	Pharynx, cardiac	Thyroid, cardiac	Cardiac
	5.		



Flow chart A1.1: Connections of submandibular ganglion



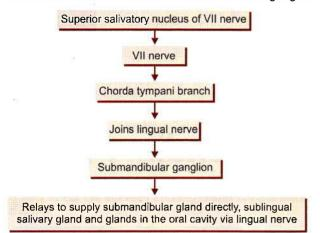

Flow chart A1.2: Connections of pterygopalatine ganglion



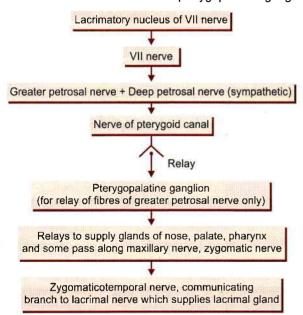

Flow chart A1.3: Connections of otic ganglion



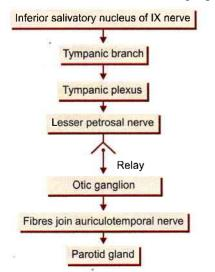

Flow chart A1.4: Connections of ciliary ganglion



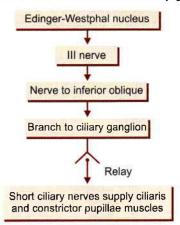

Functionally, submandibular ganglion is connected to facial nerve, while topographically it is connected to lingual branch of mandibular nerve (*see* Fig. 7.10).

#### **Roots**

The ganglion has sensory, sympathetic and secretomotor or parasympathetic roots.

- 1 Sensory root is from the lingual nerve. It is suspended by two roots of lingual nerve.
- 2 Sympathetic root is from the sympathetic plexus around the facial artery. This plexus contains postganglionic fibres from the superior cervical ganglion of sympathetic trunk. These fibres pass express through the ganglion and are vasomotor to the gland.
- 3 Secretomotor root is from superior salivatory nucleus through nervus intermedius via chorda tympani which is a branch of cranial nerve VII. Chorda tympani joins lingual nerve. The parasympathetic fibres get relayed in the submandibular ganglion (Flow chart A1.1).

#### **Branches**

The ganglion gives direct branches to the submandibular salivary gland.

Some postganglionic fibres reach the lingual nerve to be distributed to sublingual salivary gland and glands in the oral cavity.

#### PTERYGOPALATINE GANGLION

#### Situation

Pterygopalatine or sphenopalatine is the largest parasympathetic ganglion, suspended by two roots of maxillary nerve. Functionally, it is related to cranial nerve VII. It is called the ganglion of "hay fever."

#### **Roots**

The ganglion has sensory, sympathetic and secretomotor or parasympathetic roots (see Figs 15.16a and b).



- 1 Sensory root is from maxillary nerve. The ganglion is suspended by 2 roots of maxillary nerve.
- 2 Sympathetic root is from postganglionic plexus around internal carotid artery. The nerve is called deep petrosal. It unites with greater petrosal to form the nerve of pterygoid canal. The fibres of deep petrosal do not relay in the ganglion.
- 3 Secretomotor or parasympathetic root is from greater petrosal nerve which arises from geniculate ganglion of cranial nerve VII. These fibres relay in the ganglion (Flow chart A1.2).

#### **Branches**

The ganglion gives number of branches. These are:

- 1 For lacrimal gland: The postganglionic fibres pass through zygomatic branch of maxillary nerve. These fibres hitch hike through zygomaticotemporal nerve into the communicating branch between zygomaticotemporal and lacrimal nerve, then to the lacrimal nerve for supplying the lacrimal gland.
- 2 Nasopalatine nerve: This nerve runs on the nasal septum and ends in the anterior part of hard palate. It supplies secretomotor fibres to both nasal and palatal glands.
- 3 Nasal branches: These are medial, posterior, superior branches for the supply of glands and mucous membrane of nasal septum; the largest is named nasopalatine; and lateral posterior superior branches for the supply of glands and mucous membrane of lateral wall of nasal cavity.
- 4 Palatine branches: These are one greater palatine and 2–3 lesser palatine branches. These pass through the respective foramina to supply sensory and secretomotor fibres to mucous membrane and glands of soft palate and hard palate.
- 5 Orbital branches for the orbital periosteum.
- **6** *Pharyngeal branches* for the glands of pharynx.

## **OTIC GANGLION**

#### Situation

The otic ganglion lies deep to the trunk of mandibular nerve, between the nerve and the tensor veli palatini muscle in the infratemporal fossa, just distal to the foramen ovale. Topographically, it is connected to mandibular nerve, while functionally it is related to cranial nerve IX.

#### Roots

This ganglion has sensory, sympathetic, parasympathetic or secretomotor and motor roots (see Figs 6.15 and 6.16).

- 1 Sensory root is by the auriculotemporal nerve.
- 2 Sympathetic root is by the sympathetic plexus around middle meningeal artery.
- 3 Secretomotor root is by the lesser petrosal nerve from the tympanic plexus formed by tympanic branch of cranial nerve IX. Fibres of lesser petrosal nerve relay in the otic ganglion. Postganglionic fibres reach the parotid gland through auriculotemporal nerve (Flow chart A1.3).
- 4 Motor root is by a branch from nerve to medial pterygoid. This branch passes unrelayed through the ganglion and divides into two branches to supply tensor veli palatini and tensor tympani.

#### **Branches**

The postganglionic branches of the ganglion pass through auriculotemporal nerve to supply the parotid gland.

The motor branches supply the two muscles tensor veli palatini and tensor tympani.

#### **CILIARY GANGLION**

#### Situation

The ciliary ganglion is very small ganglion present in the orbit. Topographically, the ganglion is related to nasociliary nerve, branch of ophthalmic division of trigeminal nerve, but functionally it is related to oculomotor nerve. This ganglion gets parasympathetic fibres (Flow chart A1.1).

#### **Roots**

It has three roots, the sensory, sympathetic and parasympathetic. Only the parasympathetic root fibres relay to supply the intraocular muscles.

- 1 Sensory root is from the long ciliary nerve.
- 2 Sympathetic root is by the long ciliary nerve from plexus around ophthalmic artery.
- 3 Parasympathetic root is from a branch to inferior oblique muscle. These fibres arise from Edinger-Westphal nucleus, join oculomotor nerve and leave it via the nerve to inferior oblique, to be relayed in the ciliary ganglion (Flow chart A1.4).

#### **Branches**

The ganglion gives 10–12 short ciliary nerves containing postganglionic fibres for the supply of constrictor or sphincter pupillae for narrowing the size of pupil and ciliaris muscle for increasing the curvature of anterior surface of lens required during accommodation of the eye.



	 Table A1.2: Arteries of head and neck		
Artery	Beginning, course and termination	Area of distribution	
Common carotid	It is a branch of brachiocephalic trunk on right side and a direct branch of arch of aorta on the left side. The artery runs upwards along medial border of sternocleidomastoid muscle enclosed within the carotid sheath. The artery ends by dividing into internal carotid and external carotid at the upper border of thyroid cartilage (see Fig. 4.14)	This artery has only two terminal branches. These are internal carotid and external carotid. Their area of distribution is described below.	
Internal carotid	It is a terminal branch of common carotid artery. It first runs through the neck (cervical part), then passes through the petrous bone (petrous part), then courses through the sinus (cavernous part) and lastly lies in relation to the brain (cerebral part)	Cervical part of the artery does not give any branch. Petrous part gives branches for the middle ear; cavernous part supplies hypophysis cerebri. The cerebral part gives ophthalmic artery for orbit, anterior cerebral, middle cerebral, anterior choroidal and posterior communicating for the brain	
External carotid	It is the one of the terminal branches of common carotid artery and lies anterior to internal carotid artery. External carotid artery starts at the level of upper border of thyroid cartilage, runs upwards and laterally to terminate behind the neck of mandible by dividing into larger maxillary and smaller superficial temporal branches (see Fig. 4.13)	It supplies structures in the front of neck, i.e. thyroid gland, larynx, muscles of tongue, face, scalp, ear.	
Superior thyroid	It arises from anterior aspect of external carotid artery close to its origin. It runs downwards and forwards deep to the infrahyoid muscles to the upper pole of thyroid gland (see Fig. 8.5)	Superior laryngeal branch which pierces thyroid membrane to supply larynx. Sternocleidomastoid and cricothyroid branches are to the muscles. Terminal branches supply the thyroid gland.	
Lingual	It arises from anterior aspect of external carotid artery forms a typical loop which is crossed by XII nerve. Its 2nd part lies deep to the hyoglossus. The 3rd part runs along the anterior border of hyoglossus and 4th part runs forwards on the under surface of tongue (see Fig. 4.15)	As the name indicates, it is the chief artery of the muscular tongue. It supplies various muscles, papillae and taste buds of the tongue. It also gives branches to the tonsil.	
Facial	This tortuous artery from anterior side also arises a little higher than lingual artery. It runs in the neck as cervical part and in the face as facial artery (see Fig. 2.23)	Cervical part gives off ascending palatine, tonsillar, glandular branches for the submandibular and sublingual salivary glands. The facial part lies on the face giving branches to muscles of face and its skin.	
Occipital	It arises form the posterior aspect of external carotid artery and runs upwards along the lower border of posterior belly of digastric muscle. Then it runs deep to mastoid process and the muscles attached to it. The artery then crosses the apex of suboccipital triangle and then it pierces trapezius 2.5 cm from midline to supply the layers of scalp (see Fig. 4.14)	It gives two branches to sternocleidomastoid muscle, and branches to neighbouring muscles. It also gives a meningeal and mastoid branch.	
Posterior auricular	It arises from posterior aspect of external carotid artery, it runs along the upper border of posterior belly of digastric muscle to reach the back of auricle	It gives branches to scalp. Its stylomastoid branch enters the foramen of the same name to supply mastoid antrum, nerve air cells and the facial.	
Ascending pharyngeal	It arises from the medial side of external carotid artery, close to its origin. It runs upwards and between pharynx and tonsil on medial side and medial wall of middle ear on the lateral side (see Fig. 4.13)	It gives branches to tonsil, pharynx and a few meningeal branches.	
Superficial temporal	It is the smaller terminal branch of external carotid artery. It begins behind the neck of the mandible, runs upwards and crosses the preauricular point, where its pulsations can be felt. 5 cm above the preauricular point it ends by dividing into anterior and posterior branches (see Fig. 2.5)	Its two terminal branches supply layers of scalp and superficial temporal region. It also supplies parotid gland, facial muscles and temporalis muscle.	
Maxillary	It is the larger terminal branch of external carotid artery. It is given off behind the neck of the mandible. Its course is divided into 1st, 2nd and 3rd parts according to its relations with lateral pterygoid muscle. 1st part lies below the lateral pterygoid, 2nd part lies on the lower head of lateral pterygoid and 3rd part lies between the two heads	Branches of—1st part: Deep auricular, anterior tympanic, middle meningeal and inferior alveolar. 2nd part: Muscular branches to medial pterygoid, masseter, temporalis and lateral pterygoid. 3rd part: Posterior superior alveolar, infraorbital, greater palatine and sphenopalatine branches, pharyngeal and artery of pterygoid canal.	





	  Table A1.3: Branches of m	axillary artery
Branches	Foramina transmitting	Distribution
A. Of first part (see Fig. 6.6)		
Deep auricular	Foramen in the floor (cartilage or bone) of external acoustic meatus	Skin of external acoustic meatus, and outer surface of tympanic membrane
2. Anterior tympanic	Petrotympanic fissure	Inner surface of tympanic membrane
3. Middle meningeal	Foramen spinosum	Supplies more of bone and less of meninges; also V and VII nerves, middle ear and tensor tympani
4. Accessory meningeal	Foramen ovale	Main distribution is extracranial to pterygoids
5. Inferior alveolar	Mandibular foramen	Lower teeth and mylohyoid muscle
B. Of second part		
1. Masseteric	_	Masseter
2. Deep temporal (anterior)	_	Temporalis
3. Deep temporal (posterior)	<del></del>	Temporalis
Pterygoid	<del></del>	Lateral and medial pterygoids
5. Buccal	_	Skin of cheek
C. Of third part (see Fig. 6.7)		
1. Posterior superior alveolar	Alveolar canals in body of maxilla	Upper molar and premolar teeth and gums; maxillary sinus
2. Infraorbital	Inferior orbital fissure	Lower orbital muscles, lacrimal sac, maxillary sinus, upper incisor and canine teeth
3. Greater palatine	Greater palatine canal	Soft palate, tonsil, palatine glands and mucosa; upper gums
4. Pharyngeal	Pharyngeal (palatinovaginal) canal	Roof of nose and pharynx, auditory tube, sphenoidal sinus
5. Artery of pterygoid canal	Pterygoid canal	Auditory tube, upper pharynx, and middle ear
6. Sphenopalatine (terminal part)	Sphenopalatine foramen	Lateral and medial walls of nose and various air sinuses

# Table A1.4: Subclavian artery

#### Course

It is the chief artery of the upper limb. It also supplies part of neck and brain. On the right side, subclavian artery is a branch of the brachiocephalic trunk. On the left side, it is a direct branch of arch of aorta. The artery on either side ascends and enters the neck posterior to the sternoclavicular joint. The arteries of two sides have similar course.

The artery arches from the sternoclavicular joint to the outer border of the first rib where it continues as the axillary artery. It is divided into three parts by the crossing of scalenus anterior muscle (see Figs 8.18 and 8.19) Branches and area of distribution

Branches of 1st part:

- Vertebral artery is the largest branch. It supplies the brain. The artery passes through foramina transversaria of C6–C1 vertebrae, then it courses through suboccipital triangle to enter cranial cavity
- Internal thoracic artery runs downwards and medially to enter thorax by passing behind first costal cartilage. It runs vertically 2 cm, on lateral side of sternum till 6th intercostal space to divide into musculophrenic and superior epigastric branches
- Thyrocervical trunk is a short wide vessel which gives suprascapular, transverse cervical and important inferior thyroid branch. Inferior thyroid artery gives glandular branches to thyroid and parathyroid glands. In addition, this artery gives inferior laryngeal branch for the supply of mucous membrane of larynx
- Costocervical trunk arises from 2nd part of subclavian artery on right side and from 1st part on left side. It ends by dividing into superior intercostal and deep cervical branches.
- · 3rd part may give dorsal scapular branch.



Table A1.5:	Structures derived from skel	etal and muscular component of	pharyngeal arches
Pharyngeal arch	Nerve of the arch	Muscles derived	Skeletal and ligamentous structures derived
First (mandibular) arch (I)  Meckel's cartilages	Trigeminal and mandibular divisions of trigeminal (V cranial nerve)	Muscles of mastication (temporalis, masseter, medial and lateral pterygoids) Mylohyoid Anterior belly of digastric tensor tympani Tensor veli palatini	Mandible Malleus Incus  Anterior ligament of malleus Sphenomandibular ligament Spine of sphenoid Most of the mandible Genial tubercles
Second (hyoid) arch (II) Reichert's cartilage	Facial (VII cranial nerve)	Muscles of facial expression (buccinator, auricularis, frontalis, platysma, orbicularis oris, and orbicularis oculi) Posterior belly of digastric Stylohyoid, stapedius	Stapes Styloid process Lesser cornua of hyoid Upper part of body of hyoid Stylohyoid ligament
Third (III)	Glossopharyngeal (IX cranial nerve)	Stylopharyngeus	Greater cornua of hyoid Lower part of body of hyoid bone
Fourth (IV)	Superior laryngeal branch of vagus	Cricothyroid Levator veli palatini Striated muscles of oesophagus Constrictors of pharynx	Thyroid cartilage Corniculate cartilage Cuneiform cartilage
Sixth (VI)	Recurrent laryngeal branch of vagus (X cranial) nerve).	Intrinsic muscles of larynx	Cricoid cartilage Arytenoid cartilage

By intramembranous ossification of mesenchyme of I arch, maxilla, zygomatic, squamous part of temporal are developed.

Table A1.6: Derivatives of endodermal pouches			
Pharyngeal pouch	<i>Derivatives</i>		
Dorsal ends of I and II pouches form tubotympanic recess	Proximal part of tubotympanic recess gives rise to auditory tube.  Distal part gives rise to tympanic cavity and mastoid antrum.  Mastoid cells develop at about 2 years of age		
Ventral part of II pharyngeal pouch	Epithelium covering the palatine tonsil and tonsillar crypts. lymphoid tissue is mesodermal in origin		
III pharyngeal pouch	Thymus and inferior parathyroid gland or parathyroid III.  Thymic epithelial reticular cells and Hassall's corpuscles are endodermal.  Lymphocytes are derived from haemopoietic stem cells during 12th week		
IV pharyngeal pouch	Superior parathyroid or parathyroid IV		
V pharyngeal pouch (ultimobranchial body)	Parafollicular or 'C' cells of the thyroid gland		

# Table A1.7: Derivatives of ectodermal clefts

Epithelium of external auditory meatus. Dorsal part of I ectodermal cleft

Six auricular hillocks; three from I arch and three from II arch

Rest of ectodermal clefts Obliterated by the overgrowth of II pharyngeal arch. The closing membrane

of the first cleft is the tympanic membrane.

# **CLINICAL TERMS**

Anaesthetist's arteries: These are the arteries used by the anaesthetists who are sitting at the head end of the patient being operated:

- The superficial temporal artery as it crosses the root of zygoma in front of ear (see Fig. 5.3).
- Facial artery at the anteroinferior angle of masseter muscle (see Fig. 2.23).
- · Common carotid at the anterior border of sternocleidomastoid.

Hilton's method of draining parotid gland abscess: The incision given to drain parotid abscess



is the horizontal incision or by making many holes. This incision does not endanger the various branches of facial nerve, coursing through the gland (see Fig. 5.8).

*Frey's syndrome:* The sign of Frey's syndrome is the appearance of perspiration on the face while the patient eats food. In certain healing of wounds, the auriculotemporal nerve and great auricular nerves may join with each other. When the person eats food, instead of saliva, sweat appears on the face.

Waldeyer's ring: It is the ring of lymphoid tissue present at the oropharyngeal junction. Its components are lingual tonsils anteriorly, palatine tonsils laterally, tubal tonsils above and laterally and pharyngeal tonsils posteriorly (see Fig. 14.3).

Killian's dehiscence: It is a potential gap between upper thyropharyngeus and lower cricopharyngeus parts of inferior constrictor muscle. Thyropharyngeus is the propulsive part of the muscle, supplied by recurrent laryngeal nerve, while cricopharyngeus is the sphincteric part, supplied by external laryngeal nerve. If there is incoordination between these two parts, bolus of food is pushed backwards in region of Killian's dehiscence, producing pharyngeal pouch or diverticula (see Fig. 14.22).

Safety muscle of larynx: Posterior cricoarytenoid muscles are the only abductors of vocal cords. The paralysis of both these muscles causes unopposed adduction of vocal cords, with severe dyspnoea. So posterior cricoarytenoid is the life-saving muscle (see Fig. 16.10).

Singer's nodules: These are little swellings on the vocal cords at the junction of anterior one-third and posterior two-thirds of vocal cords. During phonation, the cords come close together, and there is slight friction as well. If friction is more and continuous, there is some inflammation with thickening of vocal cords, leading to Singer's or Teacher's nodules (see Fig. 16.8).

Tongue is pulled out during anaesthesia: Genioglossus muscles are responsible for protrusion of tongue. If these muscles are paralysed, the tongue falls back upon itself and blocks the airway. So tongue is pulled out during anaesthesia to keep there air passage clean (see Fig. 17.5).

Passavant's ridge: The horizontal fibres of right and left palatopharyngeus muscles form a Passavant's fold at the junction of nasopharynx and oropharynx. During swallowing, palatopharyngeus muscles form a ridge, which closes nasopharynx from oropharynx, so that bolus of food passes, through oropharynx only. In paralysis of these muscles, there is nasal regurgitation.

Ludwig's angina: When there is cellulitis of floor of the mouth, due to infected teeth, the condition is known as Ludwig's angina. The tongue is pushed upwards and mylohyoid is pushed downwards. This cellulitis may spread backwards to cause oedema of larynx and asphyxia.

Little's area of nose: This is the area in the anteroinferior part of nasal septum. Four arteries take part in Kiesselbach's plexus formed by:

Septal branch of superior labial from facial artery, terminal part of sphenopalatine artery:

- · Anterior ethmoidal artery,
- Greater palatine artery. Picking of the nose may give rise to nasal bleeding or epistaxis (see Fig. 15.5).

Syringing of ear causes decreased heart rate: The external auditory meatus is supplied by auricular branch of vagus. Vagus also supplies the heart with cardioinhibitory fibres. During syringing of the ear, vagus nerve is stimulated which causes bradycardia (see Fig. 18.7).

*Nerve of near vision:* Oculomotor nerve is the nerve of close vision. It supplies medial rectus, superior and inferior recti, The sphincter pupillae and ciliaris muscles are supplied by parasympathetic fibres via III nerve. It also supplies levator palpebrae superiors which opens the eye (*see* Fig. 24.17).

Injury to spine of sphenoid: Chorda tympani nerve is related on the medial side of spine of sphenoid, while auriculotemporal nerve is related on the lateral side. Chorda tympani gives secretomotor fibres to submandibular and sublingual salivary glands, whereas auriculotemporal gives secretomotor fibres to the parotid gland. So injury to spine of sphenoid may injure both these nerves affecting the secretion from all three salivary glands (see Fig. 6.10).

Extradural haemorrhage: There is collection of blood due to rupture of middle meningeal vessels in the space between skull and the endosteum. It may press upon the motor area of brain. Blood has to be drained out from the point called 'pterion' (see Fig. 1.10).

Loss of corneal blink reflex: In case of injury to ophthalmic nerve, there is loss of corneal blink reflex as the afferent part of reflex arc is damaged (see Fig. 24.37).

Loss of sneeze reflex: In injury to maxillary nerve, the sneeze reflex is lost, as afferent loop of the reflex arc formed by the maxillary nerve is damaged.

Loss of jaw jerk reflex: The afferent and efferent limbs of the reflex arc are by V nerve. Damage to mandibular nerve causes loss of jaw jerk reflex (see Fig. 24.38).



## **FURTHER READING**

- Anderson SD. The intratympanic muscles. In: Hinchcliffe R (ed). Scientific Foundations of Otolaryngology Heinemann, London, 1976; pp 257–80.
- Ashmare J. The mechanics of hearing. In Roberts D (ed). Signals and Perception: The Fundamentals of Human Sensation. Basingstoke and New York: Palgrave Macmillan, 2002; 3–16.
- Barker BCW, Davies PL. The applied anatomy of the pterygomandibular space. Br J Surg 1972; 10:43-55.
- Bennett AG, Rabbets RB. Clinical Visual Optics, 2nd edn London; Butterworth-Heinemann, 1989.
- Berkovitz BKB, Moxham BJ, H Flickey S. The anatomy of the larynx. In: Ferlito A (ed). Diseases of the Larynx, London: Chapman and Hall, 2000; 25–44.
- Berkovitz, BKB, Moxham, BJ. Colour Atlas of the Skull. London: Mosby-Wolfe, 1989.
- Broadbent CR, Maxwell WE, Ferrie R, Wilson DJ, Gawne-Cain M, Russell R. Ability of anaesthetists to identify a marked lumbar interspace. Anaesthesia, 2000; 55:1122–26.
- Cady B, Rossi RL (eds). Surgery of the Thyroid and Parathyroid Glands. Philadelphia, Saunders 1991.
- Cagan RN (ed). Neural Mechanisms in Taste Boca Raton, Fl: CRC Press 1989.
- Davis RA, Anson BJ, Budinger JM, Kurth LE. Surgical anatomy of the facial nerve and parotid gland based upon a study of 350 cervicofacial halves. Surg Gynecol Obstet, 1956; 102:385–412.
- Doig TN, McDonald SW, McGregor OA. Possible routes of spread of carcinoma of the maxillary sinus to the oral cavity. Clin Anat, 1998; 11:149–56.
- Ger R, Evans JT. Tracheostomy, an anatomio-clinical review. Clin Anat, 1993; 6:337–41.
- Grey P. The clinical significance of the communicating branches of the somatic sensory supply of the middle and external ear. J Laryngol Otol, 1995; 109:1141–45.
- Jones LT. The anatomy of the upper eyelid and its relation to ptosis surgery. Am J Ophthalmol, 1964; 57:943–59.
- Knop E, Knop N. A functional unit for ocular surface immune defence formed by the lacrimal gland, conjunctiva and lacrimal drainage system. Adv Exp Med Biol, 2002; 506B:635

  –44.
- Lahr, MM. The Evolution of Modern Human Diversity A Study of Cranial Variation, Cambridge: Cambridge University Press, 1996.
- Lang J. Clinical Anatomy of the Nose, Nasal Cavity and Paranasal Sinuses. Stuttgart Thieme 1989.
- MacLaughlin SM, Oldale KNM. Vertebral body diameters and sex prediction. Ann Hum Biol, 1992; 19:285–93.
- Mc Gowan DA, Baxter PN, James J. The Maxillary Sinus, Oxford Wright 1993.
- Munir Turk L, Hogg DA. Age changes in the human laryngeal cartilages. Clin Anat, 1993; 6:154-62.
- Myint K, Azian AL, Khairual FA. The clinical significance of the branching pattern of facial nerve in Malaysian Subjects.
   Med J Malaysia, 1992; 47:114–21.
- Pracy R. The infant larvnx. J Larvngol Otol, 1983; 97:933–47.
- Reidenbach MM. Normal topography of the conus elasticus. Anatomical basis for the spread of laryngeal cancer. Surg Radiol Anat, 1995; 17:107–11.
- Sade J (ed). Basic Aspects of the Eustachian Tube and Middle Ear Disease. Geneva: Kugler and Ghedini, 1989.
- Sato I, Shinada, K. Arborization of the inferior laryngeal nerve and internal nerve on the posterior surface of larynx. Clin Anat, 1995; 8:379–87.
- Turker KS. Reflex control of human jaw muscles. Crit Rev Oral Biol Med 2002; 13:85–104.
- Vidarsdottir US, O'Higgins P, Stringer C. A geometric morphometric study of regional differences in the ontogeny of the modern human facial skeleton. J Anat, 2002; 201:211–29.
- Wassle H, Boycott BB. Functional architecture of the mammalian retina. Physiol Rev, 1991; 71:447–80.
- Wilson-Pauwels I, Akesson EJ, Stewart PA. Cranial Nerves. Anatomy and Clinical Comments, Toronto, Decker, 1998.
- Wood Jones I. The nature of soft palate. J Anat,1940; 77:147.

# Section 2

Brain

21.	Introduction	319
22.	Meninges of the Brain and Cerebrospinal Fluid	327
23.	Spinal Cord	334
24.	Cranial Nerves	350
25.	Brain Stem	389
26.	Cerebellum	401
<b>2</b> 7.	Fourth Ventricle	409
28.	Cerebrum	413
29.	Third Ventricle, Lateral Ventricle and Limbic System	441
30.	Some Neural Pathways and Reticular Formation	450
31.	Blood Supply of Spinal Cord and Brain	455
32.	Investigations of a Neurological Case, Surface and Radiological Anatomy and Evolution of Head	467
	Appendix 2	472



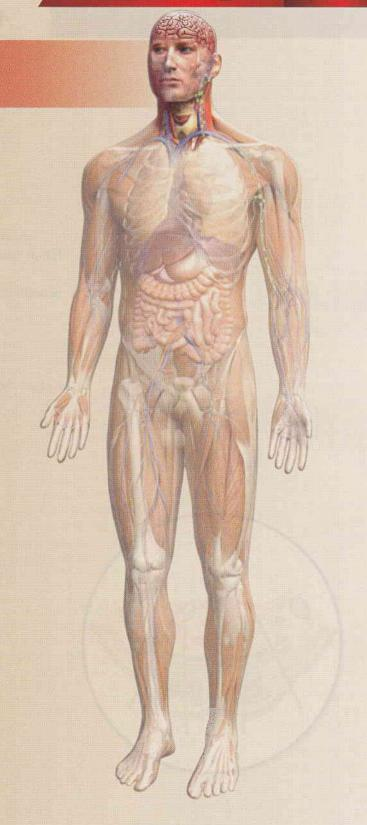

# Introduction

The capacity of the mind is as great as that of space
—Wei Lang

Nervous system is the chief controlling and coordinating system of the body.

It is responsible for judgement, intelligence and memory. Nervous system is highly evolved at the cost of regeneration.

It is the most complex system of the body.

It adjusts the body to the surroundings and regulates all bodily activities both voluntary and involuntary. The sensory part of the nervous system collects information from the surroundings and helps in gaining knowledge and experience, whereas the motor part is responsible for responses of the body.

Average weight of adult brain in air is 1500 grams. Since brain floats in cerebrospinal fluid, it only weighs 50 grams which is comfortable.

There are about 130 billion neurons in an adult brain (very rich).

# DIVISIONS OF NERVOUS SYSTEM

#### **ANATOMICAL**

It is divided into:

- 1 Central nervous system (CNS) which comprises brain and spinal cord. It is responsible for integrating, coordinating the sensory information and ordering appropriate motor actions. CNS is the seat of learning, memory, intelligence and emotions.
- 2 Peripheral nervous system (PNS) includes 12 pairs of cranial nerves and 31 pairs of spinal nerves. These provide afferent impulses to CNS and carries efferent impulses to muscles, glands and blood vessels (Flow chart 21.1).

#### **FUNCTIONAL**

Peripheral nervous system functionally has two components:

1 Afferent component provides sensory information to CNS.

- **2** Efferent component carries motor information to muscles, glands, blood vessels and heart via:
  - a. Somatic nervous system for the control of skeletal muscles.
  - b. Autonomic nervous system for control of heart, smooth muscle of the organs, glands and blood vessels. It is subdivided into sympathetic and parasympathetic parts.

# CELLULAR ARCHITECTURE

The nervous tissue is made up of:

- **1** Nerve cells or neurons (Fig. 21.1).
- 2 Neuroglial cells (neuroglia), forming the supporting (connective) tissue of the CNS. In peripheral nervous system, these are replaced by Schwann's cells. Both types of cells are supplied by abundant blood

# **NEURON**

vessels.

Each neuron is made up of the following.

- 1 *A cell body:* Collectively they form grey matter and the nuclei in the CNS, and ganglia in the peripheral nervous system.
- **2** *Cell processes of two varieties:* 
  - a. Dendrites (Greek *branch of a tree*) are many, short, richly branched and often varicose (Fig. 21.2a).
  - b. The axon is a single elongated process. Collectively the axons form tracts (white matter) in the CNS, and nerves in the peripheral nervous system. The branches of axons often arise at right angles and are called the collaterals.

Functionally, each neuron is specialized for sensitivity and conductivity. The impulses can flow in them with great rapidity, in some cases about 125 meters per second. A neuron shows *dynamic polarity* in its processes. The impulse flows towards the cell body in the dendrites, and away from the cell body in the axon (Fig. 21.2b).



Flow chart 21.1: Divisions of nervous system

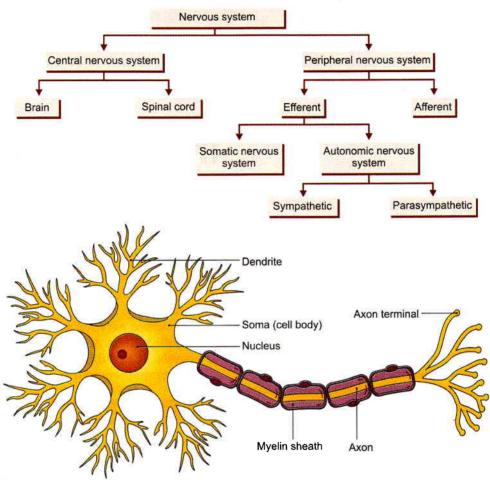

Fig. 21.1: Structure of a neuron

#### **Classification of Neurons**

# According to the Number of their Processes, into Four Types

- 1 Multipolar neurons. Most of the neurons in man are multipolar, e.g. all motor and internuncial neurons (Fig. 21.2a).
- 2 *Bipolar neurons* are confined to the first neuron of the retina, ganglia of eighth cranial nerve, and the olfactory mucosa (Fig. 21.2b).
- 3 Pseudounipolar neurons are actually unipolar to begin with but become bipolar functionally and are found in dorsal nerve root ganglia and sensory ganglia of the cranial nerves (Fig. 21.2c).
- 4 *Unipolar neurons* are present in the mesencephalic nucleus of trigeminal nerve and also occur during foetal life. These cells are more common in lower vertebrates.

# According to Length of Axon

1 Golgi Type I: These neurons have long axons and numerous short dendrites. These are seen in pyramidal cells of cerebral cortex (Fig. 21.2a),



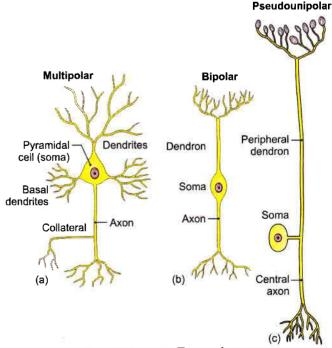

Figs 21.2a to c: Types of neuron



- Purkinje cells of cerebellum and anterior horn cells of spinal cord.
- **2** *Golgi Type II:* These are neurons with small axons, and establish synapses with neighbouring neurons. These are also seen in cerebral cortex and cerebellar cortex.
- **3** Amacrine neurons without axon, only with dendrite. They are seen in retina of eyeball.

Mature neuron is incapable of dividing. Recently some neurons in olfactory region and hippocampus have been seen to divide. Brain tumours arise chiefly from the neuroglial cells.

#### **Functional Classification**

Neurons are classified into sensory neurons, autonomic neurons, i.e. parasympathetic and sympathetic neurons motor neurons.

# Sensory neurons

These are of three types:

- 1 Primary or 1st order sensory neurons are present as spinal or sensory neurons in the dorsal root ganglion of spinal nerves.
- **2** Secondary or 2nd order sensory neurons are present in the grey matter of spinal cord and in brain stem.
- 3 Tertiary or 3rd order sensory neurons are seen in thalamus (see Fig. 23.14).

#### Motor neurons

These carry impulses from CNS to distal part of the body. These somatic motor are of two types:

- 1 Upper motor neurons are situated in motor area of brain. These synapse with cranial nerve nuclei and anterior horn of spinal cord.
- 2 Lower motor neurons are located in cranial nerve nuclei and anterior horn of spinal cord. Nerves emerging from these nuclei supply the various skeletal muscles (*see* Fig. 23.11).

# Parasympathetic neurons (autonomic)

- 1 Preganglionic neurons are located in cranial nerves III, VII, IX and X and also in sacral 2–4 segments of the spinal cord.
- **2** Postganglionic neurons are located close to the wall or within the wall of the viscera.
- **3** The parasympathetic outflow is called "craniosacral outflow".

# Sympathetic neurons (autonomic)

- 1 Preganglionic neurons are located in the lateral horn of thoracic one to lumbar two segments of the spinal cord.
- **2** Postganglionic neurons are situated in the ganglia of the sympathetic trunk away from the viscera.
- 3 The sympathetic outflow is called "thoracolumbar outflow."

# According to Shape

Stellate Basket Fusiform Pyramidal

# According to Size

Macroneuron: More than 7  $\mu m$  size Microneuron: Less than 7  $\mu m$  size.

#### **SYNAPSE**

The neurons are connected to one another by their processes, forming long chains along which the impulses are conducted. The site of contact (contiguity without continuity) between the nerve cells in known as 'synapse' (Greek together) (Fig. 21.3). One cell may establish such contacts through its dendrites with as many as 1000 axonal terminals. However, it must be remembered that each neuron is an independent unit and the contact between neurons is by contiguity and not by continuity ('neuron theory' of Waldeyer, 1891). The impulse is transmitted across a synapse through biochemical neurotransmitters (acetylcholine).

#### **NEUROGLIAL CELLS**

Various types of neuroglial (Greek *nerve glue*) cells are as follows:

- 1 Astrocytes are concerned with nutrition of the nervous tissue are star shaped cells. These form *blood brain barrier*. These are of two types, protoplasmic and fibrous. Astrocytes are absent in pineal gland and posterior pituitary (Fig. 21.4).
- **2** Oligodendrocytes (Greek *few processes*) are counterparts of the Schwann cells. Schwann cells myelinate the peripheral nerves. Oligodendrocytes myelinate the tracts.

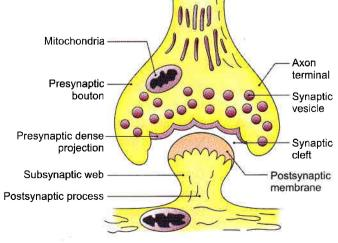

Fig. 21.3: Typical synapse seen with electron microscope





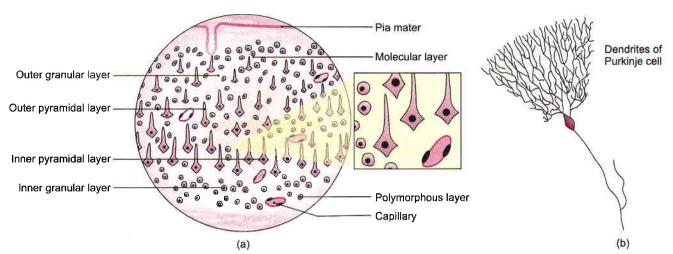

Figs 21.4a and b: Types of neurons: (a) Cerebral cortex with inset, and (b) Purkinje cell

- 3 Microglia (Greek *small glue*) behave like macrophages of the CNS. They develop from mesoderm.
- 4 Ependymal cells are columnar cells lining the cavities of the CNS (Fig. 21.5).

  Various features of these cells are shown in Table 21.1.

  Proliferation of glial cells is called the 'gliosis'. A CNS lesion heals by gliosis. A spontaneous gliosis is an indication of a degenerative change in the nervous tissue. Since the glial cells are capable of dividing, they

#### **REFLEX ARC**

A reflex arc is the functional unit of the nervous system. In its simplest form (monosynaptic reflex arc) it consists of:

- 1 A receptor, e.g. the skin/muscle.
- 2 The sensory neuron.

can form the CNS tumours.

- 3 The motor neuron.
- 4 The effector, e.g. the muscle.

In complex forms of the reflex arc, the internuncial neurons (interneurons) are interposed between the sensory and motor neurons. An involuntary motor response to a sensory stimulus is known as the *reflex* 

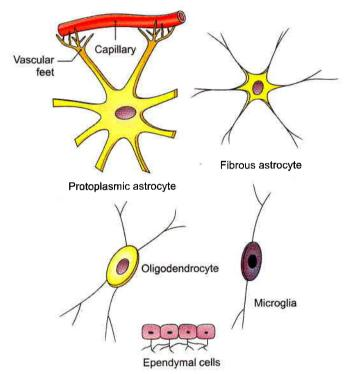

Fig. 21.5: Types of neuroglia

Table 21.1: Types of neuroglial cells					
	Protoplasmic astrocyte	Fibrous astrocyte	Oligodendrocyte	Microglia	
Cell size	Large	Large	Medium	Small, elongated	
Shape of nucleus	Oval, light stained	Oval, light stained	Small, spherical dark stained	Small, elongated dark stained	
Cytoplasmic processes	Many, short thick	Many long slender	Few short, beaded	Short, thin spine like	
Cytoplasm	Granular	Fibrillar	_	_	
Situation	Grey matter	White matter	White matter	Grey and white matters	
Function	Blood brain barrier (BBB)	BBB	Myelination	Phagocytosis	
Embryological origin	Neural crest	Neural crest	Neural crest	Mesoderm	



		 Table 21.2: Some common ref	flexes
Name of reflex	Way of eliciting	Result	Comment
Biceps jerk	Striking biceps brachii tendon	Flexion of the elbow joint	C5, C6 segments intact Tendon jerks may be exaggerated in upper motor neuron lesion or lost in lower motor neuron lesion
Triceps jerk	Striking triceps brachii tendon	Extension of the elbow joint	C7, C8, segments intact
Knee jerk (Fig. 21.6)	Striking the ligamentum patellae	Extension of the knee joint	L3, L4 segments of spinal cord intact
Ankle jerk	Striking tendocalcaneus	Plantar flexion of the ankle joint	S1, S2 segments intact
Abdominal reflex	Striking a quadrant of abdomen	Contraction of abdominal muscles	Positive reflex indicates normal pyramidal tract with T7-T12 nerves intact
Plantar reflex	Scratching the sole of foot from lateral side towards big toe	Plantar flexion of the great toe and other toes	A normal plantar response indicates intact pyramidal tract
Babinski's sign (Fig. 21.7)	Same as in plantar reflex	Dorsiflexion of the great toe and fanning of other toes	Babinski's sign indicates pyramidal tract injury, except in infants

action. Only cortical responses are voluntary in nature. All subcortical responses are involuntary and therefore are the reflex activities. Reflex action is chief function of spinal cord. Knee jerk and ankle jerk are monosynaptic reflex arcs (Fig. 21.5). Some common reflex arcs are shown in Table 21.2.

# PARTS OF THE NERVOUS SYSTEM

### **CENTRAL NERVOUS SYSTEM (CNS)**

- 1 *Brain:* Occupies cranial cavity.
- 2 Spinal cord: Occupies upper two-thirds of the vertebral canal.

### PERIPHERAL NERVOUS SYSTEM

- 1 Somatic (cerebrospinal) nervous system. It is made up of 12 pairs of cranial nerves and 31 pairs of spinal nerves. Its efferent fibres reach the effectors without interruption (Fig. 21.8a).
- 2 Autonomic (splanchnic) nervous system. It consists of sympathetic and parasympathetic systems. Its efferent fibres first relay in a ganglion, and then the postganglionic fibres pass to the effectors (Fig. 21.8b).

#### **Parts of Brain**

The main parts and their subdivisions are shown in Table 21.3 and Fig. 21.9.

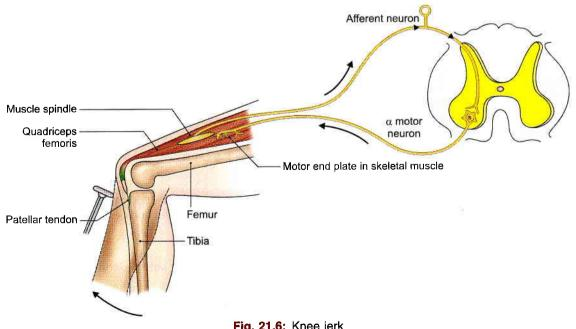

Fig. 21.6: Knee jerk





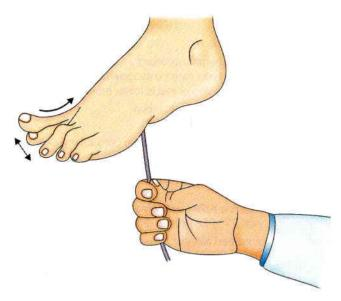

Flg. 21.7: Babinski's sign

The brain stem includes the midbrain, pons and medulla.

Hindbrain includes pons, medulla and cerebellum. The dilated part of the central canal of spinal cord within the conus medullaris is known as the terminal ventricle. Similarly, the cavity of septum pellucidum is sometimes called as the fifth ventricle.

#### **GROSS STUDY OF BRAIN**

Brain can be cut in the following planes:

Horizontal plane: When it is cut from side to side (Fig. 21.10a).

Coronal plane: When brain is cut through dorsal and ventral surfaces in the coronal plane (Fig. 21.10b).

*Sagittal plane:* When brain is cut in relation to longitudinal axis, i.e. from anterior to posterior aspect (Fig. 21.10c).

#### CLINICAL ANATOMY

- If a nerve (axons) is injured or cut, a series of degenerative and then regenerative changes follow. The degenerative changes occur in:
  - a. *Cell body:* It undergoes chromatolysis. Nissl granules disappear; cell becomes swollen and rounded; and the nucleus is pushed to the periphery.
  - b. The proximal part of the cut fibre: So long the mother cell is intact, it survives, and only a part near the cut end degenerates in a way similar to the distal part (Figs 21.11a to e).
  - c. The distal part of the cut fibre: It degenerates completely. Axis cylinder becomes fragmented; myelin sheath breaks up into fat droplets, and the nuclei of Schwann cells multiply and fill up the neurilemmal tube. During regeneration, the tip of the axon still connected with the cell body begins to grow through the neurilemmal tube. The rate of growth is about 1–2 mm per day in man. Myelin sheath is reformed. Restoration of function may be considerable but rarely complete. The role of neurilemmal tube as a guiding factor to the regenerating proximal axon is considered to be of paramount importance.
- Thus a nerve can regenerate because it has a neurilemmal sheath. A tract cannot regenerate because it has no such sheath. However, a tract after demyelination can remyelinate, as is seen in demyelinating diseases.
- Tumours of the nervous tissue arise mostly from the neuroglia, as developed neurons have lost the power of multiplication except in a few areas. Tumours from neuroglial cells are called gliomas. These are highly malignant and rapidly growing tumours.

	Table 21.3: Parts of brain	
Parts	Subdivisions	Cavity
Forebrain     (prosencephalon)	A Telencephalon (cerebrum), made up of two cerebral hemispheres and the median part in front of the interventricular foramen	Lateral ventricle
	<ul> <li>B. Diencephalon (thalamencephalon), hidden by the cerebrum, consists of:</li> <li>a. Thalamus</li> <li>b. Hypothalamus</li> <li>c. Metathalamus, including the medial and lateral geniculate bodies, and</li> <li>d. Epithalamus, including the pineal body, habenular trigone and posterior commissure</li> <li>e. Subthalamus</li> </ul>	Third ventricle
Midbrain (mesencephalon)	Crus cerebri, substantia nigra, tegmentum, and tectum, from before Cerebral aqueduct backwards	
3. Hindbrain (rhombencephalon)	A. Metencephalon, made up of pons and cerebellum     B. Myelencephalon or medulla oblongata	Fourth ventricle



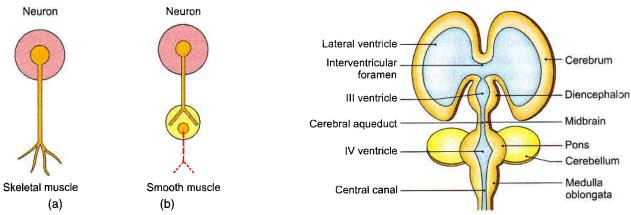

Figs 21.8a and b: Difference between: (a) Somatic, and (b) autonomic nervous systems

Fig. 21.9: Parts of developing brain



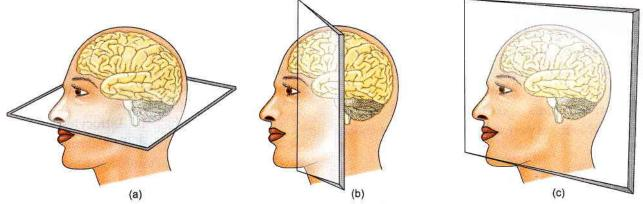

Figs 21.10a to c: Gross study of brain. (a) Horizontal, (b) coronal, and (c) sagittal planes



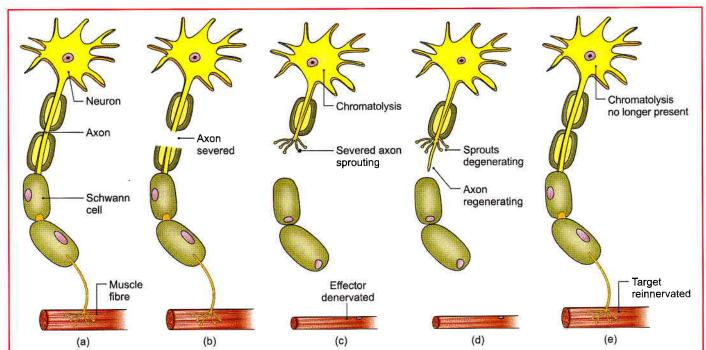

Figs 21.11a to e: (a) Normal motor neuron innervating a skeletal muscle fibre, (b) motor axon has been severed, and the cell body is undergoing chromatolysis, (c) this is associated with sprouting of axon terminal, (d) with regeneration of the axon. The excess sprouts degenerate, and (e) when the target cell is reinnervated, chromatolysis is no longer present



# FACTS TO REMEMBER

- Neurons in human brain are about 180-200 billion
- Mature neurons do not divide after birth except in olfactory region and in hippocampus.
- If neurons divide one will have fleating memory.
- Impulse travels from dendrite to cell body and then into axon
- Contact between neurons is by contiguity (like hand shake) and not by continuity
- Human has the largest cerebrum so far
- Ependymal cells are responsible for the formation of cerebrospinal fluid. Astrocytes form the bloodbrain barrier.

### CLINICOANATOMICAL PROBLEM

A man aged 60 and his son aged 12 had injuries to their arm region and wrist region respectively in an automobile accident.

- Who will have better return of functions?
- More effective regeneration will be in the father or son and why?

**Ans.** All repair occur faster in younger than older persons. So the son's injury will heal earlier.

More effective regeneration will be again in the son as the injury is in a distal area. In a distal area few structures are left to be supplied; so there are less chances of innervating the wrong structures during the reparative process.

#### MULTIPLE CHOICE QUESTIONS

- 1. Branched nerve fibre that convey impulses towards cell body of a neuron is called:
  - a. Axon
- b. Dendrites
- c. Axon collaterals
- d. Axon terminals
- **2.** Myelin sheath on peripheral nerves is contributed by:
  - a. Axon itself
  - b. Secretory vesicles
  - c. Schwann cells
  - d. Cell bodies of neuron
- 3. A neuron with many dendrites arising from cell body and carrying impulses away from the neuron via the axon is:
  - a. Multipolar
  - b. Bipolar
  - c. Unipolar and sensory
  - d. Multipolar and motor
- 4. The grey appearance of spinal grey matter is due to
  - a. Neuronal body
- b. Neuroglia
- c. Neurites
- d. Blood vessels
- **5.** Which type of cells helps regulate composition of CSF?
  - a. Astrocyte
  - b. Oligodendeocyte
  - c. Microglia
  - d. Ependymal cells

- 6. Cut neurons possess limited capabilities for regeneration. The type of neuroglial cells that aids regeneration by forming a regeneration tube to help establish firm connection is:
  - a. Schwann cells
- b. Astrocytes
- c. Microglial
- d. Ependymal
- 7. The cells that conduct message towards brain:
  - a. Motor neuron
  - b. Sensory neuron
  - c. Interneuron
  - d. Neuroglia
- 8. Myelin sheath is produced by:
  - a. Neuron
  - b. Axon
  - c. Dendrite
  - d. Schwann's cells/oligodendrocyte
- **9.** The three regions of brainstem:
  - a. Cerebrum, diencephalon, midbrain
  - b. Pons, cerebellum, midbrain
  - c. Diencephalon, midbrain cerebrum
  - d. Midbrain, pons, medulla oblongata
- 10. Three parts of hindbrain are:
  - a. Cerebrum, pons, cerebellum
  - b. Pons, medulla oblongata, cerebellum
  - c. Pons, midbrain, cerebellum
  - d. Thalamus, pons, cerebellum

#### **ANSWERS**

1.b 2.c 3.d 4.a 5.d 6.a 7.b 8.d 9.d 10.b



# **Meninges of the Brain and Cerebrospinal Fluid**

The human brain contains more than 128 billion neurons. The neurons are interconnected through an amazing network of 100000 miles of nerve fibres -Anthony Robbins

#### INTRODUCTION

The brain is a very important delicate organ. It is protected by the following coverings.

- 1 Bony covering of the cranium.
- 2 Three membranous coverings (meninges):
  - a. The outer dura mater (pachymeninx).
  - b. The middle arachnoid mater.
  - c. The inner pia mater. The arachnoid and pia are together known as the leptomeninges.
- 3 The cerebrospinal fluid fills the space between the arachnoid and the pia maters (subarachnoid space) and acts as a water cushion.

The brain almost floats in the cerebrospinal fluid without putting "its weight" on the neck. The outermost meninx, the dura mater not only separates the right and left cerebral hemisphere, but also partitions the cerebrum from cerebellum and hypophysis cerebri. In addition, it encloses various venous sinuses. The CSF forms watery cushions around the blood vessels to give them shock-free environment.

# THE MENINGES

### DISSECTION

Cut through the fused endosteum and dura mater on the ventral aspect of brain from the inferolateral borders extending along the superolateral margin. Pull upwards the endosteum along with the fold of dura mater present between the adjacent medial surfaces of cerebral hemispheres, extending from the frontal lobe till the occipital lobe. This is falx cerebri. Pull backwards a similar but much smaller fold between two adjacent lobes of cerebellum—the falx cerebelli.

Separating the cerebrum and the cerebellum is another fold of dura mater called the tentorium cerebelli. Pull it on a horizontal plane. Thus the fused endosteum and dura mater get separated from the underlying subarachnoid mater, pia mater and the brain.

Identify various venous sinuses between the endosteum and folds of dura mater. Underneath the dura mater and separated by a flimsy subdural space is the cobweb-like arachnoid mater. It is separated from the underlying pia mater by the subarachnoid space, containing cerebrospinal fluid and blood vessels of the brain. Cranial nerves also pass through this space. Near the superior sagittal sinus, arachnoid mater forms arachnoid villi. The subarachnoid space is dilated around the brainstem and at the base of the brain forming the subarachnoid cisterns.

Cerebrospinal fluid formed by choroid plexuses flows through the ventricles of the brain into the subarachnoid space to be absorbed via subarachnoid villi into the superior sagittal sinus.

#### **DURA MATER**

The cerebral dura (Latin hard mother) mater has been studied in detail with the head and neck in Chapter 12. However, it may be recapitulated that it is made up of two layers, an outer endosteal layer and an inner meningeal layer, enclosing the cranial venous sinuses between the two. The meningeal layer forms four folds which divide the cranial cavity into intercommunicating compartments for different parts of the brain (Figs 22.1a to c and Table 22.1).

#### ARACHNOID MATER

The arachnoid (Latin cobweb like) mater is a thin transparent membrane that loosely surrounds the brain without dipping into its sulci. Thus it bridges all irregularities of the brain. It enters following sulcus/ fissure:





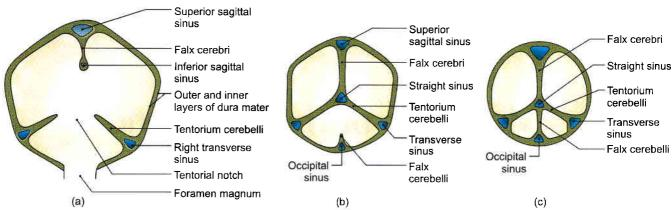

**Figs 22.1a to c:** Coronal sections through the posterior cranial fossa showing folds of dura mater and the venous sinuses enclosed in them: (a) Section through the tentorial notch (anterior part of the fossa), (b) section through the middle part of the fossa, and (c) section through the posterior-most part

	Table 22.1: The meningeal la	yer sends inwards following folds of dura	mater
Folds	Shape	Attachments	Venous sinuses enclosed
Falx cerebri (Fig. 22.2)	Sickle-shaped, separates the right from left cerebral hemisphere	Superior, convex margins are attached to sides of the groove lodging the superior sagittal sinus.	Superior sagittal sinus
		Inferior concave margin is free Anterior attachment is to crista galli, posterior to upper surface of tentorium cerebelli	Inferior sagittal sinus Straight sinus
Tentorium cerebelli (Fig. 22.3)	Tent-shaped, separates the cerebral hemispheres from hindbrain and lower part of midbrain Lifts off the weight of occipital lobes from the cerebellum	Has a free anterior margin. Its ends are attached to anterior clinoid processes. Rest is free and concave. Posterior margin is attached to the lips of groove containing transverse sinuses, superior petrosal sinuses and to posterior clinoid processes	Transverse sinuses, superior petrosal sinuses
Falx cerebelli	Small sickle-shaped fold partly separating two cerebellar hemispheres	Base is attached to posterior part of inferior surface of tentorium cerebelli Apex reaches till foramen magnum	Occipital sinus
Diaphragma sellae (Fig. 22.3)	Small horizontal fold	Anterior attachment is to tuberculum sellae Posterior attachment is to dorsum sellae; laterally continuous with dura mater of middle cranial fossa	Anterior and posterior intercavernous sinuses

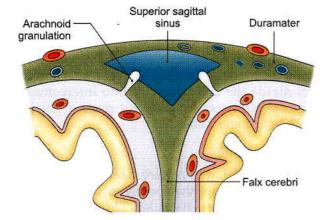

Fig. 22.2: Falx cerebri, arachnoid granulation and superior sagittal sinus

- 1 The stem of lateral sulcus where it is pushed by lesser wing of sphenoid.
- 2 The longitudinal cerebral fissure where it is carried in by falx cerebri.
- 3 It cannot be identified in the hypophyseal fossa.

#### Relations

It is separated from the dura by the subdural space, and from the pia by the subarachnoid space containing cerebrospinal fluid (CSF) and blood vessels.

# **Prolongations**

1 It provides sheaths for the cranial nerves as far as their exit from the skull.

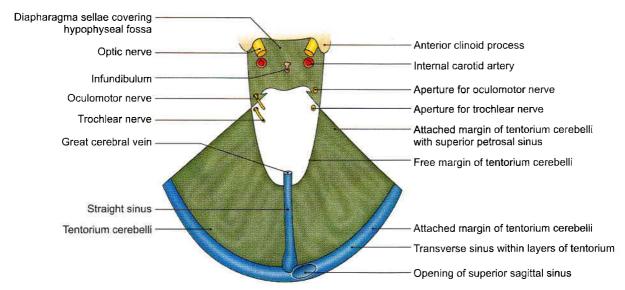

Fig. 22.3: Tentorium cerebelli and diaphragma sellae

2 Arachnoid villi are small, finger-like processes of arachnoid tissue, projecting into the cranial venous sinuses. They absorb CSF. With advancing age, the arachnoid villi enlarge in size to form pedunculated tufts, called arachnoid granulations. These granulations may produce depressions in bone (Fig. 22.2).

#### **PIA MATER**

The pia (Latin loving mother) mater is a thin vascular membrane which closely invests the brain, dipping into various sulci and other irregularities of its surface. It comprises epi-pia and pia-glia. On the cerebellum pia mater dips and forms folds in relation to larger fissures of cerebellum.

#### **Prolongations**

- 1 It provides sheaths for the cranial nerves merging with the epineurium around them.
- 2 It also provides perivascular sheaths for the minute vessels entering and leaving the brain substance.
- **3** Folds of pia mater enclosing tufts of capillaries form the *telachoroidea*. Such pia mater lined by secretory ependyma form the *choroid plexus*.

#### **EXTRADURAL (EPIDURAL) AND SUBDURAL SPACES**

The extradural or epidural space is a potential space between the inner aspect of skull bone and the endosteal layer of dura mater.

The subdural space is also a potential space between the dura and arachnoid maters. These become actual spaces in pathological conditions. The subdural space is traversed by cerebral veins on their path for draining into dural venous sinuses.

#### SUBARACHNOID SPACE

This is the space between the arachnoid and the pia maters. It is traversed by a network of arachnoid trabeculae which give it a sponge-like appearance.

It surrounds the brain and spinal cord, and ends below at the lower border of the second sacral vertebra.

The subarachnoid space contains CSF, and large vessels of the brain. Cranial nerves pass through the space.

Larger arteries lie in subarachnoid space. Smaller ones carry sheaths of pia. Subarachnoid space and perivascular spaces are separated by layer of pia matter. Space between the nervous tissue and fold of pia mater with arterioles is known as Virchow-Robin's perivascular space.

#### **Cisterns**

At the base of the brain and around the brainstem, the subarachnoid space forms intercommunicating pools, called *cisterns*. These reinforce the protective effect of CSF on the vital centres situated in the medulla. The subarachnoid cisterns are as follows.

- 1 Cerebellomedullary cistern or cisterna magna: It is the largest cistern lying in the angle between medulla oblongata, cerebellum and occipital bone. It is triangular in section. It bridges the interval between inferior surface of cerebellum and medulla oblongata (Fig. 22.4).
  - This cistern communicates with three openings in the roof of fourth ventricle and with the posterior part of subarachnoid space.

Section 2 Brain

2 Cisterna pontis: It is present on the ventral aspect of pons and contains basilar artery and its branches. It is continuous with interpeduncular cistern cranially,



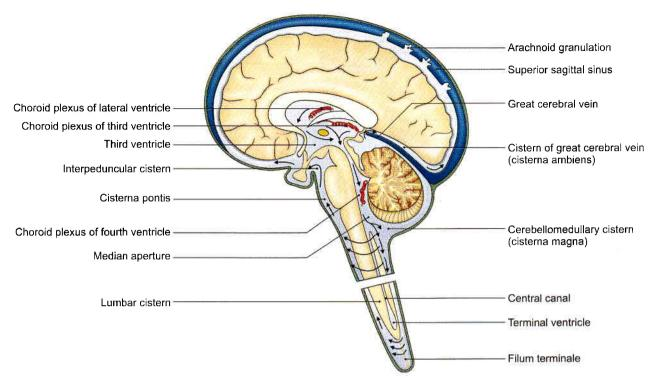

Fig. 22.4: Subarachnoid cisterns

with cerebellomedullary cistern behind and with spinal subarachnoid space caudally.

- 3 Interpeduncular cistern: This is a large cistern as the arachnoid mater passes across the two temporal lobes. It contains important circle of Willis. The cistern is continuous with the subarachnoid spaces around anterior, middle and posterior cerebral artery.
- 4 *Cistern of lateral sulcus:* It lies in front of each temporal pole and is formed due to bridging of arachnoid mater over the lateral sulcus. This cistern contains middle cerebral artery.
- 5 Cistern of great cerebral vein (cisterna ambiens): This cistern lies in the space between splenium of corpus callosum and superior surface of cerebellum. It contains pineal gland and great cerebral vein of Galen.
- 6 *Lumbar cistern:* This is a large subarachnoid space in the lumbar region of the vertebral column distal to the termination of the spinal cord. In the space between L3 and L4 which is part the lumbar cistern, lumbar puncture is done to obtain a sample of CSF.

The arterial pulsations within the cisterns help to force the CSF from the cisterns on to the superolateral surface of the hemispheres. The cisterns themselves form cushions around the medulla.

# **Communications**

The subarachnoid space communicates with the ventricular system of the brain at:

- 1 A median foramen of Magendie.
- 2 Two lateral foramina of Luschka, situated in the roof of the fourth ventricle. The CSF passes through these foramina from the fourth ventricle to the subarachnoid space.

#### **Prolongations**

- 1 The space is prolonged into the arachnoid sheaths around nerves where it communicates with the neural lymphatics, particularly around the first, second and eighth cranial nerves.
- 2 The space also extends into the pial sheaths around the vessels entering the brain substance (perivascular space). Thus CSF comes into direct contact with nerve cells.

#### CLINICAL ANATOMY

- CSF can be obtained by:
  - a. Lumbar puncture;
  - b. Cisternal puncture; or
  - c. Ventricular puncture.
  - Lumbar puncture is the easiest method and is commonly used (see Fig. 11.4)
  - It is done by passing a needle in the interspace between the third and fourth lumbar spines.
- Biochemical analysis of CSF is of diagnostic value in various diseases.
- Papilloedema: The subarachnoid space sends extensions along the optic nerves till the back of



eyeball. Increased CSF pressure compresses the wall of retinal vein leading to forward bulging of optic disc with oedema of the disc. Oedema of the optic disc is known as *papilloedema*. It can be viewed by an ophthalmoscope.

• Lumbar epidural: The epidural space is the space between vertebral canal and dura mater. The epidural space is deeper in the midline. The procedure is same as lumbar puncture, the needle should reach only in the epidural space and not deep to it in the dura mater. Epidural space is utilized for giving anaesthesia or analgesia (see Fig. 11.5).

 Inflammation of pia mater and arachnoid mater is known as meningitis. This is commonly tubercular or pyogenic. It is characterised by fever, marked headache, neck rigidity, and a changed biochemistry of CSF.

# **CEREBROSPINAL FLUID (CSF)**

The cerebrospinal fluid is a modified tissue fluid. It is contained in the ventricular system of the brain and in the subarachnoid space around the brain and spinal cord. CSF replaces lymph in the CNS (Fig. 22.5).

#### **FORMATION**

- 1 The bulk of the CSF is formed by the choroid plexuses of the lateral ventricles and lesser amounts by the choroid plexuses of the third and fourth ventricles.
- **2** Possibly, it is also formed by the capillaries on the surface of the brain and spinal cord.

The total quantity of CSF is about 150 ml. It is formed at the rate of about 200 ml per hour or 5000 ml per day. The normal pressure of CSF is 60 to 100 mm of water.

#### **CIRCULATION**

CSF passes from each lateral ventricle to the third ventricle through the interventricular foramen of Monro. From the third ventricle, it passes to the fourth ventricle through the cerebral aqueduct. From the fourth ventricle, the CSF passes to the subarachnoid spaces of the cerebrum and the vertebral canal through the median and lateral apertures of the fourth ventricle (Flow chart 22.1). Some of it passes down the central canal of spinal cord.

#### **ABSORPTION**

- 1 CSF is absorbed chiefly through the arachnoid villi and granulations, and is thus drained into the cranial venous sinuses.
- **2** It is also absorbed partly by the perineural lymphatics around the first, second and eighth cranial nerves.
- 3 It is also absorbed by veins related to spinal nerves.

### **FUNCTIONS OF CSF**

- 1 CSF decreases the sudden pressure or forces on delicate nervous tissue.
- **2** CSF nourishes nervous tissue. Only CSF comes in contact with neurons. Even blood cannot directly come in contact with neurons. It provides nourishment and returns products of metabolism to the venous sinuses.

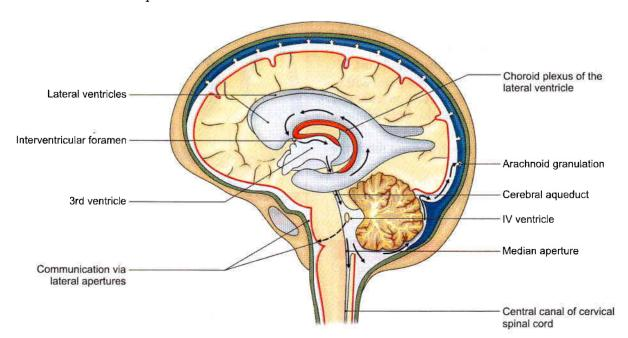

Fig. 22.5: Formation, circulation and absorption of CSF



#### Flow chart 22.1: Cerebrospinal fluid (CSF)



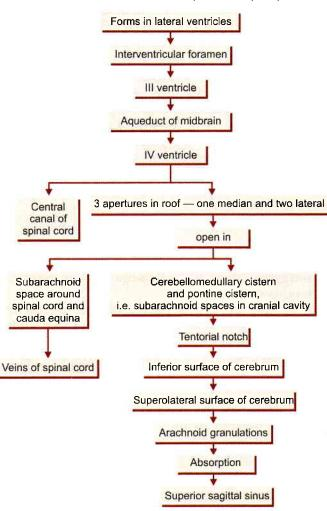

- 3 Neurons cannot live without glucose and oxygen for more than 3–5 minutes. These are constantly provided by CSF.
- 4 Pineal gland secretions reach pituitary gland via CSF.
- 5 A major function of CSF is to cushion the brain within its solid vault. The brain and CSF have approximately the same specific gravity, so that the brain simply floats in the fluid.
- **6** There is no CSF brain barrier, so drugs can reach the neurons through CSF
- 7 There is blood CSF barrier. There are no antibodies in CNS, making infections of brain very serious entity.

#### CLINICAL ANATOMY

 Drainage of CSF at regular intervals is of therapeutic value in meningitis. Certain intractable headaches of unknown aetiology are also known to have been cured by a mere lumbar puncture with drainage of CSF.

- Obstruction in the vertebral canal produces *Froin's* syndrome or loculation syndrome. This is characterized by yellowish discolouration of CSF (xanthochromia) below the level of obstruction, and its spontaneous coagulation after withdrawal due to a high protein content. Biochemical examination of such fluid reveals that the protein content is raised, but the cell content is normal. This is known as *albuminocytologic dissociation*.
- Hydrocephalus: It is the dilatation of the ventricular system and occurs due to obstruction of CSF circulation. It may be of the following types:
  - a. Communicating: If the obstruction is outside the ventricular system, usually in the subarachnoid space or arachnoid granulations, it is termed as communicating. This occurs due to fibrosis following meningitis. It is also called external hydrocephalus.

### Clinical features are:

- Head size is rather large.
- Tense anterior fontanelle
- Dilated veins over thin scalp.
- b. Non-communicating: If the obstruction is within the ventricular system. It is called non-communicating or internal hydrocephalus. This is usually caused by a tumour or inflammation (Figs 22.6a and b). A shunt procedure is employed to divert the CSF from the ventricular system into the peritoneal cavity.



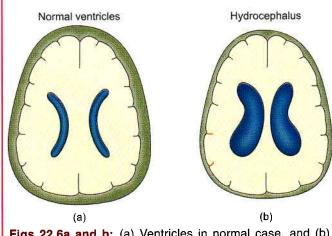

Figs 22.6a and b: (a) Ventricles in normal case, and (b) ventricles in hydrocephalus case

#### **Mnemonics**

# PAD

P - Pia mater

A - Arachnoid mater

D - Dura mater





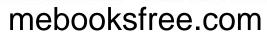

# FACTS TO REMEMBER

- Cisterns contain increased amount of CSF to protect the big veins, circle of Willis etc.
- CSF is present outside the brain in the subarachnoid space; within the brain in its ventricles.
   Thus the brain is floating in CSF and its weight is not felt by the person.
- Increased formation or decreased absorption or any obstruction in its flow leads to hydrocephalus.
- Cerebrospinal fluid is present in the central canal of spinal cord and in subarachnoid space around the spinal cord.

### CLINICOANATOMICAL PROBLEM

An infant of 3 months was brought to a neurologist for abnormal large size of her head with, differently looking eyes. On examination, she showed large and tense fontanelles

What is the condition called?

**Ans:** The condition is called hydrocephalus. It is due to blockage of flow of CSF. If excessive CSF collects within, ventricular system, it is called internal hydrocephalus.

If excessive fluid collects in the subarachnoid space, it is called external hydrocephalus.

The treatment is surgery.

## MULTIPLE CHOICE QUESTIONS

- **1.** Which sequence lists cranial meninges in order from superficial to deep?
  - a. Pia, arachnoid, dura maters
  - b. Dura, pia, arachnoid maters
  - c. Dura, arachnoid, pia maters
  - d. Arachnoid, dura, pia maters
- 2. In region where two layers of dura mater separate, the gap between them contains:
  - a. Dural venous sinus
  - b. Epidural veins
  - c. Subdural fluid
  - d. Subarachnoid fluid
- 3. Largest of cranial dural partition is:
  - a. Sella turcica
  - b. Falx cerebri
  - c. Tentorium cerebelli
  - d. Falx cerebelli
- **4.** Dura and arachnoid extend up to the lower border of which vertebra?
  - a. 2nd lumbar
- b. 3rd lumbar
- c. 2nd sacral
- d. 5th sacral
- 5. CSF perform which of following functions?
  - a. Provide buoyancy for brain
  - b. Cushion neural structure from sudden jerks

- c. Deliver nutrition and chemical messengers
- d. All of above
- **6.** Which structure produces CSF in each ventricle?
  - a. Choroid plexus
  - b. Arachnoid villus
  - c. Arachnoid granulation
  - d. Diaphragma sellae
- 7. From subarchnoid space, CSF flows into dural venous sinus through:
  - a. Lateral apertures
  - b. Median aperture
  - c. Arachnoid villi
  - d. Arachnoid trabeculae
- **8.** Blood brain barrier of CNS is missing or markedly reduced in which of following locations?
  - Spinal cord and cerebellum
  - b. Pituitary gland and thalamus
  - Choroid plexus, pons and medulla oblongata
  - d. Choroid plexus, hypothalamus and pineal gland
- **9.** Total volume of CSF is:
  - a. 50 ml
  - b. 100 ml
  - c. 150 ml
  - d. 275 ml

Δ	N	8	W	12	ĸ	
4		v			77	-

1. c 2. a 3. b 4. c 5. d 6. a 7. c 8. d 9. c



# **Spinal Cord**

Software can never replace grey ware
—Anonymous

#### INTRODUCTION

The spinal cord is the long cylindrical lower part of central nervous system. It occupies upper two-thirds of vertebral canal and is enclosed in the three meninges. It gives rise to 31 pairs of spinal nerves and retains the basic structural pattern.

#### DISSECTION

Study the spinal cord after it was removed from vertebral canal (see Chapter 11) and separated from the dura mater and arachnoid mater. Identify the dorsal root to the presence of dorsal root ganglion or spinal ganglion. Note the position of cervical enlargement in the upper part and lumbo-sacral enlargement in the lower part. See the numerous nerve roots surrounding the filum terminale forming the cauda equina (Figs 23.2 and 23.3).

Cut transverse sections of spinal cord at cervical, thoracic, lumbar, and sacral regions to note the shape and size of the horns in relation to white matter (Table 23.2).

#### **Features**

The spinal cord is 18 inches or 45 cm in an adult male and 42 cm in adult female. It is surrounded by the three meninges (Fig. 23.1).

It extends from upper border of atlas vertebra to the lower border of first lumbar vertebra in an adult. In children it extends up to L3 vertebra. Superiorly, it is continuous with the medulla oblongata, inferiorly it terminates as conus medullaris (Fig. 23.2).

As the spinal cord is much shorter than the length of the vertebral column, the spinal segments do not lie opposite the corresponding vertebrae. In estimating the position of a spinal segment in relation to the surface of the body, it is important to remember that a vertebral spine is always lower than the corresponding spinal

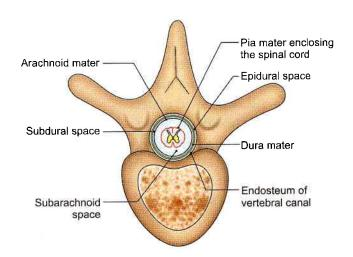

Fig. 23.1: Spinal cord with its meninges

segment. The level of spinal segment with their vertebral level is shown in Table 23.1.

#### MENINGEAL COVERINGS

The spinal cord is surrounded by three meninges. The outermost is the dura mater, the middle one is arachnoid mater and the innermost is the pia mater. The space between dura mater and arachnoid mater is called subdural space. The arachnoid and pia maters are separated by subarachnoid space which contains cerebrospinal fluid (Fig. 23.1).

The spinal cord extends in the lower part of 1st lumbar vertebra as *conus medullaris*. Below the level of

Table 23.1: Level of vertebral levels and spinal segments

Vertebral levels	Spinal segments
C1-C7	C1-C8
T1-T6	T1-T8
T7-T9	T10-T12
T10-T11	L1-L5
T12-L1	S1-S5 and Co1

conus medullaris only pia mater is continued as a thin fibrous cord, the *filum terminale*.

The spinal cord is enclosed only by the meningeal layer of dura mater. The space between the meningeal layer and endosteum of the vertebral canal is called epidural space, where epidural anaesthesia can be given.

The spinal pia mater undergoes modification as follows:

- a. Ligamentum denticulatum with 21 pairs of teeth like projection which keep the spinal cord in position.
- b. Linea splendens is a thickening seen at the anteromedian sulcus.

The filum terminale is 20 cm long and after leaving through sacral hiatus ends by getting attached to the periosteum of dorsal surface of first segment of coccyx.

The dura and arachnoid along with subarachnoid space containing CSF extend up to 2nd sacral vertebra.

Between the lower border of L1 and S2 vertebrae, the subarachnoid space contains spinal nerve roots which constitute the cauda equina.

It is due to this feature that lumbar puncture is done below L2 vertebra without any danger to spinal cord.

#### **ENLARGEMENTS**

Limbs form the appendages of the trunk. Their muscles have to be supplied by neurons of spinal cord. Neurons at appropriate levels form enlargements to be able to supply increased musculature. Spinal cord presents cervical enlargement for supply of upper limb muscles. This extends from C4 to T1 spinal segments with maximum diameter at level of C6 segment (Fig. 23.2).

Another enlargement is the lumbar enlargement for supply of muscles of lower limb. It extends from level of L2 to S3 segments. Its maximum diameter is at level of S1 segment.

#### **CAUDA EQUINA**

Dorsal and ventral nerve roots of right and left sides of L2 to L5, S1 to S5 and Co1 nerves lie almost vertically around filum terminale (Fig. 23.3). These are called cauda equina as these resemble a horse's tail. Dorsal and ventral nerve roots of one segment join together at respective intervertebral foramen to exit as the spinal nerve. There are 40 nerve roots at the beginning of cauda equina. These are dorsal and ventral nerve roots of right and left sides for each segment. So each segment has 4 nerve roots. Thus there are  $4 \times 4 = 16$  lumbar nerve roots;  $4 \times 5 = 20$  sacral nerve roots and  $4 \times 1 = 4$ coccygeal nerve roots, making it to 40 nerve roots. One dorsal root and one ventral root joins to form one spinal nerve and (Fig. 23.3) leaves through the foramen on one side. So at every intervertebral foramen 4 nerve roots exit the cauda equina; leaving it thinner. In the

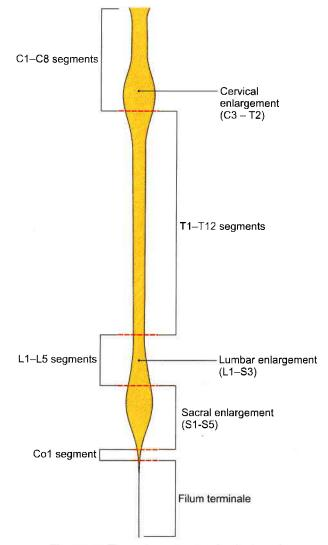

Fig. 23.2: The enlargements of spinal cord

end only filum terminale remains to be attached to the coccyx.

#### **EXTERNAL FEATURES OF SPINAL CORD**

Anteriorly, the spinal cord reveals a deep anterior median fissure lodging the anterior spinal artery.

Posterior median sulcus is a thin longitudinal groove from which a septum runs in the depth of spinal cord (Fig. 23.4).

Each half is subdivided into anterior, lateral and posterior regions by anterolateral and posterolateral sulci. Ventral or motor nerve roots emerge from the anterolateral sulcus. Dorsal or sensory nerve roots enter spinal cord from posterolateral sulcus.

#### **INTERNAL STRUCTURE**

White matter, i.e. nerve fibres lie outside and grey matter lies inside. In the centre of grey matter is the central canal containing CSF (Fig. 23.4).



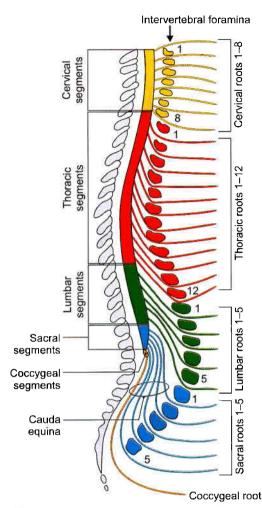

Fig. 23.3: Spinal cord with its 31 pairs of spinal nerves

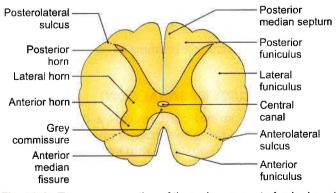

Fig. 23.4: Transverse section of thoracic segment of spinal cord

The grey matter is in the form of "H" with a grey commissure joining the grey matter of right and left sides.

Grey matter comprises one posterior horn and one anterior horn on each side in the entire extent of the cord. Only in T1–L2 and S2–S4 segments, there is an additional lateral horn for the supply of the viscera. This is part of autonomic nervous system.

Shape and size of the horns differ in different segments due to functional reasons (Figs 23.5a to e). These are placed in Table 23.2.

#### **CLINICAL ANATOMY**

- Conus medullaris syndrome: Due to injury to S2, S3, S4 segments of spinal cord. Features are:
  - a. Anaesthesia in the perineum. The region is supplied by these three segments.
  - b. Involvement of bladder and bowel is early S2, S3, S4 segments carry sacral component of the parasympathetic system which supplies the bladder and lower bowel.
  - c. Sexual functions are affected as same nerves carry out sexual functions as well.
- Cauda equina syndrome: Damage to cauda equina results in:
  - a. Lower motor neuron type of paralysis in the lower limbs due to compression of ventral nerve roots.
  - b. Root pains is an important symptom due to involvement of dorsal nerve roots.
  - c. Bladder and bowel involvement is late.
- Poliomyelitis: It is a viral disease which involves anterior horn cells leading to flaccid paralysis of the affected segments. It is a lower motor neuron paralysis (Fig. 23.6).
  - If poliomyelitis affects the upper cervical segments of spinal cord it may be fatal because of the involvement of C4 segment which supplies the diaphragm.
- Tabes dorsalis (Fig. 23.7): It occurs during tertiary stage of syphilis. There is degenerative lesions of dorsal nerve roots and of posterior white columns. Its feature is severe pain in lower limbs, as the disease occurs in lower thoracic and lumbosacral segments. The lower limbs are mainly affected.

#### SPINAL NERVES

Spinal nerves arise in pairs, 8 cervical, 12 thoracic, 5 lumbar, 5 sacral and 1 coccygeal (Fig. 23.8).

Each spinal nerve arises by a series of dorsal and ventral nerve rootlets. These rootlets unite in or near the intervertebral foramen to form the spinal nerve.

#### **Dorsal Root Ganglion**

As the dorsal rootlets converge, there is a swelling, the dorsal or posterior root ganglion (Fig. 23.8), which houses the cell bodies of all the sensory neurons in that particular nerve.

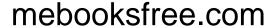

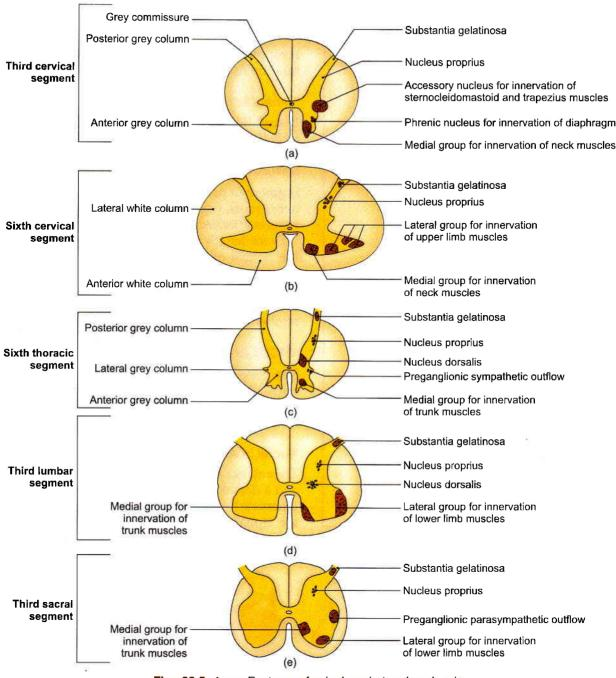

Figs 23.5a to e: Features of spinal cord at various levels

Table 23.2: Shape of horns in different segments of spinal cord				
Segments of spinal cord	Posterior horn	Lateral horn	Anterior horn	
Cervical, oval shape (Fig. 23.5)	Slender	Absent	Narrow in 1– 3 segments Broad in C4 to C8 segments for supply of upper limbs	
Thoracic, circular shape	Slender	Present for thoracolumbar outflow	Slender in T2-T12 segments, broad in T1 segment	
Lumbar, circular shape	Bulbous	Present only in lumbar 1 segment	Bulbous for supply of lower limbs	
Sacral, circular but smaller	Thick	Present in sacral 2-4 segments for sacral outflow	Bulbous for supply of lower limbs	





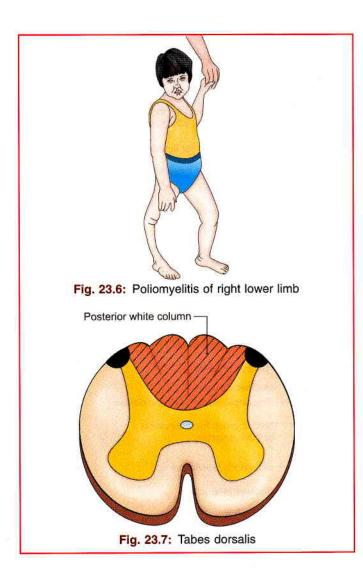

## **Branches of a Typical Nerve**

#### Dorsal Ramus

It supplies the dorsal one-third of the body wall. Dorsal rami do not supply the limbs (Fig. 23.8).

### Ventral Ramus

It supplies the ventral two-thirds of the body wall *including the limbs*.

#### SPINAL SEGMENT

Segment or part of spinal cord to which a pair of dorsal nerve roots, (right and left) and a pair of ventral nerve roots is attached is called a spinal segment.

Since length of spinal cord (45 cm) is smaller than the length of vertebral column (65 cm), the spinal segments do not correspond to the vertebral levels. Spinal segments being shorter lie above the corresponding vertebrae. Table 23.1 gives level of spinal segments and vertebral levels.

#### **NUCLEI OF SPINAL CORD**

The grey matter of spinal cord is arranged in three horns. Anterior is motor, lateral being visceral efferent and afferent in function, and posterior is sensory in function.

# Nuclei in Anterior Grey Column or Horn

The anterior horn is divided into a ventral part, the head and a dorsal part, the base. The nuclei in anterior horn innervate the skeletal muscles. Most prominent neurons are alpha neurons. Their axons leave the spinal cord

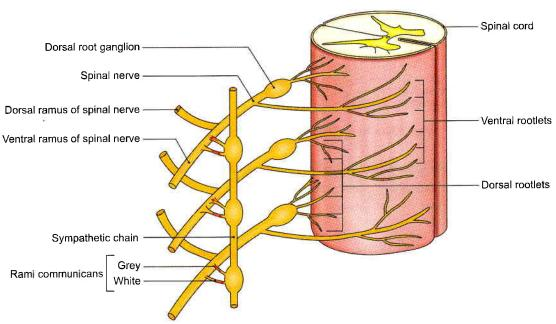

Fig. 23.8: Typical spinal nerve with sympathetic trunk



through ventral nerve roots to innervate skeletal muscles. Smaller neurons are gamma neurons. These supply intrafusal fibres of muscle spindles. The cells in the anterior horn are arranged in the following three main groups.

- 1 *Medial group:* It is present throughout the entire extent of spinal cord and innervates the axial muscles of the body (Fig. 23.9).
- **2** *Lateral group:* Present only in the cervical and lumbar enlargements and supplies musculature of limbs. It is subdivided into three subgroups.
  - a. Anterolateral supplying proximal muscles of limbs (shoulder and arm/gluteal region and thigh) (Fig. 23.5)
  - b. Posterolateral supplying intermediate muscles of limbs (forearm/leg).
  - c. Post-posterolateral innervating the distal segment (hand/foot).
- 3 *Central group:* Only in upper cervical segments as phrenic nerve nucleus and nucleus of spinal root of accessory nerve.

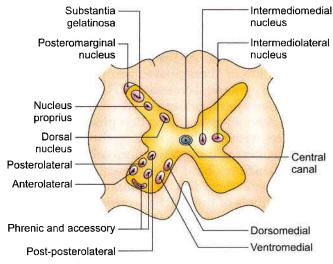

Fig. 23.9: Cell groups in spinal cord

# **Nuclei in Lateral Horn**

Nuclei in lateral horn are as follows:

- 1 *Intermediolateral nucleus:* This acts as both efferent and afferent nuclear columns. This nucleus is seen at two levels.
  - a. From T1 to L2 segments, giving rise to preganglionic sympathetic fibres (thoracolumbar outflow).
  - b. From S2 to S4 segments, giving rise to preganglionic parasympathetic fibres chiefly for the pelvic viscera (Fig. 23.5).

At these two levels, the intermediolateral cell column receives visceral afferent fibres.

2 *Intermediamedial nucleus*: This is mostly internuncial neuronal column.

# **Nuclei in Posterior Grey Column**

# Afferent Nuclear Group Column

The four main afferent nuclei are seen in this are:

- 1 *Posteromarginal nucleus:* Thin layer of neurons caps the posterior horn. It receives some of incoming dorsal root fibres.
- 2 Substantia gelatinosa: This is found at the tip of posterior horn through the entire extent of spinal cord. It acts as a relay station for pain and temperature fibres and is concerned with sensory associative mechanism. Its axons give rise to the lateral spinothalamic tract.
- 3 *Nucleus proprius:* It lies subjacent to the substantia gelatinosa throughout the entire extent of cord (Fig. 23.5).
- It is concerned with sensory associative mechanism. 
  4 Nucleus dorsalis also known as thoracic nucleus at the medial part of base of posterior horn extending from C8 to L3 segments. It is a relay nuclear column for reflex or unconscious proprioceptive impulses to the cerebellum and its axons give rise to the posterior spinocerebellar tract (Figs 23.5 and 23.9).

# LAMINAR ORGANISATION IN SPINAL CORD

In thick sections, spinal cord neurons appear to have a laminar (layered) arrangement. Ten layers of neurons are recognised, known also as laminae of Rexed. These are numbered consecutively by Roman numerals, starting at the tip of the dorsal horn and moving ventrally into ventral horn (Fig. 23.10).

Lamina I: Corresponds to posteromarginal nucleus.

Lamina II: Corresponds to substantia gelatinosa.

Lamina III and IV: Correspond to nucleus proprius.

Laminae V and VI: Correspond to base of dorsal column.

Lamina VII: Occupies the territory between dorsal and ventral horns. This lamina contains many cells that

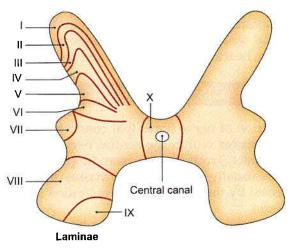

Fig. 23.10: Various laminae in spinal cord



function as interneurons. Three clear cells columns are recognised within this lamina. These are intermediolateral, intermediomedial and nucleus dorsalis (nucleus thoracis or Clarke's column). Nucleus dorsalis is present on the medial aspect of dorsal horn from C8 to L3 segments. The sacral autonomic nucleus is an inconspicuous column of cells in the lateral part of lamina VII in segments S2, S3 and S4.

Lamina VIII: Corresponds to ventral horn in thoracic segments but at the level of limb enlargements of spinal cord, it lies on the medial aspect of ventral horn.

Lamina IX: Includes the lateral group of nuclei of the ventral horn. The axons of these neurons leave the spinal cord to supply the striated or skeletal muscles of limbs.

Lamina X: Surrounds the central canal. It is composed of decussating axons, neuroglia and some neurons in the grey matter surrounding central canal that have properties of interneurons.

#### SENSORY RECEPTORS

The peripheral endings of afferent fibres which receive impulses are known as receptors.

# Functional classification

- 1 *Exteroceptors:* These respond to stimuli from external environment, that is pain, temperature, touch and pressure.
- 2 Proprioceptors: These respond to stimuli in deeper tissues that is contraction of muscles, movements, position and pressure related to joints. These are responsible for coordination of muscles, maintenance of body posture and equilibrium. These actions are perceived both at unconscious level and at conscious level
- 3 Interoceptors/Enteroceptors: These include receptor end-organs in the walls of viscera, gland, blood vessels and specialised structures in the carotid sinus, carotid bodies and osmoreceptors. Also carry sensations of hunger, nausea and pain.
- 4 Special sense receptors: These are concerned with vision, hearing, smell, balance and taste.

# TRACTS OF THE SPINAL CORD

A collection of nerve fibres that connects two masses of grey matter within the central nervous system is called a tract. Tracts may be ascending or descending. They are usually named after the masses of grey matter connected by them. Some tracts are called fasciculi or lemnisci.

The following tracts are seen in a transverse section through the spinal cord. Their location should be identified.

# **DESCENDING TRACTS**

The descending tracts are of two types—pyramidal and extrapyramidal (Table 23.3). The *pyramidal or corticospinal tracts* consists of two parts:

- 1 Lateral corticospinal tract, which lies in the lateral funiculus.
- 2 Anterior corticospinal tract, which lies in the anterior funiculus.

Extrapyramidal tracts. These are:

- 1 Rubrospinal tract.
- 2 Medial reticulospinal tract.
- 3 Lateral reticulospinal tract.
- 4 Olivospinal tract.
- 5 Vestibulospinal tract.
- 6 Tectospinal tract.

# **Pyramidal or Corticospinal Tracts**

The pyramidal or corticospinal tract (Fig. 23.11) is formed by the axons of pyramidal cells predominantly lying in the motor area of cerebral cortex. There is some contribution to it from axon of cells in premotor and sensory areas. From here, the fibres course through the posterior limb of internal capsule, mid brain, pons and medulla oblongata. At the lower level of medulla oblongata, 80% of fibres cross to the opposite side. This is known as pyramidal *decussation*. The fibres that have crossed enter lateral column of white matter of spinal cord and descend as lateral corticospinal tract. Most of these fibres terminate by synapsing through the internuncial neurons at the anterior horn cells (Fig. 23.11).

The 20% of fibres that do not cross enter anterior white column of spinal cord to form anterior corticospinal tract. The fibres of this tract also cross at appropriate levels to reach grey matter of the opposite half of spinal cord and synapse with internuncial neurons similar to those of lateral corticospinal tract (Fig. 23.12).

Thus the cerebral cortex through lateral and anterior corticospinal tracts controls anterior horns cells of opposite half of spinal cord (Table 23.3).

#### Functional Significance

- 1 The cerebral cortex controls voluntary movements of opposite half of body through anterior horn cells.
- 2 Influence of this tract is supposed to be facilitatory for flexors and inhibitory for extensors.

### **Extrapyramidal Tracts**

1 Rubrospinal tract: This tract is formed by the axons of red nucleus, situated in the midbrain. The fibres cross with the fibres of the opposite side in the tegmentum of midbrain; thus constituting the *ventral tegmental decussation* (see Fig. 25.13). The tract descends through the pons and medulla oblongata and enters the

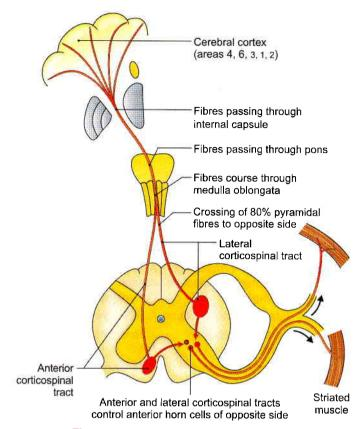

Fig. 23.11: Course of corticospinal fibres

lateral white column of spinal cord. The fibres terminate by synapsing through internuncial neurons with anterior horn cells (Fig. 23.12).

2 Medial reticulospinal tract: The medial reticulospinal tract is formed by the fibres from reticular formation in pons and descends to the cervical segments only.

- It lies in the anterior white column of spinal cord. It has uncrossed fibres (Fig. 23.12).
- 3 Lateral reticulospinal tract: The lateral reticulospinal tract originates from reticular formation in brainstem (midbrain, pons and medulla oblongata) and descends up to thoracic segments of spinal cord. It has both crossed and uncrossed fibres. It lies in the anterolateral white column of spinal cord. Both the tracts terminate by synapsing with the neurons in lamina VII of the spinal cord.
- 4 Olivospinal tract: Its fibres originate from the inferior olivary nucleus in medulla oblongata, descend to spinal cord, lie in the anterolateral column of white matter and synapse with the anterior horn cells.
- 5 Vestibulospinal tract: The fibres arise from lateral vestibular nucleus lying at ponto-medullary junction. The fibres descend uncrossed to spinal cord. This tract is situated in the anterior white column of spinal cord. These fibres synapse with anterior horn cells.
- *Tectospinal tract:* The tract is formed by the axons of neurons lying in the superior colliculus of the midbrain (see Fig. 25.12). The fibres cross to the opposite side thus forming dorsal tegmental decussation in midbrain. The tract descends through pons, medulla and anterior white column of spinal cord. The fibres terminate on the cells of anterior horn through internuncial neurons.

All these descending tracts control the voluntary movements of skeletal muscles of the body through anterior horn cells directly or through internuncial neurons. The influence is on both alpha and gamma neurons. Gamma neurons also affect alpha neurons through muscle spindles. So all influences finally reach alpha neurons.

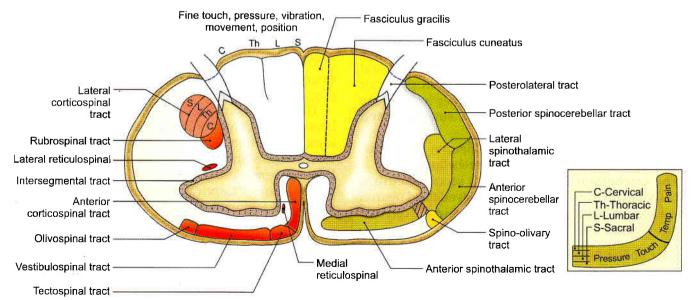

Fig. 23.12: Location of ascending tracts and descending tracts in spinal cord (each shown only on one side)

mebooksfree.com

Section 2 Brain



		 Table 23.	3: The descending	tracts	
Nar	ne	Function	Crossed uncrossed	Beginning	Termination
Pyr	amidal tracts				
1.	Lateral corticospinal	Main motor tract for skillful voluntary movements	Crosses in medulla	Motor area of cortex area number 4,6	Anterior grey column cells alpha motor neurons
2.	Anterior corticospinal	Facilitates flexors	Crosses in corresponding spinal segment	Motor area of cortex area number 4,6	Anterior grey column cells alpha motor neurons
Ext	rapyramidal tracts				
1.	Rubrospinal	Efferent pathway for cerebellum and corpus striatum	Crossed	Red nucleus of midbrain	Anterior grey column cells
2.	Medial reticulospinal	Extrapyramidal tract Facilitates extensors	Uncrossed	Reticular formation of grey matter of pons	Anterior grey column cells (interneurons)
3.	Lateral reticulospinal	Extrapyramidal tract Facilitates flexors	Uncrossed and crossed	Reticular formation of grey matter of medulla oblongata	Anterior grey column cells (interneurons)
4.	Olivospinal	Extrapyramidal tract	Uncrossed	Inferior olivary nucleus	Anterior grey column cells
5.	Lateral vestibulospinal	Efferent pathway for equilibratory control	Uncrossed	Lateral vestibular nucleus	Anterior grey column cells
6.	Tectospinal	Efferent pathway for visual reflexes	Crossed	Superior colliculus	Anterior grey column cells

#### ASCENDING TRACTS

- 1 Lateral spinothalamic tract (Fig. 23.13).
- 2 Anterior spinothalamic tract
- 3 Fasciculus gracilis (medially) (Fig. 23.14).
- 4 Fasciculus cuneatus (laterally).
- 5 Dorsal or posterior spinocerebellar tract.
- 6 Ventral or anterior spinocerebellar tract
- 7 Spino-olivary tract.
- 8 Spinotectal tract.

For the sensory pathways, the first neuron fibres always start in the dorsal root ganglia which has pseudounipolar cells. The peripheral process of these cells form the sensory fibres of peripheral nerves. The central process of the neurons in the dorsal root ganglia enter the spinal cord through dorsal nerve root and terminate either by synapsing with cells in posterior grey column of spinal cord or at higher level in the medulla oblongata with the cells of nucleus gracilis and nucleus cuneatus.

After relay in the nuclei, second neuron fibres start and ascend to either thalamus or cerebellum.

The cerebellum finally receives second neurons fibres, whereas from the thalamus relayed third neuron fibres are projected to the sensory areas in the cerebral cortex (Table 23.4).

# **Exteroceptive Sensations**

1 Lateral spinothalamic tract: This tract carries the sensation of pain and temperature. The first neuron fibres start in the dorsal root ganglia. These relay by

- synapsing with neurons lying in the grey matter of laminae II and III. Pain fibres relay in lamina II (substantia gelatinosa). The second neuron fibres cross immediately to opposite side close to the central canal and ascend as tract in the lateral white column of spinal cord (Figs 23.13 and 23.15).
- 2 Anterior spinothalamic tract: This tract carries the fibres for crude touch and pressure tickle and itch. First neuron fibres are in the dorsal root ganglia. These relay in the grey matter of posterior horn or nucleus proprius (laminae III–IV). The second neuron fibres ascend for 1–2 segments and cross to opposite side in the white commissure and ascend as a tract in the anterior white column of spinal cord (Fig. 23.15).

The anterior and lateral spinothalamic tracts carry exteroceptive sensations from the opposite half of body (Fig. 23.12).

These lie in continuity with each other in the anterolateral white column of spinal cord showing somatotopic lamination. The sensations of pressure, touch, temperature and pain are lying medial to lateral. Pressure sensations are medial most near the anterior median fissure. Cervical segments are facing medially and sacral segments face laterally.

#### **Proprioceptive Sensations**

1 The sensations like deep touch, pressure, tactile localisation (the ability to locate exactly the proprioceptive part touched), tactile discrimination (the ability to localise two separate points on the skin



Table 23.4: Neurons of sensory tracts					
	1st	2nd	3rd	Clinical tests	
Lateral spinothalamic	Dorsal root ganglion	Substantia gelatinosa	Posterolateral ventral nucleus of thalamus	<ul><li>1 Pain with pin prick</li><li>2 Temperature with hot and cold water in the test tubes</li></ul>	
Anterior spinothalamic	11	Nucleus proprius		<ul><li>1 Joint sense</li><li>2 Vibration sense</li></ul>	
Fasciculus gracilis	,,	Nucleus gracilis in medulla oblongata	,,	<ul><li>3 Tactile localization</li><li>4 Tactile discrimination</li><li>5 Rhomberg's test</li></ul>	
Fasciculus cuneatus		Nucleus cuneatus in medulla oblongata	,,	<ul><li>6 Stereognosis</li><li>7 Crude touch</li><li>8 Crude pressure</li></ul>	
Dorsal spinocerebellar	33	Clark's column	Nil	All cerebellar tests, like the finger nose and heel-knee tests, for	
Ventral spinocerebellar	"	Neurons of posterior horn	Nil	intention tremors	

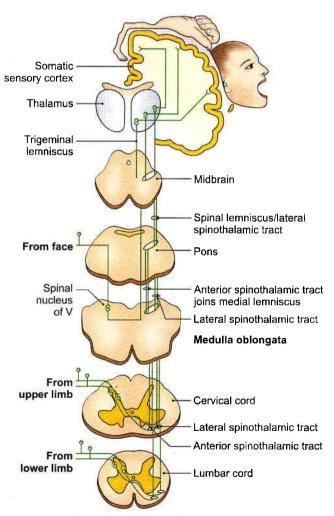

Fig. 23.13: Spinothalamic pathways

that is touched), stereognosis (ability to recognise shape of object held in hand) and sense of vibration are carried by fasciculus gracilis and fasciculus cuneatus.

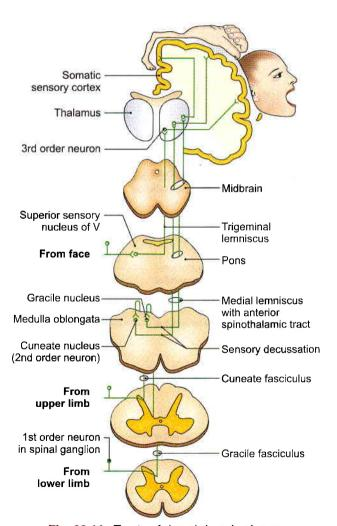

Fig. 23.14: Tracts of dorsal dorsal columns

2 Fasciculus gracilis (tract of Goll): It commences at the caudal limit of spinal cord and is composed mainly of the long ascending branches of the medial division of fibres of dorsal nerve roots. These are the first

order neuron fibres from dorsal root ganglia. These run directly upwards (without relaying in the spinal grey matter) in the posterior column of white matter of spinal cord. As the tract ascends, it receives accession from each dorsal root. The fibres which enter in the coccygeal and lower sacral region are thrust medially by fibres which enter at higher levels. Fasciculus gracilis which contains fibres derived from lower thoracic, lumbar, sacral and coccygeal segments of spinal cord occupies the medial part of posterior column of upper part of spinal cord and is separated from fasciculus cuneatus by posterointermediate septum (Figs 23.12 to 23.15).

3 Fasciculus cuneatus (tract of Burdach): It commences in mid-thoracic region. It derives its fibres from upper thoracic and cervical segments.

Both fasciculi contain first neuron fibres from central process of dorsal root ganglia and end by synapsing with the neurons in nucleus gracilis and nucleus cuneatus, situated in the medulla oblongata from where second neuron fibres take origin.

#### **Reflex Proprioceptive Sensations**

- 1 The reflex proprioceptive sensations are carried by dorsal and ventral spinocerebellar tracts. They convey to the cerebellum both exteroceptive (touch) and unconscious proprioceptive impulses arising in Golgi tendon organ and muscle spindle and are essential for the control of posture (Table 23.5).
- 2 Dorsal or posterior spinocerebellar tract: It begins at the level of 3rd lumbar segment of spinal cord. The first neuron fibres are the central processes of dorsal root

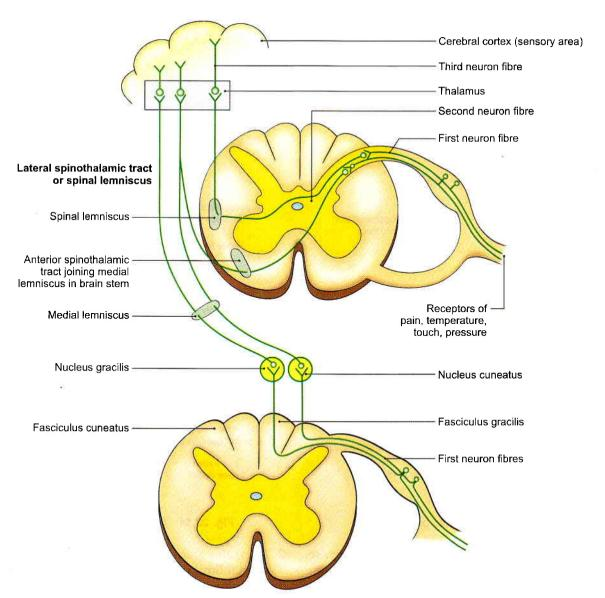

Fig. 23.15: Pathway of posterior funiculus tracts and anterior with lateral spinothalamic tract mebooksfree.com

	Table 23.5: The	ascending tracts	of the spinal cord	
Name	Function	Crossed uncrossed	Beginning	Termination
Lateral spinothalamic (axons of 2nd order neurons)	Pain and temperature from opposite half of body	Crosses to opposite side in the same spinal segment	Substantia gelatinosa of posterior grey column	Forms spinal lemniscus in medulla, reaches posterolateral ventral nucleus of thalamus for another relay and ends in area 3, 1, 2
Anterior spinothalamic (axons of 2nd order neurons)	Touch (crude) and pressure from opposite half of body	Ascends to 2–3 spinal segments to cross to opposite side	Posterior grey column of opposite side	Joins medial lemniscus in brainstem reaches postero- lateral ventral nucleus of thalamus for another relay and ends in area 3, 1, 2
Fasciculus gracilis     (axons of 1st order     sensory neurons)     (lower limb)	Conscious proprioception Discriminatory touch Vibratory sense Stereognosis	Uncrossed	Dorsal root ganglion cells	Relays in nucleus gracilis, 2nd order fibres form medial lemniscus which reaches posterolateral ventral nucleus of thalamus for another relay and ends in area 3, 1, 2
4. Fasciculus cuneatus (axons of 1st order sensory neurons) (upper limb)	Same as above	Same as above	Same as above	Relays in nucleus cuneatus, rest is same as above
5. Posterior spino- cerebellar (axons of 2nd order neurons)	Unconscious proprio- ception from individual muscles of lower limb	Uncrossed	Thoracic nucleus of posterior grey column	Vermis of cerebellum (via inferior cerebellar peduncle)
Anterior spinocere- bellar (axons of 2nd order neurons)	Unconscious proprio- ception from lower limb as a whole	Crosses twice, once in spinal cord and recros- ses in midbrain	Posterior grey column same side	Vermis of cerebellum (via superior cerebellar peduncle) via recrossing
7. Spino-olivary (axons of 2nd order neurons)	Proprioceptive sense	Uncrossed	Posterior grey column	Dorsal and medial accessory olivary nuclei
Spinotectal (axons of 2nd order neurons)	Afferent limb of reflex movements of eyes and head towards	Crossed	Posterior grey column of opposite side	Tectum or superior colliculus of midbrain

ganglia. These relay in the dorsal nucleus (thoracic or Clark's column) which lies on the medial side of the base of posterior grey column in these segments. This relay gives rise to second neuron fibres which form dorsal spinocerebellar tract. This uncrossed tract ascends in the lateral column of white matter of spinal cord. Here it is situated as a flattened band at the posterior region of lateral column, medially in contact with lateral corticospinal tract. It ascends to the level of medulla oblongata where its fibres pass through inferior cerebellar peduncle to reach the cerebellum (Fig. 23.16).

3 Ventral or anterior spinocerebellar tract: The first neuron fibres are the central processes of dorsal root ganglia. The second neuron fibres are derived from the large cells of posterior grey column (laminae V, VI) in the lumbar and sacral segments. The second neuron fibres cross to opposite side. These ascend in the lateral white column of spinal cord anterior to the

fibres of dorsal spinocerebellar tract to pass through the medulla oblongata and pons. These fibres finally curve along lateral aspect of superior cerebellar peduncle, and recross with peduncle to regain their original site of origin (Fig. 23.17).

Functionally, both spinocerebellar tracts control the coordination and movements of muscles controlling posture of the body. The ventral tract conveys muscle and joint information from the entire lower limb, while the dorsal tract receives information from individual muscles of lower limb (Table 23.5).

4 The other ascending tracts, the *spino-olivary* and *spinotectal*, are responsible for proprioceptive and visual reflexes.

#### INTERSEGMENTAL TRACTS

These are formed of fibres connecting various segments of spinal cord. These are present in anterior, posterior



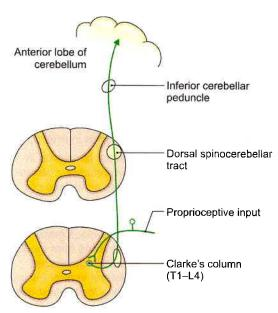

Fig. 23.16: Pathway of dorsal spinocerebellar tract

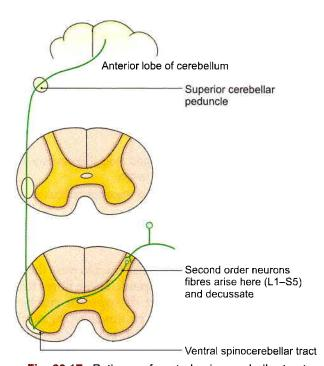

Fig. 23.17: Pathway of ventral spinocerebellar tract

and lateral columns of white matter adjacent to the grey matter of spinal cord.

# SUMMARY

Sensations enter the spinal cord via dorsal roots and ascend in the dorsal column as medial lemniscal system and in the anterolateral column as spinothalamic pathways. Both sensory systems decussate, but at different levels (Figs 23.13 to 23.15).

Cerebellum gets information about the trunk and legs through dorsal and ventral spinocerebellar tracts and from arm and neck via cuneocerebellar tracts.

Sensations from the face and mouth get carried via trigeminal nerve.

Motor fibres start from motor areas of brain, pass through corona radiata, posterior limb of internal capsule and brainstem. In the lowest part of the medulla oblongata, most of fibres cross go to opposite side anterior horn cells (Fig. 23.18).

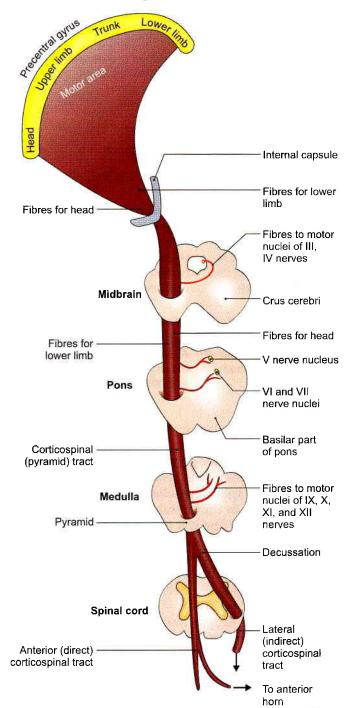

Fig. 23.18: Pathway of corticonuclear and corticospinal fibres



Fibres arising from motor cortex till they reach anterior horn cells are called upper motor neuron fibres. Anterior horn cells and fibres arising from the cells till they reach the muscle are called lower motor neuron fibres.

### CLINICAL ANATOMY

 In lower motor neuron lesion there is flaccidity, hyporeflexia, wasting and it is ipsilateral.
 If all motor neurons reaching a muscle get affected, muscle will be fully paralysed. It will feel flaccid.
 Since no impulses reach muscle, it will not respond to reflexes.

As a result of denervation, it will atrophy soon. The paralysis is ipsilateral (Fig. 23.6).

- In upper motor neuron lesion there is spasticity, hyperreflexia, usually no wasting, and it is contralateral.
  - a. If upper motor neurons to a muscle get affected, initiation of movement may get lost. Since lower motor neurons are intact, basal ganglia may cause increase in muscle tone, leading to spasticity.
  - b. Also reflexes get disinhibited, leading to hyperreflexia.
  - c. Muscles do not show wasting except by disuse.
  - d. Mostly upper motor neuron lesions are in internal capsule and since these fibres have not yet decussated, the functional loss will be on the contralateral side.

Table 23.6 shows comparison between lower motor neuron (LMN) and upper motor neuron (UMN) paralysis

 Brown-Séquard's syndrome: This is caused due to hemisection of the spinal cord (Fig. 23.19). Various features are:

Below the level of lesion:

a. Ipsilateral upper motor neuron paralysis caused by pyramidal tract damage.

b. Ipsilateral loss of conscious proprioceptive sensations caused due to damage to posterior white column (Fig. 23.19).

c. Contralateral loss of pain and temperature and touch caused due to damage to lateral spinothalamic and anterior spinothalamic tracts.

At the level of lesion:

a. Ipsilateral lower motor neuron paralysis caused due to damage to ventral nerve roots.

b. Ipsilateral anaesthesia over the skin of the segment due to injury to the ventral nerve roots. *Above the level:* Ipsilateral hyperaesthesia above the level of lesion due to irritation of dorsal nerve roots.

 Syringomyelia: There is formation of cavities around the central canal usually in the lower cervical region. Its features are: a. Bilateral loss of pain and temperature occurs due to injury to the decussating fibres of lateral spinothalamic fibres (Fig. 23.20).

b. Bilateral loss of touch occurs due to injury to

anterior spinothalamic tract.

As the decussation of lateral and anterior spinothalamic tracts occurs at different levels, there is dissociated sensory loss.

As this disease occurs in lower cervical and upper thoracic regions there is problem in both the upper limbs and front of chest.

Syringomyelia disrupts the crossing fibres of anterolateral system. The medial lemniscal system is spared.

• Partial cord lesion (unilateral): In high cervical lesions, there is weakness of finger movements accompanied by dragging of the leg.

a. Upper motor neuron paralysis on the side of lesion.

b. Sensory loss: Numbness on the side of lesion. Joint position sense and two point discrimination impaired on the side of lesion.

c. Burning pain, pin prick and temperature sensation impaired on the opposite side.

Pyramidal fibres synapse with anterior horn cells. These control fine movements of hand and fingers. Extra-pyramidal fibres have multiple synapses. These are concerned with large muscle groups used in posture and locomotion.







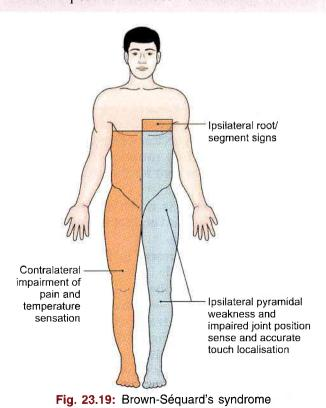

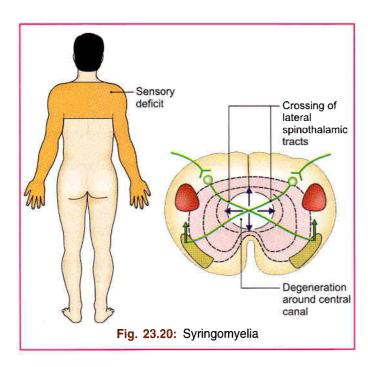

# Table 23.6: Comparison between lower motor neuron (LMN) and upper motor neuron (UMN) paralysis

LMN paralysis Muscle tone abolished Leads to flaccid paralysis Muscles atrophy later Reaction of degeneration seen Tendon reflexes absent

Limited damage Ipsilateral

UMN paralysis

Muscle tone increased Leads to spastic paralysis No atrophy of muscles Reaction of degeneration not seen

Tendon reflexes exaggerated Extensive damage

Mostly contralateral

# **FACTS TO REMEMBER**

- Spinal cord shows cervical enlargement for the supply of upper limb muscles. It also shows lumbosacral enlargement for the supply of lower limb muscles.
- Spinal cord in adult is much shorter than the vertebral canal. The cord ends at the lower border of lumbar one vertebra.
- Lateral horn is only present in T1–L2 and S2–S4 segments of spinal cord.
- Sympathetic fibres (white ramus communicans) start from lateral horn →ventral root →trunk of spinal nerve → ventral primary ramus → sympathetic ganglion (Fig. 23.8).
- The sympathetic ganglion gives grey ramus communicans (grc), after receiving and relaying the white ramus communicans (wrc).

- Corticospinal fibres cross to the opposite side; 80% cross in pyramidal decussation, rest 20% cross in the spinal cord gradually.
- Out of 6 main ascending tracts; two going to the cerebellum reach the ipsilateral side sooner/later. Two relay in nuclei of spinal cord to reach opposite side. Two relay in the nuclei present in the medulla oblongata to reach the opposite side.
- Poliomyelitis virus affects the neurons of anterior horn cells of the spinal cord. Polio drops as a vaccine has almost finished the dreadful disease.

#### CLINICOANATOMICAL PROBLEMS

#### Case 1

A 7-year-old boy has been having high grade fever for 5 days. One evening he complained of weakness in his right lower limb. Soon he could not support the weight.

- What is the probable diagnosis?
- Which part of the nervous system is affected?
- What type of paralysis is it and what are its features?

Ans: The likely diagnosis is the viral infection of poliomyelitis. The part of the nervous system affected is the anterior horn cells of the spinal cord from lumbar 2 to sacral 5 segments of spinal cord. The type of paralysis is the lower motor neuron paralysis. Muscles feel flaccid, tendon reflexes get absent, reaction of degeneration is seen. Later there is muscular atrophy. The limb becomes thinner and shorter than the opposite limb.

#### Case 2

A young person is involved in an automobile accident with injury at cervical 5 and cervical 6 vertebrae. He develops paralysis of all four limbs

- What type of paralysis is the person suffering from?
- What are the differences between upper motor neuron and lower motor neuron paralysis?

Ans: The young person has developed upper motor neuron paralysis in his limbs. His symptoms are:

- Loss of power of voluntary movements
- Tendon reflexes are exaggerated
- Babinski sign is positive (see Fig. 21.7)
- Reaction of degeneration is absent

The differences between upper motor neuron and lower motor neuron types of paralysis are mentioned in clinical anatomy of this chapter.





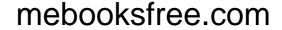

#### MULTIPLE CHOICE QUESTIONS

- 1. In spinal cord, myelin sheath is formed by:
  - a. Schwann cells
- b. Oligodendrocytes
- c. Astrocytes
- d. Microglia
- 2. Medial lemniscus carries:
  - a. Pain and temperature sensation from trunk and limbs
  - b. Proprioceptive sensations from trunk and limbs
  - c. Proprioceptive sensation from head
  - d. Auditory sensation
- **3.** Regarding spinal cord, the following are true *except*:
  - a. It has cervical and lumbar enlargements
  - b. It ends at lower border of 3rd lumbar vertebra
  - c. It is traversed by the central canal
  - d. It begins at level of foramen magnum as a continuation of medulla oblongata
- **4.** Regarding corticospinal tract all of the following are true *except*:
  - a. Most of fibres decussate at lower end of medulla oblongata
  - b. It arises from motor area of cerebral cortex
  - c. It ends in anterior horn cells
  - d. Its lesion at level of pons produces paralysis of ipsilateral side
- 5. Injury of lateral spinothalamic tract results in:
  - a. Ipsilateral loss of pain and temperature
  - b. Contralateral loss of touch and pressure
  - c. Contralateral loss of pain and temperature
  - d. None of above

- **6.** Following tracts are present in lateral white column *except:* 
  - a. Lateral spinothalamic
  - b. Rubrospinal
  - c. Ventral spinocerebellar
  - d. Fasciculus gracilis
- 7. Regarding spinal cord, all are true except:
  - a. It ends in adults at lower border of L1
  - b. The cord is covered by 3 meninges
  - c. It shows thoracic and lumbar enlargements
  - d. Grey matter occupy its central part
- 8. Lateral corticospinal tract terminates at:
  - a. Clark's column
  - b. Substantia gelatinosa
  - c. Anterior horn cells of spinal cord
  - d. Ventroposterolateral nucleus of thalamus
- **9.** Pyramidal fibres mostly arise from Brodmann's cortical area:
  - a. 3, 1, 2
- b. 8

c. 4

- d. 18
- **10.** Which of the following tract contains primary afferent neuron fibres:
  - a. Fasciculus gracilis and fasciculus cuneatus
  - b. Anterior spinothalamic tract
  - c. Lateral spinothalamic
  - d. Dorsal spinocerebellar

# ANSWERS

1.b 2.b 3.b 4.d 5.c 6.d 7.c 8.c 9.c 10.a



# **Cranial Nerves**

Stolen kisses are always the sweetest
—Leigh Hunt

# INTRODUCTION

The 12 pairs of cranial nerves supply muscles of eyeball, face, palate, pharynx, larynx, tongue and two large muscles of neck. Besides these are afferent to special senses like smell, sight, hearing, taste and touch.

Some nerves form the afferent loop and others form the efferent loop of the reflex arc. Optic nerve is afferent from eye while III, IV and VI are efferent to the eye muscles. Statoacoustic nerve is afferent for hearing and balance while spinal root accessory acts as its efferent component for turning the face to the side from where sound is heard. VII, IX and X are carrying sensation of taste from tongue and efferent component is XII nerve for movements of tongue and nucleus ambiguus gives fibres to IX, X, and cranial root of XI for the muscles of palate, pharynx and larynx.

Olfactory takes the sense of smell and stimulates dorsal nucleus of vagus for enhanced secretion if the smell is good. CN V, the largest cranial nerve, is mainly sensory to the face. The motor nerve of face is VII nerve. To come close to V nerve nucleus, VII nucleus winds around VI nucleus so that a reflex arc can be mediated between the afferent and efferent loops of the arc. It is termed as "neurobiotaxis".

# **FEATURES**

There are 12 pairs of cranial nerves. Each cranial nerve has a number and a name as follows.

	Mnemonic
I = Olfactory	oh,
II = Optic	oh,
III = Oculomotor	oh,
IV = Trochlear	try,
V = Trigeminal	try,
VI = Abducent	again
VII = Facial	failure,
VIII = Vestibulocochlear (	statoacoustic) victory

IX = Glossopharyngeal give
 X = Vagus value
 XI = Accessory and
 XII = Hypoglossal happiness

Attachment of the nerves:

I. II to the forebrain.

III, IV to midbrain.

V, VI, VII VIII to the pons.

IX, X, XI, XII to the medulla oblongata (Fig. 24.1).

#### **EMBRYOLOGY**

During early stages of development, the wall of the neural tube is made up of three layers:

- a. The inner ependymal layer.
- b. The middle mantle layer.
- c. The outer marginal layer.

The mantle layer represents grey matter and the marginal layer, the white matter.

Soon the mantle layer differentiates into a dorsal alar lamina (sensory) and a ventral basal lamina (motor), the two are partially separated internally by the sulcus limitans.

In the spinal cord, though grey matter forms a compact fluted column in the centre, it shows differentiation into two somatic and two visceral functional columns. The somatic columns are the general somatic efferent (motor or anterior horn) and the general somatic afferent (sensory or posterior horn).

These supply structures derived from somites. The visceral columns are the general visceral efferent (motor) and the general visceral afferent (sensory).

These are autonomic columns and supply the viscera, vessels and glands (Fig 24.2a).

In the brain stem, particularly hindbrain, the alar and basal laminae come to lie in the same ventral plane because of stretching of the roof plate (dorsal wall) of neural tube by pontine flexure. Further, the grey matter

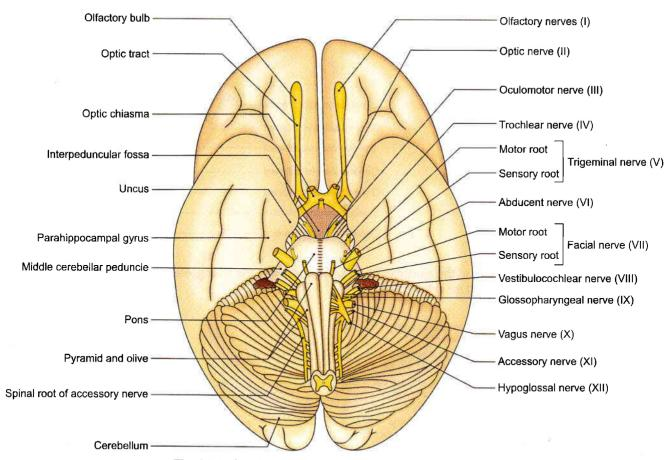

Fig. 24.1: Attachment of cranial nerves to the base of brain

forms separate longitudinal functional columns, where the motor columns (from basal lamina) are medial and the sensory columns (from alar lamina) lateral in position.

In addition to the four functional columns differentiated in the spinal cord, there appear two more columns (a motor and a sensory) for the branchial apparatus of the head region, namely the special visceral (branchial) efferent and the special visceral afferent; and one column more for the special sense, namely the special somatic afferent. Thus a total of seven columns (3 motor and 4 sensory) are formed. Each column, in its turn, breaks up into smaller fragments to form nuclei of the cranial nerves (Fig. 24.2b).

#### **NUCLEI**

The details of the nuclei of cranial nerves are summarized in Table 24.1.

# General Somatic Efferent (GSE) Nuclei

These nuclei supply skeletal muscle of somatic origin (Figs 24.3 and 24.4a).

1 The *oculomotor nucleus* is situated in the midbrain at the level of the superior colliculus. Its fibres enter

the oculomotor nerve and supply five extrinsic muscles of the eyeball except the lateral rectus and the superior oblique.

- **2** The *trochlear nucleus* is situated in the midbrain at the level of the inferior colliculus. It supplies only the superior oblique muscle through the trochlear nerve.
- **3** The *abducent nucleus* is situated in the lower part of the pons. It supplies only the lateral rectus muscle through the abducent nerve.
- 4 The *hypoglossal nucleus* lies in the medulla. It is elongated and extends into both the open and closed parts of the medulla. It supplies seven out of eight muscles of the tongue through the hypoglossal nerve.

# Special Visceral Efferent/Branchial Efferent Nuclei

These nuclei supply striated muscle derived from the branchial arches.

- 1 The *motor nucleus of the trigeminal nerve* lies in the upper part of the pons. It supplies the muscles of mastication through the mandibular nerve.
- 2 The *nucleus of the facial nerve* lies in the lower part of the pons. It supplies the various muscles innervated by the facial nerve.





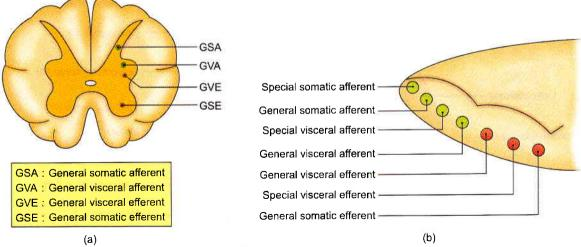

Figs 24.2a and b: Transverse section of the hindbrain of an embryo showing the arrangement of functional/nuclear columns of cranial nerve nuclei. (a) spinal cord, and (b) in brain stem

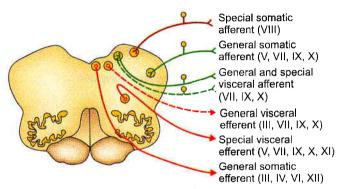

Fig. 24.3: Transverse section of medulla oblongata showing the position of cranial nerve nuclear columns

- 3 The *nucleus ambiguus* lies in the medulla. It forms an elongated column lying in both the open and closed parts of the medulla. It supplies:
  - a. The stylopharyngeus muscle through the glossopharyngeal nerve; and
  - b. The muscles of the soft palate, the pharynx and the larynx through the vagus and the cranial part of the accessory nerve (Fig. 24.3).

#### **General Visceral Efferent Nuclei**

These nuclei give origin to preganglionic neurons that relay in a peripheral autonomic ganglion. Postganglionic fibres arising in the ganglion supply smooth muscles or glands (Fig. 24.4a).

- 1 The *Edinger-Westphal nucleus* lies in the midbrain in close relation to the oculomotor nucleus. Its fibres pass through the oculomotor nerve to the ciliary ganglion to supply the sphincter pupillae and the ciliaris muscles.
- 2 The *lacrimatory nucleus* lies near the salivatory nuclei (in the lower pons). It gives off fibres that pass

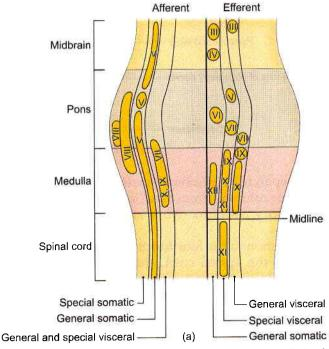

Fig. 24.4a: Position of cranial nerve nuclear columns in brain stem

- through the facial nerve and its branch, the greater petrosal nerve to relay in the pterygopalatine ganglion and supply the lacrimal, nasal, palatal and pharyngeal glands.
- 3 The superior salivatory nucleus lies in the lower part of the pons. It sends fibres through the facial nerve and its chorda tympani branch to the submandibular ganglion for supply of the submandibular, sublingual salivary glands and glands in the oral cavity.
- 4 The *inferior salivatory nucleus* lies in the lower part of the pons just below the superior nucleus. It sends



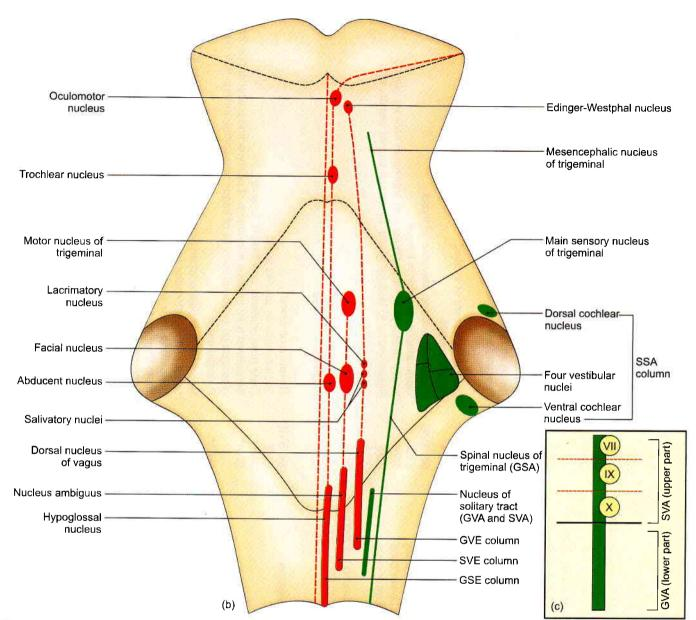

Figs 24.4b and c: (b) Scheme to show the cranial nerve nuclei as projected on to the posterior surface of the brain stem with four vestibular nuclei, and (c) parts of nucleus of tractus solitarius: VII—facial; IX—glossopharyngeal and X-vagus

fibres through the glossopharyngeal nerve to the otic ganglion for supply of the parotid gland (Fig. 24.4b).

5 The dorsal nucleus of the vagus is a long column extending into the open and closed parts of the medulla. It gives off fibres that pass through the vagus nerve to be distributed to thoracic and abdominal viscera (the ganglia concerned are present in the walls of the viscera supplied).

# General Visceral Afferent Nucleus and Special Visceral Afferent Nucleus (Table 24.1)

The only nucleus in this category is the *nucleus of solitary tract* or tractus solitarius. It lies in the medulla and extends into both its closed and open parts.

Its lower part receives *general visceral sensations* as follows:

- a. Through the glossopharyngeal nerve, from the tonsil, pharynx, the posterior part of the tongue, carotid body and carotid sinus.
- b. Through the vagus nerve, from the pharynx, the larynx, the trachea, the oesophagus and other thoracic and abdominal viscera.

Its upper part also receives *sensations of taste* (special visceral afferent) as follows:

a. From the anterior two-thirds of the tongue, and the palate except circumvallate papillae through the facial (VII) nerve in its superior part (Fig. 24.4c).

		Table 24.1: Nuclei of the cranial nerves	i of the cran	al nerves
Nerves	Nuclei	Location	Functions	Function of the nerve component
_	Í	1	SVA	Smell
=	ĵ,	1	SSA	Sight
Ξ	Oculomotor nucleus	Midbrain, level of superior colliculus	GSE GVE GSA*	Movements of eyeball Contraction of pupil, accommodation Proprioceptive
2	Trochlear nucleus	Midbrain, level of inferior colliculus	GSE GSA*	Movement of eyeball (superior oblique) Proprioceptive
>		Upper pons	BE/SVE	Movement of mandible Proviocentive muscles of mastication face and eve
r	Superior sensory nucleus     Spinal nucleus	Middle Milling	GSA GSA SA	Topinocepilye, muscles of masheard, lace and cyc.  Touch and pressure from skin and mucous membrane of facial region.  Pain and temperature of face.
₅ ne	Abducent nucleus	Lower pons	GSE GSA*	Lateral movement of eyeball Proprioceptive
₽	1 Motor nucleus	Lower pons	BE/SVE	Facial expressions, elevation of hyoid
О		Lower pons	SVA	Taste, anterior two-thirds tongue
oks	<ol> <li>Superior salivatory nucleus</li> <li>Lacrimatory nucleus</li> </ol>	Lower pons Lower pons	GVE GVE GSA	Secretomotor to submandibular and sublingual salivary glands Secretomotor to lacrimal gland, nasal and palatal glands, etc. Proprioceptive
VIII cochlear	Two cochlear nuclei, dorsal and ventral	Junction of medulla and pons	SSA	Hearing
O Vestibular	Four vestibular nuclei, superior, spinal, medial and lateral	,,	SSA	Equilibrium of head
com	<ol> <li>Nucleus ambiguus</li> <li>Inferior salivatory nucleus</li> <li>Nucleus of tractus solitarius</li> </ol>	Medulla "	BE/SVE GVE SVA GVA* GSA*	Elevation of larynx Secretomotor to parotid gland Taste from posterior one-third of tongue Sensations from mucous membrane of pharynx and posterior one-third of tongue go to dorsal nucleus of vagus and spinal nucleus of V nerve Proprioceptive
X and cranial part of XI	1 Nucleus ambiguus 2 Dorsal nucleus of vagus	Medulla ,,	BE/SVE GVE GVA	Movements of palate, pharynx and larynx distributed through to X Motor and secretomotor to bronchial tree and gut; inhibitory to heart Sensations from viscera
	3 Nucleus of tractus solitarius	2	SVA. GSA*	Taste from posterior most part of tongue and epiglottis Sensations from the skin of external ear go to the spinal nucleus of V nerve
Spinal part of XI	Spinal nucleus of accessory nerve	Spinal cord, CI-5 segments	BE/SVE	Sternocleidomastoid and trapezius
≅x	Hypoglossal nucleus	Medulla	GSE GSA	Movements of tongue Proprioceptive

GSE = general somatic efferent; BE = branchial efferent; GVE = general visceral efferent; GVA = general visceral afferent; SVA = special visceral afferent; GSA = special somatic afferent.

\* These components do not have corresponding nuclei and terminate in the nuclei of different nerves.





- b. From the posterior one-third of the tongue through the glossopharyngeal nerve (IX) including the circumvallate papillae in its middle part.
- c. From the posteriormost part of the tongue and from the epiglottis through the vagus (X) nerve in its inferior part.

#### **General Somatic Afferent Nuclei**

These are all related to the trigeminal nerve.

- 1 The main or superior sensory nucleus of the trigeminal nerve lies in the upper part of the pons (Fig. 24.1).
- 2 The *spinal nucleus of the trigeminal nerve* descends from the main nucleus into the medulla. It reaches the upper two segments of the spinal cord (Fig. 24.4b).
- 3 The mesencephalic nucleus of the trigeminal nerve extends upwards from the main sensory nucleus into the midbrain.

These nuclei receive the following fibres:

- a. Exteroceptive sensations (touch, pain, temperature) from the skin of the face, through the trigeminal nerve; and from a part of the skin of the auricle through the vagus (auricular branch) and through the facial nerve.
- b. Proprioceptive sensations from muscles of mastication reach the mesencephalic nucleus through the trigeminal nerve. The nucleus is also believed to receive proprioceptive fibres from the ocular, facial and lingual muscles, teeth and temporomandibular brain joint.

#### **Special Somatic Afferent Nuclei**

- 1 The *cochlear nuclei* (dorsal and ventral) that receive impulses of hearing through the cochlear nerve.
- 2 The *vestibular nuclei* (superior, spinal, medial and lateral) that receive fibres from the semicircular

canals, the utricle and the saccule through the vestibular nerves (Table 24.1).

#### Special Features

Muscles of facial expression of lower face are supplied only from contralateral motor cortex.

The muscles of upper face are supplied both from ipsilateral and contralateral motor cortex (Fig. 24.5a).

Cranial part of nucleus ambiguus gives fibres to IX, X and cranial root of XI nerve. The caudal part of this nucleus gives fibres to spinal root of XI nerve (Fig. 24.5b).

The genioglossus muscle of the tongue receives fibres from contralateral motor cortex only. Rest of the muscles of the tongue receive from both ipsilateral cortex and contralateral motor cortex (Fig. 24.5c).

#### FIRST CRANIAL NERVE

#### **OLFACTORY (SMELL) PATHWAY**

It belongs to special visceral afferent column.

#### Receptors and the First Neuron

- 1 The *olfactory cells* (16–20 million in man) are bipolar neurons. They lie in the olfactory part of the nasal mucosa, and serve both as receptors as well as the first neurons in the olfactory pathway.
- 2 The *olfactory* nerves, about 20 in number, represent central processes of the olfactory cells.

#### **Second Neuron**

The mitral and tufted cells in the olfactory bulb give off fibres that form the *olfactory tract* and reach the primary olfactory areas (Fig 24.6).

These are located in the primary olfactory cortex which includes the anterior perforated substance, and several small masses of grey matter around it like periamygdaloid and prepiriform area.



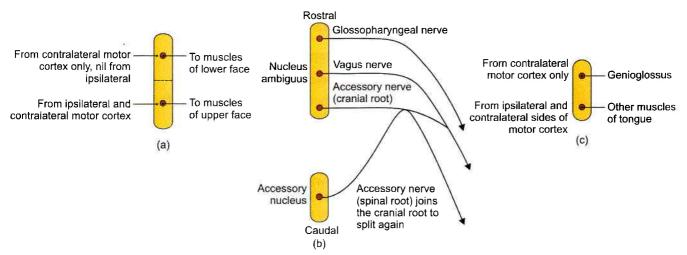

Figs 24.5a to c: (a) Nucleus of facial nerve, (b) nucleus ambiguus, and (c) nucleus of hypoglossal nerve



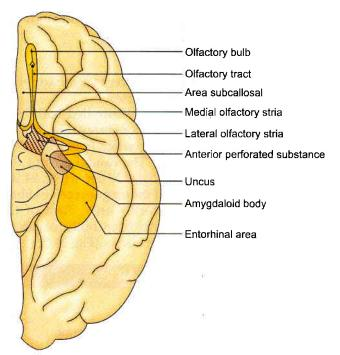

Fig. 24.6: Inferior view of brain showing olfactory areas

#### **Fourth Neuron**

Fibres arising in the primary olfactory cortex go to the secondary olfactory cortex (entorhinal area) located in the uncus and anterior part of the parahippocampal gyrus. Smell is perceived in both the primary and secondary olfactory areas (Fig. 24.6).

Some impulses from uncus travel via medial forebrain bundle and reticular formation to dorsal nucleus of vagus and salivatory nuclei in medulla oblongata, where these may increase or decrease gastric secretion according to type of smell (Fig. 24.7).

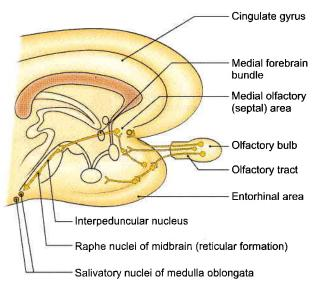

Fig. 24.7: Some connections of olfactory cortical areas

Olfactory afferent pathway comprises only two neurons. The fibres reach the cerebral cortex without synapsing in any of the thalamic nuclei.

#### CLINICAL ANATOMY

- Anosmia: Loss of olfactory fibres with ageing.
- Sense of smell is tested separately in each nostril.
- Allergic rhinitis causes temporary olfactory impairment.
- Head injury: Olfactory bulbs may be torn away from olfactory nerves as these pass through fractured cribriform plate of ethmoid leading to anosmia. Such a fracture may also cause CSF rhinorrhoea, i.e. CSF leakage through the nose.
- Abscess of frontal lobe of brain or meningioma in the anterior cranial fossa may press on the olfactory bulb or olfactory tract resulting in anosmia.
- Uncinate fits: Lesion of lateral olfactory area may cause temporal lobe epilepsy or uncinate fits.
   These fits are of imaginary disagreeable odors with involvement of tongue and lips.

#### SECOND CRANIAL NERVE

#### **HUMAN VISION**

Human vision is binocular, though one sees with both the eyes, the inverted images formed are seen as one and straight only (Fig. 24.8).

Human vision is stereoscopic, i.e. one sees height, width and thickness of the object.

Human vision is colored, one sees different colours put up by nature.

When one looks at an object, both eyes are focused on it. Right eye sees a little additional of right side whereas left eye sees a little additional of left side of the object. These visions are monocular visions. Main part is the binocular vision.

#### **OPTIC PATHWAYS**

#### Field of Vision

There is a temporal field of vision and a nasal field of vision.

Field of vision are also upper and lower. So there are four fields on each side.

Upper temporal, lower temporal, upper nasal and lower nasal.

Most importantly there is a macular vision which is the most acute or sharp and coloured vision.

Nasal fields are smaller than the temporal fields.

Larger right temporal and smaller right nasal fields of vision fuse to form right part of binocular field.



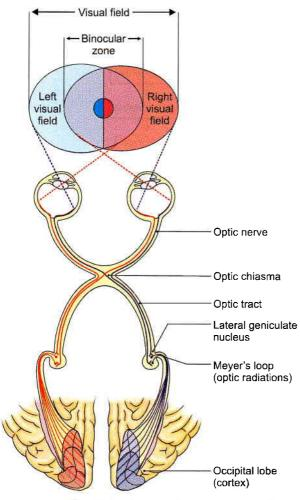

Fig. 24.8: Visual pathways

Left halves of field of vision, i.e. larger temporal half and smaller nasal half of left field of vision form left half of binocular field (*see* Fig. 12.12).

Retina: In human the eyeballs are placed medially, with the nose intervening. Retina is also divided into temporal and nasal parts and each is further subdivided into upper and lower parts. Macula lutea lies in the centre of the posterior part of the retina.

Light rays travel in a straight line. Temporal field is seen by nasal hemiretina and vice versa. Both these hemiretinae include half part of macula each.

The small right monocular field is seen by the anterior part of the right nasal hemiretina. Similarly, the left monocular field is appreciated by the anterior part of the left nasal hemiretina. Binocular field is seen by both the eyes in the corresponding parts of retina.

Fibres from the nasal parts of the two retinae decussate to form the optic chiasma and travel to the contralateral side in the optic tract. Fibres from the temporal hemiretinae continue ipsilaterally in the optic tract.

Right optic tract carries the fibres of the right temporal hemiretina and the left nasal hemiretina and

vice versa. Macular fibres lie in the central part of optic tract, upper retinal fibres project downwards and lower retinal fibres project upwards.

#### Retina

It is described in Chapter 19.

#### **Optic Nerve**

Optic nerve is made up of axons of ganglion cells of the retina. In a strict sense, the optic nerve is not a peripheral nerve because its fibres have no neurilemmal sheaths. It is a tract. Its fibres have no power of regeneration. The nerve is described in Chapter 13.

#### **Optic Chiasma**

In the chiasma, the nasal fibres (i.e. fibres of the optic nerve arising in the nasal, or medial half of the retina) including those from the nasal half of the macula, cross the midline and enter the opposite optic tract. The temporal (lateral) fibres pass through the chiasma to enter the optic tract of the same side (Fig. 24.8).

#### **Optic Tract**

Each optic tract winds round the cerebral peduncle of the midbrain. Near the lateral geniculate body, it divides into lateral and medial roots. The lateral root is thick and terminates in the lateral geniculate body. A few of its fibres pass to the superior colliculus, the pretectal nucleus and the hypothalamus. The medial root is believed to contain the supraoptic commissural fibres.

Each optic tract contains temporal fibres of retina of the same side and nasal fibres of the opposite side.

#### Lateral Geniculate Body

Lateral geniculate body receives the lateral root of the optic tract. Medially, it is connected to the superior colliculus, and laterally, it gives rise to the optic radiation.

The cells in this body are arranged in six layers. Layers 2, 3, 5 receive ipsilateral fibres, and layers 1, 4, 6 receive contralateral fibres.

#### **Optic Radiation** (geniculocalcarine tract)

Optic radiation begins from the lateral geniculate body, passes through the retrolentiform part of internal capsule, and ends in the visual cortex (Fig. 24.8).

#### **Visual Cortex**

The optic radiation terminate in the striate area where the colour, size, shape, motion, illumination and transparency are appreciated separately. Objects are identified by integration of these perceptions with past experience stored in the parastriate and peristriate areas 18, 19.



Flow chart 24.2: Accommodation reflex

Read a film magazine

Optic nerve

Optic chiasma

Optic tract

The area of the visual cortex that receives impulses from the macula is relatively much larger than the part related to the rest of the retina.

#### **REFLEXES**

These are: (1) pupillary light reflex (Fig. 24.9 and Flow chart 24.1), (2) accommodation reflex (Fig. 24.10 and Flow chart 24.2), (3) dilation of pupil (Flow chart 24.3), (4) corneal/conjunctival reflex (Fig. 24.11 and Flow chart 24.4), (5) visual body reflex (Fig. 24.12 and Flow chart 24.5).

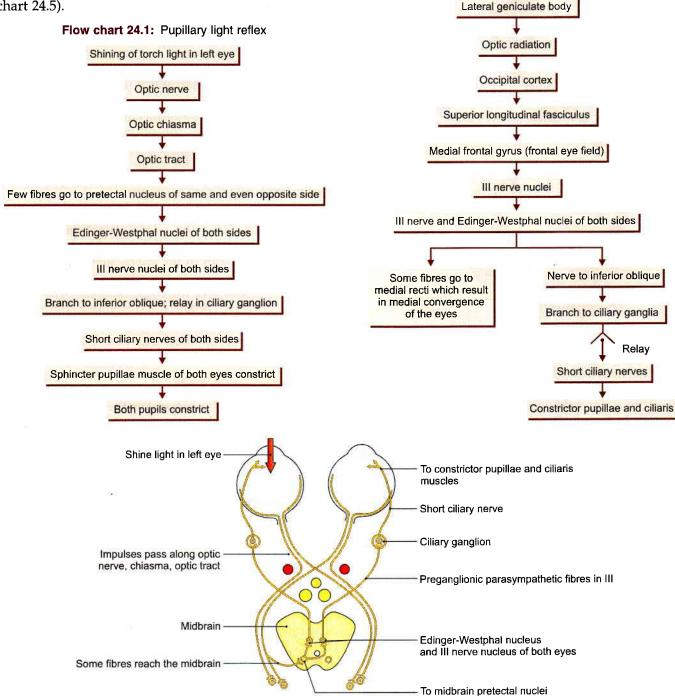

Fig. 24.9: Pupillary light and consensual light reflex

mebooksfree.com



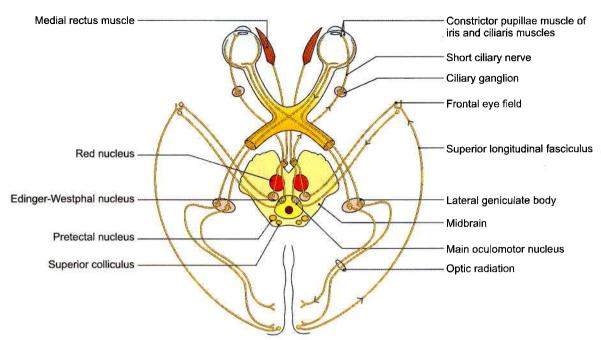

Fig. 24.10: Accommodation reflex

Flow chart 24.3: Dilation of pupil



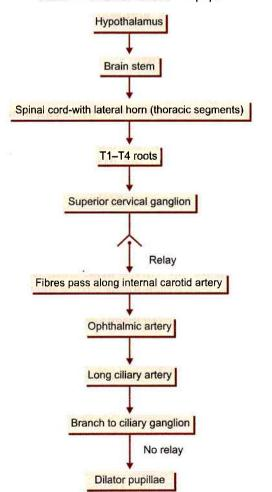

Flow chart 24.4: Corneal/conjunctival reflex



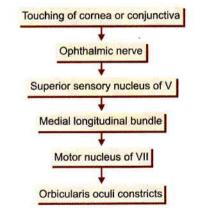

Flow chart 24.5: Visual body reflex





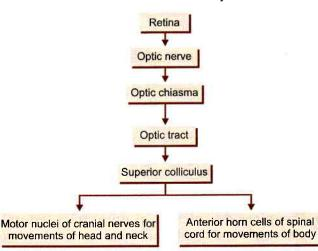

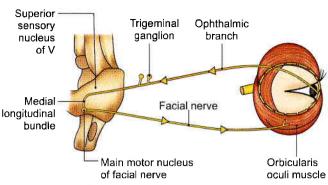

Fig. 24.11: Corneal/conjunctival reflex

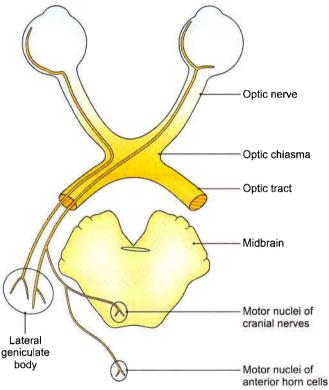

Fig. 24.12: Visual body reflex

#### CLINICAL ANATOMY

- Lesion in retina leads to scotoma, that is certain points may become blind spots.
- Loss of vision in one half (left or right) of visual field is called hemianopia.
  - If the defect is in same halves of both eyes, it is called homonymous. If defect is in different halves, it is called heteronymous.
- Optic nerve damage results in complete blindness of that eye (Fig. 24.13).
- Optic chiasma lesion if central will lead to bitemporal hemianopia, but if peripheral on both sides will lead to binasal hemianopia (Fig. 24.13).
- Complete destruction of optic tract, lateral geniculate body, optic radiation or visual cortex

- of one side results in loss of the opposite half of field of vision.
- A lesion on the right optic tract leads to left homonymous hemianopia (left half of field of vision).
- *Papilloedema*: Results due to increased intracranial pressure. It leads to swelling of optic disc due to blockage of tributaries of the retinal veins.
- Optic neuritis: Lesion of optic nerve that results in decrease of visual acuity. Optic disc appears pale and smaller. Methyl alcohol is a usual toxic chemical leading to blindness.
- Argyll-Robertson pupil: In this condition. The accommodation reflex is present but the light reflex is absent. The pretectal area is affected (see Fig. 25.14).

#### THIRD CRANIAL NERVE

#### OCULOMOTOR NERVE

This is the third cranial nerve. It is distributed to the extraocular as well as the intraocular muscles. Since it is a somatic motor nerve, it is in series with the IV, VI and XII cranial nerves, and also with the ventral root of spinal nerves.

#### **Functional Components**

- **1** General somatic efferent, for movements of the eyeball (Fig. 24.14).
- **2** General visceral efferent or parasympathetic, for contraction of pupil and accommodation.
- **3** General somatic afferent column carries proprioceptive fibres from the extraocular muscles to mesencephalic nucleus of V.

#### **Nucleus**

The oculomotor nucleus is situated in the ventromedial part of central grey matter of midbrain at the level of superior colliculus. The fibres for the constrictor pupillae and for the ciliaris arise from the Edinger-Westphal nucleus which forms part of the oculomotor nuclear complex.

Ventrolaterally, it is closely related to the medial longitudinal bundle.

The nucleus is connected:

- a. To the pyramidal tracts of both sides which form the supranuclear pathway of the nerve.
- b. To the pretectal nuclei of both sides for the light reflex.
- c. To the fourth, sixth and eighth nerve nuclei by medial longitudinal bundle for coordination of the eye movements.
- d. To the tectobulbar tract for visuoprotective reflexes.

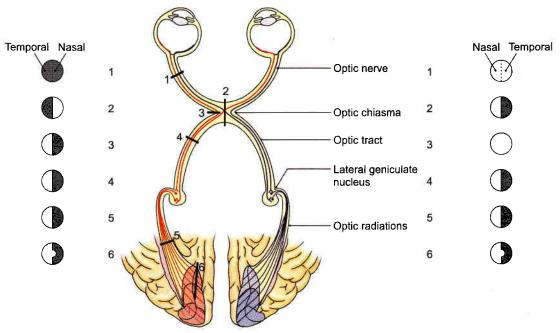

Fig. 24.13: Field defects associated with lesion of visual pathway. 1. Blindness of left eye, 2. bitemporal hemianopia, 3. left nasal hemianopia, 4. right homonymous hemianopia with macular involvement, 5. right homonymous hemianopia, and 6. right homonymous hemianopia with macular sparing

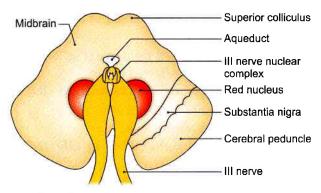

Fig. 24.14: Third cranial nerve and its nucleus

#### **Course and Distribution**

- 1 In their *intraneural course*, the fibres arise from the nucleus and pass ventrally through the tegmentum, red nucleus and substantia nigra.
- **2** At the base of the brain, the nerve is attached to the oculomotor sulcus on the medial side of the crus cerebri (Fig. 24.1).
- 3 The nerve passes between the superior cerebellar and posterior cerebral arteries, and runs forwards in the interpeduncular cistern, on the lateral side of posterior communicating artery to reach the cavernous sinus (Fig. 24.15).

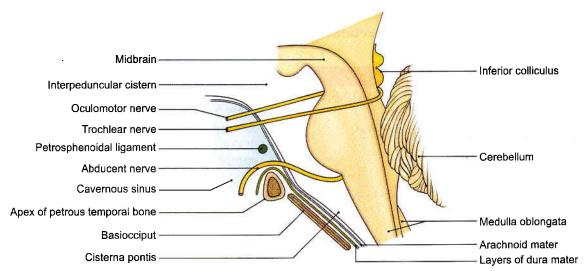

Fig. 24.15: Scheme to show the precavernous courses of the third, fourth and sixth cranial nerves



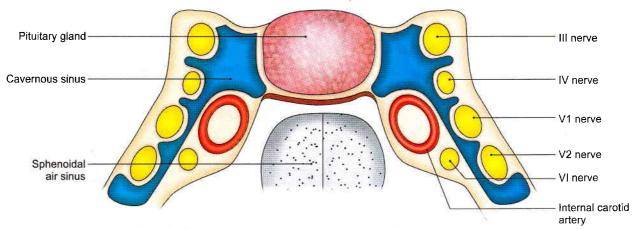

Fig. 24.16: Course of III, IV, V and VI nerves in the cavernous sinus

- 4 The nerve *enters the cavernous sinus* (Fig. 24.16) by piercing the posterior part of its roof on the lateral side of the posterior clinoid process. It descends to the lateral wall of the sinus where it lies above the trochlear nerve. In the anterior part of the sinus, the nerve divides into upper and lower divisions.
- 5 The two divisions of the nerve *enter the orbit* through the middle part of the superior orbital fissure. In the fissure, the nasociliary nerve lies in between the two divisions while the abducent nerve lies inferolateral to them.
- 6 *In the orbit*, the smaller upper division ascends on the lateral side of optic nerve, and supplies the superior rectus and part of the levator palpebrae superioris. The larger, lower, division divides into three branches for the medial rectus, the inferior rectus and the inferior oblique. The nerve to the inferior oblique is the longest of these. It gives off the parasympathetic root to the ciliary ganglion and then supplies the inferior oblique muscle (Fig. 24.17).

All branches enter the muscles on their ocular surfaces except that for the inferior oblique which enters its posterior border.

Figures 24.18 and 24.19 show the actions of extraocular muscles.

#### CLINICAL ANATOMY

- Complete and total paralysis of the third nerve results in:
  - a. Ptosis, i.e. drooping of the upper eyelid.
  - b. Lateral squint
  - c. Dilatation of the pupil (Fig. 24.20)
  - d. Loss of accommodation
  - e. Slight proptosis, i.e. forward projection of the eye.
  - f. Diplopia or double vision.
- Ptosis or drooping of upper eyelid due to paralysis of voluntary part of levator palpebrae superioris muscle.

- Pupillary light reflex in affected eye is absent.
- Dilatation of pupil due to paralysis of parasympathetic fibres to sphincter pupillae muscle
- Eyeball gets turned downwards and laterally due to unopposed action of lateral rectus and superior oblique muscles.
- Loss of accommodation due to paralysis of ciliary muscles.
- Pupil dilates and becomes fixed to light.

Features are:

Light shown in affected right eye (Fig. 24.21):

- No light reflex in affected eye.
- Consensual light reflex in normal eye/left eye.

Light shown in normal eye:

- Light reflex in normal eye.
- No consensual light reflex in affected eye (Fig. 24.22).
- A midbrain lesion causing contralateral hemiplegia and ipsilateral paralysis of the third nerve is known as Weber's syndrome (see Fig. 25.14).
- Supranuclear paralysis of the third nerve causes loss of conjugate movement of the eyes.
- Compression of III nerve: Compression of III nerve due to extradural haematoma causes dilatation of pupil. Parasympathetic fibres lying superficial get affected first. Pupil dilates on affected side and there is little response to light.
- Aneurysm of posterior cerebral or superior cerebellar artery: Aneurysm of any of these two arteries may compress III nerve as it passes between them.

#### FOURTH CRANIAL NERVE

#### TROCHLEAR NERVE

This is the fourth cranial nerve. It supplies only the superior oblique muscle of the eyeball (Fig. 24.23).

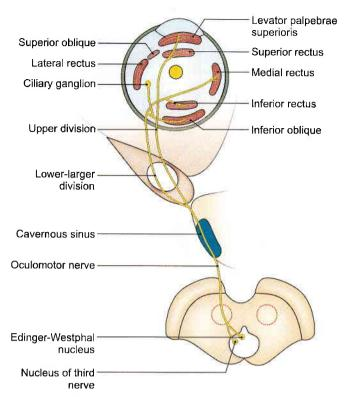

Fig. 24.17: The origin, course and the distribution of oculomotor nerve. Superior oblique and lateral rectus also seen

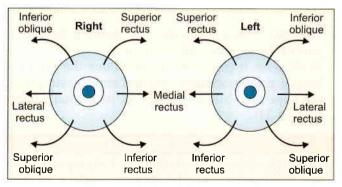

Fig. 24.18: Action of individual extraocular muscle. Arrows indicate direction of movement

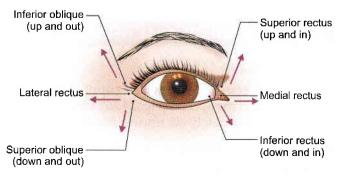

Fig. 24.19: Movements in the six different directions

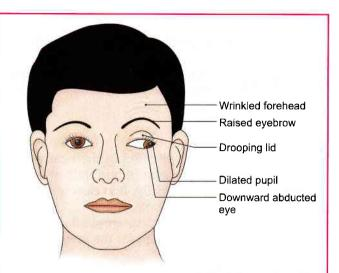

Fig. 24.20: Paralysis of left third nerve

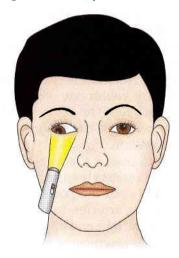

Fig. 24.21: Paralysis of right third nerve as tested by light reflex in the right eye

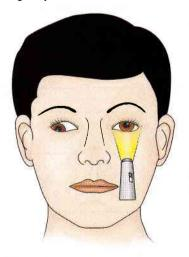

Fig. 24.22: Paralysis of right third nerve. Confirmed as tested from left eye for consensual light reflex in right eye



#### **Functional Components**

- 1 General somatic efferent, for lateral movement of the eyeball.
- 2 The general somatic afferent, for proprioceptive impulses from the muscle to the mesencephalic nucleus of V nerve.

#### **Nucleus**

The trochlear nucleus is situated in the ventromedial part of the central grey matter of midbrain at the level of inferior colliculus. Ventrally, it is closely related to the medial longitudinal bundle.

The connections of the nucleus are similar to those of the oculomotor nucleus, except for the pretectal nuclei.

#### **Course and Distribution**

- 1 In its *intraneural course*, the nerve runs dorsally round the central grey matter to reach the upper part of the superior or anterior medullary velum where it decussates with the opposite nerve to emerge on the opposite side (Fig. 24.23).
- 2 Surface attachment. Trochlear nerve is attached to the superior medullary velum one on each side of the frenulum veli just below the inferior colliculus. It is the only cranial nerve which emerges on the dorsal aspect of the brainstem (Fig. 24.1).
- 3 The nerve winds round the superior cerebellar peduncle and the cerebral peduncle just above the pons. It passes between the posterior cerebral and superior cerebellar arteries to appear ventrally between the temporal lobe and upper border of pons.
- 4 The nerve *enters the cavernous sinus* by piercing the posterior corner of its roof. Next it runs forwards in the lateral wall of cavernous sinus between the oculomotor and ophthalmic nerves. In the anterior part of sinus, it crosses over the oculomotor nerve (Fig. 24.16).

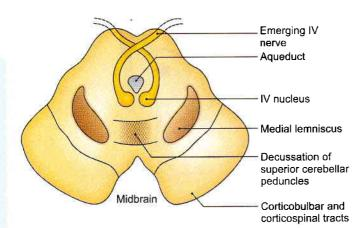

Fig. 24.23: Emerging fibres of trochlear nerves with their nuclei

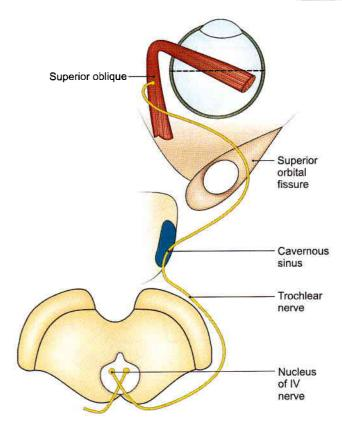

Fig. 24.24: The origin, course and the distribution of the trochlear nerve

- 5 Trochlear nerve *enters the orbit* through the lateral part of the superior orbital fissure.
- 6 In the orbit, it passes medially, above the origin of levator palpebrae superioris and ends by supplying the superior oblique muscle on its orbital surface (Fig. 24.24).

#### CLINICAL ANATOMY

- When trochlear nerve is damaged, diplopia occurs on looking downwards; vision is single so long as the eyes look above the horizontal plane.
- Paralysis of the trochlear nerve results in:
  - a. Defective depression of the adducted eye.
  - b. Diplopia (Fig. 24.25).

#### SIXTH CRANIAL NERVE

#### ABDUCENT NERVE

It is the sixth cranial nerve which supplies the lateral rectus muscle of the eyeball (Fig. 24.26). One nerve fibre supplies approximately six muscle fibres.

#### **Functional Components**

**1** General somatic efferent, for lateral movement of the eyeball.







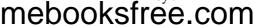

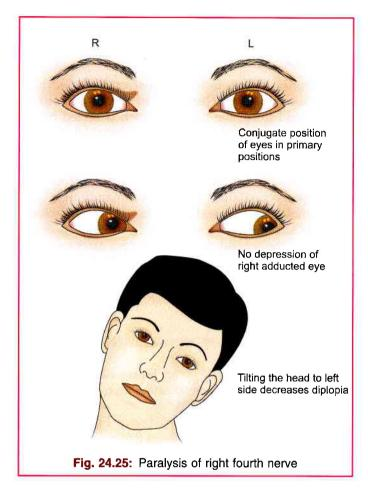

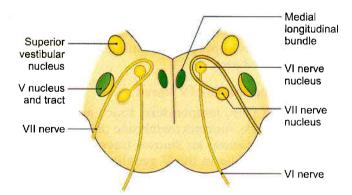

Fig. 24.26: VI nerve with its nucleus. It includes unusual course of VII nerve

**2** The general somatic afferent, for proprioceptive impulses from the muscle to the mesencephalic nucleus of V nerve.

#### **Nucleus**

Abducent nucleus is situated in the upper part of the floor of fourth ventricle in the lower pons, beneath the facial colliculus. Ventromedially, it is closely related to the medial longitudinal bundle.

Connections of the nucleus are similar to those of the third nerve, except for the pretectal nuclei.

#### **Course and Distribution**

- 1 In their *intraneural course*, the fibres of the VI nerve run ventrally and downwards through the trapezoid body, medial lemniscus and basilar part of pons to reach the lower border of the pons (*see* Fig. 25.7).
- 2 The nerve is attached to the lower border of the pons, opposite the upper end of the pyramid of the medulla (Fig. 24.1).
- 3 The nerve then runs upwards, forwards and laterally through the cisterna pontis and usually dorsal to the anterior inferior cerebellar artery to reach the cavernous sinus.
- 4 The abducent nerve *enters the cavernous sinus* by piercing its posterior wall at a point lateral to the dorsum sellae and superior to the apex of the petrous temporal bone. As the nerve crosses the superior border of the petrous temporal bone, it passes beneath the petrosphenoidal ligament, and bends sharply forwards. In the cavernous sinus, at first it lies lateral to the internal carotid artery and then inferolateral to it (Figs 24.15 and 24.16).
- 5 The abducent nerve *enters the orbit* through the middle part of the superior orbital fissure. Here it lies inferolateral to the oculomotor and nasociliary nerves (Fig. 24.27).
- 6 *In the orbit,* the nerve ends by supplying only the lateral rectus muscle. It enters the ocular surface of the muscle (Fig. 24.28).

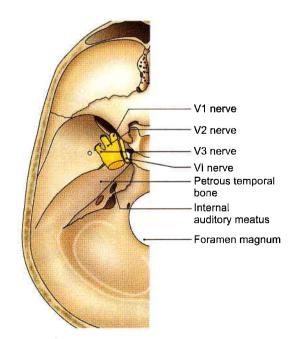

Fig. 24.27: V1 nerve about to enter the superior orbital fissure



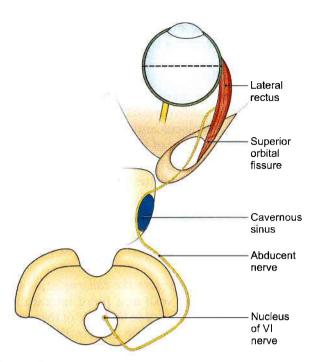

Fig. 24.28: The origin, course and distribution of the abducent nerve

#### **CLINICAL ANATOMY**

- Sixth nerve paralysis is one of the commonest false localizing signs in cases with raised intracranial pressure. Its susceptibility to such damage is due to its long course in the cisterna pontis, to its sharp bend over the superior border of petrous temporal bone and the downward shift of the brainstem towards the foramen magnum produced by raised intracranial pressure.
- Sixth nerve paralysis causes failure of abduction of the affected eye (Fig. 24.29).
- Diplopia occurs due to paralysis of right lateral rectus muscle.



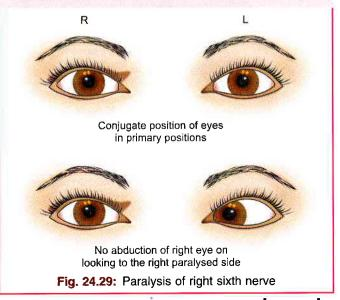

#### FIFTH CRANIAL NERVE

#### TRIGEMINAL NERVE

Fifth cranial nerve is the largest cranial nerve. It comprises three branches, two of which are purely sensory and third, the largest branch is mixed nerve. Trigeminal nerve is the nerve of first brachial arch.

Branches of this nerve provide sensory fibres to the four parasympathetic ganglia associated with cranial outflow of parasympathetic nervous system. These are ciliary, pterygopalatine, otic and submandibular.

Ophthalmic, the first division carries sensory fibres from the structures derived from frontonasal process. Maxillary, the second division conveys afferent fibres from structures derived from maxillary process. Mandibular, the third mixed division carries sensory fibres derives from mandibular process.

#### **Nuclear Columns**

- 1 *General somatic afferent column*: This column has three nuclei. These are:
  - a. *Spinal nucleus of V nerve*: Fibres conveying pain and temperature sensations from most of the face area relay here (Fig. 24.30).
  - b. *Superior sensory nucleus of V nerve*: Fibres carrying touch and pressure relay in this nucleus.
  - c. *Mesencephalic nucleus*: This nucleus extends in the midbrain. It receives proprioceptive impulses from muscles of mastication, temporomandibular joint and teeth.
- **2** Branchial efferent column: The nucleus of V nerve is situated at the level of upper pons. The fibres of the motor nucleus supply eight muscles derived from first branchial arch.

#### Sensory Components of V Nerve

Sensations of pain, temperature, touch and pressure from skin of face, mucous membrane of nose, most of the tongue, paranasal air sinuses travel along axons. Their cell bodies lie in the V ganglion (Fig. 24.31) or

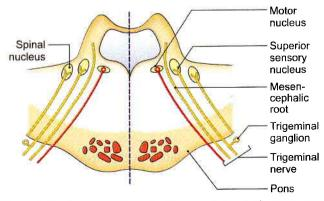

Fig. 24.30: Nuclei of trigeminal nerve at level of upper pons

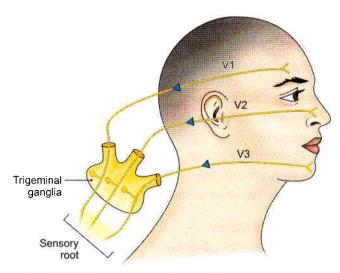

Fig. 24.31: Trigeminal ganglia and three of its branches

semilunar ganglion or Gasserian ganglion. This ganglion is equivalent to the spinal ganglia of other nerves. It lies at the apex of petrous temporal bone in a dural cave, the Meckel's cave. Peripheral processes form the three nerves.

The central processes of V ganglion form sensory root. Some fibres ascend and other descend. Ascending fibres end in superior sensory nucleus. Descending fibres end in the spinal nucleus of V nerve.

Pain and temperature reach spinal nucleus. Touch and pressure sensations go to superior sensory nucleus (Fig. 24.32).

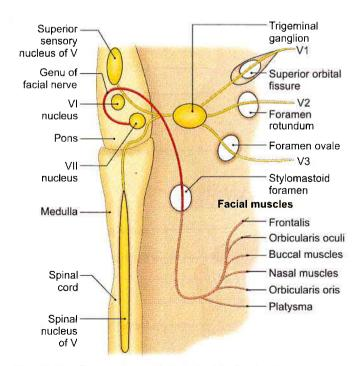

Fig. 24.32: Sensory input of trigeminal (yellow) and motor output of facial nerve (red)

Ophthalmic nerve fibres end in the inferior part, maxillary nerve fibres end in the middle part and mandibular nerve fibres terminate in the upper part of spinal nucleus.

According to another view, the ophthalmic fibres lie in the median part, maxillary fibres in the medial part and the mandibular fibres in the lateral part of the nucleus.

Proprioceptive fibres from muscles of mastication, extraocular muscles and facial muscles bypass V ganglion to reach unipolar cells of mesencephalic nucleus.

Axons of neurons of spinal nucleus, superior sensory nucleus and central processes of cells of mesencephalic nucleus cross to the opposite side and ascend as trigeminal lemniscus. The lemniscus ends in the ventral posteromedial nucleus of thalamus, where these fibres relay (*see* Fig. 23.13). The third neuron fibres end in areas 3, 1 and 2 of cerebral cortex.

#### **Motor Component for the Muscles**

The motor nucleus receives impulses from the right and left cerebral hemispheres, red nucleus and mesencephalic nucleus. Fibres of motor root supply four muscles of mastication (Fig. 24.33) and four other muscles are tensor veli palatini, tensor tympani, mylohyoid and anterior belly of digastric.

#### TRIGEMINAL NERVE/CRANIAL NERVE V

Cranial nerve V/trigeminal nerve comprise three branches, ophthalmic V1, maxillary V2 and mandibular V3 (Fig. 24.34).

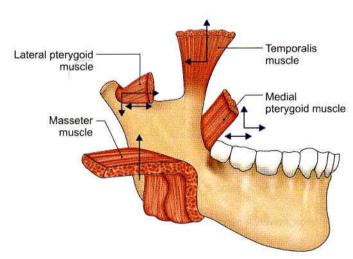

Fig. 24.33: Distribution of mandibular nerve to muscles of mastication. Arrow's show direction of movement at temporomandibular joint



#### **Ophthalmic Nerve Division**

Ophthalmic nerve is sensory. Its branches are:

#### Frontal

- 1 *Supratrochlear:* Upper eyelid, conjunctiva, lower part of forehead.
- **2** *Supraorbital:* Frontal air sinus, upper eyelid, forehead, scalp till vertex (Fig. 24.34).

#### Nasociliary

- 1 Posterior ethmoidal: Sphenoidal air sinus, posterior ethmoidal air sinuses.
- **2** *Long ciliary:* Sensory to eyeball.
- **3** Branch to ciliary ganglion.
- 4 *Infratrochlear*: Both eyelids, side of nose, lacrimal sac.
- **5** Anterior ethmoidal:
  - a. Middle and anterior ethmoidal sinuses
  - b. Medial internal nasal
  - c. Lateral internal nasal
  - d. External nasal: Skin of ala of vestibule and tip of nose.

#### Lacrimal

Lateral part of upper eyelid; conveys secretomotor fibres from zygomatic nerve to lacrimal gland.

#### **Maxillary Nerve Division**

#### In Middle Cranial Fossa

Meningeal branch

#### In Pterygopalatine Fossa

- 1 Ganglionic branches
- 2 Zygomatic:
  - a. Zygomaticotemporal
  - b. Zygomaticofacial
- 3 Posterior superior alveolar

#### In Infraorbital Canal

- 1 Middle superior alveolar
- 2 Anterior superior alveolar

Sensory

#### On Face

#### Infraorbital

- a. Palpebral
- b. Labial
- c. Nasal

Sensory areas by maxillary nerve are depicted in Fig. 24.35.

Sensory

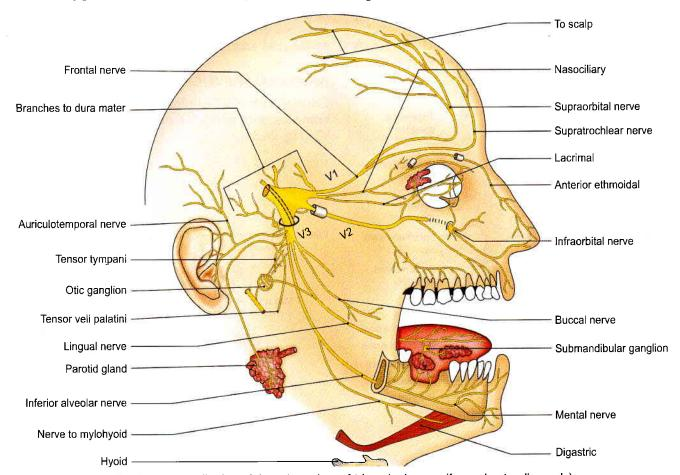

Fig. 24.34: Distribution of three branches of trigeminal nerve (for understanding only)

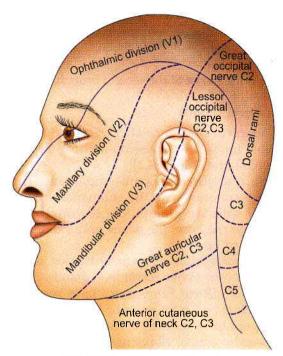

Fig. 24.35: Clinical testing of V nerve

#### Mandibular Nerve Division

#### Trunk

- 1 Meningeal
- 2 Nerve to medial pterygoid supplies:
  - a. Tensor veli palatini
  - b. Tensor tympani
  - c. Medial pterygoid.

#### Anterior Division

- 1 Deep temporal
- 2 Lateral pterygoid
- 3 Masseteric
- 4 Buccal—skin of cheek (Fig. 24.34).

#### Posterior Division

- 1 Auriculotemporal (Fig. 24.34):
  - a. Auricular
  - b. Superficial temporal
  - c. Articular to temporomandibular joint
  - d. Secretomotor to parotid gland.
- 2 Lingual—general sensation from anterior two-thirds of tongue.
- 3 Inferior alveolar—lower teeth, mental for skin of chin and nerve to mylohyoid:
  - a. Mylohyoid
  - b. Anterior belly of digastric.

#### CLINICAL ANATOMY

• Fifth cranial nerve subserves sensation from face and neighbouring areas. It also innervates the muscles of mastication (Fig. 24.33).

- Proprioceptive fibres terminate in mesencephalic nucleus.
- Light touch fibres end in the main sensory or superior sensory nucleus.
- Pain and temperature fibres terminate in nucleus of spinal tract of trigeminal.
- Motor fibres begin from the motor nucleus of trigeminal.
- The separate location of main sensory nucleus and spinal nucleus account for dissociated sensory loss, i.e. low pontine or medullary lesion will result in loss of pain and temperature sensation while light sensation is preserved.
- Low pontine, medullary and cervical lesions produce a characteristic 'onion skin' distribution of pin prick and temperature loss.
- An ascending lesion spares the muzzle area till last (openings of nose and mouth).
- Test with pin prick, temperature and light touch over each side of the whole face.
- The sensations in three branches of V nerve can be tested clinically.
- Brainstem lesion results in 'onion skin' pattern as shown in Fig. 24.36.
- Motor examination: Look for wasting or thinning of temporalis muscle. There may be 'hollowing out' of the temporal fossa.
- Ask the patient to press upper and lower teeth together and feel for temporalis and masseter muscles (Fig. 24.33).
- Ask patient to open the mouth. If pterygoid muscles are weak, the jaw would deviate to weak side as the normal muscles will push the jaw to the weak side.
- In injury to:
  - Ophthalmic nerve: There is loss of corneal blink reflex. This reflex is mediated by V1 which is afferent pathway and VII nerve which subserves as efferent pathway (Fig. 24.37).
  - *Maxillary nerve:* There is loss of sneeze reflex. This branch is the afferent path of sneeze reflex.
  - Mandibular nerve: There is loss of jaw jerk reflex (Fig. 24.38).
- Trigeminal neuralgia: The principal disease affecting sensory root of V nerve is characterized by attacks of severe pain in the area of distribution of maxillary or mandibular divisions. Maxillary nerve is most frequently involved.
- The trigeminal ganglion harbours the herpes zoster virus causing shingles in the distribution of the nerve.
- Flaccid paralysis of muscles of mastication in injury of mandibular nerve leading to decrease strength for biting.
- Hypoacusis, i.e. partial deafness to low pitched sounds due to paralysis of tensor tympani muscle.



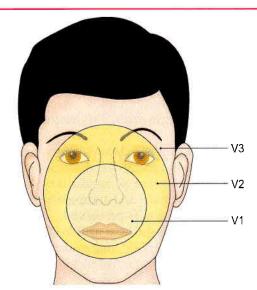

Fig. 24.36: Brain stem lesion of V nerve

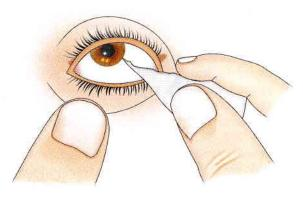

Fig. 24.37: Testing the corneal blink reflex

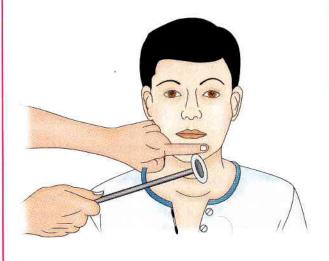

Fig. 24.38: Elicitation of jaw jerk reflex

#### SEVENTH CRANIAL NERVE

#### **FACIAL NERVE**

Facial nerve is the nerve of the second branchial arch.

#### **Functional Components**

- 1 Special visceral or *branchial efferent*, to muscles responsible for facial expression and for elevation of the hyoid bone (Table 24.1).
- 2 General visceral efferent or parasympathetic. These fibres are secretomotor to the submandibular and sublingual salivary glands, the lacrimal gland, and glands of the nose, the palate and the pharynx (Figs 24.4a and b).
- 3 *General visceral afferent* component carries afferent impulses from the above mentioned glands.
- 4 Special visceral afferent fibres carry taste sensations from the palate and from anterior two-thirds of the tongue except from vallate papillae.
- 5 General somatic afferent fibres probably innervate a part of the skin of the ear. The nerve does not give any direct branches to the ear, but some fibres may reach it through communications with the vagus nerve. Proprioceptive impulses from muscles of the face travel through branches of the trigeminal nerve to reach the mesencephalic nucleus of the nerve.

#### Nuclei

The fibres of the nerve are connected to four nuclei situated in the lower pons.

- 1 Motor nucleus or branchiomotor (Fig. 24.32).
- **2** Superior salivatory nucleus or parasympathetic.
- 3 Lacrimatory nucleus is also parasympathetic.
- 4 Nucleus of the tractus solitarius which is gustatory. It also receives afferent fibres from the glands (Figs 24.4b and 24.4c).

The motor nucleus lies deep in the reticular formation of the lower pons. The part of the nucleus that supplies muscles of the upper part of the face receives corticonuclear fibres from the motor cortex of both the right and left sides.

In contrast, the part of the nucleus that supplies muscles of the lower part of the face receive corticonuclear fibres only from the opposite cerebral hemisphere (Fig. 24.5a).

#### **Course and Relations**

The facial nerve is attached to the brainstem by two roots, motor and sensory. The sensory root is also called the *nervus intermedius* (Fig. 24.39).

The two roots of the facial nerve are attached to the lateral part of the lower border of the pons just medial to the eighth cranial nerve. The two roots run laterally

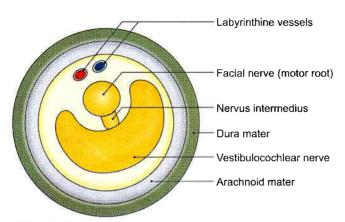

Fig. 24.39: Structures in the left internal acoustic meatus

and forwards, with the eighth nerve to reach the internal acoustic meatus.

In the meatus, the motor root lies in a groove on the eighth nerve, with the sensory root intervening (Fig. 24.39). Here the seventh and eighth nerves are accompanied by the labyrinthine vessels. At the bottom or fundus of the meatus, the two roots, sensory and motor, fuse to form a single trunk, which lies in the petrous temporal bone (Fig. 24.40).

Within the canal, the course of the nerve can be divided into three parts by two bends (Fig. 24.41).

The first part is directed laterally above the vestibule; the second part runs backwards in relation to the medial wall of the middle ear, above the promontory. The third part is directed vertically downwards behind the promontory.

The first bend at the junction of the first and second parts is sharp. It lies over the anterosuperior part of the promontory, and is also called the genu. The geniculate ganglion of the nerve is so called because it lies

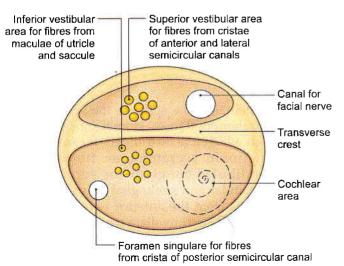

Fig. 24.40: Some features seen on the fundus of the left internal acoustic meatus

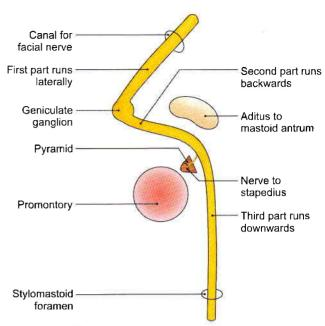

Fig. 24.41: Course of facial nerve

on the genu. The second bend is gradual, and lies between the promontory and the aditus to the mastoid antrum.

The facial nerve leaves the skull by passing through the stylomastoid foramen.

In its extracranial course, the facial nerve crosses the lateral side of the base of the styloid process. It enters the posteromedial surface of the parotid gland, runs forwards through the gland crossing the retromandibular vein and the external carotid artery. Behind the neck of the mandible, it divides into its five terminal branches which emerge along the anterior border of the parotid gland.

#### **Branches and Distribution**

- 1 Within the facial canal:
  - a. Greater petrosal nerve
  - b. The nerve to the stapedius
  - c. The chorda tympani (Fig. 24.42).
- **2** At its exit from the stylomastoid foramen:
  - a. Posterior auricular
  - b. Digastric
  - c. Stylohyoid.
- 3 Terminal branches within the parotid gland:
  - a. Temporal
  - b. Zygomatic
  - c. Buccal
  - d. Marginal mandibular
  - e. Cervical.
- 4 Communicating branches with adjacent cranial and spinal nerves.

Greater petrosal nerve—course has been traced in Flow chart 24.6.



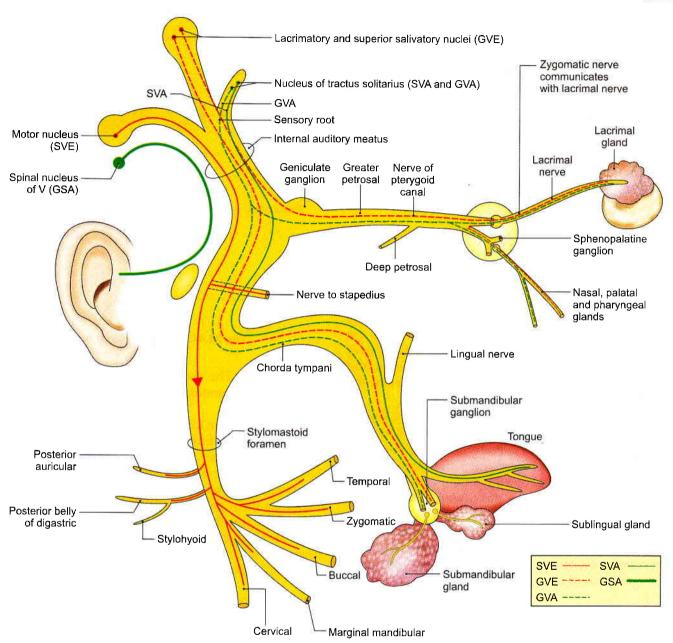

Fig. 24.42: Distribution of functional components of VII nerve

The *nerve to the stapedius* arises opposite the pyramid of the middle ear, and supplies the stapedius muscle. The muscle dampens excessive vibrations of the stapes caused by high-pitched sounds. In paralysis of the muscle, even normal sounds appear too loud and is known as *hyperacusis* (Fig. 24.42).

The *chorda tympani* arises in the vertical part of the facial canal about 6 mm above the stylomastoid foramen. It runs upwards and forwards in a bony canal. It enters the middle ear and runs forwards in close relation to the tympanic membrane. It leaves the middle ear by passing through the petrotympanic fissure. It

then passes medial to the spine of the sphenoid and enters the infratemporal fossa. Here it joins the lingual nerve through which it is distributed. It carries:

- a. Preganglionic secretomotor fibres to the submandibular ganglion for supply of the submandibular and sublingual salivary glands.
- b. Taste fibres from the anterior two-thirds of the tongue except circumvallate papillae.

The *posterior auricular nerve* arises just below the stylomastoid foramen. It ascends between the mastoid process and the external acoustic meatus, and supplies:

# mebooksfree.com



Flow chart 24.6: Tracing nerve supply of lacrimal gland



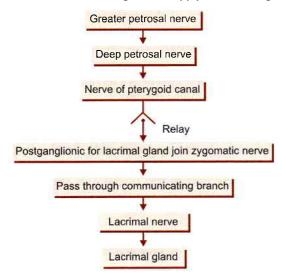

- a. Auricularis posterior
- b. Occipitalis
- c. Intrinsic muscles on the back of auricle.

The *digastric branch*, arises close to the previous nerve. It is short and supplies the posterior belly of the digastric.

The *stylohyoid branch*, arises with the digastric branch, is long and supplies the stylohyoid muscle.

The *temporal branches* cross the zygomatic arch and supply:

- a. Auricularis anterior
- b. Auricularis superior
- c. Intrinsic muscles on the lateral side of the ear
- d. Frontalis
- e. Orbicularis oculi
- f. Corrugator supercilii.

The *zygomatic branches* run across the zygomatic bone and supply the orbicularis oculi.

The *buccal branches* are two in number. The upper buccal branch runs above the parotid duct and the lower buccal branch below the duct. They supply muscles in that vicinity especially the buccinator.

The marginal mandibular branch runs below the angle of the mandible deep to the platysma. It crosses the body of the mandible and supplies muscles of the lower lip and chin (see Fig. 7.1).

The *cervical branch* emerges from the apex of the parotid gland, and runs downwards and forwards in the neck to supply the platysma (*see* Fig. 5.3).

Communicating branches. For effective coordination between the movements of the muscles of the first, second and third branchial arches, the motor nerves of the three arches communicate with each other. The facial nerve also communicates with the sensory nerves distributed over its motor territory.

#### Ganglia

The ganglia associated with the facial nerve are as follows.

- 1 The geniculate ganglion (Fig. 24.42) is located on the first bend of the facial nerve, in relation to the medial wall of the middle ear. It is a *sensory ganglion*. The taste fibres present in the nerve are peripheral processes of pseudounipolar neurons present in the geniculate ganglion.
- 2 The submandibular ganglion is a *parasympathetic* ganglion for relay of secretomotor fibres to the submandibular and sublingual glands. The preganglionic fibres come from the chorda tympani nerve (Table 24.2). It is described in Chapter 7.
- 3 The pterygopalatine ganglion is also a *para-sympathetic ganglion*. Secretomotor fibres meant for the lacrimal gland relay in this ganglion. The fibres reach the ganglion from the nerve to the pterygoid canal (Table 24.2). It is described in Chapter 15.

#### **CLINICAL ANATOMY**

- Bell's palsy: Sudden paralysis of facial nerve at the stylomastoid foramen, results in asymmetry of corner of mouth, inability to close the eye, disappearance of nasolabial fold and loss of wrinkling of skin of forehead on the same side (see Fig. 2.20).
- Lesion above the origin of chorda tympani nerve will show symptoms of Bell's palsy plus loss of taste from anterior two-thirds of tongue except vallate papillae (Fig. 24.43).
- Lesion above the origin of nerve to stapedius will cause symptoms 1, 2. It also causes hyperacusis.
- Lesions 1, 2 and 3 are lower motor neuron type. Upper motor neuron paralysis will not affect the upper part of face, i.e. orbicularis oculi, only lower half of opposite side of face is affected. The upper half of face has bilateral representation, whereas lower half has only contralateral representation (Fig. 24.5a).
- Facial nerve can be injured at any level during its course. Figure 24.43 shows symptoms according to level of injury of VII nerve.
  - Lower motor neuron paralysis of VII nerve causes paralysis of ipsilateral half of face, i.e. both upper quadrant and lower quadrant of same side as the injury.
  - Upper motor neuron paralysis of VII nerve results in paralysis of contralateral lower quadrant of face only.
- For clinical testing of the facial nerve, and for different types of facial paralysis—infranuclear (see Fig. 2.20) and for supranuclear (see Fig. 2.21).
- Facial nerve palsy in newborn: The mastoid process is absent in newborn and stylomastoid foramen



is superficial. Manipulation of baby's head during delivery may damage the VII nerve. This leads to paralysis of facial muscles especially the buccinator, required for sucking the milk.

- Crocodile tears syndrome: Lacrimation during eating occurs due to aberrant regeneration after trauma.
- In case of damage to facial nerve proximal to geniculate ganglia, regenerating fibres for submandibular salivary gland grow in endoneural sheaths of preganglionic secretomotor fibres supplying the lacrimal gland. That is why patient lacrimates while eating food.
- Ramsay-Hunt syndrome: Involvement of geniculate ganglia by herpes zoster results in this syndrome.
   It shows following symptoms:
  - a. Hyperacusis.
  - b. Loss of lacrimation.
  - c. Loss of sensation of taste in anterior two-third of tongue.
  - d. Bell's palsy and lack of salivation.
  - e. Vesicles on the auricle.

#### EIGHTH CRANIAL NERVE

#### **VESTIBULOCOCHLEAR NERVE**

This nerve comprises of hearing and vestibular parts. It belongs to special somatic afferent column (Table 24.2).

#### Pathway of Hearing

- 1 The first neurons of the pathway are located in the spiral ganglion. They are bipolar. Their peripheral processes innervate the spiral organ of Corti (Fig. 24.44), while central processes form the cochlear nerve (Fig. 24.45). This nerve terminates in the dorsal and ventral cochlear nuclei.
- 2 The second neurons lie in the dorsal and ventral cochlear nuclei. Most of the axons arising in these nuclei cross to the opposite side (in the trapezoid body) and terminate in the superior olivary nucleus. (many fibres end in the nucleus of trapezoid body or of the lateral lemniscus). Some fibres are uncrossed (Fig. 24.46).
- 3 The third neurons lie in the superior olivary nucleus. Their axons form the lateral lemniscus and reach the inferior colliculus.
- 4 The fourth neurons lie in the inferior colliculus. Their axons pass through the inferior brachium to reach the medial geniculate body. (Some fibres of lateral lemniscus reach the medial geniculate body without relay in the inferior colliculus.)
- 5 The fifth neurons lie in the medial geniculate body. Their axons form the auditory radiation, which passes through the sublentiform part of the internal capsule to reach the auditory area (Figs 24.47a and b) in the temporal lobe.

Ganglia	Sensory root	Sympathetic root	Secretomotor parasympathetic root	Motor root	Distribution
Ciliary ( <i>see</i> Fig. 13.11)	From nasociliary nerve	Plexus along ophthalmic artery	Edinger-Westphal nucleus →oculomotor nerve →nerve to inferior oblique	-	Ciliaris muscles Sphincter pupillae
Otic (see Fig. 6.15)	Branch from auriculotemporal nerve	Plexus along middle meningeal artery	Inferior salivatory nucleus →glosso-pharyngeal nerve → tympanic branch → tympanic plexus → lesser petrosal nerve	Branch from nerve to medial pterygoid	Secretomotor to parotid gland via auriculotemporal nerve Tensor veli palatini and tensor tympani via nerve to medial pterygoid (unrelayed)
	2 branches from maxillary nerve	Deep petrosal from plexus around internal carotid artery	Lacrimatory nucleus → nervus intermedius → facial nerve → geniculate ganglion → greater petrosal nerve + deep petrosal nerve = nerve of pterygoid canal	_	Mucous glands of nose, paranasal sinuses, palate, nasopharynx Some fibres pass through zygomatic nerve → zygomaticotemporal nerve — communicating branch to lacrimal nerve →lacrimal gland
Submandibular (see Fig. 7.10)	2 branches from lingual nerve	Branch from plexus around facial artery	Superior salivatory nucleus →facial nerve →chorda tympani → joins the lingual nerve	×	Submandibular, sublingual, and anterior lingual glands





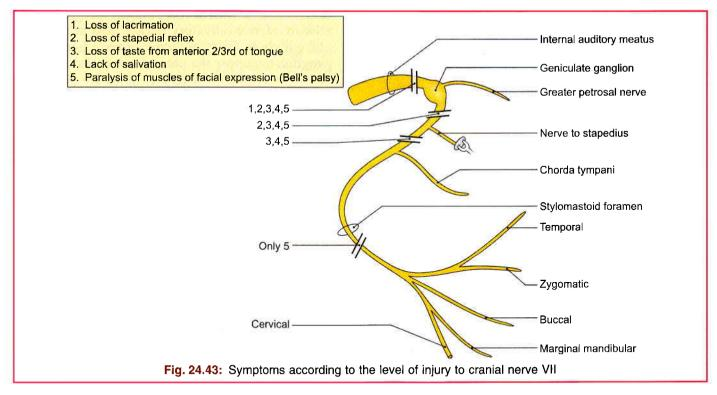

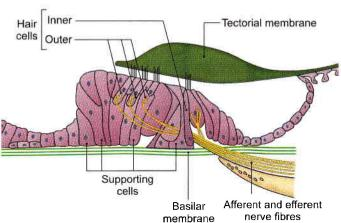

Fig. 24.44: Organ of Corti

#### **Vestibular Pathway**

The vestibular receptors are the maculae of the saccule and utricle (for static balance) (Fig. 24.48) and in the cristae of the ampullaris of semicircular ducts (for kinetic balance) (Fig. 24.49). Fibres from cristae of anterior and lateral semicircular canals and some fibres from the two maculae lie in superior vestibular area of internal acoustic meatus.

Fibres of crista of posterior semicircular canal lie in foramen singulare.

Most of the fibres from maculae of utricle and saccule lie in inferior vestibular area (Fig. 24.40).

These three nerve divisions are peripheral processes of bipolar neurons of the vestibular ganglion. This ganglion is situated in the internal acoustic meatus. The central processes arising from the neurons of the ganglion form the vestibular nerve which ends in the vestibular nuclei.

The second neurons in the pathway of balance lies in the vestibular nuclei (Fig. 24.45). These nuclei send fibres:

- a. To the archicerebellum through the inferior cerebellar peduncle (vestibulocerebellar tract).
- b. To the motor nuclei of the brain stem (chiefly of the III, IV, VI and XI nerves) through the medial longitudinal bundle (Fig. 24.50).
- c. To the anterior horn cells of the spinal cord through the vestibulospinal tract.

Through the vestibular pathway, the impulses arising in the labyrinth can influence the movements of the eyes, the head, the neck and the trunk.

#### **CLINICAL ANATOMY**

#### Deafness

Three types of hearing loss are seen:

- 1. Conductive deafness is the failure of sound waves to reach to the cochlea.
- Sensorineural deafness is the failure of production or transmission of action potential due to cochlear disease, cochlear nerve disease or defects in cochlear nerve central connections.
- 3. Cortical deafness is a bilateral or dominant posterior temporal lobe lesion. It results in a failure to understand spoken language even though hearing is preserved.

Section 2 Brain

### mebooksfree.com

P

- Vertigo: This is an illusion of rotatory movement due to disturbed orientation of the body in space.
   The patient feels that the environment is moving.
   It is due to disease of vestibular nerve.
- Tinnitis is a sensation of buzzing, ringing, hissing or singing quality. Tinnitis may be unilateral or bilateral; high or low pitch; continuous or intermittent.
- Meniere's syndrome is characterized by recurrent attacks of tinnitis, vertigo and hearing loss accompanied by a sensitivity to noises. It affects middle aged or older persons. In this condition, there is an increase in volume of endolymph.
- Acoustic neuroma is a slow growing benign tumor of neurolemmal cells. It causes an early loss of hearing.

#### **NINTH CRANIAL NERVE**

#### **GLOSSOPHARYNGEAL NERVE**

Glossopharyngeal is the ninth cranial nerve. It is the nerve of the third branchial arch.

It is motor to the stylopharyngeus. It is secretomotor to the parotid gland and gustatory to the posterior onethird of the tongue including the circumvallate papillae.

It is sensory to the pharynx, the tonsil, soft palate, the posterior one-third of the tongue, carotid body and carotid sinus.

#### **Functional Components**

1 Special visceral efferent (SVE) fibres arise in nucleus ambiguus and supply the stylopharyngeus muscle (Fig. 24.51).

- **2** General visceral efferent (GVE) fibres (preganglionic) arise in inferior salivatory nucleus and travel to the otic ganglion. Postganglionic fibres arising in the ganglion to supply the parotid gland (Table 24.2).
- 3 General visceral afferent (GVA) fibres are peripheral processes of cells in inferior ganglion of the nerve. These carry general sensations from the pharynx, palate, posterior one-third of tongue tonsil, carotid body and carotid sinus to the ganglion. The central processes convey these sensations to lower part of the nucleus of the solitary tract.

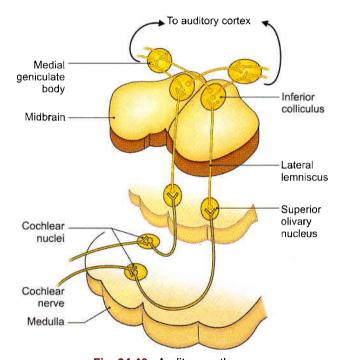

Fig. 24.46: Auditory pathway

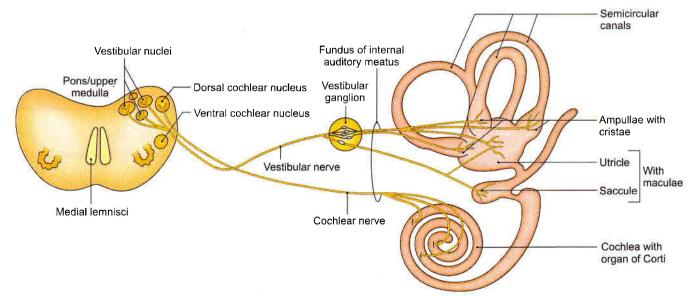

Fig. 24.45: Course of cochlear and vestibular nerves





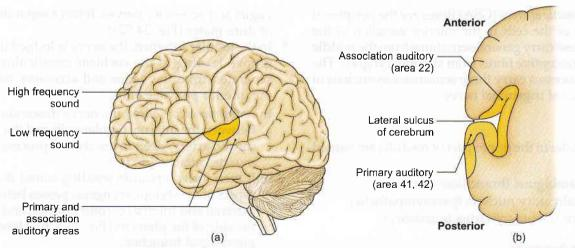

Figs 24.47a and b: Auditory cortex: (a) Posterior ramus of lateral sulcus, and (b) depth of lateral sulcus

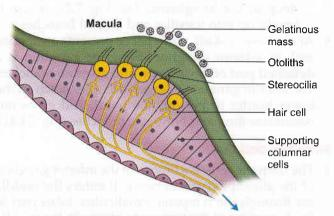

Fig. 24.48: Structure of the macula

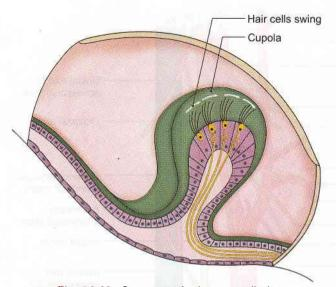

Fig. 24.49: Structure of crista ampullaris

4 Special visceral afferent (SVA) fibres are also peripheral processes of cells in the inferior ganglion. They carry sensations of taste from the posterior one-third of the tongue including circumvallate papillae to the

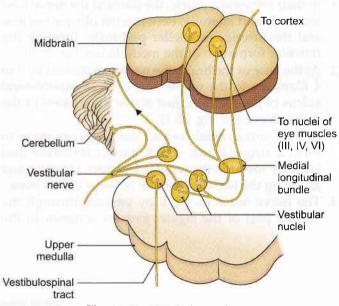

Fig. 24.50: Vestibular pathway

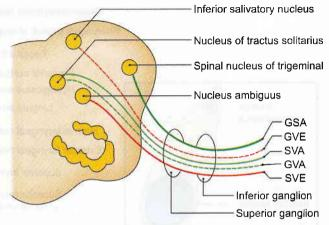

Fig. 24.51: Functional components and nuclei of IX nerve

inferior ganglion. The central processes convey these sensations to the nucleus of the solitary tract.



5 *General somatic afferent* (GSA) fibres are the peripheral processes of the cells in the inferior ganglion of the nerve. These carry general sensations from the middle ear, proprioceptive fibres from stylopharyngeus. The central processes carry these sensations to nucleus of spinal tract of trigeminal nerve.

#### Nuclei

The three nuclei in the upper part of medulla are named below:

- 1 Nucleus ambiguus (branchiomotor).
- 2 Inferior salivatory nucleus (parasympathetic).
- 3 Nucleus of tractus solitarius (gustatory).

#### **Course and Relations**

- 1 In their *intraneural course*, the fibres of the nerve pass forwards and laterally, between the olivary nucleus and the inferior cerebellar peduncle, through the reticular formation of the medulla (*see* Fig. 25.5).
- 2 At the base of the brain, the nerve is attached by 3 to 4 filaments to the upper part of the posterolateral sulcus of the medulla, just above the rootlets of the vagus nerve (*see* Fig. 25.1).
- 3 In their intracranial course, the filaments unite to form a single trunk which passes forwards and laterally towards the jugular foramen, crossing and grooving the jugular tubercle of the occipital bone.
- 4 The nerve *leaves the skull* by passing through the middle part of the *jugular foramen*, anterior to the

- vagus and accessory nerves. It has a separate sheath of dura mater (Fig. 24.52a).
- 5 In the jugular foramen, the nerve is lodged in a deep groove leading to the cochlear canaliculus, and is separated from the vagus and accessory nerves by the inferior petrosal sinus.

In its extracranial course, the nerve descends:

- Between the internal jugular vein and the internal carotid artery, deep to the styloid process and the muscles attached to it.
- b. It then turns forwards winding round the lateral aspect of the stylopharyngeus, passes between the external and internal carotid arteries, and reaches the side of the pharynx (Fig. 24.52b). Here it gives pharyngeal branches.
- c. It enters the submandibular region by passing deep to the hyoglossus (*see* Fig. 7.2), where it breaks up into tonsillar and lingual branches.
- 6 At the base of skull, ninth nerve presents a superior and an inferior ganglion. Superior ganglion is a detached part of the inferior, and gives no branches. The inferior ganglion is larger, occupies notch on the lower border of petrous temporal, and gives out communicating and tympanic branches (Fig. 24.41).

#### **Branches and Distribution**

1 The *tympanic nerve* is a branch of the inferior ganglion of the glossopharyngeal nerve. It enters the middle ear through the tympanic canaliculus, takes part in the formation of the tympanic plexus in the middle



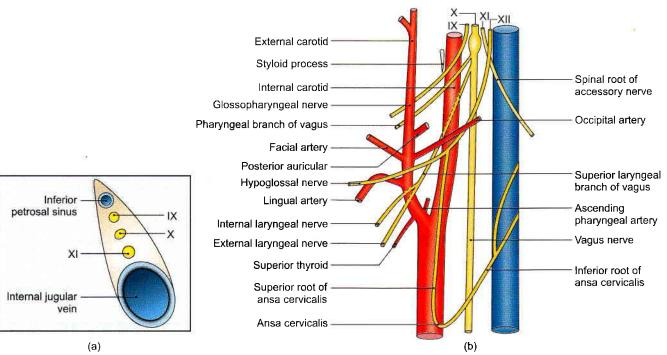

Figs 24.52a and b: (a) Structures passing through jugular foramen, and (b) relation of cranial nerves IX, X, XI, XII to carotid arteries and internal jugular vein



ear and distributes its fibres to the middle ear, the auditory tube, the mastoid antrum and air cells. One branch of the plexus is called the *lesser petrosal nerve*. It contains preganglionic secretomotor fibres for the parotid gland and relays in the otic ganglion. Postganglionic fibres join auriculotemporal nerve to reach the gland.

2 The *carotid branch* descends on the internal carotid artery and supplies the carotid sinus and the carotid

body (Fig. 24.53).

- 3 The *pharyngeal branches* take part in the formation of the pharyngeal plexus, along with vagal and sympathetic fibres. The glossopharyngeal fibres are distributed to the mucous membrane of the pharynx and palate.
- **4** The *muscular branch* supplies the stylopharyngeus (Fig. 24.53).
- 5 The tonsillar branches supply the tonsil and join the lesser palatine nerves to form a plexus from which fibres are distributed to the soft palate and to the palatoglossal arches.
- 6 The *lingual branches* carry taste and general sensations from the posterior one-third of the tongue including the circumvallate papillae.

#### CLINICAL ANATOMY

- · Lesion of this nerve causes:
  - a. Absence of secretions of parotid gland.
  - b. Absence of taste from posterior one-third of tongue and the circumvallate papillae.
  - Loss of pain sensations from tongue, tonsil, pharynx and soft palate.
  - d. Gag reflex is absent.
- Glossopharyngeal neuralgia: It is a short sharp severe attack of pain affecting posterior part of pharynx or tonsillar area.
- Jugular foramen syndrome is due to injury at the jugular foramen resulting in multiple cranial nerve palsies.
- The glossopharyngeal nerve is tested clinically in the following way:
  - a. On tickling the posterior wall of the pharynx, there is reflex contraction of the pharyngeal muscles. No such contraction occurs when the ninth nerve is paralysed.
  - b. Taste sensibility on the posterior one-third of the tongue can also be tested. It is lost in ninth nerve lesions.
- Isolated lesions of the ninth nerve are almost unknown. They are usually accompanied by lesions of the vagus nerve.
- Pharyngitis may cause referred pain in the ear as both are supplied by IX nerve. However, in these cases eustachian catarrh should be excluded.

#### TENTH CRANIAL NERVE

#### **VAGUS NERVE**

Vagus nerve is the tenth cranial nerve. It is so called because of its extensive ('vague') course, through the head, the neck, the thorax and the abdomen. The fibres of the cranial root of the accessory nerve are also distributed through it.

The vagus nerve bears two ganglia, superior and inferior. The *superior ganglion* is rounded and lies in the jugular foramen. The *inferior* ganglion is cylindrical and lies near the base of the skull.

#### **Functional Components**

- 1 Special visceral efferent fibres arise in the nucleus ambiguus and supply the muscles of the palate, pharynx and larynx (Fig. 24.54).
- 2 General visceral efferent fibres arise in the dorsal motor nucleus of the vagus. These are preganglionic parasympathetic fibres. They are distributed to thoracic and abdominal viscera. The postganglionic neurons are situated in ganglia lying close to (within) the viscera to be supplied.
- 3 General visceral afferent fibres are peripheral processes of cells located in the inferior ganglion of the nerve. They bring sensations from the pharynx, larynx, trachea, oesophagus and from the abdominal and thoracic viscera. These are conveyed by the central processes of the ganglion cells to the lower part of nucleus of tractus solitarius. Some of these fibres terminate in the dorsal nucleus of the vagus.
- 4 Special visceral afferent fibres are also peripheral processes of neurons in the inferior ganglion. They carry sensations of taste from the posteriormost part of the tongue and from the epiglottis. The central processes of the cells concerned terminate in the upper part of the nucleus of the tractus solitarius.
- 5 General somatic afferent fibres are peripheral processes of neurons in the superior ganglion and are distributed to the skin of the external ear. The central processes of the ganglion cells terminate in relation to the spinal nucleus of the trigeminal nerve (Fig. 24.4b).

The upper part of the nucleus of tractus solitarius comprises superior, middle and inferior parts. These parts receive fibres from VII, IX and X nerves, respectively (Fig. 24.4c).

#### Nuclei

- 1 Nucleus ambiguus (branchiomotor): Mostly a part of the cranial root of accessory nerve; partly of vagus.
- 2 Dorsal nucleus of vagus (parasympathetic): It is a mixed nucleus, being both motor (visceromotor and secretomotor) and sensory (viscerosensory). Its fibres form the main bulk of the nerve.



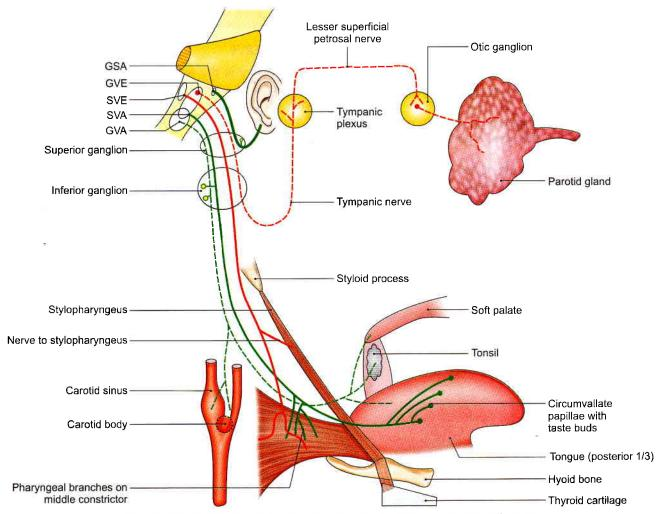

Fig. 24.53: Distribution of functional components of glossopharyngeal nerve

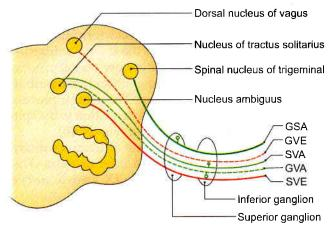

Fig. 24.54: Functional components and nuclei of X nerve

- 3 Nucleus of tractus solitarius (gustatory): Distributed through internal laryngeal nerve to the taste buds of epiglottis and vallecula.
- 4 Nucleus of spinal tract of trigeminal.

#### Course and Relations in Head and Neck

- 1 In the *intracranial course*, fibres run forwards and laterally through the reticular formation of medulla, between the olivary nucleus and inferior cerebellar peduncle (*see* Fig. 25.5).
- 2 The nerve is attached, by about ten rootlets, to the posterolateral sulcus of medulla (Fig. 24.1).
- 3 In the intracranial course, the rootlets unite to from a large trunk which passes laterally across the jugular tubercle along with the glossopharyngeal and cranial root of accessory nerves, and reaches the jugular foramen.
- 4 The nerve *leaves the cranial cavity* by passing through the middle part of the jugular foramen, between the sigmoid and inferior petrosal sinuses. In the foramen, it is joined by the cranial root of the accessory nerve.
- 5 Leaving the skull, the nerve descends within the carotid sheath, in between and posterior to the internal jugular vein (laterally), and the internal and common carotid arteries (medially) (see Figs 3.8 and 24.52).

# mebooksfree.com



- 6 At the *root of the neck*, the right vagus enters the thorax by crossing the first part of the subclavian artery, and then inclining medially behind the brachiocephalic vessels, to reach the right side of the trachea. The left vagus enters the thorax by passing between the left common carotid and left subclavian arteries, behind the internal jugular and brachiocephalic veins (*see* Fig. 12.9 in Volume 1).
- 7 Vagus bears two ganglia, superior and inferior. The *superior ganglion* is rounded and lies in the jugular foramen. It gives meningeal and auricular branches of vagus, and is connected to glossopharyngeal and accessory nerves and to superior cervical ganglion of sympathetic chain. The *inferior ganglion* is cylindrical (2.5 cm) and lies near the base of skull. It gives pharyngeal, carotid, superior laryngeal branches and is connected to hypoglossal nerve, superior cervical ganglion and the loop between first and second cervical nerves.

Cranial root of XI nerve joins vagus nerve at the inferior ganglion.

#### **Branches in Head and Neck**

In the jugular foramen, the superior ganglion gives off:

- Meningeal, and
- Auricular branches.

The ganglion also gives off communicating branches to the glossopharyngeal and cranial root of accessory nerves and to the superior cervical sympathetic ganglion.

The branches arising from inferior ganglion the neck are:

- Pharyngeal (Fig. 24.55)
- Carotid
- Superior laryngeal
- Right recurrent laryngeal
- Cardiac.
- 1 *Meningeal branch* supplies dura of the posterior cranial fossa. The fibres are derived from sympathetic and upper cervical nerves.
- 2 The auricular branch arises from the superior ganglion of the vagus. It passes behind the internal jugular vein, and enters the mastoid canaliculus (within the petrous temporal bone). It crosses the facial canal 4 mm above the stylomastoid foramen, emerges through the tympanomastoid fissure, and ends by supplying the concha and root of the auricle, the posterior half of the external auditory meatus, and the tympanic membrane (outer surface).
- **3** The *pharyngeal branch* arises from the lower part of the inferior ganglion of the vagus, and contains chiefly the fibres of the cranial root of accessory nerve. It passes between the external and internal

- carotid arteries, and reaches the upper border of the middle constrictor of the pharynx where it takes part in forming the pharyngeal plexus. Its fibres are ultimately distributed to the muscles of the pharynx and soft palate (except the tensor veli palatini which is supplied by the mandibular nerve).
- 4 The carotid branches supply the carotid body and carotid sinus.
- 5 The *superior laryngeal nerve* arises from the inferior ganglion of the vagus, runs downwards and forwards on the superior constrictor deep to the internal carotid artery, and reaches the middle constrictor where it divides into the external and internal laryngeal nerves.

The external laryngeal nerve is thin. It accompanies the superior thyroid artery, pierces the inferior constrictor and ends by supplying the cricothyroid muscle. It also gives branches to the inferior constrictor and to the pharyngeal plexus.

The *internal laryngeal nerve* is thick. It passes downwards and forwards, pierces the thyrohyoid membrane with the superior laryngeal vessels and enters the larynx. It supplies the mucous membrane of the larynx up to the level of the vocal folds (*see* Fig. 4.7).

- 6 The right recurrent laryngeal nerve arises from the vagus in front of the right subclavian artery, winds backwards below the artery, and they runs upwards and medially behind the subclavian and common carotid arteries to reach the tracheo-oesophageal groove. In the upper part of the groove, it is intimately related to the inferior thyroid artery. It supplies:
  - All intrinsic muscles of the larynx, except the cricothyroid.
  - b. Sensory nerves to the larynx below the level of the vocal cords.
  - c. Cardiac branches to the deep cardiac plexus.
  - d. Branches to the trachea and oesophagus.
  - e. To the inferior constrictor.

The *left recurrent laryngeal nerve* arises from the vagus in the thorax, as the latter crosses the left side of the arch of the aorta. It loops around the ligamentum arteriosum and reaches the tracheo-oesophageal groove. Its distribution is similar to that of the right nerve. It does not have to pass behind the subclavian and carotid arteries; and usually it is posterior to the inferior thyroid artery.

7 The *cardiac branches* are superior and inferior. Out of the four cardiac branches of the vagi (two on each side), the left inferior branch goes to the superficial cardiac plexus. The other three cardiac nerves go to the deep cardiac plexus.



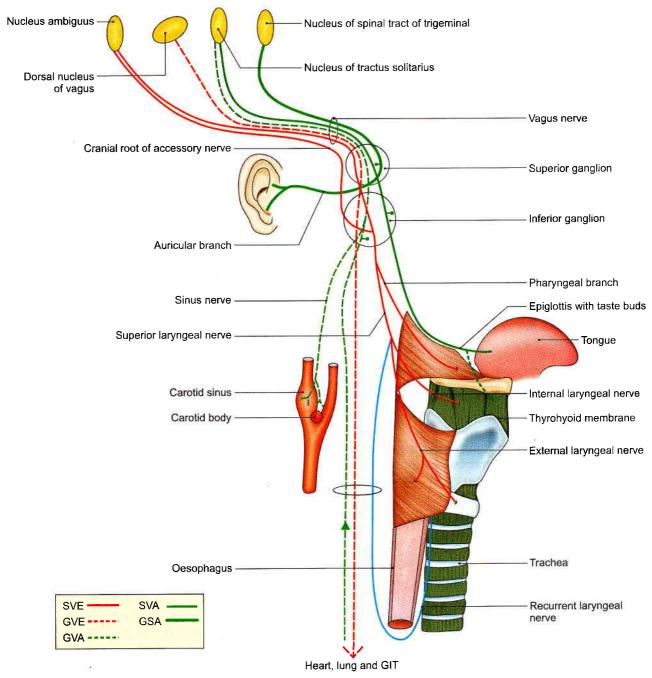

Fig. 24.55: Distribution of functional components of vagus in head and neck

#### CLINICAL ANATOMY

- The vagus nerve is tested clinically by comparing the palatal arches on the two sides. On the paralysed side, there is no arching, and the uvula is pulled to the normal side.
- Paralysis of the vagus nerve produces:
  - a. Nasal regurgitation of swallowed liquids.
  - b. Nasal twang in voice.
  - c. Hoarseness of voice.

- d. Flattening of the palatal arch (Fig. 24.56).
- e. Cadaveric position of the vocal cord.
- f. Dysphagia.
- Irritation of the auricular branch of the vagus in the external ear (by ear wax, syringing, etc.) may reflexly cause persistent cough (ear cough), vomiting, or even death due to sudden cardiac inhibition.
- Stimulation of the auricular branch may reflexly produce increased appetite.



- Irritation of the recurrent laryngeal nerve by enlarged lymph nodes in children may also produce a persistent cough.
- Some fibres arising in the geniculate ganglion of facial nerve pass into the vagus through communications between the two nerves. They reach the skin of auricle through the auricular branch of vagus. Sometimes a sensory ganglion may have a viral infection (called herpes zoster) and vesicles appear on the area of skin supplied by the ganglion. In herpes zoster of the geniculate ganglion, vesicles appear on the skin of auricle.
- Injury to pharyngeal branch causes dysphagia. Paralysis of muscles of soft palate results in nasal regurgitation of fluids and nasal tone of voice. Lesions of superior laryngeal nerve produces anaesthesia in the upper part of larynx and paralysis of cricothyroid muscle. The voice is weak and gets tired easily.
- Injury to right recurrent laryngeal nerve results in hoarseness and dysphonia due to paralysis of the right vocal cord (Fig. 24.57).
- Paralysis of both vocal cords results in aphonia and inspiratory stridor (high pitched and harsh respiratory sound). It may occur during thyroid surgery.

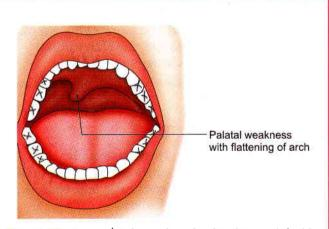

Fig. 24.56: Paralysis of muscles of soft palate on left side



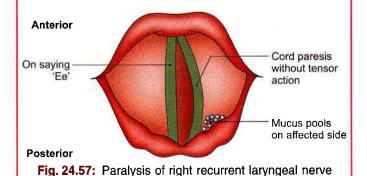

#### **ELEVENTH CRANIAL NERVE**

#### **ACCESSORY NERVE**

Accessory nerve is the eleventh cranial nerve. It has two roots, cranial and spinal. The cranial root is assisting to the vagus, and is distributed through the branches of the latter. The spinal root has a more independent course (Fig. 24.58).

#### **Functional Components**

- 1 The cranial root is *special visceral (branchial) efferent*. It arises from the lower part of nucleus ambiguus. It is distributed through the branches of vagus to the muscles of the palate, the pharynx, the larynx, and possibly the heart (Fig. 24.58).
- 2 The spinal root is also special visceral efferent. It arises from a long spinal nucleus situated in the lateral part of the anterior grey column of the spinal cord extending between segments C1 to C5. Its fibres supply the sternocleidomastoid and the trapezius muscles.

#### Nuclei

The cranial root arises from the lower part of the *nucleus ambiguus*.

The spinal root arises from a long *spinal nucleus* situated on the lateral part of anterior grey column of spinal cord, extending from C1 to C5 segments. It is in line with nucleus ambiguus.

#### Course and Distribution of the Cranial Root

1 The cranial root emerges in the form of 4 to 5 rootlets which are attached to the posterolateral sulcus of the medulla. Just below, the rootlets soon join together to form a single trunk.

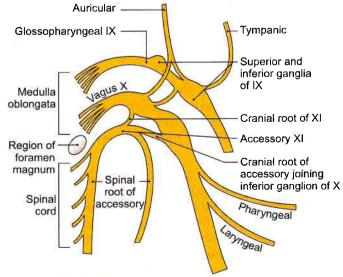

Fig. 24.58: Course of the accessory nerve



- **2** It runs laterally with the glossopharyngeal vagus and spinal accessory nerves, crosses the jugular tubercle, and reaches jugular foramen.
- **3** In the jugular foramen, the cranial root unites for a short distance with the spinal root, and again separates from it as it passes out of the foramen (Fig. 24.58).
- **4** The cranial root finally fuses with the vagus at its inferior ganglion, and is distributed through the branches of the vagus to the muscles of the palate, the pharynx, the larynx and possibly the heart.

#### Course and Distribution of the Spinal Root

- 1 It arises from the upper five segments of the spinal cord (Fig. 24.58).
- 2 It emerges in the form of a row of filaments attached to the cord midway between the ventral and dorsal nerve roots.
- **3** *In the vertebral canal,* the filaments unite to form a single trunk which ascends in front of the dorsal nerve roots and behind the ligamentum denticulatum.
- 4 The nerve *enters the cranium* through the foramen magnum lying behind the vertebral artery (*see* Fig. 1.16).
- **5** Within the cranium, the nerve runs upwards and laterally, crosses the jugular tubercle (with the ninth and tenth cranial nerves) and reaches the jugular foramen.
- 6 The nerve *leaves the skull* through the middle part of the jugular foramen where it fuses with a short length of the cranial root. It soon separates from the latter and passes out of the foramen.
- 7 In its extracranial course, the nerve descends vertically between the internal jugular vein and the internal carotid artery deep to the parotid and to the styloid process (Fig. 24.52). It reaches a point midway between the angle of mandible and the mastoid process. Then it runs downwards and backwards superficial to the internal jugular vein and is surrounded by lymph nodes.

The nerve pierces the anterior border of the sternocleidomastoid at the junction of its upper one-fourth with the lower three-fourths, and communicates with second and third cervical nerves within the muscle.

The nerve enters the posterior triangle of the neck by emerging through the posterior border of the sternocleidomastoid a little above its middle. In the triangle (Fig. 24.59), it runs downwards and backwards embedded in the fascial roof of the triangle. Here it lies over the levator scapulae. It is related to the superficial lymph nodes. The nerve leaves the posterior triangle by passing deep to the

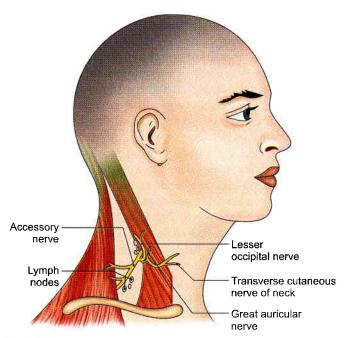

Fig. 24.59: Accessory nerve with some branches of cervical plexus

anterior border of the trapezius 5 cm above the clavicle.

On the deep surface of the trapezius, the nerve communicates with spinal nerves C3 and C4, and ends by supplying the trapezius.

- **8** *Distribution:* The spinal accessory nerve supplies:
  - a. The sternocleidomastoid, the chin turning
  - b. The trapezius, the shrugging muscle.

Cervical nerves provide a proprioceptive sensations to these muscles.

#### CLINICAL ANATOMY

- The accessory nerve is tested clinically:
  - a. By asking the patient to shrug his shoulders (trapezius) against resistance and comparing the power on the two sides.
  - b. By asking the patient to turn the chin to the opposite side (sternocleidomastoid) against resistance and again comparing the power on the two sides (Fig. 24.60).
- Lesions of spinal root of accessory nerve cause drooping of the shoulder (Fig. 24.61) and inability to turn chin to opposite side.
- Irritation of the nerve during biopsy of enlarged caseous lymph nodes, may produce torticollis or wry neck.
- Supranuclear connections act on the ipsilateral sternocleidomastoid and on the contralateral trapezius. This results in turning of the head away from relevant hemisphere during seizure.

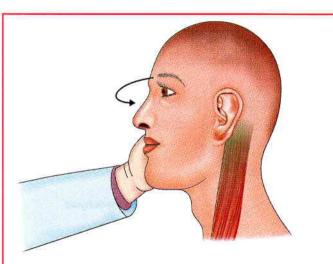

Fig. 24.60: Rotation of head to right side against resistance to see the action of left sternocleidomastoid

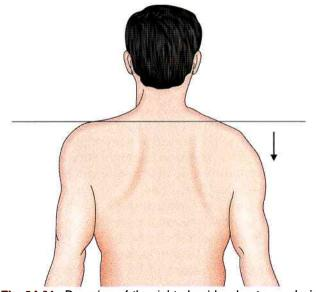

Fig. 24.61: Drooping of the right shoulder due to paralysis of right trapezius

#### TWELFTH CRANIAL NERVE

#### HYPOGLOSSAL NERVE

Hypoglossal is the twelfth cranial nerve. It supplies the muscles of the tongue.

#### **Functional Components/Nuclear Columns**

- **1** *General somatic efferent column*: The fibres arise from the hypoglossal nucleus which lies in the medulla, in the floor of fourth ventricle deep to the hypoglossal triangle (Fig. 24.62).
- **2** *General somatic afferent column*: The nucleus is mesencephalic nucleus of (V) cranial nerve where proprioceptive fibres from tongue end.

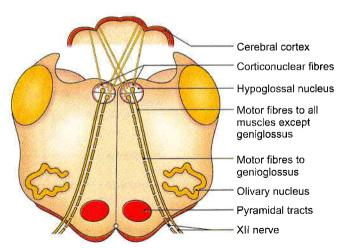

Fig. 24.62: Hypoglossal nerve with its nucleus

#### **Nucleus**

The hypoglossal nucleus, 2 cm long, lies in the floor of fourth ventricle beneath the hypoglossal triangle. It is divided into a part for genioglossus and a part for a rest of the muscles (Fig. 24.5C).

Nucleus for genioglossus muscle receives only contralateral corticonuclear fibres. Nucleus for rest of the lingual muscles receives both ipsilateral and contralateral corticonuclear fibres.

#### **Course and Relations**

- 1 In their *intraneural course*, the fibres pass forwards lateral to the medial longitudinal bundle, medial lemniscus and pyramidal tract, and medial to the reticular formation and olivary nucleus (*see* Fig. 25.5).
- 2 The nerve is attached to the anterolateral sulcus of the medulla, between the pyramid and the olive, by 10 to 15 rootlets (Fig. 24.1).

The rootlets run laterally behind the vertebral artery, and join to form two bundles which pierce the dura mater separately near the hypoglossal canal.

The nerve leaves the skull through the hypoglossal (anterior condylar) canal.

#### **Extracranial Course**

- 1 The nerve first lies deep to the internal jugular vein, but soon inclines between the internal jugular vein and the internal carotid artery, crosses the vagus (laterally), and reaches in front of it (Fig. 24.52).
- 2 It then descends between the internal jugular vein and the internal carotid artery in front of the vagus, deep to the parotid gland, the styloid process, the posterior belly of the digastric.
- 3 At the lower border of the posterior belly of the digastric, it curves forwards, crosses the internal and external carotid arteries and the loop of the lingual artery, and passes deep to the posterior belly of the

# Section 2 Brain



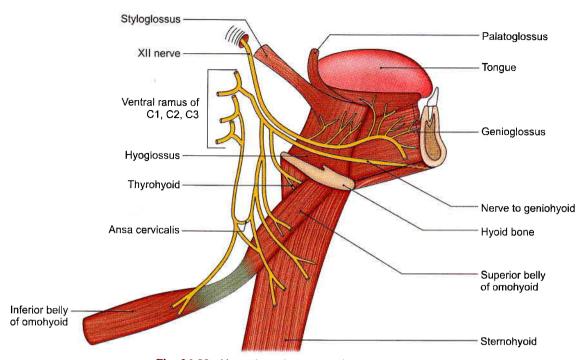

Fig. 24.63: Hypoglossal nerve and ansa cervicalis

digastric again to enter the submandibular region (see Fig. 7.4).

4 The nerve then continues forwards on the hyoglossus and genioglossus, deep to the submandibular gland and the mylohyoid, and enters the substance of the tongue to supply all its intrinsic muscles and most of its extrinsic muscles (Fig. 24.63).

#### **Branches and Distribution**

In addition to its own fibres, the nerve also carries some fibres that reach it from spinal nerve C1, and are distributed through it.

Branches containing fibres of the hypoglossal nerve proper. They supply the extrinsic and intrinsic muscles of the tongue. Extrinsic muscles are styloglossus, genioglossus, hyoglossus and intrinsic muscles are superior longitudinal, inferior longitudinal, transverse and vertical muscles. Only extrinsic muscle, the palatoglossus is supplied by fibres of the cranial accessory nerve through the vagus and the pharyngeal plexus (see Fig. 17.8).

Branches of the hypoglossal nerve containing fibres of nerve C1. These fibres join the nerve at the base of the skull.

- a. The meningeal branch contains sensory and sympathetic fibres. It enters the skull through the hypoglossal canal, and supplies bone and meninges in the anterior part of the posterior cranial fossa.
- b. The *descending branch* continues as the descendens hypoglossi or the upper root of the ansa cervicalis.
- c. Branches are also given to the thyrohyoid and geniohyoid muscles (Fig. 24.63).

#### **CLINICAL ANATOMY**

- The hypoglossal nerve is tested clinically by asking the patient to protrude his/her tongue. Normally, the tongue is protruded straight forwards. If the nerve is paralysed, the tongue deviates to the paralysed side (Fig. 24.64).
- An infranuclear lesion of the hypoglossal nerve produces paralysis of the tongue on that side.
   There is gradual atrophy of the paralysed half of the tongue. The tongue looks shrunken.
- Supranuclear lesions of the hypoglossal nerve causes paralysis without wasting. The tongue moves sluggishly resulting in defective speech. On protrusion, the tongue deviates to opposite side.

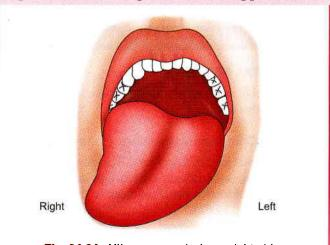

Fig. 24.64: XII nerve paralysis on right side

# mebooksfree.com





#### **Mnemonics**

#### **BELL'S Palsy**

Blink reflex abnormal
Ear ache
Lacrimation (deficient)
Loss of taste in anterior two-thirds of tongue
Sudden onset
Palsy of VII nerve muscles
All symptoms are ipsilateral



# • X nerve carries parasympathetic fibres from dorsal nucleus of vagus for the glands in the respiratory tract and glands in the digestive tract till right two-thirds of the transverse colon.

- S2, S3, S4 carry sacral outflow of the parasympathetic system to the distal part of digestive tract and other pelvic viscera.
- V, VII, IX, nerves are the nerves of 1st, 2nd, 3rd arches respectively.
- X, XI, i.e. vagoaccessory complex supplies structures developed from 4th and 6th branchial arches.

#### **FACTS TO REMEMBER**

- Cranial nerves I, II, VIII are almost sensory, cranial nerves III, IV, VI, XI, XII are motor, cranial nerves.
   V, VII, IX, X are mixed nerves.
- III nerve carries parasympathetic fibres from Edinger-Westphal nucleus of midbrain to the ciliaris and constrictor pupillae muscles for accommodation.
- VII nerve carries parasympathetic fibres from lacrimatory nucleus to pterygopalatine ganglion for the lacrimal gland and glands in nasal cavity, palate and pharynx.
- VII nerve also carries parasympathetic fibres from superior salivatory nucleus to submandibular ganglion for the supply of submandibular, sublingual and glands in the oral cavity.
- IX nerve carries parasympathetic fibres from inferior salivatory nucleus to the otic ganglion for the supply of parotid gland.

#### CLINICOANATOMICAL PROBLEM

A 40-year-male had viral infection. One day he noticed tears running on his right side of face and saliva dribbling from his right angle of mouth.

- What is this paralysis called?
- How do you test for integrity of the facial muscles?

Ans: This paralysis is called Bell's palsy. It occurs due to viral infection of VII nerve as it exits from the stylomastoid foramen.

This nerve is tested as follows:

- · Asking the patient to close the eye
- Asking the patient to look upwards without moving the head, so that horizontal lines are formed in the forehead
- · Ask him to show the teeth
- Ask him to fill in air in the mouth and then force it out.

#### MULTIPLE CHOICE QUESTIONS

- 1. Cranial nerves which innervate extraocular muscles include:
  - a. Oculomotor, abducent and trochlear
  - b. Abducent, facial and trigeminal
  - c. Trochlear, oculomotor, facial
  - d. Oculomotor, facial, trigeminal
- **2.** The 3 divisions of trigeminal nerve include:
  - a. Oculomotor, palatine and lingual
  - b. Ophthalmic, maxillary, mandibular
  - c. Ophthalmic, palatine, lingual
  - d. Frontal, maxillary, mandibular
- **3.** Cranial nerve that does not pass through superior orbital fissure in skull:
  - a. Oculomotor
- b. Trochlear
- c. Facial
- d. Abducent

- 4. Cranial nerve that are mainly sensory are:
  - a. Optic, vestibulocochlear, vagus
  - b. Ophthalmic, optic, facial
  - c. Ophthalmic, optic, vestibulocochlear
  - d. Optic, olfactory, vestibulocochlear
- **5.** Cranial nerves that carry taste from the tongue are:
  - a. Trigeminal, facial, glossopharyngeal
  - b. Facial, glossopharyngeal, hypoglossal
  - c. Facial, glossopharyngeal, accessory
  - d. Facial, glossopharyngeal and vagus
- **6.** The cranial nerve that arise from both brain as well as spinal cord:
  - a. Hypoglossal
  - b. Accessory
  - c. Vagus
  - d. Glossopharyngeal



Section 2 Brain



- 7. Which cranial nerve does not pass through jugular foramen?
  - a. Glossopharyngeal b. Vagus
  - c. Accessory
- d. Hypoglossal
- **8.** Which is not a cranial nerve?
  - a. Vagus
- b. Glossopharyngeal
- c. Phrenic
- d. Hypoglossal
- 9. Which structure is not innervated by vagus?
  - a. Small intestine
- b. Heart
- c. Stomach
- d. Sternocleidomastoid
- **10.** Which cranial nerve innervates muscle that raises the upper eyelid?
  - a. Trochlear
- b. Oculomotor
- c. Abducent
- d. Facial
- **11.** Which cranial nerve passes through stylomastoid foramen?
  - a. Facial nerve
  - b. Glossopharyngeal nerve
  - c. Vagus nerve
  - d. Hypoglossal nerve

- 12. 1st pharyngeal arch give rise to:
  - a. Muscles of facial expression
  - b. Muscles of mastication
  - c. Muscles of soft palate
  - d. Stylopharyngeus (muscle of pharynx)
- **13.** Nucleus of tractus solitarius receives part of which 3 cranial nerves?
  - a. III, IV, VI
- b. VII, IX, X
- c. IX, X, XI
- d. None of above
- 14. Nucleus ambiguus is present in:
  - a. Midbrain
- b. Spinal cord
- c. Pons
- d. Medulla oblongata
- **15.** Which cranial nerve is not involved in Wallenberg's syndrome?
  - a. XII
- b. IX

c. X

- d. XI
- **16.** Which of the following is the largest cranial nerve?
  - a. VI

- b. V
- c. XII
- d. VII

					ANSWERS				
1. a	2. b	3. c	4. d	5. d	6. b	7. d	8. c	9. d	<b>10</b> , b
11. a	<b>12.</b> b	<b>13.</b> b	14. d	15. a	16. b				

# **Brain Stem**

Knowledge is not something to be packed in some corner of the brain
— Sarvapalli Radhakrishnan

#### INTRODUCTION

The brain stem consists of the medulla oblongata, the pons and the midbrain. It connects the spinal cord to cerebrum. The various ascending and descending tracts pass through the three components of the brain stem. Medulla oblongata contains the respiratory and vasomotor centres. In hanging or capital punishment, the dens of axis breaks and strikes on these centres causing immediate death. Midbrain contains nuclei of oculomotor and trochlear nerves. Pons has the nuclei of trigeminal, abducent, facial and statoacoustic nerves while medulla houses the nuclei of last four cranial nerves, i.e. glossopharyngeal, vagus, accessory and hypoglossal nerves.

#### MEDULLA OBLONGATA

The medulla is the lowest part of brain stem, extending from the lower border of pons to a plane just above the first cervical nerve where it is continuous with the spinal cord. It lies in the anterior part of posterior cranial fossa, extending down to the foramen magnum. Anteriorly, it is related to the clivus and meninges and posteriorly, to the vallecula of the cerebellum. Along with other parts of the hindbrain, medulla occupies the infratentorial space.

#### **EXTERNAL FEATURES**

- 1 The medulla is divided into right and left halves by the anterior and posterior median fissures. These fissures end in foramen caecum at its junction with pons. Each half is further divided into anterior, lateral and posterior regions by the anterolateral and posterolateral sulci (Fig. 25.1).
- **2** The anterior region is in the form of a longitudinal elevation called the *pyramid*. The pyramid is made up of corticospinal fibres. In the lower part of the

- medulla, many fibres of the right and left pyramids cross in the midline forming the *pyramidal decussation*.
- **3** Some fibres run transversely across the upper part of the pyramid. These are the *anterior external arcuate fibres*.
- 4 The upper part of the lateral region shows an oval elevation, the *olive*. It is produced by an underlying mass of grey matter called the *inferior olivary nucleus*. A bundle of fibres curving around the lower edge of the olive is the *circumolivary bundle*.
- 5 The rootlets of the hypoglossal nerve emerge from the anterolateral sulcus between the pyramid and the olive.
- **6** The rootlets of the cranial nerves IX and X and cranial part of the accessory nerve emerge through the posterolateral fissure, behind the olive.
- 7 The posterolateral region lies between the posterolateral sulcus and the posterior median fissure. The upper part of this region is marked by a V-shaped depression which is the lower part of the floor of the fourth ventricle. Below the floor we see three longitudinal elevations. From medial to lateral side, these are the fasciculus gracilis, the fasciculus cuneatus and the inferior cerebellar peduncle (Fig. 25.2). The upper ends of fasciculus gracilis and cuneatus expand to form the *gracile and cuneate tubercles*. These tubercles are formed by underlying masses of grey matter called the *nucleus gracilis* and *nucleus cuneatus*.
- **8** In the lower part of the medulla, there is another elevation the *tubercinerium* lateral to the fasciculus cuneatus. It is produced by a mass of grey matter called the *spinal nucleus of the trigeminal nerve*.
- **9** The medulla is divided in two parts: The lower *closed* part with a central canal; and the upper *open* part where the central canal opens out to form the fourth ventricle.

# mebooksfree.com



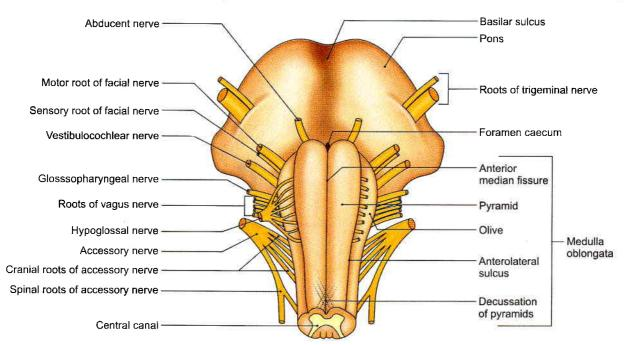

Fig. 25.1: Attachment of cranial nerve to the ventral surface of brain stem

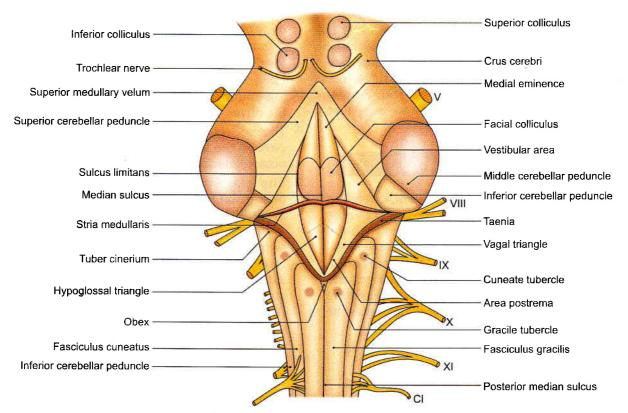

Fig. 25.2: Dorsal aspect of brain stem

# **INTERNAL STRUCTURE**

The internal structure of the medulla can be studied conveniently by examining transverse sections through it at three levels.

# Transverse Section through the Lower Part of the Medulla Passing through the Pyramidal Decussation

It resembles a transverse section of the spinal cord in having the same three funiculi and the same tracts (Fig. 25.3).

Fig. 25.3: Transverse section (TS) of medulla oblongata at the level of pyramidal decussation

# **Grey Matter**

- 1 The decussating pyramidal fibres separate the anterior horn from the central grey matter. The *separated anterior horn* forms the spinal nucleus of the accessory nerve laterally and the supraspinal nucleus for motor fibres of the first cervical nerve medially.
- 2 The central grey matter (with the central canal) is pushed backwards.
- **3** The nucleus gracilis and the nucleus cuneatus are continuous with the central grey matter.
- 4 Laterally, the central grey matter is continuous with the nucleus of the spinal tract of the trigeminal nerve. A bundle of fibres overlying this nucleus forms the spinal tract of the trigeminal nerve.

#### White Matter

- 1 The pyramids, anteriorly.
- 2 The decussation of the pyramidal tracts forms the most important features of the medulla at this level. The fibres of each pyramid run backwards and laterally to reach the lateral white column of the spinal cord where they form the lateral corticospinal tract.
- 3 The fasciculus gracilis and the fasciculus cuneatus occupy the broad posterior white column.
- 4 The other features of the white matter are similar to those of the spinal cord (*see* Chapter 23).

# Transverse Section through the Middle of Medulla Passing through the Sensory Decussation

Identify the following features as shown in Fig. 25.4.

#### Grey Matter

1 The nucleus gracilis and the nucleus cuneatus are much larger and are separate from the central grey

- matter. The fasciculus gracilis and the fasciculus cuneatus end in these nuclei.
- 2 Lateral to the cuneate nucleus we see the *accessory cuneate nucleus* which relays unconscious proprioceptive fibres from the upper limbs.
- 3 The *nucleus of the spinal tract of the trigeminal nerve* is also separate from the central grey matter.
- 4 The lower part of the *inferior olivary nucleus* is seen.
- 5 The central grey matter contains the following:
  - a. Hypoglossal nucleus
  - b. Dorsal nucleus of the vagus.
  - c. Nucleus of tractus solitarius.

#### White Matter

- 1 The nucleus gracilis and cuneatus give rise to the *internal arcuate fibres*. These fibres cross to the opposite side where they form a paramedian band of fibres, called the *medial lemniscus*. In the lemniscus, the body is represented with the head posteriorly and the feet anteriorly.
- **2** The *pyramidal tracts* lie anteriorly.
- **3** The *medial longitudinal bundle* lies posterior to the medial lemniscus.
- 4 The *spinocerebellar*, *lateral spinothalamic* and other tracts lie in the anterolateral area.
- **5** Emerging fibres of XII nerve.

# Transverse Section through the Upper Part of Medulla Passing through the Floor of Fourth Ventricle/Open Part

Identify the following features as shown in Fig. 25.5.

#### **Grey Matter**

1 The nuclei of several cranial nerves are seen in the floor of the fourth ventricle:

# mebooksfree.com



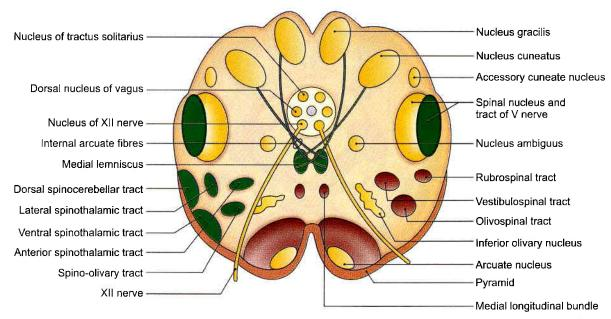

Fig. 25.4: TS of medulla oblongata at the level of sensory decussation

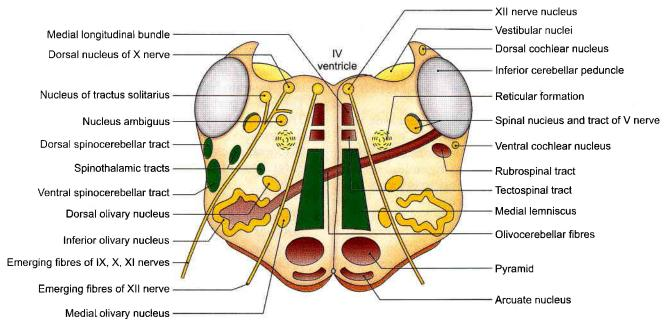

Fig. 25.5: TS of medulla oblongata at the level of olivary nucleus passing through floor of fourth ventricle

- a. The hypoglossal nucleus, in a paramedian position.
- b. The *dorsal nucleus of the vagus*, lateral to the XII nerve nucleus.
- c. The *nucleus of the tractus solitarius*, ventrolateral to the dorsal nucleus of vagus.
- d. The *inferior and medial vestibular nuclei*, medial to the inferior cerebellar peduncle.
- **2** The *nucleus ambiguus* lies deep in the reticular formation of the medulla. It gives origin to motor fibres of the cranial nerves IX, X and XI.
- **3** The dorsal and ventral cochlear nuclei lie on the surface of the inferior cerebellar peduncle. These nuclei receive fibres of the cochlear nerve.
- **4** The *nucleus of the spinal tract* of the trigeminal nerve lies in the dorsolateral part.
- 5 The *inferior olivary nucleus* is the largest mass of grey matter seen at this level. It is responsible for producing the elevation of the olive. Its grey matter appears like a crumpled purse.

Close to the inferior olivary nucleus there are the medial and dorsal accessory olivary nuclei.

# mebooksfree.com

- **6** The *arcuate nucleus* lies anteromedial to the pyramidal tract.
- 7 Visceral centres are:
  - a. Respiratory centre
  - b. Cardiac centre for regulation of heart rate
  - c. Vasomotor centre for regulation of blood pressure

#### White Matter

It shows the following important features.

- 1 The inferior cerebellar peduncle occupies the posterolateral part, lateral to the fourth ventricle.
- 2 The *olivocerebellar fibres* are seen prominently in actual sections. The fibres emerge at the hilum of the inferior olivary nucleus and pass to the opposite inferior cerebellar peduncle, on their way to the opposite half of the cerebellum.
- 3 *Striae medullaris* are seen in the floor of the fourth ventricle.
- 4 Identify the various ascending tracts in the anterolateral part of medulla.
- 5 Emerging fibres of IX, X, XI nerves

# **CLINICAL ANATOMY**

- Medial medullary syndrome: It occurs due to blockage of anterior spinal artery. Features are:
  - a. Contralateral hemiplegia (Fig. 25.6) due to damage to pyramid of medulla.
  - b. Loss of sense of vibration and position due to damage to medial lemniscus.
  - c. Paralysis of muscles of tongue on the same side due to injury to XII cranial nerve.
- Lateral medullary syndrome: Occurs due to blockage of posterior inferior cerebellar artery. Features are:
  - a. Ipsilateral paralysis of most of muscles of soft palate, pharynx and larynx due to injury to nucleus ambiguus which gives fibres to IX, X and XI cranial nerves (Fig. 25.6).
  - b. Loss of pain and temperature on same side of face due to involvement of spinal nucleus and spinal tract of trigeminal nerve.
  - c. Loss of pain and temperature on opposite side of the body due to involvement of lateral spinothalamic tract.
  - d. Giddiness due to involvement of vestibular nuclei.
- Injury to lower part of medulla oblongata: Injury in this
  part may be fatal due to injury to the vital centres
  like respiratory centre and vasomotor centre.

#### PONS

The pons is the middle part of the brain stem, connecting the midbrain with the medulla. Literally, the



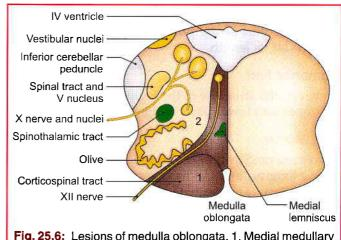

**Fig. 25.6:** Lesions of medulla oblongata. 1. Medial medullary syndrome, and 2. lateral medullary syndrome

word pons, means 'bridge' V, VI, VII, VIII nerves are attached here.

#### **EXTERNAL FEATURES**

The pons (Latin *bridge*) has *two surfaces*, ventral and dorsal.

The *ventral or anterior surface* is convex in both directions and is transversely striated. In the median plane, it shows a vertical *basilar sulcus* which lodges the basilar artery (Fig. 25.1).

Laterally, the surface is continuous with the middle cerebellar peduncle.

The *trigeminal nerve* is attached to this surface at the junction of the pons with the peduncle. The nerve has two roots, a small motor root which lies medial to the much larger sensory root.

The attached abducent, facial and vestibulocochlear nerves are at the lower border of the ventral surface at the junction of pons and medulla oblongata.

The *dorsal or posterior surface* is hidden by the cerebellum, and forms the upper half of the floor of the fourth ventricle (Fig. 25.2).

Pons has 2 borders—superior and inferior.

Superior border: Crus cerebri is attached here. III and IV nerves are also seen.

Inferior border: Lies at the junction of pons and medulla and VI nerve lies at this border.

#### INTERNAL STRUCTURE OF PONS

In transverse sections, the pons is seen to be divisible into ventral and dorsal parts. The ventral or *basilar part* is continuous inferiorly with the pyramids of the medulla, and on each side with the cerebellum through the middle cerebellar peduncle. The dorsal or tegmental part is a direct upward continuation of the medulla (excluding the pyramids).

Brain

Section 2



#### **Basilar Part**

The basilar part of the pons has a uniform structure throughout its length.

# **Tegmental Part**

However, the structure of the tegmental part differs in the upper and lower parts of the pons.

# Grey Matter

It is represented by the *nuclei* pontis which are scattered among longitudinal and transverse fibres. The pontine nuclei form an important part of the corticopontocerebellar pathway. Some of these nuclei get displaced during development, and form the arcuate nucleus (*see* medulla) and the pontobulbar body. Fibres from all these nuclei go to the opposite half of the cerebellum.

#### White Matter

It consists of longitudinal and transverse fibres.

- 1 The longitudinal fibres include:
  - a. The *corticospinal* and *corticonuclear* (pyramidal) tracts.
  - b. The *corticopontine* fibres ending in the pontine nuclei.
- 2 The transverse fibres are *pontocerebellar* fibres beginning from the pontine nuclei and going to the opposite half of the cerebellum, through the middle cerebellar peduncle.

### Tegmentum in the Lower Part of the Pons

Identify the following features as shown in Fig. 25.7.

## Grey Matter

- 1 The sixth nerve nucleus lies beneath the facial colliculus.
- **2** The *seventh nerve nucleus* lies in the reticular formation of the pons.
- 3 The vestibular and cochlear nuclei lie in relation to the inferior cerebellar peduncle. The *vestibular nuclei* lie deep to the vestibular area in the floor of the fourth ventricle, partly in the medulla and partly in the pons. They are divisible into four parts, superior, inferior, medial and lateral (Fig. 25.8). They receive the fibres of the vestibular nerve, and give efferents to the cerebellum (vestibulocerebellar), the medial longitudinal bundle, the spinal cord (vestibulospinal tract arising in the lateral vestibular nucleus) and the lateral lemniscus.

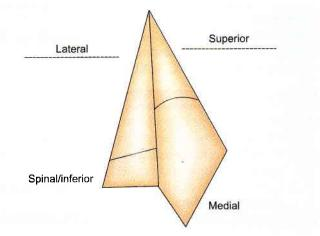

Fig. 25.8: Surface projection of vestibular nerve nuclei

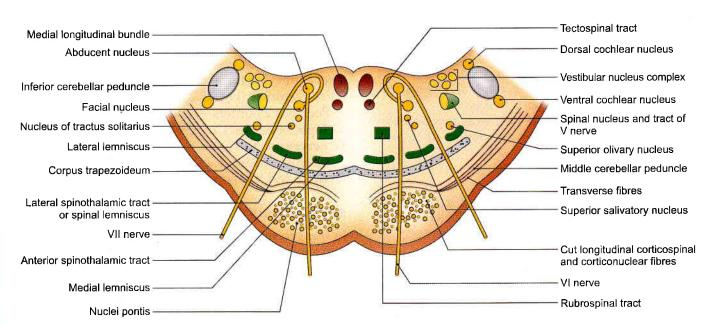

Fig. 25.7: TS of lower part of pons or TS at the level of facial colliculus



The dorsal and ventral *cochlear nuclei* are situated dorsal and ventral to the inferior cerebellar peduncle. They receive the fibres of the cochlear nerve, and give efferents mostly to the superior olivary nucleus and partly to nuclei of the corpus trapezoideum, and to nuclei of the lateral lemniscus. These fibres form the trapezoid body.

- 4 The spinal nucleus of the trigeminal nerve lies in the lateral part.
- 5 Other nuclei present include the salivatory and lacrimatory nuclei.

### White Matter

- 1 The *trapezoid body* or corpus trapezoideum is a transverse band of fibres lying just behind the ventral part of the pons. It consists of fibres that arise in the cochlear nuclei of both sides. It is a part of the auditory pathway.
- **2** The medial lemniscus forms a transverse band on either side of the midline, just behind the trapezoid body. It is joined by anterior spinothalamic tract.
- 3 The lateral spinothalamic tract (spinal lemniscus) lies lateral to the medial lemniscus.
- **4** The inferior cerebellar peduncle lies lateral to the floor of the fourth ventricle.
- 5 The fibres of the facial nerve follow a peculiar course. They first pass backwards and medially to reach the medial side of the abducent nucleus. They then form a loop dorsal to the abducent nucleus. This loop is responsible for producing an elevation, the *facial colliculus*, in the floor of the fourth ventricle.

# Tegmentum in the Upper Part of Pons

Identify the following features as shown in Fig. 25.9.

# **Grey Matter**

The special features are the *motor*, *and superior sensory nuclei of the trigeminal nerve*. The motor nucleus is medial to the superior sensory nucleus.

#### White Matter

1 Immediately behind the ventral part of the pons we see a transverse band of fibres that is made up (from medial to lateral side) of the medial lemniscus, the trigeminal lemniscus, the spinal lemniscus, and the lateral lemniscus (MTSL).

The trigeminal lemniscus contains fibres arising in the spinal nucleus of the trigeminal nerve and travelling to the thalamus. The lateral lemniscus is a part of the auditory pathway. It is formed by fibres arising in nuclei lying in close relation to the trapezoid body (superior olivary nucleus and nucleus of trapezoid body).

- 2 The superior cerebellar peduncles lie dorsolateral to the fourth ventricle (replacing the inferior peduncle seen in the lower part of the pons).
- 3 The medial longitudinal bundle is made up of fibres that interconnect the nuclei of the cranial nerves III, IV, VI and VIII and the spinal root of the XI. It coordinates movements of the head and neck in response to stimulation of the cranial nerve VIII. However, the majority of fibres in the medial longitudinal bundle arise in the vestibular nuclei.

## CLINICAL ANATOMY

- Pontine haemorrhage: This entity has following features:
  - a. Bilateral paralysis of face and limbs due to involvement of VII nerve nucleus and all corticospinal fibres.
  - b. Deep coma due to damage to the reticular formation.
  - c. Hyperpyrexia due to cutting off of the temperature regulating fibres from the hypothalamus.
  - d. Pin point pupil due to damage to sympathetic ocular fibres. Pontine haemorrhage is usually fatal.
- Cerebellopontine angle (Fig. 25.10): The anatomical structures located in the cerebellopontine angle include choroid plexuses of IV ventricle, flocculus, VII and VIII cranial nerves. A tumour, acoustic neuroma, in this angle arises usually in relation to VIII nerve. Features are:
  - a. Ipsilateral facial paralysis and loss of taste in anterior two-thirds of tongue due to damage to fibres of facial nerve.
  - b. Deafness and vertigo due to damage to both the parts of VIII nerve.
  - Ataxia on the affected side due to involvement of the flocculus.
  - d. Absence of corneal reflex on the side of lesion due to damage to nucleus of V nerve including its spinal tract.
- *Millard-Gubler's syndrome* (Fig. 25.10): In this condition, there is damage to fibres of VI and VII nerves along with pyramidal fibres. Features are:
  - a. Paralysis of VII nerve on the same side due to damage to VII nerve fibres.
  - b. Ipsilateral loss of abduction of the eye due to damage to VI nerve.
  - c. Contralateral hemiplegia due to lesion of the pyramidal fibres.
- Tumours of pons: Astrocytoma is the most common tumour of brain stem, usually in childhood. Signs and symptoms vary according to area of origin of tumour.



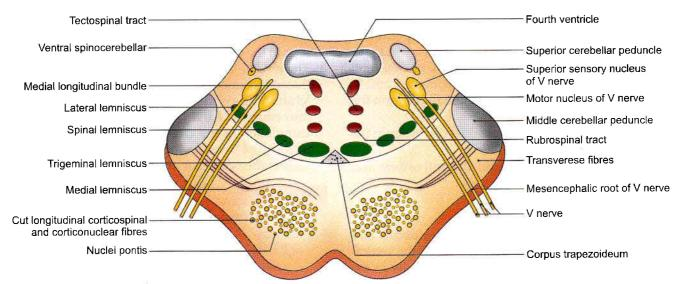

Fig. 25.9: TS of upper pons

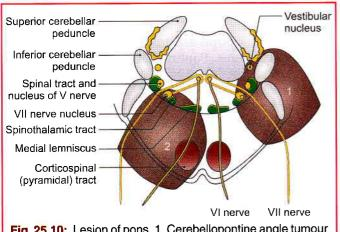

Fig. 25.10: Lesion of pons. 1. Cerebellopontine angle tumour and 2. Millard-Gubler's syndrome

# MIDBRAIN

The midbrain is also called the *mesencephalon*. It connects the hindbrain with the forebrain. Its cavity is known as the cerebral aqueduct of Sylvius (French anatomist 1478–1555). It connects the third ventricle with the fourth ventricle (Figs 25.11a and b).

The midbrain passes through the tentorial notch, and is related on each side to the parahippocampal gyri, the optic tracts, the posterior cerebral artery, the basal vein, the trochlear nerve, and the geniculate bodies. Anteriorly, it is related to the interpeduncular structures, and posteriorly to the splenium of the corpus callosum, the great cerebral vein, the pineal body, and the posterior ends of the right and left thalami (see Fig. 26.8).

#### **SUBDIVISIONS**

When one examines a transverse section through the midbrain one can make out the following major subdivisions.

- 1 The *tectum* is the part posterior to aqueduct. It is made up of the right and left superior and inferior colliculi (Fig. 25.11a).
- **2** Each half of the midbrain anterior to the aqueduct is called the *cerebral peduncle*. Each cerebral peduncle is subdivided into:
  - a. Crus cerebri, anteriorly.
  - b. Substantia nigra, in the middle.
  - c. Tegmentum, posteriorly (Fig. 25.12).

The medial and lateral geniculate bodies (metathalamus) are situated on the posterolateral aspect of the midbrain. The superior colliculus is connected to the lateral geniculate body by the superior brachium (see Fig. 26.8).

Likewise, the inferior colliculus is connected to the medial geniculate body by the inferior brachium (*see* Fig. 26.8) III and IV cranial nerves are attached to midbrain (Fig. 25.11b).

#### INTERNAL STRUCTURE OF MIDBRAIN

It is studied conveniently by examining sections, at the level of the inferior colliculi and at the level of the superior colliculi.

# Transverse Section of Midbrain at the Level of Inferior Colliculi

#### Grey Matter

- 1 The central (periaqueductal) grey matter contains:
  - a. The *nucleus of the trochlear nerve* in the ventromedial part; and

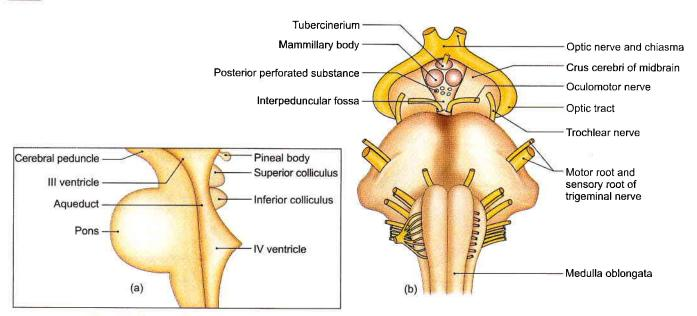

Figs 25.11a and b: (a) Sagittal section of midbrain with pons, and (b) ventral aspect of midbrain

- b. The mesencephalic nucleus of the trigeminal nerve in the lateral part. The mesencephalic nucleus is made up of unipolar cells (first neuron) and receives proprioceptive impulses from the muscles of mastication, the facial and ocular muscles, the teeth (Fig. 25.12) and temporomandibular joint.
- 2 The inferior colliculus receives afferents from the lateral lemniscus, and gives efferents to the medial geniculate body. In the past, it has been considered as the centre for auditory reflexes, but the available evidence indicates that it helps in localizing the source of sounds.
- 3 The *substantia nigra* is a lamina of grey matter made up of deeply pigmented nerve cells. It is concerned with muscle tone (Fig. 25.12).

# White Matter

- 1 The *crus cerebri* contains:
  - a. The corticospinal tract in the middle.
  - b. Frontopontine fibres in the medial one-sixth.
  - c. Temporopontine, parietopontine and occipitopontine fibres in the lateral one-sixth.
- 2 The *tegmentum* contains ascending tracts as follows.
  - a. The *lemnisci* (medial, trigeminal, spinal and lateral) are arranged in the form of a band in which they lie in the order mentioned (from medial to lateral side) like a necklace.
  - b. The decussation of the superior cerebellar peduncles is seen in the median plane.
  - c. The medial longitudinal bundle lies in close relation to the trochlear nucleus (somatic efferent column).





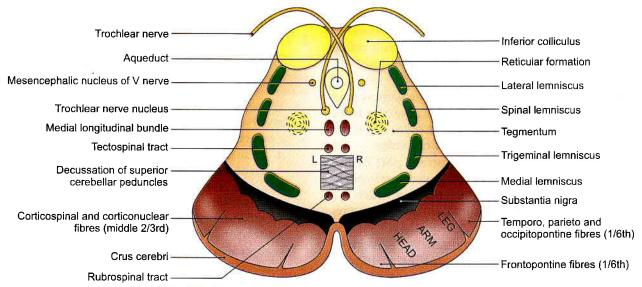

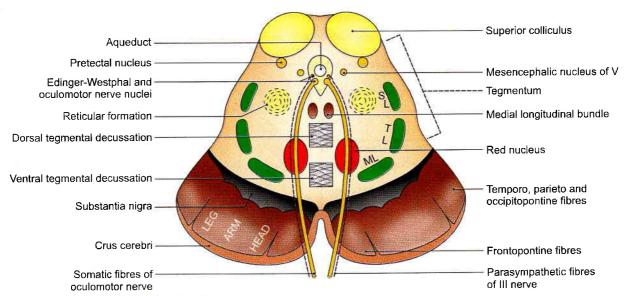

Fig. 25.13: TS of midbrain at the level of superior colliculus

- d. The tectospinal tract and the rubrospinal tract are present.
- 3 The trochlear nerve passes laterally and dorsally round the central grey matter. It decussates in the superior medullary velum, and emerges lateral to the frenulum veli.

# Transverse Section of Midbrain at the Level of Superior Colliculi

#### Grey Matter

- 1 The central grey matter contains:
  - a. Nucleus of *oculomotor nerve* with Edinger-Westphal nucleus in the ventromedial part.
  - b. *Mesencephalic nucleus* of the trigeminal nerve in the lateral part. The oculomotor nuclei of the two sides are very close to each other (Fig. 25.13).
- 2 Superior colliculus receives afferents from the retina (visual), and various other centres. It gives efferents to the spinal cord (tectospinal tract). It controls reflex movements of the eyes, and of the head and neck in response to visual stimuli.
- 3 *Pretectal nucleus* lies deep to the superolateral part of the superior colliculus. It receives afferents from the lateral roots of the optic tract. It gives efferents to the Edinger-Westphal nuclei of both sides.
  - The pretectal nucleus is an important part of the pathway for light reflex and the consensual reflex. Its lesion causes Argyll-Robertson pupil in which the light reflex is lost but accommodation reflex remains intact.
- 4 Red nucleus is about 0.5 cm in diameter. It receives afferents from the superior cerebellar peduncle, globus pallidus, subthalamic nucleus and cerebral cortex. It gives efferents to the spinal cord (rubrospinal

- *tract*), reticular formation, thalamus, olivary nucleus, subthalamic nucleus, etc. It has an inhibitory influence on muscle tone.
- 5 Substantia nigra has already been described.

#### White Matter

- 1 The *crus cerebri* has the same tracts as described above.
- 2 The tegmentum contains the following:
  - a. The same lemnisci as seen in the lower part except for the lateral lemniscus which has terminated in the inferior colliculus.
  - b. The decussation of the tectospinal and tectobulbar tracts forms the *dorsal tegmental decussation*.
  - c. The decussation of the rubrospinal tracts forms the *ventral tegmental decussation*.
  - d. Medial longitudinal bundle.
  - e. Emerging fibres of oculomotor nerve.
- 3 The *tectum* shows the posterior commissure connecting the two superior colliculi.

### CLINICAL ANATOMY

- Weber's syndrome (Fig. 25.14): This syndrome involves III nerve nucleus and corticospinal fibres. Features are:
  - a. Hemiplegia on the opposite side due to involvement of corticospinal fibres.
  - b. Pupil points downwards and laterally due to paralysis of III nerve.
- Benedikt's syndrome (Fig. 25.14): In this condition, most of the tegmentum of midbrain is damaged.
   Lesion includes loss of medial lemniscus, red nucleus, superior cerebellar peduncle and fibres of III nerve. Features are:





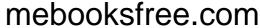

- a. Loss of proprioception due to lesion of medial lemniscus.
- b. Pupil points downwards and laterally due to injury to III nerve.
- c. Tremors and twitching of opposite side due to damage to red nucleus and superior cerebellar peduncle.
- *Parinaud's syndrome* (Fig. 25.13): Lesion of superior colliculi leads to this syndrome. Features are:
  - a. Weakness of upward gaze and vertical nystagmus due to lesion of superior colliculus.
- Argyll-Robertson pupil: In this condition, light reflex is lost but accommodation reflex is retained due to lesion in the vicinity of pretectal nucleus (Fig. 25.14).

#### **DEVELOPMENT**

# Medulla Oblongata

From caudal myelencephalic part of the rhombencephalic vesicle. Olivary nucleus is formed by the migrated cells from alar lamina.

#### **Pons**

From cranial metencephalic part of rhombencephalic vesicle. Cells of alar lamina migrate to form the pontine nuclei.

#### Midbrain

From middle vesicle, the mesencephalon. Alar lamina cells multiply and fuse to form 4 colliculi. These cells also migrate ventrally to form red nucleus and substantia nigra. The basal lamina forms the crus cerebri.

### **Mnemonics**

# Mahanagar Telephone Sitam (Nigam) Limited



- M Medial lemniscus
- T -Trigeminal lemniscus with solitariothalamic lemniscus
- **S** Spinal lemniscus
- L Lateral lemniscus

# FACTS TO REMEMBER

- Pyramidal decussation cuts off the anterior horn which forms nucleus of 1st cervical nerve and nucleus of spinal accessory nerve.
- Nucleus gracilis and nucleus cuneatus are equivalent of the nuclei in the posterior horn of spinal cord. These are present in the medulla oblongata. Fasciculus gracilis and fasciculus cuneatus relay in their respective nuclei.
- At the lower section of pons, fibres of cochlear nuclei form trapezoid body which forms lateral lemniscus. Nuclei of VI, VII and VIII cranial nerves are present here.
- At the upper section of pons some of the nuclei forming trigeminal nerve are situated. The nerve lies at the junction of pons with the middle cerebellar peduncle.
- Section, at the level of inferior colliculus shows 4 lemnisci: Medial, trigeminal, spinal and lateral (MTSL) from medial to lateral side. It also shows nucleus of IV nerve, the delicate cranial nerve.
- Section at the level of superior colliculus shows prominent red nucleus. It also shows III nerve nucleus with Edinger-Westphal nucleus.





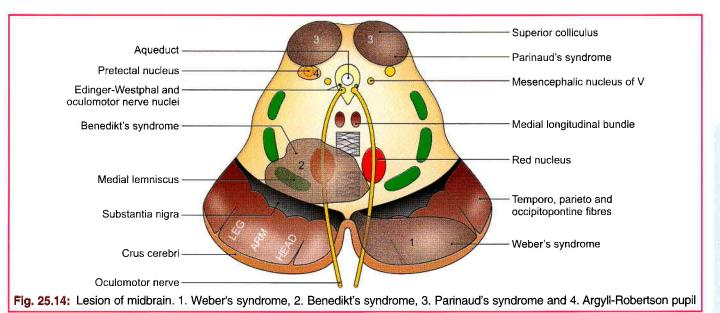

#### CLINICOANATOMICAL PROBLEM

A person suffering from syphilis complains of inability to close the eyes in response to light thrown in the eyes, whereas he can read and see nearby things:

- Where is the lesion?
- What is such a lesion called?

Ans: In such cases, the light reflex is lost, whereas accommodation reflex is retained. It is due to result

of lesion in the vicinity of pretectal nucleus. Such a condition is called Argyll-Robertson pupil. The fibres of light reflex take following course:

Retina  $\rightarrow$  optic nerve  $\rightarrow$  optic chiasma  $\rightarrow$  optic tract  $\rightarrow$  some fibres to pretectal nucleus of both sides  $\rightarrow$  Edinger-Westphal nucleus  $\rightarrow$  3rd nerve nucleus and 3rd nerve  $\rightarrow$  ciliary ganglion  $\rightarrow$  short ciliary nerves  $\rightarrow$  pupil constricts. The lesion in syphilis involves the pretectal nucleus, so light reflex is lost.

## **MULTIPLE CHOICE QUESTIONS**

- 1. The pontine nuclei form an important part of:
  - a. Corticorubral pathway
  - b. Cortico-ponto-cerebellar pathway
  - c. Vestibulocerebellar pathway
  - d. Olivocerebellar pathway
- 2. Which of these fasciculus lies most medially?
  - a. Fasciculus cuneatus
  - b. Fasciculus gracilis
  - c. Inferior cerebellar peduncle
  - d. None of the above
- 3. Which is not the content of central grey matter in section of lower part of medulla?
  - a. Hypoglossal nucleus
  - b. Nucleus of spinal tract of trigeminal nerve

- c. Nucleus ambiguus
- d. Spinal nucleus of XI nerve
- 4. What is true about crus cerebri?
  - a. The corticospinal tract is in its middle part
    - b. Frontopontine fibres in medial 1/6 part
    - c. Temporopontine, parietopontine and occipitopontine fibres in lateral 1/6 part
    - d. All of the above
- 5. Pons contains which of following set of nuclei?
  - a. IX, X, XI, XII
  - b. V, VI, VII, VIII
  - c. III, IV
  - d. IV, V, VI, VII

# ANSWERS

1. b 2. b 3. d 4. d 5. b

# Cerebellum

The brain is a wonderful organ. It slarts working the moment we get up in the morning and does not slop until you get into the office

#### INTRODUCTION

Cerebellum (Latin *small brain*) though small in size, subserves important functions for maintaining tone, posture, and equilibrium of the body. Cerebellum controls the same side of the body directly or indirectly. The grey matter is highly folded to accommodate millions of neurons in a small area and the arrangement is called "arbor vitae" (vital tree of life). The structure of cerebellum is uniform throughout, i.e. it is homotypical. Damage to gives rise to very typical symptoms.

#### LOCATION

The cerebellum (little brain) is the largest part of the hindbrain. It is situated in the posterior cranial fossa behind the pons and medulla. It is an infratentorial structure that coordinates voluntary movements of the body (Fig. 26.1).

#### Relations

Anteriorly: Fourth ventricle, pons and medulla. Posteroinferiorly: Squamous occipital bone. Superiorly: Tentorium cerebelli (Fig. 26.2).

#### **EXTERNAL FEATURES**

The cerebellum consists of two cerebellar hemispheres that are united to each other through a median *vermis*. It has two surfaces *superior and inferior*. The superior surface is slightly convex. The two hemispheres are continuous with each other on this surface (Fig. 26.3a). The inferior surface shows a deep median notch called the *vallecula* which separates the right and left convex hemispheres (Fig. 26.3b). The anterior aspect of the cerebellum is marked by a wide and deep notch in which the pons and medulla are lodged. Posteriorly, there is a narrow and deep notch in which the falx cerebelli lies.

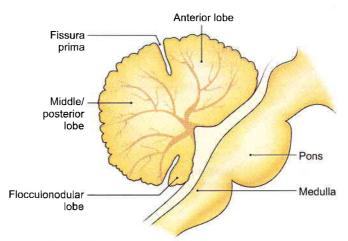

Fig. 26.1: Anatomical lobes of the cerebellum

Each hemisphere is divided into three *lobes*. The *anterior lobe* lies on the anterior part of the superior surface. It is separated from the middle lobe by the *fissura prima*. The *middle lobe* is the largest of three lobes situated on both its surfaces. It is limited in front by the fissura prima (on the superior surface), and by the posterolateral fissure (on the inferior surface). The *flocculonodular lobe* is the smallest lobe of the cerebellum. It lies on the inferior surface, in front of the posterolateral fissure (Fig. 26.4).

## **PARTS OF CEREBELLUM**

The cerebellum is subdivided into numerous small parts by fissures. Each fissure cuts the vermis and both hemispheres. Out of the numerous fissures, however, only the following are worth remembering.

- 1 The *horizontal fissure* separates the superior surface from the inferior surface (Fig. 26.4).
- 2 The *primary fissure (fissura prima)* separates the anterior lobe from the middle lobe on the superior surface of the cerebellum.

# mebooksfree.com





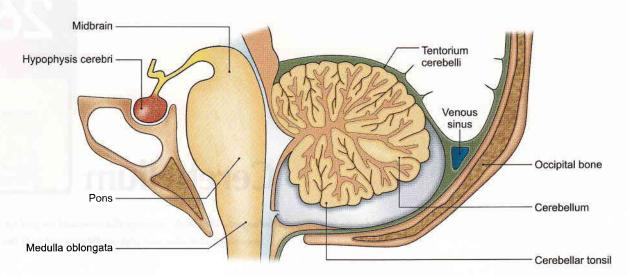

Flg. 26.2: Relations of cerebellum

Anterior



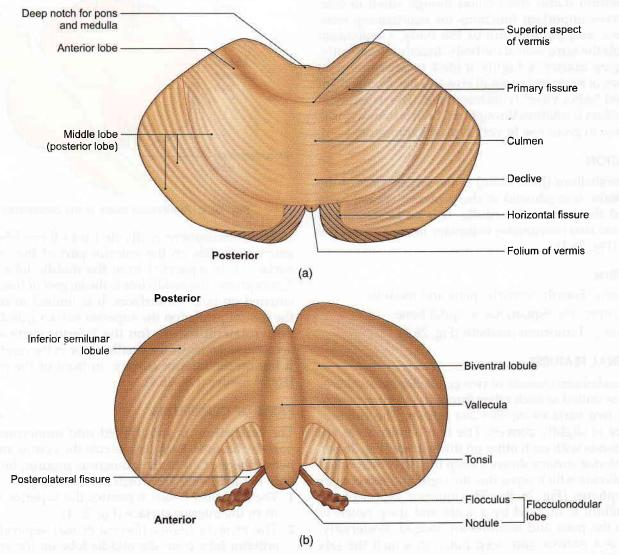

Figs 26.3a and b: Surfaces of cerebellum: (a) Superior surface, and (b) inferior surface





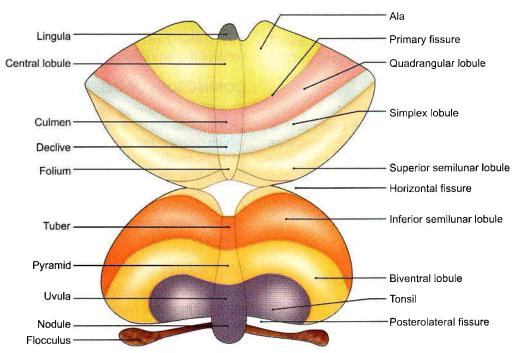

Fig. 26.4: Lobes and morphological subdivisions of cerebellum. Area above horizontal fissure represents superior surface and area below the fissure shows inferior surface

3 The *posterolateral fissure* separates the middle lobe from the flocculonodular lobe on the inferior surface. The various parts of cerebellum are shown in Fig. 26.4. Where both the superior and inferior surfaces of the cerebellum are drawn in one plane. The upper part of the diagram, above the horizontal fissure represents the superior surface; and the lower part, below the horizontal fissure represents the inferior surface.

Parts of vermis	Subdivisions of the cerebellar hemisphere
<ol> <li>Lingula</li> <li>Central lobule</li> <li>Culmen</li> <li>Declive</li> <li>Folium</li> <li>Tuber</li> <li>Pyramid</li> <li>Uvula</li> <li>Nodule</li> </ol>	Ala Quadrangular lobule Simple lobule Superior semilunar lobule Inferior semilunar lobule Biventral lobule Tonsil Flocculus

In Fig. 26.4, note that each part of the vermis has a lateral extension. However, the *lingula* does not have any lateral extension.

# MORPHOLOGICAL AND FUNCTIONAL DIVISIONS OF CEREBELLUM

1 The *archicerebellum* phylogenetically is the oldest part of the cerebellum. It is made up of the flocculonodular lobe and the lingula. It is chiefly vestibular

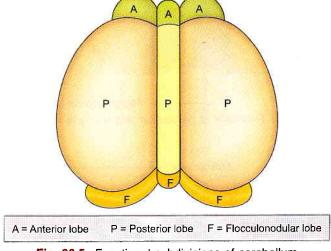

Fig. 26.5: Functional subdivisions of cerebellum

in its connections. It controls the axial musculature and the bilateral movements used for locomotion and maintenance of equilibrium (Fig. 26.5).

- 2 The *paleocerebellum* is the next part of the cerebellum to appear. It is made up of the anterior lobe (except lingula), and the pyramid and uvula of the inferior vermis. Its connections are chiefly spinocerebellar. It controls tone, posture and crude movements of the limbs.
- The neocerebellum is the newest part of the cerebellum to develop. It is made up of the posterior/middle lobe (the largest part of the cerebellum) except the pyramid and uvula of the inferior vermis. It is primarily concerned with the regulation of fine movements of the body.



#### **FUNCTIONALLY**

The anterior and posterior lobes are organized into 3 longitudinal zones—lateral, intermediate and vermis (Fig. 26.6).

#### Lateral Zone

Connected with association areas of the brain and is involved in planning and programming muscular activities.

#### Intermediate Zone

Concerned with control of muscles of hands, fingers, feet and toes.

## **Vermis**

Concerned with control of muscles of trunk, neck, shoulders and hips.

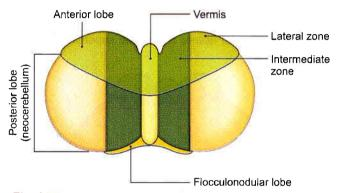

Fig. 26.6: Functions of cerebellum according to the zones

#### Flocculonodular Lobe

This lobe functions with vestibular system in controlling equilibrium.

#### **CONNECTIONS OF CEREBELLUM**

The fibres entering or leaving the cerebellum are grouped to form three peduncles (Latin *small foot*) which connect the cerebellum to the midbrain, the pons and the medulla (Fig. 26.7). The constituent fibres in them are given in Table 26.1 and Figs 26.7 and 26.8.

It is clear from Table 26.1 that the middle and inferior peduncles are chiefly afferent to the cerebellum and that the superior cerebellar peduncle is chiefly efferent in nature.

### GREY MATTER OF CEREBELLUM

It consists of the cerebellar cortex and the cerebellar nuclei. There are four pairs of nuclei:

- 1 Nucleus dentatus is neocerebellar.
- 2 Nucleus globosus, and
- 3 Nucleus emboliformis are paleocerebellar.
- 4 Nucleus fastigii is archicerebellar (Fig. 26.9).

# **Histological Structure**

The structure of cerebellum is uniform throughout, i.e. is homotypical. In contrast the structure of cerebral cortex varies in different areas, i.e. it is heterotypical.

Grey matter contains basket cells which inhibit body of Purkinje cells.

It also has stellate cell which inhibits dendrites of Purkinje cell (Figs 26.10a and b).

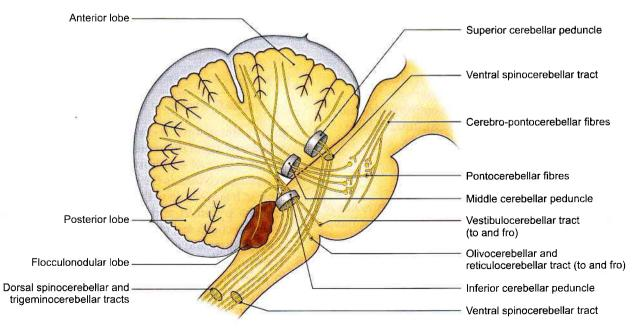

Fig. 26.7: Connections of cerebellum



water ver a tala awyang talah	Table 26.1: Constituents of the cerebellar peduncles	
Peduncle	Afferent tracts	Efferent tracts
A. Superior cerebellar peduncle (connects cerebellum to midbrain)	<ol> <li>Anterior spinocerebellar</li> <li>Tectocerebellar</li> </ol>	<ol> <li>Cerebellorubral</li> <li>Dentatothalamic</li> <li>Dentato-olivary</li> <li>Fastigioreticular</li> </ol>
B. Middle cerebellar peduncle (connects cerebellum to pons)	Pontocerebellar (part of the cortico-pontocerebellar pathway)	
C. Inferior cerebellar peduncle (connects cerebellum to medulla oblongata)	<ol> <li>Posterior spinocerebellar</li> <li>Cuneocerebellar (posterior external arcuate fibres)</li> <li>Olivocerebellar</li> <li>Parolivocerebellar</li> <li>Reticulocerebellar</li> <li>Vestibulocerebellar</li> <li>Anterior external arcuate fibres</li> <li>Striae medullaris</li> <li>Trigeminocerebellar</li> </ol>	<ol> <li>Cerebellovestibular</li> <li>Cerebello-olivary</li> <li>Cerebelloreticular</li> </ol>

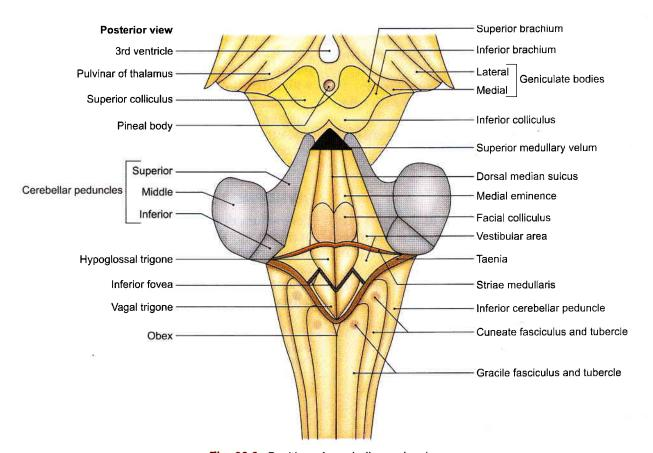

Fig. 26.8: Position of cerebellar peduncles

### Purkinje Cell

It is the characteristic cell of cerebellum. It gets stimulated by climbing fibres coming from inferior olivary nucleus.

The main output of this cell is to cerebellar nuclei and is inhibitory in nature.

The inner granular layer contains granule cell. It receives input from mossy fibres and send efferent to Purkinje cell via parallel fibres. Axons of granule cell form parallel fibres.

Granular layer also contains Golgi cells which are inhibitory interneurons.



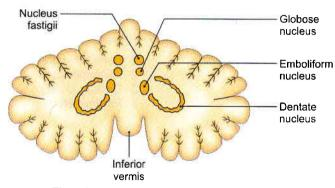

Fig. 26.9: Positions of intracerebellar nuclei

Mossy fibres carry most input to cerebellum. These end in the granule cells.

Four types of neurons of cerebellum, i.e. Purkinje, basket, stellate, and Golgi are inhibitory. Only the granular cells are excitatory.

## **BLOOD SUPPLY**

Cerebellum is supplied by two superior cerebellar arteries, two anterior inferior cerebellar arteries and two posterior inferior cerebellar arteries.

Superior cerebellar is a branch of basilar artery.

Anterior inferior cerebellar is a branch of basilar artery.

Posterior inferior cerebellar is a branch of vertebral artery.

Veins drain into neighbouring venous sinuses.

## **FUNCTIONS OF CEREBELLUM**

Cerebellum controls the same side of the body. Its influence is ipsilateral. This is in marked contrast to other parts of brain most of which control the opposite half of the body.

Coordinates voluntary movements so that they are smooth, balanced and accurate.

Cerebellum controls tone, posture and equilibrium. This is chiefly done by the archicerebellum and paleocerebellum.

Flocculonodular lobe is connected to vestibular nuclei. It is involved in maintenance of muscle tone and posture. Spinocerebellum, vermis and intermediate regions receive afferents from motor cortex via cortico-pontocerebellar fibres.

All sensory information of muscles, joints, cutaneous, auditory and visual parts are relayed here. Spinocerebellar tracts carry information from the same side (Fig. 26.11).

Vermal part controls axial muscles, and thus maintains posture. Paramedian areas are involved in control of distal group of muscles to bring smooth coordinated activity.

Cerebellum functions as "comparator". It receives information from cerebrum and spinal cord. It corrects and modifies ongoing movements through thalamocortical projections, reticulospinal and rubrospinal tracts.

Neocerebellum is responsible for fine tuning of motor performance for precise movements. It helps in planning and production of skilled movements along with cerebrum.

It has been seen by functional magnetic resonance imaging (fMRI) that if fingers of right hand are moved repetitively, the activity is seen in precentral gyrus of left cerebral cortex and in anterior quadrangular lobule of right cerebellar hemisphere.

## **DEVELOPMENT**

Cerebellum develops from the neurons of alar lamina of metencephalic part of the rhombencephalic vesicle. These neurons migrate dorsally and form the rhombic lip which forms the cerebellum. The earliest part to develop is the archicerebellum. In its centre, the paleocerebellum develops, splitting the archicerebellar





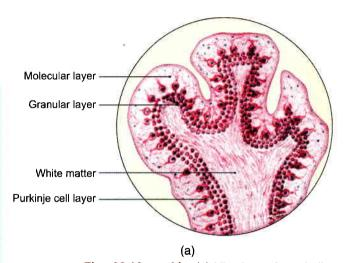

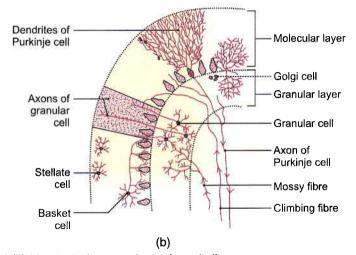

Figs 26.10a and b: (a) Histology of cerebellum, and (b) histological connections of cerebellar neurons

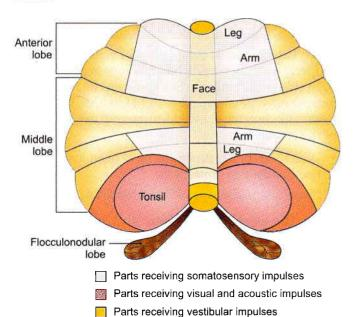

Fig. 26.11: Somatosensory projection areas in the cerebellar cortex

parts into two parts, the lingula and flocculonodular lobe. Lastly, the paleocerebellar part is also split by the development of neocerebellum in its centre into two parts, the anterior lobe except lingula and pyramid with uvula.

## **CLINICAL ANATOMY**

# **Cerebellar Dysfunction**

- Vermis lesions lead to truncal ataxia as connection of vermis to the vestibular nuclei are involved.
- Nystagmus is due to loss of labyrinthine connections of vermis to labyrinth. Vermis is also related to emotions.
- Anterior lobe lesion: Lesion of anterior lobe causes gait ataxia. There is incoordination of the lower limbs resulting in staggering gait and inability to walk in a straight line. It is also seen in alcoholics.
- Neocerebellar lesions: These lesions cause incoordination of voluntary movements of the upper limbs. It results in intention tremor, action tremor and overshoot movements.
- Speech is also defective. Phonation is defective due to loss of smoothness in expiratory muscles. Articulation is defective as there is less coordination between muscles of lip, tongue and palate.
- If there is thrombosis of one of six arteries nurturing cerebellum, "cerebellum cognitive affective syndrome" develops. These patients show inattention, grammatical errors in speech and patchy memory loss. Involvement of vermis results in dulling of emotional response. It is characterised by:

- a. Muscular hypotonia
- b. Intention tremors (tremors only during movements) tested by finger-nose and heel-knee tests.
- c. Adiadochokinesia which is inability to perform rapid and regular alternating movements, like pronation and supination.
- d. Nystagmus is to and fro oscillatory movements of the eyeballs while looking to either side.
- e. Scanning speech is jerky and explosive speech.
- f. Ataxic or unsteady gait.

## **SUMMARY**

Three parts: Archicerebellum

Paleocerebellum Neocerebellum

Three lobes: Anterior lobe

Middle or posterior lobe Flocculonodular lobe

Three fissures: Fissura prima

Horizontal fissure Posterolateral fissure

Three functional zones: Vermal zone for trunk and

girdle movement

Intermediate zone for hands/

feet

Lateral zone for planning and

programming movement

Three histological Molecular layer layers of grey matter: Purkinje cell layer

Granular cell layer

Three peduncles Superior cerebellar peduncle

to midbrain

Middle cerebellar peduncle to

pons

Inferior cerebellar peduncle to

medulla oblongata

Three deeper nuclei: Nucleus dentate with neocere-

bellum

Nucleus emboliformis and nucleus globose with paleocerebellum

Nucleus fastigii with flocculo-

nodular lobe

Three arteries for Superior cerebellar each hemisphere: Anterior inferior cerebellar

Anterior inferior cerebellar Posterior inferior cerebellar

Three functions: Tone, posture equilibrium by

flocculonodular lobe

Tone posture and crude movements by anterior lobe Smooth, accurate and balanced movements by middle lobe



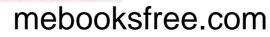

Three main symptoms (one for each lobe):

Truncal ataxia

flocculonodular lobe defect

Staggering gait in anterior

lobe defect

Defective speech middle lobe

defect

# **FACTS TO REMEMBER**

- Cerebellum or little brain acts like younger sibling of the large cerebrum. It controls tone, posture, equilibrium and fine movements of the body. It cannot initiate the movement.
- It is connected to medulla oblongata by inferior cerebellar peduncle.
- It is connected to pons by middle cerebellar
- It is connected to midbrain by superior cerebellar peduncle.
- Number of neurons are about half of the cerebrum, though it is much smaller than the cerebrum.
- Its structure is uniform throughout, i.e. homotypical.
- Its control is ipsilateral.

# CLINICOANATOMICAL PROBLEM

A 40-year-old female complained of inability to work properly with her right hand. She would sway to right side while walking. She could not do rapid pronation and supination of her right forearm. Magnetic resonance imaging showed a tumour in her right lobe of the cerebellum

- Which cerebellar functions have been lost to give rise to above symptoms?
- Name the peduncles of the cerebellum.

Ans: The cerebellum controls tone, posture, equilibrium and control of fine movements of the body. The tumour has disrupted these functions, giving rise to symptoms from which she is suffering.

Cerebellum is connected to medulla oblongata by inferior cerebellar peduncle

It is connected to pons by middle cerebellar peduncle.

It is also connected to midbrain by superior cerebellar peduncle.

#### MULTIPLE CHOICE QUESTIONS

- 1. The ratio of cerebellum to cerebrum in an adult is:
  - a. 1:8

b. 1:16

- c. 1:4
- d. 1:20
- 2. Purkinje cells are situated in:
  - a. Cerebral cortex
  - b. Junction of molecular and granular layers of cerebellum
  - c. Granular layer of cerebellum
  - d. Nucleus emboliformis
- 3. What is the true about cerebellum:
  - a. It is situated in posterior cranial fossa behind pons and medulla oblongata
  - b. It is an infratentorial structure that coordinate voluntary movements of body
  - c. Its structure is homotypical
  - d. All of the above
- **4.** Which lobe is smallest in cerebellum?
  - a. Flocculonodular lobe
  - b. Middle lobe
  - c. Anterior lobe
  - d. Posterior lobe

- 5. Which of following region of cerebellum is concerned with planning and programming muscular activities?
  - a. Intermediate zone b. Vermis
  - c. Lateral zone
- d. Flocculonodular zone
- 6. Which is the afferent tract of superior cerebellar peduncle?
  - a. Reticulocerebellar b. Frontocerebellar
  - c. Tectocerebellar
- d. Striae medullaris
- 7. Which function of cerebellum is not true?
  - a. Its function as comparator
  - b. Vermal part controls axial muscle and thus maintains posture
  - c. Archicerebellum and paleocerebellum controls muscles of hand, finger, feet and toes
  - d. Flocculonodular lobe is connected to vestibular nuclei. It maintains posture of the body
- **8.** Superior cerebellar peduncle contains which of the following fibres?
  - a. Posterior spinocerebellar
  - b. Olivocerebellar
  - c. Vestibulocerebellar
  - d. Anterior spinocerebellar

6. c 4. a 7. c 5. c 2. b 1. a 3. d

# **Fourth Ventricle**

Man's mind, once stretched by a new idea, never regains its original dimensions

—Boyee

#### INTRODUCTION

The cavity of hindbrain is called the fourth ventricle. It is a tent-shaped space situated between the pons and upper part of medulla oblongata in front and cerebellum behind. So it lies dorsal to pons and upper part of medulla oblongata and ventral to cerebellum.

It has lateral boundaries, floor, roof and a cavity (Figs 27.1 to 27.4).

# LATERAL BOUNDARIES

On each side, fourth ventricle is bounded (Fig. 27.1):

- 1 Inferolaterally by gracile, cuneate tubercles and inferior cerebellar peduncles.
- 2 Superolaterally by the superior cerebellar peduncles.

# **FLOOR**

It is also called 'Rhomboid fossa' because of its rhomboidal shape. The floor is formed by:

- 1 Posterior (dorsal) surface of lower or closed part of pons (Fig. 27.1).
- **2** Posterior (dorsal) surface of open or upper part of medulla oblongata.

## **Structural Layers**

The floor is lined by

- 1 Ependyma.
- 2 A thin layer of the neuroglia beneath the ependyma.
- **3** A layer of grey matter, forming the various nuclei deep to neuroglia.

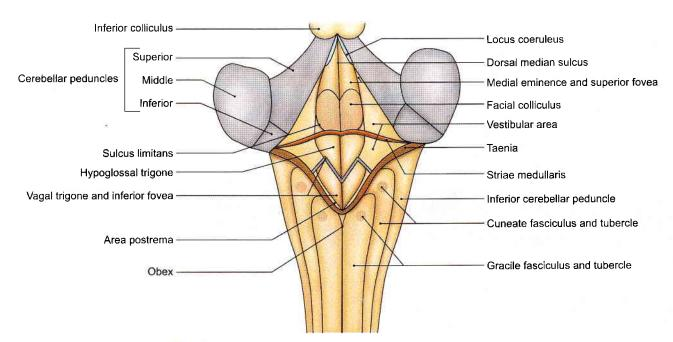

Fig. 27.1: Boundaries of IV ventricle and structures in its floor

mebooksfree.com



#### **Parts**

It is divisible into:

- 1 An upper triangular part formed by dorsal surface
- 2 A lower triangular part formed by dorsal surface of medulla.
- 3 The intermediate part is at the junction of pons and medulla. The intermediate part is prolonged laterally over the inferior cerebellar peduncle as the floor of lateral recess. This part is marked by transversely running fibres which are fibres of stria medullaris. These fibres represent fibres from arcuate nucleus to the opposite cerebellum.

#### Common Features of the Floor

- 1 Dorsal median sulcus divides the floor into two symmetrical halves (Fig. 27.1).
- 2 Medial eminence: One on each side of the median sulcus. The eminence is wider above and narrow below. It presents facial colliculus just opposite and medial to a depression called superior fovea. Deep to the colliculus is the genu of the facial nerve formed by this nerve looping around the abducent nucleus. Hypoglossal triangle occupies the lower narrow part of the eminence. Beneath this triangle lies hypoglossal nucleus.
- 3 A sulcus limits the medial eminence on the lateral side, in the upper most part (pontine part) the sulcus limitans overlies an area that is bluish in colour and is called *locus coeruleus*. The colour is due to presence of pigmented neurons which constitute substantia ferruginea.

The upper part of sulcus limitans is marked by a depression, the superior fovea which lies just lateral to facial colliculus.

In the medullary part of floor, the sulcus limitans is marked by a depression the inferior fovea. Descending from the fovea, there is a sulcus that runs obliquely towards midline. This sulcus divides medial eminence into two triangles. These are hypoglossal triangle medially and vagal triangle laterally. These overlie the hypoglossal nerve nucleus and of vagus nerve, respectively. Between the vagal triangle above and gracile tubercle below there is small area called the area postrema which may function as chemoreceptor.

4 Vestibular area: This lies lateral to the inferior fovea (sulcus limitans) which overlies the vestibular nuclei. This area is partly in the pons and partly in the medulla.

#### **ROOF**

The roof of the ventricle is diamond-shaped and can be divided into superior and inferior parts (Fig. 27.2). The superior or cranial part of roof is formed by superior cerebellar peduncles and superior medullary velum. The superior cerebellar peduncles on emerging from central white matter of cerebellum pass first cranially and ventrally forming at first lateral boundaries of ventricles. On approaching the inferior colliculi, they converge and then intermingle over the ventricles and form part of the roof. The superior medullary velum fills the angular interval between the two superior cerebellar peduncles. It is covered on the dorsal surface by lingula of superior vermis.

The caudal inferior part of roof in most of its extent consists of an exceedingly thin sheet, entirely devoid of nervous tissue and formed by the ventricular ependyma and double fold of pia mater or the tela choroidea of the fourth ventricle which covers it





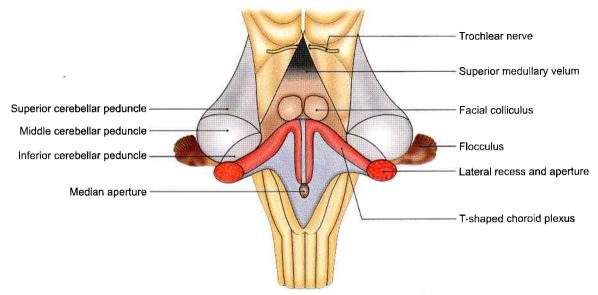

posteriorly. Caudally, the continuity of sheet is broken by a gap termed the *median aperture* through which the cavity of ventricle communicates freely with the subarachnoid space in the region of the cerebellomedullary cistern. The inferior medullary velum forms a small part of roof in the region lateral to the nodule of cerebellum.

Superior to the region of inferior medullary velum on each side, the layer of tela choroidea in contact with the ependyma of caudal part of roof reaches the inferolateral boundary of ventricular floor, which is marked by a narrow, white ridge termed *taenia*. The two taenia are continuous below with a small curved margin, the *obex* often used to denote the inferior angle itself.

#### Tela Choroidea of Fourth Ventricle

It is a double layer of pia mater which occupies the interval between the cerebellum and the lower part of the ventricle. Its posterior layer provides a covering of pia mater to the inferior vermis and, after covering the nodule, is reflected ventrally and caudally in immediate contact with ependyma. The tela choroidea with vascular fringes covered by secretory ependyma form the choroid plexuses of fourth ventricle. These project into lower part of roof of fourth ventricle. Each plexus (left or right) consists of a vertical limb lying next to midline and a horizontal limb extending into lateral recesses. The vertical limb of the two plexuses lie side by side so that whole structure is T-shaped. The vertical limbs of the T-shaped structure reach the median aperture and project into the subarachnoid space through it. The lateral ends of horizontal limbs reach the lateral apertures. The arterial supply of these plexuses is from the posterior inferior cerebellar arteries (Fig. 27.2).

#### Communication

The cavity of the fourth ventricle communicates inferiorly with the central canal and superiorly with cerebral aqueduct (Fig. 27.3).

# Openings in the Roof

In the caudal part of roof of fourth ventricle there are three openings, one median and two lateral (Fig. 27.3).

The median aperture of fourth ventricle alternatively known as *foramen of Magendie* is a large opening situated caudal to nodule. This opening provides the principal communication between ventricular system and subarachnoid space. The lateral apertures, also known as *foramina of Luschka*, are situated at the ends of lateral recesses and are partly occupied by parts of choroid plexuses which protrude into subarachnoid space. Through these also fourth ventricle communicates with subarachnoid space.

# **ANGLES**

Superior angle: Continuous with cerebral aqueduct.

*Inferior angle:* Continuous below with central canal of spinal cord (Fig. 27.3).

Lateral angles: One on each side towards the inferior cerebellar peduncles.

### **RECESSES OF FOURTH VENTRICLE**

These are extensions of the main cavity of ventricle. Five recesses have been identified (Fig. 27.4).

1 Two lateral recesses one on each side. Each lateral recess passes laterally in the interval between the inferior cerebellar peduncle (ventrally) and the peduncle of flocculus dorsally reaching as far as the medial part of flocculus.

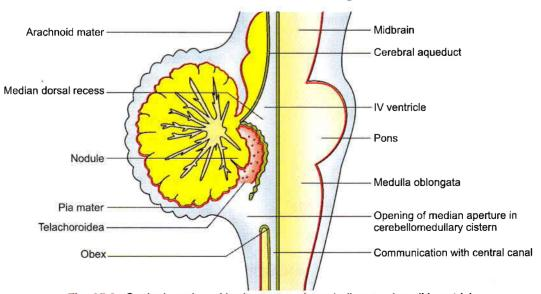

Fig. 27.3: Sagittal section of brain stem and cerebellum to show IV ventricle



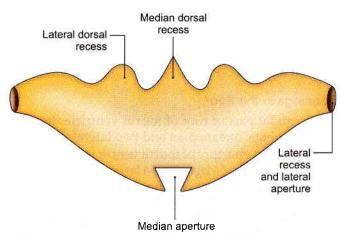

Fig. 27.4: Recesses and apertures of the fourth ventricle

- 2 One recess present in the median plane, is known as median dorsal recess. It extends dorsally into white core of cerebellum and lies cranial to nodule.
- 3 Two lateral dorsal recesses, one on each side. Each lateral dorsal recess extend dorsally lateral to the nodule and cranial to the inferior medullary velum. These lie on either side of median dorsal recess.

#### CLINICAL ANATOMY

- Vital centres are situated in the vicinity of vagal triangle. An injury to this area, therefore, would prove fatal.
- Înfratentorial brain tumours block the foramina of Luschka and Magendie situated in the roof of fourth ventricle. This results in marked early rise of intracranial pressure which causes headache, vomiting and papilloedema, etc.

# FACTS TO REMEMBER

- Vital centres like respiratory, cardiovascular centres are situated in the floor of IV ventricle.
- Fourth ventricle has 3 openings, one foramen of Magendie and two foramina of Luschka for the exit of used CSF into the subarachnoid space for absorption in the superior sagittal venous sinus.
- It also has 5 recesses to keep the CSF
- In its floor are nuclei of VI, VII, VIII, X and XII cranial nerves.

#### CLINICOANATOMICAL PROBLEM

A criminal was hanged to death

- How does death occur in hanging?
- Name the ligaments related to atlanto-occipital, atlantoaxial joints and ligaments between axis and occipital condyles.

Ans: The death during hanging occurs due to injury to transverse ligament of the atlas providing freedom to the bound dens of axis. The freed dens hits backwards on the vital centres in floor of fourth ventricle, resulting in immediate death.

Ligaments in this region are:

- Membrana tectoria
- · Vertical band of cruciate ligament
- Apical ligament
- Alar ligament
- Anterior atlanto-occipital membrane
- · Posterior atlanto-occipital membrane

#### MULTIPLE CHOICE QUESTIONS

- 1. What is situated in the vicinity of vagal triangle?
  - a. Vital centres
  - b. Respiratory centre
  - c. Cardiovascular centre
  - d. Vasomotor centre
- **2.** Inferolaterally IV ventricle is not bounded by?
  - a. Gracile tubercles
  - b. Cuneate tubercles
  - c. Inferior cerebellar peduncles
  - d. Superior cerebellar peduncles
- 3. Which of following nuclei are related to IV ventricle?
  - a. Facial nerve nucleus
  - b. Hypoglossal nucleus

- c. Vestibular nuclei
- d. All of the above
- 4. Area postrema functions as:
  - a. Chemoreceptor
  - b. Osmoreceptor
  - c. Nocireceptor
  - d. None of the above
- **5.** Which structure form choroid plexus?
  - a. Tela choroidea with secretory ependyma
  - b. Obex
  - c. Lateral recess
  - d. Secretory ependyma

**ANSWERS** 

1.a 2.d 3.d 4.a 5.a



# Cerebrum

Knowledge is beller than wealth. You have to look after wealth, knowledge looks after you.

Our life is what our thoughts make it
—M Aurelius

### INTRODUCTION

The cerebrum (Latin *brain*) is the largest part of the brain. It occupies anterior and middle cranial fossae and the supratentorial part of the posterior cranial fossa.

The cerebral hemispheres have complicated folds called *gyri*. The groves between the gyri are called *sulci*.

The appearance of sulci and gyri increases the surface area for the neurons many times, without increasing the size of the brain.

There is free flow of information in the central nervous system; between two hemispheres through the commissural fibres; between various parts of one hemisphere through the association fibres and between upper and lower parts through the projection fibres.

Internal capsule contains lots of fibres packed in its "limbs". It is supplied by the "end artery". The rupture of "end artery" may cause the "end" of the human being concerned, if not treated properly.

### DISSECTION

Keep the cerebrum in a position so that the longitudinal fissure faces superiorly. Identify the convex strong band of white matter, the corpus callosum, binding parts of the medial surfaces of the two cerebral hemispheres. Define splenium as the thick rounded part of corpus callosum.

Divide the corpus callosum in the median plane starting from the splenium towards the trunk, genu and rostrum. Inferior to the trunk of corpus callosum extend the incision into the tela choroidea of the lateral and third ventricles, and the interthalamic adhesion connecting the medial surfaces of two thalami.

Identify the thin septum pellucidum connecting the inferior surfaces of corpus callosum to a curved band of white matter—anterior column of the fornix. Look for

the anterior commissure just at the anterior end of the anterior column of fornix.

Turn the brain upside down and identify optic chiasma. Divide the optic chiasma, anterior communicating artery, infundibulum and a thin groove between the adjacent mammillary bodies, posterior cerebral artery close to its origin. Carry the line of division around the midbrain to join the two ends of the median cut. Separate the right and the left cerebral hemispheres.

In the two hemisphere, identify the three surfaces, four borders, three poles. Identify the central sulcus, posterior ramus of lateral sulcus, parieto-occipital sulcus and preoccipital notch. Join parieto-occipital sulcus to preoccipital notch. Extend the line of posterior ramus of lateral sulcus till the previous line. Now demarcate the four lobes of the superolateral surface of each cerebral hemisphere (Figs 28.1 and 28.2).

Strip the meninges from the surfaces. Identify the vessels on the surfaces of hemisphere. Demarcate the main sulci and gyri on the superolateral surface, medial surface and inferior surface of hemisphere.

Make thin slice through the part of the calcarine sulcus, posterior to its junction with the parieto-occipital sulcus. Identify the stria running through it. On cutting series of thin slices try to trace the extent of visual stria.

#### **Features**

The cerebrum is made of two cerebral hemispheres which are incompletely separated from each other by the median *longitudinal fissure*. The two hemispheres are connected to each other across the median plane by the corpus callosum. Each hemisphere contains a cavity, called the lateral ventricle. The surface area of cerebrum is 2000 sq. cm.

# mebooksfree.com



# **CEREBRAL HEMISPHERE**

### **EXTERNAL FEATURES**

Each hemisphere has the following features:

### **Three Surfaces**

- 1 The *superolateral surface* is convex and is related to the cranial vault (Figs 28.1 and 28.2).
- **2** The *medial surface* is flat and vertical. It is separated from the corresponding surface of the opposite hemisphere by the falx cerebri and the longitudinal fissure (Fig. 28.3).
- **3** The *inferior surface* is irregular. It is divided into an anterior part, the *orbital surface*, and a posterior part,

the *tentorial surface*. The two parts are separated by a deep cleft called the stem of the lateral sulcus.

# **Four Borders**

- 1 *Superomedial border* separates the superolateral surface from the medial surface (Fig. 28.1).
- 2 *Inferolateral border* separates the superolateral surface from the inferior surface. The anterior part of this border is called the *superciliary border*. There is a depression on the inferolateral border situated about 5 cm in front of the occipital pole: it is called the preoccipital notch (Fig. 28.1).
- 3 *Medial orbital border* separates the medial surface from the orbital surface.
- 4 *Medial occipital border* separates the medial surface from the tentorial surface (Fig. 28.4).

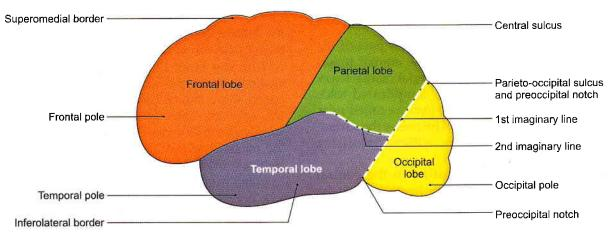

Fig. 28.1: Superolateral surface of cerebral hemisphere

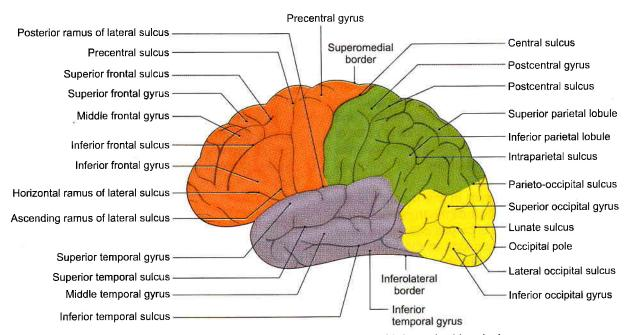

Fig. 28.2: Sulci and gyri on superolateral surface of left cerebral hemisphere

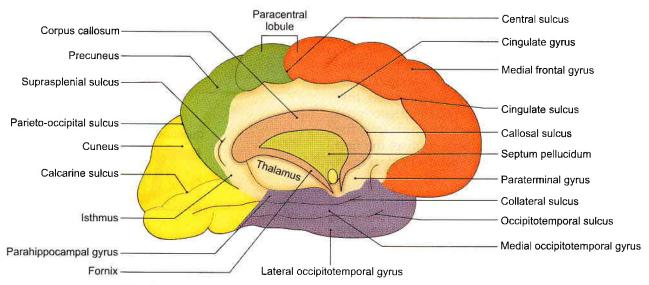

Fig. 28.3: Sulci and gyri on the medial surface of left cerebral hemisphere

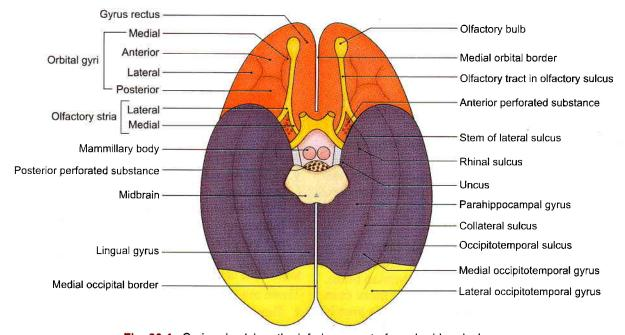

Fig. 28.4: Gyri and sulci on the inferior aspect of cerebral hemisphere

# **Three Poles**

- 1 Frontal pole, at the anterior end.
- 2 Occipital pole, at the posterior end.
- 3 *Temporal pole*, at the anterior end of the temporal lobe (Fig. 28.1).

#### **Lobes of Cerebral Hemisphere**

Each cerebral hemisphere is divided into four lobes—frontal, parietal, occipital and temporal. Their positions correspond, very roughly, to that of the corresponding bones. The lobes are best appreciated on the superolateral surface (Fig. 28.2). The sulci separating the lobes on this surface are as follows:

- 1 The *central sulcus* begins at the superomedial border of the hemisphere a little behind the midpoint between the frontal and occipital poles. It runs on the superolateral surface obliquely downwards and forwards and ends a little above the posterior ramus of the lateral sulcus (Fig. 28.2).
- 2 It is seen that the *lateral sulcus* separates the orbital and tentorial parts of the inferior surface. Laterally, this sulcus reaches the superolateral surface where it divides into anterior, ascending and posterior branches. The largest of these, the *posterior ramus of the lateral sulcus* passes backwards and slightly upwards over the superolateral surface.

# mebooksfree.com



- 3 The *parieto-occipital* sulcus is a sulcus of the medial surface. Its upper end cuts off the superomedial border about 5 cm in front of the occipital pole.
- **4** The *preoccipital notch* is an indentation on the inferolateral border, about 5 cm in front of the occipital pole.

The division is completed by drawing one line joining the parieto-occipital sulcus to the preoccipital notch; and another line continuing backwards from the posterior ramus of the lateral sulcus to meet the first line. The boundaries of each lobe will now be clear from Fig. 28.1.

### Insula

Insula lies deep in floor of lateral fissure surrounded by a circular sulcus and overlapped by adjacent cortical areas, the opercula.

Insula comprises frontal operculum between anterior and ascending rami of lateral sulcus.

Frontoparietal operculum between ascending and posterior rami of lateral sulcus.

The temporal opercula below posterior ramus of lateral sulcus formed by superior temporal gyri.

Insula is a pyramidal area, apex near anterior perforated substance.

Three zones are seen here—afferents reach from ventral posterior nucleus of the thalamus, medial geniculate body and part of pulvinar.

Efferents reach from areas 5, 7, olfactory, limbic system and amygdala.

Role of anterior insular cortex is in olfaction and taste. Role of posterior insular cortex is in language function.

### Cerebral Sulci and Gyri

Cerebral cortex is folded into gyri (Greek *circle*) which are separated from each other by sulci. This pattern increases the surface area of the cortex. In human brain, the total area of the cortex is estimated to be more than 2000 cm², and approximately two-thirds of this area is hidden from the surface within the sulci.

The pattern of folding of the cortex is not entirely haphazard. It is largely determined by the differential growth of specific functional areas of the cortex, because many of the sulci bear a definite topographical relation to these areas. A few types of sulci are given below.

# According to Function

- 1 *Limiting sulcus* separates at its floor two areas which are different functionally and structurally. An example is the central sulcus between the motor and sensory areas (Fig. 28.5a).
- 2 Axial sulcus develops in the long axis of a rapidly growing homogeneous area. An example is the postcalcarine sulcus in the long axis of the striate area (Fig. 28.5b).



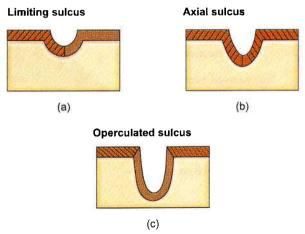

Figs 28.5a to c: Types of sulci

**3** *Operculated sulcus* separates by its lips two areas, and contains a third area in the walls of the sulcus. An example is the lunate sulcus (Fig. 28.5c).

# According to Formation

- 1 Primary sulci formed before birth
- 2 Secondary sulcus is produced by factors other than the exuberant growth in the adjoining areas of the cortex. Examples are the lateral and parieto-occipital sulci.

#### According to Depth

- 1 Complete sulcus is very deep so as to cause elevation in the walls of the lateral ventricle. Examples are the collateral and calcarine sulci.
- 2 Incomplete sulci are superficially situated and are not very deep, e.g. precentral sulcus.

# Sulci and Gyri on Superolateral Surface

These are shown in Fig. 28.2 and Table 28.1.

- 1 The *central sulcus* (Latin *furrow*) has been described above. The upper end of the sulcus extends for a short distance on to the medial surface (where it will be examined later).
- 2 We have seen that the *lateral sulcus* begins on the inferior surface. On reaching the lateral surface, it divides into three rami. The largest of these is the *posterior ramus*. The posterior end of this ramus turns upwards into the temporal lobe. The other rami of the lateral sulcus are the *anterior horizontal and anterior ascending rami*. They extend into the lower part of the frontal lobe.
- 3 The frontal lobe is further divided by the following sulci.
  - a. The *precentral sulcus* runs parallel to the central sulcus, a little in front of it. The *precentral gyrus* lies between the two sulci (Table 28.1).



		 Table 28.1: Sulci and	gyri of the cerebrum			
Su	rface/Lobe	Sulci	Gyri			
I.	Superolateral surface					
	1. Frontal lobe	A. Precentral     B. Superior frontal     C. Inferior frontal	<ul> <li>a. Precentral</li> <li>b. Superior frontal</li> <li>c. Middle frontal</li> <li>d. Inferior frontal which also contains anterior horizontal and anterior ascending rami of the lateral sulcus, and the pars orbitalis, pars triangularis and pars opercularis</li> </ul>			
	2. Parietal lobe	A. Postcentral B. Intraparietal	<ul> <li>a. Postcentral</li> <li>b. Superior parietal lobule</li> <li>c. Inferior parietal lobule, which is divided into 3 parts: <ol> <li>The anterior, supramarginal,</li> <li>The middle, angular, and</li> <li>The posterior, over the upturned end of inferior temporal sulcus</li> </ol> </li> </ul>			
	3. Temporal lobe	A. Superior temporal     B. Inferior temporal	<ul><li>a. Superior temporal,</li><li>b. Middle temporal</li><li>c. Inferior temporal</li></ul>			
	4. Occipital lobe	A. Transverse occipital     B. Lateral occipital     C. Lunate     D. Superior and inferior polar     E. Calcarine	<ul><li>a. Arcus parieto-occipitalis</li><li>b. Superior occipital</li><li>c. Inferior occipital</li><li>d. Gyrus descendens</li></ul>			
II.	Medial surface	A. Anterior parolfactory     B. Posterior parolfactory     C. Cingulate     D. Callosal     E. Suprasplenial or subparietal     F. Parieto-occipital     G. Calcarine	<ul> <li>a. Paraterminal</li> <li>b. Parolfactory (subcallosal area)</li> <li>c. Medial frontal</li> <li>d. Paracentral lobule</li> <li>e. Cingulate</li> <li>f. Cuneus</li> <li>g. Precuneus</li> </ul>			
III.	Inferior surface	A. Olfactory B. H-shaped orbital sulci C. Collateral D. Rhinal E. Occipitotemporal	a. Gyrus rectus b. Anterior orbital c. Posterior orbital d. Medial orbital e. Lateral orbital f. Lingual g. Uncus h. Parahippocampal i. Medial occipitotemporal j. Lateral occipitotemporal			
h	h. The area in front of the precentral culcus is divided.					

- b. The area in front of the precentral sulcus is divided into superior, middle and inferior frontal gyri by the superior and inferior frontal sulci.
- c. The anterior horizontal and anterior ascending rami of the lateral sulcus (*see* above) subdivide the inferior frontal gyrus into three parts, (*pars orbitalis*, *pars triangularis*, *and pars opercularis*).
- **4** The parietal lobe is further subdivided by the following sulci.
  - a. The *postcentral sulcus* runs parallel to the central sulcus, a little behind it. The postcentral gyrus *lies between the two sulci*.
  - b. The area behind the postcentral gyrus is divided into the superior and inferior parietal lobules by the intraparietal sulcus.
- c. The inferior parietal lobule is invaded by the upturned ends of the posterior ramus of the lateral sulcus, and of the superior and inferior temporal sulci. They divide the inferior parietal lobule into anterior, middle and posterior parts. The anterior part is called the *supramarginal gyrus*, and the middle part is called the *angular gyrus*.
- 5 The superior and inferior temporal sulci divide the temporal lobe into superior, middle and inferior temporal gyri.
- **6** The occipital lobe is further subdivided by the following sulci.
  - a. The *lateral occipital sulcus* divides this lobe into the *superior and inferior occipital gyri*.



- b. The *lunate sulcus* separates these gyri from the occipital pole.
- c. The area around the parieto-occipital sulcus is the *arcus parieto-occipitalis*. It is separated from the superior occipital gyrus by the *transverse occipital sulcus*.

# Sulci and Gyri on Medial Surface

Confirm the following facts by examining (Fig. 28.3).

The central part of the medial aspect of the hemisphere is occupied by the *corpus callosum*. The corpus callosum is divisible into the *genu* (anterior end), the *body*, and the *splenium* (posterior end). It is made up of nerve fibres connecting the two cerebral hemispheres. Below the corpus callosum, there are the *septum pellucidum*, the *fornix* and the *thalamus*. In the remaining part of the medial surface, identify the following sulci.

- 1 The *cingulate sulcus* starts in front of the genu and runs backwards parallel to the upper margin of the corpus callosum. Its posterior end reaches the superomedial border a little behind the upper end of the central sulcus (Table 28.1).
- **2** The *suprasplenial sulcus* lies above and behind the splenium.
- 3 The *calcarine sulcus* begins a little below the splenium and runs towards the occipital pole. It gives off the *parieto-occipital sulcus* which reaches the superolateral surface.
- 4 A little below the genu, there are two small anterior and posterior *parolfactory sulci*.

The following gyri can now be identified.

- 1 The *cingulate gyrus* lies between the corpus callosum and the cingulate sulcus. Its posterior part is bounded above by the *suprasplenial sulcus* and is divided into anterior and posterior parts.
- **2** The U-shaped gyrus around the end of the central sulcus is the *paracentral lobule*. It is usually divided into anterior and posterior parts.
- **3** The area between the cingulate gyrus and the superomedial border, in front of the paracentral lobule is called the *medial frontal gyrus*.
- **4** The quadrangular area between the suprasplenial sulcus and the superomedial border is called the *precuneus*.
- 5 The triangular area between the parieto-occipital sulcus (above) and the calcarine sulcus (below) is called the *cuneus*.
- **6** A narrow strip between the splenium and the stem of the calcarine sulcus is the *isthmus*.
- 7 The *paraterminal gyrus* lies just in front of the lamina terminalis.
- 8 The *parolfactory gyrus* lies between the anterior and posterior parolfactory sulci.

# Sulci and Gyri on the Orbital Surface

- 1 Parallel to the medial orbital border there is the *olfactory sulcus*: between these two there is the *gyrus rectus*. The rest of the orbital surface is subdivided by an H-shaped sulcus into *anterior*, *posterior*, *medial and lateral orbital gyri*.
- 2 The stem of the lateral sulcus lies deep between the temporal pole and orbital surface (Fig. 28.4).

# Sulci and Gyri on the Tentorial Surface

This area presents two sulci running anteroposteriorly. The medial one is the *collateral sulcus*, and the lateral is the *occipitotemporal sulcus*. On the medial side of the temporal pole, there is the *rhinal sulcus*.

The gyri are as follows.

- 1 The part medial to the rhinal sulcus is the *uncus*.
- 2 The part medial to the collateral sulcus is the *parahippocampal gyrus*. Its posterior part is limited medially by the calcarine sulcus. It is joined to the cingulate gyrus through the isthmus (Fig. 28.3).
- 3 The part lateral to the collateral sulcus is divided into medial and lateral occipitotemporal gyri by the occipitotemporal sulcus.

# Structural and Functional Types of the Cortex

- 1 Allocortex (archipallium): It is the original olfactory cortex, and is represented by rhinencephalon (piriform area and hippocampal formation). Structurally, it is simple and is made up of only three layers.
- 2 Isocortex (neopallium): It is the lately acquired cortex, containing various centres other than those for smell. Structurally, it is thick and six layered. It is subdivided into the following.
  - a. Granular cortex (koniocortex or dust cortex). It is basically a sensory cortex.
  - b. Agranular cortex. This is the motor cortex.

# FUNCTIONAL OR CORTICAL AREAS OF CEREBRAL CORTEX

There are three basic functional divisions of cerebral cortex:

- 1 Motor areas: The primary motor area has been identified on the basis of elicitation of motor responses at a low threshold of electric stimulation which gives rise to contraction of skeletal musculature. These areas give origin to corticospinal and corticonuclear fibres (Fig. 28.6).
- **2** Sensory areas: In these areas, electrical activity can be recorded if appropriate sensory stimulus is applied to a particular part of the body (Fig. 28.7).
  - The ventral posterior nucleus of thalamus is main source of afferent fibres for the first sensory area. This thalamic nucleus is the site of termination of all



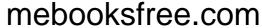

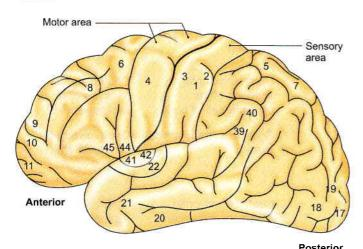

Fig. 28.6: Some of the areas of Brodmann on the superolateral surface of right cerebral hemisphere

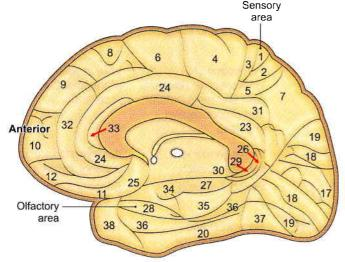

Fig. 28.7: Some of the areas of Brodmann on the medial surface of right cerebral hemisphere

the fibres of the medial lemniscus and of most of the spinothalamic and trigeminothalamic tracts.

3 Association areas: In these regions, the direct sensory or motor responses are not elicited. These areas integrate and analyse the responses from various sources. Many such areas are known to have motor or sensory functions.

The motor and sensory functions also overlap in the same region of cortex. If the motor function is predominant, it is known as motor-sensory (Ms) and where sensory function is predominant, it is called sensorimotor (Sm).

# **Motor Areas**

#### Primary Motor Area

It is located in the precentral gyrus, including the anterior wall of central sulcus, and in the anterior part of paracentral lobule on the medial surface of cerebral hemispheres. This corresponds to area 4 of Brodmann.

Electrical stimulation of primary motor area elicits contraction of muscles that are mainly on the opposite side of body. Although cortical control of musculature is mainly contralateral, there is significant ipsilateral control of most of the muscles of the head and axial muscles of the body. The contralateral half of the body is represented as upside down, except the face. The pharyngeal region, tongue are represented in the most ventral and lower part of precentral gyrus, followed by the face, hand, arm, trunk and thigh. The remainder of leg, foot and perineum is on the medial surface of hemisphere in the paracentral lobule (Fig. 28.8).

Another significant feature in this area is that the size of the cortical area for a particular part of the body is determined by the functional importance of the part and its need for sensitivity and intricacy of the movements of that region. The area for the face, especially the *larynx and lips*, is therefore disproportionately large and a large area is assigned to the hand particularly the thumb and index finger. Movements of joints are represented rather than individual muscles (Table 28.2).

#### Premotor Area

This area coincides with the Brodmann's area 6 and is situated anterior to motor area in the superolateral and medial surfaces of the hemisphere. The premotor area contributes to motor function by its direct contribution to the pyramidal and other descending motor pathways and by its influence on the primary motor cortex (Fig. 28.9).

In general, the primary motor area is the cortex in which execution of movements originates and relatively simple movements are maintained. In contrast, the

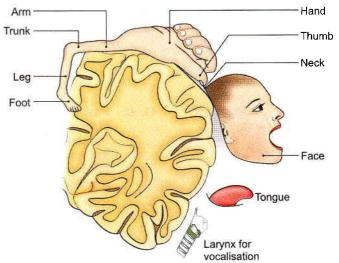

Fig. 28.8: Motor homunculus on the precentral gyrus



		 Tab	le 28.2: Functional	areas of the cer	ebral cortex	
Lobe	Area	Area no.	Location	Representation of body parts	Function	Effect of lesion
Frontal lobe	Motor area	4	Precentral gyrus and paracentral lobule	Upside down	Controls voluntary activities of the opposite half of body	Contralateral paralysis and Jacksonian fits
ī.	Premotor area	6	Posterior parts of superior, middle and inferior frontal gyri	=	Controls extrapyramidal system	Often mixed with pyramidal effect
	Frontal eye field	6, 8	Posterior part of middle frontal gyrus	<del>-</del>	Controls horizontal conjugate movements of the eyes	Horizontal conjugate movements are los
	Motor speech area (Broca's area)	44, 45	Pars triangularis and pars opercularis	=	Controls the spoken speech	Aphasia (motor)
	Prefrontal area	9,10,11 12	The remaining large, anterior part of frontal lobe	-	Controls emotions, concentration, attention initiative and judgement	Loss of orientation
Parietal lobe	Sensory (somesthetic) area	3, 1, 2	Postcentral gyrus and paracentral lobule	Upside down	Perception of exteroceptive (touch, pain and temperature) and proprioceptive impulses	Loss of appreciation of the impulses received
	Sensory association	5,7	Between sensory and visual areas	=	Stereognosis and sensory speech	Astereognosis and sensory aphasia
	Wernicke's area	22	Inferior part of parietal lobule	_	Sensory speech	Sensory aphasia
Occipital lobe	Visuosensory area or striate area	17	In and around the postcalcarine sulcus	Macular area has largest representation	Reception and perception of the isolated visual impressions of colour, size, form, motion, illumination and transparency	Homonymous hemianopia with macular sparing
	Visuopsychic area, parastriate and peristriate areas	18, 19	Surround the striate area	-	Correlation of visual impulses with past memory and recognition of objects seen, and also the depth	Visual agnosia
Temporal lobe	Auditosensory area	41, 42	Posterior part of superior temporal gyrus and anterior transverse temporal gyrus	_	Reception and perception of isolated auditory impressions of loudness, quality and pitch	Impaired hearing
	Auditopsychic area	22	Rest of the superior temporal gyrus	==	Correlation of auditory impressions with past memory and identification (interpretation) of the sounds heard	Auditory agnosia

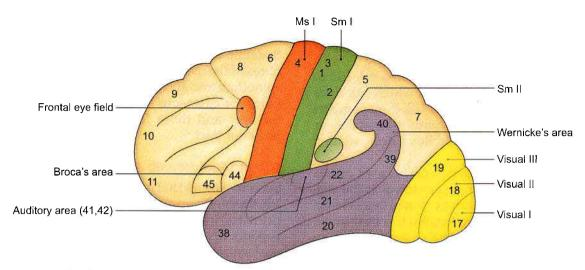

Fig. 28.9: Functional areas of superolateral aspect of simian left cerebral hemisphere

premotor area programmes skilled motor activity and thus directs the primary motor area in its execution. The premotor and primary motor areas are together referred to as the primary somatomotor area (Ms I). Both these areas give origin to corticospinal and corticonuclear fibres and receive fibres from cerebellum after relay in ventral intermediate nucleus of thalamus.

# Supplementary Motor Area (Ms II)

It is predominantly motor in function. This motor area is in the part of area 6 that lies on the medial surface of the hemisphere anterior to the paracentral lobule. Different parts of body are represented within this area. It differs from the main motor area in that its stimulation produces bilateral movements (Fig. 28.10).

# Motor Speech Area of Broca's (French neurologist 1824–80)

This area occupies the opercular and triangular portions of the inferior frontal gyrus corresponding to the area 44 and 45 of Brodmann. This is present on the left side in

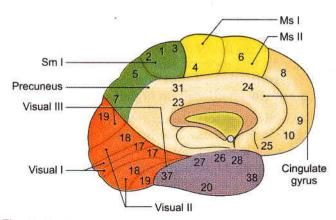

Fig. 28.10: Functional areas on the medial surface of left cerebral hemisphere

98% of right handed persons. In 70% of left handers, it is again present in left hemisphere. Only in 30%, it is situated in right hemisphere (Fig. 28.9).

## Frontal Eye Field

It lies in the middle frontal gyrus just anterior to precentral gyrus. It is the lower part of area 8 of Brodmann on the lateral surface of cerebral hemisphere, extending slightly beyond that area. Electrical stimulation of this area causes deviation of both the eyes to the opposite side. This is called conjugate movements of eyes. Movements of the head and dilatation of pupil may also occur. This area is connected to the cortex of occipital lobe which is concerned with vision.

#### Pretrontal Cortex

Prefrontal cortex is a large area lying anterior to the precentral area. It includes the superior, middle, and inferior frontal gyri, medial frontal gyrus, orbital gyri and anterior half of the cingulate gyrus. These include Brodmann's areas 9, 10, 11 and 12. This area is connected to other areas of the cerebral cortex, corpus striatum, thalamus and hypothalamus. It is also connected to cerebellum through the pontine nuclei. It controls emotions concentration, attention, initiative and judgement.

#### CLINICAL ANATOMY

#### Motor areas

• Destructive lesion of primary motor area 4 results in voluntary paresis of the affected part of body. Spastic voluntary paralysis of the opposite side of body characteristically follows if the lesion spreads beyond area 4 or that interrupts projection fibres in the medullary centre or internal capsule.



Irritative lesion of the motor area leads to focal convulsive movements of the corresponding part of body, referred to as *Jacksonian epilepsy*.

- Lesion of supplementary motor area 6 leads to apraxia. This is the condition which involves difficulty in performing the skilled movements once learnt, in absence of paralysis, ataxia or sensory loss. When the disability affects writing it is called *agraphia*.
- Frontal eye field: Destruction of this area causes conjugate deviation of the eyes towards the side of lesion. The patient cannot voluntarily move his eyes in the opposite direction, but this movement occurs involuntarily when he observes an object moving across the field of vision.
- Speech area: Lesion of Broca's area on the dominant side of hemisphere causes expressive aphasia. It is characterised by hesitant and distorted speech with relatively good comprehension.
- A lesion involving language areas that is Wernicke's area and Broca's area both leads to receptive aphasia. In this condition, auditory and visual comprehension of language that is naming of objects and repetition of a sentence spoken by the examiner are all defective.
- A lesion involving Wernicke's area and superior longitudinal fasciculus or arcuate fasciculus results in *jargon aphasia* in which speech is fluent but unintelligible jargon.
- Voluntary smile in a stroke patient will accentuate the asymmetry. A genuine smile which uses only extrapyramidal pathways, will be symmetrical and there will be no asymmetry for the duration of the smile. One needs to remember that motor cortex is required only for voluntary moment.

# **Sensory Areas**

#### First Somesthetic Area

First somesthetic (general sensory) area is also called *first somatosensory area* (Sm I). It occupies postcentral gyrus on the superolateral surface of the cerebral hemisphere and posterior part of paracentral lobule on the medial surface. It corresponds to areas 3, 1 and 2 of Brodmann (Figs 28.9 and 28.10).

The representation of the body in this area corresponds to that in the motor area that is contralateral half of body is represented upside down except the face. The area of the cortex that receives sensations from a particular part of body is not proportional to the size of that part, but rather to the intricacy of sensations received from it. Thus, the thumb, fingers, lips and tongue have a disproportionately large representation. The different sensations, i.e. cutaneous and proprioceptive are represented in different parts within sensory area.

The ventral posterior nucleus of thalamus is the main source of afferent fibres for the sensory area. This thalamic nucleus is the site of termination of all the fibres of the medial lemniscus. Most of the fibres of the spinothalamic and trigeminothalamic tracts carrying fibres for cutaneous sensibility end in anterior part of the area and those for deep sensibility end in the posterior part.

#### Second Somesthetic Area

Second somesthetic area also known as second somatosensory area (Sm II) has been demonstrated in primates including humans. This is situated in the superior lip of the posterior ramus of lateral sulcus with postcentral gyrus. The parts of body are represented bilaterally (Fig. 28.9).

#### Somesthetic Association Cortex

Somesthetic association cortex is mainly in the superior parietal lobule on the superolateral surface of the hemisphere and in the precuneus on the medial surface. It coincides with areas 5 and 7 of Brodmann. This receives afferents from first sensory area and has reciprocal connection with dorsal tier of nuclei of lateral mass of thalamus. Data pertaining to the general senses are integrated, permitting a comprehensive assessment of the characteristic of an object held in hand and its identification without visual aid.

# Receptive Speech Area of Wernicke (German neurologist 1848 - 1903)

This is also known as *sensory language area*. It consists of auditory association cortex and of adjacent parts of the inferior parietal lobule (area 22).

# **CLINICAL ANATOMY**

#### Sensory areas

- First somesthetic or general sensory area (areas 3, 1 and 2 of Brodmann). When this part of cortex is the site of destructive lesion, a crude form of awareness persists for the sensation of pain, heat and cold on the opposite side of lesion. There is poor localization of stimulus. There is loss of discriminative sensations of fine touch, movements and position of part of the body.
- Somesthetic association cortex (superior parietal lobule) areas 5 and 7 of Brodmann: A lesion in this area leads to defect in understanding the significance of sensory information, which is called *agnosia*. A lesion that destroys a large portion of this association cortex causes tactile agnosia and *astereognosis* which are closely related. This is the condition when a person is unable to

recognize the objects held in the hand, while the eyes are closed. He is unable to correlate the surface, texture, shape, size and weight of the object or to compare the sensations with previous experience.

# **Areas of Special Sensations**

#### Vision

The *visual area* is located above and below the calcarine sulcus on the medial surface of occipital lobe. It corresponds to area 17 of Brodmann. The visual area is also called the striate area because the cortex here contains the *line of Gennari*, which is just visible to the unaided eye.

The chief source of afferent fibres to area 17 is the *lateral geniculate nucleus* of thalamus by way of geniculocalcarine tract. Area 17 constitutes the first visual area. It is continuous both above and below with area 18 and beyond this with area 19 of Brodmann which are also known as visual association or psychovisual areas. Since fibres of geniculocalcarine tract (optic radiation) terminate in these regions also, therefore, these areas are regarded as second and the third visual areas respectively (Figs 28.9 and 28.10).

The role of the second and third visual areas includes among other complex aspects of vision, the relating of present to past visual experience, with recognition of what is seen and appreciation of its significance. The three areas are linked together by association fibres. The visual areas give efferent fibres which reach frontal eye field.

## Hearing

The *auditory* (acoustic) *area* lies in the temporal lobe. Most of it is concealed as it lies in that part of superior temporal gyrus which forms inferior wall of the posterior ramus of lateral sulcus. It corresponds with areas 41 and 42 of Brodmann.

The *medial geniculate* body of the thalamus is the principal source of fibres ending in the auditory cortex with these fibres constituting the auditory radiation. There is spatial representation in the auditory area with respect to pitch of sounds. Impulses of low frequencies impinge on anterolateral part of area and impulses of high frequencies get heard on the posteromedial part.

Cortex gets afferents from both ears. Body receives information that originates mainly in the organ of Corti of opposite side, the incomplete decussation of ascending pathways ensures a substantial input from the ear of same side as well (Fig. 28.9).

The auditory radiation does not only end in first auditory area but extends to neighbouring area as well, that is known as auditory association area or second

auditory area. This area lies behind the first auditory area in superior temporal gyrus. It corresponds to area 22 of Brodmann on the lateral surface of superior temporal gyrus. This region of the cortex is also known as *Wernicke's area* and is of major importance in language functions.

#### Taste

The taste area (gustatory area) is located in dorsal wall of posterior ramus of lateral sulcus, with extension into insula and corresponds to *area 43 of Brodmann*. It places the taste area adjacent to first sensory area of cortex for tongue and pharynx. Its location is similar to second somesthetic area.

#### Smell

Ends in pyriform lobe.

## **CLINICAL ANATOMY**

# Special sensory areas

- a. Primary visual area 17 lesion of this area, leads to loss of vision in the visual field of the opposite side—homonymous hemianopia.
- b. Auditory area:
  - Primary auditory areas 41 and 42: A unilateral lesion involving the auditory area causes diminution in the acuity of hearing in both ears and the loss is greater in the opposite ear. However, the impairment is slight because of the bilateral projection to the cortex and the deficit is difficult to detect by clinical tests.
  - Auditory association cortex or secondary area
     22. In lesions of this area, interpretation of the sounds is lost.

# **Functions of Cerebral Cortex**

1 Cerebral dominance: One cerebral hemisphere dominates the other one in relation to handedness, speech, perception of language and spatial judgement. In 80–95% subjects, the left hemisphere dominates the right one. The dominant lobe contains the Broca's motor speech area. Since left hemisphere controls the right half of the body, all these subjects are right-handed. The left hemisphere is verbal, mathematical, analytical and has direct link to consciousness.

The right hemisphere is active in understanding geometrical figures, and important for temporal synthesis and spatial comprehension. It helps in recognition of faces, figures and appreciating music. Localisation of speech on left side in 70% of left handed and 98% of right handed is well known.

Association of negative emotions with right



Table 28.3: Summary of functions and effects of damage of lobes of brain (Fig. 28.1)					
Lobes of brain	Functions	Effects of damage			
Frontal	Personality, emotional control, social behaviour, contralateral motor control, language, micturition	Lack of initiation, antisocial behaviour, impaired memory and incontinence			
Parietal (non-dominant)	Spatial orientation, recognition of faces, appreciation of music and figures	Spatial disorientation, non-recognition of faces			
Parietal (dominant)	Language, calculation, analytical, logical, geometrical	Dyscalculia, dyslexia, apraxia (inability to do complex movements) agnosia (inability to recognize)			
Temporal (non-dominant)	Auditory perception, pitch perception, non-verbal memory, smell, balance	Reception aphasia, impaired musical skills			
Temporal (dominant)	Language, verbal memory, auditory perception	Dyslexia, verbal memory impaired, receptive aphasia			
Occipital	Visual processing	Visual loss, visual agnosia.			

prefrontal activity and of positive emotions with left prefrontal activity is also known. Mahatma Gandhi father of the nation, Bill Clinton, Bill Gates, Amitabh Bachchan and Abhishek Bachchan are all left handed. Functional asymmetry in a structurally symmetrical structure is a great and ingenious way of economising on neural tissue. It practically doubles the capabilities of the brain.

- **2** *Discriminatory aspects:* Sensory cortex is not concerned with recognition only, but is also involved with discrimination of sensory function as:
  - a. Recognition of spatial relationship
  - b. Graded response to stimuli of different intensities
  - c. Appreciation of similarities and differences in external objects, brought into contact with surface of body.
- **3** Associative functions: The information thus discriminated and classified is correlated with previous experience. This association forms the basis of memory patterns. These are transmitted to frontal cortex which synthesize it and forms basis of thinking and related intellectual activities.
- 4 The motor area of one cerebral hemisphere controls voluntary movements of opposite side of the body.

# **CLINICAL ANATOMY**

- Table 28.3 depicts summary of functions and effects of damage of lobes of brain. Figures 28.11a and c show normal brain.
- *Ageing:* Usually after 60–70 years or so there are changes in the brain. These are:
  - a. Prominence of sulci due to cortical shrinkage (Fig. 28.11b).
  - b. The gyri get narrow and sulci get broad (Fig. 28.11d).
  - c. The subarachnoid space becomes wider.
  - d. There is enlargement of the ventricles.

- Dementia: In this condition, there is slow and progressive loss of memory, intellect and personality. The consciousness of the subject is normal. Dementia usually occurs due to Alzheimer's disease.
- Alzheimer's disease: The changes of normal ageing are more pronounced in the parietal lobe, temporal lobe, and in the hippocampus.



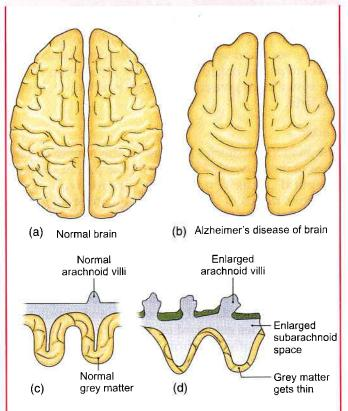

Figs 28.11a to d: (a) Normal brain, (b) Alzheimer's disease of brain, (c) normal grey matter and arachnoid villi, and (d) changes in the elderly brain



# DIENCEPHALON

The diencephalon is a middle structure which is largely embedded in the cerebrum, and therefore hidden from surface view (Figs 28.12a and b). Its cavity forms the greater part of the third ventricle. The hypothalamic sulcus, extending from the interventricular foramen to the cerebral aqueduct, divides each half of the diencephalon into dorsal and ventral parts. Further subdivisions are given below.

#### DORSAL PART OF DIENCEPHALON

- 1 Thalamus (dorsal thalamus).
- **2** Metathalamus, including the medial and lateral geniculate bodies.
- 3 Epithalamus, including the pineal body and habenula.

### **VENTRAL PART OF DIENCEPHALON**

- 1 Hypothalamus, and
- 2 Subthalamus (ventral thalamus).

### **Thalamus**

The thalamus (Greek *inner chamber*) is a large mass of grey matter situated in the lateral wall of the third ventricle and in the floor of the central part of the lateral ventricle. It has anterior and posterior ends; superior, inferior, medial and lateral surfaces.

The *anterior end* with anterior nucleus is narrow and forms the posterior boundary of the interventricular foramen (Figs 28.12a and b).

The *posterior end* is expanded, and is known as the pulvinar. It overhangs the lateral and medial geniculate bodies, and the superior colliculus with its brachium (Fig. 28.12a).

The *superior surface* is divided into a lateral ventricular part which forms the floor of the central part of the lateral ventricle, and a medial extraventricular part

which is covered by the tela choroidea of the third ventricle. It is limited laterally by the caudate nucleus, the stria terminalis and the thalamostriate vein, and medially by the habenular stria (stria medullaris thalami) (Fig. 28.18).

The *inferior surface* rests on the subthalamus and the hypothalamus (Fig. 28.19).

The *medial surface* forms the posterosuperior part of the lateral wall of the third ventricle (*see* Fig. 29.3). The medial surfaces of two thalami are interconnected by an interthalamic adhesion (Fig. 28.12b).

The *lateral surface* forms the medial boundary of the posterior limb of the internal capsule (Fig. 28.21).

# Structure and Nuclei of Thalamus

### White matter

The *external medullary lamina* covers the lateral surface. The *internal medullary lamina* divides the thalamus into three parts, anterior, medial and lateral.

# Grey matter

The grey matter is divided to from several nuclei.

- **1** *Anterior nucleus* in the anterior part (Fig. 28.13).
- 2 Medial nucleus in the medial part.
- 3 The lateral part of the thalamus is largest and represents the *neothalamus*. It is divided into the *lateral nucleus* in the dorsolateral part, and the *ventral nucleus* in the ventromedial part. The ventral nucleus is subdivided into anterior, intermediate and posterior groups. The posterior group is further subdivided into the posterolateral and posteromedial groups.
- 4 Intralaminar nuclei including centromedian nucleus (located in the internal medullary lamina), midline nuclei (periventricular grey on the medial surface) and reticular nuclei (on the lateral surface) are also present.

# Connections and functions of thalamus

Afferent impulses from a large number of subcortical centres converge on the thalamus. Exteroceptive and



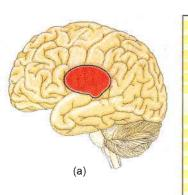

- 1. Anterior nuclei
- Medial
- Lateral nuclei:
- a Lateral dorsal b Lateral posterior
- c Pulvinar
- c Pulvinar

#### Ventral nuclei:

- 4. Ventral anterior
- 5. Ventral lateral
- 6. Ventral posterior lateral
- 7. Ventral posterior medial
- Ventral posterior medial
   Lateral geniculate nucleus
- 9. Medial geniculate nucleus



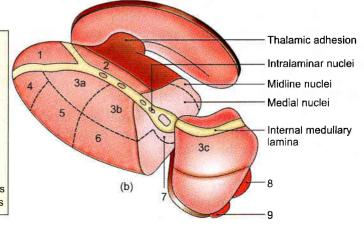

Figs 28.12a and b: (a) Location of thalamus in the cerebral hemisphere, and (b) three-dimensional view of thalamus



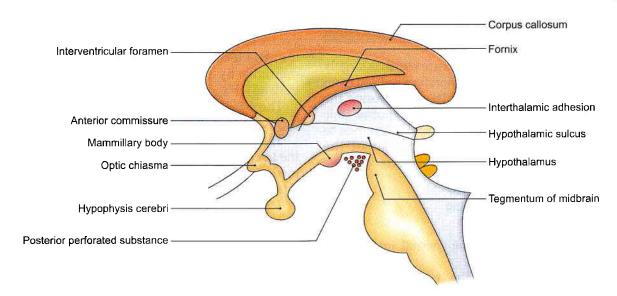

Fig. 28.13: Thalamus and hypothalamus as seen in sagittal section

proprioceptive impulses ascend to it through the medial lemniscus, the spinothalamic tracts and the trigeminothalamic tracts. Visual and auditory impulses reach the medial and lateral geniculate bodies. Sensations of taste are conveyed to it through solitariothalamic fibres. Although the thalamus does not receive direct olfactory impulses, they probably reach it through the amygdaloid complex. Visceral information is conveyed from the hypothalamus and probably through the reticular formation.

In addition to these afferents, the thalamus receives profuse connections from all parts of the cerebral cortex, the cerebellum and the corpus striatum. The thalamus is, therefore, regarded as a *great integrating centre* where information from all these sources is brought together. This information is projected to almost the whole of the cerebral cortex through profuse thalamocortical projections. Efferent projections also reach the corpus striatum, the hypothalamus and the reticular formation. Besides its integrating function, the thalamus has some degree of ability to perceive exteroceptive sensations, especially pain. The connections and functions of nuclei of thalamus are shown in Table 28.4.

#### **Metathalamus** (Part of Thalamus)

The metathalamus consists of the medial and lateral geniculate bodies, which are situated on each side of the midbrain, below the thalamus.

#### Medial Geniculate Body

It is an oval elevation situated just below the pulvinar of the thalamus and lateral to the superior colliculus. The inferior brachium connects the medial geniculate body to the inferior colliculus. The connections of the medial geniculate body are as follows (see Fig. 26.8).

#### Afferents

(1) Lateral lemniscus; and (2) fibres from both inferior colliculi.

#### Efferents

It gives rise to the acoustic (auditory) radiation going to the auditory area of the cortex (in the temporal lobe) through the sublentiform part of the internal capsule.

#### **Function**

Medial geniculate body is the last relay station on the pathway of auditory impulses to the cerebral cortex.

#### Lateral Geniculate Body

It is a small oval elevation situated anterolateral to the medial geniculate body, below the thalamus. It is overlapped by the medial part of the temporal lobe, and is connected to the superior colliculus by the superior brachium (*see* Fig. 26.8).

#### Structure

It is six-layered. Layers 1, 4 and 6 (pink) receive contralateral optic fibres, and layers 2, 3 and 5 (light blue) receive ipsilateral optic fibres (Fig. 28.17).

#### Connections

Afferents: Optic tract (lateral root).

*Efferents:* It gives rise to optic radiations going to the visual area of cortex through retrolentiform part of internal capsule.

#### **Function**

Lateral geniculate body is the last relay station on the visual pathway to the occipital cortex.





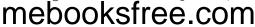

Table 28.4: Connection of thalamus						
Nucleus	Afferents	Efferents	Functions			
Anterior nucleus (Fig. 28.14)	Mammillothalamic tract	To cingulate gyrus (Fig. 28.16)	Relay station for hippocampal impulses			
Medial nucleus	From hypothalamus, frontal lobe in front of area 6, corpus striatum, and other thalamic nuclei	To same parts from which the afferents are received	Relay station for visceral impulses			
Lateral nucleus: Lateral dorsal, lateral posterior and pulvinar	From precuneus and superior parietal lobule; also from ventral and medial nuclei Temporal and occipital lobes	To precuneus and superior parietal lobule Temporal and occipital lobes				
Ventral anterior nucleus	From globus pallidus (subthalamic fasciculus)	To areas number 6 and 8 of cortex (Fig. 28.15)	Relay station for striatal impulses			
Ventral lateral nucleus	From cerebellum (dentatothalamic fibres) and red nucleus	To motor areas 4 and 6	Relay station for cerebellar impulses			
Ventral posterolateral nucleus (Figs 28.14 and 28.15)	Spinal and medial lemnisci	To postcentral gyrus (areas 3, 1, 2)	Relay station for exteroceptive (touch, pain and temperature) and proprioceptive impulses from body, except face and head			
Ventral posteromedial nucleus (Fig. 28.16) Intralaminar, midline, and reticular nuclei	Trigeminal and solitariothalamic lemnisci Reticular formation of brain stem	To postcentral gyrus (areas 3, 1, 2) To all parts of cerebral cortex	Relay station for impulses from the face, head and taste impulses Participate in arousal reactions			
Centromedian nucleus	From parts of corpus striatum; collaterals from spinal, medial, trigeminal lemnisci, ascending reticulothalamic fibres. Impulses from areas 4, 6 of cerebral cortex	Not connected to cerebral cortex, connected to other thalamic nuclei, corpus striatum	Receive pain fibres			
Medial geniculate body	Auditory fibres from inferior colliculus	Primary auditory areas 41, 42 (Fig. 28.30)	Relay station for auditory impulses			
Lateral geniculate body	Optic tract	Primary visual cortex area 17	Relay station for visual impulses			

#### **CLINICAL ANATOMY**

- Lesions of the thalamus cause impairment of all types of sensibilities; joint sense (posture and passive movements) being the most affected.
- The thalamic syndrome is characterized by disturbances of sensations, hemiplegia, or hemiparesis together with hyperaesthesia and severe spontaneous pain. Pleasant as well as unpleasant sensations or feelings are exaggerated.

#### **Epithalamus**

The epithalamus (Fig. 28.18) occupies the caudal part of the roof of the diencephalon and consists of:

- 1 The right and left habenular nuclei, each situated beneath the floor of the corresponding habenular trigone.
- 2 The pineal body or epiphysis cerebri.
- 3 The habenular commissure.
- **4** The posterior commissure.

#### Habenular Nucleus

The nucleus lies beneath the floor of the habenular trigone. The trigone is a small, depressed triangular area, situated above the superior colliculus and medial to the pulvinar of the thalamus. Medially, it is bounded by the stria medullaris thalami and stalk of the pineal body. The habenular nucleus forms a part of the limbic system.

#### Pineal Body/Pineal Gland

The pineal (Latin *pine*, *cone*) body is a small, conical organ, projecting backwards and downwards between the two superior colliculi. It is placed below the splenium of the corpus callosum, but is separated from it by the tela choroidea of the third ventricle.

It consists of a conical *body* about 8 mm long, and a *stalk* or *peduncle* which divides anteriorly into two laminae separated by the pineal recess of the third ventricle. The superior lamina of the stalk contains the habenular commissure; and the inferior lamina contains the posterior commissure (Fig. 28.18).



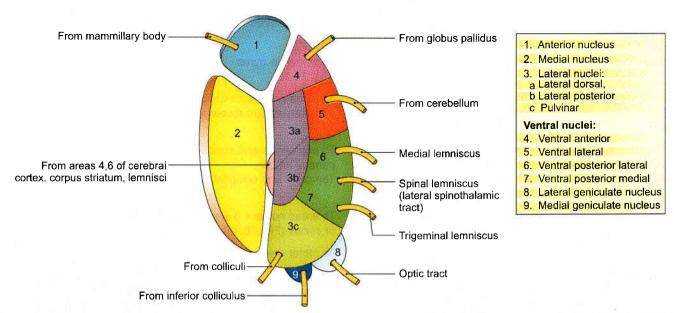

Fig. 28.14: Parts of the thalamus. The afferents to the nuclei of thalamus are also indicated (colour coding in Figs 28.14 to 28.16 is same)

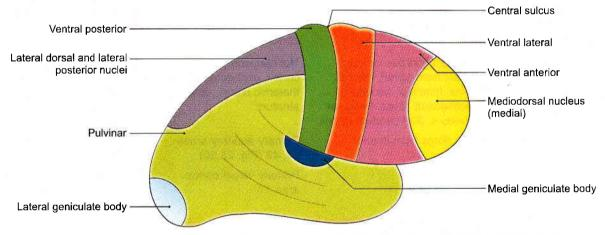

Fig. 28.15: Projection from thalamic nuclei to superolateral surface of cerebral hemisphere

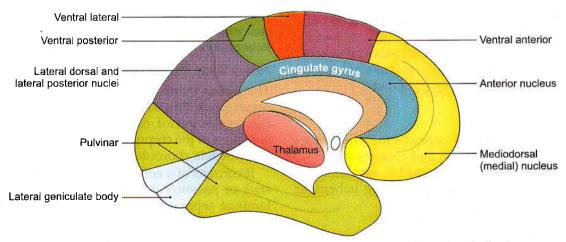

Fig. 28.16: Projection from thalamic nuclei to medial surface of cerebral hemisphere

Fig. 28.17: Six layers of lateral geniculate body

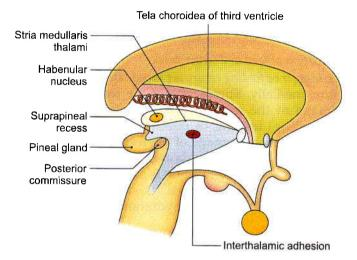

Fig. 28.18: Components of the epithalamus

#### Morphological Significance

In many reptiles, the epiphysis cerebri is represented by a double structure. The anterior part (parapineal organ) develops into the pineal or parietal eye. The posterior part is glandular in nature. The human pineal body represents the persistent posterior glandular part only. The parietal eye has disappeared.

#### Structure

The pineal gland is composed of two types of cells, pinealocytes and neuroglial cells, with a rich network of blood vessels and sympathetic fibres. The vessels and nerves enter the gland through the connective tissue septa which partly separate the lobules. Sympathetic ganglion cells may be present.

Calcareous concretions are constantly present in the pineal after the 17th year of life and may form aggregations (*brain sand*). Spaces or cysts may also be present. Pineal gland has no neural tissue in it.



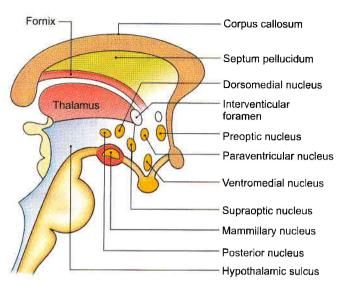

Flg. 28.19: Nuclei of medial zone of hypothalamus

#### **Functions**

The pineal body has for long been regarded as a vestigial organ of no importance. Recent investigations have shown that it is an endocrine gland of great importance. It produces hormones that may have an important regulatory influence on many other endocrine organs (including the adenohypophysis, the neurohypophysis, the thyroid, the parathyroids, the adrenal cortex and medulla, and the gonads). The best known hormone is melatonin which causes changes in skin colour in some species. The synthesis and discharge of melatonin is remarkably influenced by exposure of the animal to light and is more during dark period.

#### Hypothalamus

The hypothalamus is a part of the diencephalon (Fig. 28.19). It lies in the floor and lateral wall of the third ventricle. It has been designated as the head ganglion of the autonomic nervous system because it takes part in the control of many visceral and metabolic activities of the body.

Anatomically, it includes:

- a. The floor of the third ventricle, or structures in the interpeduncular fossa.
- b. The lateral wall of the third ventricle below the hypothalamic sulcus.

#### **Boundaries**

As seen on the base of the brain, the hypothalamus is bounded *anteriorly* by the posterior perforated substance; and *on each side* by the optic tract and crus cerebri (Fig. 28.4).

As seen in a sagittal section of the brain, it is bounded *anteriorly* by the lamina terminalis; *inferiorly* by the floor

of the third ventricle (from the optic chiasma to the posterior perforated substance); and *posterosuperiorly* by the hypothalamic sulcus.

#### Parts of the Hypothalamus

The hypothalamus is subdivided into optic, tuberal and mammillary parts. The nuclei present in each part are as follows.

#### Optic part

- 1 Preoptic and supraoptic nuclei
- 2 Paraventricular nucleus, just above the supraoptic nucleus and lateral nucleus in lateral zone.

#### Tuberal part

- 3 Ventromedial nucleus.
- 4 Dorsomedial nucleus.
- 5 Tuberal nucleus, lateral to the ventromedial nucleus.

#### Mammillary part

- 6 Posterior nucleus, caudal to the ventromedial and dorsomedial nuclei and mammillary nucleus.
- 7 Lateral nucleus, lateral to the posterior nucleus. The nuclei 3, 4 and 6 (medial) are separated from nuclei 5 and 7 (lateral) by the column of the fornix, the mammillothalamic tract and the fasciculus retroflexus.

#### Important Connections

#### Afferents

The hypothalamus receives visceral sensations through the spinal cord and brainstem (reticular formation). It is also connected to several centres associated with olfactory pathways, including the piriform cortex; the cerebellum; and the retina.

#### Efferents

- 1 Supraoptico-hypophyseal tract from the optic nuclei to the pars posterior, the pars tuberalis and the pars intermedia of the hypophysis cerebri.
- 2 Mammillothalamic tract.
- 3 Mammillotegmental tract (periventricular system of fibres).

#### Functions of Hypothalamus

The hypothalamus is a complex neuroglandular mechanism concerned with regulation of visceral and vasomotor activities of the body. Its functions are as follows.

#### Endocrine control

By forming releasing hormones or release inhibiting hormones, the hypothalamus regulates secretion of thyrotropin (TSH), corticotropin (ACTH), somatotropin (STH), prolactin, luteinizing hormone (LH), follicle stimulating hormone (FSH) and melanocyte stimulating hormone, by the pars anterior of the hypophysis cerebri.

#### Neurosecretion

Oxytocin and vasopressin (antidiuretic hormone, ADH) are secreted by the hypothalamus and transported to the infundibulum and the posterior lobe of the hypophysis cerebri.

#### General autonomic effect

The anterior parts of the hypothalamus chiefly mediate parasympathetic activity; and the posterior parts, chiefly mediate sympathetic activity, but the effects often overlap. Thus the hypothalamus controls cardiovascular, respiratory and alimentary functions.

#### Temperature regulation

The hypothalamus maintains a balance between heat production and heat loss of the body. Raised body temperature is decreased through vasodilation, sweating, panting and reduced heat production. Lowered body temperature is elevated by shivering and in prolonged cases by hyperactivity of the thyroid.

#### Regulation of food and water intake

The hunger or feeding centre is placed laterally, the satiety centre, medially. Stimulation of the feeding centre or damage of the satiety centre causes hyperphagia (overeating) leading to obesity. Stimulation of the satiety centre or damage of the feeding centre causes hypophagia or even aphagia and death from starvation.

The *thirst or drinking centre* is situated in the lateral part of the hypothalamus. Its stimulation causes copious drinking and overhydration.

#### Sexual behaviour and reproduction

Through its control of the anterior pituitary, the hypothalamus controls gametogenesis, various reproductive cycles (uterine, ovarian, etc.) and the maturation and maintenance of secondary sexual characteristics.

Through its connections with the limbic system, it participates in the elementary drives associated with food (hunger and thirst) and sex.

#### Biological clocks

Many tissues and organ-systems of the body show a cyclic variation in their functional activity during the 24 hours of a day (circadian rhythm). Sleep and wakefulness is an outstanding example of a circadian rhythm. Wakefulness is maintained by the *reticular activating system*. Sleep is produced by the *hypnogenic zones*, mainly of the thalamus and hypothalamus and partly by the brain stem. Lesions of the anterior hypothalamus seriously disturb the rhythm of sleep and wakefulness.

#### Emotion, fear, rage, aversion, pleasure and reward

These faculties are controlled by the hypothalamus, the limbic system and the prefrontal cortex.

#### **CLINICAL ANATOMY**

Lesions of the hypothalamus give rise to one of the following syndromes.

- Obesity: Frolich's syndrome, or Laurence-Moon-Biedl syndrome.
- · Diabetes insipidus.
- Diencephalic autonomic epilepsy. This is characterized by flushing, sweating, salivation, lacrimation, tachycardia, retardation of respiratory rate, unconsciousness, etc.
- Sexual disturbance. Either precocity or impotence.
- Disturbance of sleep. Somnolence (persistent sleep), or narcolepsy (paroxysmal sleep).
- · Hyperglycaemia and glycosuria.
- Acute ulcerations in the upper part of the gastrointestinal tract.

#### Subthalamus

The subthalamus lies between the midbrain and thalamus, medial to internal capsule and the globus pallidus (Fig. 28.20). It consists of the following:

#### Grey Matter

- 1 The cranial ends of the red nucleus and substantia nigra extend into it.
- 2 Subthalamic nucleus.
- 3 Zona incerta.

#### White Matter

- 1 Cranial ends of lemnisci, lateral to the red nucleus.
- **2** Dentatothalamic tract along with the rubrothalamic fibres.
- 3 Ansa lenticularis (ventral) (Fig. 28.23).
- 4 Fasciculus lenticularis (dorsal).
- 5 Subthalamic fasciculus (intermediate fibres).

The *subthalamic nucleus* is biconvex (in coronal section) and is situated dorsolateral to the red nucleus and ventral to the zona incerta. From its connections, it

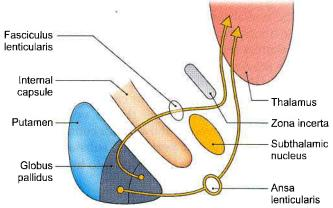

Fig. 28.20: Important fibre bundle running through subthalamic region

appears to be an important site for integration of a number of motor centres.

The zona incerta is a thin lamina of grey matter situated between the thalamus and the subthalamic nucleus. Laterally, it is continuous with the reticular nucleus of the thalamus. Its activity influences drinking of water.

#### CLINICAL ANATOMY

Discrete lesions of the subthalamic nucleus result in *hemiballismus* characterised by involuntary choreiform movements on the opposite side of the body. The condition is abolished by ablation of the globus pallidus or of its efferent tracts, the anterior ventral nucleus of the thalamus, area 4 of the cerebral cortex, or of the corticospinal tract. From these facts, it appears that the subthalamic nucleus has an inhibitory control on the globus pallidus and on the cerebral cortex.

#### **BASAL NUCLEI**

#### DISSECTION

Raise the lower border of the insula, stripping a thin layer of grey matter situated deep to the white matter of insula. This grey matter is known as the claustrum. As the insula is gradually raised, the external capsule and on a deeper plane, a fan-shaped layer of white matter, the corona radiata, is identifiable. Its fibres pass on a deeper plane than that of superior longitudinal fasciculus.

To explore the lentiform nucleus, strip the external capsule and identify rounded lentiform nucleus. Dissect the striate branches of the middle cerebral artery on the lateral surface of the lentiform nucleus.

Remove the genu and rostrum of corpus callosum from the cerebral hemisphere, identify the head of the caudate nucleus and the anterior part of the corona radiata emerging from between the caudate and the lentiform nuclei. Identify the anterior commissure and trace its fibres reaching till the temporal lobe.

#### Internal Capsule

To expose the internal capsule, remove the lentiform nucleus as it forms the lateral boundary of the internal capsule. It is difficult to separate as many fibres of internal capsule enter the lentiform nucleus. Some fibres form two medullary laminae and divide the lentiform nucleus into outer dark part—the putamen and two paler inner parts—the globus pallidus. Putamen is continuous with the caudate nucleus. Trace the continuity of the corona radiata with the internal capsule and of the internal capsule with the crus cerebri. The latter part is visible after stripping the optic tract from the lateral side of the internal capsule.



#### **Features**

The basal nuclei are subcortical, intracerebral masses of grey matter forming important parts of the extrapyramidal system. They include the following:

- **1** The *corpus striatum* (Fig. 28.21), which is partially divided by the internal capsule into two nuclei:
  - a. The caudate nucleus.
  - b. The lentiform nucleus.

These two nuclei are interconnected by a few bands of grey matter below the anterior limb of the internal capsule. The bands give it a striped appearance, hence the name. The lentiform nucleus is divided into a lateral part, the *putamen* and a medial part, the *globus pallidus*. The caudate nucleus and putamen (neostriatum) are often grouped as the *striatum*, whereas the globus pallidus (paleostriatum) is the *pallidum*.

- 2 The amygdaloid body forms a part of the limbic system.
- 3 Claustrum.

The four nuclei (caudate, lentiform, amygdaloid and claustrum) are joined to the cortex at the anterior perforated substance.

#### **CORPUS STRIATUM**

Corpus striatum (Latin *striped body*) comprises the caudate nucleus and lentiform nucleus.

#### Caudate Nucleus

It is a C-shaped or comma-shaped nucleus which is surrounded by the lateral ventricle. The concavity of 'C' encloses the thalamus and the internal capsule (Fig. 28.22).

The nucleus has a head, a body, and a tail.

The *head* forms the floor of the anterior horn of the lateral ventricle, and the medial wall of the anterior limb of the internal capsule. Bands of grey matter connect it to the putamen across the anterior limb of the internal capsule near the anterior perforated substance.

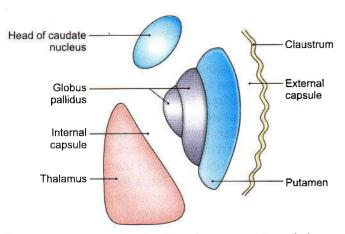

Fig. 28.21: Horizontal section through corpus striatum, thalamus and internal capsule

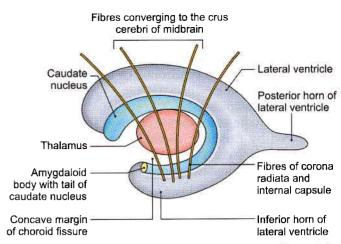

Fig. 28.22: Relations of caudate nucleus to lateral ventricle, thalamus and internal capsule

The *body* forms the floor of the central part of the lateral ventricle, and lies medial to the posterior limb of the internal capsule. It is separated from the thalamus by the stria terminalis and the thalamostriate vein. Superiorly, it is related to the fronto-occipital bundle and the corpus callosum.

The tail forms the roof of the inferior horn of the lateral ventricle, and ends by joining the amygdaloid body at the temporal pole. It is related medially to the stria terminalis, laterally to the tapetum, and superiorly to the sublentiform part of the internal capsule and to the globus pallidus.

#### **Lentiform Nucleus**

This is a large lens-shaped (biconvex) nucleus, forming the lateral boundary of the internal capsule. It lies beneath the insula and the claustrum.

The lentiform nucleus has three surfaces.

- a. The *lateral surface* is convex. It is related to the external capsule, the claustrum, the outermost capsule, insula, and is grooved by the *lateral striate* arteries.
- b. The *medial surface* is more convex. It is related to the internal capsule, the caudate nucleus and the thalamus (Fig. 28.21).
- c. The *inferior surface* is related to the sublentiform part of the internal capsule which separates it from the optic tract, the tail of the caudate nucleus, and the inferior horn of the lateral ventricle. The surface is grooved by the anterior commissure just behind the anterior perforated substance.

The lentiform nucleus is divided into two parts by a thin lamina of white matter.

The larger lateral part is called the *putamen* (Latin *to cut*). Structurally, it is similar to the caudate nucleus and contains small cells.



The smaller medial part is called the *globus pallidus*. It is made up of large (motor) cells.

#### Morphological Divisions of Corpus Striatum

- 1 The *paleostriatum* is the older and primitive part. It is represented by the globus pallidus (pallidum).
- **2** The *neostriatum* is more recent in development. It is represented by the caudate nucleus and the putamen of the lentiform nucleus. The neostriatum is often called the striatum.

#### **Connections of Corpus Striatum**

The caudate nucleus and putamen are afferent nuclei, while the globus pallidus is the efferent nucleus, of the corpus striatum (Fig. 28.23). The connections are shown in Table 28.5.

#### **Functions of Corpus Striatum**

- 1 The corpus striatum regulates muscle tone and thus helps in smoothening voluntary movements.
- 2 It controls automatic associated movements, like the swinging of arms during walking. Similarly, it controls the coordinated movements of different parts of the body for emotional expression.
- 3 It influences the precentral motor cortex which is supposed to control the extrapyramidal activities of the body.
- 4 These do not receive any sensory input from spinal cord unlike the cerebellum. Basal ganglia contribute to cognitive function of the brain.
- 5 These help cortex in execution of learned patterns of movements subconsciously.

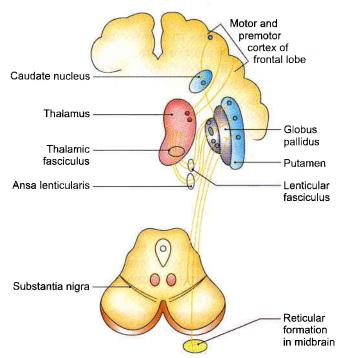

Fig. 28.23: Connections of corpus striatum

- **6** Corpus striatum, cerebellum and motor areas of cerebrum jointly are responsible for planning, execution and control of movements.
- 7 Corpus striatum and cerebellum without sending fibres to spinal cord modify the effect on spinal cord through projections to motor cortex and extrapyramidal fibres.
- **8** Basal ganglia and cerebellum do not initiate movements but are able to adjust motor commands.

movements subconsciously.	ements	but are able to adjust motor commands.			
Table 28.5: Connections of the corpus striatum (Fig. 28.23)					
Nucleus	Afferents	Efferents			
A. Caudate nucleus and putamen	From:	Chiefly to globus pallidus, but also to substantia			
	<ol> <li>Cerebral cortex (areas 4 and 6)</li> <li>Thalamus (medial, intralaminar and midline nuclei)</li> <li>Substantia nigra</li> </ol>	nigra and thalamus.			
B. Globus pallidus	Mainly from:  1. Caudate nucleus  2. Putamen Also from:  1. Thalamus  2. Subthalamic nucleus  3. Substantia nigra	Efferents form three bundles, namely:  1. Ansa lenticularis, ventrally  2. Fasciculus lenticularis, dorsally  3. Subthalamic fasciculus from the middle part of the globus pallidus  These bundles terminate in the following:  1. Thalamus  2. Hypothalamus  3. Subthalamic nucleus  4. Red nucleus  5. Olivary nucleus			
		<ul><li>6. Substantia nigra</li><li>7. Reticular nuclei</li></ul>			



#### **AMYGDALOID BODY**

This is a nuclear mass in the temporal lobe, lying anterosuperior to the inferior horn of the lateral ventricle. Topographically, it is continuous with the tail of the caudate nucleus, but functionally, it is related to the stria terminalis. It is a part of the limbic system (Fig. 28.22).

It is continuous with the cortex of the uncus, the limen insulae and the anterior perforated substance. *Afferents:* From the olfactory tract.

Efferents: It gives rise to the stria terminalis which ends in the anterior commissure, the anterior perforated substance and in hypothalamic nuclei.

#### **CLAUSTRUM**

It is saucer-shaped nucleus situated between the putamen and the insula, with which it is coextensive. Inferiorly, it is thickest and continuous with the anterior perforated substance.

#### **CLINICAL ANATOMY**

- Lesions of basal ganglia and cerebellum do not cause paralysis. These produce abnormal movements or posture or changes in tone.
- Parkinsonism: Lesions of corpus striatum leads to parkinsonism (Fig. 28.24). Its features are:
  - a. Hypertonicity or lead pipe rigidity.
  - b. Loss of automatic associated movements and also of facial expression.
  - c. Involuntary movements like tremors, choreiform movements, athetoid movements.
  - d. Continuous writhing movements of trunk and limbs may continue even in sleep. Voluntary movements may be impossible.
- Chorea: Chorea means dancing. Chorea is form of involuntary movement characterised by fine random movements of hands and feet. These movements are rather disorganized.
  - This occurs due to disease of caudate nucleus.
- Athetosis: It is a form of movement which is slow repetitive and writhing in nature. It is due to lesion of putamen.
- *Ballismus:* This is characterized by irregular movements of trunk, girdles and both the limbs. It is due to disease of subthalamic nucleus.
- L-dopa (a precursor of dopamine) is used as a replacement therapy in parkinsonism because dopamine the normal neurotransmitter in the striatum, is reduced in these cases. The nigrostriate fibres are considered important in the genesis of parkinsonism tremor, since its neurons utilize dopamine in the neurotransmission.

Neurosurgically, pallidectomy and thalamodectomy have been used with success to control the contralateral tremors in different types of disease of corpus striatum.



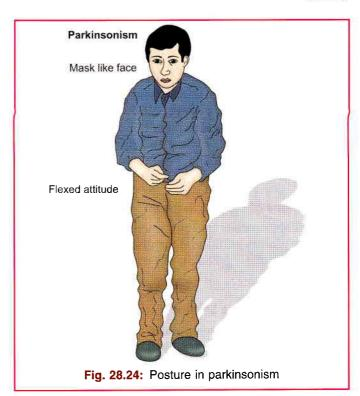

#### WHITE MATTER OF CEREBRUM

#### DISSECTION

Scrape the grey matter between adjacent gyri till the white matter connecting the adjacent gyri is visible. This will expose the short association fibres. Identify the cingulate gyrus on the medial surface of the left hemisphere. Scrape the grey matter of this gyrus till a band of white matter—the cingulum is exposed. Define the extent of cingulum from the anterior end of corpus callosum, around its convex trunk and splenium into the parahippocampal gyrus.

Similarly scrape the cortex between temporal pole, motor speech area and the orbital cortex to expose uncinate fasciculus. Also expose superior longitudinal fasciculus joining the frontal lobe to the occipital and temporal lobes. Lastly, scrape the grey matter between occipital and temporal lobes to expose the inferior longitudinal fasciculus.

Identify the various parts of the corpus callosum. Remove the fibres of the cingulum and identify the superficial fibres of the genu of corpus callosum passing into the medial aspect of hemisphere. Such fibres of the two sides form the forceps minor.

Expose the band of fibres passing from splenium of corpus callosum towards the superior part of occipital lobe. Trace the fibres of tapetum arising from the trunk and splenium of corpus callosum curving to reach the inferior parts of the occipital and temporal lobes.



Identify the anterior commissure lying just anterior to column of fornix and the interventricular foramen. Examine the posterior commissure situated dorsal to the upper part of aqueduct and inferior to the root of the pineal body. Look for habenular commissure present at the root of the pineal body. Lastly, identify the commissure of the fornix and the hypothalamic commissures.

Lift up a strip of superficial fibres of the genu of corpus callosum and tear these laterally. Identify the intersectioning fibres of corpus callosum and those of the vertically disposed fibres of the corona radiata.

#### **SUBDIVISIONS**

The white matter of the cerebrum consists chiefly of myelinated fibres which connect various parts of the cortex to one another and also to the other parts of the CNS. The fibres are classified into three groups, association fibres, and commissural fibres and projection fibres.

#### **ASSOCIATION (ARCUATE) FIBRES**

These are the fibres which connect different cortical areas of the same hemisphere to one another. These are subdivided into the following two types.

#### **Short Association Fibres**

These fibres connect adjacent gyri to one another (Fig. 28.25).

#### **Long Association Fibres**

These fibres connect more widely separated gyri to one another. Some examples are:

- 1 The *uncinate fasciculus*, connecting the temporal pole to the motor speech area and to the orbital cortex.
- **2** The *cingulum*, connecting the cingulate gyrus to the parahippocampal gyrus seen on the medial surface.
- 3 The *superior longitudinal fasciculus*, connecting the frontal lobe to occipital and temporal lobes.

- 4 The *inferior longitudinal fasciculus*, connecting the occipital and temporal lobes.
- 5 Fronto-occipital fasciculus seen on the medial surface

#### **COMMISSURAL FIBRES**

These are the fibres which connect corresponding parts of the two hemispheres. They constitute the commissures of the cerebrum. They are:

- 1 The *corpus callosum* connecting the cerebral cortex of the two sides (Fig. 28.26).
- 2 The *anterior commissure*, connecting the archipallia (olfactory bulbs, piriform area and anterior parts of temporal lobes) of the two sides (Fig. 28.12b).
- 3 The *posterior commissure*, connecting the superior colliculi, and also transmitting corticotectal fibres and fibres from the pretectal nucleus to the Edinger–Westphal nucleus of the opposite side.
- 4 The *commissure of the fornix (hippocampal commissure)*, connecting the crura of the fornix and thus the hippocampal formations of the two sides (Fig. 28.12b).
- 5 The *habenular commissure*, connecting the habenular nuclei.

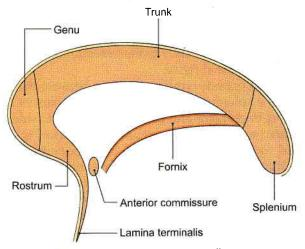

Fig. 28.26: Parts of corpus callosum

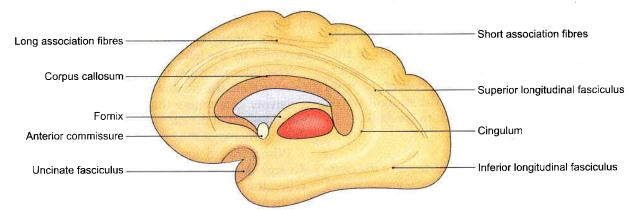

Fig. 28.25: White fibres of cerebrum

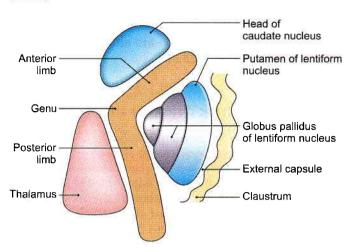

Fig. 28.28: Boundaries and parts of internal capsule

The internal capsule is divided into the following parts.

a. The *anterior limb* lies between the head of the

- a. The *anterior limb* lies between the head of the caudate nucleus and the lentiform nucleus (Figs 28.28 and 28.29).
- b. The *posterior limb* lies between the thalamus and the lentiform nucleus.
- c. The *genu* is the bend between the anterior and posterior limbs.
- d. The *retrolentiform part* lies behind the lentiform nucleus.
- e. The *sublentiform part* lies below the lentiform nucleus. It can be seen in a coronal section, whereas the rest of the parts are seen in a horizontal section.

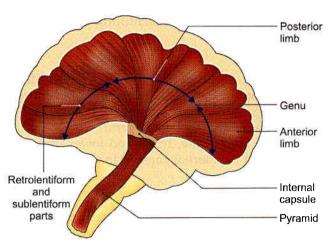

Fig. 28.29: Fibres of various parts of internal capsule

#### Relations

Medially: Head of caudate nucleus and thalamus Laterally: Lentiform nucleus

#### Fibres of Internal Capsule

#### Motor fibres

Corticopontine lie in anterior limb, genu and posterior limb (Fig. 28.30).

Frontopontine start from frontal lobe to reach the pontine nuclei where these relay to reach opposite cerebellar hemisphere. These are called corticopontocerebellar fibres.

Parietopontine and occipitopontine lie in retrolentiform part of internal capsule.

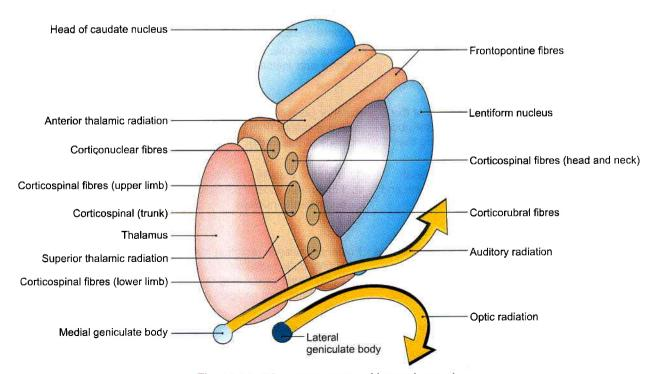

Fig. 28.30: Fibre components of internal capsule



Temporopontine lie in sublentiform part of internal capsule.

#### Pyramidal fibres

Corticonuclear to nuclei of III, IV, V, VI, VII, XII and nucleus ambiguus for IX, X, XI nerves of opposite side.

Corticospinal: Fibres for anterior horn cells of muscles of head and neck lie in genu.

Fibres for upper limb, trunk and lower limb lie in posterior limb of internal capsule in sequential order (Fig. 28.30).

#### Extrapyramidal fibres

These fibres start from cerebral cortex as corticostriate and corticorubral fibres and reach corpus striatum and red nucleus.

#### Sensory fibres

Thalamocortical fibres form thalamic radiations (3rd order neuron fibres):

- 1 Anterior thalamic radiation: Fibres from anterior and dorsomedial nuclei of thalamus terminate in cortex frontal lobe.
- 2 Superior thalamic radiation: Fibres of ventral group of nuclei of thalamus reach sensory areas of frontal and parietal lobes.
- 3 Posterior thalamic radiation: These fibres connect lateral geniculate body to area 17 forming optic radiation.
- 4 Inferior thalamic radiation: Connect medial geniculate body with primary auditory cortex.

#### Constituent fibres

The fibres of internal capsule are shown in Fig. 28.30 and presented in Table 28.6.

#### **Blood Supply**

The arteries supplying different parts of the internal capsule are shown in Fig. 28.31.

#### **CLINICAL ANATOMY**

- Lesions of the internal capsule are usually vascular, due to involvement of the medial and lateral striate branches of the middle cerebral artery. They give rise to hemiplegia on the opposite half of the body (paralysis of one half of the body, including the face).
  - It is an upper motor neuron type of paralysis (Fig. 28.32). The larger lateral striate artery is called, "Charcot's artery of cerebral haemorrhage".
- Thrombosis of the recurrent branch of the anterior cerebral artery gives rise to an upper motor neuron type of paralysis of the opposite upper limb and of the face.
- A lesion in the genu of the internal capsule would produce sensory and motor loss in the contralateral side of the head. This may not be complete since there is bilateral cortical innervation of most cranial nerve nuclei.

	Table 28.6: Fi	bres in the internal capsule	
Part	Descending tracts	Ascending tracts	Arterial supply
Anterior limb (Fig. 28.30)	Frontopontine fibres (a part of the cortico-pontocerebellar pathway)	Anterior thalamic radiation (fibres from anterior and medial nuclei of thalamus)	<ol> <li>Recurrent branch of anterior cerebral</li> <li>Direct branches from anterior cerebral</li> </ol>
Genu	Corticonuclear fibres (a part of the pyramidal tract going to motor nuclei of cranial nerves and forming their supranuclear pathway	Anterior part of the superior thalamic radiation (fibres from posterior ventral nucleus of thalamus)	Direct branches from internal carotid     Posterior communicating
Posterior limb	<ol> <li>Corticospinal tract (pyramidal tract for the upper limb, trunk and lower limb)</li> <li>Corticopontine fibres</li> <li>Corticorubral fibres</li> </ol>	<ol> <li>Superior thalamic radiation</li> <li>Fibres from globus pallidus to subthalamic nucleus</li> </ol>	<ol> <li>Lateral striate branches of middle cerebral</li> <li>Medial striate branches of middle cerebral</li> <li>Anterior choroidal</li> </ol>
Retrolentiform part	<ol> <li>Parietopontine and occipitopontine fibres</li> <li>Fibres from occipital cortex to superior colliculus and pretectal region</li> </ol>	Posterior thalamic radiation made up of: 1. Mainly optic radiation 2. Partly fibres connecting thalamus to the parietal and occipital lobes	Branches of posterior cerebral
Sublentiform part	Parietopontine and temporopontine fibres	1. Auditory radiation	Branches of posterior cerebral
	Fibres between temporal lobe and thalamus	Fibres connecting thalamus to temporal lobe	2. Anterior choroidal

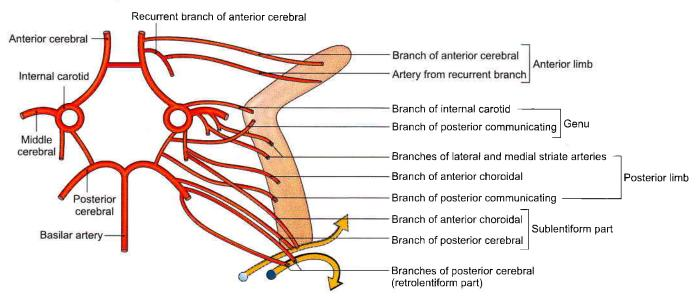

Fig. 28.31: Arteries supplying the internal capsule



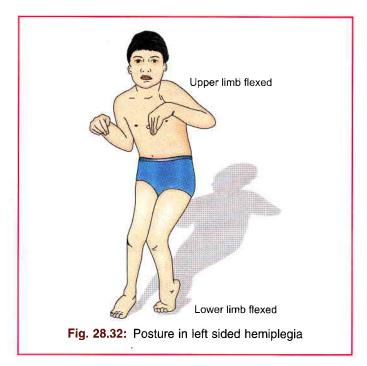

#### **DEVELOPMENT**

Cerebral hemispheres arise as outgrowths from the lateral wall of prosencephalon during 5–6 weeks. These gradually enlarge to cover thalamus, midbrain and pons. Further growth results in formation of lobes and poles. Increased growth in a limited area result in formation of sulci and gyri. The basal part of the hemisphere increases in size to form two big nuclei connected together by fibres. These nuclei are the caudate and lentiform nuclei. Between these two nuclei pass fibres both ascending and descending fibres pass. These form internal capsule (projection fibres). The commissural fibres develop in the lamina terminalis.

#### FACTS TO REMEMBER

- Human's status as the most highly evolved animal so far is due to larger size of the cerebrum, especially the frontal lobes.
- Cerebrum comprises 3 borders: superomedial, inferolateral and medial; 3 surfaces: superolateral, medial and inferior; 3 poles: frontal, occipital and temporal and 4 lobes: frontal, parietal, temporal and occipital.
- Cerebrum receives sensations from the opposite side of body. It controls the movements of the opposite side of body, few structures are controlled by both sides.
- Body is represented upside down, only the face and area of vocalization is represented straight.
- Thalamus is the inner chamber receiving and coordinating motor, sensory, visceral, visual, auditory and emotional impulses.
- Commissural fibre components are anterior commissure, posterior commissure, habenular commissure. The largest is the corpus callosum. These connect identical areas of 2 hemispheres.
- Association fibres connect different areas of same hemisphere
- Projection fibres connect upper areas of brain with lower ones.
- Internal capsule is the most typical example of projection fibres.
- Its posterior limb is supplied by lateral and medial striate arteries. These are end arteries. Blockage or haemorrhage of these arteries causes upper motor neuron type of paralysis on the opposite side of the body.



#### **CLINICOANATOMICAL PROBLEMS**

#### Case 1

A hypertensive old lady of 88 years complained of severe headache on her right side. After two hours she could not move her left upper and left lower limbs. Her voice was also altered. CT scan showed bleeding in the area of internal capsule.

- Where is the lesion in brain responsible for her symptoms?
- What are the differences between central and cortical branches?

Ans: There has been a haemorrhage in the area of internal capsule on right side of the cerebrum, leading to upper motor neuron paralysis of her left upper and lower limbs. The lateral striate branches, the central branches of middle cerebral artery are most vulnerable to injury.

Differences between central and cortical branches:

#### Central

# 1. Thin, long, arise in groups

- 2. These do not anastomose and are end arteries
- 3. If these get blocked, there is large infarct

#### Cortical

Arise singly, thicker in size and shorter These anastomose freely on the surface

If these get blocked, there is small infarct

#### Case 2

A 65-year-old person developed tremors in his hands. He cannot eat his food comfortably. His movements have slowed down, and walks by bending forwards. There is mostly a stare in his eyes with no emotional expression.

- What is the likely diagnosis?
- What is the line of treatment?

Ans: The likely diagnosis is parkinsonism. In this condition, there is paucity of movements with leadpipe rigidity. These are also associated with involuntary movements like tremors.

The line of treatment is "L-dopa", given as a replacement therapy, because dopamine the normal neurotransmitter in globus pallidus is reduced in these conditions. Surgical treatment include pallidectomy to control tremors.

#### Case 3

A 45 years officer complained of resting tremors of his hands, with inability to eat his food. He would walk with a forward bend as it trying to catch centre of gravity.

- What is the diagnosis and what neurotransmitter is deficient in such a case?
- What are the other features?

Ans: The patient is suffering from 'parkinsonism'. It occurs due to degeneration of nigrostriate fibres. Patient has pill-rolling movements of hands including resting tremors, and mask like face.

#### MULTIPLE CHOICE QUESTIONS

- 1. Anterior limit of forebrain is represented by:
  - a. Stria medullaris
- b. Stria terminalis
- c. Lamina terminalis d. Stria medullaris thalami
- 2. Broca's area is located in:
  - a. Parietal lobe
- b. Frontal lobe
- c. Temporal lobe
- d. Occipital lobe
- **3.** All of following are part of basal ganglia *except*:
  - a. Caudate nucleus
- b. Thalamus
- c. Putamen
- d. Globus pallidus
- **4.** Which of the following structures is related to auditory pathway?
  - a. Lateral geniculate body
  - b. Trapezoid body
  - c. Medial lemniscus
  - d. Spinal lemniscus

- 5. Brodmann's number given to auditosensory area is:
  - a. 41, 42
- b. 44, 45
- c. 3, 1, 2
- d. 18, 19
- **6.** Afferents to lateral geniculate body is:
  - a. Optic tract
  - b. Globus pallidus
  - c. Auditory fibres from inferior colliculus
  - d. Reticular formation of brainstem
- 7. A saucer-shaped nucleus situated between putamen and insula is:
  - a. Claustrum
- b. Globus pallidus
- c. Zona incerta
- d. Subthalamic nuclei
- 8. Parkinsonism is due to lesion in:
  - a. Corpus luteum
- b. Corpus striatum
- c. Corpus callosum
- d. Substantia gelatinosa



1.c 2.b 3.b 4.b 5.a 6.a 7.a 8.b

# Third Ventricle, Lateral Ventricle and **Limbic System**

Genius is one percent inspiration and ninely-nine percent perspiration

#### INTRODUCTION

Third and lateral ventricles of brain secrete the cerebrospinal fluid with the help of their choroid plexuses. Rhinencephalon and limbic system are related to smell and various visceral activities.

#### THIRD VENTRICLE

#### DISSECTION

Identify the extent of the third ventricle from the lamina terminalis anteriorly to the upper end of the aqueduct and root of pineal body posteriorly. Examine its anterior wall, posterior wall, roof, floor and lateral walls.

#### **Features**

The third ventricle is a median cleft between the two thalami. Developmentally, it represents the cavity of the diencephalon, except for the area in front of the interventricular foramen which is derived from the median part of the telencephalon. The cavity is lined by ependyma (Fig. 29.1).

#### **COMMUNICATIONS**

Anterosuperiorly, on each side, it communicates with the lateral ventricle through the interventricular foramen (foramen of Monro). This foramen is bounded anteriorly by the column of the fornix, and posteriorly by the tubercle of the thalamus.

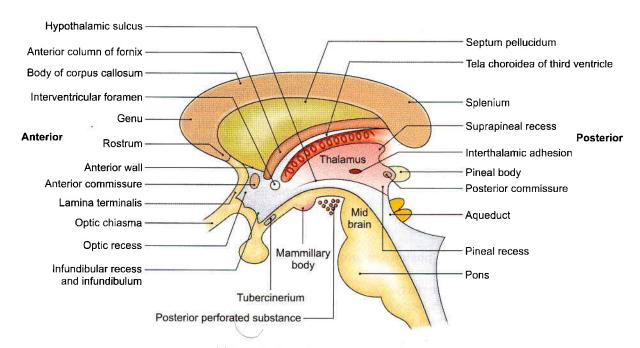

Fig. 29.1: Boundaries of third ventricle mebooksfree.com



Posteroinferiorly, in the median plane, it communicates with the fourth ventricle through the cerebral aqueduct (Fig. 29.1).

#### RECESSES

Recesses are extensions of the cavity. These are:

- 1 Suprapineal.
- 2 Pineal.
- 3 Infundibular (Latin funnel).
- 4 Optic (Fig. 29.1).

#### **BOUNDARIES**

#### **Anterior Wall**

- 1 Lamina terminalis.
- 2 Anterior commissure.
- 3 Anterior columns of fornix. The two columns of the fornix diverge, pass downwards and backwards, and sink into the lateral wall of the third ventricle to reach the mammillary body.

#### **Posterior Wall**

- 1 Pineal body.
- **2** Posterior commissure (in the lower lamina of the pineal stalk).
- 3 Cerebral aqueduct.

#### Roof

It is formed by the ependyma lining the under surface of the tela choroidea of the third ventricle. The choroid plexus of the third ventricle projects downwards from the roof.

At the junction of the roof with the anterior and lateral walls, there are the interventricular foramina.

#### Floor

It is formed by hypothalamic structures:

- 1 Optic chiasma.
- 2 Tubercinerium.
- 3 Infundibulum (pituitary stalk).
- 4 Mammillary bodies.
- **5** Posterior perforated substance.
- 6 Tegmentum of the midbrain.

At the junction of the floor with the anterior wall, there is the optic recess (Fig. 29.1).

#### Lateral Wall

It is formed by the following:

- 1 Medial surface of thalamus (in its posterosuperior part).
- 2 Hypothalamus (in its anteroinferior part).
- 3 The hypothalamic sulcus which separates the thalamus from the hypothalamus. The sulcus extends from the interventricular foramen to the cerebral aqueduct.

#### Note that:

- a. The interthalamic adhesion connects the medial surfaces of the two thalami and crosses the ventricular cavity.
- b. The habenular stria lies at the junction of the roof and the lateral wall. The two striae join posteriorly at the habenular commissure.
- c. The columns of the fornix, as already indicated, run downwards and backwards to reach the mammillary bodies. The columns lie beneath the lateral wall of the ventricle.

#### CLINICAL ANATOMY

- The third ventricle is a narrow space which is easily obstructed by local brain tumours or by developmental defects. The obstruction leads to raised intracranial pressure in adults and hydrocephalus in infants.
- Tumours in the lower part of the third ventricle give rise to hypothalamic symptoms, like diabetes insipidus, obesity, sexual disturbance, disturbance of sleep, hyperglycaemia and glycosuria.
- The site of obstruction can be found out by CT scan/MRI (magnetic resonance imaging) scans, where, the third ventricle is seen, normally, as a narrow, vertical midline shadow. Dilatation of the third ventricle would indicate obstruction at a lower level, e.g. the cerebral aqueduct. If the obstruction is in the third ventricle, both the lateral ventricles are dilated symmetrically. Obstruction at an interventricular foramen causes unilateral dilatation of the lateral ventricle of that side.

#### LATERAL VENTRICLE

#### DISSECTION

Take the right hemisphere and put the tip of the knife at the interventricular foramen. Give a vertical incision through the fornix, septum pellucidum, body of corpus callosum, the medial surface of the hemisphere till the superomedial border (Fig. 29.2a).

Turn the brain so that superolateral surface points towards you. Continue the previous incision on this surface for 2 cm. Carry the incision posteriorly and then curve it downwards till the end of the posterior ramus of the lateral sulcus (Fig. 29.2b).

Expose the insula by depressing the temporal lobe. Cut through the medial part of the gyri situated on the superior surface of the temporal lobe till the stem of the lateral sulcus (Fig. 29.2c).

Now try to separate the frontal lobe from the temporal lobe, and open up the stem of the lateral sulcus. Put



the knife in the anterior part of stem of the lateral sulcus and extend the incision medially to the inferior part of stem of the lateral sulcus. Keep on opening the cut while making it and identify the choroid plexus entering the inferior horn of the lateral ventricle from its medial side.

Now brain is easily separable into an upper frontal part and a lower occipitotemporal part. Lift the fornix from the thalamus, separating the fornix from the choroid plexus. Identify the choroidal branches of the posterior cerebral artery.

Identify structures in all horns of lateral ventricle with the help of the two parts, i.e. frontal and occipitotemporal parts of the cerebral hemisphere.

Expose the anterior column of fornix by scraping the ependyma of anterior part of third ventricle. Trace the anterior column of fornix till the mammillary body. Trace another bundle, the mammillothalamic tract till the anterior nucleus of the thalamus.

#### **Features**

The lateral ventricles are two irregular cavities situated one in each cerebral hemisphere. Each lateral ventricle communicates with the third ventricle through an interventricular foramen (foramen of Monro). Each lateral ventricle consists of:

- 1 A central part.
- 2 Three horns, anterior, posterior and inferior (Figs 29.3 and 29.4).

#### **Central Part**

This part of the lateral ventricle extends from the interventricular foramen in front to the splenium of the corpus callosum behind (Fig. 29.1).

#### **Boundaries**

#### Roof

It is formed by the undersurface of the corpus callosum (Fig. 29.5).



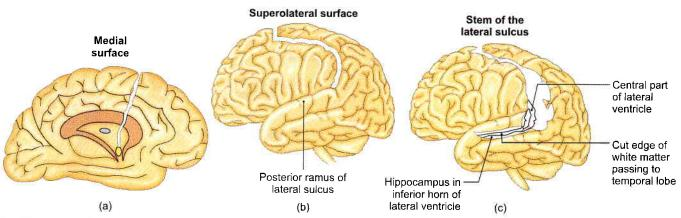

Figs 29.2a to c: Drawing to show: (a) The first incision to be made in the dissection to expose the lateral ventricle, (b) the second part of the incision to be made in the dissection to expose the lateral ventricle, and (c) the third part of the incision to complete the exposure of the lateral ventricle

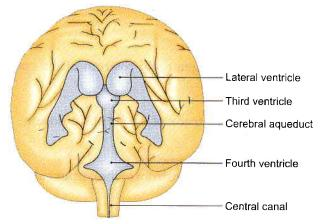

Fig. 29.3: Ventricles seen from the ventral surface

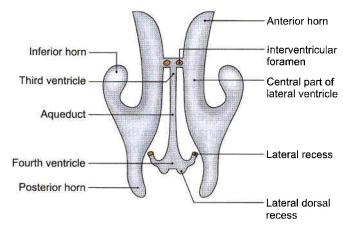

Fig. 29.4: Ventricles of brain (superior view)

Section 2 Brain



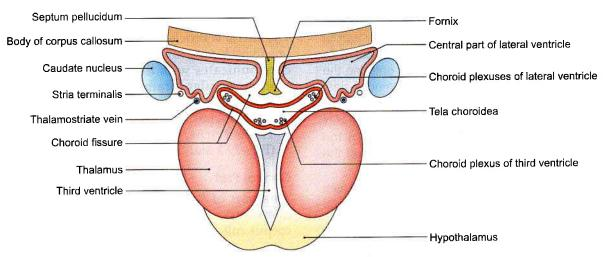

Fig. 29.5: Boundaries of central part of lateral ventricle and of third ventricle (coronal section)

#### Floor

It is formed (from lateral to medial side) by:

- 1 Body of caudate nucleus.
- 2 Stria terminalis.
- 3 Thalamostriate vein.
- 4 Lateral portion of the upper surface of the thalamus.

#### Medial wall

It is formed by:

- 1 Septum pellucidum.
- 2 Body of fornix (Fig. 29.5).

#### Choroid fissure

The line along which the choroid plexus invaginates into the lateral ventricle is called the choroid fissure. It is a C-shaped slit in the medial wall of the cerebral hemisphere. It starts at the interventricular foramen (above and in front) and passes around the thalamus and cerebral peduncle to the uncus (in the temporal lobe). Thus it is present only in relation to the central part and inferior horn of the lateral ventricle. Its convex margin is bounded by the fornix (body and crus), the fimbria and the hippocampus (Fig. 29.6) and the concave margin is bounded by the thalamus (superior and posterior surfaces), the tail of the caudate nucleus and the stria terminalis (Fig. 28.5). At the fissure, the pia mater and ependyma come into contact with each other and both are invaginated into the ventricle by the choroid plexus.

In the central part of lateral ventricle, the choroid fissure is a narrow gap between the edge of the fornix and the upper surface of the thalamus. The gap is invaginated by the choroid plexus (Fig. 29.5).

#### **Anterior Horn**

This is the part of the lateral ventricle which lies in front of the interventricular foramen and extends into the

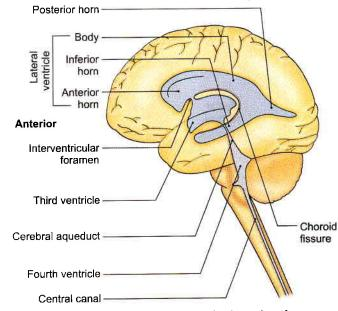

Fig. 29.6: Ventricle seen from the lateral surface

frontal lobe. It is directed forwards, laterally and downwards, and is triangular on cross-section (Fig. 29.7).

#### **Boundaries**

#### Anterior

Posterior surface of genu and rostrum of the corpus callosum.

#### Roof

Anterior part of the trunk of the corpus callosum.

#### Floor

- 1 Head of the caudate nucleus.
- 2 Upper surface of the rostrum of the corpus callosum.

#### Medial

- 1 Septum pellucidum.
- 2 Column of fornix.

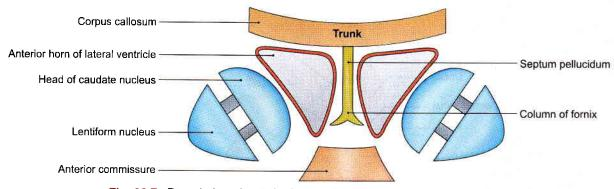

Fig. 29.7: Boundaries of anterior horn of lateral ventricle (coronal section)

#### **Posterior Horn**

This is the part of the lateral ventricle which lies behind the splenium of the corpus callosum and extends into the occipital lobe. It is directed backwards and medially (Fig. 29.8).

#### **Boundaries**

Floor and medial wall

- 1 Bulb of the posterior horn raised by the forceps major.
- 2 Calcar avis raised by the anterior part of the calcarine sulcus.

Roof and lateral wall

Tapetum.

#### Inferior Horn

This is the largest horn of the lateral ventricle. It begins at the junction of the central part with the posterior horn of the lateral ventricle; and extends into the temporal lobe (Fig. 29.9).

#### **Boundaries**

Roof and lateral wall

- 1 Chiefly the tapetum.
- 2 Tail of caudate nucleus.
- 3 Stria terminalis.
- 4 Amygdaloid body.

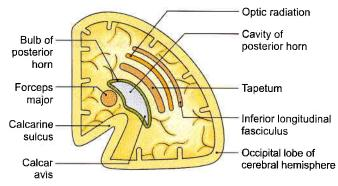

Fig. 29.8: Boundaries of posterior horn of lateral ventricle

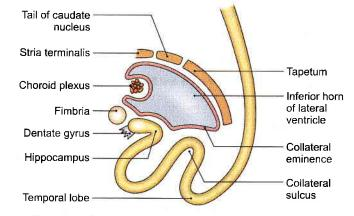

Fig. 29.9: Boundaries of inferior horn of lateral ventricle

Floor

- 1 Collateral eminence raised by the collateral sulcus (Fig. 29.10).
- 2 Hippocampus, medially.

In the inferior horn, the line of ependymal invagination by the choroid plexus (i.e. the choroid fissure) lies between the stria terminalis and the fimbria.

#### LIMBIC SYSTEM

The main objects of primitive life are food and sex. Food is necessary for survival of the individual, and sex, for survival of the species. The primitive brain is, therefore, adapted to control and regulate behaviour of the animal with regards to seeking and procuring of food, courtship, mating, housing, rearing of young, rage, aggression and emotions.

The parts of the human brain controlling such behavioural patterns constitute the limbic system. These parts represent the phylogenetically older areas of the cortex (archipallium and paleopallium) which have been grouped in the past with the rhinencephalon and were earlier considered to be predominantly olfactory in function. However, their important role in controlling the behaviour patterns is now increasingly realized.



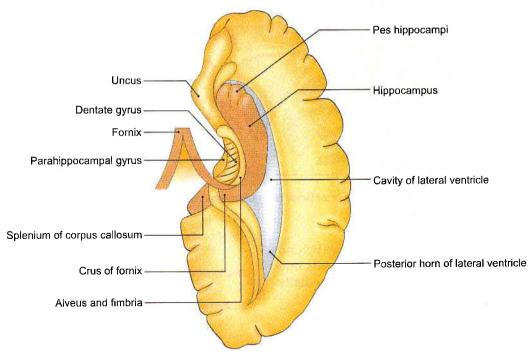

Fig. 29.10: Cavity of lateral ventricle including its inferior and posterior horns

Structures comprising limbic system form a ring along medial wall of cerebral hemisphere. These are interposed between hypothalamus and the neocortex.

Limbic structures process and monitor emotional aspects of experience and direct emotional responses. These aid in understanding the behavioural consequences of our deeds with the help of frontal lobe. This system helps us to select various events which we need to remember. Lesions of limbic system cause disturbances of motivation, memory and emotions as occurs in schizophrenia.

#### **CONSTITUENT PARTS**

- 1 Olfactory nerves, bulb, tract, striae and trigone.
- 2 Anterior perforated substance (Fig. 29.11).
- 3 Pyriform lobe, consisting of the uncus, the anterior part of the parahippocampal gyrus, and few small areas in the region.
- 4 Posterior part of the parahippocampal and cingulate gyri.
- 5 Hippocampal formation, including the hippocampus, the dentate gyrus, indusium griseum and longitudinal striae (Fig. 29.12).

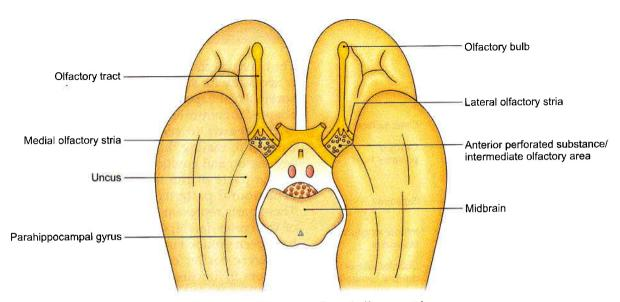

Fig. 29.11: Olfactory bulb and olfactory stria

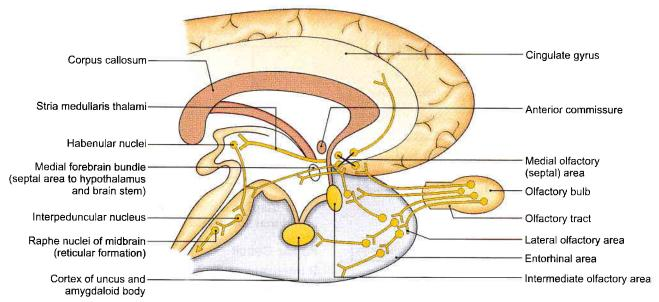

Fig. 29.12: Some connections of the olfactory cortical areas

- 6 Amygdaloid nuclei: It is a part of limbic system. Amygdala evokes anxiety and rage. Its afferents are from olfactory area and from cerebral cortex. Its efferent pass via stria terminalis and also go to uncus. Injury to amygdala causes placity, orality and hypersexuality (Fig. 29.13).
- 7 Septal region
- 8 Fornix, stria terminalis, stria habenularis, anterior commissure.

#### **FUNCTIONS**

- 1 It controls food habits necessary for survival of the individual.
- 2 It controls sex behaviour necessary for survival of the species.

3 It controls emotional behaviour expressed in form of joy and sorrow, fear, fight and friendship, liking and disliking, associated with a variety of somatic and autonomic bodily alterations. This requires integration of olfactory, somatic and visceral impulses reaching the brain.

#### **TERMS**

Following are the terms with their components related to limbic system.

#### Rhinencephalon

Rhinencephalon comprises the following:

- 1 Olfactory mucosa
- 2 Olfactory bulb

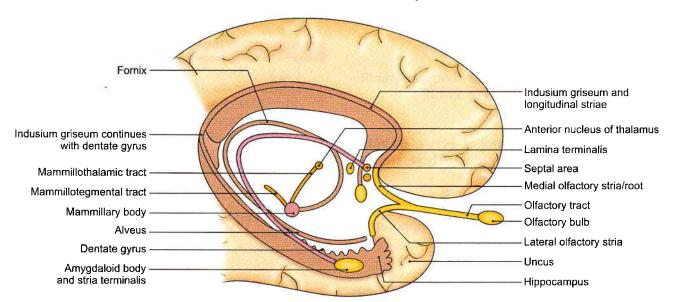

Fig. 29.13: Fornix and related pathways of limbic system





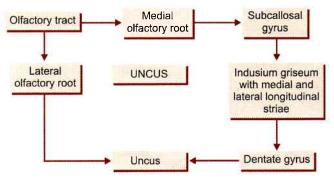

Flow chart 29.1b: Hippocampus



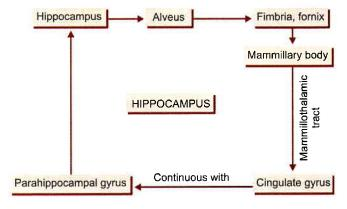

- **3** Olfactory tract—3 roots:
  - a. Medial root ends in subcallosal or parolfactory gyrus (Flow chart 29.1a).
  - b. Intermediate root ends in anterior perforated substance and diagonal band of Broca (Fig. 29.11).
  - c. Lateral olfactory root ends in pyriform lobe (uncus, anterior part of parahippocampal gyrus, cortex in region of limen insulae, dorsomedial part of amygdaloid nucleus) (Fig. 29.12 and Flow chart 29.1a).

#### Connecting Pathways

Alveus, fimbria, fornix mammillary body, mammillothalamic tract, stria terminalis (Fig. 29.13).

#### **Limbic Lobe**

Hippocampus, parahippocampal gyrus, cingulate gyrus, subcallosal gyrus, amygdala. These are nonneocortical structures (Fig. 29.14).

#### **Hippocampal Formation**

Hippocampus, dentate gyrus, part of parahippocampal gyrus (Flow chart 29.1b).

#### **Limbic System**

This is a functioning group. It includes hypothalamus, some nuclei of thalamus, tectum of midbrain, frontal

Flow chart 29.1c: Papez circuit



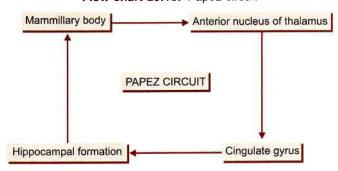

lobe, insular cortex. These are all concerned with emotional states and behaviour.

#### **Papez Circuit**

It interconnects limbic structures, hippocampus, fornix, mammillary body, mammillothalamic tract, anterior nucleus of thalamus, cingulate gyrus, cingulum, parahippocampal gyrus (Fig. 29.15 and Flow chart 29.1c).

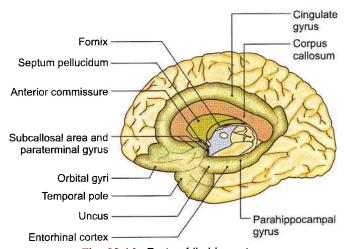

Fig. 29.14: Parts of limbic system

#### CLINICAL ANATOMY

- · Hippocampus can be regarded as the cortical centre for autonomic reflexes. Hippocampalamygdala complex is related to the memory of recent events. Lesions of this complex are associated with a loss of memory for recent events only. Patient is unable to commit any new facts to memory and does not remember recent events. In spite of this, his general intelligence remains unaltered.
- Destruction of olfactory nerves results in loss of the sense of smell (anosmia).
- A tumour, usually a meningioma, in the floor of anterior cranial fossa may interfere with the sense of smell because of pressure on olfactory bulb and the olfactory tract. It is necessary to test each





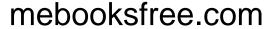

- nostril separately because the olfactory loss is likely to be unilateral.
- A lesion that affects the uncus and amygdaloid body may cause, "uncinate fits" characterised by an imaginary disagreeable odour, by movements of lips and tongue, and often by a "dreamy state".

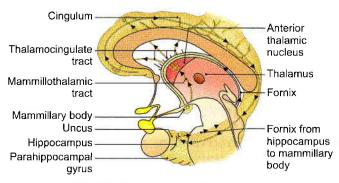

Fig. 29.15: Uncus and Papez circuit

#### FACTS TO REMEMBER

- The right and left lateral ventricles communicates with the single third ventricle through the interventricular foramen.
- Third ventricle is a slit like ventricle in between the two thalami.

- Aqueduct is the narrow duct connecting 3rd ventricle above with the fourth ventricle below.
- Limbic system comprises connections of fornix and Papez circuits. These are mostly present on the flat medial surface of cerebral hemisphere.

#### CLINICOANATOMICAL PROBLEM

A patient complained of severe headache and vomiting off and on for a few months. Later these became persistent. On examination and investigations there was a tumour below third ventricle which prevented the normal flow of CSF. He also showed papilloedema.

- Which organ would usually be involved in tumour?
- Name the nuclei of thalamus.

Ans: Mostly the thalamus is involved in this case. Since third ventricle is a very narrow space between the two thalami, it gets blocked easily causing headache and vomiting. The meninges and CSF travel along the optic nerve till the optic disc. The raised intracranial pressure is projected at the optic disc in the form of papilloedema

Nuclei of thalamus: Anterior, medial and lateral groups.

Group lateral is divided into:

Dorsolateral which comprises—lateral dorsal, lateral posterior and pulvinar

Ventromedial which comprises—anterior, intermediate and posterior

#### MULTIPLE CHOICE QUESTIONS

- 1. Foramen of Monro connects:
  - a. Lateral ventricle to 4th ventricle
  - b. 3rd ventricle to 4th ventricle
  - c. 3rd ventricle to aqueduct
  - d. Lateral ventricle to 3rd ventricle
- **2.** Which of the following is largest horn of lateral ventricle?
  - a. Posterior horn
- b. Inferior horn
- c. Anterior horn
- d. Central part
- 3. Which is not a part of limbic system?
  - a. Hypophysis cerebri
  - b. Amygdaloid nuclei
  - c. Olfactory nerve, bulbs, tracts and stria
  - d. Fornix

- 4. What is correct form of Papez circuit?
  - a. Mammillary body anterior nucleus of thalamus– cingulate gyrus hippocampal formation
  - b. Mammillary body cingulate gyrus anterior nucleus of thalamus hippocampal formation
  - c. Mammillary body hippocampal formation anterior nucleus of thalamus cingulate gyrus
  - d. Anterior nucleus of thalamus mammillary body cingulate gyrus hippocampal formation
- 5. Hippocampal amygdala is related to:
  - a. Memory for recent events
  - b. Movements
  - c. Emotional behaviour
  - d. None of the above

#### ANSWERS

1. d 2. b 3. a 4. a 5. a



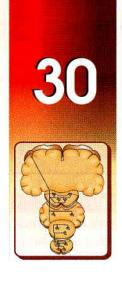

# Some Neural Pathways and Reticular Formation

Life is a constant struggle to keep up appearances and keep down expenses

—PSvicus

#### INTRODUCTION

Course of pyramidal tracts responsible for voluntary movements is described here. The sensory pathways for exteroceptive, unconscious and conscious proprioceptive are outlined.

# PYRAMIDAL TRACT: CORTICOSPINAL AND CORTICONUCLEAR TRACTS

This is a descending tract, extending from the cerebral cortex to various motor nuclei of the cranial and spinal nerves. It constitutes the upper motor neuron in the motor pathway from the cortex to voluntary muscles.

Corticonuclear fibres reach the nuclei of cranial nerves (Fig. 30.1).

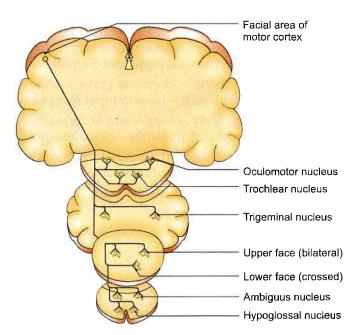

Fig. 30.1: Pathway of corticonuclear fibres

#### **Origin**

Each pyramidal tract contains about one million fibres which originate from:

- 1 The motor area 4 of the cortex,
- 2 Premotor area 6 and also
- **3** The somesthetic areas 3, 2, 1.

Certain notable features of the motor cortex are given.

- 1 The body is represented upside down. The areas for the legs and perineum lie in the paracentral lobule.
- 2 The angle of mouth, tongue, larynx, the thumb and the great toe are represented by relatively large areas.
- 3 It is the movements which are represented in the cortex rather than the individual muscles.

#### Course

The tract passes through the following parts of the CNS.

- 1 Corona radiata.
- 2 Internal capsule, occupying the genu and the posterior limb
- 3 Middle two-thirds of the crus cerebri of the midbrain.
- 4 Basilar part of the pons.
- 5 Pyramid of the medulla. In the lower part of the medulla, about 75 to 80% of the fibres cross to opposite side and descend as the lateral (crossed) corticospinal tract. About 20% fibres remain uncrossed and run down as the anterior (uncrossed) corticospinal tract (see Fig. 23.11).
- 6 Thus in the spinal cord, there are two corticospinal tracts: Lateral (crossed) and anterior (uncrossed). Ultimately most of the uncrossed fibres also cross to the opposite side before termination (*see* Fig. 23.12).

#### **Termination**

Before termination, all fibres of the pyramidal tract cross to opposite side. They terminate, mostly through an interneuron, in the motor nuclei of cranial nerves and





in relation to the anterior horn cells of the spinal cord. The fibres which terminate in the motor nuclei of the cranial nerves collectively form the corticonuclear tract.

#### **Functions**

- 1 The pyramidal tract is concerned with voluntary movements of the body.
- **2** Possibly, it is also the pathway for superficial reflexes.

#### **CLINICAL ANATOMY**

- Effects of lesion of the pyramidal tract: Lesions above the level of decussation cause contralateral paralysis (Fig. 30.2), while lesions below the decussation cause ipsilateral paralysis. It is an upper motor neuron type of paralysis which is characterized by the following.
  - a. Loss of the power of voluntary movements.
  - b. Clasp-knife type of rigidity (hypertonia).
  - c. Tendon reflexes are exaggerated.
  - d. Superficial reflexes are lost.
  - e. Babinski's sign is positive.
  - f. Reaction of degeneration is absent.



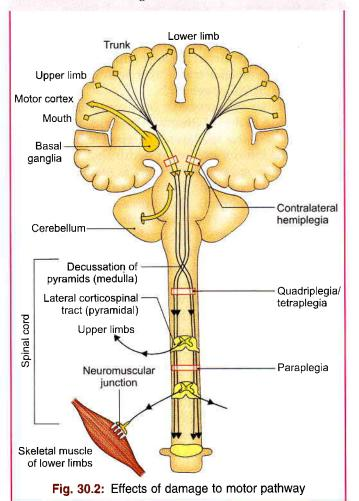

#### PATHWAY OF PAIN AND TEMPERATURE

#### **Receptors**

- 1 Free nerve endings for pain.
- 2 End bulbs of Krause for cold.
- 3 Organs of Ruffini for warmth, and of Golgi-Mazzoni for heat.

#### **First Neuron**

First neuron is located in the dorsal root ganglia. Peripheral processes of neurons in the ganglia constitute the sensory nerves. These processes end in relation to the receptors. The central processes of the neurons pass through the dorsal nerve roots to enter the spinal cord, where they synapse with the second neuron.

#### **Second Neuron**

Second neuron is located in the grey matter of the spinal cord. Their axons form the lateral spinothalamic tract. This tract is crossed. It ascends through the lateral white column of the spinal cord to enter the brainstem. In the brainstem, this tract is referred to as the spinal lemniscus to end in the thalamus (Figs 30.3a and b).

#### **Third Neuron**

Third neuron lies in the posterolateral ventral nucleus of the thalamus. Fibres arising in this nucleus pass through the internal capsule and the corona radiata to reach the somatosensory areas 3, 1, 2 of cerebral cortex.

#### PATHWAY OF TOUCH

#### Receptors

- 1 Tactile (Messiner's) corpuscles.
- 2 Merkel's discs.
- 3 Free nerve endings around the hair follicles.

#### **First Neuron**

*First neuron* is similar to that for pain and temperature pathway. The 2nd neuron is different for fine touch and for crude touch.

#### PATHWAY OF FINE TOUCH

- 1 The central processes of the neurons in the dorsal nerve root ganglia enter the posterior white column of the spinal cord and form the fasciculus gracilis and the fasciculus cuneatus. These are uncrossed tracts.
- 2 The second neuron lies in the nucleus gracilis or nucleus cuneatus. It gives off the internal arcuate fibres which cross to the opposite side through the sensory decussation. Reaching the other side they run upwards as the medial lemniscus. The medial lemniscus ends in the posterolateral ventral nucleus of the thalamus.





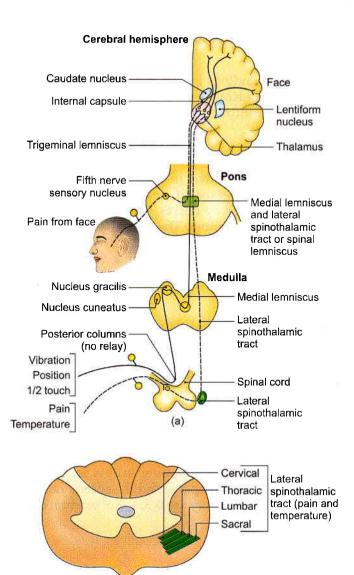

Figs 30.3a and b: Pathway of: (a) Pain and temperature impulses, and (b) posterior column

**3** Fibres starting in the thalamus pass through the internal capsule and the corona radiata and end in the somatosensory area of the cerebral cortex (areas 3, 1, 2).

#### PATHWAY FOR CRUDE TOUCH

- 1 The central processes of neurons in the dorsal nerve root ganglia terminate in the grey matter of the spinal cord.
- 2 The second neuron lies in the spinal cord (mainly the posterior grey column). Axons of those neurons cross the midline and form the anterior spinothalamic tract. In the brain stem, this tract merges with the medial lemniscus.
- 3 The third neuron and termination of the pathway are the same as for fine touch.

# PATHWAY OF PROPRIOCEPTIVE (KINAESTHETIC) IMPULSES

#### **Receptors**

- 1 Muscle spindles
- 2 Golgi tendon organs
- 3 Pacinian corpuscles
- 4 Uncapsulated nerve endings.

#### **First Neuron**

First neuron is similar to that for pain and temperature. In their further course, the proprioceptive pathways are different for conscious and unconscious impulses.

# PATHWAY FOR CONSCIOUS PROPRIOCEPTIVE IMPULSES

Their course is similar to that for fine touch described earlier

# PATHWAY OF UNCONSCIOUS PROPRIOCEPTIVE IMPULSES

These impulses end in the cerebellum (see Figs 23.16 and 23.17).

- 1 The first neuron has been described above.
- **2** The *second neuron* fibres are represented by three tracts, namely the posterior and anterior spinocerebellar tracts (from the lower limb and trunk) and the cuneocerebellar tract (posterior external arcuate fibres) from the upper limb.

The posterior spinocerebellar tract contains ipsilateral fibres arising in dorsal (thoracic) nucleus of the spinal cord. It enters the ipsilateral cerebellar hemisphere through the inferior cerebellar peduncle.

The anterior spinocerebellar tract is made up mainly of crossed fibres arising from the spinal grey matter (posterior grey column). The fibres ascend to the upper part of pons and then turn down into the superior cerebellar peduncle to reach the cerebellum of same side.

The cuneocerebellar tract (posterior external arcuate fibres), is functionally similar to the posterior spinocerebellar tract. It arises from the accessory (external) cuneate nucleus which receives afferents from the fasciculus cuneatus. The tract enters the ipsilateral cerebellar hemisphere through the inferior cerebellar peduncle.

#### **TASTE PATHWAY**

- 1 The taste from anterior two-thirds of tongue except from vallate papillae is carried by chorda tympani branch of facial till the geniculate ganglion. The central processes go to the tractus solitarius in the medulla (Fig. 30.4).
- 2 Taste from posterior one-third of tongue including the vallate papillae is carried by cranial nerve IX till

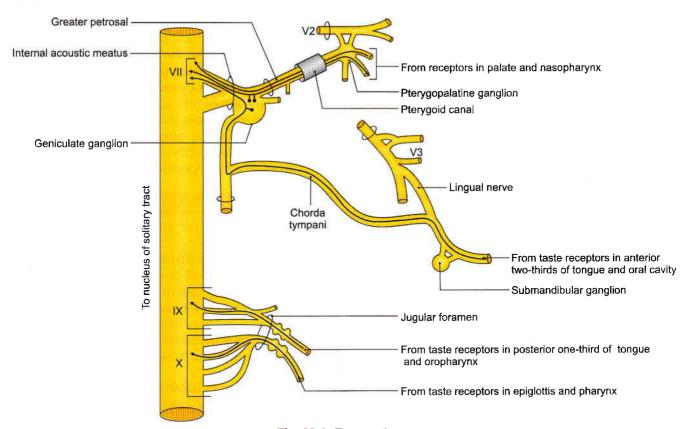

Fig. 30.4: Taste pathway

the inferior ganglion. The central processes also reach the tractus solitarius.

- **3** Taste from posterior most part of tongue and epiglottis travel through vagus nerve till the inferior ganglion of vagus. These central processes also reach tractus solitarius.
- 4 After a relay in tractus solitarius, the solitariothalamic tract is formed which becomes a part of trigeminal lemniscus and reaches the ventroposteromedial nucleus of thalamus of opposite side. Another relay here takes the fibres to lowest part of postcentral gyrus, which is the area for taste.

#### RETICULAR FORMATION

The reticular formation is a diffuse network of fine nerve fibres intermingled with numerous poorly defined nuclei. Phylogenetically, it is very old: in primitive vertebrates, it represents the largest part of the CNS. In man, it is best developed in the brainstem, although it can be traced to all levels of the CNS.

#### LOCATION AND IDENTITY

- 1 The reticular formation, in general, is placed in the deep and dorsal parts of the neural axis.
- 2 It is very diffuse in its distribution, and has ill-defined boundaries.

**3** It is better defined physiologically than anatomically (*see* Figs 25.5, 25.12 and 25.13).

#### **CONNECTIONS**

The reticular formation is connected to all the principal parts of the nervous system, including the motor, sensory and autonomic pathways with their centres. The connections are reciprocal (to and fro) providing feedback mechanisms. Thus the reticular formation is connected to:

- 1 The *motor neurons* of the cerebral cortex, the basal ganglia, the cerebellum, various masses of grey matter in the brain stem including the nuclei of cranial and spinal nerves.
- 2 The sensory neurons of the somesthetic pathways (cortex, thalamus and spinal cord), visual pathway, auditory pathway, and equilibratory pathways. In this group, the ascending reticular activating system (ARAS) is of prime importance. It is formed by a great number of collaterals from the spinothalamic, trigeminal and auditory pathways to the lateral parts of the reticular formation, which themselves project to the reticular and intralaminar nuclei of the thalamus. These nuclei, in turn, project to widespread area of cerebral cortex.
- 3 The *autonomic neurons* of the hypothalamus, limbic system and the general visceral efferent columns.



#### **FUNCTIONS**

#### **Inhibitory and Facilitatory Influences**

Through its connections with the motor areas of the nervous system, certain areas of the reticular formation inhibit voluntary and reflex activities of the body, while certain other areas facilitate them.

#### State of Arousal, General Awareness and Alertness

The ascending reticular activating system (ARAS) is responsible for maintaining the state of wakefulness and alertness, by its connections with a great number of collaterals from sensory tracts. Thus sensory perception of any type is quickly and acutely appreciated, so that an appropriate motor response by the body may be synthesized and actuated.

Sleep is a normal, periodic inhibition of the reticular formation. Hypnotics and general anaesthetics produce their effects by acting on this system.

#### **Autonomic Influences**

Through its autonomic connections and certain specific centres, the reticular formation influences respiratory and vasomotor activities. They are stimulated or suppressed according to the needs.

Through its connections with the limbic system, it participates in regulating emotional, behavioral and visceral activities. It also takes part in neuroendocrine regulation and the development of conditioned and learned reflexes.

#### **ACTION OF DRUGS**

1 Narcotics act more on nonspecific sensory system and less on the specific sensory system. Their main action is depression of reticular activating system, precise effects of which depend upon the type of

- narcotics used and its dosage. Narcotics depress the diffuse thalamocortical system as well.
- 2 Barbiturates depress the afferent impulses reaching the reticular-activating pathways.
- 3 Analgesics act by suppression of reactions concerned with activation of reticular-activating pathways.
- 4 Morphine suppresses the corticoreticular pathways, and stimulates the nonspecific thalamic system, rhinencephalon and its projections. It also depresses conduction along specific sensory pathways.

#### FACTS TO REMEMBER

- Corticonuclear fibres give fibres to cranial nerve
- The corticonuclear fibres of one side of cortex reach VII nerve nucleus of both sides which supply the muscles of upper half of face on both sides. It also gives fibres to nucleus of VII and supply to lower half of facial muscles only on the contralateral side.
- Unconscious impulses reach ipsilateral cerebellum, while conscious impulses reach the contralateral cerebrum.
- Anterior spinothalamic carrying crude touch and pressure joins the medial lemniscus during its upward journey through the brain stem. Thus medial lemniscus carries conscious proprioceptive sensations, i.e. movement, vibration and position including whole touch and pressure to the thalamus.
- Nucleus of tractus solitarius receives impulses of taste through chorda tympani, branch of VII from most of anterior two-thirds of tongue; through glossopharyngeal from circumvallate papillae and posterior one third of tongue. It also receives impulses from posterior most part of tongue and vallecula via internal laryngeal branch of vagus nerve.

#### MULTIPLE CHOICE QUESTIONS

- 1. Nucleus receiving impulses of taste:
  - a. Dorsal nucleus of vagus
  - b. Spinal nucleus of trigeminal nerve
  - c. Nucleus ambiguus
  - d. Tractus solitarius
- 2. Action of barbiturates are:
  - a. It suppresses the corticoreticular pathways
  - b. Increases the activity of reticular activating system
  - c. Depresses the afferent impulses reaching reticular activating pathway
  - d. None of these

- $\textbf{3.} \ \ Ascending \ reticular \ activating \ system \ is \ formed \ by:$ 
  - a. Great number of collaterals from spinothalamic tract
  - b. Trigeminal lemniscus
  - c. Auditory pathway
  - d. All of these
- **4.** Upper motor neuron type of paralysis is characterized by:
  - a. Clasp knife type of rigidity
  - b. Tendon reflexes are exaggerated
  - c. Babinski's sign positive
  - d. All of these

**ANSWERS** 

1. d 2. c 3. d 4. d



# Blood Supply of Spinal Cord and Brain

The only weapon with which the unconscious patient can immediately relatiate upon the incompetent surgeon is haemorrhage
—William S Halsted

#### INTRODUCTION

The nervous tissue is too delicate to bear anoxia beyond three minutes. The blood supply to nervous tissue per unit tissue is maximum in the body. It shows the importance of the grey matter. The blood supply may be erratic due to haemorrhage, thrombosis or embolism of the arteries supplying the nervous tissue. Further the arteries are "end arteries" once these reach the deeper level. Neurons die, in bits and pieces; an individual also walks slowly and steadily towards death, and that is the end of this physical life.

#### **BLOOD SUPPLY OF SPINAL CORD**

The spinal cord receives its blood supply from three longitudinal arterial channels that extend along the length of the cord. The *anterior spinal artery* is present in relation to the anterior median sulcus. Two posterior spinal arteries (one on each side) run along the posterolateral sulcus (i.e. along the line of attachment of the dorsal nerve roots). In addition to these channels, the pia mater covering the spinal cord has an arterial plexus (called the *arteria vasocorona*) which also sends branches into the substance of the cord (Fig. 31.1).

The main source of blood to the spinal arteries is from the vertebral arteries (from which the anterior and posterior spinal arteries take origin). However, the blood from the vertebral arteries reaches only up to the cervical segments of the cord. The spinal arteries also receive blood through radicular arteries that reach the cord along the roots of spinal nerves. These radicular arteries arise from spinal branches of the vertebral, ascending cervical, deep cervical, intercostal, lumbar and sacral arteries.

Many of these radicular branches are small and end by supplying the nerve roots. A few of them, which are larger, contribute blood to the spinal arteries. Frequently, one of the anterior radicular branches is very large and is called the *arteria radicularis magna*. Its position is variable. This artery may be responsible for supplying blood to as much as the lower two-thirds of the spinal cord.

The veins draining the spinal cord are arranged in the form of six longitudinal channels. These are anteromedian and posteromedian channels that lie in the midline; also anterolateral and posterolateral channels that are paired. These channels are interconnected by a plexus of veins that form a venous vasocorona. The blood from these veins is drained by radicular veins that open into a venous plexus lying between the dura and the vertebral canal (epidural or internal vertebral plexus) and through it into various segmental veins.

#### **CLINICAL ANATOMY**

Anterior spinal artery supplies anterior two-thirds while posterior spinal artery supplies posterior one-third of spinal cord. Posterior column gets affected in posterior spinal artery thrombosis. Anterolateral columns get affected in anterior spinal artery thrombosis (Fig. 31.2).

#### ARTERIES OF BRAIN

Two vertebral and two internal carotid arteries carry the total arterial supply to the brain.

#### **VERTEBRAL ARTERIES**

The vertebral artery on each side is a branch of first part of subclavian artery. Its course is divided into four parts:

- 1st part lies from its origin to the foramen transversarium of 6th cervical vertebra.
- 2nd part courses through foramen transversaria of 6th to 1st cervical vertebrae (Fig. 31.3).



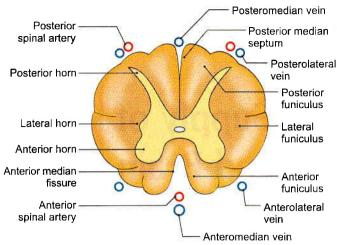

Fig. 31.1: Blood supply of spinal cord



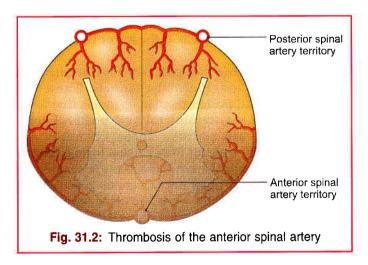

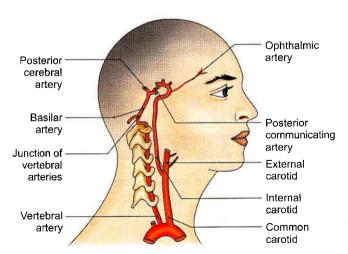

Fig. 31.3: Carotid and vertebral arteries

- 3rd part lies on the posterior arch of atlas vertebra.
- 4th part of the vertebral artery enters the cranium through foramen magnum under the free margin of posterior atlanto-occipital membrane.

It enters the subarachnoid space in the upper part of vertebral canal after piercing the dura mater and arachnoid mater. Then it curves round the ventrolateral aspect of the medulla oblongata between the rootlets of hypoglossal nerve, to unite with its fellow at the lower border of pons and forms the median basilar artery.

#### **Intracranial Branches**

#### Posterior Spinal Artery

It is the first intracranial branch. It passes inferiorly on the spinal medulla among dorsal roots of spinal nerves (Fig. 31.4).

#### Posterior Inferior Cerebellar Artery

It is the largest branch which arises from vertebral artery after it pierces the meninges. It pursues a tortuous course, passes between rootlets of hypoglossal, vagus and glossopharyngeal nerves supplies almost lateral half of medulla as far as the lower border of pons, reaches its posterior aspect between the thin roof of cavity of fourth ventricle and cerebellum, gives a choroidal branch to the choroid plexus of fourth ventricle and turns downwards on the cerebellum supplying it.

#### **Anterior Spinal Artery**

It is formed by the union of a branch from each vertebral artery on ventral surface of medulla oblongata close to the pons. It supplies the median part of medulla oblongata and continues inferiorly throughout the length of spinal medulla/cord (Fig. 31.1).

#### Medullary Branches

As vertebral artery ascends along medulla oblongata, it gives number of branches to the medulla oblongata.

#### Meningeal Branches

A few meningeal branches are given.

#### **BASILAR ARTERY**

It is formed by the union of two vertebral arteries at the lower border of pons. It lies in the median groove of pons in *cisterna pontis* and at the upper border of pons ends by dividing into two posterior cerebral arteries.

#### **Branches**

1 Anterior inferior cerebellar artery: It arises at the lower border of pons, and passes laterally, supplying the sixth, seventh and eighth cranial nerves. It then loops over the flocculus of cerebellum and supplies anteroinferior aspect of cerebellum.



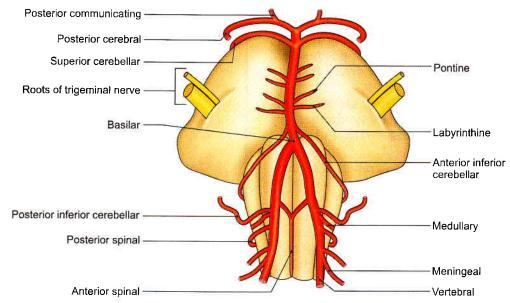

Fig. 31.4: Arteries related to brain stem

- **2** Labyrinthine artery: It accompanies the vestibulocochlear nerve and enters the internal auditory meatus to supply the internal ear. It is an end artery.
- **3** *Pontine branches:* These are numerous slender branches which pierce the pons both in the medial and lateral parts (Fig. 31.4).
- 4 Superior cerebellar artery: It arises close to superior border of pons. It winds posteriorly along the superior border of pons and middle cerebellar peduncle supplying both. It sends many branches to the superior surface of cerebellum.
- 5 Two terminal posterior cerebral branches diverge at upper border of pons: These give rise to number of central (posteromedial group) branches into the ventral

surface of midbrain and then curve posterolateral to midbrain at inferomedial surface of corresponding hemisphere supplying it with cortical branches.

#### Branches of posterior cerebral arteries

- 1 *Posteromedial central branches:* These pierce ventral surface of base of brain thus forming the *posterior perforated substance* in the interpeduncular fossa. These supply midbrain and caudal part of diencephalon.
- 2 *Posterior choroidal artery:* Arises on the lateral aspect of central branches, supplies choroid plexus of the lateral ventricle and the third ventricle.
- 3 *Cortical branches* namely temporal branches, parietooccipital branch and occipital branch to cerebral cortex as shown in Figs 31.5a and b.



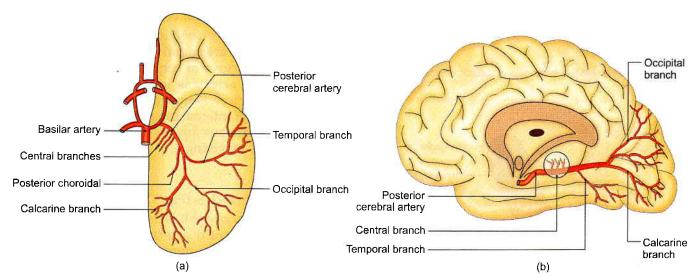

Figs 31.5a and b: Posterior cerebral artery on: (a) Inferior surface of left cerebral hemisphere, and (b) medial surface of right cerebral hemisphere



#### **CLINICAL ANATOMY**

- Thrombosis of posterior cerebral artery results in homonymous hemianopia on the opposite side.
- Thrombosis of superior cerebellar artery results in Fig. 31.6.
  - a. Cerebellum: Disturbed gait, limb ataxia.
  - b. Brain stem: Ipsilateral Horner's syndrome. Contralateral sensory loss—pain and temperature (including face).
- Damage to anterior inferior cerebellar artery results in Fig. 31.7.
  - a. Cerebellum: Ipsilateral limb ataxia.
  - b Brain stem: Ipsilateral—Horner's syndrome. Sensory loss—pain and temperature of face. Facial weakness and paralysis of lateral gaze. Contralateral sensory loss—pain and temperature of limbs and trunk.
- Thrombosis of posterior inferior cerebellar artery causes damage as given in Fig. 31.8:
  - a. Cerebellum: Dysarthria, ipsilateral limb ataxia, vertigo and nystagmus (due to damage to vestibulo-floccular connections).
  - b. Brain stem: Ipsilateral—Horner's syndrome.
     Sensory loss—pain and temperature of face.
     Pharyngeal and laryngeal paralysis.
     Contralateral sensory loss—pain and temperature of limbs and trunk.

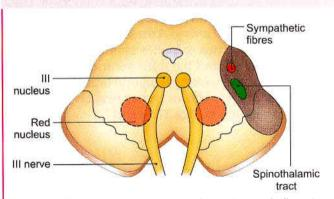

Fig. 31.6: Effects due to thrombosis of superior cerebellar artery

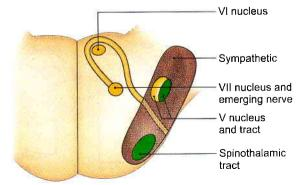

Fig. 31.7: Effects due to damage to anterior inferior cerebellar artery

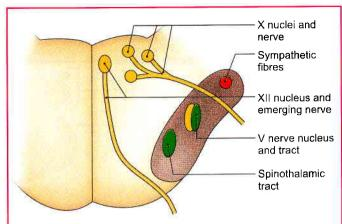

Fig. 31.8: Effects due to thrombosis of posterior inferior cerebellar artery

#### INTERNAL CAROTID ARTERY

Each internal carotid artery enters the cranial cavity after traversing the carotid canal and superior aspect of foramen lacerum. It then courses through the cavernous sinus, pierces the dural roof of sinus and ends immediately lateral to optic chiasma and inferior to anterior perforated substance and divides into middle and anterior cerebral arteries.

#### **Branches**

- 1 Posterior communicating artery: It passes posteriorly across the crus cerebri to join the posterior cerebral artery and helps to complete the arterial circle. It gives branches to the crus cerebri, optic tract, hypophysis and hypothalamus.
- **2** Anterior choroidal artery: It passes posterolaterally, supplies crus cerebri and turns laterally to the medial aspect of temporal lobe to supply choroid plexus of inferior horn of lateral ventricle.
- 3 Anterior cerebral artery: It is a terminal branch of internal carotid artery and runs above the optic nerve to follow the curve of corpus callosum. Close to its origin, this artery is joined by anterior communicating artery. Deep branches of anterior cerebral supply part of internal capsule and the basal nuclei. Cortical branches supply the medial surface of hemisphere by giving:
  - a. Orbital
  - b. Frontal
  - c. Parietal branches (Fig. 31.9).
- 4 Middle cerebral artery: It is the larger terminal branch of internal carotid artery that lies in line with the internal carotid artery (Figs 31.10a and b). It runs laterally in the stem of lateral sulcus. It gives off:
  - Deep or perforating branches which supply anterior limb of internal capsule and part of basal



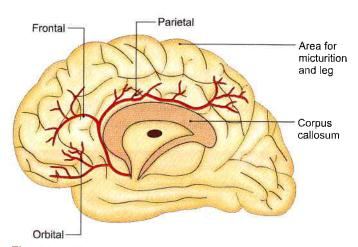

Fig. 31.9: Medial surface of right cerebral hemisphere with anterior cerebral artery

nuclei. The artery then passes out to the lateral surface of hemisphere at the insula of the lateral sulcus. It ends by giving cortical branches.

- b. Temporal (Fig. 31.11)
- c. Frontal and
- d. Parietal branches.

#### **CIRCULUS ARTERIOSUS OR CIRCLE OF WILLIS**

It is an arterial circle, situated at the base of brain in the interpeduncular fossa. It is formed by the anterior and middle cerebral branches of internal carotid and the posterior cerebral branches of basilar artery.

#### **FORMATION**

The two anterior cerebral arteries are connected by anterior communicating artery; the middle and posterior cerebral arteries of same side are united by the posterior communicating artery. The circulus arteriosus attempts to equalize the flow of blood to different parts of brain and provides a collateral circulation in the event of obstruction to one of its components. There is hardly any mixing of blood streams on right and left sides of the circulus arteriosus (Fig. 31.12).

#### **BRANCHES**

The branches of the circulus arteriosus are cortical and the central. Cortical or external branches run on the surface of the cerebrum, anastomose freely and if these get blocked they give rise to small infarcts.

The central branches perforate the white matter to supply the thalamus, the corpus striatum, and the

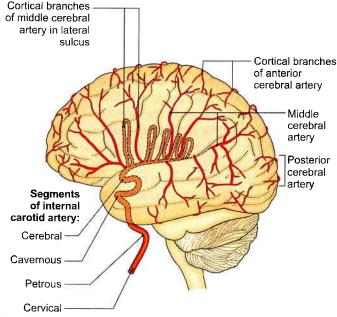

Fig. 31.11: The cortical branches of three cerebral arteries illustrated on the lateral surface of cerebral hemisphere



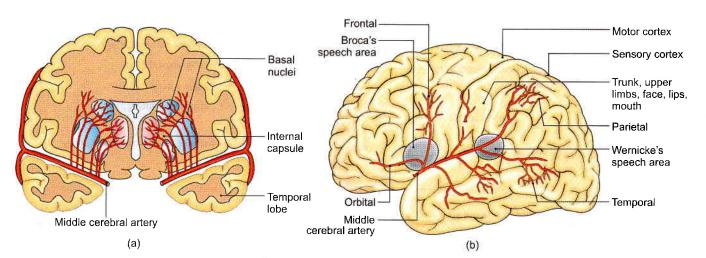

Figs 31.10a and b: (a) Deep branches of middle cerebral artery, and (b) cortical branches of middle cerebral artery



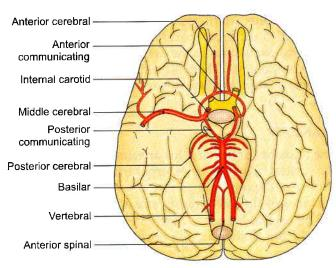

Fig. 31.12: Arteries seen on the inferior surface of brain

internal capsule. These do not anastomose and if these get blocked, they give rise to large infarcts.

The central branches are arranged in six groups:

- a. Anteromedial: The largest branch is called the medial striate or recurrent artery of Heubner. It supplies corpus striatum and internal capsule which has motor fibres for face, tongue and shoulder (Fig. 31.13).
- b. Anterolateral: These are in two groups. The largest branch is called lenticulostriate or Charcot's artery

- of cerebral haemorrhage. It supplies internal capsule which has motor fibres for one side of the body.
- c. Posterolateral or thalamogeniculate: They supply thalamus and geniculate bodies.
- d. *Posteromedial* supply thalamus and hypothalamus. Important arteries of the brain are shown in Table 31.1.

#### CLINICAL ANATOMY

- Thrombosis of lateral striate branches of middle cerebral artery causes motor and sensory loss to most of the opposite side of body except lower limb.
- Hemiplegia is a common condition. It is an upper motor neuron type of paralysis of one-half of the body, including the face. It is usually due to an internal capsule lesion caused by thrombosis of one of the lenticulostriate branches of middle cerebral artery (cerebral thrombosis) (Fig. 31.14). One of the lenticulostriate branches is most frequently ruptured (cerebral haemorrhage); it is known as Charcot's artery of cerebral haemorrhage. This lesion also produces hemiplegia with deep coma, and is ultimately fatal.
- Thrombosis of Heubner's recurrent branch of the anterior cerebral artery causes contralateral upper monoplegia.

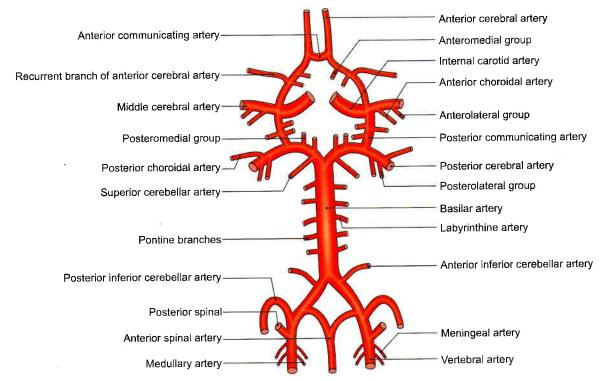

Fig. 31.13: Circle of Willis and the branches of arteries supplying the brain



- Occlusion proximal to the anterior communicating artery is normally well tolerated because of the cross flow (Fig. 31.15a).
  - Distal occlusion results in weakness and cortical sensory loss in the contralateral lower limb with associated incontinence (Fig. 31.15b).
- Thrombosis of the paracentral artery (terminal cortical branch of the anterior cerebral artery) causes contralateral lower limb monoplegia.

#### ARTERIAL SUPPLY OF DIFFERENT AREAS

#### **Cerebral Cortex**

Cerebral cortex is supplied by branches of all three cerebral arteries. All the three surfaces receive branches from all three arteries.

Middle cerebral is main artery on superolateral surface (Fig. 31.16).

Anterior cerebral artery is chief artery on medial surface (Fig. 31.17).

Table 31.1: Important arteries of brain						
Artery	Origin	Course	Cortical branches	Central branches		
Middle cerebral (Fig. 31.10)	Largest and direct branch of ICA	In the lateral sulcus and on the insula	<ol> <li>Orbital</li> <li>Frontal</li> <li>Parietal</li> <li>Temporal</li> </ol>	AL* central branches, arranged as medial and lateral striate artery in two groups (Fig. 31.13)		
Anterior cerebral (Fig. 31.9)	Smaller terminal branch of ICA	Coextensive with corpus callosum. Two arteries are connected by the anterior communicating artery	<ol> <li>Orbital</li> <li>Frontal</li> <li>Parietal, including paracentral artery</li> </ol>	AM* central branches, including a Heubner's recurrent artery in one group		
Posterior cerebral (Fig. 31.5)	Terminal branch of basilar artery	Winds round cerebral peduncle to reach the tentorial surface of cerebrum	<ol> <li>Temporal</li> <li>Occipital</li> <li>Parieto-occipital</li> </ol>	<ol> <li>PM* central branches in one group</li> <li>PL* central branches in two groups</li> </ol>		
Posterior inferior cerebellar	Largest branch of vertebral artery	Tortuous course in relation of olive, lower border of pons and vallecula of cerebellum	It supplies: 1. Posterolateral part of med 2. Lower part of pons 3. Inferior surface of cerebell	ulla		

<sup>\*</sup> AL = anterolateral; AM = anteromedial; PM = posteromedial; PL = posterolateral





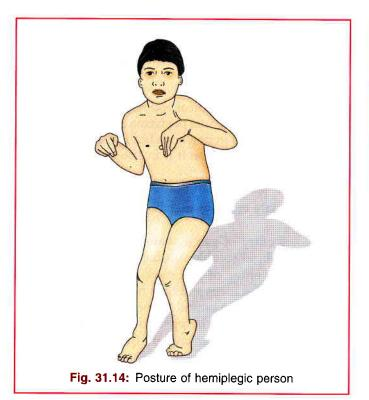

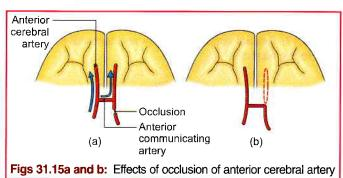

Posterior cerebral is principal artery on inferior surface (Fig. 31.18).

#### Cerebellum

The little brain is supplied by:

- 1 Superior cerebellar (Fig. 31.19)
- 2 Anterior inferior cerebellar
- 3 Posterior inferior cerebellar arteries.

#### **BLOOD-BRAIN BARRIER**

The constituents of CSF are not exactly same as those of extracellular fluid (ECF) elsewhere in the body. Many



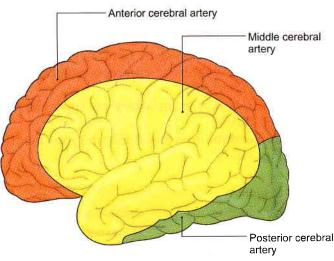

Fig. 31.16: Arterial supply of superolateral surface of cerebral hemisphere

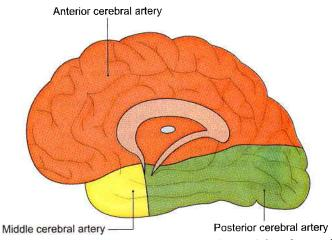

Fig. 31.17: Arterial supply of medial and tentorial surfaces of cerebral hemisphere

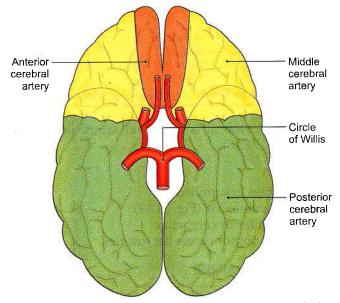

Fig. 31.18: Arterial supply of inferior surface of cerebral hemisphere

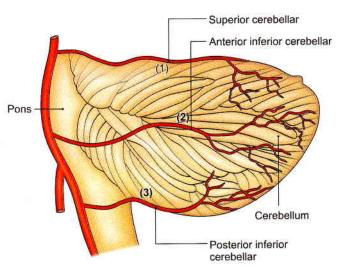

Fig. 31.19: Arterial supply of opened up cerebellum

large molecular substances hardly pass from blood to CSF or interstitial fluids of brain even though these can pass to ECF of the body thereby reflecting the existence of BBB.

The existence of a 'blood-brain barrier' (BBB or haematoencephalic barrier) is due to the fact that the endothelial cells of brain capillaries are held to each other by tight junctions. The BBB is formed by structures between the blood and nerve cells of brain. The blood in the lumen of the capillary is separated from the neurons by:

- a. Capillary endothelium.
- b. Basement membrane of endothelium.
- c. Intimately applied to the capillaries there are numerous processes of astrocytes and it has been estimated that these processes cover about 80% of the capillary surface.

Some areas of brain are devoid of blood-brain barrier. These include pineal body, hypophysis cerebri, choroid plexuses and area postrema in fourth ventricle of brain. BBB exists in newborn but is more permeable to certain substances than it is in adult.

#### **Functions of Blood-Brain Barrier**

- **1** To modulate entry of metabolic substrates notably glucose.
- 2 It allows entry of gases, water, electrolytes, amino acids and lipid soluble substances.
- 3 It restricts entry of macromolecules that is lipid insoluble substances and thus blocks entry of toxins as either these are bound to the plasma albumin or their solubilities are inappropriate.
- 4 It blocks entry of transmitters from blood, notably of epinephrine.
- The drugs like penicillin, noradrenaline and thiopentone cannot cross it.



- 6 Some drugs like atropine, chloramphenicol, tetracycline and sulfas cross the barrier easily.
- 7 Its other important function is to pump ions—notably potassium into and out of the blood.
- **8** Entry of hormones is restricted to certain places only, so that normal biological rhythm of the body is maintained.

### PERIVASCULAR SPACES

The perivascular spaces (Virchow-Robin) are extensions of subarachnoid space around vessels penetrating the brain surface. The spaces taper progressively. Although these are inward extensions in anatomical sense. The subarachnoid and perivascular spaces are separated a thin layer of pia mater. The flow of extracellular fluid is outward into the subarachnoid space.

The perivascular spaces are involved in autoregulation of brain arterioles which regulates the blood supply to tissues.

The chief internal source of autoregulation is the adjustment of arterial muscle tone in response to intraluminal pressure changes. Cerebral blood flow remains at 60–70 ml/100 g/min during systemic blood pressure; changes ranging from 80–180 mm Hg. This is achieved by a direct myogenic response to distension produced by rising intraluminal pressure.

The H<sup>+</sup> ion concentration in the perivascular space is the chief external source of autoregulation of cerebral blood vessels. A rising H<sup>+</sup> (usually following hypercapnia—excess plasma CO<sub>2</sub>) travels along perivascular space from the capillary bed and it inhibits vascular muscle, perhaps by reducing ionized calcium level. On the other hand, hypocapnia causes vasoconstriction.

### VEINS OF THE CEREBRUM

### **CHARACTERISTICS OF THE VEINS**

- 1 The walls are devoid of muscle.
- 2 The veins have no valves.
- 3 To maintain patency, some of them open into the cranial venous sinuses against the direction of blood flow in the sinus, e.g. the superior cerebral veins draining into the superior sagittal sinus.

### **GROUPS OF VEINS**

### **External Cerebral Veins**

- 1 Superior cerebral veins: These are 6 to 12 in number. They drain the superolateral surface of the hemisphere. They terminate in the superior sagittal sinus (Fig. 31.20).
- 2 Superficial middle cerebral vein: This drains the area round the posterior ramus of the lateral sulcus. It terminates in the cavernous sinus, or at times into the sphenoparietal sinus. Through the superior and inferior anastomotic veins, it communicates with the superior sagittal and transverse sinuses. It also communicates with the deep middle cerebral vein.
- 3 *Deep middle cerebral vein:* This drains the surface of the insula and terminates in the basal vein.
- 4 Inferior cerebral veins: These are several in number. They are divided into orbital and tentorial veins. The orbital veins terminate in the superior cerebral veins or in the superior sagittal sinus. The tentorial veins terminate in the cavernous or any other surrounding sinus.
- 5 Anterior cerebral veins: These are small veins which drain the corpus callosum and the anterior part of

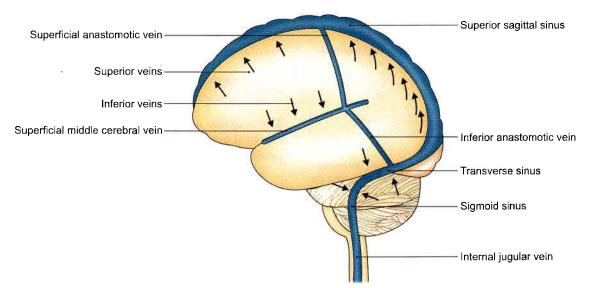

Fig. 31.20: Veins on the superolateral surface of cerebral hemisphere



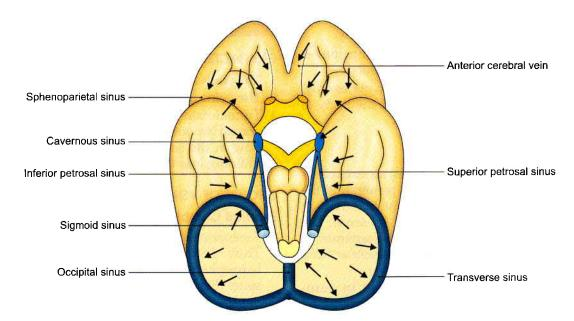

Fig. 31.21: Veins on the inferior surface of cerebral hemisphere

the medial surface of the hemisphere. They terminate in the basal vein (Fig. 31.21).

### Internal Cerebral Veins

There is one vein on each side. It is formed by the union of the thalamostriate and choroidal veins at the apex of the tela choroidea of the third ventricle. The right and left veins run posteriorly parallel to each other in the tela choroidea, and unite together to form the great cerebral vein below the splenium of the corpus callosum (Fig. 31.22).

### **Terminal Veins**

1 Great cerebral vein: This is a single median vein. It is formed by union of the two internal cerebral veins.

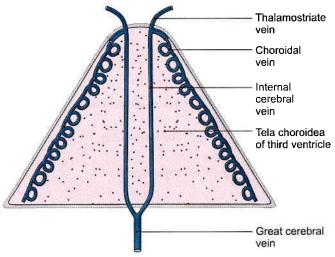

Fig. 31.22: Internal cerebral veins

- It terminates in the straight sinus. Its tributaries include the basal veins, and veins from the pineal body, the colliculi, the cerebellum and the adjoining part of the occipital lobes of the cerebrum.
- 2 Basal vein: There is one vein on each side. It is formed at the anterior perforated substance by the union of the deep middle cerebral vein, the anterior cerebral veins, and the striate veins. It runs posteriorly, winds round the cerebral peduncle, and terminates by joining the great cerebral vein. Its tributaries include (apart from the veins forming it) small veins from the cerebral peduncle, interpeduncular structures, the tectum of the midbrain, and the parahippocampal gyrus.

Ultimately, all veins drain into the various cranial venous sinuses which, in turn, drain into the internal jugular vein.

### BLOOD SUPPLY OF THE BRAIN STEM

The *midbrain* is supplied by branches from the posterior cerebral arteries, including their central branches, both posteromedial and posterolateral.

The *pons* is supplied by the pontine branches of basilar artery.

The *medulla* is supplied by:

- a. The medullary branches of the vertebral artery.
- b. Branches from the posterior inferior cerebellar artery.

The veins of the brain stem drain into neighbouring venous sinuses.



### **CLINICAL ANATOMY**

 Anastomotic and end arteries: In the circle of Willis, the blood in the three communicating arteries is normally static. Following occlusion of one of the three large arteries contributing to the circle, the other two compensate more or less completely, via communicating arteries. With occlusion of one internal carotid, the other internal carotid may perfuse both anterior cerebral arteries. With occlusion of basilar, each posterior cerebral artery may be perfused by the internal carotid of its own side.

Further anastomosis occur between cortical branches of cerebral arteries, prior to perforation of the branches into brain substance. Once the cortical and central branches perforate, they become end arteries hardly communicating at capillary level.

- Cerebral vascular disease is quite common in old age and manifest in different ways.
  - a. Haemorrhage—cortical or subcortical
  - b. Thrombosis
  - c. Embolism.
- Hypertensive encephalopathy is a manifestation of sustained elevation of diastolic blood pressure in the form of multiple diffuse small lesions distributed all over, result in a variegated picture of the circle of Willis (berry's aneurysm).
- The arteries of the brain are supplied with sympathetic nerves which run on to them from carotid and vertebral plexuses. They are extremely sensitive to injury and readily react by passing into prolonged spasms. This by itself may be sufficient to cause damage to brain tissue since even the least sensitive neurons cannot withstand absolute loss of blood supply for a period more than 3–7 minutes.

### **Mnemonics**

### Cell is Clearly Circulating

C - Cortical branches

C – Central branches

C - Choroidal branches

### FACTS TO REMEMBER

 Posterior inferior cerebellar artery is the largest branch of vertebral artery. It supplies posterolateral part of medulla oblongata, lower part of pons, inferior surface of cerebellum including choroidal branches to 4th ventricle.

- Posterior cerebral arteries are the terminal branches of the basilar artery. It chiefly supplies the visual cortex.
- Middle cerebral artery is the larger terminal branch of internal carotid and supplies most of the superolateral surface of the cerebral cortex.
- Anterior cerebral is the smaller terminal branch of the internal carotid artery. It runs along the corpus callosum supplying maximum area on the medial surface of the cerebral hemisphere.
- Two lobes of the cerebellum are supplied by 3 pairs of cerebellar arteries. These are superior cerebellar, anterior inferior cerebellar and posterior inferior cerebellar arteries.
- Anterior two-thirds of spinal cord is supplied by larger anterior spinal artery. Only posterior onethird of the cord is supplied by posterior spinal arteries.

### **CLINICOANATOMICAL PROBLEMS**

### Case 1

A 40-year-old obese man complains of nausea, vomiting, hoarseness of voice for 15 days, difficulty in walking on the right side, with inability to feel pain, hot and cold sensations from the limbs and trunk

- Where is the lesion?
- Which nuclei and fibres are involved?

Ans: The symptoms in the present case are due to thrombosis of the largest branch of fourth part of vertebral artery, the posterior inferior cerebellar artery. The various nuclei involved are vestibular nuclei, inferior cerebellar peduncle, nucleus ambiguus and lateral spinothalamic tract of the opposite side.

#### Case 2

A hypertensive patient aged 60 years was taking the treatment very erratically. One night he felt severe headache and soon paralysis of both his right sided limbs.

- Where is the lesion?
- Explain the genesis of his symptoms.

Ans: The hypertension should have been treated properly. Since the treatment was not done along the right lines, he suffered from haemorrhage of the left lateral striate arteries which supply the internal capsule. This leads to paralysis of his right half of the body. This is an upper motor neuron type of paralysis with exaggerated reflexes, increased tone of the muscles, etc. It is quite a serious condition and is called "cerebral stroke".



### MULTIPLE CHOICE QUESTIONS

- **1.** Labyrinthine artery is a branch of:
  - a. Basilar
- b. Vertebral
- c. Internal carotid
- d. Posterior inferior cerebellar
- 2. Vein of Galen or great cerebral vein is formed by union of:
  - a. Right and left internal cerebral veins
  - b. Occipital and transverse sinuses
  - c. Inferior sagittal and straight sinuses
  - d. Occipital and petrosal sinuses
- 3. Which of the following arteries supply visual fibres?
  - a. Anterior and middle cerebral
  - b. Middle cerebral
  - c. Middle and posterior cerebral
  - d. Posterior cerebral
- **4.** Anterior spinal artery is a branch of:
  - a. Vertebral
  - b. Internal carotid

- c. Basilar
- d. Labyrinthine
- 5. Which is the largest direct branch of internal carotid artery?
  - a. Middle cerebral
  - b. Anterior cerebral
  - c. Posterior cerebral
  - d. Posterior inferior cerebellar
- 6. What is not true about BBB (blood-brain barrier)?
  - a. Many larger molecular substances hardly pass from blood to CSF
  - b. Formed by structure between blood and nerve cells of brain
  - c. The constitution of CSF is exactly same as those of extracellular fluid elsewhere in body
  - d. Pineal body, hypophysis cerebri, choroid plexus, area postrema, IV ventricle are devoid of BBB.

# ANSWERS 1. a 2. a 3. c 4. a 5. a 6. c

# Investigations of a Neurological Case, Surface and Radiological Anatomy and Evolution of Head



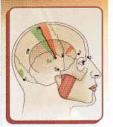

Let us respect grey hairs, especially our own

### INTRODUCTION

A neurological case needs to have a detailed clinical history, family history, and clinical examination besides the investigations.

### INVESTIGATIONS REQUIRED IN A NEUROLOGICAL CASE

Study of brain is of importance in localising the lesion. Besides detailed history and clinical examination, the following investigations may have to be done according to the need of each case.

- 1 X-ray skull: Anteroposterior and lateral views (Fig. 32.1).
- 2 *Lumbar puncture:* It is done between third and fourth lumbar spines. This is clinically useful for diagnostic and prognostic purposes. It is also used for giving spinal anaesthesia.

- **3** Computerised tomography or CT scan: In this procedure, X-ray beam traces an arc at multiple angles around a section of the body. The resulting transverse section is reproduced by the computer on its monitor screen (Fig. 32.2).
- 4 Magnetic resonance imaging (MRI): The body is exposed to high energy magnetic field, which permits protons in tissues to arrange themselves in relation to the field. Then a pulse of radiowaves 'reads' these ion patterns and a colour-coded image is reproduced on the computer screen (Fig. 32.3).
- 5 Sonography: High frequency sound waves produced by wand (held in hand) get reflected off body tissues and are detected by the same instrument. The image, the sonogram, is reproduced on the computer screen. It is used to diagnose hydrocephaly or anencephaly during intrauterine life.

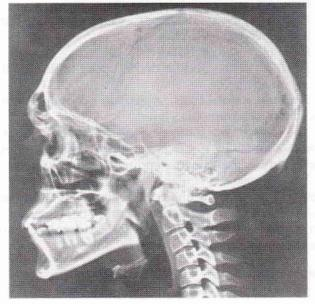

Fig. 32.1: Lateral view of skull and cervical vertebrae



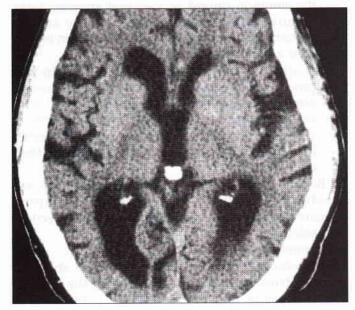

Fig. 32.2: Computerised tomography (CT) scan



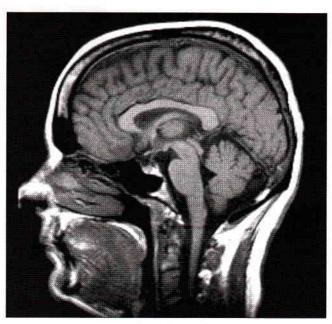

Fig. 32.3: Magnetic resonance imaging (MRI)

6 Positron emission tomography (PET): Substance emitting positrons are injected into the body which are taken up by tissues. Collision of positrons with electrons of body tissues produces gamma rays, detected by gamma cameras, put around the patient. Thus, PET scan is seen on computer screen. Activity of different areas of brain is visualised.

### 7 Angiography:

- a. MR angiography: This technique employs modification so that blood vessels can be visualised without injecting the dye. The conventional angiography is still preferred.
- b. Angiography: The contrast medium is injected into the common carotid or vertebral arteries. X-ray pictures taken immediately show the arterial pattern. The capillary and venous pattern is seen after a little time (Fig. 32.4).
- c. Digital subtraction angiography (DSA): In this procedure, low concentrations of contrast media are used. Bones and muscles are removed with the help of the computer. Ideal method is arterial DSA wherein diluted contrast medium is injected into the artery to see its course, branches and their diseases.

Because of these modern and safe procedures, the older techniques—pneumoencephalography, ventriculography and myelography have become obsolete.

### **8** *Electrophysiological methods*:

a. *Electromyography (EMG):* This is the study of electrical activity accompanying the muscle contraction. It is also used to study the action of various muscles.

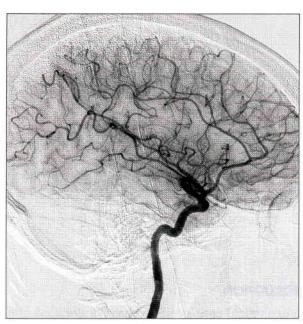

Fig. 32.4: Angiography

- b. *Electroencephalography (EEG):* The pattern of electrical activity of brain is analysed by putting electrodes in the scalp at different points and recording it in the machine.
- c. Nerve conduction studies done to estimate the rate of conduction through the nerve fibres.

These procedures may be used according to the requirement of the patient.

### SURFACE ANATOMY

### **Borders of Cerebral Hemisphere**

Mark the following points (Fig. 32.5).

- Point (1) just superolateral to the inion
- Point (2) just superolateral to the nasion
- Point (3) at the zygomatic process of the frontal bone just above the eyebrow
- Point (4) at the pterion
- Point (5) at the middle of the upper border of the zygomatic arch

The *superomedial border* is marked by joining points 1 and 2 by a paramedian line.

The *superciliary border* is marked by first joining points 2 and 3 by a line arching upwards just above the eyebrow, and then extending this line to point 4.

The *inferolateral border* is marked by first joining points 4 and 5 by a line convex forwards (temporal pole), and by then joining points 5 and 1 by a line convex upwards, passing just above the external acoustic meatus.

### **Central Sulcus**

• Point (6) is taken 1.2 cm behind the midpoint of a line joining the nasion with the inion



  Point (7) 5 cm above the preauricular point. The sulcus is marked by joining these points by a sinuously curved line running downwards and forwards making an angle of 70 degrees with the median plane

### **Lateral Sulcus**

The following points are used to mark the lateral sulcus and its posterior ramus

- Point (4) at the pterion
- Point (8) is taken 2 cm below the parietal eminence. Point 4 (pterion) is also called the *Sylvian point*. It is the stem of the lateral sulcus.

The posterior ramus of the lateral sulcus is about 7 cm long and can be marked by joining points (4) and (8).

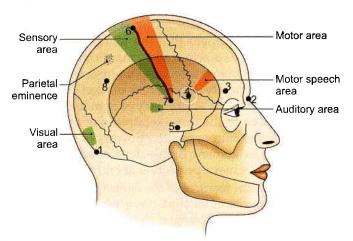

Fig. 32.5: Surface marking of borders of cerebral hemisphere and of lateral sulcus

### Superior Temporal Sulcus

This is marked by a line parallel and l cm below the posterior ramus of the lateral sulcus.

### **Functional Areas of Cerebral Cortex**

- 1 The *motor area* is marked by a strip about 1 cm broad in front of the central sulcus.
- 2 The *sensory area* is marked by a strip about 1 cm broad, behind the central sulcus.
- 3 The *auditory area* is marked between the superior temporal sulcus and the posterior ramus of the lateral sulcus, immediately below the lower end of the central sulcus.
- 4 *The visual area* (the part extending on to the superolateral surface) is marked immediately in front of the occipital pole.
- 5 Motor speech area is marked by an area above and anterior to pterion. It is mostly present in the left hemisphere.

### Cerebellum

It is marked behind the auricle, immediately below the marking for the transverse sinus lying between inion and base of mastoid process.

### RADIOLOGICAL ANATOMY OF THE BRAIN

### **Cerebral Angiography**

Cerebral angiography is a radiological technique by which cerebral vessels can be visualized. The arterial system is visualized by carotid angiography, and the vertebral system by vertebral angiography.

Dye: About 10 to 12 ml of 30% pyelocil or diodone.

Technique: For carotid angiography, the common carotid artery is located at the carotid tubercle and the dye is injected percutaneously. A series of skiagrams are taken rapidly at intervals of 1 second. Within 2 seconds after the commencement of injection, the dye reaches the cerebral arteries, and after 2 seconds it is in the veins. After another two seconds or so the dye passes into the intracranial venous sinuses. The skiagrams taken at different intervals provide arteriograms, venograms (or phlebograms) and sinograms.

Similarly for vertebral angiography, the dye is injected into the vertebral artery and skiagrams are taken as described above.

*Indications:* Cerebral angiography is helpful in diagnosis of intracranial tumours, haematomas, aneurysms and angiomas.

### **EVOLUTION OF THE HEAD**

The head forms the *fore-end* of the body where all the special sense organs (eyes, ears, nose and tongue) are concentrated in and around the face. It is at this end of the body that the central nervous system shows its greatest development leading to the formation of the brain. The various sense organs keep the individual informed about the surroundings so that he can better adjust and sustain himself. The continuous inflow of information collected by the sense organs is processed and stored in the form of memory which forms the basis of all knowledge and experience.

Photosensitivity is one of the fundamental properties of protoplasm. This has resulted in evolution of the eyes which serve to determine the direction of movement with reference to light even in prevertebrate forms of life. In most mammals, however, vision appears to be dominated (in importance) by the sense of smell. In primates, including man, there is a progressive reduction in the importance of the sense of smell, with a concomitant increase in the importance of vision associated with the ability to perform skilled acts of a wide variety.





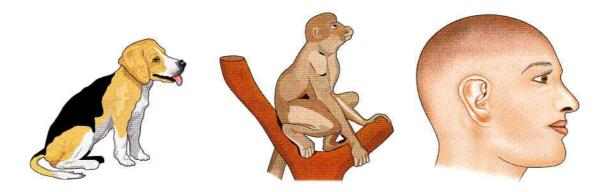

Fig. 32.6: Size of the jaws relative to the size of the head during evolution

The evolution of the sense of *hearing* took place only when water dwelling species evolved into those with a terrestrial mode of life. This becomes obvious when we remember that the production and transmission of sound requires air. The sense of hearing greatly helped the animal in detecting hostile sounds made by enemies. In man, hearing assumed increasing importance in receiving sounds of articulate speech. Homologous with the ear there are lateral-line organs found in water dwelling vertebrates like fishes and amphibia. These organs are sensitive to vibration produced by water currents and help their owners in judging the depth and direction of movement of water, and also in detecting the presence of other animals in the neighbourhood.

The sense of smell (olfactory sense) is one of the oldest sensibilities which made its appearance first in aquatic vertebrates, and was the first to receive cortical representation. Most of the primitive mammals are guided primarily and predominantly by their sense of smell; the other senses of touch, hearing and vision being merely accessory to the dominating influence of smell. Man has freely exploited this uncanny endowment of a sharp sense of smell in domesticated animals, especially in dogs.

The sense of smell played a significant role in the animals search for food; and for sex. With the adoption of an arboreal (tree dwelling) mode of life by primates (monkeys and apes), the sense of smell became less important. This mode of life favoured a higher development of visual, tactile, acoustic, kinaesthetic, and motor functions in association with increasing intelligence. The reduced importance of the sense of smell has been associated with the loss of a projecting snout (the region of the mouth and nose) that is so typical of lower mammals. However, it is believed that the tactile function of the snout is more important than its olfactory function.

The most important factor in the disappearance of the snout in primates and man appears to be the adoption

of an erect posture in which the forelimbs are no longer required to support body weight, and are therefore free to perform various functions. (This is often referred to, by anthropologists as *emancipation of the forelimbs*.)

Thus it would appear that the whole spectrum of human sensibilities is acquired by man from his animal ancestors. In fact man is inferior to many animals (dogs, cattle, etc.) in his acuity of the senses of smell, vision and hearing. However, the supremacy of man in the animal kingdom is due to the large relative size of his brain which has given him unlimited powers of thought, of reason and of judgement, highly developed speech and hands that can achieve perfection at craftsmanship.

The anatomical features of the *human face* are a result of a series of changes that have occurred during evolution. The many changes observed are a result of two main factors. These are the progressive reduction in the size of the jaws; and a concomitant increase in the size of the cranial cavity in association with the increasing size of the brain. The alterations in the face and head are by-products of a change in posture from pronograde (four-footed), through orthograde to a plantigrade (two-footed) one. A pronograde animal (dog, cow) has large jaws and a small head. An orthograde animal (ape or monkey) has smaller jaws and a larger head than in pronograde animals. Plantigrade man has the smallest jaws and the largest head. Thus the size of the jaws is inversely proportional to that of the head (Fig. 32.6).

Reduction in jaw size is attributable to the liberty of movements of the upper limbs, and also to changed habit of eating cooked food, both of which have greatly relieved the jaws of their diverse functions (tactile feeling, holding, sorting, breaking, biting, tearing, chewing, piercing, fighting, etc.) seen in lower animals. The muscles acting on the jaws have obviously become smaller and weaker.

The same is also true of muscles on the back of the neck. In pronograde animals, these muscles support the weight of the head. In order to permit freedom of



mobility to the tongue for articular speech in man, the alveolar arches are broadened and the chin is pushed forwards, making the mouth cavity more roomy. With recession of the jaws, the oral aperture is reduced in size, and the lips are supported by a much better developed orbicularis oris.

The distinctive external nose, with exuberant growth of cartilages forming the prominent dorsum, tip and alae is a characteristic human feature, although it appears to serve no special function. The eyes are directed forwards and not laterally as in lower mammals. This change in direction of the eyes enables stereoscopic vision. The palpebral fissures are larger in

man than in any other primate, and the bony orbits are decidedly smaller than in the great apes. Further, the interorbital distance is greater in man than in apes in whom the nasal root is greatly constricted.

The supraorbital margins of man are markedly reduced remnants of the highly developed brow ridges of other primates. The diminution in man is partly due to the receding jaws which relieve the ridges of their function as buttresses, and partly to the development of a prominent forehead because of increase in the size of the cranial cavity. The forehead protects the eyes from above, a similar function being performed by the brow ridges in apes.



# Appendix 2

Real leaders are ordinary people with extraordinary determination

Pain of the mind is worse than pain of the body

### SUMMARY OF THE VENTRICLES OF THE BRAIN

### LATERAL VENTRICLE

The lateral ventricle comprises a central body and three horns—anterior, posterior and inferior. Their walls are enumerated.

### **Body or Central Part**

Roof: Trunk of corpus callosum.

*Floor:* Superior surface of thalamus, thalamostriate vein, stria terminalis, body of caudate nucleus.

Medial: Septum pellucidum, body of fornix (see Fig. 29.5).

### **Anterior Horn**

Roof: Anterior part of trunk of corpus callosum.

Anterior: Genu and rostrum of corpus callosum.

*Floor:* Head of caudate nucleus (see Fig. 29.7).

Medial wall: Septum pellucidum and column of fornix.

### **Posterior Horn**

Roof and lateral wall: Tapetum of corpus callosum.

Medial wall: Bulb of posterior horn above and calcar avis below (see Fig. 29.8).

### Inferior Horn

Roof and lateral wall: Tapetum, tail of caudate nucleus, stria terminalis, amygdaloid nucleus.

Floor: Pes hippocampus, hippocampus, alveus, fimbria, dentate gyrus, collateral eminence (see Fig. 29.9).

#### THIRD VENTRICLE

The third ventricle lies between the two thalami. The components of its boundaries and recesses are enumerated:

Anterior wall: Lamina terminalis, anterior commissure, anterior column of fornix (see Fig. 29.1).

Posterior wall: Pineal body, cerebral aqueduct.

*Floor:* Optic chiasma, tubercinerium, infundibulum, mammillary body, posterior perforated substance, tegmentum of midbrain.

Roof: Ependyma, tela choroidea.

Lateral wall: Medial surface of thalamus, medial aspect of hypothalamus, epithalamus, interventricular foramen.

*Recesses:* Infundibular recess, optic recess, pineal recess, suprapineal recess (*see* Fig. 29.1).

#### FOURTH VENTRICLE

The cavity of fourth ventricle is situated dorsal to pons and upper part of medulla oblongata and ventral to the cerebellum. Its boundaries, recesses, apertures and continuations are mentioned here:

Lateral boundaries: Gracile tubercle, cuneate tubercle inferior cerebellar peduncles, superior cerebellar peduncles (see Fig. 27.1).

### Floor

*Upper part:* Facial colliculus on the dorsal surface of pons (see Fig. 27.2).

Intermediate part: Vestibular nuclei, medullary striae.

Lower part: Upper part of medulla oblongata containing hypoglossal and vagal triangles.

Roof: Superior medullary velum, thin sheet of pia mater and ependyma with median aperture, inferior medullary velum (see Fig. 27.2).

Recesses in roof: One median dorsal, two lateral dorsal and two lateral.

Apertures: One median — foramen of Magendie, two lateral — foramina of Lushka (left and right).



Section 2 Brain



Continuity: Above with cerebral aqueduct Below with central canal of spinal cord. Table A2.1 shows arteries of brain.

### NUCLEAR COMPONENTS OF CRANIAL NERVES

### CN I: OLFACTORY

Part of forebrain

### CN II: OPTIC

Part of forebrain

### CN III: OCULOMOTOR

- 1 General somatic efferent column for 5 extraocular muscles at level of superior colliculus.
- **2** General visceral efferent column for 2 sets of intraocular muscles (*see* Flow chart A1.4).
- **3** General somatic afferent-mesencephalic nucleus of CN V. It receives proprioceptive impulses from extraocular muscles (*see* Fig. 24.4).

### CN IV: TROCHLEAR

- 1 General somatic efferent column for supply of only superior oblique muscle at level of inferior colliculus.
- **2** General somatic afferent-mesencephalic nucleus of CN V. It receives proprioceptive impulses from the superior oblique muscle.

### **CN V: TRIGEMINAL**

- 1 Special visceral efferent column for 4 muscles of mastication and 4 other muscles at upper level of pons.
- **2** General somatic afferent column:
  - a. Spinal nucleus of CN V for pain and temperature from face.
  - b. Superior sensory nucleus of CN V for touch and pressure from face.
  - c. Mesencephalic nucleus of CN V for proprioceptive impulses from extraocular muscles, muscles of tongue and mastication.

### CN VI: ABDUCENT

- 1 General somatic efferent column for lateral rectus at lower level of pons.
- 2 General somatic afferent-mesencephalic nucleus of CN V. It receives proprioceptive impulses from the lateral rectus muscle.

### CN VII: FACIAL

- 1 Special visceral efferent column for muscles of facial expression at lower level of pons.
- 2 General visceral efferent for lacrimal, nasal, palatal and submandibular, sublingual glands (see Flow charts A1.1 and A1.2).
- 3 Special visceral afferent and general visceral afferent (nucleus of tractus solitarius) for carrying taste from

- most of anterior two-thirds of tongue and afferents from glands supplied by it.
- 4 General somatic afferent from part of skin of auricle.

### CN VIII: VESTIBULOCOCHLEAR

Special somatic afferent column:

Two parts: Vestibular nuclei: Medial, superior, spinal, lateral.

Cochlear nuclei: Dorsal and ventral. All at pontomedullary junction.

### CN IX: GLOSSOPHARYNGEAL

- 1 Special visceral efferent for one muscle of pharynx—the stylopharyngeus in medulla oblongata.
- **2** General visceral efferent for parotid gland (*see* Flow chart A1.3).
- 3 Special and general visceral afferent (nucleus of tractus solitarius) for sensations of taste from posterior one-third tongue and circumvallate papillae, Also carries general sensations from posterior one-third tongue, tonsil carotid body and carotid sinus.
- **4** General somatic afferent for proprioceptive fibres from the muscle.

### CN X + CN XI: VAGUS AND CRANIAL PART OF CN XI

- 1 Special visceral efferent for muscles of larynx, pharynx, soft palate in medulla oblongata.
- 2 Special and general visceral afferents carry (nucleus of tractus solitarius) taste from posteriormost part of tongue, epiglottis and afferents from foregut and midgut derivatives.
- 3 General visceral efferent for glands of respiratory system and gastrointestinal tract till right two-thirds of transverse colon.
- **4** General somatic afferent from skin of external auditory meatus.

### CN XI: SPINAL PART OF ACCESSORY NERVE

- 1 Special visceral efferent column in C1–C4 ventral horn cells of spinal cord for sternocleidomastoid and trapezius.
- **2** General somatic afferent—dorsal horns of C2–C4 segments of spinal cord. These receive proprioceptive impulses from the above two muscles.

### CN XII: HYPOGLOSSAL

- 1 General somatic efferent column for all 4 intrinsic muscles of tongue and three extrinsic muscles: Styloglossus, genioglossus and hyoglossus in medulla oblongata.
- **2** General somatic afferent-mesencephalic nucleus of CN V. It receives proprioceptive impulses from the muscles of tongue.



### Table A2.1: Arteries of brain

### 1. Vertebral artery a branch of 1st part of subclavian artery is divided into four parts

- a. First part: Lies deep in the neck in the vertebral triangle; gives no branches.
- b. **Second part:** Passes in the foramen transversaria of C6–C1 vertebrae; gives spinal branches for supply of meninges and spinal cord (see Fig. 31.3).
- c. Third part: Lies in the suboccipital triangle, on the posterior arch of atlas vertebra and gives branches to muscles of suboccipital triangle.
- d. **Fourth part:** Enters the cranial cavity through foramen magnum. Joins with the same artery of opposite side to form basilar artery at the lower border of pons. The fourth part gives:
  - i. Meningeal branches
  - ii. Posterior spinal artery
  - iii. Anterior spinal artery
  - iv. Posterior inferior cerebellar artery
  - v. Medullary branches.

### 2. Right and left vertebral arteries unite at the lower border of the pons to form a median basilar artery, which gives following branches:

- a. Anterior inferior cerebellar (see Fig. 31.4)
- b. Pontine branches
- c. Labyrinthine branches
- d. Superior cerebellar
- e. Posterior cerebral

### 3. Internal Carotid Artery

- a. Cervical part gives no branches.
- b. Petrous part gives (i) caroticotympanic for the middle ear, and (ii) pterygoid branch.
- c. Cavernous part gives branches to (i) trigeminal ganglion, and (ii) superior and inferior hypophyseal branches.
- d. Cerebral part gives following branches:
  - i. Ophthalmic artery which supplies outer layers of eyeball and through central artery of retina (end artery), the retina.
  - ii. Anterior cerebral (see Fig. 31.13)
  - iii. Middle cerebral
  - iv. Posterior communicating
  - v. Anterior choroidal

#### 4. Circle of Willis

Circle of Willis is formed by union of posterior cerebral of vertebral artery and posterior communicating branch of internal carotid arteries on each side (see Fig. 31.13).

It gives:

- a. Central branches: These are long thin, numerus end arteries with supply deeper structures like internal capsule and basal ganglia.
- b. Choroidal branches of internal carotid and posterior cerebral supply choroid plexuses of the ventricles.
- c. Cortical branches: These are:
  - i. Anterior cerebral: Chief artery on the medial surface of cerebral bemisphere till parieto-occipital sulcus. It also supplies 1 cm wide area on the superolateral surface, along the superomedial border. The area includes motor and sensory areas of lower limb and perineum.
  - ii. Middle cerebral: Main artery of the superolateral surface supplying major parts of motor and sensory areas. It also supplies motor speech area, auditory and vestibular areas.
  - iii. Posterior cerebral: Chief artery of the tentorial surface and occipital lobe. This is the artery of visual cortex.



## EFFERENT PATHWAYS OF CRANIAL PART OF PARASYMPATHETIC NERVOUS SYSTEM

Preganglionic parasympathetic fibres are present in 4 cranial nerves, e.g. cranial nerves III, VII, IX, X and along spinal nerves S2, S3, S4. Four ganglia namely ciliary, pterygopalatine, submandibular and otic are concerned with efferent parasympathetic fibres. Their connections are shown in Flow charts A1.1 to A1.4 (see Section 1).

### **CLINICAL TERMS**

**Brown-Séquard's syndrome:** The signs and symptoms are due to injury to one-half of the spinal cord. Following are at the level of injury:

- a. Ipsilateral upper motor neuron paralysis.
- b. Ipsilateral loss of conscious proprioception.
- c. Contralateral loss of pain and temperature. Following are due to injury to various tracts below the level of injury:
  - a. Ipsilateral lower motor neuron paralysis.
  - b. Ipsilateral loss of sensation over the cranial dermatome.

These (a), (b) are due to injury to nerve root at the level of injury (*see* Fig. 23.19).

Cauda equina syndrome: It occurs due to compression of cauda equina in the vertebral canal. L2–S5 nerve roots are affected. Its features are:

- a. Loss of knee and ankle jerks.
- b. Sensory loss in nerve root distribution.
- c. Asymmetric areflexic lower motor neuron type of paralysis.
- d. Later involvement of bowel and bladder.

**Syringomyelia:** There are cavities around the central canal. There is bilateral loss of spinothalamic fibres. Lateral spinothalamic tracts cross at once while anterior spinothalamic first ascend and then cross. There is loss of pain and temperature at one level and loss of touch and pressure at another level. So it is called "dissociated sensory loss" (see Fig. 23.20).

Conus medullaris syndrome: It is produced due to pressure on conus medullaris of spinal cord from where S2, S3 and S4 nerves arise. The symptoms and signs are:

- a. Saddle-shaped anaesthesia on the bottom.
- b. Loss of anal sphincteric reflex.
- c. Urinary bladder and bowel get affected early.

There is no motor weakness and patient has normal knee and ankle reflexes.

**Medial medullary syndrome:** This syndrome occurs due to thrombosis of anterior spinal artery. There is paralysis of muscles of tongue on same side, associated with hemiplegia and loss of position sense in limbs on the opposite side.

**Tabes dorsalis:** Tabes dorsalis affects the posterior white column of spinal cord. It leads to bilateral loss of proprioceptive sensations and tactile discrimination below the side of lesion. The finger nose test is past pointing with eyes closed (*see* Fig. 23.7).

Lateral medullary syndrome or Wallenberg's syndrome: The lateral medullary syndrome leads to symptoms as:

- a. On the side of lesion: Vertigo, vomiting, nystagmus (vestibular nuclei affected), ataxia of limbs (inferior cerebellar peduncle). Horner's syndrome (sympathetic fibres), dysphagia, hoarseness (nucleus ambiguus).
- b. On the opposite side of lesion: Loss of pain and temperature from limbs and trunk.

Cerebellopontine angle syndrome: The anatomical structures located in cerebellopontine angle are choroid plexus of 4th ventricle, 7th and 8th nerves. A tumour here gives symptoms: Facial nerve paralysis and 8th nerve paralysis leading to deafness and vertigo. Flocculus of cerebellum involved leads to ataxia on the affected side.

**Millard-Gubler's syndrome:** Millard-Gubler's syndrome occurs due to lesion in the lower pons affecting pyramidal tract and fibres of 6th and 7th cranial nerves. The symptoms are:

- a. Ipsilateral medial squint.
- b. Ipsilateral paralysis of muscles of facial expression.
- c. Contralateral hemiplegia.

**Benedikt's syndrome:** Benedikt's syndrome results due to lesion of tegmentum of midbrain involving superior brachium, fibres of 3rd nerve, red nucleus and medial lemniscus (*see* Fig. 25.14).

**Weber's syndrome:** Weber's syndrome involves corticospinal tract and 3rd nerve nucleus. There is lateral squint on same side and hemiplegia on the opposite side of body (*see* Fig. 25.14).

**Parinaud's syndrome:** This syndrome occurs due to compression of superior colliculi when these get pressed by tumour of pineal gland. There is paralysis of upper gaze only. Other eye movements are unaffected (*see* Fig. 25.14).

Thalamic syndrome: Thalamic syndrome is due to a vascular lesion. It is characterized by disturbances of sensations, hemiparesis or hemiplegia with hyperaesthesia and severe spontaneous pain. Pleasant as well as unpleasant sensations are exaggerated.

Subarachnoid haemorrhage: Subarachnoid haemorrhage is the collection of blood in the subarachnoid space at the base of brain. These are also called the cisterns. The circle of Willis lies in the interpeduncular cistern. Any small branch usually



due to persistent hypertension may rupture to give

rise to subarachnoid haemorrhage.

Cerebral stroke: The neurological signs and symptoms due to lack of blood supply constitute the cerebral stroke. It is mostly due to rupture of any of the arteries especially central branch of middle cerebral artery supplying the internal capsule.

Charcot's artery of cerebral haemorrhage: The largest branch of anterolateral central branches of middle cerebral artery is called Charcot's artery of cerebral haemorrhage. It supplies internal capsule which has motor fibres for one side of body. Damage

to artery causes opposite side hemiplegia.

Sparing of macula in thrombosis of posterior cerebral artery: Macula is represented at the occipital pole. It is supplied by branches of middle cerebral artery or by anastomosis between middle and posterior cerebral arteries. So thrombosis of posterior cerebral artery does not harm the macula.

Hydrocephalus: Hydrocephalus is an abnormal increase in the volume of CSF within the skull. It may be due to increased production, blockage in

circulation or decreased absorption of CSF.

Hydrocephalus may be "internal" within ventricular system causing increased intracranial pressure and brain damage. If CSF accumulates in the subarachnoid space the condition is called external hydrocephalus.

Parkinsonism: Lesion of corpus striatum leads to

parkinsonism. It gives rise to:

a. Lead pipe rigidity or hypertonicity. b. Movements are slow (see Fig. 28.24).

- c. Loss of automatic associated movements and also loss of facial expression.
- d. Involuntary movement like tremors, pin rolling movements of hand.

e. Bends forwards during walking.

Babinski's sign: In case of lesion of corticospinal tract there is dorsiflexion of big toe and fanning of other toes in response to scratching the skin on the lateral side of sole. This sign is positive in case of upper motor neuron lesion.

When corticospinal tract is damaged, the influence of other tracts becomes obvious which cause dorsiflexion of 1st toe and fanning of other toes. In infants and children up to two years Babinski's sign is normally present as the tracts are not fully myelinated (see Fig. 21.7).

Poliomyelitis: It is a viral disease which involves anterior horn cells leading to flaccid paralysis of the affected segments. It is lower motor neuron

paralysis.

Following is the comparison between upper motor neuron and lower motor neuron paralysis:

#### **UMN** Paralysis LMN Paralysis Muscle tone abolished

Leads to flaccid paralysis Leads to spastic paralysis Muscles atrophy later seen

Tendon reflexes absent

Muscle tone increased No atrophy of muscles Reaction of degeneration Reaction of degeneration not seen

Tendon reflexes exaggerated

Limited damage Extensive damage

Cerebral vascular disease: It is quite common in old age and manifest in different ways.

- a. Haemorrhage cortical or subcortical
- b. Thrombosis
- c. Embolism.

Hypertensive encephalopathy: This is a manifestation of sustained elevation of diastolic blood pressure in the form of multiple diffuse small lesions distributed all over, result in a variegated picture of the circle of Willis (berry's aneurysm).

Nerve supply: The arteries of the brain are supplied with sympathetic nerves which run onto them from carotid and vertebral plexuses.

They are extremely sensitive to injury and readily react by passing into prolonged spasms. This by itself may be sufficient to cause damage to brain tissue since even the least sensitive neurons cannot withstand absolute loss of blood supply for a period more than 3-7 minutes.

# Index

A	acoustic 423	hypophyseal
Absorption 21	motor 419	inferior 198
Abnormal crania 31	motor speech 421	superior 198
Abscess	of Broca 421	infraorbital 120
apical of tooth 221	of Brodmann 419	labial
frontal lobe 356	premotor 419	inferior 71
mastoid 282	sensory 422	superior 71
retropharyngeal 90	visual 423	lacrimal 211
Accommodation reflex 358	of Kiesselbach 241	laryngeal, superior 101
Acromegaly 199	Arteria thyroidea ima 143	lingual 102
Adam's apple 92	Arterial vasocorona 455	maxillary 119, 313
Adenohypophysis 198	Artery, arteries	meningeal
Angle	alveolar	accessory 201
facial 11	anterior superior 120	middle .201, 120
Anosmia 356	inferior 120	nasal
Ansa cervicalis 103	posterior superior 120	dorsal 210
Ansa hypoglossi 103	auricular	lateral 71
Aperture of nose	deep 120	occipital 180
anterior bony 9	posterior 103	ophthalmic 209
piriform 9	basilar 456	palatine
Aponeurosis	caroticotympanic 202	ascending 102
epicranial 60	carotid	greater 120
palatine 225	common 99, 151	pharyngeal
Apparatus	external 100	ascending 103
lacrimal 75	branches of 101	pterygoid 120
styloid 159	internal 152, 458	scapular, dorsal 150
Aqueduct of vestibule 25	central of retina 209	sphenopalatine 120
Aqueous humour 293	cerebellar	spinal
Arachnoid mater 327	posterior inferior 456	anterior 455
Arch alveolar 9, 13	cerebral	posterior 455
of mandible 9	anterior 458	subclavian 88, 148, 313
of atlas	middle 458	submental 102
anterior 51	posterior 457	supraorbital 61
posterior 51	cervical	suprascapular 88, 150
palatoglossal 223	deep 181	supratrochlear 61
palatopharyngeal 223	transverse 76	thoracic, internal 149
vertebral 51	ciliary	thyrocervical 150
zygomatic 11	anterior 211	thyroid
Area, areas	posterior 210	inferior 143
dangerous	costocervical 150	superior 143, 312
of face 72	ethmoidal 211	thyroidea ima 143
scalp 63	facial 71	to masseter 120
Little's 241	anastomoses of 71	to pterygoid muscles 120
of cerebral cortex 423	transverse 72	tympanic anterior 120



vertebral	medial occipital 414	Centre
branches of 165	medial orbital 414	drinking 430
development of 165	superciliary 414	feeding 430
Asterion 12	superomedial 414	hunger 430
Atlas 51	Brain	thirst 430
Atrium of middle meatus of nose 244	blood supply of 461	Cephalhaematoma 63
Auricle 272	introduction to 319	Cephalic index 31
Axis	parts 327	Cerebellum 401
visual 205	radiological anatomy of 467	blood supply of 406
	Brain stem 389	connections of 404
$\mathbf{B}$ and $\mathbf{B}$		functions of 406
Dahimalda airm 222	C	lobes of 401
Babinski's sign 323		vallecula of 401
Bar, costotransverse 51	Calvaria 4	vermis of 403
Baroreceptor 100	Canal, canals	Cerebral hemisphere 414
Blind spot 293	carotid 57	Cerebrospinal fluid 331
Blood supply of	condylar	absorption of 331
brain 461	anterior 57	circulation of 331
brain stem 464	posterior 57	formation of 331
cerebellum 461	ethmoidal	functions of 331
medulla 464	anterior 56	Cerebrum 414
midbrain 464	posterior 56	borders of 414
pons 464	hypoglossal 57	external features of 414
spinal cord 455	infraorbital 57	insula 416
Body	mandibular 57	lobes of 415
carotid 100	of Schlemm 288	medial surface of 418
ciliary 290	optic 56	orbital surface of 418
geniculate	palatinovaginal 57	poles of 415
lateral 426	semicircular 284	surfaces of 414
medial 426	vertebral, contents of 183	Cervical pleura 167
of mandible 31	vomerovaginal 57	Chain, sympathetic, cervical 154
pineal 429	Canaliculus, canaliculi	Chiasma optic 357
vitreous 294	for chorda tympani	Choroid 290
Bone, bones	anterior 279	Cistern
cranial	posterior 279	cerebellomedullary 329
tables of 5	mastoid 57	interpeduncular 330
ethmoid 45	tympanic 57	of great cerebral vein 330
cribriform plate of 45	Capsule	of lateral sulcus 330
frontal 40	internal 436	pontine 329
hyoid 49	anterior limb of 437	Cisterna ambiens 330
inferior nasal concha 46	blood supply of 438	Cisterna magna 329
lacrimal 48	fibres in 437	Clinical anatomy
maxilla 35	genu of 437	acoustic neuroma 376
nasal 48	parts of 437	adenoids 229
occipital	posterior limb of 438	ageing 424
condylar part of 40	retrolentiform part of 438	allergic rhinitis 242
squamous part of 40	sublentiform part of 438	Alzheimer's disease 424
ossification of cranial bones 55	Cartilages of larynx 253	aneurysm of subclavian
palatine 48	Cauda equina 335	artery 150
parietal 48	Cave	anosmia 356
sphenoid 43	Meckel's 200	anterior lobe lesion of
sutural 30	trigeminal 200	cerebellum 407
temporal 41	_	antrum puncture 246
squamous part of 41	Cavity	Argyll-Robertson pupil 360
tympanic part of 42	cranial 189	athetosis 434
vomer 46	nasal 239	ballismus 434
wormian 30	oral 217	Bell's palsy 69
zygomatic 47	Cell, cells	binasal hemianopia 360
Borders of cerebrum	of hypophysis cerebri 199	black eye 63
inferolateral 414	of thyroid 144	blepharitis 75

# of hypophysis cerebri 199 of thyroid 144 **mebooksfree.com**



brain stem lesion 393, 395, 398 Caldwell-Luc operation 246 Caput succedaneum 6 carcinoma of maxillary sinus carcinoma of tongue 268 cataract 294 caudal epidural 185 cauliflower ear 276 cerebello-pontine angle 395 cervical caries 84 cervical rib 54, 88 chalazion 75 Charcot's artery of cerebral haemorrhage 460 chorea 434 chronic otitis media 282 cisternal puncture 185 cleft palate 227 conjunctivitis 74 corneal blink reflex 369 corneal opacities 290 cyst sebaceous 63 damage to motor pathways 451 deafness 375 dementia 424 dental caries 221 deviated nasal septum 242 dislocation of mandible 124 drooping of shoulder 385 dysphagia lusoria 88 dysphonia 383 ear ache 286 ectropion 75 epiphora 77 eustachian catarrh 282 extradural and subdural haemorrhage 192 extradural haemorrhage 192 fontanelles 6, 30 foreign body in larynx 257 fracture of anterior cranial fossa 23 hyoid bone 50 mandible 35 middle cranial fossa 24 nasal bone 9 posterior cranial fossa 26 ganglion of hay fever 249 glaucoma 294 glossitis 265 glossopharyngeal neuralgia 379 homonymous hemianopia 360 Hutchinson's teeth 221 hydrocephalus communicating 332 non-communicating 332 hyperacusis 282 hypermetropia 290 hypoacusis 369

infant's larynx 262 injury to vital centres in medulla 412 jaw jerk reflex 369 judicial hanging 412 jugular venous pressure 86 Koplik's spots 217 laryngitis 257 laryngoscopy 257 laryngotomy 261 lesions of cerebral cortex 424 lesions of cranial nerves/branches III nerve 362 IV nerve 364 IX nerve 379 optic atrophy 360 optic neuritis 360 recurrent laryngeal 383 trigeminal neuralgia 369 V nerve 70, 369 VI nerve 366 VII nerve 69, 373 VIII nerve 375 X nerve 382 XI nerve 384 XII nerve 386 lesions of hypothalamus 431 lesions of internal capsule 438 lingual tonsil 228 Little's area 241 Ludwig's angina 210 lumbar epidural 185, 331 lumbar puncture in adult 185, 330 children 185 mastoid abscess 282 maxillary sinusitis 246 meningitis 182, 331 mumps 107 myasthenia gravis 147 myopia 290 neck rigidity 181 neocerebellar lesion 407 noise pollution 287 nystagmus 209, 407 optic neutritis 360 otosclerosis 282 papilloedema 360 paralysis of III nerve 362 parkinsonism 434 parotid abscess 111 parotidectomy 111 perichondritis 276 peritonsillar abscess 231 pharyngeal diverticula 235 pituitary tumours 199 poliomyelitis 336 pontine haemorrhage 395 pterion 12 ptosis 74

puncture cisternal 181 lumbar 185, 330 pyorrhoea alveolaris 221 referred pain 128 retinal detachment 293 scurvy 221 sebaceous cyst 63 Singer's nodules 257 sinusitis 246 smuggler's fossa 257 sneeze reflex 369 squint 209 strabismus/squint 123 stye 75 syndromes Benedict's 398 Brown-Séquard's 347 cauda equina 186, 336 cerebellar 407 conus medullaris 336 crocodile tear 374 Frey's 110 Froin's 186, 332 Horner's 156 lateral medullary 393 medial medullary 393 Millard-Gubler's 395 Parinaud's 399 Ramsay-Hunt 374 subclavian steal 151 Weber's 398 syringing 275 syringomyelia 347 tabes dorsalis 336 Teacher's nodules 257 tetany 146 thrombosis of anterior inferior cerebellar artery 458 anterior spinal artery 455 cavernous venous sinus 195 Heubner's artery 460 lateral striate artery 460 paracentral artery 461 posterior cerebral artery 458 posterior inferior cerebellar artery 458 sigmoid venous sinus 197 superior cerebellar artery 458 superior sagittal venous sinus 195 thyroidectomy 145 tonsillitis 231 torticollis 90 tracheostomy 95 trachoma 75 trigeminal neuralgia 70 tumours of pons 395

VII nerve palsy in newborn 375



viral parotitis 107	tongue 264	pharyngobasilar 18, 85
Virchow's lymph node 159	tonsil 229	pretracheal 83, 94
Clinical Terms 314, 375	vertebral artery 165	prevertebral 83
Cochlea, duct of 284	Diaphragma sellae 328	temporal 115
Colliculus	Diencephalon 425	Fasciculus
inferior 397	Dilator pupillae 202	cuneatus 344
superior 398	Diploe 5, 20, 21	gracilis 343
Commissures	Dislocation, of mandible 124	uncinate 435
anterior 435	Duct, ducts	Fibres
of fornix 435	nasolacrimal 76	arcuate 435
posterior 435	parotid 110	association 435
Common annular tendon 207	submandibular 135	short 435
Conchae, nasal 243	thoracic 158	commissural 435
Cones 293	thyroglossal 144	projecton 436
Constrictors of pharynx 232	Dura mater	Fontanelle, fontanelles 5, 6
gaps 234	cerebral 327	Foramen, foramina
Conus elasticus 253	meningeal layer 190	of skull 56, 57
Cornea 289	Dysphagia lusoria 88	of anterior cranial fossa 56
Corpus callosum		of middle cranial fossa 56
body of 436	E	of posterior cranial fossa 57
genu of 436		greater palatine 19
rostrum of 436	Ear	lesses palatine 19
splenium of 436	external 272	ethmoidal
trunk of 436	internal 283	anterior 45
Corpus striatum 432	middle 277	ovale 19
connections of 433	boundaries of 278	posterior 45
functions of 433	ossicles of 279	spinosum 19
Crista galli 22	Endocranium 20	for zygomatic nerve 46
Cup, physiological 293	Epipia 184	incisive 18
Cysts, sebaceous 63	Episclera 289	magnum '19
	Epistaxis 242	infraorbital 10
D	Epithalamus 428	jugular 20
Dangerous area of face 72	Evolution of head 469	of 4th ventricle
Dangerous area of face 73	Exophthalmos, pulsating 195	lateral 411
Deglutition 235	Eye black 63	median 411
Dehiscence, Killian's 234 Dens 52	Eyeball 288	of Luschka 411
	Eyelids 73	of Magendie 411
Development		supraorbital 57
cerebellum 406		transversarium 51
cerebral hemisphere 439 ear 272	F 0.4	vertebral 51
ectodermal clefts 314	Face 64	zygomaticofacial 57
	arteries of 71	zygomaticotemporal 57
eyeball 288 face 77	dangerous area of 72	Forehead 59
hypophysis cerebri 198	development 77	Fornix
	motor nerve supply 67	conjunctival 59
medulla oblongata 399 midbrain 399	muscles 64	Fossa
nuclear columns 399	sensory nerves of 69	canine 35
of arteries 160	veins of 72	cranial
palate 222	Factor, hormone releasing 199	anterior 22
paranasal sinuses 245	Falx cerebelli 328	middle 23
parathyroid 145	Falx cerebri 328	posterior 25
parathyroid 143 parotid gland 111	Fascia	hypophyseal 23
paroud giand 111 parts of brain 323	buccopharyngeal 85	incisive 32
-	cervical	infratemporal 114
pharyngeal pouches 314	deep 81	pterygopalatine 247
pharyngeal pouches 314	investing layer 81	sublingual 32
pons 393 teeth 219	carotid sheath 81	submandibular 32
	orbital 205	
thymus 147 thyroid 144	palpebral 74	summary of pterygopalatine
aryruu 144	parotid capsule 107	fossa 250



supraclavicular	supramarginal 417	laryngeal 255
greater 79	temporal 417	of neck 171
lesser 79	middle 417	of ossicles of ear 279
temporal 114	superior 417	of skull 4
Frankfurt plane 4		temporomandibular 121
	The state of the s	blood supply of 123
G	Hoomorehogo	disc of 122
	Haemorrhage	ligaments of 121
Ganglion, ganglia	pontine 395	movements of 123
ciliary 24, 213, 311	Hasner valve of 76	relations of 122
geniculate 426	Head evolution of 469	Junction, sclerocorneal 288
otic 24, 127, 311		
pterygopalatine 24, 249, 310	of mandible 470	
submandibular 24, 136, 309	Helicotrema 283	Villiania debiacomos 224
sympathetic, cervical 293	Hiatus	Killian's dehiscence 234
trigeminal 199	for greater petrosal nerve 24	
Gigantism 199	for lesser petrosal nerve 24	
Gland, glands	Hilton's method 111 Hormone	Labyrinth
lacrimal 75		bony 283
nerve supply of 76	ACTH 199	membranous 284
Meibomian 74	FSH 199	Lacrimal
of Moll 74	GH 199	apparatus 75
of Zeis 74	ICSH 199	canaliculi 76
parathyroid 145	lactogenic 199	sac 76
parotid 106	LH 199 STH 199	Laryngeal prominence 253
accessory 109	TSH 199	Laryngopharynx 228
external features of 107		Laryngoscopy 257
nerve supply of 110	Humour, aqueous 293 Hyoid bone 49	Larynx 252
structures within 108	Hyperparathyroidism 146	cartilages of 254
pineal 429	Hyperthyroidism 145	cavity of 256
pituitary 197	Hypoparathyroidism 146	mucous membrane of 256
sublingual 136	Hypophysis cerebri 197	muscles of 258
submandibular 133	arterial supply of 198	nerve supply of 253
nerve supply of 136	hormones of 199	ventricle of 256
tarsal 74	lobes of 198	vestibule of 256
thyroid 140	Hypothalamus	Lemniscus
arterial supply of 143	boundaries of 429	lateral 395
relations of 141	connections of 430	medial 391
venous drainage of 143	functions of 430	trigeminal 395
Glossitis 265	parts of 430	Lens 294
Goitre 145	parts of 100	capsule of 294
Gyrus, gyri		suspensory ligament of 294
cingulate 418	7 - 1 - 1 - 1 - 1 - 1 - 1 - 1 - 1 - 1 -	Leptomeninges 185
frontal	Impression, trigeminal 199	Ligament, ligaments
inferior 417	Incus 280	alar 173
medial 417	Index, cephalic 31	apical 173
middle 417	Infundibular, of nose 244	apical of dens 173
superior 417	Inion 6	check
occipital	Investigations in a neurological	lateral 206 medial 206
superior 417	case 467	cruciform 173
occipitotemporal lateral 418	Iris 291	flavum 173
medial 418	$oxed{J}_{n}$ and $oxed{J}_{n}$ and $oxed{J}_{n}$	of atlas, transverse 173
orbital 418	Igint joints	of Berry 141
parahippocampal 418	Joint, joints	of temporomandibular joint 121
paraterminal 418	atlanto-axial 172	sphenomandibular 34
parolfactory 418	atlanto-occipital 171	stylohyoid 160
postcentral 417	incudomalleolar 280	stylomandibular 160
precentral 416	incudostapedial 280	suspensory of thyroid 141
rectus 418	intervertebral, cervical 171	suspensory, of thyroid 141



Ligamentum denticulatum 184	longus capitis 163	carotid 96	
Limbic system 445	levator labii superioris alaeque	digastric 96	
Lobule	nasi 66	muscular 104	
paracentral 418	levator anguli oris 66	submental 96	
parietal	levator palpebrae superioris 74	Neocerebellum 403	
inferior 417	longissimus capitis 178	Nerve roots	
superior 417	masseter 116	dorsal 336	
Locus coeruleus 410	mentalis 67	ventral 336	
Lymph node, nodes	Muller's 74	Nerve, nerves	
cervical deep 157	mylohyoid 132	abducent 364	
deep circle 157	obliqus capitis	accessory 86, 383	
jugulo-omohyoid 158	inferior 181	cranial root of 383	
jugulodigastric 157	superior 181	functional components of 3	383
of head and neck 156	occipitalis 8	spinal root of 384	
of Virchow 159	occipitofrontalis 8	alveolar	
superficial circle 157	of face 64	anterior superior 368	
Lymphopoietin 147	of larynx 258	middle superior 368	
	of mastication 115	posterior 368	
$\mathbf{M}$	of middle ear 280	auriculotemporal 368	
Macula	of pharynx 228	buccal 125	
lutea 293	omohyoid 104	carotid 125	
of internal ear 285	orbicularis oculi 225	chorda tympani 128	
Mandible	orbicularis oris 66	cochlear 374	
attachments on 33	palatopharyngeus 225	cranial 350	
ossification of 34	platysma 66	ethmoidal	
Maxilla 35	procerus 66	anterior 368	
Meckel's cave 200	pterygoid	posterior 368	
Membrana tectoria 284	lateral 116	facial 370	
Membrane, membranes	relations of 117	branches of 371	
basilar 284	medial 116	functional components of 3	370
Bowman's 290	rectus capitis	nuclei of 370	
cricovocal 256	anterior 163	relations of 370	
Descemet's 290	lateralis 163	frontal 214, 368	
laryngeal 255	posterior major 181	glossopharyngeal 376	
quadrate 256	posterior minor 181	branches of 378	
thyrohyoid 94, 255	risorius 67	distribution of 378	
tympanic 274	scalene 165, 166	functional components of 3	376
Midbrain 396	spinalis 178	inferior alveolar 127	
internal structure of 396	semispinalis 178	infraorbital 215	
Movements	splenius 177	infratrochlear 368	
of eyeball 208	sternocleidomastoid 89	lacrimal 214	
of vocal folds 259	sternohyoid 104	laryngeal	
Muscle, muscles	sternothyroid 104	external 381	
aryepiglotticus 258	styloglossus 160	internal 381	
arytenoid	stylohyoid 132	recurrent 381	
oblique 258	stylopharyngeus 160	superior 381	
transverse 258	temporalis 13, 116	lingual 126	
buccinator 66	thyroarytenoid 258	long ciliary 368	
compressor naris 66	thyroepiglotticus 258 thyrohyoid 104	mandibular 125 masseteric 369	
constrictor of pharynx 232	0 0		
corrugator supercilii 66	zygomaticus major 66	maxillary 368 mental 369	
cricoarytenoid, lateral 258	zygomaticus minor 67		
cricothyroid 258	N	mylohyoid 369	
digastric 132	EDVA BARRAMAN ESWAYESAW	nasal external 239, 368	
extraocular 206	Neck	internal 368	
geniohyoid 132	anterior median region of 93	nasociliary 215	
hyoglossus 132	back of 176	nasopalatine 242	
relations of 133	triangles of	oculomotor 360	
longus colli 163	anterior 95	olfactory 355	

## mebooksfree.com

olfactory 355



optic 313, 356	hypoglossal 351	Parietal eminence 6
petrosal	lacrimatory 352	Parietal foramen 6
deep 203	oculomotor 351	Parkinsonism 434
external 203	of hypothalamus	Parotid region 106
greater 203	dorsomedial 430	Pars, of hypophysis cerebri 198
phrenic 169, 309	lateral 430	Pathway, pathways
statoacoustic 374	paraventricular 430	for pain 451
trigeminal 366	posterior 430	for proprioceptive impulses 452
trochlear 362	supraoptic 430	for taste 270, 452
vagus 379	tuberal 430	for touch 451
branches of 381	ventromedial 430	palate
functional components of 379	of seventh cranial nerve 370	hard 222
nuclei 379	of sixth cranial nerve 364	soft 222
relations of 380	of spinal tract of trigeminal	Pharynx 227
vestibulocochlear 374	nerve 355	blood supply of 235
zygomaticofacial 215	of thalamus	constrictors of 232
zygomaticotemporal 215	anterior 427	laryngeal part of 228, 231
Neuron, neurons	intralaminar 425	nasal part of 228
bipolar 320	lateral 427	oral part of 228
multipolar 320	medial 427	Pia mater 329
pseudounipolar 320	midline 425	Pineal body
unipolar 320	reticular 425	functions of 429
Noise pollution 287	ventral 427	structure of 429
Norma (of skull)	of tractus solitarius 353	Pituitary gland 197
basalis 13	of trigeminal nerve	Plane, Frankfurt 4
frontalis 8	main sensory 355	Plate pterygoid
lateralis 11	mesencephalic 355	lateral 15
occipitalis 6	motor 355	medial 15
verticalis 5	spinal 355	Plexus
Nose 239	superior 355	brachial
cavity of 239	of vagus, dorsal 353	cervical 167, 309
conchae of 243	olivary	Poles, of cerebral hemisphere
lateral wall of 242	inferior 391	frontal 415
blood supply 242	superior 395	occipital 415
lymphatic drainage 245	pontine 394	temporal 415
nerve supply 244	pretectal 398	Pons 393
meatuses of	red 398	basilar part of 394
inferior 243	salivatory	tegmentum of 394
middle 243	inferior 352	Portal vessels, in hypophysis
septum of 240	superior 352	cerebri 198
Nucleus, nuclei	trochlear 351	
somatic	vestibular 355	$\mathbf{Q}$
general 355		
special 355	. 0	Quadriplegia 186
visceral 353	O	Queckenstedt's test 186
cochlear 355	Oesophagus 171	
dentate 404	Orbit 27, 205	Revenue
efferent	contents of 205	
somatic 351	nerves of 213	Radiation
visceral	vessels of 209	auditory 438
general 353	Oropharynx 228	optic 438
special 351	Ossification	of brain 469
emboliformis 404	cranial bones 55	Radiological anatomy
facial 370	of mandible 34	of head and neck 306
fastigii 404	of typical cervical vertebra 51	Reflex
globosus 404	Osteology, of head and neck 3	accommodation 358
horn		Region
anterior 338		frontal of skull 8
lateral 339	Palate hard, soft 222	infratemporal 114
posterior 339	Parathormone 146	parotid 106
F		

# Parathormone 146 mebooksfree.com



prevertebral 162	Space 329	orbital 414
submandibular 131	epidural 183	superolateral 414
temporal 114	pharyngeal 90	tentorial 414
Reticular formation	subarachnoid 184, 329	Suture, sutures
connections of 453	subdural 184, 329	of skull 4
functions of 454	Speech mechanism 262	coronal 5
Retina 292	Spinal cord	frontomaxillary 10
iridial part of 293	blood supply of 455	frontonasal 10
optical part of 293	columns of	intermaxillary 10
Ring, lymphatic,	grey 336	internasal 10
Waldeyer's 228	white 336	lacrimomaxillary 10
	commisure of	lambdoid 5
S	grey 336	metopic 5
	white 336	nasomaxillary 10
Scalp 60	enlargement of	occipitomastoid
arteries of 61	cervical 335	sagittal 5
lymphatic drainage of 63	lumbar 335	zygomaticofrontal 10
nerves of 63	internal structure of 335	zygomaticomaxillary 10
structure 60	Stapes 279	2) 80111111111111111111111111111111111111
venous drainage of 61	Styloid apparatus 159	$\mathbf{T}$
Septum 240	Styloid process 12	
nasal 240	Subthalamus 431	Teeth 219
blood supply 241	Sulcus	cementum of 219
nerve supply 241	calcarine 418	deciduous 219
Sheath carotid 84	central 416	dentine of 219
fascial, of eyeball 205	cingulate 418	development 220
Sign, Babinski's 323	parolfactory 418	enamel 219
Sinus	postcentral 417	eruption 220
carotid 99	precentral 418	form and functions of 220
Sinus, sinuses	suprasplenial 418	permanent 221
paranasal 245	temporal	Tetany 146
ethmoidal 246	inferior 417	Thalamus
anterior 246	superior 417	connections 425
middle 246	Surface landmarks	functions of 425
posterior 246	of head and neck 298-300	Thymus, functions 147
frontal 245	Surface marking	Thyrocervical trunk 150
maxillary 245	accessory nerve 304	Thyroidectomy 145
venous, of dura mater	auriculotemporal 304	Tongue
cavernous 193	common carotid arteries 302	blood supply of 266
draining channels of 194	external carotid artery 302	development of 270
factors helping expulsion of	facial artery on the face 302	histology of 268
blood 195	facial nerve 304	lymphatic drainage of 267
tributaries of 194	glossopharyngeal nerve 304	muscles of 266
sagittal	hypoglossal nerve 305	nerve supply of 268
inferior 195	maxillary sinus 306	papillae of 265
superior 195	middle meningeal artery 302	filiform 266
sigmoid 196	palatine tonsil 306	fungiform 265
straight 195	parotid gland and duct 305	vallate 265
transverse 196	subclavian artery 302	Tonsil
Skull	subclavian vein 153	palatine 229
anatomical position of 4	superior sagittal sinus 303	arterial supply 230
exterior of 5	thyroid gland 306	capsule of 229
foetal 29	transverse sinus 303	lymphatic drainage of 230
fractures of	trigeminal ganglion 305	nerve supply of 230
in old age 54	trunk of mandibular nerve 304	Trachea 169
interior of 20	vagus nerve 304	Tract, tracts
peculiarities 5	Surface, of cerebrum	ascending 342
postnatal growth of 30	inferior 414	corticospinal 450
sex differences in 30	medial 414	descending 340



olivospinal 341
pyramidal 340
reticulospinal 341
rubrospinal 340
spinocerebellar
anterior 345
posterior 345
spinothalamic
anterior 345
lateral 345
tectospinal 342
vestibulospinal 342
Triangle
posterior 85
scalenoverteral 162
of neck
anterior 95
carotid 96
digastric 96
muscular 104
submental 96
suboccipital 179
subclavian 85
supraclavicular 85
Trunk
bronchomediastinal 159
jugular 159
of corpus callosum 436
thyrocervical 150
Tube, auditory 236
Tuber
frontal 9
parietal 6
Tuberculum sellae 22

### U

Umbo 274 Utricle 284 Uvula 223

### V

Vallecula
of cerebellum 401
Vault of skull 30
Vein, veins
cerebral
anterior 463
deep middle 463
diploic 21
emissary 7, 62
external 463
great 463
inferior 463
internal 464
superficial middle 463
superior 463
jugular
internal 153
ophthalmic
inferior 211
superior 211
pterygoid plexus of 121
subclavian 153
suboccipital plexus 181
thyroid
fourth 144
inferior 143
middle 143
of Kocher 144
superior 143
vertebral system of 187
Ventricle
fourth 472
boundaries of 409
floor 409
part
recesses of 411
roof of 410

lateral 442, 472
anterior horn of 444
central part of 443
inferior horn 445
posterior horn of 445
third 441, 472
boundaries of 442
communications of 441
recesses 442
Vermis
of cerebellum 401
Vertebrae
cervical 50
first 51
second 52
seventh 53
typical 50
Vestibulocochlear nerve 374
Vestibule Vestibule
of internal ear 283
of larynx 256
of mouth 217
Villi, arachnoid 329
Vitreous body 294
Vocal folds
movements of 259

### W

Waldeyer's lymphatic ring 228 Water's position, for skiagram of sinuses 306 White matter 434 Willis, circle of 459

### Z

Zinn, common tendinous ring 207 Zonule, ciliary 291